


Available online at
 **ScienceDirect**
www.sciencedirect.com

Elsevier Masson France

www.em-consulte.com



IMAGE

Pyopneumopericardium after total gastrectomy

Pyopneumopéricarde après gastrectomie totale

Yoann Launey^{a,*}, Nicolas Nesseler^a,
Antoine Larralde^b

^a *Department of Anaesthesiology and Surgical Intensive Care, Rennes University Hospital, Rennes, France*

^b *Department of Radiology, Rennes University Hospital, Rennes, France*

Received 18 December 2009; received in revised form 1st February 2010; accepted 3 February 2010

Available online 15 June 2010

KEYWORDS

Pyopneumoperi-
cardium;
Oesogastric surgery;
Covered stent

MOTS CLÉS

Pyopneumopéricarde ;
Chirurgie
œsogastrique ;
Endoprothèse
couverte

A 42-year-old man with no cardiac history underwent total gastrectomy with a Roux-en-Y reconstruction for a cardiac adenocarcinoma classified pT3N0Mx. During the postoperative period, the patient experienced sharp and steady chest pain, with burning and inhibition of deep breaths, associated with fever, oxygen requirement and atrial fibrillation as shown on the electrocardiogram (Fig. 1). Transthoracic echocardiography showed pericarditis without cardiac tamponade. A chest computed tomography (CT)-scan revealed pneumopericardium (Fig. 2A), hydropneumopericardium (Fig. 2B, arrows) and pleural effusion (Fig. 2B, dashed arrows). Simultaneously, ingestion of water-soluble medium via the nasogastric tube did not visualize any fistula. Nevertheless, according to the clinical, echocardiographic and radiologic findings and the previous surgery, an anastomotic leakage was suspected. The oesopericardial fistula was confirmed endoscopically. Pericardial surgical drainage was performed, removing purulent fluid with food fragments, and a covered stent was placed endoscopically over the fistula. Prolonged antibiotic therapy was administered. The patient remained well at 2 months, at which point the endoscopic control visualized good cicatrization of the fistula (Fig. 2C).

Pyopneumopericardium is a rare complication of oesogastric surgery, and cardiologists could be confronted with this uncommon pericarditis. Only of the combination of

* Corresponding author.

E-mail address: yoann.launey@chu-rennes.fr (Y. Launey).

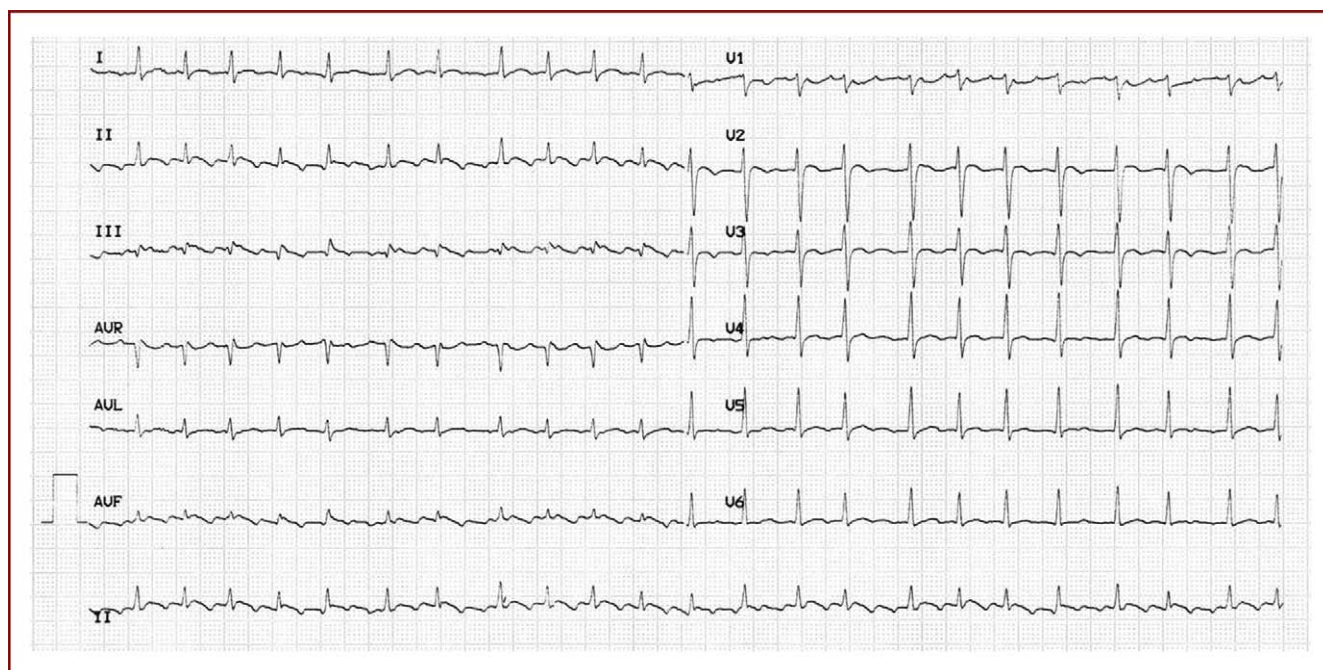

Figure 1. Electrocardiogram (recorded when the patient experienced chest pain), showing rapid atrial fibrillation with no signs of ischaemia or other cardiac rhythm disorders.

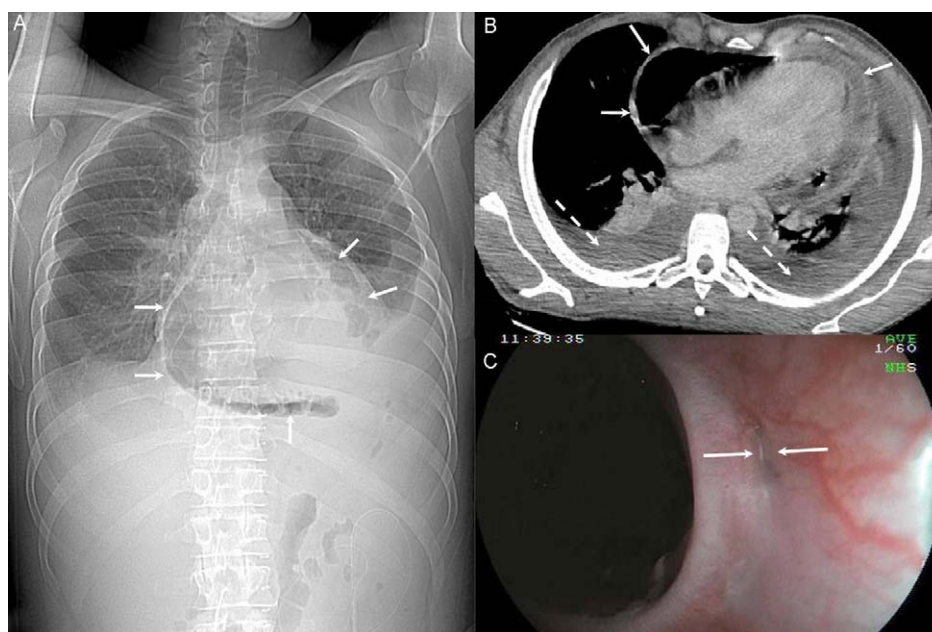

Figure 2. Scout view of a thoracic CT-scan where hypodensity is visualized around the cardiac outline delimited by arrows, corresponding to (A) pneumopericardium. (B) Thoracic CT-scan slice; light arrows indicate hydropneumopericardium; dashed arrows indicate pleural effusion. (C) Endoscopic view of the inferior oesophagus; the arrows delimit the area where the fistula has developed and identify the cicatrization of the fistula after application of a covered stent.

clinical data, echocardiography, chest computed-tomography scan and endoscopy allowed the diagnosis. Therapeutic management involves a collaborative association of different medicosurgical specialists, including cardiologists.

Conflict of interest statement

Nothing declared.