

Ophthalmic Pathology Update

Uveal melanoma: Ocular and systemic disease

Cristina Miyamoto, MD; Matthew Balazsi, Eng^{*}; Silvin Bakalian, MD, PhD; Bruno F. Fernandes, MD, PhD; Miguel N. Burnier Jr., MD, PhD, FRCSC

Abstract

Although rare, uveal melanoma is the most common intraocular tumor in adults. Most cases arise from the choroidal layer of the uvea, displaying a discoid, collar-button, or mushroom shaped growth. Histopathologically, neoplasms are classified by the dominant cell type: spindle, epithelioid or mixed spindle cell type. The most important prognostic factors are cell type, nucleolar size, largest tumor dimension, and mitotic figures. Patient prognosis is poor when metastases occur in the liver, one of the main reasons that despite advances in the diagnosis and treatment of uveal melanoma, the mortality rate has not change significantly since 1973.

Keywords: Uveal melanoma, Cancer, Metastasis, Choroidal

© 2012 Saudi Ophthalmological Society, King Saud University. All rights reserved.
doi:[10.1016/j.sjopt.2012.02.010](https://doi.org/10.1016/j.sjopt.2012.02.010)

Introduction

Uveal melanoma is the most common intraocular tumor in adults,¹ arising in either the ciliary body, iris, or choroid.² The neoplasm is most commonly manifested in the choroid (80% of all uveal melanoma) followed by the ciliary body (10%)³ and iris (10%).⁴ Although rare in adults, the malignancy is deadly when metastasized in the liver.⁵

Clinical features

Patients often feel no symptom; however, depending on the size and location of the tumor, they may present blurred vision, visual field defects, flashes, floaters, or pain.¹ Fundus photography allows a visual classification depending on the degree of pigmentation and the shape of the lesion (nodular, flat, dome-shaped, mushroom shaped, or diffuse) (Fig. 1).⁴

Patients with choroidal masses undergo A-scan and B-scan ultrasound examinations (Fig. 2). Choroidal melanoma reveals a sharply rising and well-outlined surface signal with

low to medium internal reflectivity and fast, spontaneous movement of individual spikes in A-scan ultrasonography. B-scan ultrasonography reveals an acoustically hollow mass and choroidal excavation. For tumors of at least 3 mm thickness, the combination of A-scan and B-scan ultrasonography is a diagnostic tool with greater than 95% accuracy.⁶

Differential diagnosis

Clinically, very small tumors are frequently indistinguishable to large nevi.² Medium and large sized tumors are efficiently identified with modern imaging techniques, therefore only 1% of cases are misinterpreted by experienced oncologists.² Possible differential diagnoses include choroidal nevi, disciform degeneration, peripheral disciform degeneration, congenital hypertrophy of the retinal pigment epithelium, and choroidal hemangioma, hemorrhagic detachment of retinal pigment epithelium, melanocytoma, choroidal detachment, uveal effusion, posterior scleritis, metastatic carcinoma, choroidal osteoma, and chorioretinal granuloma.⁷

Received 23 January 2012; accepted 25 February 2012; available online 3 March 2012.

The Henry C. Witelson Ocular Pathology Laboratory, McGill University Health Center, Montreal, QC, Canada

* Corresponding author. Address: The Henry C. Witelson Ocular Pathology Laboratory, 3775 University, Rm. 216, Montreal, Quebec, Canada H3A 2B4. Tel.: +1 514 398 3456x4; fax: +1 514 398 5728.
e-mail address: matthew.balazsi@mail.mcgill.ca (M. Balazsi).

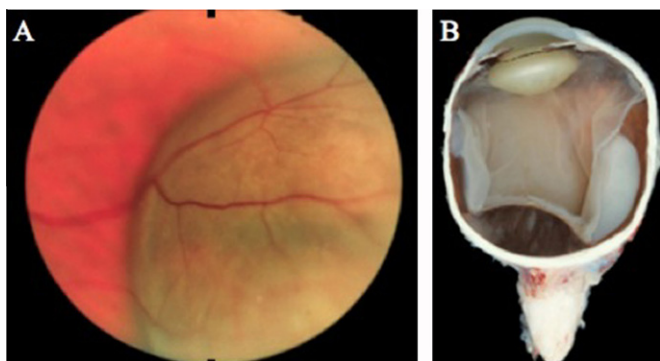

Figure 1. Dome-shaped choroidal melanoma: (A) fundus photography and (B) gross examination.

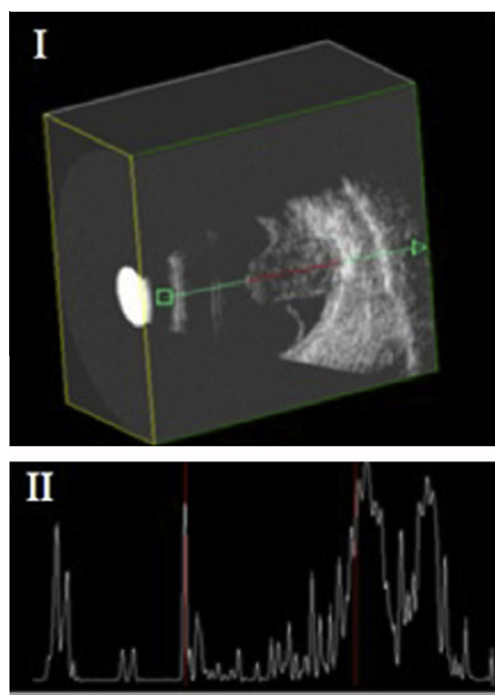

Figure 2. Ultrasound of a choroidal melanoma: (I) B-scan and (II) A-scan.

Histopathology

Uveal melanoma comprises two prominent cell types: epithelioid and spindle (Fig. 3). Epithelioid cells have abundant glassy cytoplasm, a well-defined border, and abundant

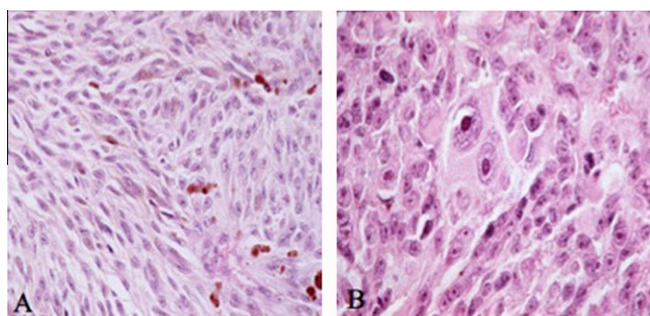

Figure 3. Histopathology of uveal melanoma: (A) spindle cells and (B) epithelioid cells.

extracellular space between cells. Nucleoli are very large and eosinophilic within the center of the nucleus. Spindle cells are smaller, less pleomorphic, with smaller nuclei, and stacked tightly with little extracellular space. Based on their nucleus, spindle cells can be sub-categorized. Subtype A has a narrow nucleus with fine chromatin and indistinguishable nucleolus. A common feature is a longitudinal fold in the nuclear envelope resembling a chromatin streak. Subtype B has a rounder nucleus, thicker chromatin, and more prominent nucleoli.

Callender and colleagues⁸ proposed a classification scheme based on the aforementioned histopathological features. Additionally, features such as fascicular patterns and extensive necrosis determine tumor category. The most common forms of uveal melanoma are mixed epithelioid-spindle cell tumors, representing 48% of all cases, and spindle-B cell tumors (32%). Less common are the necrotic (8%), spindle-A (6%), fascicular (5%), and epithelioid (2%) forms of the tumor.⁹

A simplified version of Callender's classification was proposed by the Armed Forces Institute of Pathology.^{2,10,11} Uveal melanoma is categorized as either spindle cell or mixed spindle-epithelioid cell^{10,11} with improved prediction of patient outcome.²

Prognostic factors

Nucleoli size

Of all cellular features, nucleoli size prevails as the best predictor of patient outcome. Although time consuming, measuring the standard deviation of nucleoli area, circumference, length, and width is reproducible, objective, and strongly correlated with patient prognosis.^{12–14}

Tumor size

The dimension of uveal melanoma has been proven to be relevant to patient prognosis; however, many challenges come when measuring the size of an irregularly shaped mass.² The most important factor to be considered is the largest measurable tumor dimension.^{15–17}

Mitotic activity

Mitotic figures are a strong prognostic factor, though they are scarce in uveal melanomas. A minimum of 40 high power fields at $\times 40$ magnification should be evaluated for mitosis.^{15–18}

Tumor-infiltrating lymphocytes

Although lymphocytes are a mechanism of defense against cancer, their infiltration into the tumor is an indication of poor prognosis.^{16,17,19} T-cells are more commonly seen in uveal melanoma; however, both T- and B-lymphocytes correlate with higher mortality rates.¹⁶

Tumor-infiltrating macrophage

Macrophages can be stained using the monoclonal antibody PG-M1, which binds to the CD68 epitope. Infiltrating macrophages can be found in 83% of uveal melanoma cases²⁰ and is a valid prognostic factor.

Vascular patterns

Neovascularization is a natural response to uveal melanoma; however, it unfortunately contributes to circulating metastasis.^{17,21,22} The vessels may be arranged in a number of patterns,¹⁷ but the strongest prognostic factor lies in the presence of loop-like patterns. Classification may be achieved through three groups: the presence of loops, presence of equivocal loops, and the absence of loops. The first group is indicative of poorer prognosis.²³

Age

The survival rates of patients decrease with age.^{14,17} It is theorized that older patients have a higher risk of metastatic uveal melanoma, explaining the difference in survival rates.²

Circulating malignant cells

Circulating malignant cells (CMCs) can be detected regardless of the stage of disease.^{24,25} They may colonize other organs, go into a dormancy phase, and occasionally seed new CMCs into the bloodstream.²⁶ Their value as a prognostic factor is still a matter of debate.²⁷

Metastasis

Even though there were advances in the diagnosis and treatment of the primary tumor, the 5 year mortality rate of uveal melanoma patients remains almost unchanged since 1973.²⁸ The survival rates at 5, 10, and 15 years are 65%, 52%, and 46%, respectively.^{29,30} Metastasis occurs mainly in the liver, which is involved in 71.4–87% of patients with metastatic disease.^{31–33} The liver is the exclusive site of systemic metastasis in 40% of the patients and is often the first metastatic site in patients.³⁴ Unfortunately, when liver metastases are detected, treatment options are limited and life expectancy is poor, with median survival time ranging between 2.2 and 12.5 months, probably reflecting technological advances that diagnosis metastasis earlier.^{33,35}

The eye does not have lymphatics and the dissemination of the primary tumor occurs through a hematogenous way.³⁶ Although the liver is the main site of metastasis, the cells that escape the primary tumor first encounter the capillary beds of the lungs. The reason why the liver is the main site of uveal melanoma metastasis remains unclear. It might be a mixture of two factors: reflection of homing of tumor cells to this organ or simply preferential growth and survival of these uveal melanoma cells in this microenvironment.

Uveal melanoma cells have the capacity to line, or even create vascular-like channels.³⁷

Gene expression

Recent studies about the metastatic process of uveal melanoma cells allowed the discovery of alterations associated with low or high risk of metastatic death.³⁸ Down-regulation of melanoma-specific genes including the helix–loop–helix inhibitor ID2 was found in tumors associated with a high risk of metastatic death along with a corresponding increase in E-cadherin expression,³⁹ as well as colocalization of E-cadherin

and h-catenin to the plasma membrane, which possibly implicates a Wnt signaling pathway.

Other factors associated with metastasis are the up-regulation of insulin receptor substrate-2, fibronectin 1, and cytokeratin 18⁴⁰ and the decrease in vimentin and melanoma-specific markers, such as MelanA and CD63.⁴⁰

Increased levels of c-Met expression in the primary tumors of patients significantly elevated the risk of those patients to develop subsequent liver metastasis.⁴¹

HGF and c-Met

The hepatocyte growth factor (HGF), also known as scatter factor, and its corresponding receptor c-Met, play a role in specific growth of cells in the liver. After activation by HGF, c-Met is autophosphorylated on two tyrosine residues. This initiates the formation of a docking site that can recruit intracellular adapter proteins, such as growth factor receptor bound protein 2, phosphatidylinositol 3-kinase, Shc, and Src,⁴² which leads to multiple downstream signaling pathways, including the Ras protein kinase pathway. These pathways give rise to the up-regulation of multiple genes and can increase cellular proliferation, cell cycle progression, protection from apoptosis, increased cellular motility, and invasive ability.⁴²

IGF-I and IGF-IR

Activation of IGF-IR has been shown to play a role in essential steps of the metastasis process: cellular proliferation, protection from apoptosis, migration, integrin-mediated adhesion to the extracellular matrix, and invasion of basement membranes.⁴³ Targeting of this pathway by using a specific inhibitor of IGF-IR tyrosine phosphorylation called cyclo-octapeptide picropodophyllin was shown to cause tumor regression in a xenograft mouse model.⁴⁴

Phosphorylated Akt has also relates with increased metastasis in patients with uveal melanoma. It is possible that this elevated mortality rate may reflect the activation of Akt through the IGF-I pathway.⁴⁵

CXCR4 and CXCL12 (chemokines)

Tumors can express CXCR4, and this expression correlates with markers of poor prognosis.^{46,47} Activation of CXCR4 by CXCL1 (stromal derived factor-1), a chemokine, has been shown to lead to a variety of intracellular signal transduction pathways and regulation of cellular survival, proliferation, migration, and adhesion.⁴⁸ Among the multiple pathways that are activated is phosphatidylinositol 3-kinase, which subsequently phosphorylates Akt. As mentioned previously, activated Akt is associated with worse prognosis in uveal melanoma and plays a role in proliferation of cells as well as migration.⁴⁹

Recently, it has been shown that cancer cells are capable of exploiting and hijacking this system to facilitate their movement and extravasation out of the primary site and into systemic circulation.⁵⁰ It has also been hypothesized and widely believed that the CXCR4/CXCL12 mono-axis may play a critical role in guiding circulating malignant cells (CXCR4-positive cells) to organ-specific locations that actively secrete

CXCL12, such as bone, brain, lungs, and most importantly, the liver.⁵¹

Conclusion

Despite the advances on diagnosis and treatment of the uveal melanoma, the survival of the patients has not improved yet. Nevertheless, the recent discoveries about the metastasis process in this disease, such as the up and down-regulation of some genes seems to be promising therapeutic targets to change the prognosis of this neoplasia.

References

- Shields JA, Shields CL. *Intraocular tumors: a text and atlas*. Philadelphia: W B Saunders Company; 1992.
- McLean IW, Saraiva VS, Burnier Jr MN. Pathological and prognostic features of uveal melanomas. *Can J Ophthalmol* 2004;**39**:343–50.
- Simpson ER. Ciliary body melanoma: a special challenge. *Can J Ophthalmol* 2004;**39**:365–71.
- Lederer DE, Edelstein C. Choroidal melanoma: clinical presentation and differential diagnosis. *Can J Ophthalmol* 2004;**39**:358–64.
- Pons F et al. Metastatic uveal melanoma: is there a role for conventional chemotherapy? – A single center study based on 58 patients. *Melanoma Res* 2011;**21**:217–22. doi:10.1097/CMR.0b013e3283457726.
- Char DH et al. Diagnostic modalities in choroidal melanoma. *Am J Ophthalmol* 1980;**89**:223–30.
- Shields JA, Augsburger JJ, Brown GC, Stephens RF. The differential diagnosis of posterior uveal melanoma. *Ophthalmology* 1980;**87**:518–22.
- Callender G, Wilder H, Ash J. Five hundred melanomas of the choroid and ciliary body: followed five years or longer. *Am J Ophthalmol* 1942;**25**:562–7.
- Wilder HC, Paul EV. Malignant melanoma of the choroid and ciliary body: a study of 2535 cases. *Mil Surg* 1951;**109**:370–8.
- McLean IW, Zimmerman LE, Evans RM. Reappraisal of Callender's spindle a type of malignant melanoma of choroid and ciliary body. *Am J Ophthalmol* 1978;**86**:557–64.
- McLean IW, Foster WD, Zimmerman LE, Gamel JW. Modifications of Callender's classification of uveal melanoma at the Armed Forces Institute of Pathology. *Am J Ophthalmol* 1983;**96**:502–9.
- McCurdy J, Gamel J, McLean I. A simple, efficient, and reproducible method for estimating the malignant potential of uveal melanoma from routine H & E slides. *Pathol Res Pract* 1991;**187**:1025–7.
- Gamel JW, McLean IW, Foster WD, Zimmerman LE. Uveal melanomas: correlation of cytologic features with prognosis. *Cancer* 1978;**41**:1897–901.
- Gamel JW, McCurdy JB, McLean IW. A comparison of prognostic covariates for uveal melanoma. *Invest Ophthalmol Vis Sci* 1992;**33**:1919–22.
- Seddon JM, Albert DM, Lavin PT, Robinson N. A prognostic factor study of disease-free interval and survival following enucleation for uveal melanoma. *Arch Ophthalmol* 1983;**101**:1894–9.
- de la Cruz Jr PO, Specht CS, McLean IW. Lymphocytic infiltration in uveal malignant melanoma. *Cancer* 1990;**65**:112–5.
- Folberg R et al. The prognostic value of tumor blood vessel morphology in primary uveal melanoma. *Ophthalmology* 1993;**100**:1389–98.
- McLean MJ, Foster WD, Zimmerman LE. Prognostic factors in small malignant melanomas of choroid and ciliary body. *Arch Ophthalmol* 1977;**95**:48–58.
- Vit VV. Prognostic role of morphological characteristics of the immune response in uveal melanoblastomas of various cellular types. *Arch Patol* 1983;**45**:25–30.
- Makitie T, Summanen P, Tarkkanen A, Kivela T. Tumor-infiltrating macrophages (CD68(+) cells) and prognosis in malignant uveal melanoma. *Invest Ophthalmol Vis Sci* 2001;**42**:1414–21.
- Fidler IJ. Critical factors in the biology of human cancer metastasis: twenty-eighth G.H.A. Clowes memorial award lecture. *Cancer Res* 1990;**50**:6130–8.
- Folberg R et al. The morphologic characteristics of tumor blood vessels as a marker of tumor progression in primary human uveal melanoma: a matched case-control study. *Hum Pathol* 1992;**23**:1298–305.
- McLean IW, Keefe KS, Burnier MN. Uveal melanoma. Comparison of the prognostic value of fibrovascular loops, mean of the ten largest nucleoli, cell type, and tumor size. *Ophthalmology* 1997;**104**:777–80.
- Tobal K, Sherman LS, Foss AJ, Lightman SL. Detection of melanocytes from uveal melanoma in peripheral blood using the polymerase chain reaction. *Invest Ophthalmol Vis Sci* 1993;**34**:2622–5.
- Callejo SA, Anteck E, Blanco PL, Edelstein C, Burnier Jr MN. Identification of circulating malignant cells and its correlation with prognostic factors and treatment in uveal melanoma. A prospective longitudinal study. *Eye (Lond)* 2007;**21**:752–9. doi:10.1038/sj.eye.6702322.
- Demicheli R et al. Local recurrences following mastectomy: support for the concept of tumor dormancy. *J Natl Canc Inst* 1994;**86**:45–8.
- Fernandes BF, Belfort RN, Di Cesare S, Burnier Jr MN. Circulating uveal melanoma cells: should we test for them? *Can J Ophthalmol* 2008;**43**:155–8. doi:10.3129/i08-011.
- Singh AD, Topham A. Survival rates with uveal melanoma in the United States: 1973–1997. *Ophthalmology* 2003;**110**:962–5. doi:10.1016/S0161-6420(03)00077-0.
- Jensen OA. Malignant melanomas of the human uvea: 25 year follow-up of cases in Denmark, 1943–1952. *Acta Ophthalmol* 1982;**60**:161–82.
- Raivio I. Uveal melanoma in Finland. An epidemiological, clinical, histological and prognostic study. *Acta Ophthalmol Suppl* 1977;**1**:64.
- Kath R et al. Prognosis and treatment of disseminated uveal melanoma. *Cancer* 1993;**72**:2219–23.
- Lorigan JG, Wallace S, Mavligit GM. The prevalence and location of metastases from ocular melanoma: imaging study in 110 patients. *AJR Am J Roentgenol* 1991;**157**:1279–81.
- Rajpal S, Moore R, Karakousis CP. Survival in metastatic ocular melanoma. *Cancer* 1983;**52**:334–6.
- Bedikian AY. Metastatic uveal melanoma therapy: current options. *Int Ophthalmol Clin* 2006;**46**:151–66.
- Rietschel P et al. Variates of survival in metastatic uveal melanoma. *J Clin Oncol* 2005;**23**:8076–80. doi:10.1200/JCO.2005.02.6534.
- Woll E, Bedikian A, Legha SS. Uveal melanoma: natural history and treatment options for metastatic disease. *Melanoma Res* 1999;**9**:575–81.
- Maniotis AJ et al. Vascular channel formation by human melanoma cells in vivo and in vitro: vasculogenic mimicry. *Am J Pathol* 1999;**155**:739–52. doi:10.1016/S0002-9440(10)65173-5.
- Onken MD, Worley LA, Ehlers JP, Harbour JW. Gene expression profiling in uveal melanoma reveals two molecular classes and predicts metastatic death. *Cancer Res* 2004;**64**:7205–9. doi:10.1158/0008-5472.CAN-04-1750.
- Onken MD et al. Functional gene expression analysis uncovers phenotypic switch in aggressive uveal melanomas. *Cancer Res* 2006;**66**:4602–9. doi:10.1158/0008-5472.CAN-05-4196.
- Marshall JC et al. Transcriptional profiling of human uveal melanoma from cell lines to intraocular tumors to metastasis. *Clin Exp Metastasis* 2007;**24**:353–62. doi:10.1007/s10585-007-9072-z.
- Mallikarjuna K, Pushparaj V, Biswas J, Krishnakumar S. Expression of epidermal growth factor receptor, ezrin, hepatocyte growth factor, and c-Met in uveal melanoma: an immunohistochemical study. *Curr Eye Res* 2007;**32**:281–90. doi:10.1080/02713680601161220.
- Peruzzi B, Bottaro DP. Targeting the c-Met signaling pathway in cancer. *Clin Cancer Res* 2006;**12**:3657–60. doi:10.1158/1078-0432.CCR-06-0818.
- Riedemann J, Macaulay VM. IGF1R signalling and its inhibition. *Endocr Relat Cancer* 2006;**13**(Suppl. 1):S33–43. doi:10.1677/erc.1.01280.
- Girrita A et al. The insulin-like growth factor-I receptor inhibitor picropodophyllin causes tumor regression and attenuates mechanisms involved in invasion of uveal melanoma cells. *Clin Cancer Res* 2006;**12**:1383–91. doi:10.1158/1078-0432.CCR-05-1106.
- Saltiel AR, Kahn CR. Insulin signalling and the regulation of glucose and lipid metabolism. *Nature* 2001;**414**:799–806. doi:10.1038/414799a.
- Di Cesare S et al. Expression and migratory analysis of 5 human uveal melanoma cell lines for CXCL12, CXCL8, CXCL1, and HGF. *J Carcinog* 2007;**6**:2. doi:10.1186/1477-3163-6-2.
- Scala S et al. CXC chemokine receptor 4 is expressed in uveal malignant melanoma and correlates with the epithelioid-mixed cell

- type. *Cancer Immunol Immunother* 2007;**56**:1589–95. doi:[10.1007/s00262-007-0303-6](https://doi.org/10.1007/s00262-007-0303-6).
48. Yasumoto K et al. Role of the CXCL12/CXCR4 axis in peritoneal carcinomatosis of gastric cancer. *Cancer Res* 2006;**66**:2181–7. doi:[10.1158/0008-5472.CAN-05-3393](https://doi.org/10.1158/0008-5472.CAN-05-3393).
49. Saraiva VS, Caissie AL, Segal L, Edelstein C, Burnier Jr MN. Immunohistochemical expression of phospho-Akt in uveal melanoma. *Melanoma Res* 2005;**15**:245–50.
50. Liang Z et al. Inhibition of breast cancer metastasis by selective synthetic polypeptide against CXCR4. *Cancer Res* 2004;**64**:4302–8. doi:[10.1158/0008-5472.CAN-03-3958](https://doi.org/10.1158/0008-5472.CAN-03-3958).
51. Dhawan P, Richmond A. Role of CXCL1 in tumorigenesis of melanoma. *J Leukoc Biol* 2002;**72**:9–18.