




Available online at
 ScienceDirect
www.sciencedirect.com

Elsevier Masson France
 EM|consulte
www.em-consulte.com

**Orthopaedics
& Traumatology**
 Surgery & Research

CLINICAL REPORT

Bilateral clavicle fracture external fixation

N. Bonneville*, Y. Delannis, P. Mansat, O. Peter,
 B. Chemama, P. Bonneville

Orthopaedics and Traumatology Department, Toulouse-Purpan Teaching Hospital Center,
 place-du-Dr-Baylac, 31059 Toulouse, France

Accepted: 15 February 2010

KEYWORDS

Propionibacterium
 acnes;
 Clavicle fracture;
 Bilateral external
 fixator

Summary Fractures of the middle third of the clavicle are frequent and their conservative treatment ends in bone union in nearly 95% of cases. Surgical treatment is unanimously indicated with open fractures or in cases of cutaneous damage, neurovascular complications, and impaction of the shoulder stump syndromes. We report herein a case of bilateral fractures of the clavicle that required double stabilization with an external fixator following major cutaneous damage appearing after the initial conservative management. The intraoperative discovery of *Propionibacterium acnes* infection and bone union obtained within the classical time frame, with a satisfactory functional result, all retrospectively proved the soundness of this indication. © 2010 Elsevier Masson SAS. All rights reserved.

Introduction

Fractures of the middle third of the clavicle are among the most frequent fractures in adults, with an incidence of 5–10% in young patients [1–3]. However, bilateral involvement is reported more rarely [4–7]. Most of these fractures heal after orthopaedic treatment with satisfactory functional results. Atrophic nonunion has a less than 5% incidence: the predictive factors of nonunion are female gender, advanced age, severe comminution, and major displacement of the fracture locus [8].

In addition, the indications for osteosynthesis are open fractures or the possibility of cutaneous opening caused by

a bone splinter, impaction syndromes of the should stump, bilateral fractures, existence of an associated neurovascular lesion, and intolerance of the orthopaedic treatment [9,10].

Through one case of bilateral fracture of the clavicles, we confirm the requirement for osteosynthesis and report our experience in indirect stabilization using an external fixator, required in suspected cases of underlying infection.

Observation

A 58-year-old female patient, victim of a traffic accident with lateral collision and multiple rollovers, was brought to the emergency department of our institution for thoracic and pelvic injury. Other than a treated depressive syndrome, she had no medical or surgical history.

Questioning the patient and clinical examination revealed a brief loss of consciousness. A linear, superficial

* Corresponding author. Tel.: +33 5 61 77 21 78;
 fax: +33 5 61 77 76 17.

E-mail address: nicolasbonneville@yahoo.fr (N. Bonneville).



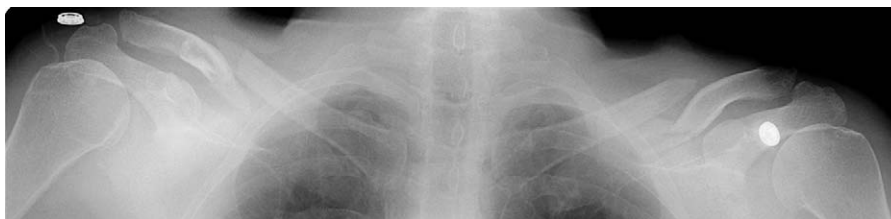

Figure 1 Type 2B2 bilateral fracture of the clavicles according to the Robinson classification [3].

cutaneous lesion was found on the anterior side of the thorax, suggesting a high-energy injury from the seatbelt.

The central and peripheral nerve examination was normal, palpation of the spinal axis and the abdomen was without pain. On the other hand, gentle mobilization of the two shoulders found pain located in the root of the limb. Similarly, partial functional painful impotence of the hips was identified. The respiratory rate was 20 breaths/min with O₂ saturation at 99% without oxygen therapy.

A conventional radiological examination confirmed a bilateral comminution fracture, with little displacement, of both clavicles, with a third fragment: a type 2B2 fracture according to the Robinson classification (Fig. 1) [3]. Cutaneous inspection at the locus of the fractures showed only diffuse hematoma.

Whole-body CT with contrast injection revealed a type A2 stable pelvic fracture according to the Tile classification and bilateral pulmonary contusion with no pleural effusion [11].

Despite the surgical team's recommendations, the patient refused any surgical intervention on the clavicle fractures and simple elbow-to-body immobilization was put in place. Standing was forbidden because of the pelvic fracture. Symptomatic antalgic treatment, preventive heparin therapy, and strict recommendations concerning surveillance of the skin were delivered.

During the follow-up consultation two weeks after injury, the skin at the two fracture loci appeared inflammatory, particularly on the right where it was clinically endangered by a bone splint with an aspect of subcutaneous bullous detachment measuring 1 cm². The X-ray work-up showed secondary displacement of the medial diaphyseal fragment of the right fracture.

Surgical treatment was accepted by the patient given the poor clinical progression.

A bilateral approach to the fracture loci with partial excision of the fractured bone edges and multiple bacterium samples were taken during the surgical procedure. An external fixator (Hoffman IITM, Stryker) was used for osteosynthesis: two medial bicortical pins were viewed and positioned in a horizontal anteroposterior direction or slightly ascending when the two lateral pins were implanted more vertically in the craniocaudal direction. A wide spatula was systematically inserted in contact with the clavicle to protect the cervical vessels and the pleural dome when the medial pins were put in place. Once the drainage was in place, the different planes were sutured without tension.

Two bacteriological samples out of three taken on the right clavicle were positive for *Propionibacterium acnes* after 18 days of culture. An oral double antibiotic therapy

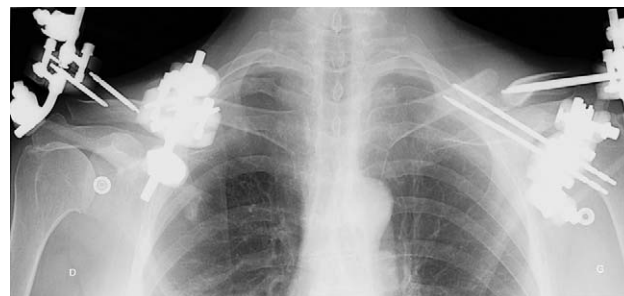

Figure 2 Radiographic follow-up at the 3rd postoperative week.

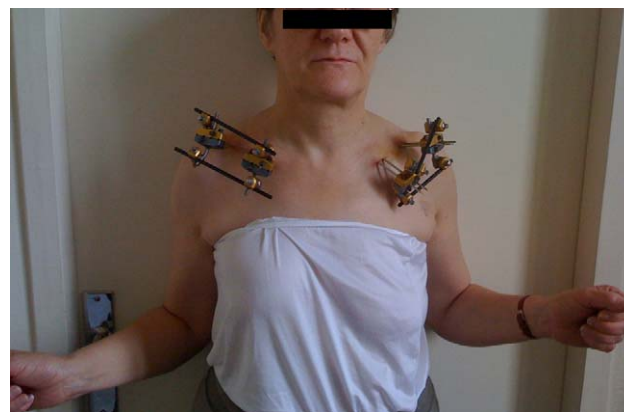

Figure 3 Clinical examination at the 3rd postoperative week with good local tolerance of the external fixator.

with Fucidin and penicillin A was initiated for 6 weeks, associated with local and biological monitoring (CBC, CRP).

At 3 weeks postoperative, tolerance of the external fixator was good because of twice daily local disinfection (Figs. 2 and 3).

At the 2nd month postoperative, the two external fixators were removed in consultation. The fractures were considered clinically healed (Fig. 4A and B).

At 8 months, the active mobility of both shoulders was satisfactory: active anterior elevation, 170°; external rotation elbow to body, 70°; internal rotation, T12. The DASH score was 5 points (Fig. 5A and B).

Discussion

Although clavicle fractures account for 5–10% of fractures in adults, atrophic nonunion is rare [1–3]. Nonsurgical treatment is based on partial immobilization with an elbow-to-body sling or placing retropulsion rings for 3–6 weeks.

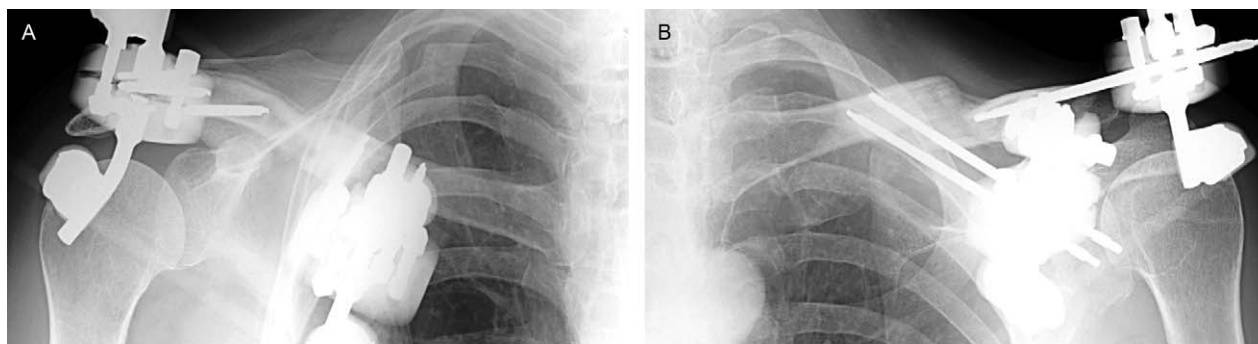

Figure 4 AP X-rays before removal of the two external fixators. Right (A) and left (B), bone union is progressing with an identifiable osseous callous formation while lysis around the pins is beginning to appear.

The failure rate for bone union between the two types of immobilization was not significantly different but the functional result seems less good after the rings and when the fracture is a comminution fracture [12,13].

Bilateral fractures are rarely reported in the literature [4–7]. Surgical treatment is necessary immediately when these fractures are associated with major thoracic injury: stabilization with osteosynthesis improves respiratory function [5]. Be that as it may, independently of this situation, immobilization of both upper limbs is difficult for patients to accept because of the consequences on daily life and surgical treatment is warranted to reduce the duration of functional disability.

In the case that we report herein, the indication for early osteosynthesis was necessary but only carried out secondarily for nonmedical reasons, within a context of poor local conditions at the fracture locations. Turning to direct stabilization seemed to pose a greater risk of postoperative infection exacerbated by the presence of osteosynthesis material than external fixation allowing regular local monitoring. In addition, the intolerance of the fixator pins considered a disadvantage is generally resolved after immediate removal of the material, which can be done easily without a new surgery [14]. The anatomy of the clavicle as well as the proximity of the neurovascular structures and the pleural dome require particular attention when placing the medial pins. Some authors suggest fluoroscopically

guided percutaneous placement, but this does not seem sufficiently safe when attempting to place perfectly bicortical pins [15]. Nevertheless, opening the fracture locus required to take the biological samples in our case allowed us to visually check the pin implantation.

Moreover, some authors have suggested this mode of osteosynthesis in aseptic nonunion with a risk of cutaneous necrosis. Schuind et al. [16] reported the results of 20 clavicles treated in this context. The mean time maintaining the external fixator was 51 days. In their series, a single patient presented bilateral fractures. The nonunions were aseptic and the authors suggested adding a bone graft to the defect. Tomic et al. [15] used fixation following the Ilizarov principle without opening the focus or using bone grafting, but the nonunions were hypertrophic, probably because of the absence of fracture stability. Union was obtained in 11 patients out of 12.

The results of the bacteriological samples taken intraoperatively, positive to *Propionibacterium acnes*, confirmed the contamination of the fracture locus suggested by the local aspect of the surrounding tissues. Although this bacterium is frequently looked for in postoperative infections of the shoulder, we believe it should also be suspected in cases with an unusually inflammatory aspect in a fracture zone in the shoulder girdle area [17–21]. Two to 3 weeks of culture are always required for this very-slow-growing bacterium [22]. Duncan et al. [17] treated six patients

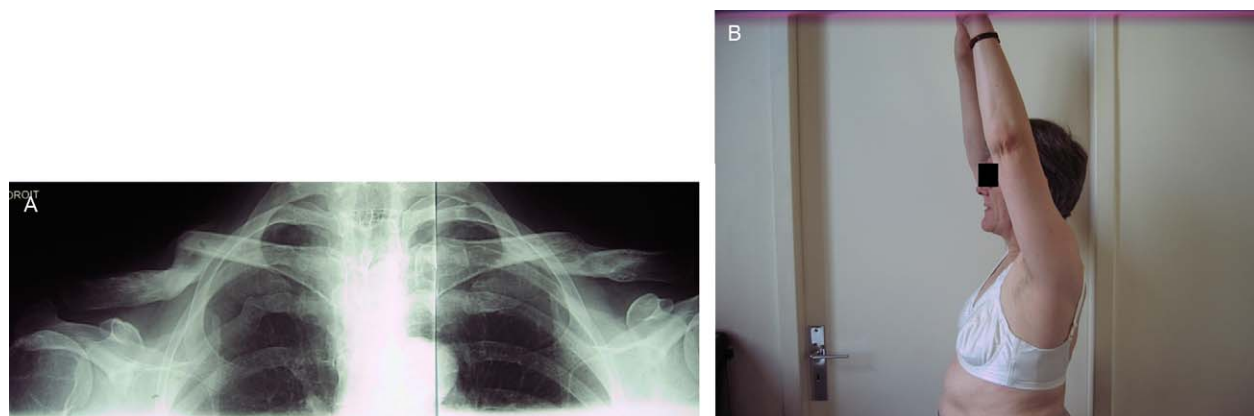

Figure 5 A. AP X-ray of both clavicles at follow-up. Although dysmorphic, the osseous callous formation presents good density. B. Clinical examination at follow-up. Complete recuperation of mobility and excellent functional result according to the DASH score.

for clavicular osteitis and identified three cases of *Propionibacterium acnes* infection. None of these patients were treated with external fixation. Four patients out of six did not achieve bone union, consequently with a poor functional result at follow-up.

In conclusion, external fixation in clavicle fractures within a poor-quality cutaneous environment is a satisfactory and safe alternative providing bone union and concurrent treatment of a potential bone infection, as long as the bacteria are properly identified and the antibiotic therapy adapted.

Conflict of interest statement

None.

References

- [1] Neer 2nd. CS. Nonunion of the clavicle. *JAMA* 1960;172:1006–11.
- [2] Nordqvist A, Peterson C. The incidence of fractures of the clavicle. *Clin Orthop Relat Res* 1994;300:127–32.
- [3] Robinson CM. Fractures of the clavicle in the adult: epidemiology and classification. *J Bone Joint Surg Br* 1998;80:476–84.
- [4] Hargan B, Macafee AL. Bilateral pseudarthrosis of the clavicles. *Injury* 1981;12:316–8.
- [5] Puranik G, Gillham N. Bilateral fractured clavicles with multiple rib fractures. *Emerg Med J* 2007;24:675.
- [6] Schwarz N, Höcker K. Osteosynthesis of irreducible fractures of the clavicle with 2.7-MM ASIF plates. *J Trauma* 1992;33:179–83.
- [7] Sutherland AG, Knight DJ. Bilateral fractured clavicles – a pair of cases. *Acta Orthop Belg* 2000;66:306–7.
- [8] Robinson CM, Court-Brown CM, MacQueen M, Wakefield A. Estimating the risk of nonunion following nonoperative treatment of a clavicular fracture. *J Bone Joint Surg Am* 2004;86:1359–65.
- [9] Post M. Current concepts in treatment of fractures of the clavicle. *Clin Orthop Relat Res* 1989;245:89–101.
- [10] Zlowodzki M, Zelle BA, Cole PA, Jeray K, McKee MD. Treatment of acute midshaft clavicle fractures: systematic review of 2144 fractures: on behalf of the Evidence-Based Orthopaedic Trauma Working Group. *J Orthop Trauma* 2005;19:504–7.
- [11] Tile M. Classification of pelvic ring injuries. In: Tile M, editor. *Fractures of the pelvis and acetabulum*. 3rd ed. Philadelphia (PA): Lippincott, Williams & Wilkins; 2003. p. 130–67.
- [12] Andersen K, Jensen PO, Lauritzen J. Treatment of clavicular fractures. Figure-of-eight bandage versus a simple sling. *Acta Orthop Scand* 1987;8:71–4.
- [13] Denard PJ, Koval KJ, Cantu RV, Weinstein JN. Management of midshaft clavicle fractures in adults. *Am J Orthop* 2005;34:527–36.
- [14] Checketts RG, Otterburn M. Pin track infection. *Int J Orthop Trauma* 1993;Suppl. 13:16–8.
- [15] Tomić S, Bumbasirevic M, Lesić A, Bumbasirević V. Modification of the Ilizarov external fixator for aseptic hypertrophic nonunion of the clavicle: an option for treatment. *J Orthop Trauma* 2006;20:122–8.
- [16] Schuind F, Pay-Pay E, Andrienne Y, Donkerwolcke M, Rasquin C, Burny F. External fixation of the clavicle for fracture or non-union in adults. *J Bone Joint Surg Am* 1988;70:692–5.
- [17] Duncan SF, Sperling JW, Steinmann S. Infection after clavicle fractures. *Clin Orthop Relat Res* 2005;439:74–8.
- [18] Sperling JW, Cofield RH, Torchia ME, Hanssen AD. Infection after shoulder instability surgery. *Clin Orthop Relat Res* 2003;414:61–4.
- [19] Sperling JW, Kozak TK, Hanssen AD, Cofield RH. Infection after shoulder arthroplasty. *Clin Orthop Relat Res* 2001;382:206–16.
- [20] Schneeberger AG, Gilbert MK, Sheikh R, Gerber C, Rued C. Non-purulent low-grade infection as cause of pain following shoulder surgery: preliminary results. *Chir Organ Mov* 2009;93(Suppl 1):S71–7.
- [21] Levy PY, Fenollar F, Stein A, Borriero F, Cohen E, Lebaill B, et al. *Propionibacterium acnes* postoperative shoulder arthritis: an emerging clinical entity. *Clin Infect Dis* 2008;15:1884–6.
- [22] Patel A, Calfee RP, Plante M, Fischer SA, Green A. *Propionibacterium acnes* colonization of the human shoulder. *J Shoulder Elbow Surg* 2009;18:897–902.