

Contents lists available at ScienceDirect

Indian Pacing and Electrophysiology Journal

journal homepage: www.elsevier.com/locate/IPEJ

Permanent pacemaker implantation without fluoroscopy in a pregnant woman with complete atrioventricular block: A case report

Ayman Elbadawi^{a,*}, Zainab Arif^a, Dmitry Chuprun^b, Mohan Rao^b^a Internal Medicine Department, Rochester General Hospital, Rochester, NY, United States^b Sands Constellation Heart Institute, Rochester General Hospital, Rochester, NY, United States

ARTICLE INFO

Article history:

Received 3 November 2016

Accepted 4 November 2016

Available online 5 November 2016

Keywords:

Permanent pacemaker

Electro-anatomical mapping

Pregnancy

Complete heart block

ABSTRACT

A 26-year-old pregnant woman in her first trimester presented with progressive fatigue. Her Electrocardiogram showed second degree heart block (Mobitz type II) with intermittent complete heart block. We decided to proceed with dual-chamber permanent pacemaker implantation using CARTO mapping system to avoid fluoroscopy exposure. A mapping catheter was inserted through the right femoral vein. An electro-anatomical map of cardiac chambers was created using the mapping catheter. Through left axillary vein access, the two pacemaker leads were successfully positioned guided by the electro-anatomical map. No complications were noted post procedure. Pacemaker was functioning appropriately at follow-up visits.

Copyright © 2016, Indian Heart Rhythm Society. Production and hosting by Elsevier B.V. This is an open access article under the CC BY-NC-ND license (<http://creativecommons.org/licenses/by-nc-nd/4.0/>).

1. Introduction

Fluoroscopy is the main imaging technique currently used for various cardiovascular procedures. However, use of fluoroscopy in pregnant women constitutes substantial hazards to the fetus. We present a case of a young pregnant woman with a complete Atrioventricular (AV) block in whom a permanent pacemaker (PPM) insertion was performed without fluoroscopy using electro-anatomical mapping (EAM) system.

2. Case report

A 26-year-old pregnant woman in her first trimester presented with progressive fatigue and lightheadedness. Her past medical history was unremarkable. On presentation, she had regular heart rate of 38 beats-per-minute, blood pressure of 117/76 mmHg, respiratory rate of 16 breaths-per-minute, and temperature of 98.2 F. Pulse oximetry revealed an oxygen saturation level of 95% on room air. On physical examination she had bilateral 1 + pitting pedal edema. Lung exam showed normal breath sounds. Cardiac exam showed normal heart sounds with 2/6 ejection systolic murmur

heard maximally at right upper sternal border with no radiations. The rest of the exam was unremarkable. Chest X-ray was normal. Electrocardiogram showed second degree heart block (Mobitz type II), right bundle branch block and intermittent third degree heart block (Fig. 1). Transthoracic echocardiogram (TTE) revealed normal left ventricular ejection fraction (65%), normal heart valves and normal right ventricular size and function. Pertinent laboratory studies revealed hemoglobin 13.8 g/dl, white blood count 7.2×10^3 cells/ul, negative troponin and normal metabolic panel.

Exercise tolerance test was done and revealed worsening degree of heart block with exercise confirming infra-nodal conduction disease. Patient met class I indication for PPM implantation, and decision was made to proceed with dual-chamber PPM insertion using CARTO mapping system (Biosense, Webster, Inc.) to avoid fluoroscopy exposure.

A mapping catheter (Biosense, Webster, Inc.) was inserted through the right femoral vein. An EAM of the inferior vena cava, superior vena cava, right atrium (RA), coronary sinus ostium, tricuspid valve annulus (TVA) and the right ventricle (RV) septum was created using the mapping catheter. The right brachiocephalic trunk and the left innominate vein anatomy were further defined with the mapping. Following this, we proceeded with pacemaker implantation. Under local anesthesia, an oblique infra-clavicular incision was made on the skin and the pocket was subsequently created in the left pectoral area. Using ultrasound guidance, the left axillary vein was punctured, and two 6 French venous sheaths were advanced over separate guide wires. A 58 cm Ingevity (Boston

* Corresponding author. Department of Medicine, Rochester General Hospital, 1425 Portland Avenue, Rochester, NY, 14621, United States.

E-mail address: Ayman.Elbadawi@rochesterregional.org (A. Elbadawi).

Peer review under responsibility of Indian Heart Rhythm Society.



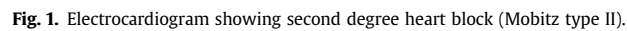

successful placement of the pacemaker leads. Pacemaker was checked and was functioning appropriately at the follow-up visit.

The incidence of heart block requiring PPM implantation in pregnancy is rare. Standard fluoroscopic-guided pacemaker implantation carries considerable radiation risk to the fetus [1]. To overcome this major adverse effect, various techniques have been investigated as alternative guiding tools. Trans-esophageal echocardiographic guidance have been suggested as an alternative to



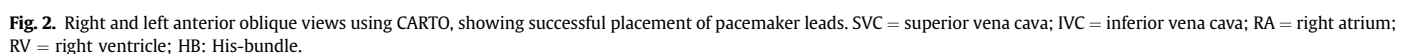

fluoroscopy; however, it has the disadvantages of lengthening the procedure-time, risk of aspiration and lack of accurate visualization of pacemaker leads during procedure [2,3]. The other promising technique was the use of electro-anatomical navigation systems. These are devices which can guide catheter movement inside cardiac chambers. They have been traditionally used for electrophysiological studies, and have been established to be effective and safe for these purposes [4]. Among the widely used EAM systems, is the Biosense Webster CARTO® system, which uses a magnetic field to help pinpointing the exact location and orientation of catheters in the heart during procedures [5]. In addition to avoiding the harms of fluoroscopy, EAM systems offer the advantage of creating a 3D image which can efficiently guide catheters through different cardiac chambers, compared to the 2D image offered by fluoroscopy [4].

We report a case of successful dual chamber PPM in a pregnant woman guided by non-fluoroscopic EAM system. Few case-series exist on using EAM guidance for PPM insertion in general population [4,6]. To the best of our knowledge this is the third case of dual chamber PPM in a pregnant women using EAM system [3,7]. The EAM helped creating a geometric image of cardiac chambers, and with help of intracardiac recordings and pacing maneuvers, we were able to navigate our catheters properly. Specifically, we didn't appreciate difficulty crossing tricuspid valve annulus with the right ventricular (RV) lead or in placing the lead in RV apex with optimal pacing settings.

In summary, we present a rare case of dual-chamber PPM implantation in a pregnant woman, guided by EAM using CARTO

system. The EAM system helped in creating 3D image of the heart and in guiding the pacemaker leads positioning. This case demonstrates the use of EAM system as a safe alternative to fluoroscopy in pregnant women requiring PPM insertion.

Conflicts of interest

Authors have no conflicts of interest to declare.

References

- [1] Shaw P, Duncan A, Vouyouka A, Ozsvath K. Radiation exposure and pregnancy. *J Vasc Surg* 2011;53(1):28S–34S.
- [2] Antonelli D, Bloch L, Rosenfeld T. Implantation of permanent dual chamber pacemaker in a pregnant woman by transesophageal echocardiographic guidance. *Pacing Clin Electrophysiol* 1999;22(3):534–5.
- [3] Velasco A, Velasco VM, Rosas F, Cevik C, Morillo CA. Utility of the NavX® electroanatomic mapping system for permanent pacemaker implantation in a pregnant patient with chagas disease. *Indian Pacing Electrophysiol J* 2013;13(1):34–7.
- [4] Ruiz-Granell R, Ferrero A, Morell-Cabedo S, Martinez-Brotons A, Bertomeu V, Llacer A, et al. Implantation of single-lead atrioventricular permanent pacemakers guided by electroanatomic navigation without the use of fluoroscopy. *Europace* 2008;10(9):1048–51.
- [5] Bhakta D, Miller JM. Principles of electroanatomic mapping. *Indian Pacing Electrophysiol J* 2008;8(1):32–50.
- [6] Del Greco M, Marini M, Bonmassari R. Implantation of a biventricular implantable cardioverter-defibrillator guided by an electroanatomic mapping system. *Europace* 2012;14(1):107–11.
- [7] Tuzcu V, Gul EE, Erdem A, Kamali H, Saritas T, Karadeniz C, et al. Cardiac interventions in pregnant patients without fluoroscopy. *Pediatr Cardiol* 2015;36(6):1304–7.