

Letters to the Editor

- Tracheal regeneration: evidence of bone marrow mesenchymal stem cell involvement. *J Thorac Cardiovasc Surg.* 2013;145:1297-304.
2. Wurtz A, Hysi I, Zawadzki C, Soenen V, Hubert T, Banfi C, et al. Construction of a tube-shaped tracheal substitute using fascial flap-wrapped revascularized allogenic aorta. *Eur J Cardiothorac Surg.* 2012;41:663-8.
 3. Wurtz A, Hysi I, Kipnis E, Zawadzki C, Hubert T, Jashari R, et al. Tracheal reconstruction with a composite graft: fascial flap-wrapped allogenic aorta with external cartilage-ring support. *Interact Cardiovasc Thorac Surg.* 2013;16:37-43.
 4. Fong EL, Chan CK, Goodman SB. Stem cell homing in musculoskeletal injury. *Biomaterials.* 2011; 32:395-409.
 5. Martinod E, Seguin A, Holder-Espinasse M, Kambouchner M, Duterque-Coquillaud M, Azorin JF, et al. Tracheal regeneration following tracheal replacement with an allogenic aorta. *Ann Thorac Surg.* 2005;79:942-8; discussion 949.
 6. Makris D, Holder-Espinasse M, Wurtz A, Seguin A, Hubert T, Jaillard S, et al. Tracheal replacement with cryopreserved allogenic aorta. *Chest.* 2010; 137:60-7.
 7. Wurtz A, Porte H, Conti M, Dusson C, Desbordes J, Copin MC, et al. Surgical technique and results of tracheal and carinal replacement with aortic allografts for salivary gland-type carcinoma. *J Thorac Cardiovasc Surg.* 2010;140: 387-93.e2.

<http://dx.doi.org/10.1016/j.jtcvs.2012.12.088>

Reply to the Editor:

We read with interest the comments addressed by Wurtz and coworkers on our article, "Tracheal regeneration: Evidence of bone marrow stem cell involvement."¹ We greatly appreciate their congratulations for having provided a "convincing demonstration of bone marrow-derived stem cell migration to the grafted area after tracheal replacement with an aortic allograft in a New Zealand rabbit model." More generally, we thank them for their strong support to our pioneering experimental works,²⁻⁵ which led to the first human applications.^{6,7} Nevertheless, we would like to discuss some key points arising from their letter.

In our rabbit model, we observed a radically different evolution of the aortic graft. To answer precisely their comments, neither necrosis nor overdistention of the thoracic aorta by the endoprosthesis occurred in our experiments. A stent of 5 mm in diameter

was inserted with moderate distention of the aorta so that the elastic tissue would not collapse. As shown in Figure 1 of the original article, stent and aortic dimensions matched well with the cervical tracheal diameter after graft interposition. Moreover, as underlined by our article, stent migration was one of the main complications, proving that the stenting has not been forcefully made. Perhaps age and weight of the rabbits in Wurtz and coworkers' experimentations were not properly chosen? We are also surprised by the polyethylene tube they reported using in their unpublished studies. In our sheep and human work, we paid great attention to base our studies on a tracheal prosthesis that had already been evaluated in clinical applications, and we decided to use a flexible pediatric tracheal silicone stent (Tracheobronxane Dumon; Novatech, La Ciotat, France).

Finally, did Wurtz and coworkers observe such necrosis both with and without stenting in their model? The real difference that we want to underline is the allotransplantation site of the aorta. Also, a muscle flap could be a better option than a fascial flap to promote revascularization. This has been clearly demonstrated in our experimental and clinical work on airway transplantation with aortic allografts.^{7,8}

We completely agree with Wurtz and coworkers that "the presence of bone marrow mesenchymal stem cells in the grafted area could result in their capacity for nonspecific migration and homing toward different kinds of damaged or injured tissues." As they have noted, we constructed our experimentations on the basis of mesenchymal stem cell circulating theory, hypothesizing that injured rabbits would use circulating mesenchymal stem cells to avoid bone marrow mobilization.⁹ It is well known that unspecific mesenchymal stem cells migrate to inflammatory sites attracted by the liberation of chemokines on the place of injury. The real challenge is to find

the other triggers orienting these cells to secondly differentiate to obtain tracheal regeneration.

We disagree with Wurtz and coworkers, however, who would compare these uncompleted results on the rabbit model with the first human applications, in which cartilage regeneration seems to be delayed. The structure of the human aorta is histologically closer to the aorta of the minipig than to the aorta of the rabbit. There is still hope to get similar results to those observed in these experimentations with cartilage regeneration. We are still working on multiple hypotheses to explain the delayed regeneration of human cartilage, such as patient age (older meaning no circulating growth factor), sex influence (more often men than women), tumoral pathology, previous impairing treatments (chemotherapy), and so on.

To conclude, the myth turned into reality with the first demonstration of tracheal regeneration in animal studies at the beginning of our experience.²⁻⁴ Today, the main issue is to obtain the same regenerative processes in human beings. A prospective study (TRACHEOBRONC-ART trial) is in progress at our center to confirm not only the feasibility of airway transplantation with cryopreserved aortic allograft but also the possibility of airway regeneration in human beings.

Agathe Seguin, MD, PhD

Dana M. Radu, MD

Emmanuel Martinod, MD, PhD

Assistance Publique-Hôpitaux de

Paris

Hôpitaux Universitaires Paris-Seine-

Saint-Denis

Avicenne Hospital

Department of Thoracic and

Vascular Surgery

Paris 13 University, Sorbonne

Paris Cité

Faculty of Medicine SMBH

Bobigny, France

Paris Descartes University

Alain Carpentier Foundation

EA Laboratory for Biosurgical
Research
Assistance Publique–Hôpitaux de
Paris
George Pompidou European Hospital
Paris, France

References

1. Seguin A, Baccari S, Holder-Espinasse M, Bruneval P, Carpentier A, Taylor DA, et al. Tracheal regeneration: evidence of bone marrow mesenchymal stem cell involvement. *J Thorac Cardiovasc Surg.* 2013;145:1297-304.
2. Martinod E, Zegdi R, Zakine G, Aupecle B, Fornes P, D'audiffret A, et al. A novel approach to tracheal replacement: the use of an aortic graft. *J Thorac Cardiovasc Surg.* 2001;122:197-8.
3. Martinod E, Seguin A, Pfeuty K, Fornes P, Kambouchner M, Azorin JF, et al. Long-term evaluation of the replacement of the trachea with an autologous aortic graft. *Ann Thorac Surg.* 2003;75:1572-8; discussion 1578.
4. Martinod E, Seguin A, Holder-Espinasse M, Kambouchner M, Duterque-Coquillaud M, Azorin JF, et al. Tracheal regeneration following tracheal replacement with an allogenic aorta. *Ann Thorac Surg.* 2005;79:942-8; discussion 949.
5. Seguin A, Radu D, Holder-Espinasse M, Fialaire-Legendre A, Duterque-Coquillaud M, Carpentier A, et al. Tracheal replacement with cryopreserved, decellularized, or glutaraldehyde-treated aortic allografts. *Ann Thorac Surg.* 2009;87:861-7.
6. Wurtz A, Porte H, Conti M, Desbordes J, Copin MC, Azorin J, et al. Tracheal replacement with aortic allografts. *N Engl J Med.* 2006;355:1938-40.
7. Martinod E, Radu DM, Chouahnia K, Seguin A, Fialaire-Legendre A, Brillet PY, et al. Human transplantation of a biologic airway substitute in conservative lung cancer surgery. *Ann Thorac Surg.* 2011;91:837-42.
8. Martinod E, Seguin A, Radu D, Marquette CH, Carpentier A. [Advances in tracheal surgery: are we close to finding the ideal tracheal substitute?] *Rev Mal Respir.* 2010;27:554-64. French.
9. da Silva Meirelles L, Chagastelles PC, Nardi NB. Mesenchymal stem cells reside in virtually all post-natal organs and tissues. *J Cell Sci.* 2006 Jun 1;119(Pt 11):2204-13.

<http://dx.doi.org/10.1016/j.jtcvs.2013.01.011>

Notice of Correction

Re: Schaffer JM, Singh SK, Reitz BA, Oyer PE, Robbins RC, Mallidi HR. Heart transplant graft survival is improved after a reduction in panel reactive antibody activity. *J Thorac Cardiovasc Surg.* 2013;145:555-65.

In Figure 4 of the above-mentioned article, the 2 Kaplan-Meier curves were mislabeled: The curve for the patients who had a substantial panel reactive antibody reduction was labeled as the curve for patients who had a trivial panel reactive antibody reduction and vice versa. The corrected version of the figure is printed below.

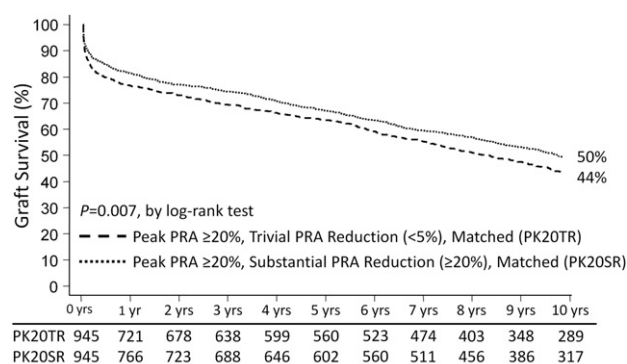

FIGURE 4. Kaplan-Meier estimate of graft survival after heart transplant in a propensity-matched cohort of patients with a peak PRA activity of 20% or more, stratified by whether a trivial or substantial reduction in PRA activity was achieved. PRA, Panel reactive antibody.