

LV in the subacute phase (1–6 months after the onset of myocarditis), and inflammatory cells (LCA cells) identified with immunoperoxidase staining using anti-leukocyte common antigen serum were counted in high power field of all samples. The LV end diastolic dimension (LVDd) and ejection fraction (EF) were measured by the echocardiography at the biopsy (B) and one year later (F). There was a significant correlation between the mean number of LCA positive cells and the % change of LVDd ( $r = 0.551$ ,  $p < 0.05$ ). 16 pts were classified by the average number of LCA cells into Group-I ( $n = 7$ ) with 1.0 or more (H/PF) LCA cells and Group-II ( $n = 9$ ) with LCA cells less than 1.0/H/PF. The results were as shown below.

	LCA cells (H/PF)	B-LVDd (mm)/EF	F-LVDd (mm)/EF
Group-I	$2.6 \pm 0.8$	$57.5 \pm 5.1/0.53 \pm 0.09$	$57.6 \pm 5.6/0.51 \pm 0.12$
Group-II	$0.6 \pm 0.2$	$55.1 \pm 5.3/0.51 \pm 0.08$	$50.8 \pm 6.4/0.59 \pm 0.08$

\* $p < 0.05$  vs Group-I

There was no significant difference in the period from the onset of myocarditis to the biopsy (Group-I vs Group-II;  $3.0 \pm 1.9$  vs  $1.9 \pm 1.6$  months). LVDd decreased in Group-II 1 year after biopsy more than in Group-I. Thus, these results indicate that the improvement of cardiac function in acute myocarditis might be predicted by the degree of residual LCA infiltration in subacute phase (over one month after the onset).

### 1033-71 Circulating Cardiac Autoantibodies as Autoimmune Markers in Clinical and Biopsy-Proven Myocarditis

Alida L.P. Catorio, Alan J. Haven, Jonathan H. Goldman, Luciano Dalla Libera, Kamran M. Baig, William J. McKenna. *Depts of Cardiology, Exp Biomed Sci, University of Padua, Padua, Italy; Dept of Cardiological Sciences, St George's Hospital, London, United Kingdom*

Myocarditis and dilated cardiomyopathy (DCM) may be phases of an ongoing autoimmune disease of the myocardium. Cardiac autoantibodies (Abs) are found in 30–40% of DCM patients. Their detection in myocarditis would provide evidence for autoimmunity. Cardiac antibody status was assessed in 53 patients from the Myocarditis Treatment Trial (35 male, aged  $42 \pm 15$  years). The antibody specificities included organ-specific and skeletal muscle cross-reactive Abs by indirect immunofluorescence and anti- $\alpha$  myosin Abs by enzyme-linked immunosorbent assay (ELISA). All patients had clinical myocarditis and unexplained heart failure, but only 24 were classified as histological myocarditis (Dallas criteria) on endomyocardial biopsy and randomised in the Trial. By immunofluorescence cardiac Abs were more common in myocarditis patients than in normals (13/53, 24% vs 18/200, 9%,  $p = 0.004$ ); by ELISA abnormally raised anti- $\alpha$  myosin Abs were also more frequent than in normals (9/53, 17% vs 1/52, 2%,  $p = 0.009$ ); 18 patients (34%) had a positive result with one or both tests. Similar proportions of patients with and without histological myocarditis contained Abs by immunofluorescence (8/24 vs 5/29 respectively,  $p = NS$ ) and by ELISA (4/24 vs 5/29 respectively,  $p = NS$ ). Cardiac Abs are found in 34% of patients with clinical myocarditis; this provides evidence for autoimmune involvement. The lack of correlation of antibody status with the histological diagnosis of myocarditis suggests that there may be inaccuracy when diagnosis is made on histology alone. Autoimmune markers may provide adjunct diagnostic tools and identify myocarditis patients in whom immunosuppression is of potential benefit.

### 1033-72 Preliminary Report of the Multicenter Giant Cell Myocarditis Study Group

Leslie T. Cooper, Gerald J. Berry, Ralph Shabetai. *San Diego Veterans Affairs Medical Center, and University of California San Diego, San Diego, CA*

Idiopathic Giant Cell Myocarditis is a rare and frequently fatal disease of unknown cause which has only been reported in isolated cases and two small series. Accordingly, research on this disease is hampered by a lack of data. In January 1995, we established a multicenter study group to better address the many unresolved questions about the natural history and treatment of idiopathic giant cell myocarditis. Direct mailing to cardiovascular centers worldwide and journal announcements produced 42 cases ranging in age from 39 days to 70 years. Most present with congestive heart failure or ventricular dysrhythmias. Without immunosuppression the clinical course is one of rapid deterioration to death or heart transplant. Several patients survived longterm (range 3–9 yrs) after immunosuppressive treatment. Thirteen patients in our registry underwent heart transplant. Eleven are alive up to 12 years post-transplant, 2 with histologic disease recurrence. This is by far the largest cohort of this rare disease ever reported and represents the collective experience of many medical centers worldwide. We hope to present a final report at future scientific sessions.

### 1033-73 Arrhythmogenic Right Ventricular Dysplasia-Cardiomyopathy: A Form of Healing Myocarditis?

Allen Burke, Andrew Farb, Renu Virmani. *Armed Forces Institute of Pathology, Washington, D.C.*

To determine the role of inflammation and fibrosis in right ventricular dysplasia (RVD), we histologically evaluated 15 hearts from patients with RVD dying suddenly, and 11 age-matched control hearts. RVD was defined as right ventricular dilatation with focal fibrosis or thinning  $< 0.5$  mm. Eight histologic sections were taken from each ventricle, apex to base, stained for collagen, and the degree of fat infiltration, fibrosis, and number of inflammatory foci quantitated. The mean age of RVD was  $31 \pm 10$  years. 4 cases (27%) were familial, 6 patients had a history of arrhythmias (40%), and 8 deaths occurred during exercise (53%). Foci of inflammation were present in 14/15 cases (93%) (mean number  $15 \pm 5.2$ ), and microscopic foci of left ventricular fibrosis and/or inflammation were found in 12 cases (80%). Inflammation correlated negatively with age of the patient ( $p = 0.02$ ,  $r^2 = 0.4$ ), and fibrosis showed a positive correlation with age ( $p = 0.008$ ,  $r^2 = 0.5$ ). Left ventricular fibrosis was greatest in the base of the free wall ( $12 \pm 3\%$ ) and least in the ventricular septum ( $6.6 \pm 0.9\%$ ,  $p = 0.03$ ). Fibrosis was diffuse in the right ventricle (mean  $20 \pm 5\%$ ) without predilection for site. No differences in the degree of fibrosis or inflammation were noted with respect to family history, exercise at death, or history of arrhythmias. Compared to controls, RVD was hearts had greater fibrosis ( $p = 0.001$ ) and inflammation ( $p = 0.0001$ ), but there was no significant difference in degree of fat infiltration of the right ventricle ( $34 \pm 4.8\%$  RVD vs.  $23 \pm 5.6\%$  control,  $p = 0.1$ ). RVD is an inflammatory disease that progresses to fibrosis and often involves both ventricles; fat infiltration is a secondary phenomenon.

### 1033-74 Arrhythmogenic Right Ventricular Cardiomyopathy: Dysplasia, Dystrophy or Myocarditis?

Cristina Basso, Domenico Corrado, Marialuisa Valente, Annalisa Angelini, Andrea Nava, Gaetano Thiene. *University of Padua, Italy*

Aim of the investigation was to elucidate the nature of the pathobiological events underlying arrhythmogenic right ventricular cardiomyopathy (ARVC). 30 hearts with ARVC were studied (20 M, 10 F, aged 15–65 years, mean 28). Source of specimens was autopsy in 27 and cardiac transplantation in 3. Mode of death of autopsy cases was sudden in 24 and congestive heart failure in 3 (due to cerebral thromboembolism in 1). Previous symptoms in terms of syncope, palpitations or heart failure, were complained by 17 patients (57%). Basal ECG, available in 19, showed inverted T-waves in the right precordial leads in 15 (79%) and ventricular arrhythmias in 15 (79%). RV aneurysms were present in 15 hearts (50%), mostly located in the inferior wall. Involvement of the left ventricle was observed in 14 cases (47%) and in 6 of them was extended to the ventricular septum. Scattered foci of T-cell lymphocytes with myocyte necrosis were present in 20 cases (67%). On the basis of the histopathologic substrate, we observed a fatty (40%) and a fibrous-fatty (60%) patterns. The fibrous-fatty pattern showed a higher incidence of ventricular arrhythmias ( $p = 0.05$ ), a thinner RV wall ( $p < 0.0001$ ), and a higher occurrence of focal myocarditis, left ventricular involvement and RV aneurysms ( $p < 0.001$ ). In conclusion, myocardial atrophy observed in the fibrous-fatty variety of ARVC, appears to be the consequence of an acquired injury (necrosis) and repair (fibrous-fatty replacement) progressive process, mediated by patchy myocarditis; whether inflammation is a primary event or reactive to spontaneous necrosis remains obscure. A programmed cell death or apoptosis in the setting of postnatal involution of the RV might be considered.

### 1033-75 Chagas' Heart Patients Without Cardiac Enlargement Have Impaired Epicardial Coronary Vasodilation but No Vasotonic Angina

Marcus V. Simões, Elias M. Ayres-Neto, J. L. Attab-Santos, B. C. Maciel, J. A. Marin-Neto. *University of São Paulo, Ribeirão Preto, Brazil*

Myocardial perfusion defects are detected in many Chagas' heart patients (CHP) and coronary spasm has been postulated to cause these disturbances. In pts with vasotonic angina (VA), hyperventilation (H) provokes vasoconstriction responsive to nitrates. Aim of this study was to measure vasomotor epicardial coronary responses to H and isosorbide dinitrate (ISDN), in 24 CHP (age  $56 \pm 9$ , 14 M), 15 with (D-CHP) and 9 without cardiac dilation (ND-CHP), and 9 VA pts with angiographically normal coronary arteries (age  $45 \pm 9$ , 3 M). Quantitative angiography was performed at baseline (B), after H, and after administration of 5 mg of ISDN, in proximal (LADP) and distal (LADD) segments of the left anterior descending coronary artery and proximal segments of left circumflex artery (CXP). No patients had clinical or EKG ischemic changes during H, and never was local or diffuse spasm detected.

All groups had nonsignificant comparable hemodynamic changes during H and ISDN and H lowered the  $P_aCO_2$  to  $< 25$  mmHg in all pts. There was no difference in baseline diameters among the 3 groups. Percent luminal diameter constriction during H and subsequent dilatation after ISDN for the 3 coronary segments were (mean  $\pm$  SD):

	D-CHP	ND-CHP	VA
Constriction	14 $\pm$ 13*	16 $\pm$ 18*	24 $\pm$ 11
Dilatation	35 $\pm$ 23	18 $\pm$ 15*	30 $\pm$ 21

\* $p < 0.05$  from VA; \* $p < 0.01$  from D-CHP and VA

We conclude: 1) CHP do not develop coronary artery spasm induced by H, and show no vasoconstrictor responses similar to pts with VA. 2) Non-endothelial dependent coronary vasodilation at the epicardial level is attenuated in CHP with no cardiac dilation, but not in those with cardiomegaly. 3) Impaired coronary vasomotion may be an important early pathogenetic mechanism in Chagas' heart disease.

### 1033-76 Congenital Spongiform Cardiomyopathy—A 21 Year Experience

Sabine Kleinert, Brian Edis, Robert G. Weintraub, James L. Wilkinson, Luigi d'Orsogna, Chung-Wo Chow, Samuel Menahem, Tiow H. Goh, Lance Fong. *Royal Children's Hospital, Melbourne, Australia*

The presence of "spongy" (fetal) myocardium in post-natal life has rarely been described in patients with congenital heart disease. We describe catheterisation findings and the clinical course of 7 patients with primary spongiform cardiomyopathy and otherwise normal cardiac anatomy.

All seven patients presented with congestive heart failure (CHF) at an early age (range: 7 days–2.5 years) and were found to have a characteristic appearance of the left ventricle on angiography without other structural cardiac abnormalities. In each case the left ventricle was of small volume, with a smooth walled ventricular septum and a "spongiform" apical portion consisting of multiple fine trabeculae and involving a variable portion of the free wall. LV systolic function was initially normal in 4, mildly impaired in 2 and severely impaired in the remaining child (echo FS: 5%). At cardiac catheterisation all children had markedly increased LV end-diastolic pressures (range 17–37 mmHg) with normal RV end-diastolic pressures. Endomyocardial biopsies in 4 children demonstrated mild irregularity of the myocardial nuclei without myofibre disarray or evidence of storage disease. All 7 patients initially improved with medical therapy and were followed for 1.2–21 years. During this time, two children died suddenly 7 and 8 months after presentation, and one child underwent heart-lung transplantation at 14.5 years. Pathological examination of each heart confirmed the angiographic and biopsy findings. Two of the 4 remaining patients continue to require medical therapy.

Congenital spongiform cardiomyopathy is a distinct clinical entity whose etiology is unknown. Congestive heart failure is frequent in early life and the accompanying hemodynamic disturbance may resemble that of either restrictive or dilated cardiomyopathy. Spontaneous clinical improvement despite an unchanged LV appearance may be due to postnatal remodelling of uninvolved myocardium.

### 1034 Issues in Aortic Valve Disease

Wednesday, March 27, 1996, 3:00 p.m.–5:00 p.m.  
Orange County Convention Center, Hall E  
Presentation Hour: 4:00 p.m.–5:00 p.m.

### 1034-109 Surgical Validation of the Accuracy of Multiplane Transesophageal Echocardiographic Planimetry in the Quantification of Anatomic Aortic Valve Orifice Area in Patients With Aortic Stenosis

Ravi Kasiwal, Rajesh Rohatgi, Praveer Aggrawal, Naresh Trehan, Natesa Pandian. *Escorts Heart Inst & Res Ctr, New Delhi, India; Tufts-New England Med Center, Boston, MA*

Previous studies have shown that aortic valve area (AVA) measured by planimetry in the multiplane transesophageal echocardiographic (TEE) images of the valve in patients (pts) with aortic stenosis (AS) correlates well to that determined by Gorlin formula (GF) from invasive data and by Doppler continuity equation. However how accurate TEE planimetry is in quantifying actual anatomic (surgical) AVA has not been validated. To assess this, we measured AVA in 35 consecutive AS pts by TEE planimetry within a week prior to surgery. At surgery, the aortic valve was removed *in toto*, and AVA directly measured by a blinded observer either using DeBakey's dilators (7 pts with nearly circular orifice) or measuring from the orifice borders of the

surgical specimen on a graph sheet (28 pts with irregular shaped orifices). TEE AVA was compared to that measured at surgery (Surg AVA). Surg AVA was also compared to invasive GF data. **Results:** Mean Surg AVA (sqcm) was  $0.733 \pm 0.12$  and TEE AVA  $0.716 \pm 0.14$  ( $p = NS$ ). TEE AVA ( $y$ ) correlated well with Surg AVA ( $x$ ):  $y = 1.007x + -0.022$ ,  $r = 0.91$ ,  $p < 0.0001$ . Bland-Altman analysis showed a mean difference of only  $0.02 \pm 0.06$  sqcm. The correlation between Surg AVA ( $x$ ) and GF area data was  $y = 0.76x + 0.16$ ,  $r = 0.72$ ,  $p < 0.0001$  with a wider spread on Bland-Altman analysis. **Conclusion:** This study demonstrates that TEE planimetry provides highly accurate quantification of aortic valve area in pts with aortic stenosis, and is superior to invasive Gorlin formula method.

### 1034-110 The Jet Centerline Velocity Decay Method for Noninvasive Calculation of Aortic Regurgitant Volume

Russell S. Heinrich, Michael Jones, Izumi Yamada, Jennifer McGhee, Takahiro Shiota, Ajit P. Yoganathan. *LAMS-NHLBI Bethesda, MD, Georgia Tech, Atlanta, GA*

The jet centerline velocity decay method has shown potential for noninvasive quantitation of valvular regurgitant flow rate. This technique was critically evaluated in an animal model of aortic regurgitation with the goal of determining its clinical applicability. In 8 open-chest sheep, with varying hemodynamic conditions (38), calculations of the jet centerline velocity decay method were compared to electromagnetic flow probe measurements of regurgitant flow rate. Jet centerline velocity measurements were performed with color-guided Doppler ultrasound using a Vingmed 775 scanner. When the regurgitant jet struck the anterior leaflet of the mitral valve (group I), the flow rate calculation closely correlated to the measured flow rate ( $Q_{calc} = -0.03 + 0.8Q_{meas}$ ,  $r = 0.90$ ). When the jet struck the ventricular septum (group II) the correlation was similar ( $Q_{calc} = 0.77 + 0.74Q_{meas}$ ,  $r = 0.86$ ) but the mean error was greater ( $0.8 \pm 0.7$  liters/minute for group I and  $1.5 \pm 1.6$  for group II).



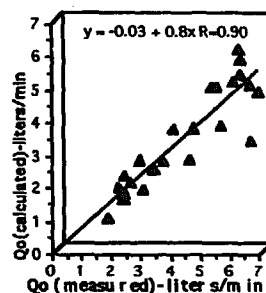

This study successfully demonstrates the accuracy of the jet centerline velocity technique for quantitation of aortic regurgitation in an animal model. Using current echocardiographic instruments a clinical methodology can be implemented with continuous and pulsed wave Doppler ultrasound guided by color Doppler images of aortic regurgitant jets.

### 1034-111 Limitations of Using Doppler Power Weighted Mean Velocities for Measuring Aortic Regurgitant Flow Volume In Vitro

L. LuAnn Minich, George M. Pantalos, Lloyd Y. Tani, A. Rebecca Snider. *Primary Children's Medical Center and the University of Utah, Salt Lake City, UT*

Doppler power weighted mean velocities (PWMV) have been used to measure flow volume (vol) both in vitro and in vivo. To assess the value of PWMV for quantifying regurgitant vol, reverse flow vol was measured in a pulsatile flow-tank system equipped with a size 27 Medtronic Hall™ valve in the aortic position. Regurgitant orifices of 2.7, 3.9, and 5.6 mm were used. Vol was measured  $\times 2$  for each orifice at heart rates of 60, 70, and 80 pulses/min and mean arterial pressures of 40, 60 and 80 mmHg using upstream insonating angles of  $0^\circ$  and  $45^\circ$  (total runs = 108). Ultrasonic transit-time flow probe measurements of regurgitant vol were made simultaneously with PWMV measurements from pulsed Doppler echo (sample size limited to the size of the regurgitant orifice) using a 3.0 MHz transducer. Probe vol and Doppler vol correlated well for each flow profile defined by a given pulse rate and mean arterial pressure across the range of orifice sizes ( $r = 0.93-0.99$ ,  $p < 0.01$ ) for both  $0^\circ$  and corrected  $45^\circ$  angles. When all orifice sizes and hemodynamic conditions were combined, although the correlation remained significant ( $p < 0.01$ ), the  $r$  value decreased to 0.81. Each set of hemodynamic conditions and each insonating angle generated a different correlation equation (slopes 0.47 to 1.72;  $y$ -intercepts  $-0.26$  to  $-1.53$  liters/min).

Thus, although PWMV regurgitant vol correlates well with flow probe regur-