FOCAL STENOSIS IN RIGHT UPPER LOBE BRONCHUS IN A RECURRENTLY WHEEZING CHILD SEQUENTIALLY STUDIED BY MULTIDETECTOR-ROW SPIRAL COMPUTED TOMOGRAPHY AND SCINTIGRAPHY

I-Chen Chen,¹ Jiunn-Ren Wu,^{2,3} Chia-Ying Lu,⁴ Chien-Ming Tseng,¹ Jong-Hau Hsu,¹ and Zen-Kong Dai^{1,5}
¹Division of Pediatric Cardiology and Pulmonology, Department of Pediatrics, and ⁴Department of Medical Imaging, Kaohsiung Medical University Hospital; Department of Pediatrics, ²Kaohsiung Municipal Hsiao-Kang Hospital, Kaohsiung Medical University; ³Department of Pediatrics, Faculty of Medicine; and ⁵Department of Pediatrics Graduate Institute of Medicine, College of Medicine, Kaohsiung Medical University, Kaohsiung, Taiwan.

Lower respiratory tract infections associated with wheezing are not uncommon in infants and young children. Among the wheezing-associated disorders, allergic etiologies are more commonly encountered than anatomic anomalies. We present a 3-year-old girl with a sudden attack of asthmatic symptoms including dyspnea, cyanosis and diffuse wheezing. Based on a history of choking, and atelectasis in the right upper lobe detected by chest films, flexible tracheobron-choscopy was arranged and incidentally detected a stenotic orifice in the right upper lobe bronchus. Multidetector-row spiral computed tomography and pulmonary scintigraphy subsequently also disclosed the focal stenosis. She suffered from recurrent wheezing, pneumonia and lung atelectasis during 1 year of follow-up. We emphasize the diagnosis, clinical course and management of focal stenosis in the right upper lobe bronchus.

Key Words: flexible tracheobronchoscopy, multidetector-row spiral computed tomography, ventilation and perfusion scintigraphy (*Kaohsiung J Med Sci* 2009;25:680–4)

The incidence of tracheobronchial anomalies in the pediatric population ranges from 1% to 12%, and congenital bronchial stenosis is very uncommon [1–3]. The clinical presentation of tracheobronchial anomalies varies, and diagnosis is therefore difficult without the aid of imaging tools such as tracheobronchoscopy or computed tomography [1,4]. This



Received: Feb 10, 2009 Accepted: Mar 27, 2009 Address correspondence and reprint requests to: Dr Zen-Kong Dai, Department of Pediatrics, Kaohsiung Medical University Hospital, 100 Shih-Chuan 1st Road, Kaohsiung 807, Taiwan. E-mail: zenkong@kmu.edu.tw report describes a 3-year-old girl who presented at our emergency department with shortness of breath, wheezing and cyanosis. Focal stenosis in the orifice of the right upper lobe bronchus was detected incidentally by flexible tracheobronchoscopy (FTB) and confirmed by multidetector-row spiral computed tomography (MDCT).

CASE PRESENTATION

A 3-year-old girl with a history of intermittent wheezing visited our emergency department because of acute dyspnea. Her body temperature was 37.6°C, respiratory rate was 64 breaths per minute, oxygen saturation was 89%, heart rate was 192 beats per minute, and blood pressure was 94/70 mmHg. Her family reported that she had developed severe coughing after consuming some nuts the day before admission. Slight subcostal retraction of the chest wall was noted on physical examination. Breath sounds included bilateral wheezing. A chest X-ray revealed upward deviation of the minor fissure and a wedge-shaped opacity in the right upper lobe, suggesting atelectasis in the right upper lobe. A small area of opacity in the right lower lung was also found, and bronchopneumonia was suspected (Figure 1). The patient was admitted to our pediatric intensive care unit with suspected foreign body aspiration, based on the reported choking history.

Laboratory data revealed elevated C-reactive protein (29.1 mg/L) and leukocytosis (white blood cells, 17,900/ μ L; Seg/Lym, 83%/12%). FTB was performed immediately. Severe stenosis of the orifice of the right upper lobe bronchus was detected, which did not allow the 2.0-mm bronchoscope to pass. There was no foreign body or structural anomaly noted in the bronchi. Due to suspected bacterial pneumonia and asthma attack, the patient was given empiric antibiotic therapy with ampicillin/sulbactam (150 mg/kg every 6 hours), bronchodilators, and an inhaled steroid. However, the wheezing persisted and was refractory to bronchodilators. MDCT was performed and revealed narrowing of the orifice of the right upper lobe bronchus, relative to the diameter of the remainder of

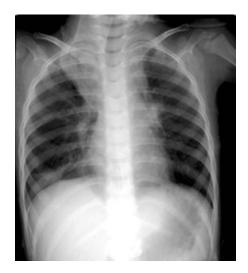

Figure 1. Chest X-ray shows right upper lobe atelectasis and mild opacity in the right lower lung, suggesting a possible infectious process.

the right upper lobe bronchus, without external compression (Figure 2).

The patient also underwent ventilation and perfusion scintigraphy (V/Q scans). The perfusion scan showed heterogeneous radiotracer distribution with defects in the bilateral pulmonary fields (Figure 3A). The ventilation scan showed prolonged radioaerosol alveolar epithelial permeability in the right upper lung field (114 minutes), indicating relative obstruction compared with the left upper lung (85 minutes) (Figure 3B). She was discharged 2 weeks later in a relatively stable condition. However, her symptoms recurred 7 months later, in the absence of any choking event. A second chest MDCT scan was performed, which showed the same focal narrowing of the right upper lobe bronchus. The patient suffered from four episodes of recurrent wheezing, pneumonia and lung atelectasis during the following year. Surgical resection of the right upper lobe was therefore suggested, but declined by the patient's parents.

DISCUSSION

Wheezing is one of the main clinical manifestations of small airway narrowing in infants and young children. The causes of airway narrowing are diverse, and include congenital causes, trauma, infection, inhalational burns, and amyloid deposition [5,6]. The presentation of airway abnormalities may mimic other respiratory diseases such as asthma, bronchiolitis, and aspiration pneumonia. FTB is performed if there is a suspicion of foreign body aspiration or persistent wheezing despite treatment [7]. Compared with MDCT, which also plays an important role in the evaluation of tracheobronchial abnormalities in children, FTB can be used to perform therapeutic maneuvers and provide tissue biopsies, show bronchial mucosal morphology, and involves no radiation exposure [8]. However, unlike MDCT, it cannot provide three-dimensional information on adjacent soft tissue structures and the poststenotic airway [9–11].

Lung scintigraphy is another noninvasive tool that can be used for functional assessment of the lung in children [12]. In a study in dogs, artificial occlusion of a sublobar bronchus increased the ventilation to the obstructive lung, induced a shift of blood to the rest of the lung, and increased the ratio between mean ventilation and mean perfusion [13]. The increased

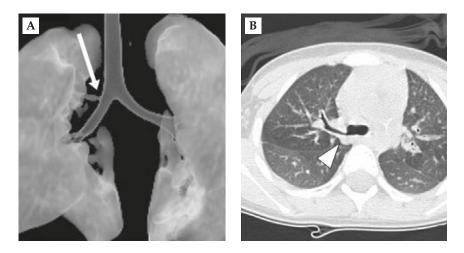

Figure 2. (*A*) Multidetector-row spiral computed tomography demonstrating that the orifice of the right upper lobe bronchus is narrowed relative to the diameter of the rest of the right upper lobe bronchus (white arrow). (B) The axial view reveals similar findings (arrowhead).

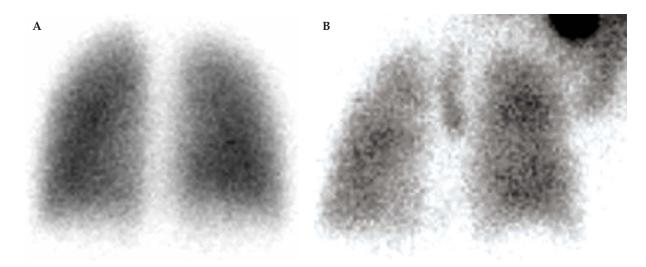

Figure 3. Ventilation and perfusion scintigraphy (V/Q scan) reveals a mismatch in the right upper lobe. The perfusion image (A) appears normal, whereas the ventilation image (B) shows stasis in the right upper lobe.

ventilation to the obstructive lung may have been due to increased communications with collateral ventilation [13]. As in our patient, the stasis of ventilation in the focal stenotic area could possibly be explained by regional mismatching between ventilation and perfusion. In other words, hypoxia vasoconstriction phenomenon can explain the diversion of blood flow to oxygen-rich areas. However, the normal perfusion results in our patient may have been due to the partial, but not total, occlusion of the bronchus. Hauck et al demonstrated a positive correlation among V/Q scans, lung function parameters and gas exchange [14], which prompted us to follow-up the regional lung function in this patient with a V/Q scan. Subsequent V/Q scans during the asymptomatic period, after anti-inflammatory medication with montelukast and inhaled budesonide, showed improvements in ventilation and V/Q mismatch in the right upper lobes.

The clinical presentation of tracheobronchial anomalies varies from asymptomatic to severe respiratory distress [1,15]. In this patient, recurrent lower respiratory tract infection, lung atelectasis and wheezing were observed at follow-up. Her symptoms could have been caused by stenosis of the right upper lobe bronchus. Frequent wheezing episodes since later infancy suggested that her condition was congenital in nature. To the best of our knowledge, congenital focal stenosis of the orifice in the right upper lobe bronchus is rare, compared with acquired causes, such as trauma, infection, inhalational burns, and amyloid deposition [5,6]. In addition, chest film abnormalities during the recurrent episodes suggestive of pneumonia and atelectasis were also noted in the surrounding lobes, including the right middle and lower lobes. In addition to mucoid impaction in the distal bronchus which can easily cause recurrent infection and lung atelectasis, some authors have hypothesized that the infectious process can migrate proximally to cause inflammation in the trachea and/or adjacent mainstem bronchus [6].

Management of airway stenosis is complex and depends on the degree, length and location of the stenosis. There are several strategies used to deal with tracheal and bronchial stenosis, including medical treatment, endoscopic dilatation, stent placement, and surgical resection [5,6,16]. Surgical intervention was suggested in this patient, but her parents refused. However, asymptomatic intervals could be achieved through the use of the anti-inflammatory agents montelukast and inhaled budesonide. The effects of montelukast and inhaled budesonide on inflammatory airway narrowing have been proven [17,18], but their effects on congenital focal bronchial stenosis need further study.

In conclusion, this case highlights the importance of considering airway abnormalities in patients with periodic wheezing, recurrent pulmonary infections, or atelectasis on chest films. FTB is the first step in diagnosing airway abnormalities or sputum impaction of isolated lobe bronchus, though other diagnostic workups, including MDCT and V/Q scans, should be used as adjuvant tools for evaluating focal bronchial tree abnormalities.

REFERENCES

- 1. Sanchez I, Navarro H, Mendez M, et al. Clinical characteristics of children with tracheobronchial anomalies. *Pediatr Pulmonol* 2003;35:288–91.
- 2. Anton-Pacheco JL, Galletti L, Cabezali D, et al. Management of bilateral congenital bronchial stenosis in an infant. *J Pediatr Surg* 2007;42:E1–3.

- 3. Ghaye B, Szapiro D, Fanchamps JM, et al. Congenital bronchial abnormalities revisited. *Radiographics* 2001; 21:105–19.
- 4. Vevecka E, De Boeck K, Moerman P, et al. Tracheal bronchus associated with congenital cystic adenomatoid malformation. *Pediatr Pulmonol* 1995;20:413–6.
- 5. Beddow E, Rice AJ, Sheppard MN, et al. Idiopathic tracheal and bronchial stenosis in two pediatric patients. *Ann Thorac Surg* 2004;77:1829–32.
- 6. Shipchandler TZ, Geelan-Hansen K, Krakovitz PR. Complete bronchial stricture and airway management challenges. *Am J Otolaryngol* 2008;29:195–7.
- Aslan AT, Kiper N, Dogru D, et al. Diagnostic value of flexible bronchoscopy in children with persistent and recurrent wheezing. *Allergy Asthma Proc* 2005;26:483–6.
- 8. Haliloglu M, Ciftci AO, Oto A, et al. CT virtual bronchoscopy in the evaluation of children with suspected foreign body aspiration. *Eur J Radiol* 2003;48:188–92.
- 9. Lee EY, Siegel MJ. MDCT of tracheobronchial narrowing in pediatric patients. *J Thorac Imaging* 2007;22:3009.
- Hoppe H, Walder B, Sonnenschein M, et al. Multidetector CT virtual bronchoscopy to grade tracheobronchial stenosis. *AJR Am J Roentgenol* 2002;178: 1195–200.
- Heyer CM, Nuesslein TG, Jung D, et al. Tracheobronchial anomalies and stenoses: detection with low-dose multidetector CT with virtual tracheobronchoscopy—comparison with flexible tracheobronchoscopy. *Radiology* 2007;242:542–9.
- 12. Ciofetta G, Piepsz A, Roca I, et al. Guidelines for lung scintigraphy in children. *Eur J Nucl Med Mol Imaging* 2007;34:1518–26.
- 13. Clercx C, van den Brom WE, Stokhof AA, et al. Pulmonary scintigraphy in canine lobar and sublobar airway obstruction. *Lung* 1989;167:213–24.
- 14. Hauck RW, Romer W, Schulz C, et al. Ventilation perfusion scintigraphy and lung function testing to assess metal stent efficacy. *J Nucl Med* 1997;38:1584–9.
- 15. Lodha R, Puranik M, Natchu UC, et al. Recurrent pneumonia in children: clinical profile and underlying causes. *Acta Paediatr* 2002;91:1170–3.
- Takahashi N, Horie T. Medical treatment for bronchial stenosis due to endobronchial tuberculosis. *Kekkaku* 1999;74:885–9. [In Japanese]
- 17. Bel EH, Timmers MC, Zwinderman AH, et al. The effect of inhaled corticosteroids on the maximal degree of airway narrowing to methacholine in asthmatic subjects. *Am Rev Respir Dis* 1991;143:109–13.
- Joos S, Miksch A, Szecsenyi J, et al. Montelukast as add-on therapy to inhaled corticosteroids in the treatment of mild to moderate asthma: a systematic review. *Thorax* 2008;63:453–62.

右上肺葉支氣管局部狹窄在一反覆出現氣喘聲的 孩童一以多排螺旋電腦斷層與肺部換氣 一血流閃爍攝影追蹤

陳怡真¹ 吳俊仁^{2,3} 呂佳穎⁴ 曾建銘¹ 徐仲豪¹ 戴任恭^{1,5} 高雄醫學大學附設醫院¹小兒心肺科⁴影像醫學部 ²高雄市立小港醫院 小兒科

高雄醫學大學醫學院 3醫學系小兒科學 5醫學研究所

下呼吸道感染合併氣喘聲在嬰兒與年幼的孩童身上並不少見。在會出現氣喘聲的疾病 當中,呼吸道構造異常比起其他像是過敏引起的原因相對少數。我們報告了一位三歲 女童,突然出現類似急性氣喘發作的症狀像是呼吸喘,發紺與廣泛的氣喘聲。根據父 母提及有異物吸入的病史與 X 光片上右上肺葉塌陷,我們安排了支氣管鏡檢查,意外 的發現在右上肺葉支氣管入口處有狹窄的情形。於是我們安排了多排螺旋電腦斷層與 肺部換氣-血流閃爍攝影,都顯示右上肺支氣管入口處有局部狹窄的問題。經過一年 的追蹤,病患仍有反覆的氣喘聲,肺炎與肺塌陷。本文著重在討論右上肺葉支氣管局 部狹窄的診斷,臨床過程,與治療追蹤。

關鍵詞:軟式氣管支氣管鏡,多排螺旋電腦斷層,肺部換氣-血流閃爍攝影 (高雄醫誌 2009;25:680-4)

收文日期:98年2月10日 接受刊載:98年3月27日 通訊作者:戴任恭副教授 高雄醫學大學附設醫院小兒心肺科 高雄市三民區十全一路100號