## IMAGES IN CARDIOLOGY

# Intramural Aortic Hematoma

## Definitive Diagnosis Combining Computed Tomography and Magnetic Resonance Imaging

Elena Cavarretta, MD,\*† Ramzi Ramadan, MD,† Peter Dorfmueller, MD, PhD,‡ François Raoux, MD§  
Jean-François Paul, MD||  
*Rome, Italy; and Le Plessis-Robinson, France*



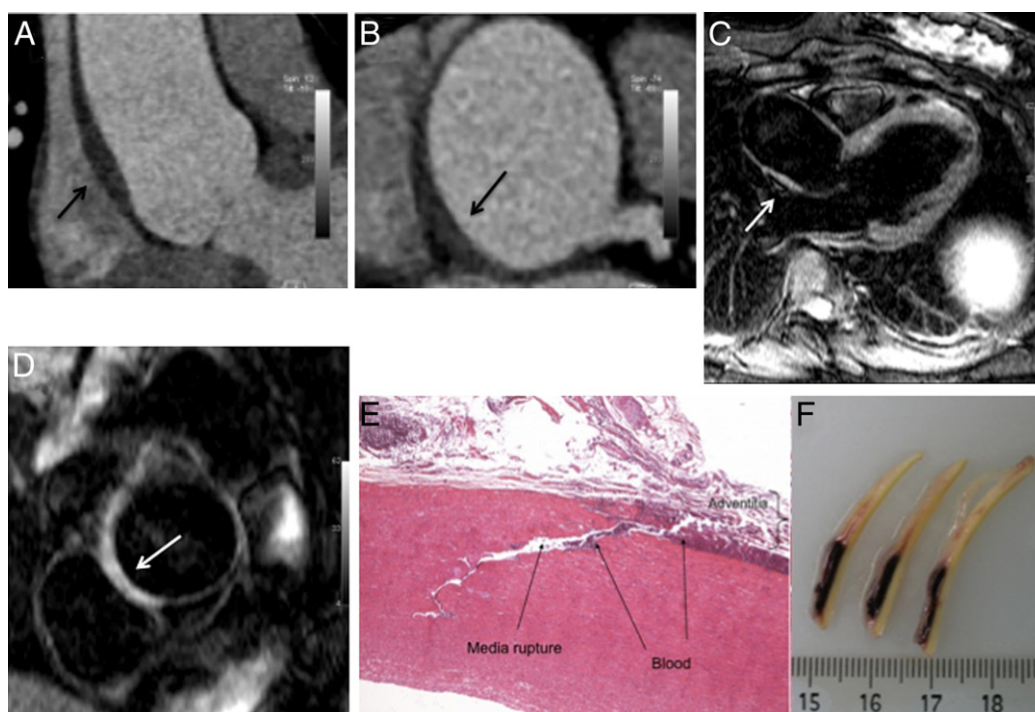

From the \*Department of Experimental Medicine, Sapienza University of Rome, Rome, Italy; †Department of Adult Cardiac Surgery, Centre Chirurgial Marie Lannelongue, Le Plessis-Robinson, France; ‡Department of Pathology, INSERM Unit 999, Centre Chirurgial Marie Lannelongue, Le Plessis-Robinson, France; §Department of Cardiology, Centre Chirurgial Marie Lannelongue, Le Plessis-Robinson, France; and the ||Department of Radiology, Centre Chirurgial Marie Lannelongue, Le Plessis-Robinson, France.  
Manuscript received July 5, 2011; accepted July 12, 2011.

A 45-year-old woman was admitted for severe chest pain associated with sinus tachycardia. Echocardiography showed normal left ventricular function, without wall motion abnormalities, a mild aortic regurgitation, and ascending aorta dilation. Dual-source-system computed tomography showed a moderate aneurysm of the ascending aorta (46 mm) and bicuspid aortic valve. A 6-mm smooth-shaped wall thickening on the noncoronary sinus was detected (A, B), suggesting intramural aortic hematoma, without evidence of an intimal tear. Magnetic resonance imaging was performed, and the thickened aortic wall T2 dark blood hypersignal confirmed the presence of fluid within the aortic wall (C, D). The patient underwent replacement of the ascending aorta and noncoronary sinus, with aortic valve sparing. Histologic examination revealed an intact intimal layer and a slender, cleftlike lesion within the outer part of the tunica media in continuous association in larger adventitial hematoma (E, F).