

CASE REPORTS

Ischemic intestinal involvement in a patient with Buerger disease: Case report and literature review

Masayoshi Kobayashi,^{a,b} Kimihiro Kurose,^b Takashi Kobata,^b Kenji Hida,^b Shigeru Sakamoto,^b and Junichi Matsubara,^b *Kanazawa, Japan*

A 42-year-old Japanese man who had undergone amputation of the left leg below the knee because of Buerger disease required emergency thrombectomy 7 months later. He complained of acute abdominal pain after thrombectomy. At aortography the distal superior mesenteric artery and its branches were not well visualized. Emergency laparotomy was performed because of suspected intestinal ischemia, and the terminal ileum and cecum and part of the ascending colon were resected. In total, the patient underwent laparotomy four times. Histopathologic findings revealed that the arteries and veins of the resected small intestine were occluded with organized thrombi. Inflammatory cell infiltration was recognized mainly in the intima. These findings are compatible with Buerger disease. (*J Vasc Surg* 2003;38:170-4.)

Buerger disease was described and established in the English literature in 1908¹ as a clinicopathologic entity distinct from atherosclerosis. Today Buerger disease is accepted as a definite vascular disease with typical clinical presentation, natural history, and histopathologic features.²⁻⁶ The disease usually affects medium and small arteries and veins of the upper and lower extremities. Visceral artery involvement is rarely reported. We report a case of Buerger disease with intestinal ischemia caused by superior mesenteric artery (SMA) occlusion. In addition, review of the literature to date is presented.

CASE REPORT

A 42-year-old Japanese man was admitted to our department with numbness and pain in the left calf in March 2000. Onset of symptoms had begun 7 days earlier, and he treated left calf pain himself with a commercial painkiller. When seen by his local physician, magnetic resonance angiography was performed, which revealed occlusion of the left popliteal artery. The patient was brought to our university hospital by ambulance.

At admission to the emergency room, the left lower limb pulses were not palpable except for the femoral artery; however, pulses in the upper extremities all were palpable. Soon after admission the patient underwent emergent thrombectomy of the left leg, and continuous intra-arterial infusion of prostaglandin E was administered through the left common femoral artery. However, it became necessary to amputate the left leg below the knee 1 month



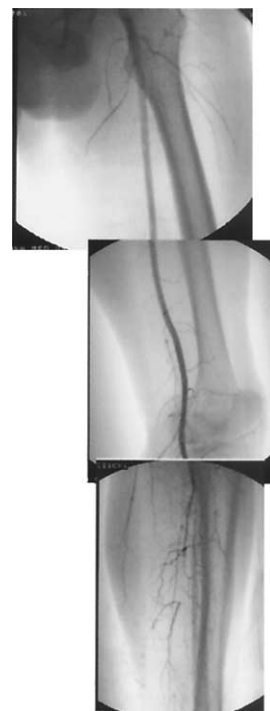

Fig 1. Postoperative angiogram obtained just after removal of continuous intra-arterial infusion catheter. Right superficial femoral artery and popliteal artery are both patent, and distal site of occluded popliteal artery has well-developed collateral vessels.

Table I. Clinical criteria⁴ for diagnosis of Buerger disease*

| |
|--|
| Smoking history |
| Onset of symptoms before age 50 years |
| Infrapopliteal arterial occlusive lesions |
| Either upper limb involvement of phlebitis migrans |
| Absence of atherosclerotic risk factors other than smoking |

*Clinical diagnosis of Buerger disease is made only when all five requirements are met.

From the Division of Vascular Surgery, Department of Surgery, Nagoya Graduate School of Medicine, Nagoya, Japan, and the Department of Thoracic and Cardiovascular Surgery, Kanazawa Medical University, Nagoya, Japan.

Competition of interest: none.

Reprint requests: Masayoshi Kobayashi, MD, Division of Vascular Surgery, Department of Surgery, Nagoya Graduate School of Medicine, 65 Tsurumai, Showa, Nagoya 466-8550, Japan. (e-mail: koba@med.nagoya-u.ac.jp).

Copyright © 2003 by The Society for Vascular Surgery and The American Association for Vascular Surgery.

0741-5214/2003/\$30.00 + 0

doi:10.1016/S0741-5214(02)75469-4



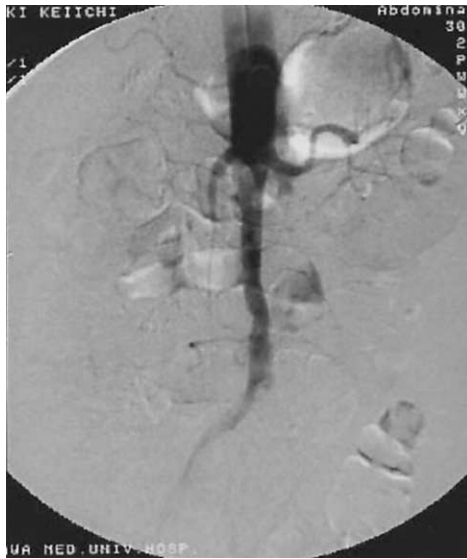

Fig 2. Aortogram obtained 14 hours after thrombectomy to treat a second event shows left iliac artery is occluded again. Superior mesenteric artery has a tapering occlusion, and distal arteries are not visualized.

after the first revascularization (Fig 1). The patient had smoked about 40 cigarettes per day for 20 years, but had no other risk factors for atherosclerotic disease, eg, hypertension, hyperlipidemia, diabetes mellitus, although lower limb phlebitis migrans was present.

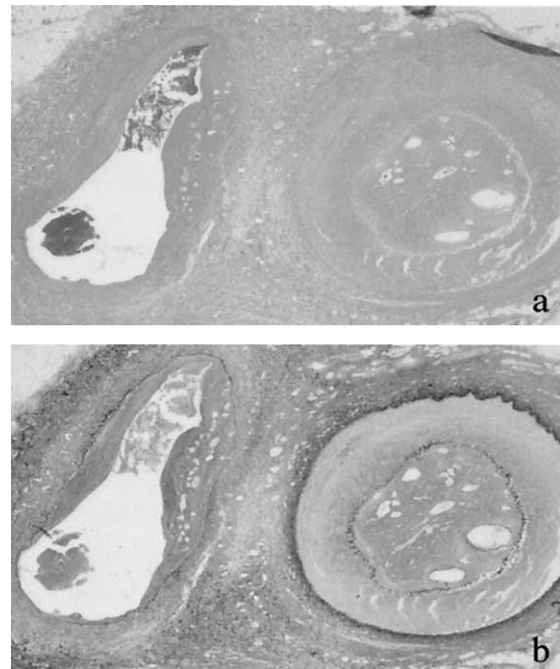

Fig 3. Posterior tibial artery contains organized thrombus, and recanalization is noted. All three layers are almost intact, and inflammatory cell infiltration is detected, mainly in intima and media. Adjacent posterior tibial vein has fresh thrombus and thickening intima. Inflammation is recognized in the intima. **a**, Hematoxylin-eosin, original magnification $\times 200$. **b**, EVG, original magnification $\times 200$.

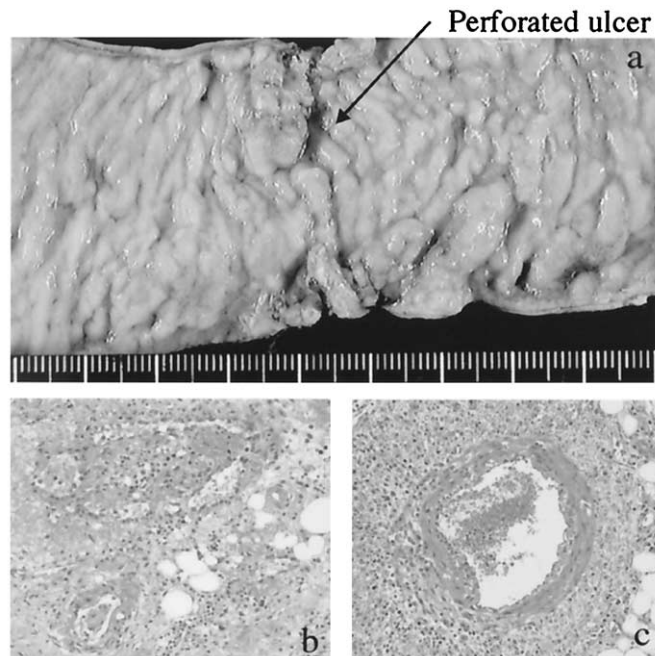

Fig 4. Macroscopic specimen of resected ileum. **a**, Perforated ulcer (arrow) and some nonperforated ulcers are recognized. **b**, **c**, Marginal artery and vein have fresh thrombi and thickening and inflamed intima.

Table II. Reported cases of visceral intestinal Buerger disease

| <i>Case</i> | <i>Author</i> | <i>Sex</i> | <i>Age (y)</i> | <i>Symptom</i> | <i>Affected artery</i> | <i>Treatment</i> |
|-------------|--|------------|--------------------|-----------------------------|--|----------------------------|
| 1 | Wolf and Marshak ⁹ | M | 40 | Bowel obstruction | Jejunioileal | Small bowel resection |
| 2 | Rob ¹⁰ | M | 42 | Abdominal pain, weight loss | Small intestinal | Bowel resection |
| 3 | Herrington and Grossman ¹¹ | M | 33 | Acute abdominal pain | Sigmoid | Sigmoidectomy |
| 4 | Herrington and Grossman ¹¹ | M | 42 | Abdominal pain, weight loss | Jejunal | Bowel resection |
| 5 | Cbezas-Moya and Ddragstedt ¹² | M | 33 | Bowel obstruction | Jejunal | Bowel resection |
| 6 | Wolf et al ¹³ | M | 53 | Abdominal pain | Jejunal | Bowel resection |
| 7 | Horie et al ¹⁴ | M | 43 | Shock | Jejunal | Conservative |
| 8 | Guay et al ¹⁵ | M | 33 | Abdominal pain | Mesocolon | Colectomy |
| 9 | Sachs et al ¹⁶ | M | 45 | Abdominal pain | Mesocolon | Bowel resection |
| 10 | Borlaza et al ¹⁷ | M | 36 | Abdominal pain | Jejunal | Bowel resection |
| 11 | Deitch and Sikkema ¹⁸ | M | 42 | Abdominal pain | Superior mesenteric | Bowel resection |
| 12 | Soo et al ¹⁹ | M | 48 | Abdominal pain | Sigmoid | Bowel resection |
| 13 | Rosen et al ²⁰ | M | 26 | Abdominal pain | Colonic | Bowel resection |
| 14 | Iyer and Mait ²¹ | M | 39 | Abdominal pain | Rectal | Abdominoperineal resection |
| 15 | Broid et al ²² | M | 20 | Abdominal pain | Superior mesenteric | Bowel resection |
| 16 | Ito et al ²³ | M | 42 | Abdominal pain | Ileocecal | Bowel resection |
| 17 | Schellong et al ²⁴ | M | 23 | Abdominal angina | Celiac, superior mesenteric | Bypass |
| 18 | Sauvaget et al ²⁵ | M | 32 | Abdominal pain, weight loss | Sigmoid | Sigmoidectomy |
| 19 | Lie ²⁶ | M | 37 | Abdominal pain | Ileocecal | Bowel resection |
| 20 | Lie ²⁶ | M | 41 | Abdominal pain | Colonic | Bowel resection |
| 21 | Lie ²⁶ | F | 38 | Abdominal pain | Jejunal | Conservative |
| 22 | Lie ²⁶ | F | 35 | Abdominal pain | Sigmoid | Conservative |
| 23 | Iwai ²⁷ | M | 51 | Epigastralgia | Right gastric | Gastrectomy |
| 24 | Iwai ²⁷ | M | 43 | Abdominal angina | Celiac, superior mesenteric, inferior mesenteric | Bypass |
| 25 | Iwai ²⁷ | M | 43 | Abdominal angina | Celiac, superior mesenteric, inferior mesenteric | Bypass |
| 26 | Our case | M | 46 | Abdominal pain | Superior mesenteric, inferior mesenteric | Bowel resection |

Neither collagen disease nor cardiac disease had ever been diagnosed in this patient. This was the first time a diagnosis of Buerger disease was made, according to our criteria (Table I). The patient stopped smoking only during hospitalization, and he was discharged with daily oral anticoagulant medicine, warfarin sodium and ticlopidine.

Seven months later he returned to our department with acute arterial thrombosis in the bilateral lower extremities. Bilateral femoral artery pulses were hardly palpable, and the lower popliteal artery pulses were not palpable at all. Symptoms of ischemia had persisted for more than 24 hours. Laboratory data included serum creatinine phosphokinase concentration 995 U/mL, and emergent thrombectomy was performed to avert bilateral hip joint

amputation. After thrombectomy because of bilateral arterial occlusion, the right popliteal artery and its trifurcation and the left distal popliteal artery were evident on an intraoperative arteriogram. Vascular status in both lower limbs worsened, and 14 hours after thrombectomy, angiography was performed through the right brachial artery with the Seldinger method to confirm whether the lower limb arteries were patent. The distal left iliac arteries and bilateral internal iliac arteries were not visualized, and the peripheral branches of the superior mesenteric artery were not well visualized (Fig 2).

Two days after thrombectomy the patient complained of abdominal pain, with muscle guarding. Emergency laparotomy was judged necessary because of suspicion of ischemic intestinal

Table III. Clinical characteristics of reported cases

| Case | Raynaud phenomenon | Phlebitis migrans | Tobacco use |
|------|--------------------|-------------------|-------------|
| 1 | No | No | No |
| 2 | No | Yes | No |
| 3 | Yes | Yes | Yes |
| 4 | Yes | Yes | Yes |
| 5 | Yes | Yes | Yes |
| 6 | Yes | Yes | Yes |
| 7 | No | No | Yes |
| 8 | No | Yes | Yes |
| 9 | No | No | Yes |
| 10 | Yes | Yes | Yes |
| 11 | No | Yes | Yes |
| 12 | No | No | Yes |
| 13 | No | Yes | Yes |
| 14 | No | No | Yes |
| 15 | Yes | No | Yes |
| 16 | Unknown | Unknown | Yes |
| 17 | No | No | Yes |
| 18 | No | No | Yes |
| 19 | Unknown | Unknown | Unknown |
| 20 | Unknown | Unknown | Unknown |
| 21 | Unknown | Unknown | Unknown |
| 22 | Unknown | Unknown | Unknown |
| 23 | No | No | Yes |
| 24 | Yes | No | Unknown |
| 25 | No | No | Unknown |
| 26 | No | Yes | Yes |

involvement. At laparotomy, the ileum end, cecum, and proximal side of the ascending colon and sigmoid colon were necrotic. The necrotic small and large intestines were resected, and a stoma was created. At 10 and 14 days after the first operation, residual intestinal ischemia progressed, and additional intestinal resection and stoma placement were performed. The postoperative course was complicated by recurrent intestinal ischemic perforation, sepsis, and renal and liver dysfunction. After 42 days the patient died of multiple organ failure.

Autopsy findings revealed that the posterior tibial artery was affected, compatible with Buerger disease. Pathologic examination revealed that the posterior tibial artery had intact elastic lamina, with organized thrombi, and three layers preserved almost intact. Inflammatory cell infiltration was detected in the intima and media. The adjacent posterior tibial vein had scarce fresh mural thrombi, with intimal hyperplasia. Adventitial inflammatory infiltration cells were not recognized in either vein in any of the three layers (Fig 3). Resected specimens of small intestine demonstrated ischemic ulcers, and capillaries of the ischemic intestine exhibited thickening of the intima and fresh thrombus formation, with some inflammatory cells. The marginal arteries and veins had well-preserved architecture (Fig 4).

DISCUSSION

In 1908 Buerger described the first case of thromboangiitis obliterans (Buerger's disease) and reported that this obliterating vasculopathy could involve the visceral arteries.¹ However, this uncommon vasculopathy mainly affected medium and small arteries in the extremities, and visceral and cerebral arteries were rarely affected.¹⁻⁴ Our

patient had rare intestinal ischemia caused by Buerger disease. The patient had typical symptoms of Buerger disease at the first visit. He had no atherosclerotic risk factors except for tobacco abuse, and no serologic data suggested any collagen disease or anticoagulation disorder. An electrocardiogram revealed no atrial fibrillation that could cause distal embolization. An angiogram of the lower limb showed findings typical of Buerger disease, eg, abrupt occlusion and tree root pattern. No typical pattern of Buerger disease was detected on an abdominal aortogram, because selective superior mesenteric arteriography could not be performed because of acute renal failure. However, pathologic examination demonstrated that the arteries of the resected small intestine had organized thrombi, with an essentially intact elastic lamina and inflammatory cell infiltration.

These findings are compatible with pathologic findings reported in the literature.^{2,4,7} Including our patient, only 26 cases of visceral Buerger disease have been reported to date.⁸ We reviewed the clinical characteristics of 26 cases⁹⁻²⁷ (Tables II and III). In these 26 cases, mean (ÅSD) age of patients with visceral Buerger disease was 39.1 Å 8.07 years, and only 2 patients (7.4%) were women.²⁶ Abdominal symptoms were present in all but 2 patients.¹¹⁻¹⁴ Symptoms were chronic in 6 patients^{17,26,27} and acute in the others. Preoperatively or postoperatively, 6 patients with acute symptoms of Buerger disease had shock, and they died in hospital. Twenty of the 26 patients underwent digestive organ resection; however, in 1 patient the ischemic bowel could not be resected.¹⁴ Small intestinal arteries, ie, superior mesenteric, jejunal, ileocecal, and marginal arteries, were resected in 20 patients, and large intestinal arteries in 10 patients.

Intestinal Buerger disease demonstrates the same histopathologic findings as in arterial and venous lesions. Whereas intestinal Buerger disease is rare, ischemia of the upper or lower extremities is the most common clinical manifestation. In our patient, other vasculopathies could be considered in the differential diagnosis. Some collagen diseases, eg, lupus erythematosus, which induces anticardiolipin antibodies, can cause thromboembolic manifestations.²⁸ Polyarteritis nodosa affects small and medium muscular arteries in many organs. In these diseases, the gastrointestinal tract is commonly involved. Bleeding and perforation are not rare manifestations. Mortality ranges between 75% and 100%.²⁹

In our patient, collagen disease was ruled out because no autoimmune antibodies or anticardiolipin antibodies were evident at serologic testing. Furthermore, histopathologically affected arteries demonstrated an essentially intact internal elastic lamina, and all three layers were well preserved, with intimal cell infiltration. These findings are strongly characteristic of Buerger disease. Furthermore, there was no fibrinoid necrosis, no cell infiltration through all three layers, and no complete destruction or fragmentation of the internal elastic lamina.

Perioperative mortality was, surprisingly, only 30%, despite emergency surgery. Although intestinal Buerger

disease is rare, once the digestive tract is affected it becomes a life-threatening disease. During the course of this disease intestinal involvement is possible, and careful observation for abdominal symptoms is mandatory.

REFERENCES

1. Buerger L. Thromboangiitis obliterans: A study of the vascular lesions leading to presenile spontaneous gangrene. *Am J Med Sci* 1908;136:567-80.
2. Lie JT. The rise and fall and resurgence of thromboangiitis obliterans (Buerger's disease). *Acta Pathol Jpn* 1990;39:153-7.
3. Papa MZ, Adar R. A critical look at thromboangiitis obliterans (Buerger's disease). *Perspect Vasc Surg* 1992;5:1-21.
4. Shionoya S. Pathology. In: Shionoya S, ed. *Buerger's disease*. Nagoya, Japan: University of Nagoya Press, 1990:57-79.
5. McKusick VA. Buerger's disease: A distinct clinical and pathologic entity. *JAMA* 1962;181:93-100.
6. Adar R. Buerger's disease: The need for diagnostic criteria. *Surgery* 1974;76:848.
7. Kobayashi M, Ito M, Nakagawa A, Nishikimi N, Nimura Y. Immunohistochemical analysis of arterial wall cellular infiltration in Buerger's disease (endarteritis obliterans). *J Vasc Surg* 1999;29:451-8.
8. Siddiqui MZ, Reis ED, Soundararaja K, Kerstein MD. Buerger's disease affecting mesenteric arteries: A rare cause of intestinal ischemia. *Vasc Surg* 2001;35:235-8.
9. Wolf BS, Marshak RH. Segmental infarction of the small bowel. *Radiology* 1956;66:701-7.
10. Rob C. Surgical disease of the celiac and mesenteric arteries. *Arch Surg* 1966;93:21-32.
11. Herrington JL Jr, Grossman LA. Surgical lesions of the small and large intestine resulting from Buerger's disease. *Ann Surg* 1968;168:1079-87.
12. Cbezas-Moya R, Dragstedt LRm II. An extreme example of Buerger's disease. 1970;101:632-4.
13. Wolf EA, Sunner DS, Strandness DE. Disease of the mesenteric circulation in patients with thromboangiitis obliterans. *Vasc Surg* 1972;6:218-23.
14. Horie Y, Mishima Y, Oohashi S, Ishikawa K. A case report of Buerger's disease with mesenteric arterial occlusion [Jpn]. *J Jpn Surg Soc* 1974;75:641.
15. Guay A, Janower ML, Bain RW, McCready FJ. A case report of Buerger's disease causing ischemic colitis with perforation in a young male. *Am J Med Sci* 1976;271:224-39.
16. Sachs IL, Klima T, Frankel NB. Thromboangiitis obliterans of the transverse colon. *JAMA* 1977;238:336-7.
17. Borlaza G, Rapp R, Weatherbee L, Demetropoulos K. Visceral angiographic manifestation of thromboangiitis obliterans. *South Med J* 1979;72:1609-11.
18. Deitch EA, Sikkema WW. Intestinal manifestation of Buerger's disease: Case report and literature review. *Am Surg* 1981;47:326-8.
19. Soo KC, Hollinger-Vernea S, Miller C, Pritchard G, Frawley J. Thromboangiitis obliterans of the sigmoid colon. *Aust NZ J Surg* 1983;53:111-2.
20. Rosen N, Sommer I, Knobel B. Intestinal Buerger's disease. *Arch Pathol Lab Med* 1985;109:962-3.
21. Iyer KR, Mait WSJ. Buerger's disease of the rectum: Case report and literature review. *J R Coll Surg Edinb* 1991;36:409-10.
22. Broid E, Scapa E, Peer A, Witz E, Abramowich D, Eshchar J. Buerger's disease presenting as acute small bowel ischemia. *Gastroenterology* 1993;104:1192-5.
23. Ito M, Nihei Z, Ichikawa W, Mishima Y. Intestinal ischemia resulting from Buerger's disease: Report of a case. *Jpn J Surg* 1993;23:988-92.
24. Schellong SM, Bemhards J, Ensslen F, Schaefers HJ, Alexander K. Intestinal type of thromboangiitis obliterans (Buerger's disease). *J Int Med* 1994;235:69-73.
25. Sauvaget F, Debray M, Herve de Sigalony JP, Fichelle JM, Farge D, Lemann M, et al. Colonic ischemia reveals thromboangiitis obliterans (Buerger's disease). *Gastroenterology* 1996;110:900-3.
26. Lie JT. Visceral intestinal Buerger's disease. *Int J Cardiol* 1998;66:249-56.
27. Iwai T. Buerger's disease with intestinal involvement. *Int J Cardiol* 1998;66:257-63.
28. Cappel MS, Seibold JR. Mesenteric thrombosis associated with anticardiolipin antibodies in a patient with systemic lupus erythematosus. *Am J Gastroenterol* 1992;87:520-522.
29. Carron DB, Douglas AP. Steatorrhea in vascular insufficiency of the small intestine: Five cases of polyarteritis nodosa and allied disorders. *Q J Med* 1965;135:331-40.

Submitted May 23, 2002; accepted Dec 5, 2002.