



Original Article

Study on the relationship between the thickness of the anterior cruciate ligament, anthropometric data and anatomical measurements on the knee[☆]



Victor Marques de Oliveira, Gabriel Carmona Latorre, Alfredo dos Santos Netto, Rafael Baches Jorge, Guinel Hernandez Filho, Ricardo de Paula Leite Cury*

Faculdade de Ciências Médicas da Santa Casa de São Paulo, São Paulo, SP, Brazil

ARTICLE INFO

Article history:

Received 15 May 2015

Accepted 1 June 2015

Available online 6 February 2016

Keywords:

Knee

Anterior cruciate ligament

Anatomy

Magnetic resonance imaging

ABSTRACT

Objectives: To ascertain thickness measurements on the anterior cruciate ligament (ACL) in its middle third on magnetic resonance imaging (MRI) scans and to assess whether there is any association between variations in ligament thickness and patients' heights and ages, along with variations in the anatomical measurements on the knee.

Methods: MRI scans on 48 knees were evaluated. The anteroposterior size of the femoral condyles, interepicondylar distance, intercondylar distance and anteroposterior and medio-lateral thicknesses of the ACL were measured. It was assessed whether there was any statistical relationship between ACL thickness and the patients' age, height or other measurements evaluated.

Results: The mean thickness of the middle third of the ACL was 4.5 mm in the sagittal plane and 4.3 mm in the frontal plane. The anteroposterior thickness of the ACL in its middle third had a positive relationship with the size of the lateral condyle. The mediolateral thickness of the ACL in its middle third had a positive relationship with the size of the lateral condyle and with the intercondylar distance in the axial plane. There was no relationship between the thickness of the ACL and the patients' age or height.

Conclusion: The thickness of the ACL presented positive associations with the size of the lateral femoral condyle and the intercondylar distance.

© 2016 Sociedade Brasileira de Ortopedia e Traumatologia. Published by Elsevier Editora Ltda. All rights reserved.

[☆] Work performed in the Department of Orthopedics and Traumatology, Irmandade da Santa Casa de Misericórdia de São Paulo, São Paulo, SP, Brazil.

* Corresponding author.

E-mail: ricacury@uol.com.br (R. de Paula Leite Cury).

<http://dx.doi.org/10.1016/j.rboe.2016.01.013>

2255-4971/© 2016 Sociedade Brasileira de Ortopedia e Traumatologia. Published by Elsevier Editora Ltda. All rights reserved.

Estudo da relação entre a espessura do ligamento cruzado anterior, os dados antropométricos e as medidas anatômicas do joelho

R E S U M O

Palavras-chave:

Joelho

Ligamento cruzado anterior

Anatomia

Imagem por ressonância

magnética

Objetivo: Obter as medidas da espessura do ligamento cruzado anterior (LCA) em seu terço médio em exames de ressonância magnética e avaliar se existe associação entre a variação da espessura do ligamento com a altura e a idade dos pacientes, bem como com as variações das medidas anatômicas do joelho.

Métodos: Foram avaliados os exames de ressonância magnética de 48 joelhos, aferidas as medidas do tamanho anteroposterior dos côndilos femorais, distância interepicondilar, distância intercondilar e as espessuras anteroposterior e mediolateral do LCA e avaliamos se existe relação estatística entre a espessura do LCA e a idade ou a altura dos pacientes e as demais medidas avaliadas.

Resultados: A média da espessura no terço médio do LCA foi de 4,5 mm no plano sagital e 4,3 mm no plano frontal. A espessura anteroposterior do LCA no seu terço médio tem relação positiva com o tamanho do côndilo lateral. A espessura mediolateral do LCA no seu terço médio tem relação positiva com o tamanho do côndilo lateral e com a distância intercondilar no plano axial. Não encontramos relação entre a espessura do LCA e a idade ou a altura dos pacientes.

Conclusão: A espessura do LCA apresenta uma associação positiva com o tamanho do côndilo femoral lateral e a distância intercondilar.

© 2016 Sociedade Brasileira de Ortopedia e Traumatologia. Publicado por Elsevier Editora Ltda. Todos os direitos reservados.

Introduction

Reconstruction of the anterior cruciate ligament (ACL) is one of the surgical procedures most frequently performed within orthopedists' clinical practice and its results are well established in the literature.^{1–6} Lack of success in reconstructing the ligament is related to poor positioning of the tunnels, non-treatment of associate lesions and problems relating to fixation and incorporation of the graft, along with inappropriate rehabilitation protocols.⁷

Recently, Magnussen et al.⁸ correlated the diameter of the graft used with failure of ACL reconstruction. According to these authors, grafts with diameters less than or equal to 8 mm had a higher repeated tear rate than did grafts with diameters greater than 8 mm. Thus, the authors suggested that reconstructions should be performed with grafts of minimum thickness 9 mm.

Despite the advantage relating to using grafts that are as thick as possible, complications in standardizing this characteristic may lead to a disproportionate increase in the ratio between content and containment structure in the knee. This may generate pain, limitation of the range of motion and increased risk of failure of the reconstruction.^{7,9}

Investigation of parameters that enable individualized surgical planning may improve the efficacy of treatment and diminish the risk of intercurrents during the intraoperative period. Factors predicting the graft that should be used in reconstructing the ligament are among these parameters Evaluation of the morphology of the ACL and its relationship with the anthropometric data and with the other structures of the knee may provide guidance of greater precision and lower risk

in choosing the thickness of the graft to be used in ligament reconstruction surgery.¹⁰

The aims of this study were to obtain thickness measurements from the middle third of the ACL, using magnetic resonance imaging (MRI) examinations, and to assess whether there was any association between the variation in ligament measurements and patients' height and age, and also in relation to variations in anatomical measurements on the knee.

Methods

This was a retrospective study that had been approved by the Research Ethics Committee of Santa Casa de São Paulo. Forty-eight MRI examinations on the knees of patients who were being followed up at the Knee Group outpatient clinic of Santa Casa de São Paulo were evaluated. There were 25 examinations on women and 23 on men, and they were performed between January and December 2013.

The ages and heights of the patients examined were recorded. For the height measurements, the patients stood against a stadiometer in an erect manner, with arms extended along the sides of the body and head raised, without wearing shoes. The patients' mean age was 44.3 years and their mean height was 1.70 m.

Patients with skeletal immaturity, previous surgery or degenerative alterations in the knees were excluded.

The images were obtained in the Imaging Diagnostics Service of Santa Casa de Misericórdia de São Paulo, using an MRI machine of 1.5 T (Intera, Philips), with a specific eight-channel coil. Proton density (PD) weighted sequences in three planes (sagittal, coronal and axial) were used, with and without fat



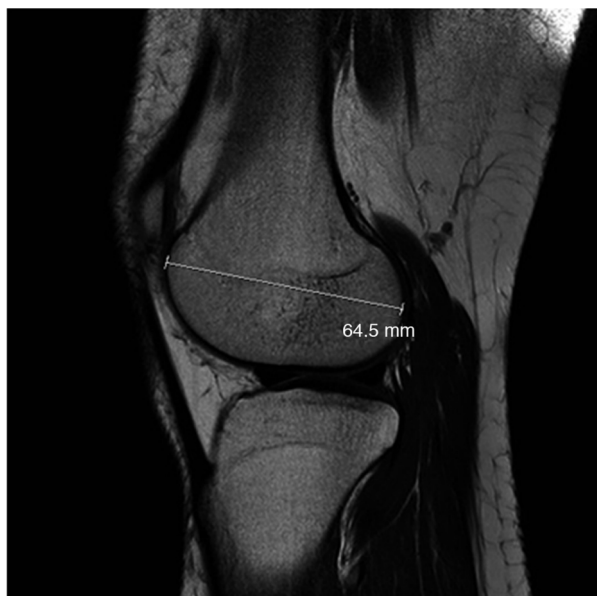

Fig. 1 – Anteroposterior size of the femoral condyles.

saturation, using the following parameter: TE 1642, TE 30; matrix 512×256 ; FOV 16×16 ; slice thickness 3.5 mm; and slice interval 0.3 mm. The image analysis and measurements on all the parameters needed, and their correlations, were performed on workstations using the Agfa PACS/RIS system. This was done by two radiologists who were specialists in radiology of the musculoskeletal system, who analyzed the images together, simultaneously.

The following measurements were obtained from the MRI:

- Anteroposterior size of the medial and lateral femoral condyles, obtained from the PD-weighted sequence in the sagittal plane (Fig. 1).
- Interepicondylar distance obtained from the PD-weighted sequence in the axial plane (Fig. 2).



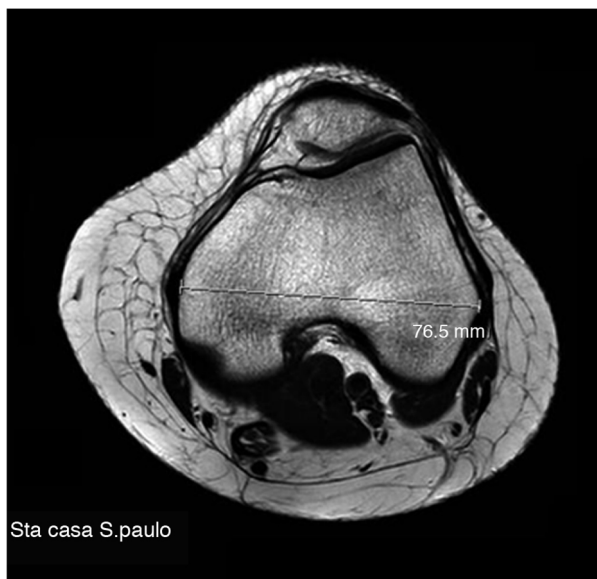

Fig. 2 – Interepicondylar distance in the axial plane.

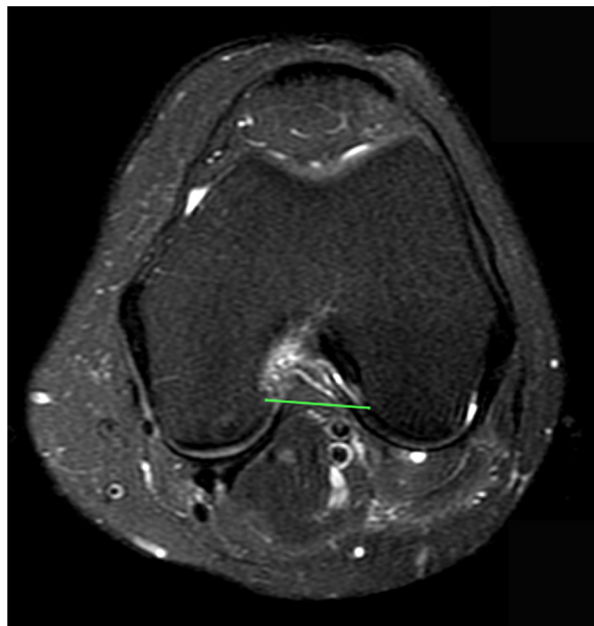

Fig. 3 – Intercondylar distance in the axial plane.

- Intercondylar distance obtained from the PD-weighted sequence in the axial plane (Fig. 3).
- Anteroposterior thickness of the ACL obtained from the PD-weighted sequence in the sagittal plane, by means of linear measurement in its middle third, perpendicular to the long axis of the ligament fibers (Fig. 4).
- Mediolateral (transverse) thickness of the ACL obtained from the PD-weighted sequence in the axial plane, by means of transverse linear measurements in its middle third, taking the greatest diameter of the ligament fibers (Fig. 5).

The results were organized by means of tables and graphs, and were then subjected to statistical tests to analyze and validate the results from this study.



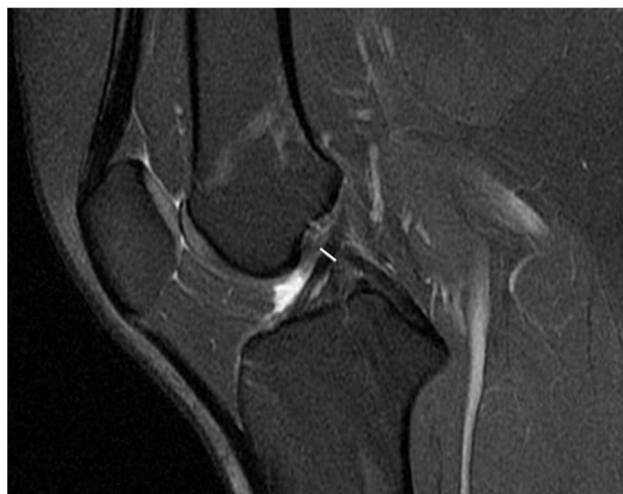

Fig. 4 – Anteroposterior thickness of the ACL in the sagittal plane.

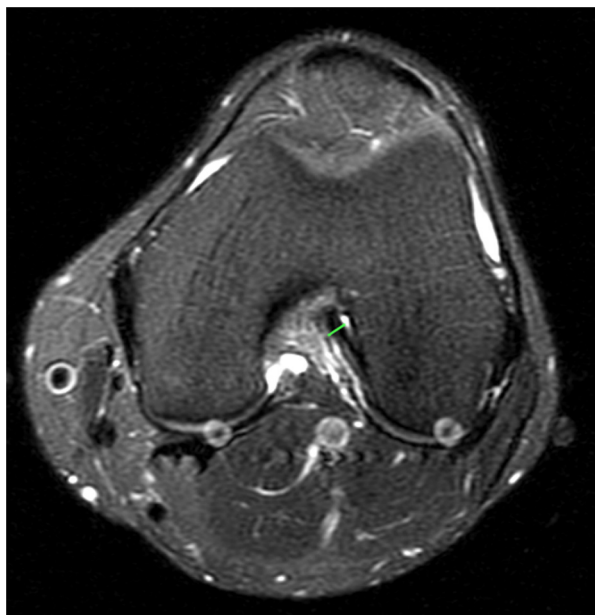

Fig. 5 – Mediolateral thickness of the ACL in the axial plane.

To perform the general descriptive analysis, the mean, standard deviation, minimum value, median and maximum value of each of the measurements were calculated.

To compare the thickness measurements from the middle third of the ACL with the other measurements of this study, Pearson's correlation coefficient was used. The significance level used was 5% (p -value ≤ 0.05).

The SPSS® software (Statistical Package for the Social Sciences, version 13.0; Chicago, IL, USA) was used for the statistical analysis.

Results

The mean thickness in the middle third of the ACL was 4.5 mm in the sagittal plane (range: 3.1–7.2 mm) and 4.3 mm in the frontal plane (range: 2.9–6.2 mm).

The mean size of the lateral femoral condyle was 62.2 mm (range: 48.1–74.7 mm), while the mean size of the medial femoral condyle was 55.7 mm (range: 43.2–67.4 mm). The mean interepicondylar distance was 77.8 mm (range: 61.8–91.7 mm). The mean intercondylar distance was 21.7 mm, ranging from 15.8 to 30 mm (Table 1).

It was seen that the anteroposterior thickness of the ACL in its middle third had a positive relationship with the size of the lateral condyle. We did not find any other statistically significant association involving the anteroposterior thickness of the ACL (Table 2).

It was observed that the mediolateral thickness of the ACL in its middle third had a positive relationship with the size of the lateral condyle and with the intercondylar distance in the axial plane. We did not find any other statistically significant association involving the mediolateral thickness of the ACL (Table 3).

We did not find any relationship between the thickness of the ACL and the patients' ages or heights. However, we observed a tendency toward a positive relationship between the anteroposterior thickness of the ACL and height ($p = 0.054$), but without statistical significance.

Discussion

Over recent decades, in attempts to diminish the failure rates from ligament reconstruction, different studies have evaluated aspects of the anatomy of the ACL^{5,11} and the various surgical techniques used for ligament reconstruction.²⁻⁷

Magnussen et al.⁸ demonstrated that there was an inversely proportional relationship between the thickness of the graft used in ligament reconstruction and the risk of repeated tearing. In this light, we studied the thickness of the ACL in its middle third, by means of MRI examinations, and we evaluated the existence of relationships between these measurements and the values for knee structures and the patients' ages and heights.

In our study, we found that the mean thickness of the middle third of the ACL was 4.3 mm in the frontal plane and 4.5 mm in the sagittal plane, using MRI. In the literature, we found conflicting results relating to the thickness of the middle third of the ACL. Kupczik et al.¹² found a mean thickness of 4.8 mm using MRI examinations, while Anderson et al.¹³ found a mean frontal thickness of 4.75 mm in women and 5.6 mm in men, and a mean sagittal thickness of 7.6 mm in women and 8.7 mm in men. This difference shows the difficulty in obtaining ACL measurements from MRI examinations, due to the complex morphology of the ligament and the influence of the level of the slice studied on the measurement obtained.

Rezende et al.⁹ demonstrated that a narrow intercondylar distance was a predisposing factor for ACL injury. We found a positive relationship between the mediolateral thickness of

Table 1 – General descriptive analysis for the numerical variables.

Variable	Mean	Median	Deviation	Minimum	Maximum
Age (years)	44.3	45.5	16.8	16.0	78.0
Height (meters)	1.7	1.7	0.1	1.5	1.9
Anteroposterior size of lateral condyle (mm)	62.2	61.2	5.4	48.1	74.7
Anteroposterior size of medial condyle (mm)	55.7	55.4	5.2	43.2	67.4
Axial interepicondylar distance (mm)	77.8	78.3	6.6	61.8	91.7
Axial intercondylar distance (mm)	21.7	21.7	3.0	15.8	30.0
Mediolateral ACL thickness (axial) (mm)	4.3	4.3	0.8	2.9	6.2
Anteroposterior ACL thickness (sagittal) (mm)	4.5	4.5	0.9	3.1	7.2

Table 2 – Relationship between anteroposterior ACL thickness (sagittal) and each of the variables.

Comparisons	Coefficient of comparison	p-Value
Anteroposterior ACL thickness (sagittal) versus height	0.280	0.054
Anteroposterior ACL thickness (sagittal) versus age	0.60	0.683
Anteroposterior ACL thickness (sagittal) versus anteroposterior size of medial condyle	0.147	0.320
Anteroposterior ACL thickness (sagittal) versus anteroposterior size of lateral condyle	0.398	0.005
Anteroposterior ACL thickness (sagittal) versus interepicondylar distance (axial)	0.265	0.069
Anteroposterior ACL thickness (sagittal) versus intercondylar distance (axial)	0.036	0.809

Table 3 – Relationship between mediolateral ACL thickness (axial) and each of the variables.

Comparisons	Coefficient of comparison	p-Value
Mediolateral ACL thickness (axial) versus height	0.113	0.444
Mediolateral ACL thickness (axial) versus age	0.085	0.565
Mediolateral ACL thickness (axial) versus anteroposterior size of medial condyle	0.040	0.786
Mediolateral ACL thickness (axial) versus anteroposterior size of lateral condyle	0.346	0.017
Mediolateral ACL thickness (axial) versus interepicondylar distance (axial)	0.265	0.069
Mediolateral ACL thickness (axial) versus intercondylar distance (axial)	0.299	0.039

the ACL in its middle third and the intercondylar distance in the axial plane. There are divergences in the literature regarding depictions of the relationship between ACL morphology and the morphology of the intercondylar region. Muneta et al.¹⁴ studied 16 knees from cadavers and did not find any relationship between the width of the intercondylar fossa and the morphology of the ACL. Charlton et al.¹⁵ and Dienst et al.¹⁶ observed a positive relationship between the volume of the intercondylar fossa and the approximate volume of the ACL within the intercondylar fossa, through using MRI examinations on healthy knees. Anderson et al.¹³ reported that the size of the ACL did not present a direct relationship with the size of the intercondylar fossa, while Stijak et al.,¹⁷ in a study on cadavers, observed that the thickness of the ACL had a positive correlation with the intercondylar distance only among males.

A positive association was found between the thickness of the ACL in its middle third, both in the frontal and in the sagittal plane, and the size of the lateral femoral condyle. We did not find any studies in the literature evaluating these relationships, but it is plausible to expect that knees of greater diameter will have greater dimensions for all of their anatomical structures, and not just the ACL.

No statistically significant relationship was found between the thickness of the ACL and age. We also did not find any statistically significant relationship between the thickness of the ACL and the patients' heights, although there was a tendency toward a positive relationship between the anteroposterior thickness of the ACL and height, but with $p=0.054$. Brown et al.¹⁸ studied 414 knees by means of MRI examinations and found a positive correlation between the length of the ACL and the patients' heights. This association is especially important when the ACL reconstruction is done using a graft from the patellar tendon. Those authors did not evaluate any associations involving the thickness of the ACL. Chan et al.¹⁹ evaluated the thickness of the flexor tendons (semitendinosus and gracilis) using MRI and through observation during the operation, with regard to whether there might be any association between these measurements and the patients' heights. They found a positive association between

the patients' heights and the thickness of the flexor tendons only through the intraoperative data. No association was found between height and tendon thickness through MRI. This finding raises the question of whether the patients' heights have a positive relationship with the thickness of the ligament per se. In our investigation of the literature, we did not find any studies that had evaluated this association. Although our study did not find any association between ACL thickness and height, we found a positive tendency. A study with a larger sample would possibly prove the existence of such an association.

The limitation of the present study was that the measurement of morphological structures by means of MRI presented a discrepancy in relation to measurements made on cadavers. However, it is shown in the literature that this difference in measurements does not interfere with the analysis and the conclusions reached from these data.²⁰ Another point was the difficulty in establishing a relationship between the findings of the study and the problems within clinical practice, such as what the relationship is between measurements obtained from the middle third of the ACL and the size of the graft used in reconstructing the ACL. This occurred because the measurements were made in two planes (axial and sagittal) but the ACL is a three-dimensional helicoid structure, which makes it difficult to establish an exact geometric relationship between these parameters.

Conclusion

The mean thickness of the ACL in its middle third was 4.5 mm in the anteroposterior plane and 4.3 mm in the mediolateral plane.

A positive association was found between the thickness of the middle third of the ACL in the sagittal plane and the size of the lateral femoral condyle, and also a positive association between the thickness of the middle third of the ACL in the frontal plane and the size of the lateral femoral condyle and intercondylar distance.

Conflicts of interest

The authors declare no conflicts of interest.

REFERENCES

1. Noyes FR, Matthews DS, Mooar PA, Grood ES. The symptomatic anterior cruciate-deficient knee. Part II: the results of rehabilitation, activity modification, and counseling on functional disability. *J Bone Joint Surg Am*. 1983;65(2):163-74.
2. Alm A, Gillquist J. Reconstruction of the anterior cruciate ligament by using the medial third of the patellar ligament. Treatment and results. *Acta Chir Scand*. 1974;140(4):289-96.
3. Severino NR, Camargo OPA, Aihara T, Cury RPL, Oliveira VM, Nishihara C. Utilização do parafuso Bone Mulch na reconstrução do ligamento cruzado anterior com tendões dos músculos semitendinoso e grácil. *Rev Bras Ortop*. 2001;36(3):79-83.
4. Camanho GL, Viegas AC. Avaliação da reconstrução do ligamento cruzado anterior em pacientes com idade acima de 45 anos. *Rev Bras Ortop*. 2001;36(1/2):37-40.
5. Hwang MD, Piefer JW, Lubowitz JH. Anterior cruciate ligament tibial footprint anatomy: systematic review of the 21st century literature. *Arthroscopy*. 2012;28(5):728-34.
6. Camanho GL, Camanho LF, Viegas AC. Reconstrução do ligamento cruzado anterior com tendões dos músculos flexores do joelho fixos com Endobutton. *Rev Bras Ortop*. 2003;38(6):329-36.
7. Kamath GV, Redfern JC, Greis PE, Burks RT. Revision anterior cruciate ligament reconstruction. *Am J Sports Med*. 2011;39(1):199-217.
8. Magnussen RA, Lawrence JT, West RL, Toth AP, Taylor DC, Garrett WE. Graft size and patient age are predictors of early revision after anterior cruciate ligament reconstruction with hamstring autograft. *Arthroscopy*. 2012;28(4):526-31.
9. Rezende MU, Camanho GL, Solto AR, Hernandez AJ. Estenose do intercôndilo como fator predisponente à lesão do ligamento cruzado anterior. *Rev Bras Ortop*. 1994;29(5):276-80.
10. Hofbauer M, Muller B, Murawski CD, van Eck CF, Fu FH. The concept of individualized anatomic anterior cruciate ligament (ACL) reconstruction. *Knee Surg Sports Traumatol Arthrosc*. 2014;22(5):979-86.
11. Piefer JW, Pflugner TR, Hwang MD, Lubowitz JH. Anterior cruciate ligament femoral footprint anatomy: systematic review of the 21st century literature. *Arthroscopy*. 2012;28(6):872-81.
12. Kupczik F, Schiavon MEG, Sbrissia B, Fávoro RC, Valério R. Enxerto ideal para ligamento cruzado anterior: correlação em ressonância magnética entre LCA, isquiotibiais, tendão patelar e tendão quadríceps. *Rev Bras Ortop*. 2013;48(5):441-7.
13. Anderson AF, Dome DC, Gautam S, Awh MH, Rennert GW. Correlation of anthropometric measurements, strength, anterior cruciate ligament size, and intercondylar notch characteristics to sex differences in anterior cruciate ligament tear rates. *Am J Sports Med*. 2001;29(1):58-66.
14. Muneta T, Takakuda K, Yamamoto H. Intercondylar notch width and its relation to the configuration and cross-sectional area of the anterior cruciate ligament. A cadaveric knee study. *Am J Sports Med*. 1997;25(1):69-72.
15. Charlton WP, St John TA, Ciccotti MG, Harrison N, Schweitzer M. Differences in femoral notch anatomy between men and women: a magnetic resonance imaging study. *Am J Sports Med*. 2002;30(3):329-33.
16. Dienst M, Schneider G, Altmeyer K, Voelkerling K, Georg T, Kramann B, et al. Correlation of intercondylar notch cross sections to the ACL size: a high resolution MR tomographic in vivo analysis. *Arch Orthop Trauma Surg*. 2007;127(4):253-60.
17. Stijak L, Radonjić V, Nikolić V, Blagojević Z, Aksić M, Filipović B. Correlation between the morphometric parameters of the anterior cruciate ligament and the intercondylar width: gender and age differences. *Knee Surg Sports Traumatol Arthrosc*. 2009;17(7):812-7.
18. Brown JA, Brophy RH, Franco J, Marquand A, Solomon TC, Watanabe D, et al. Avoiding allograft length mismatch during anterior cruciate ligament reconstruction: patient height as an indicator of appropriate graft length. *Am J Sports Med*. 2007;35(6):986-9.
19. Chan KW, Kaplan K, Ong CC, Walsh MG, Schweitzer ME, Sherman OH. Using magnetic resonance imaging to determine preoperative autograft sizes in anterior cruciate ligament reconstruction. *Bull NYU Hosp Jt Dis*. 2012;70(4):241-5.
20. Ng AW, Lee RK, Ho EP, Law BK, Griffith JF. Anterior cruciate ligament bundle measurement by MRI. *Skeletal Radiol*. 2013;42(11):1549-54.