



Egyptian Society of Radiology and Nuclear Medicine
The Egyptian Journal of Radiology and Nuclear Medicine

www.elsevier.com/locate/ejrnmm
www.sciencedirect.com



ORIGINAL ARTICLE

Role of color duplex sonography in pre-operative internal mammary artery perforators assessment for breast reconstruction using contralateral lower pole flap

Sherif Abou-Gamrah ^{a,*}, Kareem Abdel-Monem ^b, Ahmed Elshahat ^b,
Hossam Eldin Abol-Atta ^b, Reda Abd Eltawab ^c, Karim Massoud ^b

^a Radiodiagnosis Department, Faculty of Medicine, Ain Shams University, Egypt

^b Plastic Surgery Department, Faculty of Medicine, Ain Shams University, Egypt

^c General Surgery Department, Faculty of Medicine, Ain Shams University, Egypt

Received 11 November 2011; accepted 14 December 2011

Available online 5 January 2012

KEYWORDS

Internal mammary artery
perforators;
Color duplex;
Lower pole breast flap;
Cross breast flap;
Breast reconstruction

Abstract Reconstruction of a breast after mastectomy using the contralateral lower pole breast flap is an appealing procedure because it uses the tissues that were going to be excised during reduction of the sound breast to achieve symmetry. The literature mentioned that these flaps are supplied by the lower internal mammary artery perforators (IMAPs) with no further details.

The aim of this study was to determine the site, size and number of the 4th and 5th IMAPs by using pre-operatively color Duplex ultrasound and to assess its accuracy with intraoperative exploration. Twenty breasts in ten patients who presented for reduction mammoplasty were included in this study. Preoperative color Duplex ultrasound determined IMAPs in the 4th and 5th intercostal spaces. Intraoperative localization of these perforators assured the accuracy of the color Duplex. Statistically, the 4th IMAP diameters were significantly larger than the 5th IMAP diameters ($P < 0.05$). The study concluded that color Duplex ultrasound is an accurate tool to preoperatively determine the 4th and 5th IMAPs.

© 2011 Egyptian Society of Radiology and Nuclear Medicine. Production and hosting by Elsevier B.V.

Open access under [CC BY-NC-ND license](http://creativecommons.org/licenses/by-nc-nd/3.0/).

* Corresponding author. Address: Radiodiagnosis Department, Faculty of Medicine, Ain Shams University, Abbassia, 11566 Cairo, Egypt.
Tel.: +20 100 6853 788; fax: +20 2 25900205.
E-mail address: shgamrah@gmail.com (S. Abou-Gamrah).



1. Introduction

Breast reconstruction following mastectomy is a feasible option to help restore the body shape and image of the afflicted women. There are multiple surgical procedures for the reconstruction of the female breast, including the use of a mammary prosthesis (implant) or various autologous tissues.

Theoretically, regarding autologous reconstruction, the lowest donor site morbidity could be achieved by using tissue that would be otherwise rejected during an operation necessary for a different reason. Adoption of this principle was the cause behind the introduction of the transverse rectus abdominis myocutaneous (TRAM) flap for breast reconstruction [1,2]. Likewise, in properly selected post-mastectomy patients in whom the remaining breast has to be reduced anyway because of hypertrophy, the resected part of such a reduction mammoplasty can be used as a tissue source for the other breast reconstruction.

Many works (both anatomical and review studies) concerning chest wall and breast arterial supply had appeared since the turn of the twentieth century. One of the early and technically acceptable researches was the Salmon injection study, in 1939 [3], in which he concluded that the arteries of the breast take their origin from three systems: axillary, internal mammary, and intercostal arteries. Salmon [3] stated that the first two systems were the major sources of mammary blood, while the aortic contribution was minor.

More acknowledged, and hence more commonly cited studies in the plastic surgery literature describing the anterior chest wall – including the breast– vascular territories (referred to as angiosomes) were published later [4,5].

The internal mammary artery perforators (IMAPs) provide the vascular basis for many cutaneous (glandulo-cutaneous in females) flaps in the region of the anterior chest wall, with variable reconstructive applications for the breast [6–12], the anterior chest wall, and the head and neck region [13–16].

The articles that published the use of flaps based on the lower IMAPs for the chest wall and the contralateral breast reconstruction [6–12,17] presented no precise data regarding the exact name, size, location and number of perforators that were included in these flap pedicles.

Whereas Schoeller and colleagues, in 2001 [12] considered the 4th and 5th IMAPs to be the main blood supply to the lower part of the breast, other authors [4,15,18,19] considered that the 4th IMAPs are the main supply to the lower part of the breast while the 5th ones are responsible for the tissues caudal to the inframammary folds.

Color Duplex sonography is a highly valuable and practical contrivance that radiologists and plastic surgeons use for the preoperative mapping of perforating vessels throughout the cutaneous territory of a flap, aiming at improving their surgical strategies so that the operative procedures can proceed in a faster and safer way. Several early introduced studies using color Duplex sonography provided useful information related to the location, caliber, and flow patterns of the perforators in the planning of the TRAM flap [20,21].

Blondeel and coworkers in 1998 [22] reviewed their experience in using preoperative sonographical assessment. They appreciated and acknowledged the usefulness of the color Duplex, in terms of providing preoperatively the necessary information on vascular anatomy of the used flaps.

Schoeller et al. [12] and Dian et al. [17] conducted Doppler sonographic studies for the internal mammary artery

perforators before elevating flaps based on them. They detected the perforators but gave no details regarding site, size or exact location.

Schmidt and associates, in 2010 [19], investigated the vascular basis of the IMAP flap, and described the location and diameter of the individual IMAPs, but through a cadaveric injection study. However, they advised conducting a preoperative Doppler sonography on the IMAPs in clinical situation.

The aim of this study was to determine the site, size and number of the internal mammary artery perforators occupying the 4th and 5th intercostal spaces in patients presented for reduction mammoplasty, using color Duplex ultrasound and intraoperative exploration.

2. Patients and methods

This study was conducted on 10 female patients with bilateral huge breasts who presented for reduction mammoplasty. A signed written informed consent was obtained from each patient regarding her agreement on participation in this study. A preoperative color duplex sonographic assessment of the internal mammary artery perforating branches in the 4th and 5th interspaces was performed, followed by intraoperative double check of the Duplex-obtained data.

2.1. Sonographic technique

A color Duplex scanner (LOGIQ 7 PRO: General Electric Yokogawa Medical Systems Ltd., Tokyo, Japan) was used to preoperatively visualize the perforation site (distance from the lateral sternal border), the diameter, and identify the number of detectable IMAPs (if any) in each of the above two mentioned intercostal spaces. To avoid potential errors caused by different interpretations, as ultrasound explication is operator dependent, this interpretation was done by a single radiologist (Abou-Gamrah), experienced in Duplex assessment of small vessels.

At first, each patient was positioned in the supine position, and then the intercostal spaces from the 2nd–5th were marked on both sides of the chest (Fig. 1). Parasternal regions at the 4th and 5th spaces were bilaterally scanned using B-mode ultrasonography with a linear probe frequency of 12 MHz after adjusting the B-mode gain to clearly visualize the deep fascia, then a color Duplex with pulsed Doppler wave was used to detect the perforators after adjusting the following parameters: pulse repetition frequency at low setting level to detect low velocities; color gain to avoid over or under estimation of the perforator's diameter; the Doppler angle to be less than 60 degrees; and the sample volume of the Doppler beam.

The site of the detectable perforator(s) was projected by a colored marker on the patient's skin so as to estimate the label remoteness (representing the perforation site) from the sternum (Fig. 2), and the number of encountered perforators para-sternally in each investigated space was counted as well. The inner diameter of each perforator was measured (Fig. 3). Figs. 4–8 show color duplex photos for perforators penetrating the fascia to reach the dermo-glandular target.

Data were recorded for analysis, and documentation was done by ultrasound photos. The findings collated were compared with anatomic data obtained later intra-operatively.



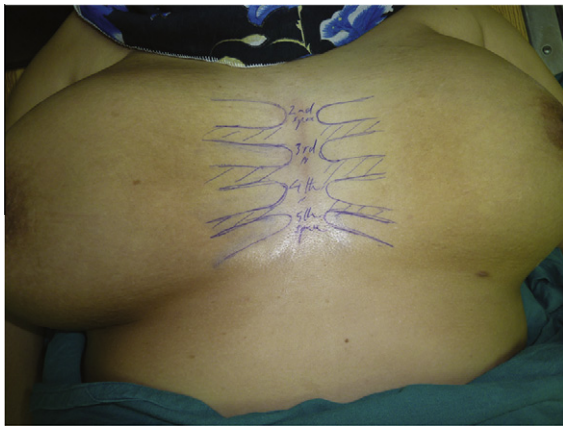

Fig. 1 Anterior chest wall of a female in supine position showing pre-Duplex marking of the 2nd through the 5th intercostal spaces.



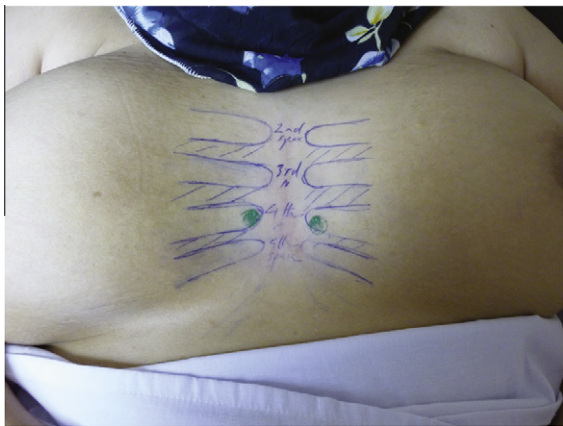

Fig. 2 Anterior chest wall of the same female in Fig. 1 showing post-Duplex labeling of the visualized perforator sites in order to measure how far laterally they are from the sternum. No markings are seen in the 5th space in this photo because the 5th perforators were absent in this patient.

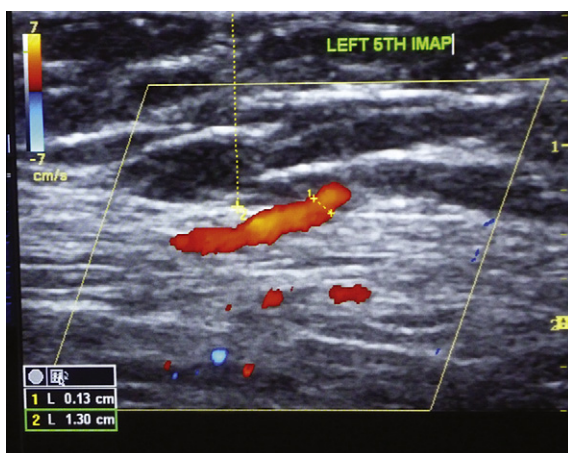

Fig. 3 Duplex photo shows the diameter and depth of a certain visualized 5th IMAP from the skin surface. The point of measurement was at the perforation point.

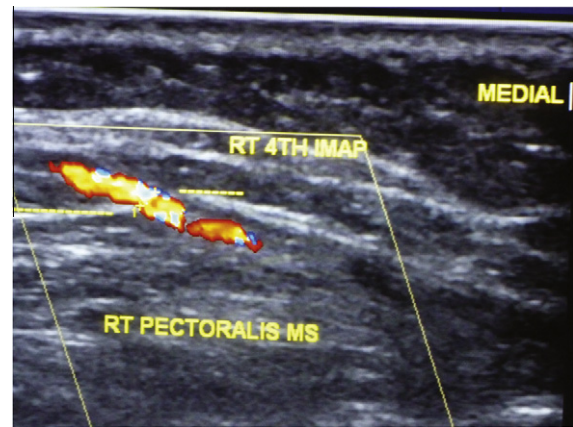

Fig. 4 Duplex photo shows a 4th IMAP while perforating the superior surface of the pectoralis major muscle (the dashed line).

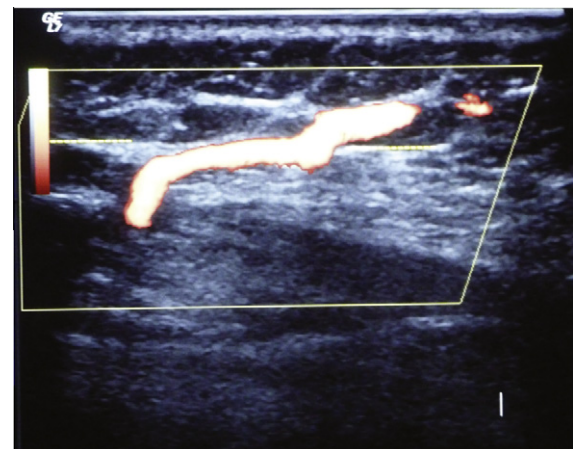

Fig. 5 Duplex photo shows an intramuscular course (below the dashed line) of an IMAP before emerging through the pectoralis surface (the dashed line itself) to the overlying breast tissue.

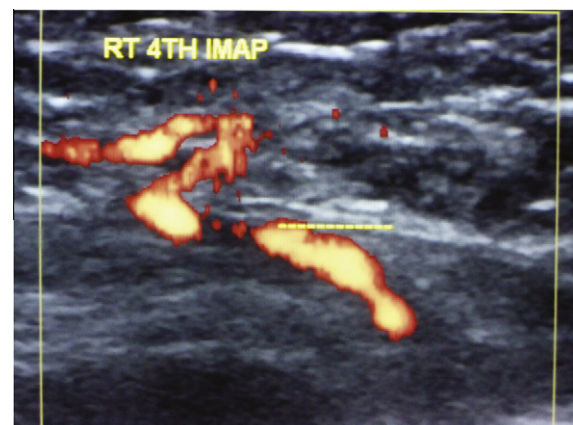

Fig. 6 Duplex photo shows the highly tortuous course (above the dashed line) of one IMAP while traversing through the breast tissue fat just after perforating the pectoralis major (the dashed line).

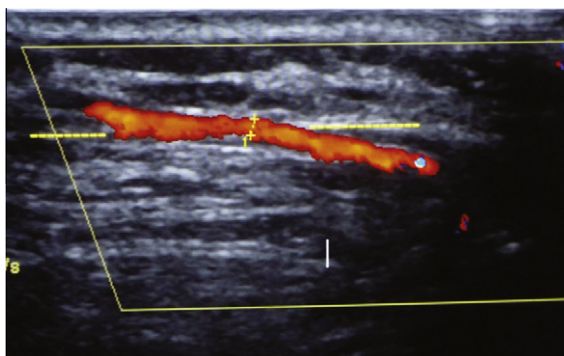

Fig. 7 Duplex photo shows another potential variation in the trajectory of an IMAP which coursed tangential to the fascia overlying the pectoralis (dashed line) for a distance.

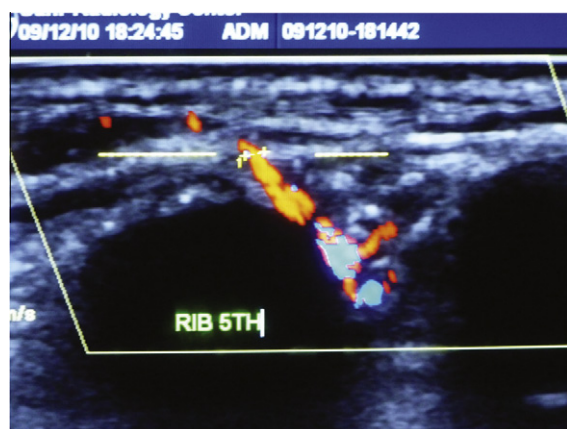

Fig. 8 Duplex photo shows a 5th IMAP seen while passing between the 4th and 5th ribs (the two consecutive jet-black areas) before perforating the overlying pectoralis major (the dashed line).

2.1.1. Data management and analysis

The collected data were introduced to a personal computer using statistical package for social science (SPSS 15.0.1 for windows; SPSS Inc., Chicago, IL, 2001). Paired *t*-test was used to statistically compare two values. A *P*-value < 0.05 was assumed as significant.

2.2. Surgical technique

A superior-pedicle based reduction mammoplasty was performed for all patients. The excess inferior lipoglandulo-cutaneous part of each breast was dissected to its medial border to visualize any potential perforator(s) emerging from the 4th and 5th interspaces para-sternally, and entering this tissue mass (Figs. 9 and 10). After perforator(s) identification, the patient was intravenously injected with 20 mg/kg fluorescein dye (fluorescein sodium) under supervision of the anesthesia team, and after 15–20 min a Wood's lamp was used, with the room light off, to evaluate the fluorescence of this inferior part of the breast going to be excised, and thus its real-time perfusion (Figs. 11 and 12). Before dye injection, all the patients were tested for sensitivity to the dye by injecting 0.05 ml intradermally. Then the identified perforator(s) was (were) divided, and excision of the excess inferior breast tissue was completed.

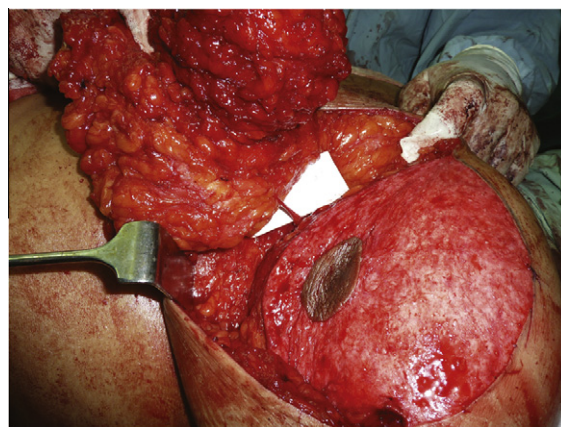

Fig. 9 Intraoperative view of a left side breast during reduction mammoplasty using the superior pedicle technique. Skeletonized 4th IMAP (on the white background) is shown while entering to the going-to-be excised lower breast tissue just before I.V. fluorescein injection.

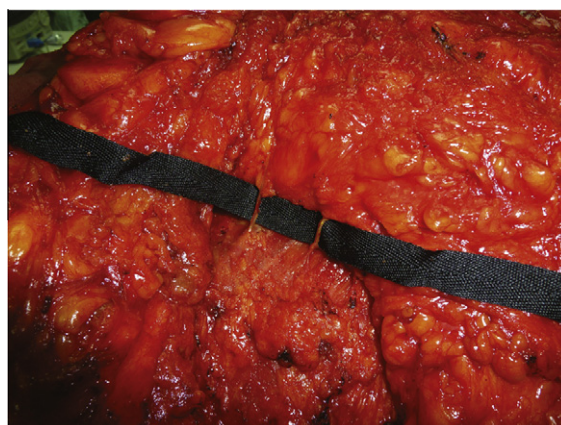

Fig. 10 Intraoperative view of a right side breast during reduction mammoplasty shows the 4th and 5th IMAPs entering the still medially attached lower breast tissue before the completion of excision and before I.V. fluorescein injection.

3. Results

Ten females with bilateral gigantomastia needing reduction mammoplasty were included in this series, aged between 28 and 42 years (mean 33.2 ± 4.1 SD). Both breasts of all patients ($n = 20$) were examined preoperatively with color Duplex seeking to visualize, and identify the aforementioned parameters pertaining to the 4th and 5th IMAPs (Table 1).

As the mean distance measured from suprasternal notch to nipple-areola complex (NAC) on the right ($n = 10$) equaled to that on the left ($n = 10$) breasts, being 39.2 cm (range, from 35–48 cm on the right side, and from 35–47 cm on the left), so the NAC remoteness from suprasternal notch was not significantly different between both breast sides (Tables 1 and 2).

The mean diameter measured by Duplex of the 20 perforators on the right chest wall was 1.06 ± 0.38 mm (ranged from 0.6 to 2.1 mm), and their average location lateral to the right lateral sternal edge was 1.22 ± 0.49 cm (ranging between 0.5 and 2.5 cm) (Table 3).

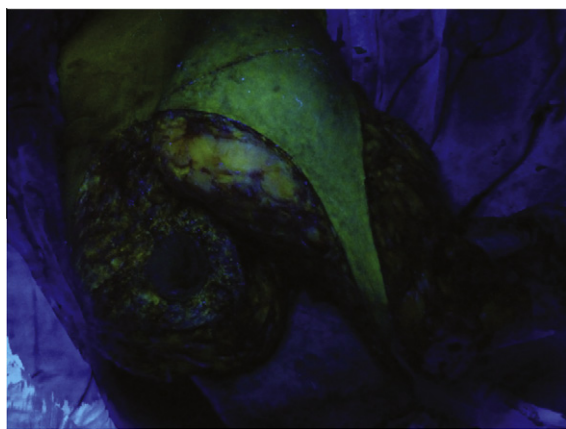

Fig. 11 Intraoperative view of a breast during reduction mammoplasty shows yellow-green fluorescence of a circumferentially isolated, yet medially-attached inferior breast pole tissue mass 20 min after I.V. fluorescein injection indicating real-time tissue perfusion. This photo was taken under ultraviolet light while the room is darkened.

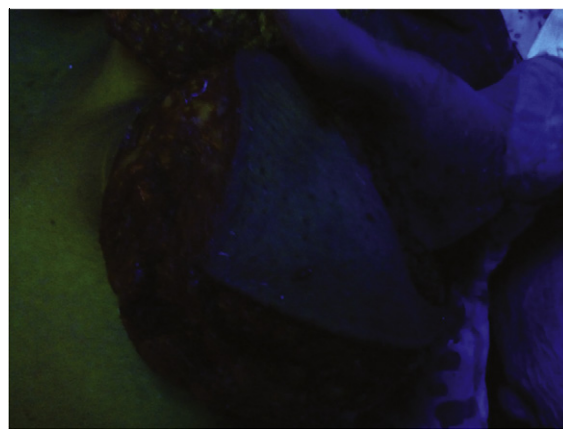

Fig. 12 Intraoperative view of a breast during reduction mammoplasty shows non-fluorescent (dark blue) medially attached lower breast tissue. This reflects non-vascularization at the time of dye injection (due to accidental IMAP injury). Note that the surrounding perfused tissues show yellow-green fluorescence. This photo was taken under ultraviolet light while the room is darkened.

The left-side perforators were visualized by Duplex at a mean distance of 1.05 ± 0.6 cm (ranging between 0.5 and 2.5 cm) lateral to the left lateral sternal border, and they had a mean diameter of 1.14 ± 0.4 mm (Table 3).

Statistically, it was found that the right-side assessed group of perforators was neither significantly larger ($p = 0.509$) nor significantly more away from the sternum ($p = 0.368$) than their counterparts on the opposite chest side (Table 3).

When it came to comparing the 4th space perforators collectively of both sides ($n = 20$) to the 5th space IMAPs ($n = 17$) regarding their number, distribution and diameter, we found that in all cases, a single IMAP only was sonographically visualized in each 4th intercostal space, but the situation was different with the IMAPs in the 5th spaces (Table 1). While, on one hand, there were two detectable IMAPs in the 5th space bilaterally in a single same patient, no IMAP could be identified by Duplex in the 5th intercostal spaces of some other patients ($n = 5$) (Table 1).

Despite this discrepancy encountered in distribution between the two IMAP groups, statistically, the 4th IMAPs were not significantly higher in number ($p = 0.765$) than the 5th

ones. But, contrariwise, the both-sides 4th IMAPs were significantly larger in diameter ($p < 0.05$) than their counterparts in the 5th spaces bilaterally (mean diameters were 1.23 ± 0.34 mm, and 0.94 ± 0.39 mm respectively for both perforator groups) (Table 4).

With respect to the mean distance from the sternal margin, it was not significantly different ($p = 0.546$) between the aforementioned perforator groups (Table 4).

Intra-operatively, further meticulous lateral-to-medial para-sternal dissection for the going-to-be excised lower glandulocutaneous breast tissue in order to check the validity (as to the number and approximate location) of the preoperatively sonography-gained IMAP-related data (Figs. 9 and 10) showed roughly concordant results with those obtained before surgery.

The subsequent intravenous injection of fluorescein dye, before completing the division of the still para-sternally attached medial flap border, in order to evaluate the tissue flap viability demonstrated an IMAP-dependent perfusion of this raised glandulocutaneous tissue part in all cases but one ($n = 19$) (Figs. 11 and 12).

Table 1 Patients' ages, breast measurements, and individual IMAP diameters.

Cases	Age (years)	Suprasternal-NAC distance (right breast) (cm)	Right 4th IMAP diameter (mm)	Right 5th IMAP diameter (mm)	Suprasternal-NAC distance (left breast) (cm)	Left 4th IMAP diameter (mm)	Left 5th IMAP diameter
1st	38	36	1	0.8	37	1.4	Undetectable
2nd	30	38	0.8	2.1	37	2	Undetectable
3rd	30	45	0.8	1	45	1	1.6 mm
4th	34	38	1.3	1	37	1.3	Undetectable
5th	31	39	1.4	0.9	39	1.4	1 mm
6th	32	48	1.3	0.9	47	1.7	0.8 mm
7th	33	38	1.9	Undetectable	38	1.3	Undetectable
8th	34	35	1	0.6, 0.7	35	1.2	0.5 mm, 0.5 mm
9th	28	37	1	0.9	38	0.7	1.1 mm
10th	42	38	1.1	0.7	39	1.1	0.9 mm

NAC = nipple-areola complex, IMAP = internal mammary artery perforator.

Table 2 Comparison between both sides of examined breasts regarding suprasternal-to-NAC remoteness.

	Breast side	Number	Minimum (cm)	Maximum (cm)	Mean (cm)	SD	P-value*
Suprasternal-NAC distance	Right	10	35	48	39.2	4.07	1.00
	Left	10	35	48	39.2	3.70	

SD = standard deviation, NAC = nipple-areola complex.

* The Student's *t*-test for equality of means.**Table 3** Data comparison between right-side IMAPs and their left-side counterparts regarding average diameters and remoteness from sternum.

	Side	Number	Minimum	maximum	Mean	SD	P-value*
Diameter (mm)	Right	20	0.6	2.1	1.06	0.38	0.509
	Left	17	0.5	2	1.14	0.4	
Distance from sternum (cm)	Right	20	0.5	2.5	1.22	0.49	0.368
	Left	17	0.5	2.5	1.05	0.6	

SD = standard deviation, IMAP = internal mammary artery perforator.

* The Student's *t*-test for equality of means.**Table 4** Data comparison between all the 4th IMAPs from both sides and so the 5th IMAPs regarding their average diameters and remoteness from sternum.

	Space	Number	Minimum	maximum	Mean	SD	P-value*
Diameter (mm)	4th	20	0.6	2	1.23	0.34	0.021
	5th	17	0.5	2	1.14	0.4	
Distance from sternum (cm)	4th	20	0.5	2.5	1.2	0.54	0.546
	5th	17	0.5	2.5	1.08	0.56	

SD = standard deviation, IMAP = internal mammary artery perforator.

* The Student's *t*-test for equality of means.

4. Discussion

A cutaneous perforating branch, namely IMAP (internal mammary artery perforator), is given off by the internal mammary artery in each of the first 5 to 6 intercostal spaces latero-dorsal to the lateral border of the sternum. The IMAPs pierce the medial fibers of pectoralis major and finally penetrate the overlying fascia. Then these vessels traverse superficially in subcutaneous tissue in a lateral-to-laterocaudal direction to supply the skin of the ventromedial thorax and the medial two-thirds of the breast in a sequential order, with an overlap of supplied skin zones between consecutive perforators. In females, the 3rd and 4th space perforators tend to be large as they contribute to the arterial supply of the breast [4,15,19,23].

With regard to the 4th and 5th IMAPs specifically, the 4th IMAP has been proven through previous injection cadaveric studies to contribute to the blood supply of the areola, in addition to its typically-supplied skin zone inferior to the areola cranially to the submammary fold. The skin of the proximal abdominal wall caudally to the inframammary fold is nourished by the 5th IMAP [4,15,18,19].

In the current study the elevation of lower pole dermo-glandular breast tissue on the 4th IMAP alone (in patients with undetectable 5th IMAP) did not compromise the vascularity. This proves that the 4th IMAP nourishes the whole lower pole of the breast.

Despite that raising flaps based on the lower IMAPs (other than the first three perforators), to be used in chest wall defect or contralateral breast reconstructions, has been reported in some literatures [6–12,17]. They all presented no precise data regarding the exact name, size, location and number of perforators that were included in these flap pedicles.

Schmidt and associates, in 2010 [19], investigated the vascular basis of the IMAP flap, and described the location and diameter of the individual IMAPs, but through a cadaveric injection study. However, they advised conducting a preoperative Doppler sonography on the IMAPs in clinical situation.

The preoperative color Duplex scan results were affirmed intraoperatively by identifying the preoperatively sonography-detected IMAPs, and then visualizing and evaluating the perfusion of the raised breast tissue flaps in real time through intravenous fluorescein injection. There were no serious complications from the use of the dye in our series except for transient nausea in some patients.

The intravenous fluorescein test is a simple, reliable and safe (non-toxic) measure of tissue perfusion which has been used successfully to predict skin flap viability at the time of operation. When given intravenously, the fluorescein rapidly diffuses from the intravascular to the interstitial (extravascular) space where it can be seen with conventional ultraviolet light (Wood's lamp) in a darkened room. Fluorescein absorbs light in the ultraviolet range, and emits light in the visible

range, with a yellow-green glow. Thus, after intravenous administration of fluorescein, all vascularized tissues appear under ultraviolet light as bright yellow-green. Areas without blood supply appear dark blue in color [24–28].

By far Schmidt's study, in 2010 [19], is the most comprehensively descriptive study demonstrating the reliable anatomy (location and size) of the different IMAPs from the 1st one through the 5th; depicting the different sizes and suggesting the variable clinical applications for each IMAP flap.

When we compared Schmidt et al. [19] results to ours with respect to the maximally-measured perforation distance from the sternum (being 2.5 cm in ours, and 4 cm in theirs) for the 4th IMAP the previously well-proven to be the reliable and dominant supplying vessel to the medially-based lower pole breast flap we could conclude that if determined to raise this tissue flap as a pedicled one, it is better to avoid parasternal dissection closer than about 3 cm to the sternum to avoid jeopardizing the coming blood supply through accidentally injuring the pedicle. Moving to the 4th perforator maximum measured diameter in both studies, we will find they were almost the same (2.1 mm in Schmidt's and only 0.1 mm less in our research) thus favoring the potential reliability of this vessel as a sufficient single pedicle for the flap, as was additionally evidenced by the aforementioned fluorescein injection test in our series.

Studying the 5th IMAP-relevant information comparatively between ours and Schmidt's was ignored as actually it would not have any impact on delineating the reliable vascular anatomy of the medially-pedicled lower pole breast flap, because Schmidt's study already stated that the 5th perforator vascular territory lies below the inframammary fold, and so it is not included within the tissue flap in question. Therefore, including the 5th IMAP in the flap pedicle would not substantially influence the flap perfusion, and furthermore will confine the rotational capacity of the flap.

Another difference between the results of Schmidt et al study and this current study is the absence of two 4th IMAPs in the examined ten breasts in Schmidt et al study and the presence of the 4th IMAP in all the twenty breasts examined in the current study. Up to our knowledge we consider our current study to be the only study among the english literatures that addressed exclusively the lower IMAPs, namely the 4th and 5th ones, regarding their size, location, potential number, and their supplying territory in the breasts of living females and not cadavers, and thus additionally proved the possibility of elevating the otherwise discarded inferior mammary dermoglandular tissue in reduction mammoplasties as a flap with known and reliable axial vascular pattern.

The singular case of lower breast tissue non-fluorescence (appeared dark blue) could be explained by failure of the dye to reach this dissected tissue part secondary to real-time perfusion compromise which in-turn resulted from iatrogenic injury to the single, supplying 4th IMAP during parasternal dissection just prior to injecting the dye.

5. Conclusion

Based on this study, in our opinion, Color duplex sonography is an accurate modality to assess the perforators and preoperative color Duplex scanning of the lower IMAPs to ensure the presence at least of the 4th IMAP is highly advisable, or even a must prior to breast reconstruction in order to avoid flap

vascular complications, as elevating the lower breast pole tissue as a medially-based flap without at least visualizing the 4th interspace IMAP by color Duplex prior to surgery will not often be opportune.

References

- [1] Holmstrom H. The free abdominoplasty flap and its use in breast reconstruction. *Scand J Plast Reconstr Surg* 1979;13(3):423–7.
- [2] Hartrampf C-R, Scheffan M, Black P-W. Breast reconstruction with a transverse abdominal island flap. *Plast Reconstr Surg* 1982;69(2):216–25.
- [3] Salmon M. Les artères de la glande mammaire. *Ann Anat Pathol* 1939; 16:477-500. Quoted from Cunningham L. The anatomy of the arteries and veins of the breast. *J Surg Oncol* 1977;9(1):71–85.
- [4] Palmer J-H, Taylor G-I. The vascular territories of the anterior chest wall. *Br J Plast Surg* 1986;39(3):287–99.
- [5] Corduff N, Taylor I. Subglandular breast reduction: The evolution of a minimal scar approach to breast reduction. *Plast. Reconstr. Surg* 2004;113(1):175–84.
- [6] Yannilos H-G. The use of composite tube pedicle in the reconstruction of breast defect with subsequent cosmetic repair of the donor breast. *Plast Reconstr Surg* 1950;6(5):396–9.
- [7] Franco T. Axial flap from the inferior pole of the breast. *Ann Plast Surg* 1980;5(4):260–5.
- [8] Millard Jr D-R. Reconstruction mammoplasty using an economical flap from the opposite breast. *Ann Plast Surg* 1981;6(5):374–80.
- [9] Marshall D-R, Anstee E-J, Stapleton M-J. Post mastectomy breast reconstruction using a breast sharing technique. *Br J Plast Surg* 1981;34(4):426–30.
- [10] Marshall D-R. The contralateral breast flap in reconstruction of the breast and chest wall. *Ann Plast Surg* 1993;31(6):508–13.
- [11] Kalender V, Aydm H, Karabulut A-B, et al. Breast reconstruction with the internal mammary artery pedicled fasciocutaneous island flap: description of a new flap. *Plast Reconstr Surg* 2000;106(7):1494–8.
- [12] Schoeller T, Bauer T, Haug M, et al. A new contralateral split-breast flap for breast reconstruction and its salvage after complication: an alternative for select patients. *Ann Plast Surg* 2001;47(4):442–5.
- [13] Yu P, Roblin P, Chevray P. Internal mammary artery perforator (IMAP) flap for tracheostoma reconstruction. *Head Neck* 2006;28(8):723–9.
- [14] Neligan P-C, Gullane P-J, Vesely M, et al. The internal mammary artery perforator flap: new variation on an old theme. *Plast Reconstr Surg* 2007;119(3):891–3.
- [15] Vesely M-J, Murray D-J, Novak C-B, et al. The internal mammary artery perforator flap: an anatomical study and a case report. *Ann Plast Surg* 2007;58:156–61.
- [16] Paes E-C, Schellekens P-P, Hage J-J, et al. A cadaver study of the vascular territories of dominant and nondominant internal mammary artery perforators. *Ann Plast Surg* 2011;67(1):68–72.
- [17] Dian D, Drinovac V, Mylonas I, et al. Worldwide first successful splitting of the breast for a single-procedure reconstruction after mastectomy with maintaining the sensitivity. *Arch Gynecol Obstet* 2009;280(4):539–42.
- [18] Nakajima H, Maruyama Y, Koda E. The definition of vascular skin territories with prostaglandin E1: the anterior chest, abdomen and thigh-inguinal region. *Br J Plast Surg* 1981;34(3):258–63.
- [19] Schmidt M, Aszmann O-C, Beck H, et al. The anatomic basis of the internal mammary artery perforator flap: a cadaver study. *J Plast Reconstr Aesthet Surg* 2010;63(2):191–6.
- [20] Chang B-W, Luethke R, Berg W-A, et al. Two-dimensional color Doppler imaging for precision preoperative mapping and size determination of TRAM flap perforators. *Plast Reconstr Surg* 1994;93(1):197–200.

- [21] Rand R-P, Cramer M-M, Strandness D-E. Color-flow duplex scanning in the preoperative assessment of TRAM flap perforators: a report of 32 consecutive patients. *Plast Reconstr Surg* 1994;93(3):453–9.
- [22] Blondeel P-N, Beyens G, Verhaeghe R, et al. Doppler flowmetry in the planning of perforator flaps. *Br J Plast Surg* 1998;51(3):202–9.
- [23] Hamdi M, Blondeel P, Vanlanduyt K, et al. Algorithm in choosing recipient vessels for perforator free flap in breast reconstruction: the role of the internal mammary perforators. *Br J Plast Surg* 2004;57(3):258–65.
- [24] Dingwall J-A, Lord W. Jr. The fluorescein test in the management of tubed (pedicled) flaps. *Bull. Johns Hopkins Hosp.* 73:129-31 (1943). Quoted from Thorvaldsson SE. and Grabb WC.: The intravenous fluorescein test as a measure of skin flap viability. *Plast Reconstr Surg* 1974; 53(5):576-78.
- [25] Myers M-B, Brock D, Cohn I. Prevention of skin slough after radical mastectomy by the use of a vital dye to delineate devascularized skin. *Ann Surg* 1971;173:920–4.
- [26] Thorvaldsson S-E, Grabb W-C. The intravenous fluorescein test as a measure of skin flap viability. *Plast Reconstr Surg* 1974;53(5):576–8.
- [27] Singer R, Lewis C-M, Franklin J-D, et al. Fluorescein test for prediction of flap viability during breast reconstruction. *Plast Reconstr Surg* 1978;61(3):371–5.
- [28] Losken A, Styblo T-M, Schaefer T-G, et al. The use of fluorescein dye as a predictor of mastectomy skin flap viability following autologous tissue reconstruction. *Ann Plast Surg* 2008;61(1):24–9.