

Case Report

Solitary lower lumbar osteochondroma (spinous process of L3 involvement): a case report

Ebrahim Ghayem Hassankhani

Address: Department of Orthopedic and Spine Surgery, Imam Reza University Hospital, Ebnesina Street, Mashhad, 9187895356, Iran

Email: Ebrahim Ghayem Hassankhani - hasankhanie@mums.ac.ir

Published: 20 December 2009

Received: 20 October 2009

Cases Journal 2009, **2**:9359 doi:10.1186/1757-1626-2-9359

Accepted: 20 December 2009

This article is available from: <http://www.casesjournal.com/content/2/1/9359>

© 2009 Hassankhani; licensee BioMed Central Ltd.

This is an Open Access article distributed under the terms of the Creative Commons Attribution License (<http://creativecommons.org/licenses/by/2.0>), which permits unrestricted use, distribution, and reproduction in any medium, provided the original work is properly cited.

Abstract

Solitary osteochondromas, which are the most common benign bone tumors of long bones, are rarely found in the vertebral column. A 16-year-old female patient presented with a hard palpable mass at lower lumbar region like a congenital deformity. Plain radiography illustrated a well-defined solid mass arising from the posterior elements of the L3 and ruled out any congenital anomalies. A computed tomography scan further determined a mass that arose from the spinous process of L3. The tumor was excised en bloc through a posterior approach and histopathological examination verified the diagnosis of osteochondroma.

Osteochondromas are rarely found in the spine, when present in the spine, however, have a predilection for cervical or upper thoracic region arising usually from lamina of vertebrae and are rare in lumbosacral region and very rare at spinous process of the vertebrae.

We present a case of osteochondroma locates in lumbar region and spinous process of vertebrae with unusual presentation and was considered clinically as congenital lumbar kyphosis.

Introduction

Osteochondroma is the most common primary benign bone tumor. However, this tumor rarely involves the spine and even more rarely involves the lower lumbar region [1]. They represent 2% of all tumors and 2.6% of the benign tumors of the spine [2].

Presentation of these tumors in spine is usually circumscribed to the cervical and upper thoracic regions with few tumors presenting in the lumbosacral vertebrae [3-5].

In this report, the osteochondroma was located at the spinous process of L3.

Case presentation

A 16-year-old girl from Khorasan state of IRAN was referred to our spine clinic as a congenital lumbar kyphosis

with a palpable non tender mass in the midline of lower lumbar region which was noticed by her parents two years prior to presentation to our hospital (Figure 1).

The examination revealed a hard palpable mass at the lower lumbar region, like a gibbous deformity, without pain or tenderness and with a size approximately 5 × 4 cm. The lesion was not mobile. The overlying skin and the movements of the lumbar were normal. There was no neurological deficit.

His past medical history and family history for similar lesion was negative.

The initial plain radiographs were no diagnostic. Lumbosacral anteroposterior and lateral plain radiographs was taken again, illustrated a well - defined solid mass arising



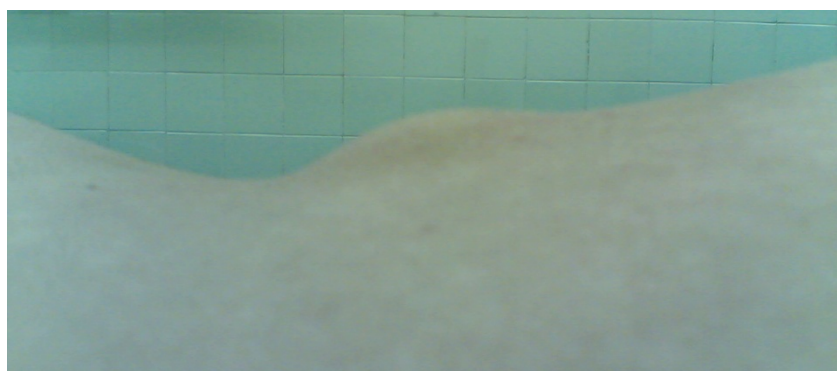

Figure 1
A 16 years old female with lower lumbar osteochondroma.

from the posterior elements of the L3 and rolled out any Congenital anomalies (Figure 2).

A computed tomography scan (CT) further determined a mass that arose from the spinous process of L3 (Figure 3, and Figure 4).

The tumor was excised en bloc through a posterior approach (Figure 5). Histopathological examination verified the diagnosis of osteochondroma. During 19 months follow-up, no recurrence was detected.



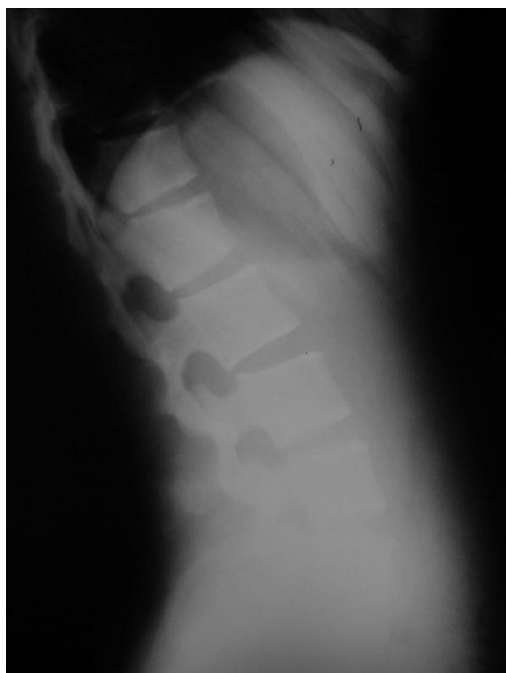

Figure 2
Lateral plain radiography of lumbar with L3 osteochondroma.

Discussion

Osteochondroma is more frequent in male and patients are usually under the age of 20 [3-5].

From 1-4% of osteochondromas involve the spine and are commonly included in the posterior elements of the vertebrae. Osteochondroma has a predilection for the cervical and upper thoracic regions and, as it is in our case, rarely involve Lumbosacral region of the spine [6].

As this case, a simple painless mass may be the only presenting symptom [7], but if located near neurologic or vascular structures, Cause cord, root and vascular compression that potentially is catastrophic [1,2,6,8]. Some cases of osteochondroma of the spine have been reported with radicular pain, Limitation of the motion and scoliosis [[1,2,6], and [9]].

In all of the reported cases, the localization of osteochondroms are the posterior arch of the vertebrae more commonly the lamina and involvement of the spinous process specially in lumbar region as this case is very rare and has not been reported [7].

Plain radiographs may be nondiagnostic in certain cases, and computed tomography scan is necessary for evaluating the origin, size and characteristic of the tumor [3,5]. In cases with neurologic symptoms, Magnetic resonance imaging is helpful for the demonstration of spinal cord or nerve root compression [10].

Osteochondromas that consist the largest portion of benign bone tumors, usually occur in the long bones and are rarely found in the spine when present in the spine, however, have a predilection for cervical or upper thoracic region arising usually from lamina of vertebrae. Therefore we presented an osteochondroma locate in Lumbar region and spinous process of vertebrae with unusual

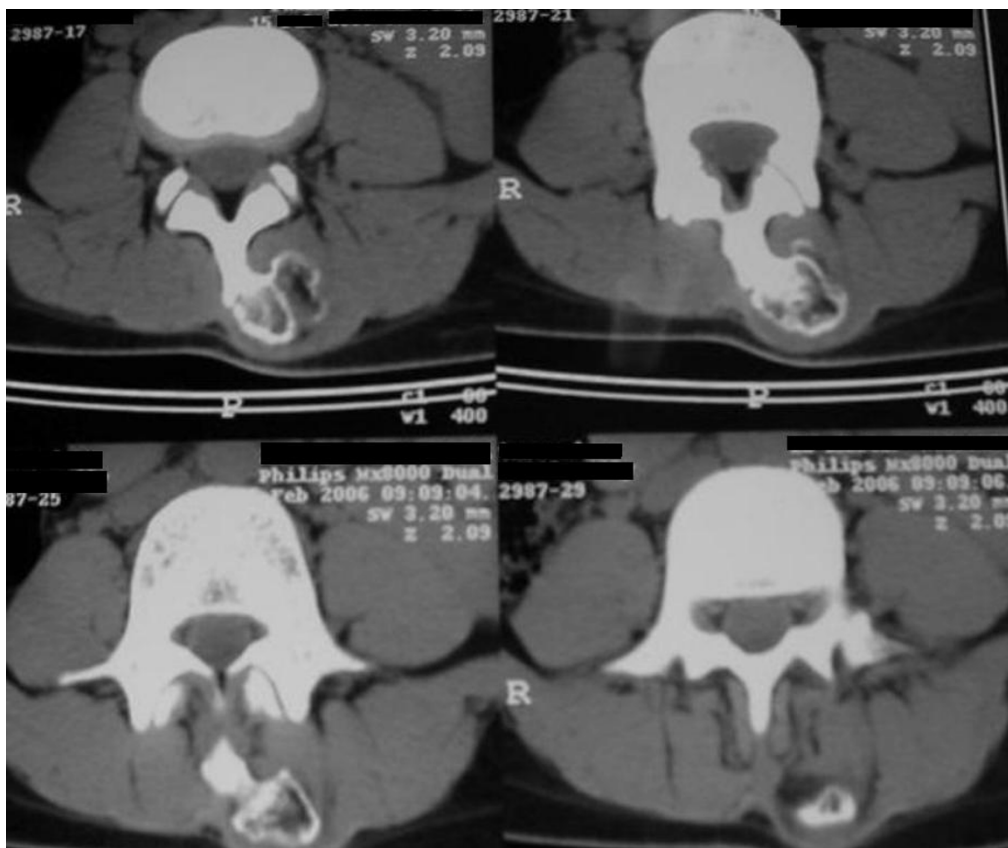

Figure 3
Axial view of C.T.S of L3 shows osteochondroma of spinous process.

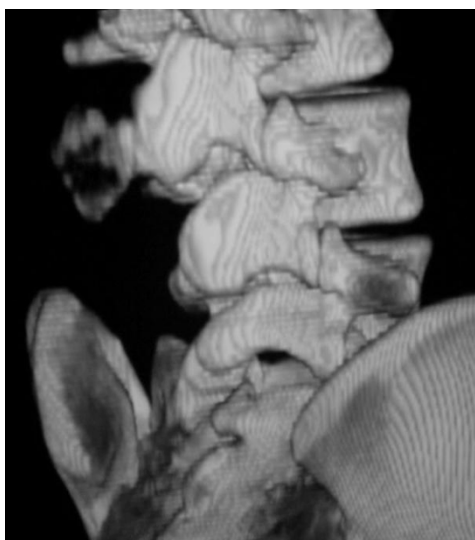

Figure 4
T.D.CTS of lower lumbar with osteochondroma of spinous process of L3.



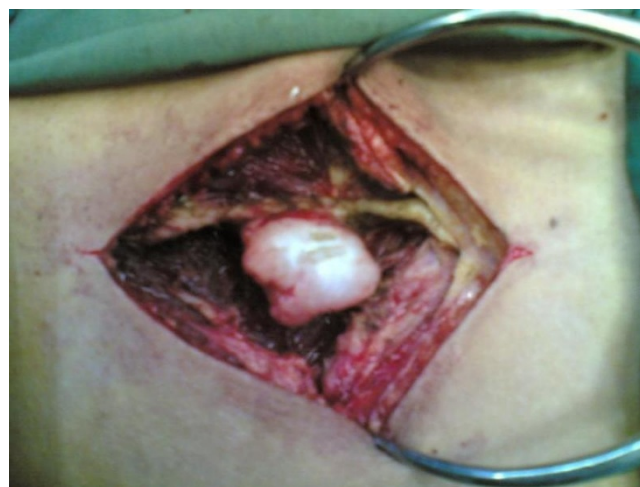

Figure 5
Intraoperative view of osteochondroma of L3 spinous process.

presentation was considered clinically as Lumbar kyphosis.

Consent

Written informed consent was obtained from the patient for publication of this case report and accompanying images. A copy of the written consent is available for review by the Editor-in-Chief of this journal.

Competing interests

The author declares that he has no competing interests.

References

1. Samartzis D, Marco RA: **Osteochondroma of the sacrum: A case report and review of the Literature.** *Spine* 2006, **31(13)**:e420-429.
2. Carrera JE, Castillo PA, Molina OM: **Lumbar Osteochondroma and radicular compression. A case report.** *Acta Orthop Men* 2007, **21(5)**:261-266.
3. Nejmi K, Ali D, Nebi Y: **A Giant cervical osteochondroma.** *Eur J Gen Med* 2005, **2(3)**:120-122.
4. Arasil E, Erdem A, Yuceer N: **Osteochondroma of the upper cervical spine: A case report.** *Spine* 1996, **21**:216-218.
5. Ratliff J, Voorhies R: **Osteochondroma of the C5 Lamina with cord compression: case report and review of the Literature.** *Spine* 2000, **25**:1293-1295.
6. Fiumara E, Scarabino T, Guglielmi G, Bisceglia M, D'Angelo V: **Osteochondroma of the L-5 vertebra: a rare cause of sciatic pain. Case report.** *J Neurosurg* 1999, **91(Suppl 2)**:219-222.
7. Silber JS, Mathur S, Ecker M: **A solitary osteochondroma of the pediatric spine: a case report and review of the literature.** *Am J Orthop* 2000, **29(9)**:711-714.
8. Woertler K, Lindner N, Gishenger G: **Osteochondroma: MR imaging of Tumor - related complications.** *Eur Radiol* 2000, **10**:832-840.
9. Jose Alcaraz MM, Izquierdo NE, Santonja GC: **Osteochondroma of the thoracic spine and scoliosis.** *Spine* 2001, **26(9)**:1082-1085.
10. Cirak B, Kerabulut N, Palaoglu S: **Cervical osteochondroma as a cause of spinal cord compression in a patient with hereditary multiple exostoses; computed tomography and Magnetic resonance imaging findings.** *Australas Radiol* 2002, **46**:309-311.

Publish with **BioMed Central** and every scientist can read your work free of charge

"BioMed Central will be the most significant development for disseminating the results of biomedical research in our lifetime."

Sir Paul Nurse, Cancer Research UK

Your research papers will be:

- available free of charge to the entire biomedical community
- peer reviewed and published immediately upon acceptance
- cited in PubMed and archived on PubMed Central
- yours — you keep the copyright

Submit your manuscript here:
http://www.biomedcentral.com/info/publishing_adv.asp

