

RESEARCH**Open Access**

Germline mutations in *RYR1* are associated with foetal akinesia deformation sequence/lethal multiple pterygium syndrome

Arthur B McKie^{1†}, Atif Alsaedi^{2†}, Julie Vogt^{3†}, Kyra E Stuurman^{4†}, Marjan M Weiss⁴, Hassan Shakeel¹, Louise Tee², Neil V Morgan², Peter G J Nikkels⁸, Gijs van Haaften⁶, Soo-Mi Park⁵, Jasper J van der Smagt⁶, Marianna Bugiani⁷ and Eamonn R Maher^{1,2,5,9*}

Abstract

Introduction: Foetal akinesia deformation sequence syndrome (FADS) is a genetically heterogeneous disorder characterised by the combination of foetal akinesia and developmental defects which may include pterygia (joint webbing). Traditionally multiple pterygium syndrome (MPS) has been divided into two forms: prenatally lethal (LMPS) and non-lethal Escobar type (EVMPS) types. Interestingly, FADS, LMPS and EVMPS may be allelic e.g. each of these phenotypes may result from mutations in the foetal acetylcholine receptor gamma subunit gene (*CHRNA3*). Many cases of FADS and MPS do not have a mutation in a known FADS/MPS gene and we undertook molecular genetic studies to identify novel causes of these phenotypes.

Results: After mapping a novel locus for FADS/LMPS to chromosome 19, we identified a homozygous null mutation in the *RYR1* gene in a consanguineous kindred with recurrent LMPS pregnancies. Resequencing of *RYR1* in a cohort of 66 unrelated probands with FADS/LMPS/EVMPS (36 with FADS/LMPS and 30 with EVMPS) revealed two additional homozygous mutations (in frame deletions). The overall frequency of *RYR1* mutations in probands with FADS/LMPS was 8.3%.

Conclusions: Our findings report, for the first time, a homozygous *RYR1* null mutation and expand the range of *RYR1*-related phenotypes to include early lethal FADS/LMPS. We suggest that *RYR1* mutation analysis should be performed in cases of severe FADS/LMPS even in the absence of specific histopathological indicators of *RYR1*-related disease.

Keywords: Multiple pterygium syndrome, Foetal akinesia, *RYR1* mutations, Myopathy

Introduction

Foetal akinesia deformation sequence syndrome (FADS) is characterised by a variable combination of foetal akinesia, prenatal growth restriction, developmental defects (including cleft palate, cryptorchidism, cystic hygroma, heart abnormalities, intestinal malrotation and lung hypoplasia), arthrogryposis and, in some cases, limb

ptyerygia, so that there is phenotypic overlap between FADS and severe cases of multiple pterygium syndrome (MPS) [1]. Clinically MPS can be divided into the severe lethal form (LMPS) and the milder non-lethal Escobar type (EVMPS). MPS is most commonly inherited as an autosomal recessive trait though autosomal dominant and X-linked cases are described [2-4]. Both MPS and FADS are genetically heterogeneous and although, in some cases, a diagnosis of a specific primary myopathy, metabolic or neurodevelopmental disorder can be made by clinical and pathological investigations, the underlying aetiology is unknown in the majority of cases [5]. Previously, we and others have reported that germline mutations in genes encoding specific components of the

* Correspondence: erm1000@medschl.cam.ac.uk

†Equal contributors

¹Department of Medical Genetics, University of Cambridge and NIHR Cambridge Biomedical Research Centre, Cambridge Biomedical Campus, Cambridge CB2 0QQ, UK

²Centre for Rare Diseases and Personalised Medicine, University of Birmingham, Edgbaston, Birmingham B15 2TT, UK

Full list of author information is available at the end of the article

acetylcholine receptor (AChR) complex at the neuromuscular junction may present with autosomal recessively inherited forms of FADS, LMPS and EVMPS [6,7]. Thus mutations in *CHRNA1* (which encodes the foetal gamma subunit of the acetylcholine receptor) have been associated with FADS, LMPS and EVMPS and mutations in genes that encode other subunits that make up the foetal acetylcholine receptor (*CHRNA1*, *CHRND*) or regulators of AChR function (e.g. *RAPSN* and *DOK7*) have been described in FADS/LMPS [8-10]. Interestingly, mutations in *CHRNA1*, *CHRND*, *RAPSN* and *DOK7* can also cause congenital myasthenia syndrome (CMS), a milder disorder that is characterised by muscle fatigability and, rarely, arthrogryposis [11-13].

Identification of the underlying genetic cause of FADS/MPS facilitates clinical management by providing (a) precise genetic diagnosis, (b) enabling accurate predictions of recurrence risk and prognosis and (c) allowing the possibility of prenatal diagnosis. However, FADS and MPS are genetically heterogeneous and in many cases mutations in acetylcholine receptor-related genes cannot be identified. In order to characterise potential genetic causes of FADS/MPS in such cases, we undertook molecular genetic investigations in cohorts of FADS, LMPS and EVMPS families that were enriched for autosomal recessively inherited forms of these disorders (i.e. enriched for parental consanguinity) and identified loss of function *RYR1* mutations as a cause of early lethal FADS/LMPS.

Material and methods

Patients

66 families with features of FADS/LMPS/EVMPS and no known underlying genetic cause were investigated. In 36 families their clinical phenotype was FADS/LMPS and in 30 the phenotype was EVMPS. Consanguinity was recorded in 48% of the FADS/LMPS families and 20% of the EVMPS families. All families gave informed consent, the study was approved by the South Birmingham Research Ethics Committee and performed in accordance with the ethical standards laid down in the 1964 Declaration of Helsinki [14].

Molecular genetic analysis

Linkage analysis

A genome-wide linkage scan was carried out using the Affymetrix 250 K Human SNP Array 5.0 on DNA from stored foetal material of two affected siblings from a consanguineous family affected with FADS/LMPS. This scan excluded linkage to known FADS/LMPS genes and an ~10 Mb prime candidate region on chromosome 19 was identified and further evaluated by typing the parents and DNA from three affected fetuses with microsatellite markers (details on request and see Figure 1A).

RYR1 sequencing

RYR1 gene sequencing was performed after amplification of all 106 coding exons. Initially, sequencing was performed on whole genome amplified DNA (Qiagen REPLI-g kits) and candidate variants were then confirmed on stock DNA samples. Flanking primers were designed from genomic sequence 20–80 nucleotides upstream or downstream from encoding exons. PCR products were sequenced in forward and reverse orientations using standard BigDye^R Terminator v3.1 cycle sequencing. Details of primer sequences are available on request. Sequence traces from each of the DNAs analysed was compared to the reference sequence from the ENSEMBL database (GRCh37: CM000681.1 - NM_000540; transcript ENST00000355481). The segregation of sequence variants was checked in other family members (when available) by BigDye^R Terminator v3.1 sequencing. Frequency information for *RYR1* variants was sought from the NHLBI Exome variant server [<http://evs.gs.washington.edu/EVS/>] if available and the prediction of possible effects of any amino acid substitution was achieved with the PolyPhen-2 tool [<http://genetics.bwh.harvard.edu/pph2/>].

Histopathological analysis

Histopathological analysis was performed on tissue obtained at autopsy from two fetuses of family MPS001 (12 + 6 and 14 + 0 weeks GA, respectively) and two age-matched controls (13 + 0 and 13 + 4 weeks GA, respectively) retrieved from the autopsy archive of the VU University Medical Center, Amsterdam, The Netherlands. sixum thick formalin-fixed paraffin-embedded tissue sections were processed according to standard protocols [15]. Histochemical staining included Hematoxylin & Eosin, Gomori trichrome and alizarin red S for calcium. After heat-induced antigen retrieval in 0.01 M citrate buffer (pH6), immunohistochemical staining was performed with antibodies against desmin (Abcam, 1:500), myosin heavy chain slow (Abcam, 1:100), active caspase 3 (Dako, 1:500), CD3 (Dako, 1:250), CD20 (Dako, 1:50) and CD45 (Dako, 1:100). Immunoreactivity was detected with 3,3'-diaminobenzidine as chromogen. Tissue sections were photographed using a Leica DM6000B microscope (Leica Microsystems). Omitting primary antibodies yielded no significant staining.

Ultrastructural analysis was performed on muscle tissue retrieved from formalin fixed material. The tissue was deparaffinised in xylene (60 minutes at 70°C), rehydrated, fixed with 2% glutaraldehyde in 0.1 M sodium cacodylate buffer (pH 7.4), post-fixed in 2% osmium tetroxide and embedded in epoxy resin. Ultrathin sections were stained with uranyl acetate and lead citrate and viewed in a FEI Technai 12 electron microscope.

The pictures were acquired as TIFF files and images were optimized for brightness and contrast using Photoshop, version 7.0 (Adobe systems, San Jose, CA).

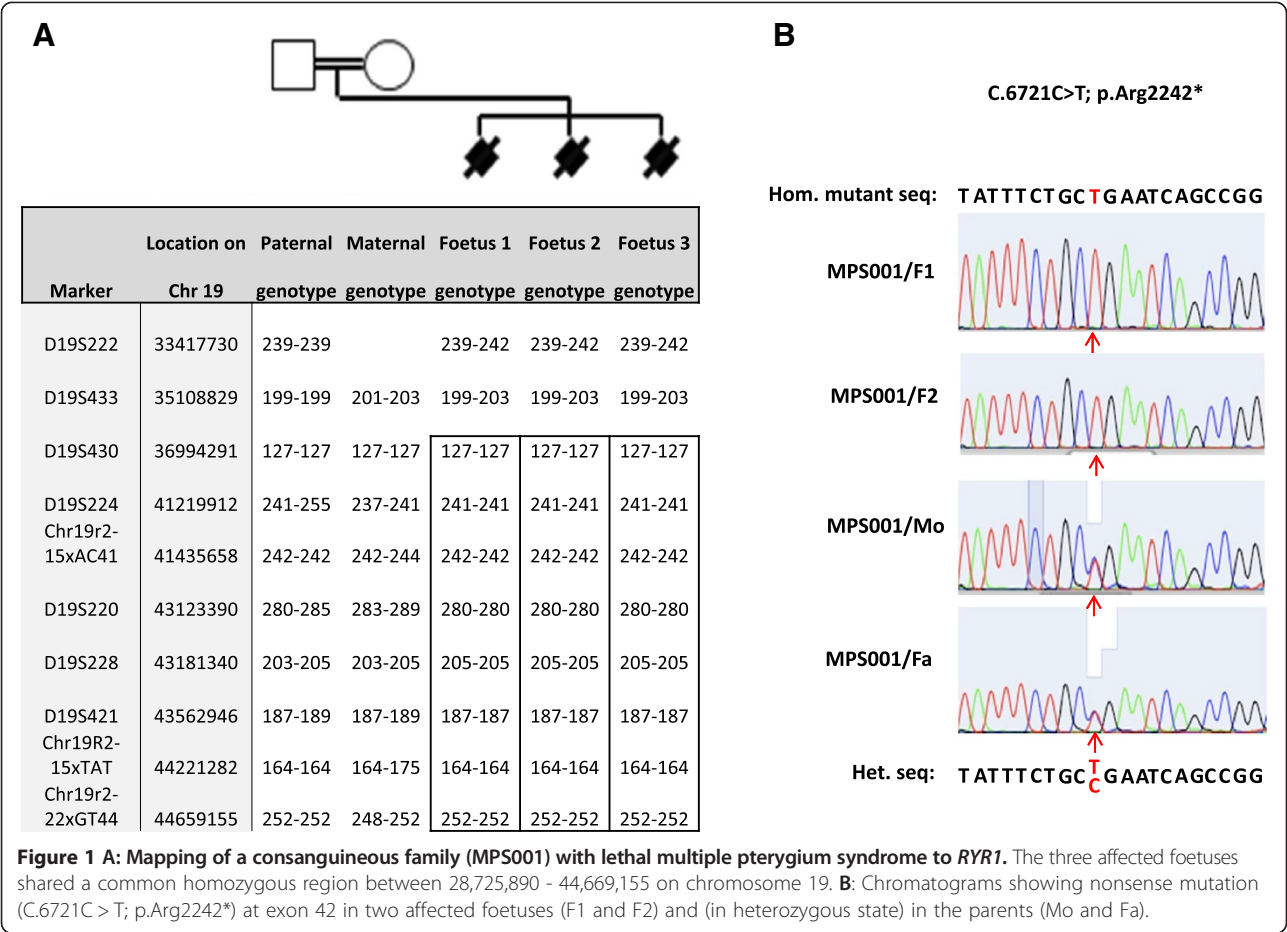

Table 1 Clinical features of 66 probands in which *RYR1* mutation analysis was performed

Family number	Phenotype	Ethnicity	Consang.
MPS001	LMPS	White	Y
MPS002	LMPS	South Asian	Y
MPS003	LMPS	Middle Eastern	Y
MPS004	LMPS	South Asian	Y
MPS005	LMPS	South Asian	Y
MPS006	LMPS	South Asian	Y
MPS007	LMPS	Not available	N
MPS008	LMPS	White	N
MPS009	LMPS	White	N
MPS010	FADS	Middle Eastern	Y
MPS011	LMPS	Not recorded	Y
MPS012	LMPS	North African	Y
MPS013	LMPS	White	N
MPS014	LMPS	South Asian	Y
MPS015	LMPS	White	N
MPS016	LMPS	Not available	Y
MPS017	LMPS	North African	Y
MPS018	FADS	White	N
MPS019	LMPS	White	N
MPS020	LMPS	White	N
MPS021	LMPS	South Asian	Y
MPS022	FADS	Middle Eastern	Y
MPS023	LMPS	Middle Eastern	Y
MPS024	LMPS	White	N
MPS025	FADS	Mixed race	N
MPS026	FADS	White	N
MPS027	LMPS	Not available	Y
MPS028	LMPS	Not available	N
MPS029	FADS/LMPS	Not available	N
MPS030	FADS/LMPS	Not available	N
MPS031	LMPS	White	N
MPS032	LMPS	White	N
MPS033	LMPS	White	N
MPS034	EVMPs	Not available	Y
MPS035	EVMPs	South Asian	Y
MPS036	EVMPs	White	N
MPS037	EVMPs	Not available	N
MPS038	EVMPs	White	N
MPS039	EVMPs	White	N
MPS040	EVMPs	White	N
MPS041	EVMPs	White	N
MPS042	EVMPs	White	N
MPS043	EVMPs	South Asian	N

Table 1 Clinical features of 66 probands in which *RYR1* mutation analysis was performed (Continued)

MPS044	EVMPs	South American	N
MPS045	EVMPs	South Asian	Y
MPS046	EVMPs	South Asian	Y
MPS047	EVMPs	White	N
MPS048	EVMPs	African	Y
MPS049	EVMPs	Not available	N
MPS050	EVMPs	White	N
MPS051	EVMPs	White	N
MPS052	EVMPs	White	N
MPS053	EVMPs	White	Y
MPS054	EVMPs	White	N
MPS055	EVMPs	White	N
MPS056	EVMPs	White	N
MPS057	EVMPs	South American	N
MPS058	EVMPs	White	N
MPS059	EVMPs	African	N
MPS060	EVMPs	White	N
MPS061	EVMPs	White	N
MPS062	EVMPs	White	N
MPS063	EVMPs	White	N
MPS064	LMPS	Middle Eastern	?
MPS065	LMPS	White	N
MPS066	LMPS	North African	Y

Clinical phenotype (FADS = Foetal Akinesia Deformation Sequence, LMPS = Lethal Multiple Pterygium Syndrome; EVMPs = Escobar Variant Multiple Pterygium Syndrome), ethnic origin and presence of parental consanguinity is recorded).

(data not shown). The *RYR1* c.6721C > T mutation was previously detected (rs200563280), in the heterozygous state in 1 of 6503 individuals genotypes listed in the exome variant server (<http://evs.gs.washington.edu/EVS>) (no homozygous genotypes were detected at an average read depth of 49). In order to assess the potential role of recessive *RYR1* mutations in FADS, and/or MPS we proceeded to screen a further 66 probands for germline *RYR1* variants. Two further potential candidate homozygous mutations were detected, a novel in-frame deletion of 27 nucleotides (NM_000540.2(*RYR1*): c.2097_2123del p.(Glu699_Gly707-del)) and an in-frame deletion of 3 nucleotides c.7043del-GAG p.(Glu2347del) (rs121918596)) (see Table 3). Each of the candidate mutations were detected in the homozygous state in individuals with FADS/MPS.

Clinical and molecular genetic analysis in MPS002 family

A novel in-frame deletion of 27 nucleotides (NM_000540.2(*RYR1*):c.2097_2123del p.(Glu699_Gly707del)) was detected in Family MPS002 of Pakistani origin (Figure 2A).

The family presented at eighteen weeks of pregnancy with a female foetus with bilateral talipes and fixed flexion

Marker	Genomic position	Source
D19S222	Chr.19-28,725,890-28,726,217 bp	http://rgd.mcg.edu/rgdweb/report/marker/main.html?id=1341900
D19S433	Doesn't map to Chr.19 assembly	http://rgd.mcg.edu/rgdweb/report/marker/main.html?id=1298168
D19S430	Chr.19-32,302,451-32,302,741 bp	http://rgd.mcg.edu/rgdweb/report/marker/main.html?id=1657125
D19S224	Chr.19-35,493,932-35,494,196 bp	http://rgd.mcg.edu/rgdweb/report/marker/main.html?id=1336138
Chr19r2-15xAC41	Chr.19-41,435,658-43,123,394	ftp://ftp.broad.mit.edu/pub/human_STS_releases/
D19S220	cHR.19-34,8798,595-34,879,871 BP	http://rgd.mcg.edu/rgdweb/search/markers.html?term=D19S220&speciesType=1
D19S228	Chr.19-34,937,645-34,937,798 bp	http://rgd.mcg.edu/rgdweb/report/marker/main.html?id=1338234
D19S421	Chr.19-38,871,106-38,871,460 bp	http://rgd.mcg.edu/rgdweb/report/marker/main.html?id=1337182
Chr19R2-15xTAT	Chr.19-44,221,282-44,669,155	ftp://ftp.broad.mit.edu/pub/human_STS_releases/
Chr19r2-22xGT44	Chr.19-44,221,282-44,669,155	ftp://ftp.broad.mit.edu/pub/human_STS_releases/

This candidate *RYR1* c.2097_2123del mutation was present in a homozygous state in two affected fetuses and was found to be heterozygous in both parents. The in-frame deletion was predicted to result in a missense substitution (p.(Glu699Asp)) followed by a deletion of 9 amino acids (GlyTrpGlyGlyAsnGlyValGlyAsp) from the SPRY2 domain of the *RYR1* gene product. All 9 of these deleted amino acids were conserved in vertebrate *RYR1* orthologues including zebrafish and 6 of 9 amino acids were conserved in *C.elegans* (see Figure 2A).

In a consanguineous family (MPS003) with LMPS, a homozygous in-frame deletion (NM 000540.2(RYR1):

The karyotype was normal. *CHRNA1*, *CHRNA1*, *CHRNA1*, *CHRNA1*, *CHRNA1* and *DOK7* analysis was normal. Subsequently a fourth pregnancy of a male foetus was terminated at 21 + 3 weeks of pregnancy because of evidence of foetal akinesia. On examination of the foetus no growth restriction was noted. There was a cystic

Family ID	DNA change	Protein change	Genotype	Segregation in family?
MPS001	c.6721C > T	p.Arg2241 ^{STOP}	Homozygous	Yes
MPS002	c.2097_2123del	p.(Glu699_Gly707del)	Homozygous	Yes
MPS003	c.7043delGAG	p.(Glu2347del))	Homozygous	Yes



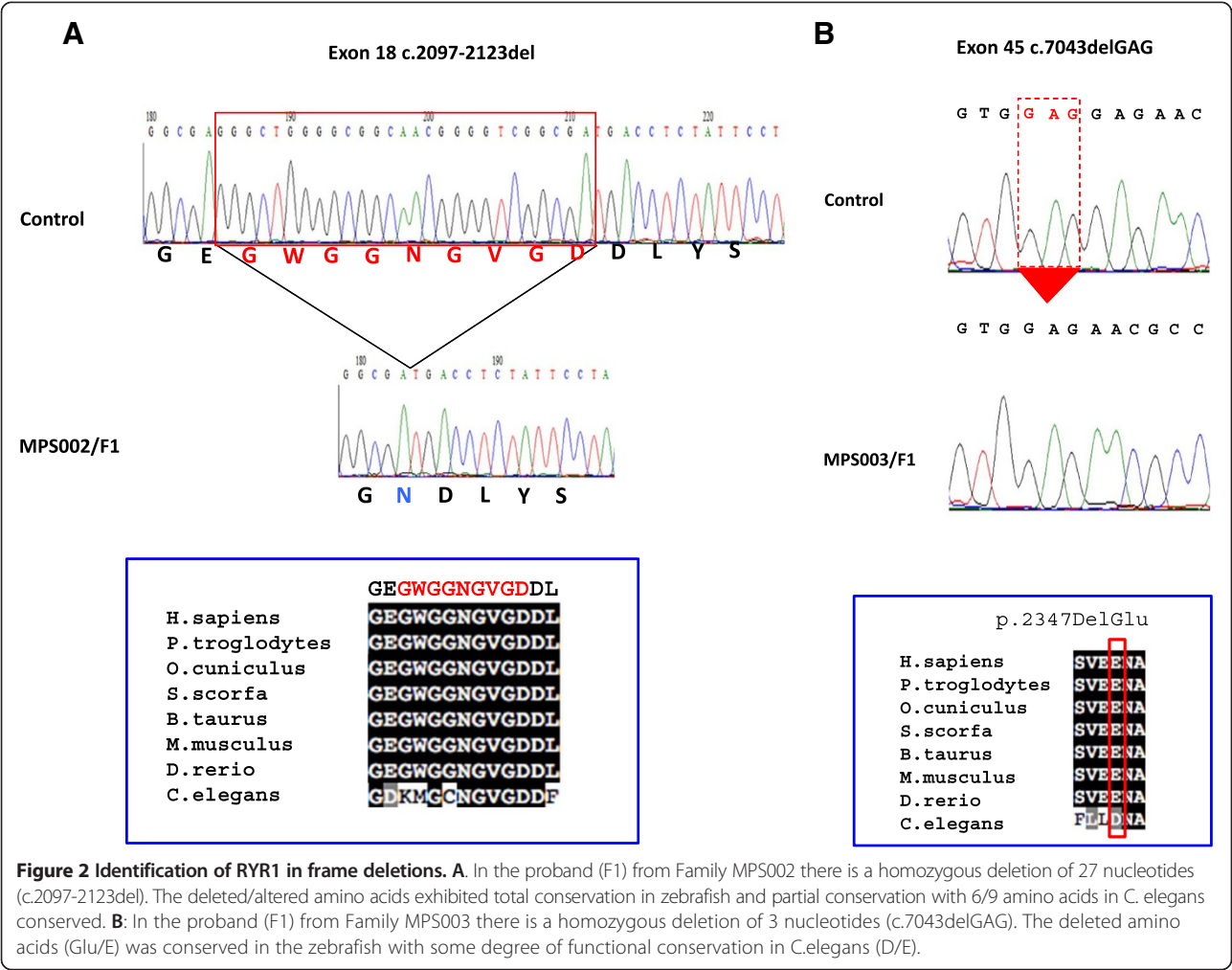

hygroma. The foetus had downslanting palpebral fissures, a broad nasal bridge, a small mouth with a high arched palate. There were contractures of the large and small joints with webbing of the axillae, elbows, hips and knees with pronounced kyphosis, 11 pairs of ribs, but no other bony abnormalities on radiography.

The foetus had lung hypoplasia and there was a small atrial septal defect. There were no abnormalities of the brain or spinal cord. Skeletal muscle microscopy showed increased fibre disproportion. Immunohistology of the structural proteins (alpha-actin, dystrophin 1,2 and 3, alpha, beta, delta, and gamma sarcoglycan, alpha and beta dystroglycan, dysferlin, caveolin-3, merosin laminin alpha-2 chain, merosin M-chain, myosin heavy chain and spectrin-1) did not identify the pathogenesis of the myopathy (data not shown). It was concluded that the foetus had a non specific myopathy. The couple had one miscarriage and they had an older daughter with a severe undiagnosed metabolic disorder. There were no instances of malignant hyperthermia in the family and the mother had general anaesthesia on several occasions without any

problems. The *RYR1* c.7043delGAG candidate mutation was present in both parents in the heterozygous state and there were no other relatives available for analysis. The c.7043delGAG deletion is predicted to result in loss of a glutamic acid residue at codon 2347 in the MHS/CCD hotspot region 2 of the *RYR1* gene product (Figure 4). This residue is conserved in zebrafish and although the amino acid sequence around this residue is divergent in *C. elegans*, the glutamic acid is conserved. Polymorphic variation at codon 2347 was not present in >13,000 *RYR1* alleles reported on the exome variant server (<http://evs.gs.washington.edu/EVS>), but the c.7043delGAG deletion was previously described, in the heterozygous state, in affected members (total 5 cases) of two unrelated families that presented with malignant hyperthermia [16].

Histopathological studies

Family MPS001

Histopathological analysis was performed on intercostal skeletal muscle from the two foetuses of family MPS001 and two age-matched controls, as this was the only

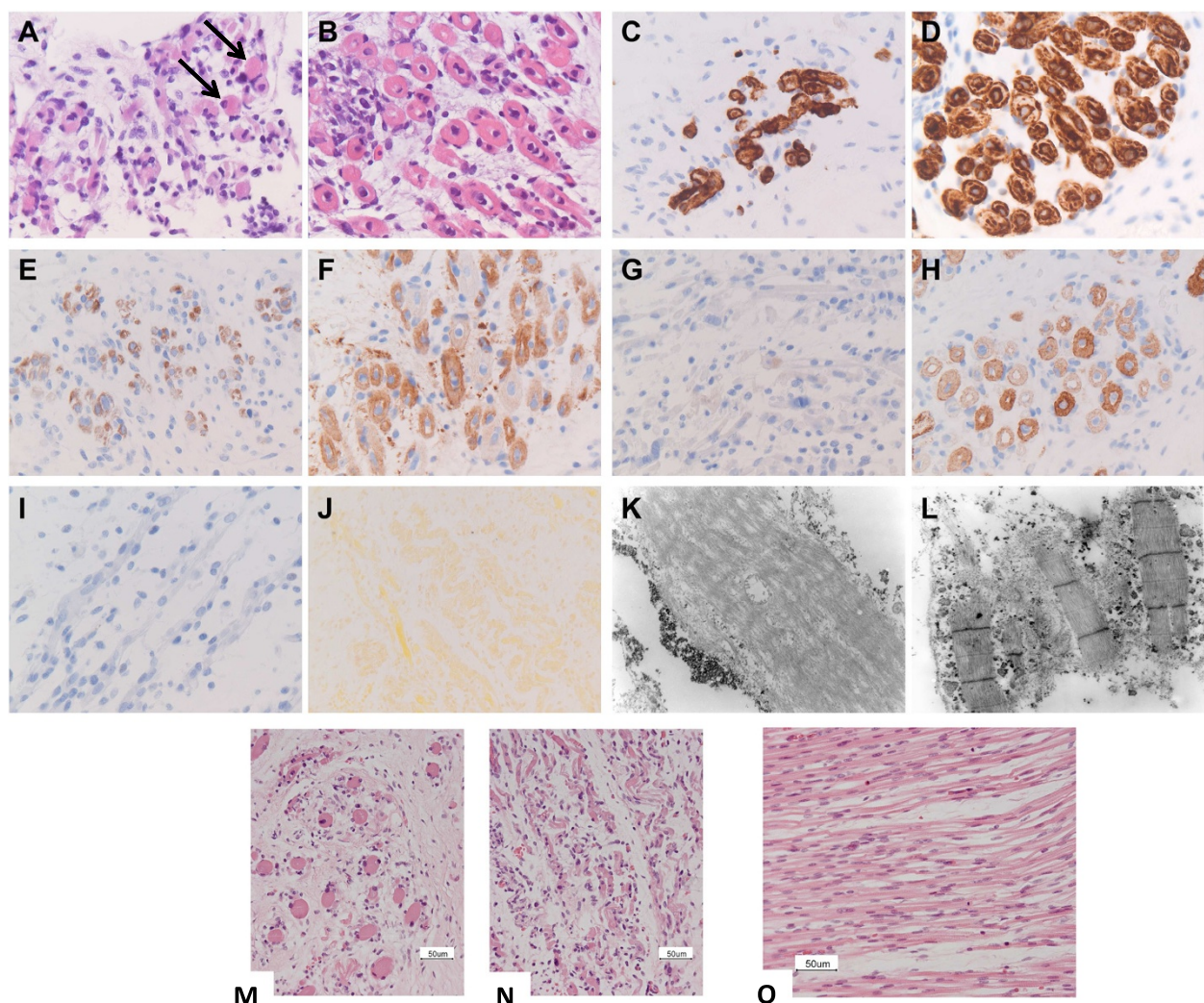

Figure 3 MPS001: Histological and ultrastructural findings in *RYR1*-mutant fetal skeletal muscle. (A,B) Hematoxylin & Eosin stain shows increased fiber size variability in the *RYR1*-mutant muscle (A, foetus F1) compared to an age-matched control (B). Some *RYR1*-mutant fibres have intensely eosinophilic cytoplasm (A, arrows). The nuclei are localized centrally in all fibres, compatible with the gestational age. The perinuclear clear halo present in many fibres is an artefact due to formalin fixation. (C,D) Labelling against desmin reveals a similar pattern of immunoreactivity and no evident core-like structures in both *RYR1*-mutant (C, foetus F1) and control tissue (D). (E-H) Labelling against the myosin heavy chain fast (E,F) and slow (G,H) shows that the numbers of myosin fast-positive type II fibres is comparable between the patient (E, foetus F2) and the control (F), whereas myosin slow-positive type I fibres are markedly reduced in *RYR1*-mutant (G, foetus F2) compared to control muscle (H). (I) Labelling for active caspase 3 is negative, excluding apoptosis, also in atrophic *RYR1*-mutant muscle fibres (foetus F2). (J) Alizarin red S staining shows no detectable accumulation of calcium inside the *RYR1*-mutant muscle fibres (foetus F1). (K,L) Ultrastructural analysis reveals profound myofibrillar disarray with disappearance of the Z-bands in the *RYR1*-mutant muscle fibres (K, foetus F2). By contrast, Z-bands are easily detected in control tissue (L). Magnifications: (A-J) 400x; K,L 30000x. (Lower panels): histological findings in *RYR1*-mutant (Family MPS003) foetal skeletal muscle, GA 23 weeks. (M,N) Hematoxylin & Eosin stain of formalin fixed and paraffin embedded psoas muscle shows loss of fibres with increased fibre size variability and mild fibrosis in the *RyR1*-mutant muscle (M,N) compared to an age-matched control (O).

tissue available for both patients. Quantitative histological examination showed marked structural abnormalities in the *RYR1*-mutant skeletal muscle, including fibre loss, increased fibre size variability and increased endomysial spacing with fibrosis (Figure 3A,B). In agreement with the gestational age, muscle fibres of both patients and controls contained centrally positioned nuclei. Sparse muscle fibres with intense eosinophilic cytoplasm were detected in the

patients, but not in the controls (Figure 3A,B) which was not due to calcium accumulation (Figure 3J). Staining against desmin, an intermediate filament protein typically expressed in muscle tissue, revealed no core-like structures (Figure 3C,D). Fibre type distribution, assessed by staining against the slow and fast myosin heavy chain, showed a marked reduction of myosin slow immunoreactivity, suggesting preferential hypotrophy of type I fibres



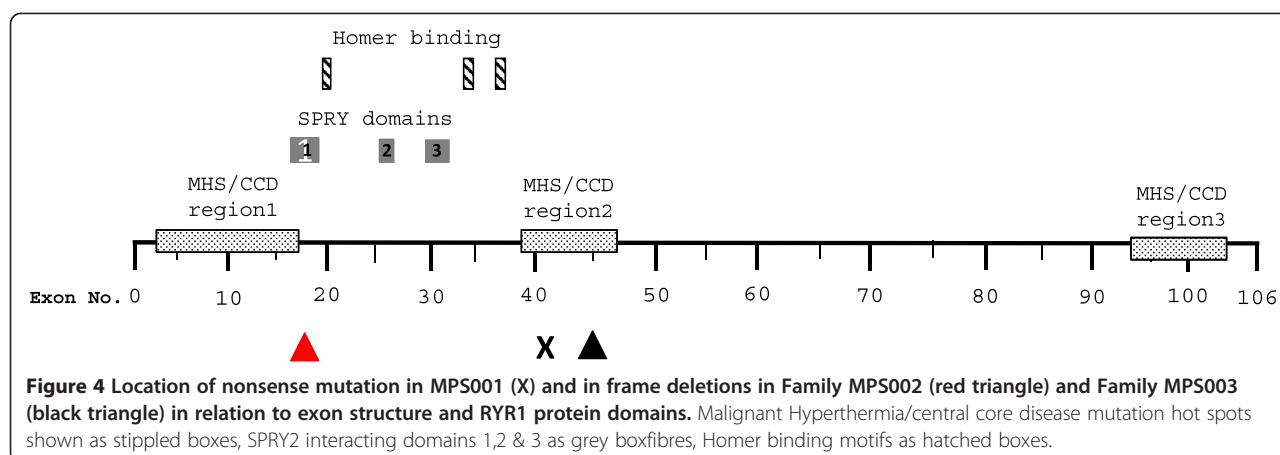

(Figure 3E-H). Labelling for active caspase 3 excluded apoptotic loss of muscle fibres (Figure 3I). Ultrastructural analysis demonstrated hypotrophy with profound myofibrillar disarray and Z-disc loss (Figure 3K,L). Analysis of the spinal cord showed no loss of motor neurons or other pathological signs in the anterior horns and most proximal segments of the motor nerves, supporting the myogenic nature of the histological and ultrastructural findings.

Family MPS003

The muscle appearance was striking but non-specific. There was variation in myofibre size with larger hyalinised rounded fibres and smaller rounded atrophic fibres with an apparent increase in fibrous tissue. Fast and slow myosin heavy chains were co-expressed in a proportion of foetal myofibres. Occasional scattered chronic inflammatory cells were confirmed on CD3 and CD20 staining. Additional CD45 staining was interpreted as non-specific. Gomori trichrome staining was negative for nemaline rods and ragged red fibres. The couple had a previous intra-uterine death at 23 weeks of gestation of a similarly affected male foetus (Figure 3M-O).

Discussion

After undertaking genetic linkage studies in a consanguineous family with recurrent FADS/LMPS we mapped a large candidate autozygous region to chromosome 19 and then proceeded to identify a homozygous nonsense mutation in the ryanodine receptor 1 (*RYR1*) gene. *RYR1* encodes the largest known ion channel and the 2.3 MDa homotetrameric ryanodine receptor 1 structure is formed from the 565 kDa *RYR1* component proteins. Though the large size (15.3 kb coding sequence in 106 exons) of the *RYR1* gene makes mutation analysis challenging, *RYR1* mutations have previously been described in a variety of human disease phenotypes. Thus initially *RYR1* mutations were described in individuals susceptible to malignant

hyperthermia (MHS) [17,18]. *RYR1* mutations associated with MHS are typically heterozygous missense substitutions [19-21]. Subsequently *RYR1* mutations were described in the context of a variety of histological subtypes of congenital myopathies including central core disease, minicore/centronuclear myopathy with external ophthalmoplegia, centronuclear myopathy and congenital fibre-type disproportion [22-24]. Both dominant and recessive forms of *RYR1*-related congenital myopathies have been described and genotype-phenotype correlations have provided insights into likely clinical-functional relationships. Thus, in a large cohort of *RYR1*-associated myopathies, dominant mutations tended to be associated with milder phenotypes whereas recessively inherited cases had an earlier onset and a more severe course [25-27]. In addition, though the age at presentation of recessive *RYR1* myopathies is variable, in a recent series all presented before age 10 years. Whereas *RYR1* mutations in dominantly inherited disease tend to cluster in specific protein domains e.g. C-terminal region (amino acids 4,550-4,940) in central core disease and N-terminal regions (amino acids 35-614 and 2,163-2,458) with MHS, recessively inherited mutations are widely distributed throughout the protein [25,27]. Typically the mutations found in patients with recessively inherited *RYR1*-myopathies are a combination of null mutation with a missense mutation, though two missense mutations can occur. Thus in a series of 118 patients with *RYR1*-related recessively inherited myopathies from four recent reports [25,27-30], 61.5% of the cases had a truncating/in frame deletion/splice site mutation in combination with a missense mutation and 38.1% harboured two missense mutations. It is therefore striking that we identified a homozygous null mutation in affected individuals from Family MPS001. This observation is consistent with (a) our previous observation for *RAPSN* that homozygosity for a null mutation can cause FADS/LMPS other

mutation combinations with only a single null mutation can cause a milder phenotype, (b) that mice homozygous for a *Ryr1* mutation die in the perinatal period with gross abnormalities of skeletal muscle [31] and (c) a history of foetal akinesia may be found with early onset autosomal recessive RYR1-related congenital myopathies [25]. In addition, Romero et al. [32] reported seven fetuses/infants from six unrelated families affected by central core disease in whom there was a history of foetal akinesia [33]. Four cases from three families were found to harbour *RYR1* mutations: three cases (from two families) were compound heterozygotes for *RYR1* missense mutations and in one case only a heterozygous missense mutation was detected. Three of the four cases presented at birth and though in one case the foetus died at 32 weeks gestation (following termination of pregnancy after a previously affected sibling). Thus the phenotype in these cases was less severe than we observed and our findings demonstrate that the association between *RYR1* mutations and foetal akinesia extends to severe early onset lethal FADS and that histopathological evidence of central core disease is not a prerequisite for molecular investigation of *RYR1* in foetal akinesia.

The overall frequency of *RYR1*-related disease in our FADS/LMPS/EVMPs cohort was 4.5% (3/66; 95% CI: 0 to 9.5%) and 8.3% (3/36; 95% CI 0 to 19.5%) in our FADS/LMPS cohort. The case for pathogenicity of the two in frame deletions is supported by their absence from large repositories of genetic variation in control individuals, segregation with disease within the relevant families and evolutionary conservation of the mutated/deleted amino acid residues. RYR1 is a key component of the excitation-coupling process in skeletal muscle such that opening of RYR1 channels result in release of Ca^{2+} from the sarcoplasmic reticulum and initiation of muscle contraction. The novel in-frame deletion of 27 nucleotides (c.2097_2123del p.(Glu699_Gly707del)) detected in Family MPS002 is predicted to result in a missense substitution (p.E699N) followed by a deletion of 9 amino acids (GWGGNGVGD) within the SPRY2 predicted protein-protein interaction motif [32] (highlighted in Figure 4). Previously missense substitutions within or adjacent to this deletion (c.2113G > C; p.Gly705Arg and p.Asp708Asn) have been reported in recessively inherited myopathies [25]. The exon 45 in-frame deletion (c.7043delGAG) identified in Family MPS003 was predicted to result in loss of a glutamic acid residue at codon 2347. A missense mutation at a nearby residue (p.Arg2355Trp) has been reported in both dominantly and recessively inherited myopathies [20] and it is interesting that this deletion was previously described in the heterozygous state, in two unrelated families with malignant hyperthermia [34]. p.Glu2347 is contained within the MHS/CCD mutation hotspot in N-terminal region 2 (stippled box Figure 4),

[16]. Though no history of malignant hyperthermia syndrome was reported in Family MPS003, incomplete penetrance is well recognised in malignant hyperthermia and mutation carriers may not have been exposed to trigger events.

Though our findings establish recessive *RYR1* mutations as a cause FADS/LMPS, further work is required to fully establish the frequency of *RYR1* mutations in FADS/LMPS cohorts and to address how novel missense or in-frame deletions/insertions might be reliably interpreted in a clinical diagnostic setting. In a recent review of congenital myopathies treated at a single referral centre, a genetic diagnosis was established in two-thirds of cases and almost 60% of those with a genetic diagnosis had a *RYR1*-related myopathy [27]. Our findings suggest that RYR1-related neuromuscular disease may be a significant cause of FADS/LMPS. Though recessively inherited RYR1-related myopathies have been associated with certain histopathological subtypes such as minicore, centronuclear and congenital fibre-type disproportion myopathies, RYR1 mutations may be associated with other histological subtypes or only nonspecific myopathic features [27]. Extrapolating from these observations, we suggest that, in cases of FADS/LMPS, *RYR1* mutation should be performed as part of a multigene diagnostic strategy (e.g. by second generation sequencing analysis) rather than being specifically targeted to cases with histopathological features that are considered characteristic of a *RYR1*-associated myopathy. The identification of *RYR1* mutations as a cause of familial LMPS/foetal akinesia enables accurate reproductive risk prediction and reproductive options including prenatal diagnosis and pre-implantation diagnosis but also might lead to the identification of relatives at risk of malignant hyperthermia.

Abbreviations

RYR1: Ryanodine Receptor 1 (skeletal); MPS: Multiple Pterygium Syndrome; FADS: Foetal Akinesia Deformation Sequence; LMPS: Lethal Multiple Pterygium Syndrome; EVMPs: Escobar-type Multiple Pterygium Syndrome; AChR: Acetylcholine Receptor; CHRNG: Cholinergic Receptor Nicotinic Gamma subunit; CHRNA1: Cholinergic Receptor Nicotinic Alpha1 subunit; CHRND: Cholinergic Receptor Nicotinic Delta subunit; RAPSN: Receptor Associated Protein of the Synapse; DOK7: Docking Protein 7; CMS: Congenital Myasthenic Syndrome; MHS: Malignant Hyperthermia Susceptibility; CCD: Central Core Disease.

Competing interests

The authors declare that they have no competing interests.

Authors' information

Arthur B McKie, Atif Al-Saedi, Julie Vogt, Kyra E Stuurman joint first authorship.

Acknowledgements

We thank NewLife and the NIHR Cambridge Biomedical Research Centre for financial support, and we thank the families and referring clinicians for their help with this research.

Author details

¹Department of Medical Genetics, University of Cambridge and NIHR Cambridge Biomedical Research Centre, Cambridge Biomedical Campus,

Cambridge CB2 0QQ, UK. ²Centre for Rare Diseases and Personalised Medicine, University of Birmingham, Edgbaston, Birmingham B15 2TT, UK. ³West Midlands Regional Genetics Service, Birmingham Women's Hospital, Birmingham B15 2TG, UK. ⁴Department of Clinical Genetics, VU University Medical Center, Amsterdam, The Netherlands. ⁵Department of Clinical Genetics, Addenbrooke's Treatment Centre, Cambridge University Hospitals NHS Foundation Trust, Hills Road, Cambridge CB2 0QQ, UK. ⁶Department of Medical Genetics, University Medical Center Utrecht, University of Utrecht, Utrecht, The Netherlands. ⁷Department of Pathology, VU University Medical Center, Amsterdam, the Netherlands. ⁸Department of Pathology, University Medical Center Utrecht, Utrecht, The Netherlands. ⁹Department of Medical Genetics, School of Clinical Medicine, University of Cambridge, Addenbrooke's Treatment Centre, Cambridge Biomedical Campus, Box 238, Cambridge CB2 0QQ, United Kingdom.

Received: 13 August 2014 Accepted: 6 October 2014

Published online: 05 December 2014

References

- Hall JG, Reed SD, Rosenbaum KN, Gershanik J, Chen H, KM W, Limb (1982) pterygium syndromes: a review and report of eleven patients. *Am J Hum Genet* 12:377–379
- McKeown CM, Harris R (1988) An autosomal dominant multiple pterygium syndrome. *J Med Genet* 25:96–103
- Prontera P, Sensi A, Merlo L, Garani G, Cocchi G, E C (2006) Familial occurrence of multiple pterygium syndrome: expression in a heterozygote of the recessive form or variability of the dominant form? *Am J Med Genet A* 140:2227–2230
- Tolmie JL, Patrick A, JR Y (1987) A lethal multiple pterygium syndrome with apparent X-linked recessive inheritance. *Am J Med Genet A* 27:913–919
- Cox PM, Brueton LA, Bjelogrić P, Pomroy P, CA S (2003) Diversity of neuromuscular pathology in lethal multiple pterygium syndrome. *Pediatr Dev Pathol* 6:59–68
- Hoffmann K, Muller JS, Stricker S, Megarbane A, Rajab A, Lindner TH, Cohen M, Chouery E, Adaimy L, Ghanem I, Delague V, Boltshauser E, Talim B, Horvath R, Robinson PN, Lochmuller H, Hubner C, S M (2006) Escobar syndrome is a prenatal myasthenia caused by disruption of the acetylcholine receptor fetal gamma subunit. *Am J Hum Genet* 79:303–312
- Morgan NV, Brueton LA, Cox P, greally MT, Tolmie J, Pasha S, Aligianis IA, van Bokhoven H, Marton T, Al-Gazali L, Morton JEV, Oley C, Johnson CA, Trembath RC, Brunner HG ERM (2006) Mutations in the embryonal subunit of the acetylcholine receptor (CHRNA1) cause lethal and Escobar variants of multiple pterygium syndrome. *Am J Hum Genet* 79:390–395
- Michalk A, Stricker S, Becker J, Rupps R, Pantzar T, Miertus J, Botta G, Naretto VG, Janetzki C, Yaqoob N, Ott CE, Seelow D, Wiczkorek D, Fiebig B, Wirth B, Hoopmann M, Walther M, Körber F, Blankenburg M, Mundlos S, Heller R, K H (2008) Acetylcholine receptor pathway mutations explain the fetal akinesia deformation sequence. *Am J Hum Genet* 82:464–476
- Vogt J, Harrison BJ, Spearman H, Cossins J, Vermeer S, ten Cate LN, Morgan NV, Beeson D, ER M (2008) Mutation analysis of CHRNA1, CHRNB1, CHRND, and RAPSN genes in multiple pterygium syndrome/fetal akinesia patients. *American Journal of Human Genetics* 82:222–227
- Vogt J, Morgan NV, Marton T, Maxwell S, Harrison BJ, Beeson D, Maher ER (2008) Germline mutation in DOK7 associated with fetal akinesia deformation sequence. *J Med Genet* 46:338–340
- Beeson D, Hantai D, Lochmuller H, Engel AG (2004) 126 International Workshop: congenital myasthenic syndromes. *Neuromuscul Disord* 15:498–515
- Brownlow S, Webster R, Croxson R, Brydson M, Neville B, Lin JP, Vincent A, Newsom-Davis J, D B (2001) Acetylcholine receptor δ subunit mutations underlie a fast-channel myasthenic syndrome and arthrogryposis multiplex congenita. *J Clin Invest* 108:125–130
- Burke G, Cossins J, Maxwell S, Owens G, Vincent A, Robb S, Nicolle M, Hilton-Jones D, Newsom-Davis J, Palace J, D B (2003) Rapsyn mutations in hereditary myasthenia: distinct early- and late-onset phenotypes. *Neurology* 23:826–828
- World Medical Association Declaration of Helsinki (1964) Recommendations guiding physicians in biomedical research involving human subjects. *BMJ* 313:1448
- Bancroft JD, Stevens A (eds) (2008) Theory and practice of histological techniques, 4th edn. Churchill Livingstone Elsevier, Churchill Livingstone Edinburgh 1986, ISBN: 978-0-443-10279-0
- Takeshima H, Iino M, Takekura H, Nishi M, Kuno J, Minowa O, Takano H, T N (1994) Excitation-contraction uncoupling and muscular degeneration in mice lacking functional skeletal muscle ryanodine-receptor gene. *Nature* 369:556–559
- Fujii J, Otsu K, Zorzato F, de Leon S, Khanna VK, Weiler JE, O'Brien PJ, DH M (1991) Identification of a mutation in porcine ryanodine receptor associated with malignant hyperthermia. *Science* 253:448–451
- Gillard EF, Otsu K, Fujii J, Khanna VK, de Leon S, Derdemezi J, Britt BA, Duff CL, Worton RG, DH M (1991) A substitution of cysteine for arginine 614 in the ryanodine receptor is potentially causative of human malignant hyperthermia. *Genomics* 11:751–755
- Brandom BW, Bina S, Wong CA, Wallace T, Visolu M, Isackson PJ, Vladutiu GD, Sambuughin N, Muldoon SM (2013) Ryanodine receptor type1 gene variants in the malignant hyperthermia-susceptible population of the United States. *Anesth Analg* 116:1078–1086
- Kim JH, Jarvik GP, Browning BL, Rajagopalan R, Gordon AS, Rieder MJ, Robertson PD, Nickerson DA, Fisher NA (2013) Exome sequencing reveals novel rare variants in the Ryanodine receptor and calcium channel genes in malignant hyperthermia families. *Anesthesiology* 119:1054–1065
- Broman M, Heinecke K, Islander G, Schuster F, Glahn K, Bodelsson M, Treves S (2011) Screening of the Ryanodine receptor type1 gene for malignant hyperthermia causative mutations by high resolution melt curve analysis. *Anesth Analg* 113:1120–1128
- Clarke NF, Waddell LB, Cooper ST, Perry M, Smith RL, Kornberg AJ, Muntoni F, Lillis S, Straub V, Bushby K, Guglieri M, King MD, Farrell MA, Marty I, Lunardi J, Monnier N, KN N (2010) Recessive mutations in RYR1 are a common cause of congenital fiber type disproportion. *Human Mutation* 31: E1544–E1550
- Treves S, Jungbluth H, Muntoni F, F Z (2008) Congenital muscle disorders with cores: the ryanodine receptor calcium channel paradigm. *Current Opinions in Pharmacology* 8:319–326
- Wilmshurst JM, Lillis S, Zhou H, Pillay K, Henderson H, Kress W, Müller CR, Ndong A, Cloke V, Cullup T, Bertini E, Boennemann C, Straub V, Quinlivan R, Dowling JJ, Al-Sarraj S, Treves S, Abbs S, Manzur AY, Sewry CA, Muntoni F, H J (2010) RYR1 mutations are a common cause of congenital myopathies with central nuclei. *Annals of Neurology* 68:717–726
- Klein A, Lillis S, Munteanu I, Scoto M, Zhou H, Quinlivan R, Straub V, Manzur AY, Roper H, Jeannot PY, Rakowicz W, Jones DH, Jensen UB, Wraige E, Trump N, Schara U, Lochmuller H, Sarkozy A, Kingston H, Norwood F, Damian M, Kirschner J, Longman C, Roberts M, Auer-Grumbach M, Hughes I, Bushby K, Sewry C, Robb S, Abbs S et al (2012) Clinical and genetic findings in a large cohort of patients with ryanodine receptor 1 gene-associated myopathies. *Human Mutation* 33:981–988
- Hwang JH, Zorzato F, Clarke NF, Treves S (2012) Mapping domains and mutations on the skeletal muscle ryanodine receptor channel. *Trends Mol Med* 18(11):644–657
- Maggi L, Scoto M, Cirak S, Robb SA, Klein A, Lillis S, Cullup T, Feng L, Manzur AY, Sewry CA, Abbs S, Jungbluth H, F M (2013) Congenital myopathies-clinical features and frequency of individual subtypes diagnosed over a 5-year period in the United Kingdom. *Neuromuscul Disord* 23:195–205
- Amburgey K, Bailey A, Hwang J, Bonnemann C, Medina L, Matthews K, Collins J, Daube J, Wellman G, Callaghan B, Clarke N, Dowling J (2013) Genotype-phenotype correlations in recessive RYR1-related myopathies. *Orphanet J Rare Dis* 8:1–12
- Bharucha-Goebel DX, Medne L, Zukosky K, Dastgir J, Sheih PB, Winder T, Tennekoon G, Finkel RS, Dowling JJ, Monnier N, Bonnemann CG (2013) Severe congenital RYR1-associated myopathy: the expanding clinicopathologic and genetic spectrum. *Neurology* 80:1584–1589
- Zhou H, Jungbluth H, Sewry CA, Feng L, Bertini E, Bushby K, Straub V, Roper H, Rose MR, Brockington M, Kinali M, Manzur A, Robb S, Appleton R, Messina S, D'Amico A, Quinlivan R, Swash M, Müller CR, Brown S, Treves S, F M (2007) Centronuclear myopathy due to a de novo dominant mutation in the skeletal muscle ryanodine receptor (RYR1) gene. *Neuromuscul Disord* 17:338–345
- Otsu K, Khanna VK, Archibald AL, DH M (1991) Cosegregation of porcine malignant hyperthermia and a probable causal mutation in the skeletal muscle ryanodine receptor gene in backcross families. *Genomics* 11:744–750
- Perálvarez-Marín A, Tae H, Board PG, Casarotto MG, Dulhunty AF, M S (2011) 3D Mapping of the SPY2 domain of ryanodine receptor 1 by single-particle cryo-EM. *PLoS One* 6:e25813

33. Romero NB, Monnier N, Viollet L, Cortey A, Chevallay M, Leroy JP, Lunardi J, Fardeau M (2003) Dominant and recessive central core disease associated with RYR1 mutations and fetal akinesia. *Brain* 126:2341–2349
34. Sambuughin N, McWilliams S, de Bantel A, Sivakumar K, TE N (2001) Single-amino-acid deletion in the RYR1 gene, associated with malignant hyperthermia susceptibility and unusual contraction phenotype. *Am J Hum Genet* 69:204–208

doi:10.1186/s40478-014-0148-0

Cite this article as: McKie et al.: Germline mutations in *RYR1* are associated with foetal akinesia deformation sequence/lethal multiple pterygium syndrome. *Acta Neuropathologica Communications* 2014 **2**:148.

**Submit your next manuscript to BioMed Central
and take full advantage of:**

- Convenient online submission
- Thorough peer review
- No space constraints or color figure charges
- Immediate publication on acceptance
- Inclusion in PubMed, CAS, Scopus and Google Scholar
- Research which is freely available for redistribution

Submit your manuscript at
www.biomedcentral.com/submit

