Martínez-Girón and van Woerden *Parasites & Vectors* 2014, **7**:284 http://www.parasitesandvectors.com/content/7/1/284



LETTER TO THE EDITOR

Open Access

Bronchopulmonary lophomoniasis: emerging disease or unsubstantiated legend?

Rafael Martínez-Girón^{1*} and Hugo Cornelis van Woerden²

Abstract

The relationship between *Lophomonas*, a genus of multiflagellated protozoa, and respiratory pathology has recently received attention. Here, we summarize the origin, mode of transmission, pathogenic mechanism and relevant clinical data of bronchopulmonary lophomoniasis.

Keywords: Bronchopulmonary lophomoniasis, *Lophomonas blattarum*, Cockroaches

Headings

The relationship between *Lophomonas*, a genus of multiflagellated protozoa, and respiratory pathology has recently received attention in a Chinese article by Mu *et al.* [1] which concludes that, "In the past 20 years, all the diagnosed cases as pulmonary *Lophomonas blattarum* infection reported in our country were misdiagnosed. Currently, there is no evidence to show *Lophomonas blattarum* as a pathogen resulting in pulmonary infection." This conclusion is at odds with a literature review in which we identified 61 case reports of pulmonary *L. blattarum* [2].

We recognise that it is possible for "detached ciliary tufts" (also described as "Ciliocytophthoria" phenomena) to be confused with protozoa in sputum samples. Cytoplasmic remnants with cilia are a frequent finding in the bronchial secretions from patients with obstructive pulmonary disease and asthma [3] Nevertheless, parasitic infection caused by the multiflagalled protozoon *L. blattarum* has been described [4], and its presence in respiratory secretions, in both fresh and stained smears, has been observed [5].

L. blattarum was first described by S. Stein in 1860, from the gut of the cockroach Blatta orientalis [6]. It was, also observed in the hindgut of the other cockroaches such as *Periplaneta americana* and *Blatella germanica*. A detailed morphologic description of L. blattarum observed under a light microscope was undertaken by Brugerolle and Lee [7]. The main features described

were: round to ovoid in shape (20–60 μ m in diameter), a double tuft of flagella inserted at the anterior end, and a certain plasticity of the cytoplasm, containing coarse granules and some phagocytic vacuoles (Figure 1), whilst on most occasions, the nucleus was not visible.

It is well recognised that certain protozoa are capable of forming protective cysts to survive in difficult conditions. The encystment of *L. blattarum* has been illustrated in detail in stained preparations by Kudo [8]. It is reasonable to hypothesise that viable cysts of *L. blattarum* could enter into the human body by inhalation or ingestion of material contaminated by cockroach faeces. Once in the bronchial tree, and under favourable conditions of temperature and humidity, excystation would logically be expected. Thus, and as it happens with other types of human enteric protozoa such as *Entamoeba histolytica*, *Balantidium coli*, *Toxoplasma gondii*, *Cryptosporidium parvum* and *Cyclospora cayetanensis* [9,10], the cockroaches may also be regarded as vectors for this multiflagellated protozoon.

As regard its pathogenic mechanism, it is well-known that certain strong protozoan proteases are involved in different mechanisms of cellular damage such as cytoadherence, breakdown of epithelial barriers, induction to apoptosis, etc. Recently, *Acanthamoeba* protease activity has been reported to have induced allergic airway inflammation in mice via PARs-2 [11]. In a similar context, *L. blattarum* could damage the respiratory epithelium.

A spectrum of clinical manifestations of infestation with *L. blattarum* can be described, ranging from mild cough and slight wheezing to severe respiratory insufficiency with purulent exudates, high fever and radiological signs

Full list of author information is available at the end of the article



^{*} Correspondence: rmartinezgiron@hotmail.com

¹Protozoal Respiratory Pathology Research Unit, INCLÍNICA Foundation, Calvo Sotelo, 16-3° dcha, 33007 Oviedo, Spain

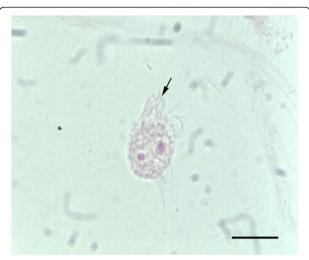

Figure 1 *Lophomonas blattarum* in a sputum smear. Note the typical arrangement to the flagella in two pairs of tufts (black arrow). Into the granular cytoplasm it is possible to observe two red phagocyted bodies (Papanicolaou stain, \times 1000. Scale bar = 30 μ m).

of pulmonary consolidation. The diagnosis may be confirmed by observing living protozoal forms in fresh samples from respiratory secretions (sputa, bronchial aspirates and bronchoalveolar lavages), where the characteristic irregular movement of flagella can be observed. Alternatively, identification can be undertaken by the staining of smears using Mallory's trichromic stain or a combination of Papanicolaou and Giemsa stains.

Metronidazole and its derivatives have been utilized for the treatment of this pulmonary infestation in a number of case reports with satisfactory outcomes.

We believe that the observation under light microscopy of this multiflagellated protozoon in symptomatic patients, who respond positively to antiprotozoal therapy, can reasonably be described as bronchopulmonary lophomoniasis. It is possible that the organism exists as a commensal in some individuals and may only be pathogenic in the context of a causal web of aetiological factors [12]. It is also possible that more than one species is being observed which has similar features under light microscopy. However, we believe that this infection should be recognised as a potentially important emerging field of study within respiratory medicine. The development of a technique to culture the organism or the use of molecular techniques is required to resolve the issue.

Competing interests

The authors declare that they have no competing interests.

Authors' contributions

RM wrote the initial draft. HC revised the manuscript and suggested improvements. Both authors read and approved the final version of the manuscript.

Acknowledgements

The authors thank Mr. Juan Galán, secretary of the INCLÍNICA foundation for his technical assistance.

Author details

¹Protozoal Respiratory Pathology Research Unit, INCLÍNICA Foundation, Calvo Sotelo, 16-3° dcha, 33007 Oviedo, Spain. ²Institute of Primary Care & Public Health, Cardiff University School of Medicine, Neuadd Meirionnydd, Heath Park, Cardiff CF14 4YSUK.

Received: 22 May 2014 Accepted: 19 June 2014 Published: 23 June 2014

Reference

- I. Mu XL, Shang Y, Zheng SY, Zhou B, Yu B, Dong XS, Cao ZL, Jiang N, Sun KK, Chen YC, Xi W, Gao ZC: A study on the differential diagnosis of ciliated epithelial cells from Lophomonas blattarum in bronchoalveolar lavage fluid. Zhonghua Jie He He Hu Xi Za Zhi 2013, 36:646–650 [Article in Chinese].
- Martinez-Girón R, van Woerden HC: Lophomona blattarum and bronchopulmonary disease. J Med Microbiol 2013, 62:1641–1648.
- Martínez-Girón R, Van Woerden HC, Doganci L: Lophomonas misidentification in bronchoalveolar lavages. Intern Med 2011, 50:2721. author reply 2723.
- Vijayan VK, Kilani T: Emerging and established parasitic lung infestations. Infect Dis Clin North Am 2010, 24:579–602.
- Martínez-Girón R: Protozoal infections. In Parasitic diseases of the lungs. Edited by Barrios R, Haque AK. New York: Springer-Verlag; 2013:47–68.
- Gile GH, Slamovits CH: Phylogenetic position of Lophomonas striata Bütschli (Parabasalia) from the hindgut of the cockroach Periplaneta americana. Protist 2012, 163:274–283.
- Brugerolle G, Lee JJ: Phylum Parabasalia. In An Illustrated Guide to the Protozoa. 2nd edition. Edited by Lee JJ, Leedale GF, Bradbury P. Lawrence: Society of Protozoologists; 2000:1196–1250. 2.
- Kudo RR: Handbook of Protozoology. Springfield, Illinois: Charles C Thomas; 1931:8–9.
- Graczyk TK, Knight R, Tamang L: Mechanical transmission of human protozoan parasites by insects. Clin Microbiol Rev 2005, 18:128–132.
- Tatfeng YM, Usuanlele MU, Orukpe A, Digban AK, Okodua M, Oviasogie F, Turay AA: Mechanical transmission of pathogenic organisms: the role of cockroaches. J Vector Borne Dis 2005, 42:129–134.
- Park MK, Cho MK, Kang SA, Park HK, Kim DH, Yu HS: Acanthamoeba protease activity promotes allergic airway inflammation via protease-activated receptor 2. PLoS One 2014, 9:e92726.
- van Woerden HC, Ratier-Cruz A, Aleshinloye OB, Martinez-Giron R, Gregory C, Matthews IP: Association between protozoa in sputum and asthma: a case-control study. Respir Med 2011, 105:877–884.

doi:10.1186/1756-3305-7-284

Cite this article as: Martínez-Girón and van Woerden: Bronchopulmonary lophomoniasis: emerging disease or unsubstantiated legend? *Parasites & Vectors* 2014 **7**:284.

Submit your next manuscript to BioMed Central and take full advantage of:

- Convenient online submission
- Thorough peer review
- No space constraints or color figure charges
- Immediate publication on acceptance
- Inclusion in PubMed, CAS, Scopus and Google Scholar
- Research which is freely available for redistribution

Submit your manuscript at www.biomedcentral.com/submit

