

## CASE REPORT

## Open Access

# The association between prune belly syndrome and dental anomalies: a case report

Maria Daniela Basso<sup>1</sup>, Carla Oliveira Favretto<sup>2</sup> and Robson Frederico Cunha<sup>3\*</sup>

## Abstract

**Background:** Prune belly syndrome is a rare condition produced by an early mesodermal defect that causes abdominal abnormalities. However, the literature indicates that disturbances related to ectodermal development may also be present. This is the first case report in the literature to suggest that dental abnormalities are part of the broad spectrum of clinical features of prune belly syndrome. Because the syndrome causes many serious medical problems, early diagnosis of abnormalities involving the primary and permanent dentitions are encouraged.

**Case presentation:** The authors report the clinical case of a 4-year-old Caucasian boy with prune belly syndrome. In addition to the triad of abdominal muscle deficiency, abnormalities of the gastrointestinal and urinary tracts, and cryptorchidism, a geminated mandibular right central incisor, agenesis of a mandibular permanent left incisor, and congenitally missing primary teeth (namely, the mandibular right and left lateral incisors) were noted.

**Conclusion:** This original case report about prune belly syndrome highlights the possibility that dental abnormalities are a part of the broad spectrum of clinical features of the syndrome. Therefore, an accurate intra-oral clinical examination and radiographic evaluation are required for patients with this syndrome in order to provide an early diagnosis of abnormalities involving the primary and permanent dentitions.

**Keywords:** Prune belly syndrome, Tooth abnormalities, Child

## Background

Prune belly syndrome (PBS), described for the first time in the 1800s [1], is a rare condition defined by the triad of abdominal muscle deficiency, severe urinary tract abnormality, and cryptorchidism [2-4]. It is caused by urethral obstruction early in development and is the result of massive bladder distention and urinary ascites, leading to degeneration of the abdominal wall musculature and failure of testicular descent. The impaired elimination of urine from the bladder leads to oligohydramnios, pulmonary hypoplasia, and Potter's facies [5]. The name PBS originated from the wizened, dried-plum appearance of the child [2-4]. Patients with this syndrome also may have congenital cardiac, pulmonary, musculoskeletal, and gastrointestinal anomalies [6,7]. In addition, associations with cleft lip [3], Down syndrome [2], and trisomy of 18 [8] and 13 [9] have been reported.

This syndrome occurs in 1 of 35,000–50,000 live births and most cases (up to 95%) are in males [6]. In another report, the incidence of PBS was 3.8 cases/100,000 live births [10]. Despite advances in care for children with PBS, this condition continues to be associated with high perinatal mortality, which is likely related to the associated prematurity, pulmonary complications [10], and urinary tract malformations [5].

The exact etiology of the generalized disturbance is unknown [4]. According to Straub and Spranger [4], the various manifestations of PBS are produced by an early mesodermal defect. An association was reported between PBS and ectrodactyly-ectodermal dysplasia-clefting [11], which is a rare, autosomal dominant syndrome that is phenotypically characterized by specific abnormalities of the hands, feet, and orofacial region coexisting with ectodermal dysplasia features [12].

Kabakus *et al.* [13] found other abnormalities associated with PBS that support the concept that PBS is caused by an early disturbance of other germ layers as well as mesodermal development. Given these findings, extra-abdominal abnormalities resulting from disturbances of ectodermal

\* Correspondence: [cunha@foa.unesp.br](mailto:cunha@foa.unesp.br)

<sup>3</sup>Departamento de Odontologia Infantil e Social, UNESP – Univ Estadual Paulista, R. Jose Bonifácio 1193, Araçatuba, SP (16015-050), Brazil  
Full list of author information is available at the end of the article

and endodermal development should be evaluated in all cases. Although disturbances related to ectodermal and endodermal development may be asymptomatic, an early diagnosis of these disturbances may help to prevent possible future problems [13].

The hypothesis that there may be a combination of PBS to oral problems has been raised. An association was found between this syndrome and isolated gingival fibromatosis and facial dysmorphism [14].

Other reports have shown that congenital kidney and urinary tract anomalies can cause serious renal function problems in the patient, which occasionally progress to chronic renal failure (CRF) and end-stage renal failure (ESRF) [15]. Thus, the patient develops metabolic disorders, such as hyperparathyroidism resulted from CRF or ESRF, which cause secondary oral manifestations [16].

Enamel hypoplasia with generalized hypocalcemic dental lines, demineralization of the trabecular bone of the jaw, loss of the lamina dura, and discontinuity of the mandibular cortical bone were cited as secondary to CRF and hyperparathyroidism [16]. Petechiae, ecchymoses, uremic stomatitis, gingivitis, periodontitis, enamel hypoplasia, and dental pulp obliterations were related to CRF, ESRF, and renal replacement therapy [17-19]. Furthermore, excessive calculus deposits were related to ESRF [15].

This is the first report of a patient with PBS associated with dental anomalies. Given that PBS is a rare disease for which the oral and dental aspects are seldom described in the literature, the goal of the present case report is to contribute to a better understanding of this syndrome.

### Case presentation

The child was included in the Baby Clinic of Araçatuba Dental School program for preventive dental care at 11 months of age, and this clinical case report is being presented when the child is 4 years old.

The child's mother reported that her child had a PBS during the anamnesis procedure, and he had been undergoing regular medical check-ups since birth because of this finding. The pregnancy was planned by the parents, and the mother received prenatal care. An ultrasound examination performed during the fifth week of gestation showed a gastrointestinal malformation of the fetus.

A subsequent morphologic ultrasound examination revealed the following findings: gastrointestinal abnormality, enlarged kidneys, and a low amount of amniotic liquid. However, although the parents were aware that their child would be born with health problems during the gestation period, they did not receive conclusive information regarding the baby's condition.

The baby boy was born prematurely at 7 months by caesarian, with a weight of 1450 kg and height of 41 cm. According to the mother, postnatal examination revealed

that the baby had a distended and wrinkled abdomen, resembling a dried prune. The form of the penis was abnormal, with an enlarged diameter and lax excess skin. Despite these characteristics, an immediate diagnosis was not made.

Numerous medical examinations were performed during this period, and the results combined with the clinical features resulted in a diagnosis of PBS. The child does not have relatives with any type of syndrome.

These features included abdominal musculature deficiency, gastrointestinal and urinary abnormalities, a larger-than-normal bladder, malformed kidneys (only 1 with normal function), and cryptorchidism (bilateral intra-abdominal testes).

Although only 1 kidney was found to function normally on medical examination, the mother stated that the child did not have problems associated with this and denied impairment of renal function. The mother reported episodes of urinary infection requiring antibiotic treatment that were related to excess skin on the penis in the first to third years of life.

Moreover, the mother reported that the child did not have cardiac or pulmonary disease, and no anal alteration was found. The alterations mentioned above may result from the syndrome.

The characteristics of the inferior and superior limbs, hands, feet, fingers, and toes were normal. Structural abnormalities were only noted in both of the child's knees, which is a feature consistent with this syndrome, according to the mother.

The child underwent plastic surgery of the abdomen and penis and a surgery to position the testes correctly at 2 years of age. The present state of the child's abdomen is shown in Figure 1.



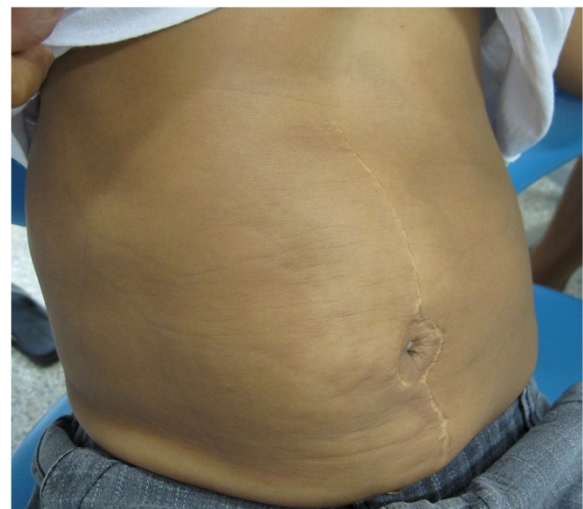

**Figure 1** View of a distended and wrinkled abdomen.



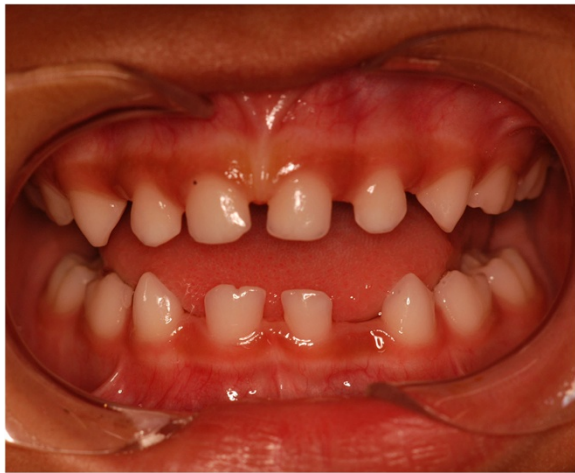

**Figure 2** Intraoral view of the mandibular primary double right central incisor and congenitally absence of both right and left lateral primary incisors.

The following oral health status findings were observed at the initial clinical examination and in all follow-up appointments: no dental caries, low plaque indices, no supragingival calculus deposits, and no other periodontal problems. The following dental anomalies were clinically and radiographically noted when the primary dentition was complete: a geminated mandibular right central incisor with 1 root and 1 canal; the absence of a mandibular permanent left incisor (Figure 2 and 3); and congenitally missing primary teeth, namely, the mandibular right and left lateral incisors (Figure 2 and 3). In addition, agenesis of the mandibular left lateral permanent incisor germ was



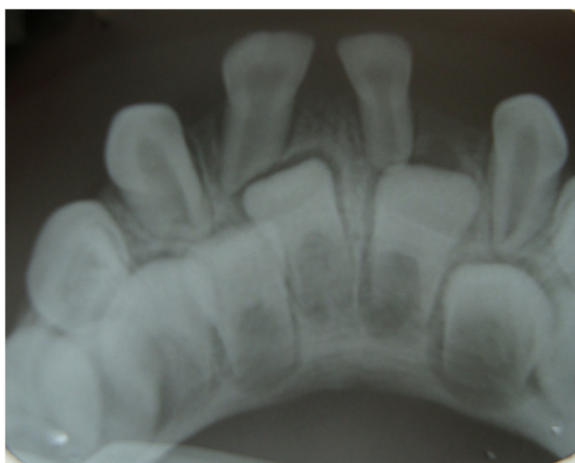

**Figure 3** Periapical radiograph displaying a geminated mandibular right central primary incisor with one root and one root canal and absence of a mandibular permanent left incisor.

noted on radiography. All dental anomalies in the primary and permanent dentition were confirmed by panoramic radiography (Figure 4).

The child's family received preventive and educational dental guidance and the child is seen by a dentist 4 times a year since his placement in the Baby Clinic of Araçatuba Dental School program. The parents have maintained strict oral health care of the child, which is demonstrated by the aspects cited above regarding the child's oral health.

The monitoring system of the program and the parent's access to appointments whenever necessary, i.e., not only in cases of dental emergency, allows the dental team to register any manifestation of oral diseases. Oral soft tissue manifestations arising from disorders caused by the syndrome [15-19] have not been noted up to this point.

Although metabolic disorders can affect mineralized structures [16], an alteration of dental enamel was not found in the primary dentition. However, it will be necessary to check for the presence of enamel hypoplasia in permanent teeth. A radiographic exam did not reveal bone problems [16].

While the etiology of PBS is unknown, the literature related to this disorder describes it as a mesodermal defect [4] consisting essentially of genitourinary tract abnormalities [2,3,6]. Nevertheless, the wide range of severities and the previously reported alterations of others organs [7,11,13], including the association with some syndromes [2,8,9], provide evidence that ectoderm tissues are affected by the syndrome [11,13]. This is the only report of a child with PBS associated with dental anomalies in literature. The dental anomalies found in this case report justify the necessity of an extra-abdominal assessment [13], especially an intra-oral evaluation. The importance of this anomaly tends to be underestimated because of the low prevalence of geminated teeth. However, anomalies in primary teeth can significantly affect the permanent successors teeth [20,21]. Several studies have shown that geminated primary teeth have an influence on permanent successors teeth, resulting in hypodontia (missing teeth), supernumerary teeth, repeated geminated teeth, and peg-shaped teeth [20-22]. In cases of geminated primary teeth involving the mandibular lateral incisors and canines, hypodontia of permanent successors is most common [20,21,23]. Careful monitoring is required, and orthodontic management should be considered part of a treatment plan to ensure functional occlusion and to advance esthetics.

## Conclusions

PBS has a broad spectrum of clinical features with different levels of severity, and the authors highlight the possibility that dental anomalies can be a part of this rare syndrome. The consensus is that treatment should be





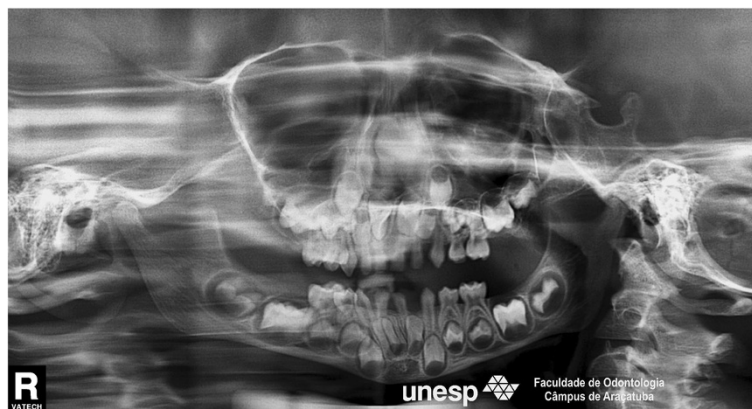

**Figure 4** Orthopantomograph showing absence of a mandibular permanent incisor.

multidisciplinary. For maintenance of oral health, accurate intra-oral clinical and radiographic evaluations are required for patients with this syndrome in order to provide an early diagnosis of other abnormalities involving the primary and permanent dentitions.

#### Consent

Written informed consent was obtained from the parents for publication of this Case report and any accompanying images. A copy of the written consent is available for review by the Series Editor of this journal.

#### Competing interests

The authors declare that they have no competing interests.

#### Authors' contributions

MDB and COF participated in the clinical dental care of the patient and have continued performing regular clinical and radiographic follow-up. RFC supervised the clinical dental care of the patient. MDB was responsible for the literature search and wrote the paper. All authors read and approved the final manuscript.

#### Acknowledgments

We thank the patient and his parents for allowing the publication of this case report. We also thank Nathalia Viana de Souza Cruz, a post-graduate student, for taking several pictures of the patient and Professor Antonio Augusto Ferreira de Carvalho for performing the orthopantomograph radiography.

#### Author details

<sup>1</sup>Disciplina de Odontopediatria e Clínica Integrada Infantil, UNIOESTE – Univ. Estadual do Oeste do Paraná, Jardim Universitário, Rua Universitária 2069, Cascavel, PR (85819-110), Brazil. <sup>2</sup>Departamento de Odontologia Infantil e Social, UNESP – Univ Estadual Paulista, R. Jose Bonifácio 1193, Aracatuba, SP (16015-050), Brazil. <sup>3</sup>Departamento de Odontologia Infantil e Social, UNESP – Univ Estadual Paulista, R. Jose Bonifácio 1193, Aracatuba, SP (16015-050), Brazil.

Received: 31 August 2012 Accepted: 17 December 2012  
Published: 18 December 2012

#### References

- Parker RW: Absence of abdominal muscle in an infant. *Lancet* 1895, **1**:1252–1254.
- Metwalley KA, Farghalley HS, Abd-Elseyed AA: Prune belly syndrome in an Egyptian infant with down syndrome: a case report. *J Med Case Rep* 2008, **2**:322.
- Matsuzaki K, Nakamura T, Tahara T, Sozumi T: Association of prune belly with cleft lip. *Am J Med Genet* 1996, **61**:79–80.
- Straub E, Spranger J: Etiology and pathogenesis of the prune belly syndrome. *Kidney Int* 1981, **20**:695–699.
- Woods AG, Brandon DH: Prune belly syndrome. A focused physical assessment. *Adv Neonatal Care* 2007, **7**(3):132–143.
- Bogart MM, Arnold HE, Greer KE: Prune-belly syndrome in two children and review of the literature. *PediatrDermatol* 2006, **23**(4):342–345.
- Geary DF, MacLusky IB, Churchill BM, McLorie G: A broader spectrum of abnormalities in the prune belly syndrome. *J Urol* 1986, **135**:324–326.
- Frydman M, Magen RE, Mohandas TK, Kaback MM: Chromosome Abnormalities in infants with prune belly anomaly: association with trisomy 18. *Am J Med Genet* 1983, **15**(1):145–148.
- Beckmann H, Rehder H, Rauskolb R: Prune belly sequence associated with trisomy 13. *Am J Med Genet* 1984, **19**(3):603–604.
- Routh JC, Huang L, Retik AB, Nelson CP: Contemporary epidemiology and characterization of newborn males with prune belly syndrome. *Urology* 2010, **76**(1):44–48.
- Ivarsson S, Henriksson P, Theander G: Coexisting ectrodactyly-ectodermal dysplasia-clefting (EEC) and prune belly syndromes. Report of a case. *ActaRadiolDiagn* 1982, **23**(3B):287–292.
- Wojcicki P, Wysocki M, Wojcicka K: Ectrodactyly-ectodermal dysplasia-clefting syndrome-plastic surgeon's considerations. *J CraniofacSurg* 2010, **21**(5):1388–1392.
- Kabakus N, Serhatlioglu S, Akfirat M, Kazez A, Aydinoglu H, Ozercan I, Aygun AD: Prune-belly syndrome associated with extra-abdominal abnormalities in a 7-year-old boy. *Turk J Pediatr* 2000, **42**(2):158–161.
- Harrison M, Odell EW, Agrawal M, Saravanamuttu R, Longhurst P: Gingival fibromatosis with prune-belly syndrome. *Oral Surg Oral Med Oral Pathol Oral RadiolEndod* 1998, **86**:304–307.
- Davidovich E, Frishberg Y, Aframian DJ, Peretz B: Calculus in a toddler with end-stage renal disease due to prune-belly syndrome. *Oral Dis* 2006, **12**:63–66.
- Pessoa L, Galvão V: Oral manifestations associated with systemic complications of prune belly syndrome. *Oral Surg Oral Med Oral Pathol Oral Radiol* 2012, [Epub ahead of print].
- Wolff A, Stark H, Sarnat H, Binderman I, Eisenstein B, Drucker A: The dental status of children with chronic renal failure. *Int J PediatrNephrol* 1985, **6**:127–132.
- Galili D, Berger E, Kaufman E: Pulp narrowing in renal end stage and transplanted patients. *J Endod* 1991, **17**:442–443.
- Kho HS, Lee SW, Chung SC, et al: Oral manifestations and salivary flow rate, pH, and buffer capacity in patients with end-stage renal disease undergoing hemodialysis. *Oral Surg Oral Med Oral Pathol Oral Radiol Endod* 1999, **88**:316–319.
- Nik-Hussein NN, Abdul Majid Z: Dental anomalies in the primary dentition: distribution and correlation with the permanent dentition. *J ClinPediatr Dent* 1996, **21**:15–19.

21. Yeun SWH, Chan JCY, Wei SHY: Double primary teeth and their relationship with the permanent successors: a radiographic study of 376 cases. *Pediatr Dent* 1987, **9**:42–52.
22. Gellin ME: The distribution of anomalies of primary anterior teeth and their effect on the permanent successors. *Dent Clin North Am* 1984, **28**:69–80.
23. Wu CW, Lin YT, Lin YT: Double primary teeth in children under 17 years old and their correlation with permanent successors. *Chang Gung Med J* 2010, **33**:188–93.

doi:10.1186/1472-6831-12-56

**Cite this article as:** Basso *et al.*: The association between prune belly syndrome and dental anomalies: a case report. *BMC Oral Health* 2012 **12**:56.

**Submit your next manuscript to BioMed Central  
and take full advantage of:**

- Convenient online submission
- Thorough peer review
- No space constraints or color figure charges
- Immediate publication on acceptance
- Inclusion in PubMed, CAS, Scopus and Google Scholar
- Research which is freely available for redistribution

Submit your manuscript at  
[www.biomedcentral.com/submit](http://www.biomedcentral.com/submit)

