

RESEARCH ARTICLE

Open Access

Long-term follow-up results of simultaneous integrated or late course accelerated boost with external beam radiotherapy to vaginal cuff for high risk cervical cancer patients after radical hysterectomy

Xin Wang^{1,2}, Yaqin Zhao¹, Yali Shen^{1,2}, Pei Shu^{1,2}, Zhiping Li^{1,2}, Sen Bai³ and Feng Xu^{1,2*}

Abstract

Background: To assess the safety and efficacy of simultaneous integrated boost (SIB) or late course accelerated boost (LCAB) with external beam radiotherapy (EBRT) to the vaginal cuff for high risk cervical cancer patients after radical hysterectomy.

Methods: Between October 2009 and January 2012, patients with high risk cervical cancer who had undergone radical surgery followed by EBRT to the vaginal cuff were enrolled. Patients were treated with either intensity modulated radiotherapy (IMRT)/volumetric modulated arc therapy (VMAT) with SIB (arm A) or IMRT/VMAT to the pelvis followed by LCAB (arm B) to vaginal cuff. In arm A, the pelvic and boost doses were 50.4 Gy and 60.2 Gy in 28 fractions, respectively. In arm B, pelvic irradiation to 50 Gy in 25 fractions followed by a boost of 9 Gy in 3 fractions were delivered. Chemotherapy was given concurrently.

Results: Overall, 80 patients were analyzed in this study (42 in arm A, 38 in arm B). In arm A and B, median follow-up was 37 and 32 months, respectively. The 3-year disease-free survival and overall survival in arms A vs B were 88.7% vs. 93.4% ($p = 0.89$), and 91.8% vs. 100% ($p = 0.21$), respectively. The 3-year local-regional control and distant failure were 97.6% vs. 100% ($p = 0.34$), and 4.8% vs. 5.3% ($p = 0.92$), respectively. Grade 3–4 acute leukopenia and dermatitis were seen in 11 (26.2%) and 8 (19.0%) patients in Arm A, vs. 7 (17.8%) and 6 (15.8%) patients in Arm B, respectively ($p > 0.05$). Only Grade 1–2 chronic gastrointestinal (GI) and genitourinary (GU) toxicities were observed.

Conclusions: Our results indicate that both SIB and LCAB to vaginal cuff for high risk cervical cancer patients after radical hysterectomy are associated with excellent survival, local control and low toxicity.

Keywords: Cervical cancer, Adjuvant chemoradiotherapy, Intensity modulated radiotherapy (IMRT), Volumetric modulated arc therapy (VMAT), Simultaneous integrated boost (SIB), Late course accelerated boost (LCAB)

* Correspondence: 18980601781@163.com

¹Department of Abdominal Oncology, Cancer Center, West China Hospital, Sichuan University, Chengdu, Sichuan Province, China²State Key Laboratory of Biotherapy, West China Hospital, Sichuan University, Chengdu, Sichuan Province, China

Full list of author information is available at the end of the article

Background

Cervical cancer constitutes the leading cause of cancer death among women in developing countries [1,2]. In early stage cervical cancer, surgery remains a major step of the therapeutic treatment. However, in women who are considered to be at high risk for recurrence due to additional risk factors, adjuvant radiotherapy following radical hysterectomy has been recommended [3-5].

Postoperative adjuvant radiotherapy for cervical cancer includes external beam radiation therapy (EBRT) and vaginal brachytherapy. Although there is no clear agreement as to the indications for performing vaginal brachytherapy after radical hysterectomy for cervical cancer, it is typically employed as a boost after EBRT [6]. The current National Comprehensive Cancer Network (NCCN) cervical cancer guidelines [7] and American Brachytherapy Society consensus guidelines both suggest that brachytherapy may be used as a boost to EBRT in postoperative patients with high risk factors, such as close or positive margins, a less than radical hysterectomy, large or deeply invasive tumors, extensive lymphovascular invasion, or parametrial or vaginal involvement [6]. However, in certain circumstances, vaginal brachytherapy may not be feasible due to patient refusal to undergo the procedure, unfavorable anatomy, coexisting medical conditions, or the lack of availability of brachytherapy in the institution. For these patients, EBRT can offer an alternative form of treatment. At the same time, with the rapid development of recent EBRT techniques, such as intensity-modulated radiotherapy (IMRT), volumetric-modulated arc therapy (VMAT), three dimensional- conformal radiotherapy (3D-CRT) and stereotactic radiotherapy, a radiation boost to the vaginal cuff and parametria can be achieved. Some studies explored these EBRT boost methods in patients with locally advanced cervical or endometrial cancer, and reported that delivering a total dose of 54–81.2 Gy was well tolerated and efficacious [8-12].

To patients after radical hysterectomy, the total EBRT boost dose prescribed to the vaginal cuff is lower than that employed in patients with unresected disease or gross residual tumor following a hysterectomy. As such, it may be reasonable and feasible to use EBRT to boost the vaginal cuff in high risk patients following a radical hysterectomy. This may be accomplished with a number of EBRT techniques, including IMRT, VMAT and 3D-CRT; it may also be delivered simultaneously or sequentially with whole-pelvic irradiation.

The purpose of this study is to report a single-institution experience using adjuvant EBRT to boost the vaginal cuff in high risk cervical cancer patients after radical hysterectomy, and compare two techniques for doing so, simultaneous integrated boost (SIB) with IMRT/VMAT and late course accelerated boost (LCAB) following pelvic IMRT/VMAT. To our knowledge, this is the

first EBRT boost study in postoperative cervical cancer patients with high risk.

Methods

Patients

Patients treated at a single institution between October and January 2012 were evaluated if they underwent a radical hysterectomy with pelvic lymphadenectomy followed by adjuvant pelvic EBRT with EBRT vaginal cuff boost for a clinical stage IB-IIA cervical cancer, or for a stage IIB cervical cancer following neoadjuvant chemotherapy, but did not achieve a complete pathological response to neoadjuvant treatment. Patients were eligible for analysis if they had at least one of the following high risk factors after resection: close margins, large tumors (>4 cm), deep stromal invasion (defined as invasion into the deeper half of the cervical wall), extensive lymphovascular invasion, positive pelvic lymph nodes, or parametrial involvement. In addition, patients were required to have an Eastern Cooperative Oncology Group (ECOG) performance status of 0 or 1, a histologically negative surgical margin, and radiographically negative para-aortic lymph nodes. The EBRT boost to vaginal cuff was delivered as either IMRT/VMAT SIB (arm A) or IMRT/VMAT to the pelvis followed by LCAB with 3D-CRT (arm B) at the Department of Abdominal Oncology of West China Hospital of Sichuan University. The treatment protocols (arm A and arm B) were determined by the treating physicians. All patients were staged according to International Federation of Gynecology and Obstetrics (FIGO) protocol. The study was approved by the West China Hospital institutional review board. All patients provided written informed consent.

Radiation therapy

All patients were immobilized in the supine position with abdominal body thermoplastic masks, and underwent helical computed tomography (CT, Siemens Sensation 4) at 3 mm slice thickness with intravenous contrast. All planning was performed using the Pinnacle treatment planning system (TPS). The clinical target volume (CTV) and organs at risk (OARs) (i.e., bladder, rectum, small bowel and femoral head) were contoured on sequential axial CT slices. CTV1 included the proximal two-thirds of the vagina, paravaginal soft tissue lateral to the vagina and pelvic lymph nodes (common, internal and external iliac, and presacral lymph node regions), and delineated according to the consensus guidelines for the delineation of the CTV in postoperative pelvic radiotherapy of endometrial and cervical cancer [13]. CTV2 included the proximal two-thirds of the vagina and paravaginal soft tissue lateral to the vagina. In order to decrease CTV geometric uncertainty, patients received instruction in bladder and rectum control. Patients were instructed to empty their bladder

and then drink 500 ml of water one hour before simulation and each treatment, with the intention of having a moderately-full and comfortable bladder. Patients were also encouraged to move their bowels and to have an empty rectum in advance of their daily treatments. The planning target volumes (PTV1 and PTV2) were created by extending CTV1 and CTV2, respectively, using a margin of 10 mm in the axial plane except anterior to the rectum, where the margin was 5 mm. Extended treatment fields were not used. The rectum was contoured from the anus to the rectosigmoid flexure. The bladder was contoured as a solid organ. In order to account for the displacement of the small bowel, the entire peritoneal cavity was contoured up to 1 cm above the superior extent of the PTV.

In arm A, 50.4 Gy/28 fractions and 60.2 Gy/28 fractions were delivered to PTV1 and PTV2, respectively, with an IMRT/VMAT SIB technique. In arm B, a dose of 50 Gy/25 fractions was delivered to PTV1 with an IMRT/VMAT technique, followed by a boost of 9 Gy/3 fractions delivered to PTV2 with 3D-CRT. All radiotherapy was delivered with 6 MV photons daily, 5 days per week. Inversely-planned step-and-shoot IMRT, VMAT and 3D-CRT plans generated. Cumulative dose-volume histograms were reviewed. Plans were acceptable if the prescribed dose covered >95% of the PTV and no more than 1 cc received >107% of the prescribed dose. Typical normal tissue constraints were as follows: <50% bladder was to receive 50 Gy, <50% rectum was to receive 50 Gy, <40% of small bowel was to receive 40 Gy, and <5% of the femoral heads were to receive 50 Gy.

Adjuvant radiotherapy began within 3 months after surgery. All patients received 4 cycles of adjuvant chemotherapy concurrently with their radiotherapy, using either paclitaxel & cisplatin (TP), 5-FU & cisplatin (FP) or bleomycin & cisplatin (BP). Patients with stage IIB disease had neoadjuvant chemotherapy to down-stage the tumor.

Follow-up

Adverse events (AEs) were assessed on a weekly basis during treatment using the National Cancer Institute Common Terminology Criteria for Adverse Events, version 3.0 (CTCAE v 3.0). After treatment, patients were followed up every 3 months for 2 years, then every 6 months for the following 3 years. Follow-up assessments were based on either physical examination by the radiation oncologists or CT scans.

Statistics

We estimated local-regional control (LC), distant failure (DF), and AEs using cumulative incidence functions. Disease-free survival (DFS) and overall survival (OS) were estimated using the Kaplan-Meier method; comparisons between groups were made using the log-rank

test. DFS was defined as the time between hysterectomy and first evidence of disease recurrence or the most recent follow-up. OS was defined as the time between hysterectomy and death from any cause or the most recent follow-up. For the purposes of DFS, patients were censored at the time of last follow-up or death without any progression of disease. For the purposes of OS, patients were censored at the time of last follow-up. Differences between the two arms were evaluated using a two-sample t-test for continuous variables and Pearson's chi-square test was used for categorical data. Statistical analysis was conducted using PASW Statistics (SPSS, IBM Corporation). For all analyses, a *P* value of <0.05 was considered statistically significant. All tests of statistical significance were 2-sided.

Results

Patients

Overall, a total of 80 patients were analyzed in this study (42 in arm A, 38 in arm B). Patient characteristic data are summarized in Table 1. The median follow-up interval was 37 months (range, 15–49) in arm A and 32 months (range, 16–47) in arm B. The median age was 45 (range, 33–57 years) and 44 (range, 33–69) years in arms A and B, respectively. There were no significant differences between the baseline patient characteristics of the two arms ($p > 0.05$) (Table 1).

The treatment characteristics are summarized in Table 2. There were 11 and 12 patients treated with VMAT, as well as 31 and 26 patients treated with IMRT in arms A and B, respectively. Image-guided radiotherapy was used in 8 and 12 cases in arms A and B, respectively (Table 2). 36 patients in arm A and 34 patients in arm B were also treated with chemotherapy. 16 and 19 patients with stage II in arm A and B underwent neoadjuvant chemotherapy, respectively (Table 2). All of these patients achieved tumor shrinkage and then received radical hysterectomy with pelvic lymphadenectomy.

The biological equivalent dose (BED) to the vaginal cuff was calculated with the linear-quadratic model to be 73.14 Gy in arm A and 71.7 Gy in arm B, assuming a 2 Gy/fraction schedule, with $\alpha/\beta = 10$. Concurrent chemoradiotherapy was well tolerated, with only 4 (9.5%) and 3 (7.9%) of treatment interruptions in arms A and B, respectively.

Outcomes

In this study, local failure alone occurred in 1 patient in arm A, who had an isolated vaginal cuff recurrence, while there was no local-regional recurrence observed in arm B. The 3-year LC rates were 97.6% for arm A and 100% for arm B ($p = 0.34$). Distant metastasis occurred in 2 patients in each arm. In arm A, the sites of distant metastasis were retroperitoneal nodes and supraclavicular

Table 1 Baseline patient characteristics

Characteristic	Arm A (n = 42) N (%)	Arm B (n = 38) N (%)	p value
Age (years)			0.69
Range	33-57	33-69	
Median	45	44	
	n (%)	n (%)	
FIGO stage			0.71
IB	12 (28.6)	9 (23.7)	
IIA	15 (35.7)	12 (31.6)	
IIB	15 (35.7)	17 (44.7)	
Histology			0.40
Squamous	40 (95.2)	38 (100)	
Adenocarcinoma	1 (2.4)		
Neuroendocrine	1 (2.4)		
Histologic grade			0.64
G1: Well differentiated	3 (7.1)	1 (2.6)	
G2: Moderately differentiated	7 (16.7)	6 (15.6)	
G3: Poorly differentiated	32 (76.2)	31 (81.6)	
Lymph node metastases			0.59
+	12 (28.6)	13 (34.2)	
-	30 (71.4)	25 (65.8)	
CLS			0.89
+	15 (35.7)	13 (34.2)	
-	27 (64.3)	25 (65.8)	
Stromal invasion			0.15
Superficial half	6 (14.3)	3 (7.8)	
Deep half	22 (52.4)	28 (73.7)	
Whole stroma	14 (33.3)	7 (18.4)	

CLS: capillary lymphatic space.

nodes, while in arm B, the lung and liver were involved. The 3-year DF were 4.8% for arm A and 5.3% for arm B ($p = 0.92$). Figure 1 shows the DFS of two arms. The 1, 2, 3-year DFS for arms A and B were 97.1% vs. 96.8%, 93.9% vs. 93.4%, and 88.7% vs. 93.4%, respectively. There was no significant difference between two groups ($p = 0.89$). During follow-up, there was only 1 patient death, in arm A. The 3-year OS for arm A and B were 91.8% and 100%, respectively ($p = 0.21$) (Figure 2).

Adverse events

Acute treatment-related Grade 3–4 AEs during treatment were shown in Table 3. Leukopenia was the most common Grade 3–4 acute AEs, and was seen in 11 (26.2%) and 7 (17.8%) patients in Arm A and B, respectively (Table 2). Grade 3 dermatitis was seen in 8 (19.0%) and 6 (15.8%) patients in two arms, respectively, and it was the second common AEs in this study (Table 3). No

Table 2 Treatment characteristics

Treatment	Arm A (n = 42) N (%)	Arm B (n = 38) N (%)	p value
Radiotherapy			0.60
VMAT	11 (26.2)	12 (31.6)	
IMRT	31 (73.8)	26 (68.4)	
IGRT	8 (19.0)	12 (31.6)	0.19
Chemotherapy Regimen			0.78
TP	15 (35.7)	14 (36.8)	
BP	13 (31.0)	15 (39.5)	
FP	8 (19.0)	5 (13.2)	
No Chemotherapy	6 (14.3)	4 (10.5)	
Neoadjuvant Chemotherapy	16 (38.1)	19 (50.0)	0.28

VMAT: volumetric modulated arc therapy; IMRT: intensity modulated radiotherapy; IGRT: Image-guided radiation therapy; TP: paclitaxel & cisplatin; BP: bleomycin & cisplatin; FP: 5-FU & cisplatin.

Grade 4 acute dermatitis was seen. The differences in AEs between the two arms were not significant ($p > 0.05$) (Table 3). Late AEs were very mild in both arms (Table 4). Only Grade 1–2 chronic gastrointestinal (GI) and genitourinary (GU) toxicities were observed in this study. Grade 2 chronic GI toxicity was seen in 2 patients in arm A and 1 in arm B, while Grade 2 chronic GU toxicity was only seen in 1 patient in arm A (Table 4). All patients were successfully managed conservatively or symptomatically, and were symptom-free at last follow-up.

Discussion

It was previously reported that based on the Surveillance, Epidemiology, and End Results (SEER) database, the rate of brachytherapy use for cervical cancer in the United States fell from 83% in 1988 to 43% in 2003, and one of the most important reasons was increased utilization of highly conformal radiation therapy techniques such as IMRT [14]. The recommended dose to the vaginal cuff for postoperative high risk cervical cancer patients is 12 Gy in 2 fractions of high dose rate (HDR) brachytherapy following 50.4 Gy of EBRT. This is much lower than the dose recommended for unresected cervical cancer patients [6]. Accordingly, it's feasible to facilitate the adoption of EBRT boost to the vaginal cuff as an alternative to brachytherapy for postoperative cervical cancer. And it is also recommended that an additional 10-15Gy highly conformal EBRT boost to the vaginal cuff may be considered to replace brachytherapy following whole-pelvic EBRT [15]. IMRT has been frequently used for cervical cancer in recent years, and has been demonstrated to be able to provide a relatively precise dose distribution to the CTV while reducing the dose to OARs, consequently decreasing complications with possible enhancement or no loss of curative effect in postoperative cervical cancer patients

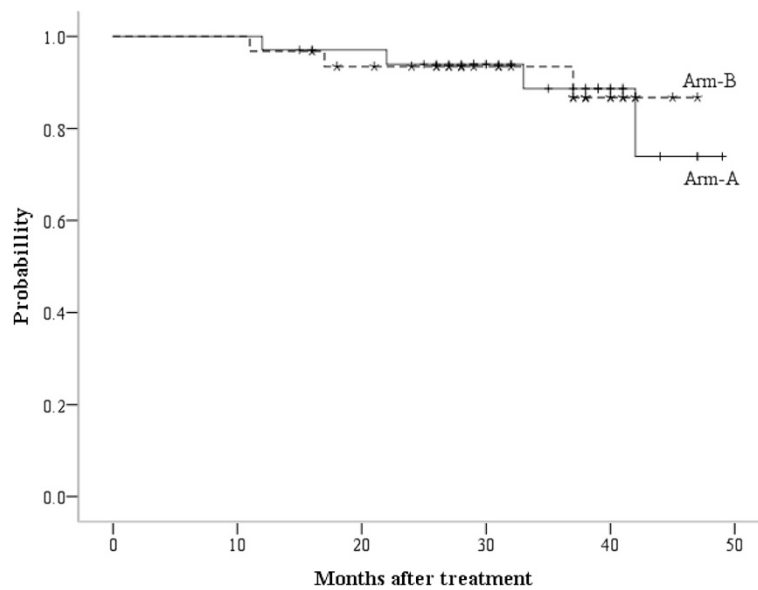

Figure 1 Disease-free survival curves for arm A (IMRT/VMAT SIB) and B (IMRT/VMAT followed by LCAB).

[16-21]. VMAT is another effective highly precise radiotherapy technique available in recent years. Many studies had reported the encouraging results of this technique in several kinds of cancers [22-25]. EBRT boost techniques explored in this study were IMRT/VMAT SIB and LCAB with 3D-CRT following pelvic IMRT/VMAT. Both techniques can perform the boost to the vaginal cuff. To our knowledge, this is the first study to report the safety and efficacy of an EBRT boost to the vaginal cuff, and make a comparison between two boost techniques in postoperative cervical cancer patients with high risk factors.

In this study, the 3-year DFS and OS for the SIB group were 88.7% and 91.8%, respectively, which were not significantly different from those in LCAB group (93.4%, and 100%), with $p = 0.89$ and $p = 0.21$, respectively. Local failure was only observed in 1 patient in the SIB group, and was isolated to the vaginal cuff. Our results show that both the SIB and LCAB techniques can provide excellent local-regional control, DFS and OS. These results also compare well with others reported in the literature. Some previous studies delivered adjuvant radiotherapy with a conventional radiotherapy technique and without

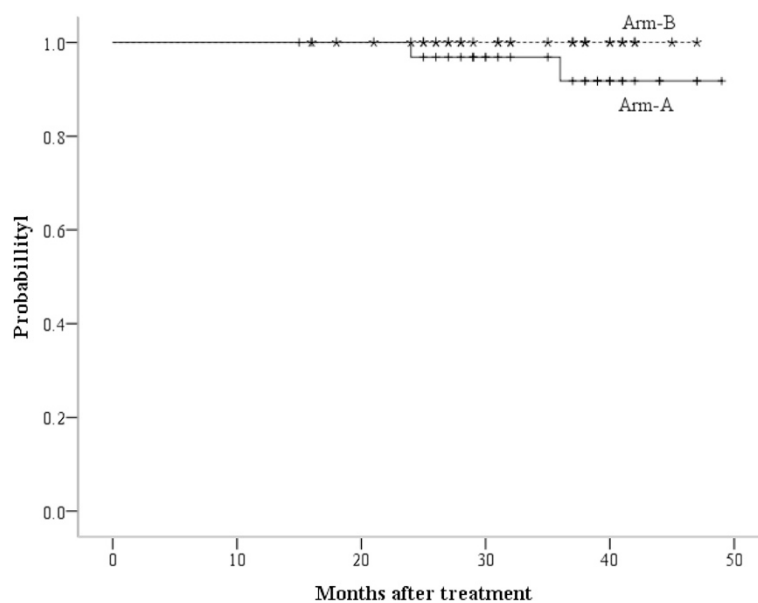

Figure 2 Overall survival curves for arm A (IMRT/VMAT SIB) and B (IMRT/VMAT followed by LCAB).

Table 3 Acute grade 3–4 adverse events (AEs) in arms A and B occurring during concurrent chemoradiotherapy

AEs	Arm A (n = 42) N (%)	Arm B (n = 38) N (%)	p value
Grade 3			
Leukopenia	9 (21.4)	6 (15.8)	0.42
Neutropenia	5 (11.9)	2 (5.3)	0.29
Thrombocytopenia	1 (2.4)	0 (0)	0.34
GI	4 (9.5)	1 (2.6)	0.20
Dermatitis	8 (19.0)	6 (15.8)	0.70
Grade 4			
Leukopenia	2 (4.8)	1 (2.6)	0.62
Neutropenia	1 (2.4)	0 (0)	0.34

GI: gastrointestinal toxicity.

a brachytherapy boost, and reported local-regional recurrence rates and 4–5 year OS of 8.6–21.6% and 71–96.7%, respectively [3,26–28]. Other studies performed adjuvant IMRT without a vaginal cuff boost [29], and reported 3- and 5-year DFS and OS of 91.2% and 91.1%, respectively [29]. Our results compare well with studies that performed adjuvant pelvic radiotherapy with a vaginal brachytherapy boost [30–32]. Chen et al. performed adjuvant IMRT (50.4 Gy in 28 fractions) followed by brachytherapy (6 Gy in 3 insertions); and reported a 3-year local-regional control, DFS and OS of 93%, 78% and 98%, respectively [30]. Pieterse et al. delivered conventional four-field radiotherapy and brachytherapy to post-operative, high risk cervical cancer patients [32]. The 5-year cancer-specific survival and DFS in that study were 86% and 85%.

The extent of hematologic toxicity can be affected by chemotherapy regimen as well as radiotherapy. When adjuvant conventional radiotherapy and concurrent chemotherapy were performed, Grade 3–4 leukopenia in 43 (35.2%), granulocytopenia in 35 (28.7%), and thrombocytopenia in 1 (0.8%) patients were reported [3]. Several

studies demonstrated that hematologic toxicity could be reduced with IMRT in comparison to conventional radiotherapy [19,30,31,33,34]. Chen et al. compared the toxicity of adjuvant IMRT and conventional radiotherapy followed by brachytherapy with concurrent weekly cisplatin [31]. This study demonstrated that Grade 2 hematologic toxicity in the IMRT and conventional radiotherapy groups were observed in 9 (27%) and 11 (31%) patients, while Grade 3 hematologic toxicity were noted in 2 (6%) and 3 (9%) patients, respectively. Mell et al. treated cervical cancer patients with IMRT and concurrent cisplatin, and observed Grade 3–4 anemia, granulocytopenia and leukopenia in 3 (8.1%), 1 (2.7%), and 4 (10.8%) patients, respectively [35]. There were more Grade 3–4 hematologic toxicities reported in our study. Leukopenia was the most common Grade 3–4 acute AE in our study, and was observed in 11 (26.2%) and 7 (17.8%) patients in arms A and B, respectively (Table 2). There were no significant differences between the two arms. The adjuvant concurrent chemotherapy used in our study was 4 cycles of TP, BP or FP, which may cause more hematologic toxicity than weekly cisplatin alone. Similar results were reported by another study, and Grade 3–4 hematological toxicity was 32.3% when concurrent adjuvant FP chemotherapy was administered with IMRT without vaginal cuff boost [29].

As to the GI and GU toxicities, Chen et al. reported that IMRT had significant lower acute Grade 1–2 GI (36% vs. 80%, $p = 0.00012$), and GU (30% vs. 60%, $p = 0.022$) toxicities when compared with the conventional radiation group [27]. Furthermore, they demonstrated that the IMRT group also resulted in lower rates of chronic Grade 1–3 GI (6 vs. 34%, $p = 0.002$), and GU (9 vs. 23%, $p = 0.231$) toxicities [31]. Similar results were also reported by other studies [19,30,33,34]. In our study, we demonstrated that concurrent chemotherapy with the SIB and LCAB techniques was well tolerated with low incidences of acute and chronic GI and GU toxicity (Tables 3 and 4). Our results were similar to other studies where no boost was performed after pelvic IMRT. In one such study, Folkert et al. reported that 2.9% acute Grade 3 GI toxicity, and no acute Grade 3 or higher GU toxicity was observed, and that chronic Grade 1 GI and GU toxicity occurred in 5 (14.7%) and 4 (11.8%) patients, while chronic Grade 2 GU toxicity occurred in 1 (2.9%) patient [29].

The weaknesses of this study are due to its retrospective and single-institution nature, the small sample size, and the lack of standardization in the chemotherapy. Moreover, the difference in the efficacy of an EBRT versus a brachytherapy boost to the vaginal cuff cannot be compared directly. However, to our knowledge, this is the first study to report the safety and efficacy of an EBRT boost to the vaginal cuff, and make comparison

Table 4 Chronic AEs observed in arms A and B

AEs	Arm A (n = 42) N (%)	Arm B (n = 38) N (%)	p value
Grade 1			
GI	2 (4.8)	1 (2.6)	0.62
GU	1 (2.4)	2 (5.3)	0.50
Grade 2			
GI	2 (4.8)	1 (2.6)	0.62
GU	1 (2.4)	0 (0)	0.34
Grade 3	0 (0)	0 (0)	
Grade 4	0 (0)	0 (0)	

GI: gastrointestinal toxicity; GU: genitourinary toxicity.

between two boost techniques in postoperative high-risk cervical cancer patients.

Conclusions

In conclusion, the current study suggests that good oncologic outcomes are achievable with both IMRT/VMAT SIB and IMRT/VMAT followed by LCAB to the vaginal cuff and concurrent chemotherapy for postoperative high risk cervical cancer patients. Both techniques are safe and feasible, with good local tumor control, good DFS and OS, and well tolerated. There were no significant differences between the two the radiation techniques.

Competing interests

The authors declare that they have no competing interests.

Authors' contributions

XW and FX developed the conceptual study. XW and PS collected the clinical data, made the quantitative analysis and drafted the manuscript. FX managed the treatment planning, modified and gave the final approval of the manuscript. YZ, YS, XW and ZL managed the treatment and collected the clinical data. SB managed the radiation treatment planning and dosimetric control. All authors reviewed and approved the manuscript.

Acknowledgements

The authors acknowledge Leonid Zamdborg in the Department of Radiation Oncology, Beaumont Health System, Royal Oak, MI, USA for his role in editing language.

Author details

¹Department of Abdominal Oncology, Cancer Center, West China Hospital, Sichuan University, Chengdu, Sichuan Province, China. ²State Key Laboratory of Biotherapy, West China Hospital, Sichuan University, Chengdu, Sichuan Province, China. ³Radiation and Physics Center, Cancer Center, West China Hospital, Sichuan University, Chengdu, Sichuan Province, China.

Received: 20 November 2014 Accepted: 24 March 2015

Published online: 11 April 2015

References

- Spence AR, Goggin P, Franco EL. Process of care failures in invasive cervical cancer: systematic review and meta-analysis. *Prev Med*. 2007;45:93–106.
- International Agency for Research on Cancer. GLOBOCAN 2008. Cancer incidence, mortality and prevalence worldwide in 2008. Available at: <http://globocan.iarc.fr/>. Accessed February 15, 2013.
- Peters 3rd WA, Liu PY, Barrett 2nd RJ, Stock RJ, Monk BJ, Berek JS, et al. Concurrent chemotherapy and pelvic radiation therapy compared with pelvic radiation therapy alone as adjuvant therapy after radical surgery in high-risk early-stage cancer of the cervix. *J Clin Oncol*. 2000;18:1606–13.
- Mabuchi S, Morishige K, Isohashi F, Yoshioka Y, Takeda T, Yamamoto T, et al. Postoperative concurrent nedaplatin- based chemoradiotherapy improves survival in early-stage cervical cancer patients with adverse risk factors. *Gynecol Oncol*. 2009;115:482–7.
- Green J, Kirwan J, Tierney J, Vale C, Symonds P, Fresco L, et al. \cervix Cochrane Database Syst Rev. 2005;3:CD002225.
- Small Jr W, Beriwal S, Demanes DJ, Dusenbery KE, Eifel P, Erickson B, et al. American Brachytherapy Society consensus guidelines for adjuvant vaginal cuff brachytherapy after hysterectomy. *Brachytherapy*. 2012;11:58–67.
- National Comprehensive Cancer Network. Cervical cancer (version 1. 2014). http://www.nccn.org/professionals/physician_gls/pdf/cervical.pdf. February 25, 2014.
- Haas JA, Witten MR, Clancey O, Episcopia K, Accordino D, Chalas E. CyberKnife Boost for Patients with Cervical Cancer Unable to Undergo Brachytherapy. *Front Oncol*. 2012;2:25.
- Barracough LH, Swindell R, Livsey JE, Hunter RD, Davidson SE. External beam boost for cancer of the cervix uteri when intracavitary therapy cannot be performed. *Int J Radiat Oncol Biol Phys*. 2008;71:772–8.
- Kubicek GJ, Xue J, Xu QL, Asbell SO, Hughes L, Kramer N, et al. Stereotactic body radiotherapy as an alternative to brachytherapy in gynecologic cancer. *Biomed Res Int*. 2013;2013:898953.
- Molla M, Escude L, Nouet P, Popowski Y, Hidalgo A, Rouzaud M, et al. Fractionated stereotactic radiotherapy boost for gynecologic tumors: an alternative to brachytherapy? *Int J Radiat Oncol Biol Phys*. 2005;62:118–24.
- Khosla D, Patel FD, Rai B, Chakraborty S, Oinam AS, Sharma SC. Dose escalation by intensity-modulated radiotherapy boost after whole pelvic radiotherapy in postoperative patients of carcinoma cervix with residual disease. *Clin Oncol (R Coll Radiol)*. 2013;25:e1–6.
- Small Jr W, Mell LK, Anderson P, Creutzberg C, De Santos Los J, Gaffney D, et al. Consensus guidelines for delineation of clinical target volume for intensity-modulated pelvic radiotherapy in postoperative treatment of endometrial and cervical cancer. *Int J Radiat Oncol Biol Phys*. 2008;71:428–34.
- Han K, Milosevic M, Fyles A, Pintilie M, Viswanathan AN. Trends in the utilization of brachytherapy in radiation cancer in the United States. *Int J Radiat Oncol Biol Phys*. 2013;87:111–9.
- Gunderson LL, Tepper JE. *Clinical Radiation Oncology*. Philadelphia: Elsevier; 2012. p. 1183–214.
- Roeske JC, Lujan A, Rotmensh J, Waggoner SE, Yamada D, Mundt AJ. Intensity-modulated whole pelvic radiation therapy in patients with gynecologic malignancies. *Int J Radiat Oncol Biol Phys*. 2000;48:1613–21.
- Mundt AJ, Roeske JC, Lujan AE. Intensity-modulated radiation therapy in gynecologic malignancies. *Med Dosim*. 2002;27:131–6.
- Randall ME, Ibbott GS. Intensity-modulated radiation therapy for gynecologic cancers: pitfalls, hazards, and cautions to be considered. *Semin Radiat Oncol*. 2006;16:138–43.
- Mundt AJ, Lujan AE, Rotmensh J, Waggoner SE, Yamada SD, Fleming G, et al. Intensity-modulated whole pelvic radiotherapy in women with gynecologic malignancies. *Int J Radiat Oncol Biol Phys*. 2002;52:1330–7.
- Hsieh CH, Wei MC, Lee HY, Hsiao SM, Chen CA, Wang LY, et al. Whole pelvic helical tomotherapy for locally advanced cervical cancer: technical implementation of IMRT with helical tomotherapy. *Radiat Oncol*. 2009;4:62.
- Hasselle MD, Rose BS, Kochanski JD, Nath SK, Bafana R, Yashar CM, et al. Clinical outcomes of intensity- modulated pelvic radiation therapy for carcinoma of the cervix. *Int J Radiat Oncol Biol Phys*. 2011;80:1436–45.
- Cozzi L, Dinshaw KA, Shrivastava SK, Mahantshetty U, Engineer R, Deshpande DD, et al. A treatment planning study comparing volumetric arc modulation with RapidArc and fixed field IMRT for cervix uteri radiotherapy. *Radiother Oncol*. 2008;89:180–91.
- Clivio A, Fogliata A, Franzetti-Pellanda A, Nicolini G, Vanetti E, Wytenbach R, et al. Volumetric-modulated arc radiotherapy for carcinomas of the anal canal: A treatment planning comparison with fixed field IMRT. *Radiother Oncol*. 2009;92:118–24.
- Vanetti E, Clivio A, Nicolini G, Fogliata A, Ghosh-Laskar S, Agarwal JP, et al. Volumetric modulated arc radiotherapy for carcinomas of the oro-pharynx, hypo-pharynx and larynx: a treatment planning comparison with fixed field IMRT. *Radiother Oncol*. 2009;92:111–7.
- Verbakel WF, Cuijpers JP, Hoffmans D, Bieker M, Slotman BJ, Senan S. Volumetric intensity-modulated arc therapy vs. conventional IMRT in head-and-neck cancer: a comparative planning and dosimetric study. *Int J Radiat Oncol Biol Phys*. 2009;74:252–9.
- Sedlis A, Bundy BN, Rotman MZ, Lentz SS, Mudderspach LI, Zaino RJ. A randomized trial of pelvic radiation therapy versus no further therapy in selected patients with stage IB carcinoma of the cervix after radical hysterectomy and pelvic lymphadenectomy: A Gynecologic Oncology Group Study. *Gynecol Oncol*. 1999;73:177–83.
- Ryu HS, Chun M, Chang KH, Chang HJ, Lee JP. Postoperative adjuvant concurrent chemoradiotherapy improves survival rates for high-risk, early stage cervical cancer patients. *Gynecol Oncol*. 2005;96:490–5.
- Kodama J, Seki N, Nakamura K, Hongo A, Hiramatsu Y. Prognostic factors in pathologic parametrium-positive patients with stage IB-IIb cervical cancer treated by radical surgery and adjuvant therapy. *Gynecol Oncol*. 2007;105:757–61.
- Folkert MR, Shih KK, Abu-Rustum NR, Jewell E, Kollmeier MA, Makker V, et al. Postoperative pelvic intensity- modulated radiotherapy and concurrent chemotherapy in intermediate- and high- risk cervical cancer. *Gynecol Oncol*. 2013;128:288–93.
- Chen MF, Tseng CJ, Tseng CC, Yu CY, Wu CT, Chen WC. Adjuvant concurrent chemoradiotherapy with intensity-modulated pelvic

- radiotherapy after surgery for high-risk, early stage cervical cancer patients. *Cancer J.* 2008;14:200–6.
31. Chen MF, Tseng CJ, Tseng CC, Kuo YC, Yu CY, Chen WC. Clinical outcome in posthysterectomy cervical cancer patients treated with concurrent Cisplatin and intensity-modulated pelvic radiotherapy: comparison with conventional radiotherapy. *Int J Radiat Oncol Biol Phys.* 2007;67:1438–44.
 32. Pieterse QD, Trimpos JB, Dijkman A, Creutzberg CL, Gaarenstroom KN, Peters AA, et al. Postoperative radiation therapy improves prognosis in patients with adverse risk factors in localized, early-stage cervical cancer: a retrospective comparative study. *Int J Gynecol Cancer.* 2006;16:1112–8.
 33. Beriwal S, Jain SK, Heron DE, Kim H, Gerszten K, Edwards RP, et al. Clinical outcome with adjuvant treatment of endometrial carcinoma using intensity-modulated radiation therapy. *Gynecol Oncol.* 2006;102:195–9.
 34. Gerszten K, Colonello K, Heron DE, Lalonde RJ, Fitian ID, Comerici JT, et al. Feasibility of concurrent cisplatin and extended field radiation therapy (EFRT) using intensity-modulated radiotherapy (IMRT) for carcinoma of the cervix. *Gynecol Oncol.* 2006;102:182–8.
 35. Mell LK, Kochanski JD, Roeske JC, Haslam JJ, Mehta N, Yamada SD, et al. Dosimetric predictors of acute hematologic toxicity in cervical cancer patients treated with concurrent cisplatin and intensity-modulated pelvic radiotherapy. *Int J Radiat Oncol Biol Phys.* 2006;66:1356–65.

**Submit your next manuscript to BioMed Central
and take full advantage of:**

- Convenient online submission
- Thorough peer review
- No space constraints or color figure charges
- Immediate publication on acceptance
- Inclusion in PubMed, CAS, Scopus and Google Scholar
- Research which is freely available for redistribution

Submit your manuscript at
www.biomedcentral.com/submit

