

Research

Animated documentation of the filaria dance sign (FDS) in bancroftian filariasis

Sabine Mand¹, Yeboah Marfo-Debrekyei², Matthias Dittrich⁴,
Kerstin Fischer¹, Ohene Adjei³ and Achim Hoerauf^{* 1}

Address: ¹Department of Helminthology; Bernhard-Nocht-Institute for Tropical Medicine, 20359, Hamburg, Germany, ²Kumasi Center for Collaborative Research (KCCR), Kumasi, Ghana, ³University of Science and Technology (UST), Kumasi, Ghana and ⁴Department of Pediatrics; Universitätsklinikum Mainz, Germany

Email: Sabine Mand - sabinemand@hotmail.com; Yeboah Marfo-Debrekyei - kccr@africaonline.com.gh; Matthias Dittrich - dittrich@kinder.klinik.uni-mainz.de; Kerstin Fischer - kfischer@bni.uni-hamburg.de; Ohene Adjei - oadjei@africaonline.com.gh; Achim Hoerauf^{*} - hoerauf@bni.uni-hamburg.de

^{*} Corresponding author

Published: 27 February 2003

Received: 28 November 2002

Filaria Journal 2003, **2**:3

Accepted: 27 February 2003

This article is available from: <http://www.filariajournal.com/content/2/1/3>

© 2003 Mand et al; licensee BioMed Central Ltd. This is an Open Access article: verbatim copying and redistribution of this article are permitted in all media for any purpose, provided this notice is preserved along with the article's original URL.

Abstract

Background: Ultrasonography is able to detect adult *Wuchereria bancrofti* worms in scrotal lymphatic vessels of infected men on account of the characteristic pattern of adult worm movements, known as the filarial dance sign. Furthermore, the technique is able to delineate associated pathology, such as hydrocoele and lymphoedema, which can be diagnosed in early stages. Ultrasonography is also useful in the assessment of macrofilaricidal effects of antifilarial medication.

The purpose of this study was to evaluate the usefulness of scrotal ultrasonography, in combination with a new method of digital documentation, in men infected with *Wuchereria bancrofti*.

Methods: Ultrasonography of the scrotal areas was carried out in 33 male patients from an endemic area in Ghana using a hand-carried ultrasound system and a linear array transducer at 7.5 MHz. *Wuchereria bancrofti* infection was also assessed by quantification of night blood microfilaraemia and semi-quantitative detection of circulating filarial antigen. Ultrasound findings were documented by print outs and by Digital Video sequences directly exported from the ultrasound machine which were edited in Final Cut Pro 3[®] and exported, using QuickTime[®] Pro, as MPEG-I video.

Results: Worm nests, i.e. dilated lymphatic vessels with the characteristic movement patterns of worms, were found in all patients, and typical examples of larger as well as smaller nests are presented through MPEG-I video in b- and m-modes as well as Colour Doppler and Pulse Wave Doppler images.

Conclusion: In this study, the filarial dance sign is being made available on the Internet to readers through MPEG-I video. This method allows for demonstration of movement patterns rather than static images. In addition, the pathologic ultrasonographic signs of filariasis can be rapidly relayed over great distances and may be helpful to other investigators or clinicians in the diagnosis of patients infected with *Wuchereria bancrofti*.

Background

Lymphatic filariasis is a devastating and disfiguring disease that is a major public health problem with socio-economic impacts in Africa, Asia, the Western Pacific and the Americas. 120 million people are estimated to be infected and at least 40 million are disabled both physically and psychosocially [1]. 1.2 billion people are at risk of acquiring the infection in more than 80 endemic countries. 90% of these infections are caused by *Wuchereria bancrofti*, and the remainder by *Brugia* spp. Humans are the only host for *W. bancrofti* [2]. Approximately 10–30% of the infected individuals develop clinical findings such as hydrocoele, adenolymphangitis and lymphoedema that can progress to elephantiasis.

Several studies have shown that adult *W. bancrofti* can be detected in the scrotal area of infected men by ultrasound [3–6]. It is reported that these adult worms are found mostly in dilated intrascrotal lymphatic vessels, and that the locations of the worm nests are stable over time [4]. The typical movement of these filariae, called the filarial dance sign (FDS), provides an opportunity to observe the adult worms *in vivo*. At the same time, ultrasound examination offers a method to detect pathological changes, such as the degree of dilatation in the lymphatic vessels, early and advanced stages of hydrocoele, and the number of worm nests over time.

Examination by ultrasound is a non-invasive tool that will become increasingly important in the long-term observation of lymphatic filariasis. For this reason, documentation of the findings is essential for scientific research. Up to now, the documentation has been published as print outs [4], typically showing a dilated lymphatic vessel with adult worms. Additionally, Amaral et al., [3] and, in higher resolution, Faris et al., [6] documented the movements of adult worms by Pulse Wave Doppler, seen as an undulating band. The objective of this study was to show, for the first time, the typical worm movements to the reader as MPEG-1 video, using a digital camcorder to record the dilated lymphatic vessels containing adult worms exhibiting the filaria dance sign.

Material and Methods

Study site

The study was carried out in cooperation with the Health Administration of the Nzema East district at Axim (Western Region), the Kumasi Center for Collaborative Research (KCCR), and the Kwame Nkrumah University of Science and Technology (KNUST) in Kumasi, Ghana. It was approved by the committee on human research and ethics of the School of Medical Science at KNUST, Ghana. The study conformed to the principles of the Helsinki Declaration of 1975 (as revised 1983 and 2000) [7]. Informed consent was obtained from all participants.

The study took place in six villages in the Nzema East district in the Western Region of Ghana. The villages are located on the coast where three rivers Ankobra, Ebi and Fia flow into the Gulf of Guinea. Several lagoons are located in this area near to the villages offering breeding sites for the mosquito vector, and 10–15% of inhabitants are microfilaraemic. The primary occupation of male villagers is as fishermen and farmers.

Male residents in the six villages were initially screened for microfilariae (mf) by night blood examination between 9 pm and 11 pm by thick smear.

31 men were found to be positive for mf and these, along with 2 other individuals who were mf negative, but presented with hydrocoele, were enrolled in the study (n = 33, range 17 – 56 years, median 32 years).

A patient questionnaire was completed for each participant with patient number, village number, age and history of antifilarial drug intake during the last two years. All patients were clinically examined for sequela of lymphatic filariasis such as hydrocoele, lymphoedema, ulcers and swelling of inguinal and/or femoral lymph nodes.

29 patients consented to collection of venous blood, which was used to more accurately quantify mf counts (This was collected between the hours of 10 pm and 12 am). Briefly, mf was assessed after filtering 0.1 – 7 ml of venous blood (depending on the mf load screened in the thick smear) through a Whatman Membrane Polycarbonate 25 mm Nucleopore 5 µm filter (Eurolab Merck, Darmstadt / Germany). The filters were Giemsa stained for mf-counting.

Semi-quantitative detection of circulating adult filarial antigen was determined by use of an Og4C3 ELISA test kit (M/S TropBio® kit, Tropical Biotechnology Pty Ltd, Townsville, Queensland, Australia) on 50 µl of serum (diluted 1:4). Colour intensity for a given serum sample was compared by eye to pre-diluted standards from the manufacturer (levels: 32000, 8192, 2048, 512, 128, 32, <10 antigen units (AU), corresponding to titer groups 7, 6, 5, 4, 3, 2, 1 whereby level 32000 = titer group 7, and so on until <10 = titer group 1). Titer group 3 is considered equivocal, groups 2 and 1 are considered antigen negative.

Ultrasound examination

Ultrasound examination was carried out between 2 pm and 7 pm in a darkened room using a SonoSite 180 PLUS hand-carried ultrasound system (SonoSite Inc.; Washington, USA <http://www.sonosite.com/>) equipped with an L 38 mm 5–10 MHz linear array transducer. For scrotal ultrasound a frequency of 7.5 MHz was used. The men were examined in a supine position in order to reduce

Table 1: Distribution of patients in titer group (as measured by Og4C3 ELISA) (AU = Antigen Units)

Titer group	7 (32000 AU)	6 (8192 AU)	5 (2048 AU)	4 (512 AU)	3 (128 AU)	2 (32 AU)	1 (< 10 AU)
No. patients (n = 29)	24 (82.8%)	2 (6.9%)	1 (3.4%)	0 (0%)	0 (0%)	0 (0%)	2 (6.9%)

interference by movements of the patients themselves. Ultrasound gel was kept at room temperature to reduce interference from the cremasteric muscle.

In each patient the scrotum was first scanned in transverse sections of the right and the left side and then in longitudinal sections. The transducer was positioned in panorama-mode at each section to provide more information and better localization of the worm nests. The examiner took print outs and Digital Video sequences of the worm nests by keeping the transducer in a 90° angle to the skin surface in transverse and longitudinal sections.

Every worm nest detected by the typical movements of the adult worms (FDS) in two-dimensional b-mode search was confirmed by one-dimensional m-mode imaging. The m-mode is defined as a single beam of ultrasound whereby the reflected signals are displayed as dots of varying intensities over time.

Colour Power Doppler (CPD) and Pulse Wave Doppler (PWD) imaging were used as additional tools to differentiate the filaria dance sign of adult worms in lymphatic vessels from blood flow in veins and arteries. The Colour Power Doppler shows the movements of lymphatic fluids induced by the worms as irregular red signals in different parts of the worm nest, in contrast to pulsating signals due to blood flow in arteries. Before using the PWD, the nests were first visualized by b-mode imaging. The caliper was positioned where the filaria dance sign was seen. After the switch to the Pulse Wave Doppler mode, the signals on top of the neutral line were seen as the movement of the worms in direction to the transducer, while the signals below the neutral line were the movements of the worms away from the transducer.

Hydrocele was defined according to the criteria in the WHO-issued manual of diagnostic ultrasound [8], as fluid in the scrotum surrounding the testis with an echo free region, varying in size and position. The dimensions of hydrocele were recorded by freezing the b-mode image and measured in transverse and longitudinal diameter. In cases of very big hydrocele, where the hydrocele was larger than the length of the transducer (3.8 cm), the hydrocele was documented by taking print outs and videos of the

part of the fluid that surrounded the testis (see additional file 1,2,3,4,5,6,7,8,9).

Documentation method

Ultrasound findings were documented by print outs of each worm nest in all patients in b- and m-mode as well as by print outs of the hydroceles. Digital Video sequences of each worm nest were recorded in b-, m-mode and Colour Power Doppler on mini DV-tapes, using a SONY-PC 120E PAL Handycam® (Sony Corporation, Japan <http://www.sony.com/>) which was directly connected to the ultrasound machine. Digital Video sequences were edited using Final Cut Pro 3® (Apple Computer Inc., California, USA <http://www.apple.com/finalcutpro/>) and exported, using QuickTime® Pro (Apple Computer Inc., California, USA <http://www.apple.com/quicktime/upgrade/>), as MPEG-1 video (Moving Picture Experts Group <http://mpeg.telecomitalialab.com/>).

At the end of the study all patients were treated with ivermectin (4 tablets à 3 mg). Shortly thereafter, there was the onset of mass treatment with ivermectin and albendazole in the district.

Results

Study participants

33 men between the ages of 17 and 56 years (median 32 years) participated in the study.

In 27 (81.8%) men, mf counts were found with a range of 10 – 10760 mf/ml (median 320 mf/ml). Four men (12.1%) were mf-negative. The remaining two (6.1%) patients were only willing to undergo ultrasound examination, but were known to be mf-positive eight months earlier.

8 (24.2%) of the participants of this study had taken ivermectin (4 tablets à 3 mg) eight months before ultrasound and blood examination, whereas 25 (75.8%) patients had not been treated for filariasis before examination.

The results of the Og4C3 ELISA are shown in Table 1.

There was no clear correlation between the number of worm nests detected by ultrasonography and the level of circulating adult filarial antigen (as measured by Og4C3

Table 2: Distribution of adult worm nest locations as revealed by scrotal ultrasound

Position	Supra-testicular	Mid-testicular	Infra-testicular	Total
Right scrotum	14 (14.9%)	9 (9.6%)	16 (17%)	39 (41.5%)
Left scrotum	23 (24.5%)	8 (8.5%)	24 (25.5%)	55 (58.5%)
Total	37 (39.4%)	17 (18.1%)	40 (42.6%)	94 (100%)

Table 3: Number of adult worm nests detected in patients who had been previously treated with ivermectin before ultrasound examination and in untreated patients.

Treatment	All patients / No. nests	Hydrocele patients / No. nests
Ivermectin	8 / 19 (24.2 % / 20.2 %)	3 / 7 (33.3 % / 28.0 %)
Untreated	25 / 75 (75.8 % / 79.8 %)	6 / 18 (66.6 % / 72.0 %)
Total	33 / 94 (100 % / 100 %)	9 / 25 (100 % / 100 %)

ELISA), nor between mf count and the number of worm nests.

Patients with hydrocele

In four men (12.1%) a hydrocele was suspected based on findings during clinical examination. Upon ultrasound examination, 9 (27.3%) out the 33 patients were found to have hydroceles.

Two men with hydrocele were amicrofilaraemic, six patients with hydrocele were mf positive and one patient (who declined to be tested for mf) with hydrocele was known to be mf positive eight months previously. Mf counts ranged from 248 to 4640 mf/ml (median 1493 mf/ml). In patients with hydrocele we found 25 worm nests (Table 3). None of the patients had lymphoedema or ulcers of the lower extremities.

Ultrasound findings

Worm nests

In ultrasonography, at least 1 worm nest was detected in each participant, characterized by a dilated lymphatic vessel with 1 or more worms exhibiting the filaria dance sign [3,4,6]. The number of worm nests per individual varied from 1 to 5 (median 3). A total of 94 worm nests were detected: 39 (41.5%) worm nests in the right scrotum and 55 (58.5%) in the left scrotum. 37 (39.4%) nests were located in supra-testicular, 17 (18.1%) in mid-testicular and 40 (42.5%) in infra-testicular position (Table 2 & 3).

Measurement of dilated lymphatic vessels

The diameters of the worm nests were measured in cm using m-mode imaging. The high quality of the m-mode imaging in the Sonosite 180 Plus shows the phasic motion

of adult worms within the dilated lymphatic vessel, allowing a precise measurement since the wall of the vessel could be determined exactly. In every worm nest the examiner took the largest diameter of the vessel in transverse sections. The diameter of the 94 worm nests detected varied between 0.2 cm and 2 cm (median 0.6 cm).

Representative examples of worm nests

Figure 1 shows the procedure of documentation performed for every worm nest. The upper left image displays, in b-mode, a worm nest with a large volume of free lymphatic fluid, followed by the positioning of the cursor for the m-mode function. The upper right image shows the m-mode image where the adult worms are seen as wavy bands. The middle left image shows again the b-mode image of the same worm nest, followed by the middle right image which displays a Colour Power Doppler image. In this mode the movements of the worms can be detected easily, causing an irregular red Doppler signal at different locations within the lymphatic vessel, due to the moving of fluid by the worm(s).

The lower left image shows, in b-mode, the position of the caliper for the Pulse Wave Doppler which is shown in the lower right image. In this mode, the movements of the adult worms can be seen as undulating bands with sharp peaks (the turquoise arrowhead depicts an example).

In Figure 1, images depict transverse sections and the worm nest is located in para-testicular position.

Figure 2 presents a smaller worm nest with less lymphatic fluid around the adult worm than in Figure 1. This worm nest is documented in transverse sections. According to

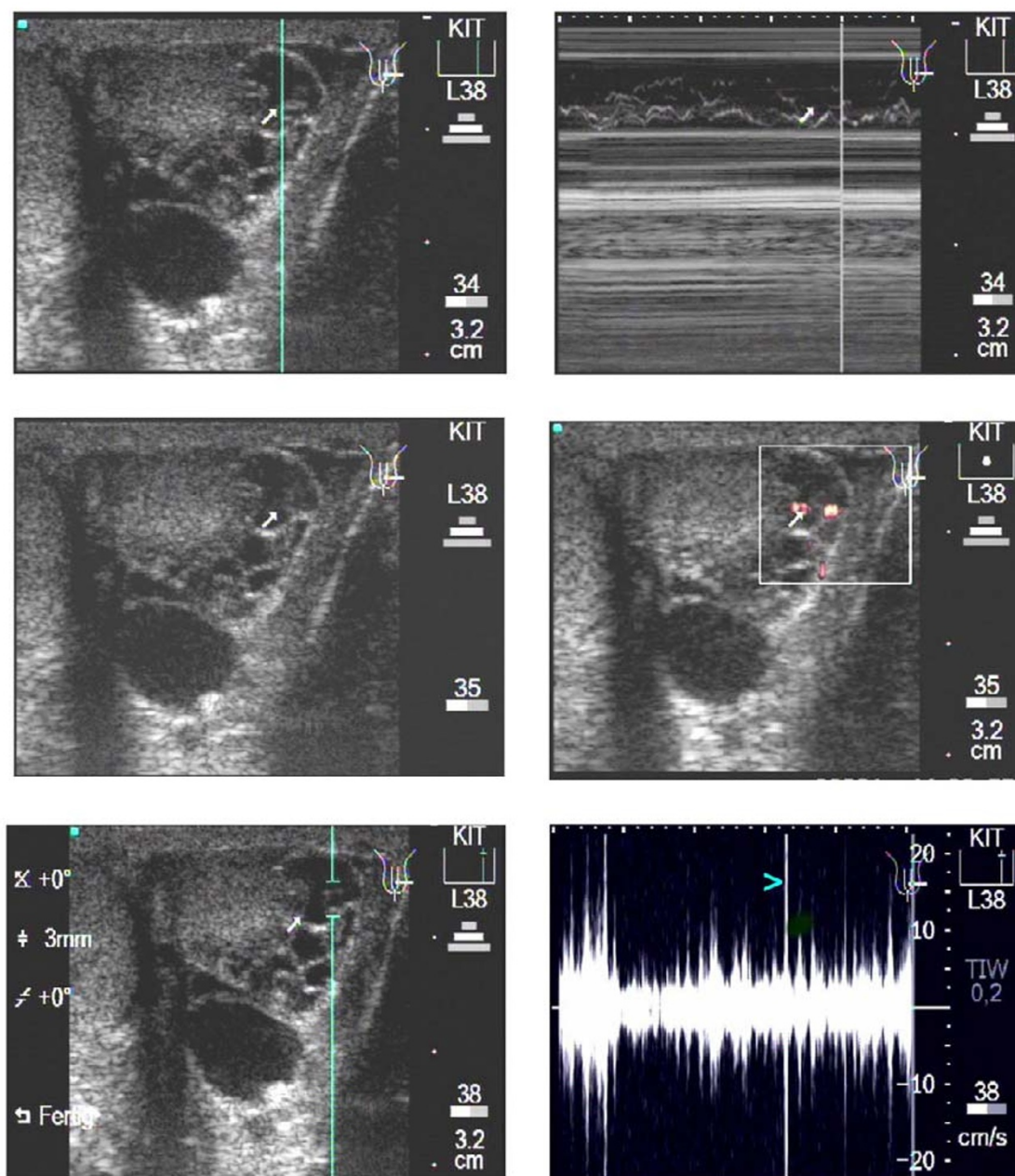

**Figure 1**

Transverse scan of a patient's left testis. Upper left: In para-testicular position an enlarged lymphatic vessel with one or more adult worms can be seen (arrow). The blue line depicts the cursor position of the following m-mode, upper right. The corresponding video image can be seen as Additional File 1: Movie1A.mpg. Middle left: The same worm nest as seen above. Middle right: The use of the Colour Power Doppler shows that this worms nests contains much free lymphatic fluid which induces a red signal due to the worm movements in different parts of the worm nest. Different to vessels, the signal is non-rhythmic and non-pulsating. The corresponding video image can be seen as Additional File 2: Movie1B.mpg. Lower left: The same worm nests as seen above. The caliper marks the position at which the Pulse Wave Doppler (PWD) is performed. Lower right: After switch to the PWD mode the filaria dance sign (FDS) is seen as an undulating band as a function of time, with sharp, irregular peaks (turquoise arrowhead). The corresponding video image can be seen as Additional File 3: Movie1C.mpg.

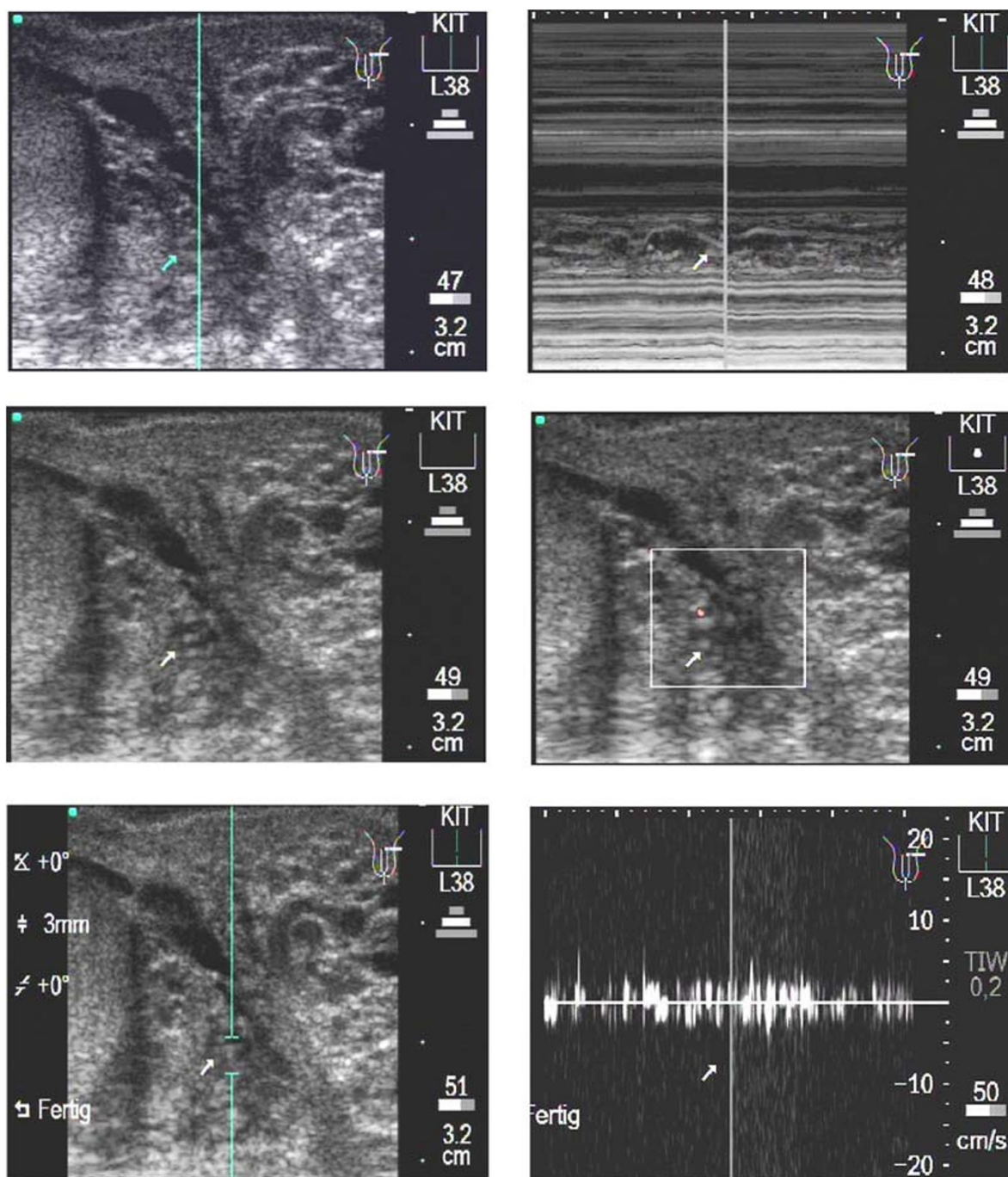

Figure 2

Transverse scan of a patient's left testis. Upper left: The b-mode image shows the worm nest (arrow) in para-testicular location with the cursor (blue line) positioned for the following m-mode image. Upper right: In the m-mode image the body wall (arrow) of the adult worms is detectable as double layers in form of wavy bands. The corresponding video image can be seen as Additional File 4: Movie2A.mpg. Middle left: The same worm nests as above. In contrast to the worm nest seen in fig. 1 this worm nest is smaller and contains less lymphatic fluid. Middle right: The Colour power Doppler-mode shows clearly less red signals than in Fig. 1 (middle right, or movie 1B). The corresponding video image can be seen as Additional File 5: Movie2B.mpg. Lower left: The same worm nests as above. The caliper for the PWD is positioned where the worm nest is located. Lower right: The following PWD confirms the fact that this worm nest is smaller than the one Fig. 1, as documented by lower peaks, again characterized by the irregular undulating band in contrast to pulsating amplitudes caused by arteries. The corresponding video image can be seen as Additional File 6: Movie2C.mpg.

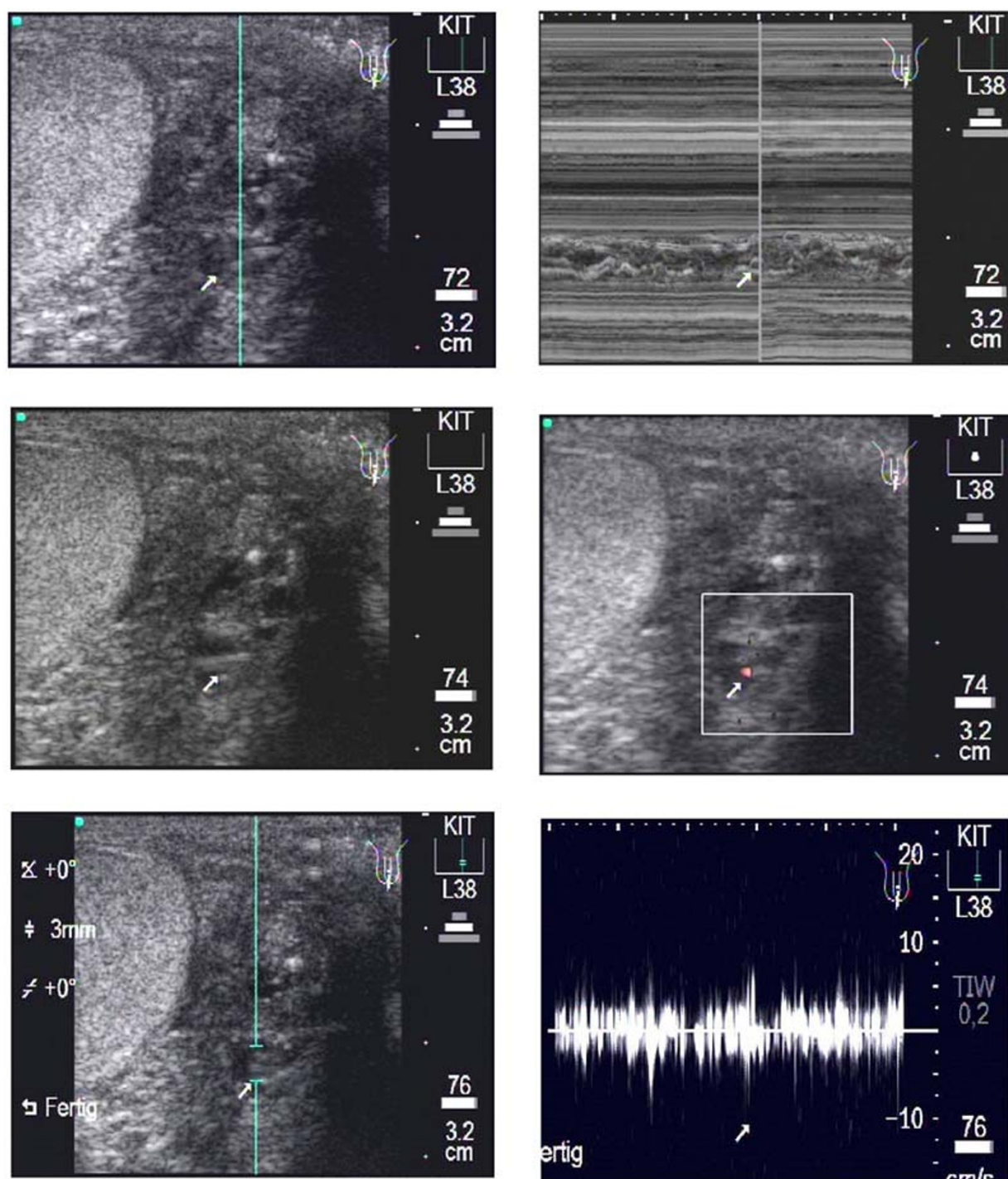

Figure 3

Longitudinal scan of a patient's left testis. Upper left: A medium sized para-testicular worm nest (arrow) is presented in this b-mode image. Upper right: The following m-mode section is positioned at the location of the largest diameter of the worm nest. The corresponding video image can be seen as Additional File 7: Movie3A.mpg. Middle left: The same worm nest as above. Middle right: The Colour Doppler-mode presents very few red signals as sign of less lymphatic fluid moved by the adult worms in this dilated lymphatic vessel. The corresponding video image can be seen as Additional File 8: Movie3B.mpg. Lower left: The same worm nest as above. The caliper for the PWD is positioned where the worm nest is located. Lower right: The Pulse Wave Doppler-mode confirms the medium sized worm nest by the irregular undulating band caused by the typical movements of the adult worms. The corresponding video image can be seen as Additional File 9: Movie3C.mpg.

our method of documentation we first (upper left) recorded the b-mode image of the worm nest followed by the m-mode image (upper right). In this m-mode image the body wall of the adult worm can be visualized as double layers in form of wavy bands. The Colour Power Doppler in the middle right image presents the irregular movements of the adult worms which makes it easy to differentiate this pattern from regularly pulsating arteries or veins. The lower left image shows the position of the caliper for the Pulse Wave Doppler. In the lower right image, after the switch to this mode an undulating band as function of worm movement over time is shown.

Below and to the left of the main nest there is clearly another, smaller, nest to be seen.

Figure 3 follows the same method of documentation as in Figures 1 and 2. It shows longitudinal sections of a paratesticular worm nest. The body of the adult worm is again seen as double layers in m-mode imaging. This worm nest is medium sized. In Colour Power Doppler mode there is less lymphatic fluid that causes nearly no color signal. The Pulse Wave Doppler image an irregular undulating band with smaller amplitudes than in Figure 1, which confirms that this lymphatic vessel is less dilated than the one seen in Figure 1, but also contains one or more worms.

Discussion

Several recent studies have shown the value of ultrasonography in the diagnosis of lymphatic filariasis as a non-invasive and cost-effective tool [3,4,6,9–12]. Ultrasonography offers a suitable method to detect adult worm nests as well as the degree of dilatation in the lymphatic vessels [5].

In the present study the filarial dance sign was observed in all microfilaremic patients, which is higher than that reported by Faris et al., [6] and by Norões et al., [13] who described that in 37% and 80% of the microfilaremic men respectively, worm nests were detected.

Increased sensitivity of ultrasonography in our study may be related to higher intensities of infection in Ghana and / or a higher tropism of adult *Wuchereria bancrofti* worms for the scrotal area in these patients related to unknown host factors. By using the Pulse Wave Doppler we were able to verify even less enlarged lymphatic vessels as worm nests, by the characteristic pattern of irregular worm movements in this mode, which in a few cases may not have been detected when using b- or m-mode imaging only. Conversely, in vessels below a diameter of 0.2 cm it becomes increasingly difficult without a PWD to clearly differentiate between dancing worms and the flow of arteries or veins because the typical pulsations are harder to detect in b-mode only.

In this study, two patients were included with ultrasound findings, but found to be negative for circulating antigen, (as measured by Og4C3 ELISA). These patients were also amicrofilaremic (0 mf / 7 ml blood filtered). This confirms results of recent studies [12] where worm nests in the scrotal area were detected in patients who tested amicrofilaremic at the time point of examination. Our study also confirms that the sensitivity of the Og4C3 assay may be low in persons who are microfilaria-negative or have a mf density of < 1 mf/ml [14,15]. The data also show that the administration of ivermectin 8 months prior to ultrasound examination in a subgroup of patients did not affect the number of worm nests, as expected from the action of this drug (Table 3).

b- and m-mode imaging

There are different methods to measure and to present the worm nests [4,6]. However, the adult worms are detected by b-mode imaging first and can then be confirmed by m-mode imaging, where the worms are seen as wavy bands, and / or by using further Doppler techniques. In our study by using the m-mode imaging, the body wall of the adult worms of *W. bancrofti* could be visualized as double layers within the dilated lymphatic vessels. The diameter of the lymphatic vessel could be measured easily in this mode.

Colour Power Doppler

Using the Colour Power Doppler (CPD) it is shown that in dilated lymphatic vessels the movement of the lymphatic fluid can be visualized in form of a red color signal. This contributes to the movements of the adult worms in large worm nests with a lot of lymphatic fluid around the adult worms. However, there is a clear difference in the CPD signal of adult worms compared to arteries and veins since the worm signals do not follow a pulsating rhythm but show irregular red signals within the dilated lymphatic vessel.

Pulse Wave Doppler

An innovative additional method originally published by Amaral et al. [3] and corroborated by Faris et al. [6], is the Pulse Wave Doppler (PWD) technique where the worm nests are first detected by b-mode imaging. After the switch to the Pulse Wave Doppler mode, the signals on top of the neutral line in this mode are seen as the movements of the worms in direction to the transducer while the signals below the neutral line are movements of the worms away from the transducer. Faris et al., described in detail the advantage of the PWD as a technique which facilitates the examination by allowing differentiation of scrotal lymphatic vessels from veins and arteries that have characteristic appearance due to unidirectional flow [6].

In the present study we used both Doppler techniques in order to compare the images and to get unequivocal

findings. A pulsating rhythm was seen in arteries, whereas the worm movements in both Doppler-modes appear to be irregular. The data confirm earlier studies that the PWD can be an effective additional tool to differentiate exactly between blood vessels and adult worms moving in dilated lymphatic vessels.

If one has to make a choice between either one of the two Doppler modes, we would clearly favor the PWD which allows to monitor these movements over time and thus, in print version only. In addition, the PWD technique could bring a major benefit in the future by facilitating the monitoring of worm movement speed, which may slow down when the worms degenerate as a result of treatment with a macrofilaricidal drug. The extra cost of this device amounts to approx. 20% of the machine.

Conclusion

The purpose of this study was to provide a digital method of documenting scrotal ultrasonographic findings in lymphatic filariasis by making "real time" MPEG-1 video from scrotal ultrasound examinations available on the Internet. In particular in the b-mode and the Colour Doppler mode, the film sequences offer an impression of the filaria dance sign within the lymphatic vessels. While the m-mode imaging shows the phasic motion of the adult worms as wavy bands presenting the body wall of the adult worm as a double layer structure, the Pulse Wave Doppler mode shows the worm movements as a function of time seen as an undulating band.

This digital method of documentation offers the possibility to compare, over long distances, pathological findings in the lymphatic vessels of those infected with *Wuchereria bancrofti*.

Authors' contributions

S. Mand recruited the patients, did the ultrasound examination, obtained blood samples, compiled the data and wrote the paper draft. Y. Marfo-Debrekyei performed patient management during recruitment and ultrasound examinations. M. Dittrich participated with supervision of the ultrasound techniques and interpreted the ultrasound findings. K. Fischer performed the microfilaraemia analysis and Og4C3 ELISA tests. O. Adjei did preparatory studies for proper selection of villages, negotiations with the village elders, and performed the ethical clearance. A. Hørauf designed and supervised the study, participated with patient recruitment and ultrasound examinations, compiled the data and edited the final manuscript version.

Additional material

Additional File 1

Transverse scan of left testis. In para-testicular position an enlarged lymphatic vessel can be seen (arrow). One or more adult worms are detectable by their typical movements (filaria dance sign, FDS). The following m-mode imaging presents the dilated lymphatic vessels, containing moving adult worms, as a section marked by the cursor in the b-mode image.

Click here for file

[<http://www.biomedcentral.com/content/supplementary/1475-2883-2-3-S1.mpg>]

Additional File 2

Transverse scan of left testis. The same worm nest as seen in Figure 1A in b-mode imaging. The following use of the Colour Power Doppler shows that this worms nests contains much free lymphatic fluid which induces an irregular red signal due to the worm movements in different parts of the worm nest.

Click here for file

[<http://www.biomedcentral.com/content/supplementary/1475-2883-2-3-S2.mpg>]

Additional File 3

Transverse scan of left testis. The same worm nests as seen in movie 1A and 1B. The caliper marks the position at which the PWD is performed. After switch to the Pulse Wave Doppler-mode the filaria dance sign (FDS) is seen as an undulating band as a function of time, with sharp, irregular peaks (turquoise arrowhead).

Click here for file

[<http://www.biomedcentral.com/content/supplementary/1475-2883-2-3-S3.mpg>]

Additional File 4

Transverse scan of left testis. The b-mode image shows the worm nest (arrow) in para-testicular location with the cursor positioned for the following m-mode image (below and to the left of the main nest, there is another, smaller, nest visible). In the m-mode image the body wall (arrow) of the adult worms is detectable as double layers in form of wavy bands.

Click here for file

[<http://www.biomedcentral.com/content/supplementary/1475-2883-2-3-S4.mpg>]

Additional File 5

Transverse scan of left testis. The same worm nests as seen in movie 2A. In contrast to the worm nest seen in movie 1A-C this worm nest is smaller and contains less lymphatic fluid. The Colour power Doppler-mode shows clearly less red signals than movie 1B.

Click here for file

[<http://www.biomedcentral.com/content/supplementary/1475-2883-2-3-S5.mpg>]

Additional File 6

Transverse scan left normal testis. The same worm nest as seen in movie 2A. The caliper is positioned where the worm nest is located. The following Pulse Wave Doppler-mode confirms the fact that this worm nest is smaller than the one in movie 1A-C as documented by lower peaks, again characterized by the irregular undulating band in contrast to pulsating amplitudes caused by arteries.

Click here for file

[<http://www.biomedcentral.com/content/supplementary/1475-2883-2-3-S6.mpg>]

Additional File 7

Longitudinal scan left testis. A medium sized para-testicular worm nest (arrow) is presented in this b-mode image. The following m-mode section is marked by the positioned cursor at the location of the largest diameter of the worm nest.

Click here for file

[<http://www.biomedcentral.com/content/supplementary/1475-2883-2-3-S7.mpg>]

Additional File 8

Longitudinal scan left testis. The same worm nest as seen in movie 3A. The Colour Doppler-mode presents very few red signals as sign of less lymphatic fluid moved by the adult worms in this dilated lymphatic vessel.

Click here for file

[<http://www.biomedcentral.com/content/supplementary/1475-2883-2-3-S8.mpg>]

Additional File 9

Longitudinal scan left testis. The same worm nest seen as in movie 3A. The Pulse Wave Doppler-mode confirms the medium sized worm nest by the irregular undulating band caused by the typical movements of the adult worms.

Click here for file

[<http://www.biomedcentral.com/content/supplementary/1475-2883-2-3-S9.mpg>]

Acknowledgements

We would like to thank the individuals of the District Health Management Nzema East, Western Region, Ghana, for their cooperation. We would like to thank Dr Schueler, Bernhard-Nocht-Institute, Hamburg, for help with the preparing the real time MPEG-I movies. We are obliged to the members of the KCCR for excellent support in our study.

We are grateful for the financial support by the German Research Foundation (DFG grant Ho 2009/I-3), the European Commission (grant ICA4-CT-2002-10051), the VW-Foundation (grant I/73952) and the Caritas Charity.

References

- Ottesen EA **The Global Programme to Eliminate Lymphatic Filariasis** *Trop. Med. Int. Hlth.* 2000, **5**:591-594
- Anonymous **The Global Alliance for the Elimination of Lymphatic Filariasis - Epidemiology** <http://www.filaria.org/> 2002,
- Amaral F, Dreyer G, Figueredo-Silva J, Norões J, Cavalcanti A, Samico SC, Santos A and Coutinho A **Live adult worms detected by ultrasonography in human Bancroftian filariasis** *Am. J. Trop. Med. Hyg.* 1994, **50**:753-757
- Dreyer G, Amaral F, Norões J and Medeiros Z **Ultrasonographic evidence for stability of adult worm location in bancroftian filariasis** *Trans. R. Soc. Trop. Med. Hyg.* 1994, **88**:558
- Dreyer G, Addiss D, Roberts J and Norões J **Progression of lymphatic vessel dilatation in the presence of living adult Wuchereria bancrofti** *Trans. R. Soc. Trop. Med. Hyg.* 2002, **96**:157-161
- Faris R, Hussain O, El Setouhy M, Ramzy RM and Weil GJ **Bancroftian filariasis in Egypt: visualization of adult worms and subclinical lymphatic pathology by scrotal ultrasound** *Am. J. Trop. Med. Hyg.* 1998, **59**:864-867
- World Medical Association **The Helsinki Declaration** http://www.wma.net/e/policy/17-c_e.html 2000,
- Manual of Diagnostic Ultrasound** (Edited by: Palmer P) World Health Organisation in collaboration with the World Federation for Ultrasound in Medicine and Biology 1995,
- Dreyer G, Norões J, Amaral F, Nen A, Medeiros Z, Coutinho A and Addiss D **Direct assessment of the adulticidal efficacy of a**

- single dose of ivermectin in bancroftian filariasis** *Trans. R. Soc. Trop. Med. Hyg.* 1995, **89**:441-443
10. Dreyer G, Amaral F, Norões J, Medeiros Z and Addiss D **A new tool to assess the adulticidal efficacy in vivo of antifilarial drugs for bancroftian filariasis** *Trans. R. Soc. Trop. Med. Hyg.* 1995, **89**:225-226
 11. Dreyer G, Addiss D, Norões J, Amaral F, Rocha A and Coutinho A **Ultrasonographic assessment of the adulticidal efficacy of repeat high-dose ivermectin in bancroftian filariasis** *Trop. Med. Int. Health* 1996, **1**:427-432
 12. Dreyer G, Santos A, Norões J, Amaral F and Addiss D **Ultrasonographic detection of living adult Wuchereria bancrofti using a 3.5-MHz transducer** *Am. J. Trop. Med. Hyg.* 1998, **59**:399-403
 13. Norões J, Addiss D, Amaral F, Coutinho A, Medeiros Z and Dreyer G **Occurrence of living adult Wuchereria bancrofti in the scrotal area of men with microfilaremia** *Trans. R. Soc. Trop. Med. Hyg.* 1996, **90**:55-56
 14. Rocha A, Addiss D, Ribeiro ME, Norões J, Baliza M, Medeiros Z and Dreyer G **Evaluation of the Og4C3 ELISA in Wuchereria bancrofti infection: infected persons with undetectable or ultra-low microfilarial densities** *Trop. Med. Int. Health* 1996, **1**:859-864
 15. Simonsen PE and Dunyo SK **Comparative evaluation of three new tools for diagnosis of bancroftian filariasis based on detection of specific circulating antigens** *Trans. R. Soc. Trop. Med. Hyg.* 1999, **93**:278-282

Publish with **BioMed Central** and every scientist can read your work free of charge

"BioMed Central will be the most significant development for disseminating the results of biomedical research in our lifetime."

Sir Paul Nurse, Cancer Research UK

Your research papers will be:

- available free of charge to the entire biomedical community
- peer reviewed and published immediately upon acceptance
- cited in PubMed and archived on PubMed Central
- yours — you keep the copyright

Submit your manuscript here:
http://www.biomedcentral.com/info/publishing_adv.asp

