

## CASE REPORT

## Open Access



# Transitional cell carcinoma with extension of the renal vein and IVC tumor thrombus: report of three cases and literature review

Mingyang Li, An Shi, Wen Kong, Jin Zhang, Yonghui Chen, Jiwei Huang\* and Yiran Huang\* 

## Abstract

**Background:** Transitional cell carcinoma (TCC) originating from the renal pelvis with a venous tumor thrombus is a rare entity. However, clinicians should be aware of it because of its high malignancy and poor prognosis.

**Case presentation:** Here, we report three cases of pathologically confirmed TCC originating from the renal pelvis with extension into the renal vein or inferior vena cava (IVC). Of these patients, two are males and one is female (58~73 years old). Their main symptom is flank pain; besides, gross hematuria and weight loss is observed in one of the patients. Computed tomography (CT) scan of the first patient revealed multiple space-occupying lesions in the left renal pelvis and left medium and lower ureter with a tumor thrombus in the left renal vein. CT scan of the second patient revealed a right renal mass and extension into the IVC. Abdominal magnetic resonance imaging (MRI) of the third patient showed a soft tissue mass in the region of the left renal sinus, and the signal of the soft tissue was observed in the left renal vein. The preoperative diagnoses of the first and third patient were TCC, while the second patient was renal cell carcinoma (RCC). Two patients with the preoperative diagnosis of TCC underwent laparoscopic radical nephroureterectomy with thrombectomy, and the other patient underwent radical nephrectomy with thrombectomy. The surgeries were successful. Although two of our patients underwent chemotherapy and radiotherapy, they died 2 and 19 months after the surgery, respectively. The other patient refused any adjuvant therapy and died 3 months after the operation.

**Conclusions:** Compared to the extension of RCC to the renal vein or IVC, extension of TCC to the renal vein or IVC is rare. TCC with a venous tumor thrombus is often misdiagnosed as RCC. However, a correct preoperative or intraoperative diagnosis is of great importance to decide surgical strategy. Laparoscopic radical nephroureterectomy with thrombectomy may be a safe and feasible operative method in treatment of TCC with a renal vein thrombus. The prognosis of such cases is poor even if chemotherapy and radiotherapy are scheduled.

**Keywords:** Renal pelvic tumor, Transitional cell carcinoma, Tumor thrombus

## Background

Renal cell carcinoma (RCC) and adenocarcinoma account for about 85% of all solid neoplasms of the kidney [1], while transitional cell carcinoma (TCC) accounts for 10 to 15% of all primary renal malignancies [2]. Although a venous tumor thrombus is not uncommon in RCC, TCC with a venous tumor thrombus is rare. So far, it has been described in 26

English-language literatures [1–26], and it was often misdiagnosed as RCC preoperatively in the literature. Usually, the operative method in treatment of TCC with a venous tumor thrombus is open radical nephroureterectomy with thrombectomy. Herein, we presented three cases of pathologically confirmed TCC originating from the renal pelvis with extension into the renal vein or inferior vena cava (IVC), and two of our patients underwent laparoscopic surgeries.

\* Correspondence: [jiwei.huang@outlook.com](mailto:jiwei.huang@outlook.com); [yryuangrenji@163.com](mailto:yryuangrenji@163.com)  
Department of Urology, Renji Hospital, School of Medicine, Shanghai Jiao  
Tong University, 1630 Dongfang Road, Shanghai 200127, China

## Case presentation

### Case 1

A 73-year-old man who had been suffering from left flank pain for 20 days was referred to our outpatient clinic for evaluation and treatment. No significant past medical or surgical history was elicited. No palpable abdominal mass was detected during the physical examination. His laboratory evaluation revealed mild renal function impairment (white blood cell count [WBC]  $9.41 \times 10^9/L$ , hemoglobin [Hb] 144 g/L, percentage of neutrophil cell 78.4%, platelet count [PLT]  $234 \times 10^9/L$ , lactate dehydrogenase [LDH] 528 U/L, blood urea nitrogen [BUN] 6.70 mmol/L, creatinine [Cr] 124.3  $\mu\text{mol/L}$ , C-reactive protein [CRP] 28.0 mg/L, and erythrocyte sedimentation rate [ESR] 37). Urinalysis showed microscopic hematuria and proteinuria.

A plain abdominal X-ray revealed a suspected left renal mass. A three-phase computed tomography (CT) urography revealed left hydronephrosis and multiple space-occupying lesions in the left renal pelvis and left medium and lower ureter. The left renal parenchyma was totally invaded and multiple enlargements of lymph nodes were seen in the aortocaval area. Thus, a TCC was highly suspected. Furthermore, an abdominal CT angiography showed a tumor thrombus in the left renal vein. No obvious metastasis was observed on chest CT except for some tiny nodules.

As the preoperational diagnosis was TCC from the left renal pelvis with the left renal vein thrombus, left laparoscopic radical nephroureterectomy with thrombectomy and regional lymphadenectomy were performed. No neoplasm was observed in intraoperative cystoscopy examination. The left kidney was enlarged, solid, and adherent to perirenal fat. The left medium and lower ureter was dilated, solid, and adherent to iliac vessels. The thrombus was gently milked back into the left kidney and removed along with the kidney.

Gross examination of the specimen showed necrosis in the left renal calyx and wall of the left medium and lower ureter. Postoperative histopathological examination revealed high-grade TCC ( $16 \times 9 \times 10$  cm) (according to the 2004 WHO classification), which infiltrated parenchyma and perirenal fat diffusely and extended into the renal vein. Postoperative histopathology also showed multiple para-aortic lymphatic metastases, of which the biggest one was 6 cm (pT4N3M0). No microscopic lymphovascular invasion was observed. The margin of the ureter was negative.

No significant event was observed during the perioperative period. The patient underwent chemotherapy in another center, but the regimen was not recorded. The patient died 2 months after the operation.

### Case 2

A 58-year-old man who had been suffering from right flank pain for 1 year complained of aggravation of the pain for 1 month. Furthermore, there was a weight loss of 10 kg of the patient over the past 1 year. Neither palpable abdominal mass nor renal percussive pain was detected during the physical examination. The result of laboratory examination was almost normal except for the increase of CRP level (WBC  $6.24 \times 10^9/L$ , Hb 118 g/L, PLT  $96 \times 10^9/L$ , BUN 7.10 mmol/L, Cr 104.1  $\mu\text{mol/L}$ , and CRP 11.50 mg/L). Urinalysis showed microscopic hematuria and proteinuria.

An abdominal CT showed a right renal mass and extension into the IVC. Nothing was abnormal on chest CT. The same finding was also showed on a PET/CT. According to the radiographic imaging findings, we suggested the diagnosis to be right RCC without metastasis. Then, the patient underwent open right radical nephrectomy and thrombectomy without regional lymphadenectomy. After ligation of the right renal artery, the contralateral renal vein, proximal and distal IVC were partially clamped to prevent the thrombus from falling off. The tumor thrombus was then completely removed. At surgery, we found severe adhesion of the right renal hilum to the IVC and an enlarged lymph node near the right renal pedicle. The operation was successful. No complications were observed during the perioperative period.

Postoperative histopathological examination revealed high-grade TCC ( $10 \times 8 \times 5.5$  cm), which infiltrated parenchyma, with massive necrosis. The thrombus also consisted of high-grade TCC. The perirenal fat was negative of carcinoma cell (pT3N0M0), while the margin of ureter was positive. No microscopic lymphovascular invasion was observed. As for adjuvant therapy, the patient received radiation therapy for 1 month and chemotherapy with taxol and carboplatin for one cycle. The patient died of cancer 19 months after the surgery.

### Case 3

A 68-year-old woman presented to our outpatient clinic with asymptomatic gross hematuria and left flank pain for 1 month. The patient had a history of diabetes mellitus for 10 years and lacunar infarction for 1 year. The physical examination was normal. The results of routine laboratory examinations were remarkable for leukocytosis and mild anemia (WBC  $12.66 \times 10^9/L$ , Hb 103 g/L, percentage of neutrophil cell 79.7%, PLT  $177 \times 10^9/L$ , BUN 7.00 mmol/L, Cr 115.0  $\mu\text{mol/L}$ , CRP 8.360 mg/L, ESR 30). Her urinary nuclear matrix protein 22 (NMP 22) was weakly positive.

A renal contrast-enhanced ultrasonography revealed left hydronephrosis and a space-occupying



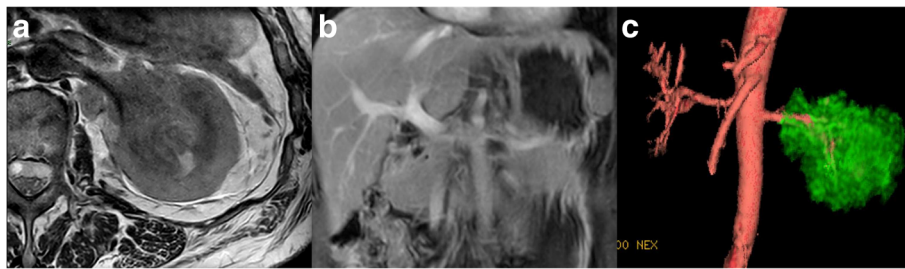

**Fig. 1** Radiological findings of renal pelvic TCC with renal vein thrombosis. **a** Case 3: axial MRI image showed a soft tissue mass in the region of the left renal sinus with parenchyma and perirenal fat infiltrated. The signal of soft tissue was also seen in the left renal vein. **b** Case 3: coronal MRI image showed renal vein thrombosis. **c** Case 3: MRI 3D reconstruction image showed a mass in the region of the left kidney

lesion in the left renal pelvis, which was suggested to be renal pelvic carcinoma, with a thrombus in the left renal vein. Abdominal magnetic resonance imaging (MRI) showed a soft tissue mass in the region of the left renal sinus with parenchyma and perirenal fat infiltrated. The signal of soft tissue was also seen in the left renal vein (Fig. 1). Multiple retroperitoneal lymph node metastases were suspectable. No obvious distant metastasis was observed on chest CT or bone scanning. Thus, left invasive TCC with the renal vein tumor thrombus was strongly suspected preoperatively.

Then, the patient underwent left laparoscopic radical nephroureterectomy with thrombectomy and regional lymphadenectomy. At surgery, the left kidney was slightly adhesive to surrounding tissues. Enlarged lymph nodes were seen in the region of the renal hilum and abdominal aorta. Meanwhile, the left renal artery was severely adhesive to the lymph nodes nearby. Postoperative histopathological examination revealed high-grade TCC ( $6 \times 5.5 \times 3$  cm), with parenchyma diffusely infiltrated (Fig. 2a). The renal vein thrombus was composed of the same carcinoma cell (Fig. 2b). The perirenal fat and margin of the ureter were negative of carcinoma cell, while a hilar lymph node was positive (pT3N1M0) (Fig. 2c). Microscopic lymphovascular invasion was observed near the left renal hilum. The patient refused any adjuvant therapy and died 3 months after the operation.

## Discussion

Compared to the extension of RCC to the renal vein or inferior vena cava, the incidence of which reported to be 4 to 36% [27], extension of TCC to the renal vein or inferior vena cava is relatively rare. Previous studies have analyzed the incidence of a venous tumor thrombus in renal TCC, and the result showed that the frequency of a venous tumor thrombus was 5 to 7% [5, 26]. To the best of our knowledge, it has been described in 26 English-language literatures (Table 1) [1–26]. Herein, we report three cases: one with a tumor thrombus in the IVC and another two with a tumor thrombus in the renal vein. The symptoms of our patients are flank pain, gross hematuria, weight loss, and lower extremity edema, while the patients who were without gross hematuria commonly have microscopic hematuria in their laboratory evaluations. Meanwhile, anemia and renal function impairment are common too. In the previous literature, in which symptoms are documented, flank pain (17/31) and gross hematuria (15/31) are the most common symptoms. Besides, weight loss (7/31), fever (4/31), incidental renal mass (4/31), fatigue (3/31), palpable abdominal mass (3/31), and lower extremity edema (3/31) are also common symptoms. Uncommon symptoms are appetite loss, lethargy, nonproductive cough, etc. The female-to-male ratio is 16/23, and the mean age is 63.3 (24~89) in the previous literature.



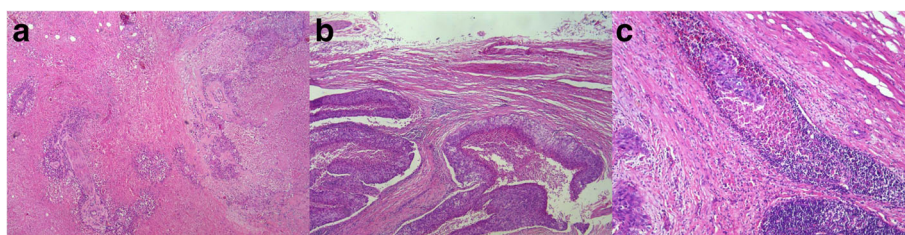

**Fig. 2** Pathological findings of renal pelvic TCC with renal vein tumor thrombosis. **a** Case 3: high-grade TCC with parenchyma diffusely infiltrated. **b** Case 3: tumor thrombus consisting of high-grade TCC cell. **c** Case 3: hilar lymph node positive of TCC cell

**Table 1** Reported cases of TCC of the renal pelvis with a venous tumor thrombus

Reference	Year	Age	Sex	Symptoms	Cytology	Treatment	Pathology	Prognosis (months)	Stage	Renal vein or IVC	Preoperative diagnosis
Renert et al. [3]	1972	24	M	rt flank pain, gross hematuria	NA	N + VCR	TCC G2	NA	NA	IVC	RCC
Tarry et al. [4]	1982	63	F	rt flank pain, gross hematuria, fever	positive	NU + T + L	TCC G3	No evidence of disease (20)	NA	IVC	TCC
Hartman et al. [5] <sup>a</sup>	1983	72	M	Gross hematuria	NA	N + VCR	TCC G3	NA	T3N?Mx	IVC	TCC
	52	M		rt flank pain, weight loss, appetite loss, fatigue, nonproductive cough	NA	N + T	TCC	Died (3)	T4NxM1	IVC	RCC
Jitsukawa et al. [6]	NA	4 M/2 F		NA	NA	NA	TCC	NA	T3	renal vein	NA
	1985	71	M	Gross hematuria, palpable abdominal mass	positive	NU + T + L + R	TCC G3	NA	T3	IVC	TCC
Geiger et al. [7]	1986	73	F	bil flank pain, weight loss	NA	N + VCR + L	TCC G3	No evidence of disease (12)	NA	IVC	RCC
Chang and Ma [8]	1987	58	F	Fatigue, weight loss, UTI	positive	NU + T	TCC G3	Died (5)	NA	IVC	TCC
Goldfarb et al. [9]	1990	81	M	Gross hematuria, weight loss	NA	N + T + L + C	TCC G2	No evidence of disease (18)	NA	IVC	RCC
Novick et al. [10]	1990	NA	NA	NA	NA	N + T	TCC G2	No evidence of disease (28)	NA	IVC	NA
Concepcion et al. [11]	1991	65	F	lt flank pain, lethargy	NA	N + T + L	TCC G3	Died (1)	NA	IVC	RCC
Leo et al. [12]	1992	78	M	Gross hematuria, weight loss, fever	positive	NU + T + L	TCC G3	No evidence of disease (9)	NA	IVC	TCC
	56	F		rt flank pain, gross hematuria, fever	negative	NU + T	TCC G3	Died (2)	NA	IVC	TCC
	60	F		Lower back and abdominal pain	negative	biopsy	TCC G3	Died immediately	NA	IVC	RCC
Vleeming et al. [13]	1994	76	M	rt flank pain, gross hematuria	NA	N + T + L	TCC G3	Died (6)	NA	IVC	RCC
Williams et al. [2]	1996	75	M	Gross hematuria	negative	N + VCR	High-grade TCC	Died (10)	NA	IVC	RCC
Oba et al. [14]	1997	62	M	rt flank pain, gross hematuria, fever, weight loss	positive	NU + T + L + C	TCC G3 + SCC	Died (5)	T3N2M0	IVC	TCC
Tajima et al. [15]	1997	72	M	rt flank pain	negative	biopsy + C	TCC	Alive (12)	T3	IVC	RCC
Fujimoto et al. [16]	1997	64	F	NA	positive	N + T	TCC G2	NA	NA	IVC	RCC
Miyazato et al. [17]	2001	47	M	Incidental lt renal mass, bil leg edema	negative	N + VCR	TCC G3	Died (17)	T3	IVC	RCC
Juan et al. [18]	2003	50	F	rt flank pain, gross hematuria, palpable rt abdominal mass, bil leg edema	negative	N + T	High-grade TCC	Died (3 weeks)	T3	IVC	RCC
	72	F		Chills, fever, rt flank tenderness	positive	NA	TCC	Died (5)	T3	IVC	TCC

**Table 1** Reported cases of TCC of the renal pelvis with a venous tumor thrombus (Continued)

Mahmood et al. [19]	2004	60	F	Hematuria, rt flank pain	negative	N + T + C	TCC G3 + squamous differentiation	No evidence of disease (3)	T4N0M0	renal vein	RCC
Cerwinka et al. [20]	2009	NA	M	Hematuria, rt flank pain, palpable rt abdominal mass	negative	N + T + C	TCC G3	Died (2)	T3N2M0	IVC	RCC
Tseng et al. [21]	2010	62	M	Hematuria	NA	N + T	High-grade TCC	NA	T3	IVC	RCC
Young and Kunju [22]	2012	34	M	It leg edema	positive	C	High-grade TCC	Alive (9)	NA	IVC	TCC
Nam et al. [23]	2012	67	M	rt flank pain	positive	NU + VCR	TCC G3	No evidence of disease (9)	T4N1M0	IVC	TCC
Pirola et al. [24] <sup>b</sup>	2013	NA	NA	NA	NA	NU + T + C	TCC G3	Mean survival 14.25 months	T3~4 N + M+	IVC	TCC
Diaz et al. [1]	2014	61	M	Incidental rt renal mass, fatigue	NA	N + T + L + C	High-grade TCC, sarcomatoid differentiation	NA	T4N0M0	IVC	RCC
Wang et al. [25]	2014	79	F	NA	NA	N + T	High-grade TCC	No evidence of disease (24)	T3N0M0	IVC	NA
Huber et al. [26]	2014	77	M	Incidental renal mass	NA	N + T	TCC G2	Died (9)	T4N0M0	IVC	RCC
	47	M		Incidental renal mass	NA	N + T	TCC G3	Died (60)	T4N0M0	IVC	RCC
	66	F		Flank pain	NA	N + VCR	TCC G3	Died (6)	T4N1M1	IVC	RCC
	58	M		Flank pain, weight loss	NA	NU	TCC G3	Died (3)	T4N3M1	renal vein	TCC
	89	F		Flank pain, weight loss	NA	N	TCC G3	Died (13)	T4N0M0	renal vein	RCC
Present cases	73	M		It flank pain,	NA	NU + T + L + C	High-grade TCC, necrosis	Died (2)	T4N3M0	renal vein	TCC
	58	M		rt flank pain, weight loss	NA	N + T + R + C	High-grade TCC, necrosis	Died (19)	T3N0M0	IVC	RCC
	68	F		Hematuria, It flank pain	NA	NU + T + L	High-grade TCC	Died (3)	T3N1M0	renal vein	TCC

N nephrectomy, NU nephroureterectomy, T thrombectomy, L lymphadenectomy, VCR vena cava resection, C chemotherapy, R radiotherapy, UTI urinary tract infection, rt right, It left, bil bilateral, NA not applicable

<sup>a</sup>Eight cases

<sup>b</sup>Four cases



Radiological examination is of vital importance to the diagnosis of renal neoplasm. As the TCC develops in a similar location with RCC and infiltrates renal parenchyma, differentiation of TCC from RCC becomes much more difficult. In previous literature, correct preoperative diagnosis of TCC was made in 43% of the cases (16/37). A previous study tried to prove that CT scan is accurate in distinguishing intrarenal TCC from centrally located RCC with six CT features: (1) the tumor is centered within the collecting system; (2) a focal filling defect appears in the pelvicalyceal system; (3) the maintenance of the reniform shape of the kidney is present; (4) the necrotic or cystic change is absent; (5) the tumor is of homogeneous enhancement; and (6) the tumor extends toward the ureteropelvic junction [28]. In addition, there are obvious attenuation differences between TCC and RCC in the corticomedullary and nephrographic phases using multiple small regions of interest (ROIs) on multiphase CT scans [29], but there is still debate as to whether CT scan is sufficient to guide the management. Some researchers proposed that cytology, retrograde pyelography, and biopsy are meaningful in differentiation diagnosis and should be performed along with CT scan [30]. Although differentiation between RCC and TCC with parenchyma infiltrated by radiological examination is difficult, CT, MRI, and contrast-enhanced ultrasonography are pretty helpful to find a tumor thrombus [14]. Among these imaging modalities, MRI can reveal the size and position of a thrombus more precisely. Although selective renal arteriography of TCC of the renal pelvis often shows a hypovascular area in the section of tumor infiltration, a renal TCC with IVC thrombus can be hypervascular on the contrary [15]. Taken together, combination of CT, pyelography, cytologic analysis of the urine, and biopsy will help urologists to differ renal pelvic invasive TCC from RCC.

In such cases, it is very important to make a correct preoperative diagnosis of the tumor type because the operative methods of TCC and RCC are different. Nephroureterectomy is suggested for treatment of TCC while nephrectomy for RCC [18]. A frozen section during surgery will help to differentiate TCC from RCC [1]. As for our case 2, we believe that we would perform a complete ureterectomy following the right radical nephrectomy and thrombectomy to avoid a positive ureter margin after an intraoperative frozen section.

In previous reports of TCC with a venous thrombus, nephrectomy with thrombectomy (or vena cava resection) and nephroureterectomy with thrombectomy (or vena cava resection) are main operative strategies (57 and 34%, respectively). Simple nephrectomy without thrombectomy and simple nephroureterectomy without thrombectomy are infrequent (6 and 3%, respectively). Wang et al. [25]

first reported pure laparoscopic nephrectomy with thrombectomy in 2013. We performed laparoscopic surgery in two of our patients. As far as we know, we were the first ones to report laparoscopic nephroureterectomy with thrombectomy in treatment of TCC with extension into the renal vein. The operations were successful without perioperative complications. They were discharged at the seventh and eighth day after surgery, respectively. And, their renal function remained stable 1 month after surgery with creatinine being 72.6 and 124.7  $\mu\text{mol/L}$ , respectively. Thus, we consider that laparoscopic radical nephroureterectomy with thrombectomy may be a safe and feasible operative method in treatment of TCC with a renal vein thrombus.

Patients with a renal vein or vena cava thrombus originating from TCC of the renal pelvis have a poor prognosis [17, 24]. Half of the patients who had documented follow-up in previous reports died of cancer within 10 months after surgery. The present cases died 2, 19, and 3 months after surgery, respectively, which agree with the former finding. The cases published so far, including our cases, in which stages or tumor grades were recorded, all had late stages (T3~4) and high grades, which may be relevant to the poor prognosis. In such cases, chemotherapy is the main adjuvant therapy (13/14), and the mean survival time of the patients who underwent chemotherapy (including our patients) is 10.6 months. The patient who only underwent radiotherapy had no follow-up data. One of our patients received radiotherapy along with chemotherapy (taxol and carboplatin for one cycle) and died 19 months after the surgery. Adjuvant therapy may be effective but its role remains unclear due to the limits of a few cases.

## Conclusions

TCC originating from the renal pelvis with a venous tumor thrombus is rare. A correct preoperative or intraoperative diagnosis is of great importance to decide surgical strategy. Intraoperative frozen section is recommended in cases susceptible for TCC. Laparoscopic radical nephroureterectomy with thrombectomy may be a safe and feasible operative method in treatment of TCC with a renal vein thrombus. The prognosis of such cases is poor even if chemotherapy and radiotherapy are scheduled.

## Abbreviations

BUN: Blood urea nitrogen; Cr: Creatinine; CRP: C-reactive protein; CT: Computed tomography; ESR: Erythrocyte sedimentation rate; Hb: Hemoglobin; IVC: Inferior vena cava; LDH: Lactate dehydrogenase; MRI: Magnetic resonance imaging; PET: Positron emission tomography; PLT: Platelet count; RCC: Renal cell carcinoma; TCC: Transitional cell carcinoma; WBC: White blood cell count

## Acknowledgements

We would like to thank our patients for providing their informed consents for publication of this case report.

### Funding

This work was supported by the Award Numbers 81402084, 81272841, and 81472378 from the National Natural Science Foundation of China and Incubating Program for Clinical Research and Innovation of Renji Hospital (PYXJS 16-008).

### Availability of data and materials

All necessary information about this case report was presented in the manuscript. Raw data regarding our patients are not publicly available due to the respect and protection of our patients' privacy but are available from the corresponding authors upon reasonable request.

### Authors' contributions

LMY and HJW designed the case report. LMY wrote the manuscript. HJW and HYR revised the manuscript. HYR, ZJ, CYH, and KW performed the operations. LMY and SA collected the data and searched the literatures. LMY, SA, and KW analyzed the data. All authors discussed the cases and commented on the manuscript. All authors read and approved the final manuscript.

### Competing interests

The authors declare that they have no competing interests.

### Consent for publication

Written informed consent was obtained from the patients for the publication of this case report and any accompanying images.

### Ethics approval and consent to participate

This report was approved by the Ethical Committee of Renji Hospital, School of Medicine, Shanghai Jiao Tong University, and written informed consent was obtained from the patients.

Received: 12 August 2016 Accepted: 7 November 2016

Published online: 28 December 2016

### References

- Diaz RR, Kwon JK, Lee JY, Nahm JH, Cho KS, Ham WS, Cho NH, Choi YD. Renal pelvic urothelial carcinoma with vena caval thrombus mimicking renal cell carcinoma. *Korean J Urol*. 2014;55:624–7.
- Williams JH, Frazier 2nd HA, Gawith KE, Laskin WB, Christenson PJ. Transitional cell carcinoma of the kidney with tumor thrombus into the vena cava. *Urology*. 1996;48:932–5.
- Renert WA, Rudin LJ, Casarella WJ. Renal vein thrombosis in carcinoma of the renal pelvis. *Am J Roentgenol Radium Ther Nucl Med*. 1972;114:735–40.
- Tarry WF, Morabito RA, Belis JA. Carcinosarcoma of the renal pelvis with extension into the renal vein and inferior vena cava. *J Urol*. 1982;128:582–5.
- Hartman DS, Pyatt RS, Dailey E. Transitional cell carcinoma of the kidney with invasion into the renal vein. *Urol Radiol*. 1983;5:83–7.
- Jitsukawa S, Nakamura K, Nakayama M, Osawa A, Matsui K. Transitional cell carcinoma of kidney extending into renal vein and inferior vena cava. *Urology*. 1985;25:310–2.
- Geiger J, Fong Q, Fay R. Transitional cell carcinoma of renal pelvis with invasion of renal vein and thrombosis of subhepatic inferior vena cava. *Urology*. 1986;28:52–4.
- Chang SY, Ma CP. Transitional cell carcinoma of the kidney with extension into the inferior vena cava. *Eur Urol*. 1987;13:287–8.
- Goldfarb DA, Lorig R, Zelch M, Patrone P, Bukowski RM, Pontes JE. Right renal mass with vena caval thrombus. *J Urol*. 1990;143:574–7.
- Novick AC, Kaye MC, Cosgrove DM, Angermeier K, Pontes JE, Montie JE, Streem SB, Klein E, Stewart R, Goormastic M. Experience with cardiopulmonary bypass and deep hypothermic circulatory arrest in the management of retroperitoneal tumors with large vena caval thrombi. *Ann Surg*. 1990;212:472–6.
- Concepcion RS, Koch MO, McDougal WS, Stewart JR, Merrill WH. Management of primary nonrenal parenchymal malignancies with vena caval thrombus. *J Urol*. 1991;145:243–7.
- Leo ME, Petrou SP, Barrett DM. Transitional cell carcinoma of the kidney with vena caval involvement: report of 3 cases and a review of the literature. *J Urol*. 1992;148:398–400.
- Vleeming R, Blaauwgeers HL, Karthaus PP, Sobotka MR, Schaafsma HE. Pulmonary tumour and inferior vena cava tumour thrombus: rare presentation of renal transitional cell carcinoma. Case report. *Scand J Urol Nephrol*. 1994;28:419–23.
- Oba K, Suga A, Shimizu Y, Takahashi M, Hoshii Y, Naito K. Transitional cell carcinoma of the renal pelvis with vena caval tumor thrombus. *Int J Urol*. 1997;4:307–10.
- Tajima T, Yoshimitsu K, Honda H, Kuroiwa T, Irie H, Makisumi K, Masuda K, Abe Y, Naitou S. Hypervascular renal transitional cell carcinoma with extension into the renal vein and inferior vena cava. *Comput Med Imaging Graph*. 1997;21:365–8.
- Fujimoto M, Tsujimoto Y, Nonomura N, Kojima Y, Miki T, Ariyoshi H, Kawasaki T, Sakon M, Monden M, Okuyama A. Renal pelvic cancer with tumor thrombus in the vena cava inferior. A case report and review of the literature. *Urol Int*. 1997;59:263–5.
- Miyazato M, Yonou H, Sugaya K, Koyama Y, Hatano T, Ogawa Y. Transitional cell carcinoma of the renal pelvis forming tumor thrombus in the vena cava. *Int J Urol*. 2001;8:575–7.
- Juan YS, Jang MY, Shen JT, Chou YH, Huang CH, Hsieh TJ. Transitional cell carcinoma of the renal pelvis with extension into the inferior vena cava: a report of two cases. *Kaohsiung J Med Sci*. 2003;19:362–7.
- Mahmood M, Dwivedi US, Tandon V, Vyas N, Rao MP, Dutta B, Singh PB. Transitional cell carcinoma of kidney with extension into renal vein and inferior vena cava: a report of two rare cases and review of the literature. *Urooncology*. 2004;4:107–10.
- Cerwinka WH, Manoharan M, Soloway MS, Ciancio G. The role of liver transplantation techniques in the surgical management of advanced renal urothelial carcinoma with or without inferior vena cava thrombus. *Int Braz J Urol*. 2009;35:19–23.
- Tseng YS, Chen KH, Chiu B, Chen Y, Chung SD. Renal urothelial carcinoma with extended venous thrombus. *South Med J*. 2010;103:813–4.
- Young A, Kunju LP. High-grade carcinomas involving the renal sinus: report of a case and review of the differential diagnosis and immunohistochemical expression. *Arch Pathol Lab Med*. 2012;136:907–10.
- Nam JK, Moon KM, Park SW, Chung MK. Surgical treatment of inferior vena cava invasion in patients with renal pelvis transitional cell carcinoma by use of human cadaveric aorta. *Korean J Urol*. 2012;53:285–7.
- Pirola GM, Saredi G, Damiano G, Marconi AM. Renal cell carcinoma with venous neoplastic thrombosis: a ten years review. *Arch Ital Urol Androl*. 2013;85:175–9.
- Wang W, Wang L, Xu J, Adams TS, Tian Y, Lv W. Pure retroperitoneal laparoscopic radical nephrectomy for right renal masses with renal vein and inferior vena cava thrombus. *J Endourol*. 2014;28:819–24.
- Huber J, Teber D, Hatiboglu G, Popeneciu V, Jakobi H, Hallscheidt P, Pahernik S, Hohenfellner M. Does a venous tumor thrombus exclude renal transitional cell carcinoma? Implications for neo-adjuvant treatment strategies. *Anticancer Res*. 2014;34:1031–5.
- Pouliot F, Shuch B, Larochelle JC, Pantuck A, Beldegrun AS. Contemporary management of renal tumors with venous tumor thrombus. *J Urol*. 2010;184:833–41.
- Raza SA, Sohaib SA, Sahdev A, Bharwani N, Heenan S, Verma H, Patel U. Centrally infiltrating renal masses on CT: differentiating intrarenal transitional cell carcinoma from centrally located renal cell carcinoma. *AJR Am J Roentgenol*. 2012;198:846–53.
- Bata P, Tarnoki DL, Tarnoki AD, Novak PK, Gyebnar J, Kekesi D, Szendroi A, Fejer B, Szasz AM, Nyirady P, Karlinger K, Berczi V. Transitional cell and clear cell renal carcinoma: differentiation of distinct histological types with multiphase CT. *Acta Radiol*. 2014;55:1112–9.
- Taneja SS. Re: centrally infiltrating renal masses on CT: differentiating intrarenal transitional cell carcinoma from centrally located renal cell carcinoma. *J Urol*. 2012;188:1719–20.