

Neth Heart J (2015) 23:450  
DOI 10.1007/s12471-015-0731-4

## RHYTHM PUZZLE - QUESTION

## Carotid sinus massage for diagnosis in narrow QRS tachycardia

I.R. Henkens · K. Zeppenfeld · A.D. Hauer

Published online: 17 July 2015

© The Author(s) 2015. This article is published with open access at Springerlink.com



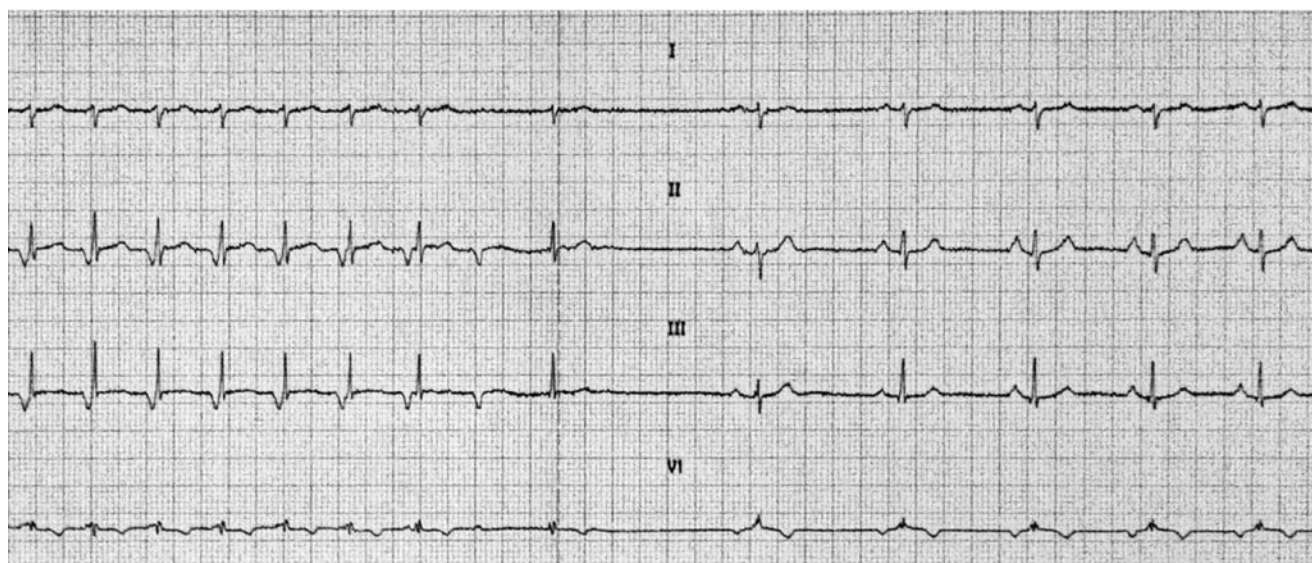

**Fig. 1** ECG during carotid sinus massage

A 50-year-old woman without a prior medical history was referred to the emergency room by a general practitioner because of palpitations. Two hours before, the patient had experienced her heart suddenly beating faster, but was otherwise feeling well. She was not using any medicine and denied substance abuse. Physical examination did not reveal any

abnormalities except for a high pulse frequency. The ECG in Fig. 1 was recorded while performing carotid sinus massage.

### Questions

1. What is the most likely diagnosis of the tachycardia?
2. What is the likely origin of the eighth QRS complex?
3. What is the potential explanation for the morphology of the ninth QRS complex?

### Answer

You will find the answer elsewhere in this issue.

**Open Access** This article is distributed under the terms of the Creative Commons Attribution License which permits any use, distribution, and reproduction in any medium, provided the original author(s) and the source are credited.

I.R. Henkens (✉)  
Department of Cardiology, Bravis Hospital,  
Location Roosendaal, The Netherlands  
e-mail: irhenkens@hotmail.com

K. Zeppenfeld  
Department of Heart Diseases,  
Leiden University Medical Center,  
Leiden, The Netherlands

A.D. Hauer  
Department of Cardiology, Haga Hospital,  
The Hague, The Netherlands