

RESEARCH ARTICLE

Open Access

Animal model of acute gout reproduces the inflammatory and ultrasonographic joint changes of human gout

Carlos Pineda^{1,6}, Arturo J Fuentes-Gómez¹, Cristina Hernández-Díaz¹, Yessica Zamudio-Cuevas^{1,7}, Javier Fernández-Torres¹, Ambar López-Macay¹, Ismael Alba-Sánchez¹, Javier Camacho-Galindo¹, Lucio Ventura¹, Luis E Gómez-Quiróz², María Concepción Gutiérrez-Ruiz², Francisco García-Vázquez³, Anthony M Reginato⁴, Marwin Gutiérrez⁵ and Alberto López-Reyes^{1*}

Abstract

Introduction: Gout is an inflammatory condition induced by the deposition of monosodium urate (MSU) crystals in the joints and soft tissues that can produce acute or chronic arthritis. Several animal models of crystal-induced inflammation have been proposed that involve direct injection of MSU-crystals into different anatomical structures; however, only a few of these models reflect a true diarthrodial joint microenvironment in which an acute gouty attack takes place. The aim of this study was to assess the inflammatory and structural joint changes in a rabbit model of acute gout attack by ultrasound (US), synovial fluid (SF) and histopathological analyses.

Methods: Under US guidance, 42 rabbit knees were randomly injected with a suspension of 50 mg/ml of either MSU or allopurinol synthetic crystals. The control group received intra-articular vehicle of phosphate-buffered saline (PBS). US evaluation, SF and histopathological analyses were performed at days 1, 3, and 7.

Results: A total of 21 rabbit knees were assigned to the control group, 12 to the MSU-crystals group, and 9 to the allopurinol crystals group. By US, the MSU crystals group displayed the double contour sign and bright stippled aggregates in 67% and 75% of joints, respectively. Neither control knees nor allopurinol crystals group displayed these US signs. Power Doppler (PD) signal was moderate to intense in the MSU-crystals group and greater than both the allopurinol crystal and control groups at day 1 ($P < 0.001$) and 3 ($P < 0.05$), with its practical disappearance by day 7. SF leukocyte count was $40,312 \pm 6,369$ cells/mm³ in the MSU-crystals group, higher than in controls ($P = 0.004$) and allopurinol crystal group ($P = 0.006$). At day 7, SF leukocyte count decreased in both MSU and allopurinol crystal groups reaching the non-inflammatory range. Histologically, at day 3 intense synovial polymorphonuclear cells infiltration and MSU aggregates were identified.

Conclusion: The rabbit model of MSU crystal-induced acute arthritis efficiently reproduces the inflammatory, US, SF and histopathological changes of the human acute gouty attack.

* Correspondence: alloreya@yahoo.com

¹Molecular Synovioanalysis Laboratory, Musculoskeletal Ultrasound Laboratory, Hip-Knee Joint Reconstruction Department, Instituto Nacional de Rehabilitación, Calzada Mexico-Xochimilco 289, Tlalpan, 14389 Mexico City, Mexico

Full list of author information is available at the end of the article

Introduction

Gout is an inflammatory condition induced by the deposition of monosodium urate (MSU) crystals in joints and soft tissues that can produce an acute or chronic arthritis [1]. The early phase of MSU-induced inflammation is associated with activation of the NACHT, LRR and PYD domain-containing protein 3 (NALP3) inflammasome or cryopyrin, triggering the release of IL-1 β and IL-18 [2], thus promoting cellular activation, cytokine and chemokine production, and infiltration of neutrophils, leading to an acute gouty attack [3,4]. Despite their similar morphology, allopurinol crystals have not been found to activate the NALP3 inflammasome [5].

Several animal models of crystal-induced inflammation have been studied that involve direct injection of MSU crystals into both intra-articular and extra-articular locations. Extra-articular locations include: intradermal, subcutaneous, and intraperitoneal areas; however, only the intra-articular model reflects the true diarthrodial joint microenvironment, in which an acute gouty attack takes place [6-16].

Imaging techniques such as ultrasound (US) may reinforce the diagnosis, monitoring, and management of gout [17-19]. Several studies have shown its capability to detect both intra- and extra-articular abnormalities in patients with gout [20-28]. The high reflectivity of MSU-crystal aggregates, and the ability of US to detect even minimal MSU-crystal deposits explain the high sensitivity of US for revealing MSU deposits [26]. To our knowledge no animal model has been used to sequentially evaluate the changes of MSU crystal-induced acute arthritis, using a multimodality approach including US as an imaging tool. Thus, the aim of this study was to assess the spatial and temporal joint changes in a rabbit model of acute MSU crystal-induced arthritis by US, synovial fluid (SF) cell counts, and histopathological analyses.

Methods

Study subjects

A total of 21 male adult white New Zealand rabbits weighing 2 kg, were acclimatized to the animal facility environment during 1 week prior to the study. The rabbits were housed with a standard diet, and circadian rhythm synchronized with a 12-h:12-h light-dark cycle. This protocol was approved by the Ethics and Research Committee of the *Instituto Nacional de Rehabilitación* (reference EP/01-12), and experiments were performed in accordance with current ethics guidelines and the Institutional Animal Care and Use Committee (reference BIO/01/12). All procedures were in accordance with the guidelines of the Official Mexican Standard NOM-062-ZOO-1999 [29].

Synthetic MSU and allopurinol crystal preparation

MSU and allopurinol crystals were prepared using the Denko and Whitehouse method [30] modified by

Scanu *et al.* [3]. Crystals were sterilized at 180°C and suspended in sterile PBS at a concentration of 50 mg/ml. The morphological and birefringence properties of MSU and allopurinol crystals were assessed by standard light, polarized light and scanning electron microscopy (Additional file 1). The MSU crystals were uniform in size (12 ± 2 μ m in length), needle-shaped, and exhibited negative birefringence. The absence of microbial contaminants was confirmed by negative cultures for microorganisms and were bacterial endotoxin-free (<0.01 EU) by the *Limulus* amoebocyte cell-lysate assay (Sigma®, St Louis, MO, USA).

Animal model and study design

At baseline (day 0), US examinations of 42 rabbit knee joints were performed. Each animal was then sedated with 6.5% pentobarbital sodium solution intravenously. Under US guidance, one knee was intra-articularly injected with 1 ml of PBS (control group), while the contralateral joint was randomly injected with 1 ml of a suspension containing 50 mg/ml of either MSU or allopurinol crystals (Figure 1). At days 1, 3, and 7, US scans, US-guided arthrocentesis, and SF analysis were obtained from all injected joints. At the end of each time point, animals were euthanized and tissue samples were obtained for histological analysis.

Ultrasound assessment and interpretation

US scans were performed using a MyLab25® device (Esaote Biomedica, Genoa, Italy) equipped with a high-frequency (10 to 18 MHz) linear array transducer. The power-Doppler (PD) technique was used to detect blood flow. PD settings included: pulse repetition frequency of 700 Hz, Doppler frequency of 7.1 MHz, low wall filter, and Doppler gain adjusted to avoid random noise visualization. All US examinations were performed by two experienced sonographers (CHD and LV), who were blinded to the injection type at all time points. Before the study, the sonographers reached consensus on the scanning technique to adopt and the gout-related US findings to evaluate. Rabbit knees were scanned using a multiplanar technique. The insonation angle was adjusted in order for it to be perpendicular to the cartilage surface. B-mode gain was initially set in order to obtain maximal contrast among tissues and was successively reduced to its lowest level, allowing only visualization of hyperechoic structures, using the bony cortex as reference.

The presence of US-defined synovial effusion and synovial hypertrophy was based on Outcome Measures in Rheumatology (OMERACT) definitions [31]. The presence of intra-articular PD signal was graded on a semi-quantitative scale (0 to 3) as previously described [32]. The following US features of MSU-crystal deposition were assessed: the double contour sign (DCS) and bright

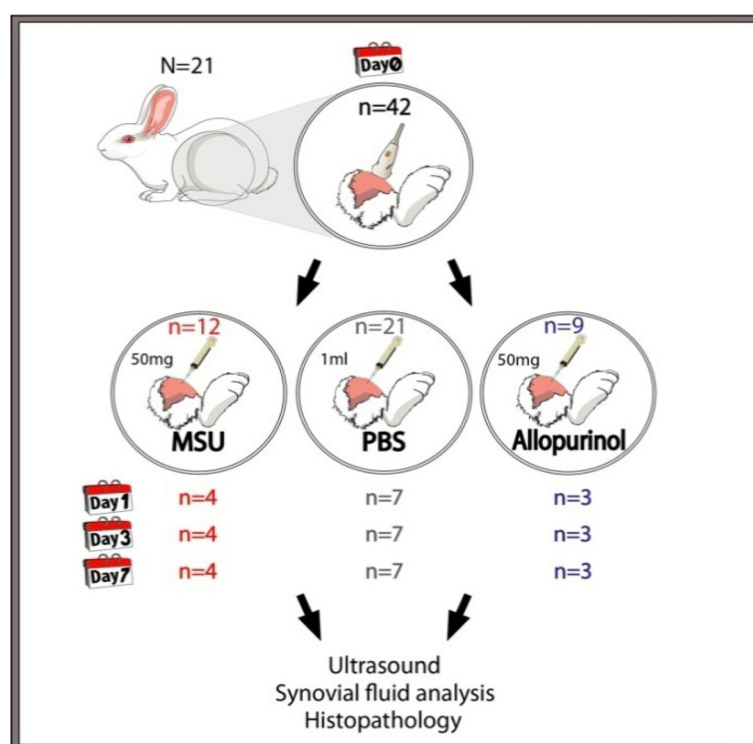

Figure 1 Schematic diagram of the study protocol. MSU, monosodium urate.

stippled aggregates (BSA), as they were previously described as among the most frequently identified elementary lesions of gout [27]. The DCS is defined as an abnormal hyperechoic band over the superficial margin of the articular cartilage. To further distinguish DCS from the cartilage interface sign, dynamic testing was performed. BSA is defined as intra-articular heterogeneous hyperechoic foci with or without posterior shadowing over a hypo- or anechogenic background. Finally, all US images were interpreted in conjunction with a third, blinded, experienced sonographer (CP). Discrepancies were resolved by consensus among the three sonographers.

Synovial fluid analysis

At days 1, 3, and 7, US-guided arthrocentesis of both control and crystal-injected knees were performed [33]. SF aspirates were evaluated under standard light and polarized light microscopy to assess the presence, morphology, and birefringence of crystals. SF leukocyte count was performed using a Neubauer chamber.

Histological assessment

Histological evaluation was performed at days 1, 3, and 7. All knee joints were dissected, a gross pathological examination was carried out and then fixed in 100% alcohol for 24 h; then decalcified in 5% nitric acid-ethanol for 48 h, and embedded in paraffin. Tissue sections

(4 μ m) were stained with H&E to assess inflammatory cell infiltrates; safranin-O dye was used to assess cartilage proteoglycan content, and eosin Y solution 0.5% alcohol, to prevent the dissolving of MSU crystals and preserve their birefringence properties [34,35].

Statistical analysis

Data were expressed as mean \pm standard error of the mean (SEM). Statistical significance between the groups was assessed by two-tailed analyses using GraphPad Prism 6.0 for Windows. Frequencies and proportions were expressed as percentages to describe categorical data, and differences were analyzed using the Fisher exact test. The Mann-Whitney *U*-test and two-way analysis of variance were computed for continuous variables. A *P*-value <0.05 was considered significant.

Results

Twenty-one knee joints were assigned to the control group, and randomization resulted in a total of 12 knees in the MSU-group and nine in the allopurinol crystals group (Figure 1).

Ultrasound findings

At baseline prior to joint injections neither US gray-scale abnormalities indicating MSU deposition nor intra-articular PD signals were detected. All intra-articular

knee injections were successfully carried out under US guidance. In the MSU-crystals group DCS was present in 8 of 12 (67%) knee joints. Chronologically, the DCS sign appeared as early as day 1 in two of the four evaluated knees; at day 3 it became apparent in three more knees, and finally at day 7 in three additional knees. The BSA was found in 9 of the same 12 (75%) MSU-injected knee joints which contemporaneously exhibited this US sign (Figure 2). Neither control knees nor allopurinol crystal group showed either DCS or BSA sonographic signs.

Regarding intra-articular blood flow, a moderate to intense increase in synovial vascularity was observed in the MSU-crystal group; PD signal intensity was greater compared to the control group at days 1 ($P < 0.01$) and 3 ($P < 0.05$). At day 7 a decrease in synovial perfusion (PD signal intensity) was observed in the MSU-crystal group (Figure 3). When comparing MSU-injected joints to those of the allopurinol crystal group, a significant increase in PD signal intensity in the MSU group was also found at day 1 ($P = 0.026$).

Synovial fluid analysis

SF aspirates at day 1 revealed the presence of numerous negatively birefringent needle-shaped crystals in the MSU-crystal group; the majority of crystals were extracellularly located while a minority were phagocytized by polymorphonuclear cells. Mean white-cell count in the MSU-crystal group was $40,312 \pm 6,369$ cells/mm³;

this cell count was significantly higher than in the control group ($1,687 \pm 1,303$ cells/mm³; $P = 0.004$) as well as in the allopurinol-crystal group ($9,050 \pm 2,477$ cells/mm³; $P = 0.006$). However, when comparing SF cell counts from the allopurinol-crystal group with those of the control group, there was no significant difference. In comparison to day 1 the SF cellular content from both the MSU and allopurinol crystal groups decreased at day 3 to $12,075 \pm 9,545$ and 605 ± 75 cells/mm³, respectively. It was noteworthy that at day 3, SF from the MSU-crystal group displayed giant multivacuolated cells [36], cellular debris, crystal fragments phagocytized by polymorphonuclear cells, and scarce extracellular crystals. At day 7, SF leukocyte counts decreased in both the MSU and allopurinol crystal groups within the non-inflammatory range (to 566 ± 300 cells/mm³ and 316 ± 145 cells/mm³, respectively), and no crystals were observed by polarizing microscope examination (Figures 4 and 5).

Histological analysis

Evaluation of the gross anatomic examination of the MSU-crystal injected knee joints showed MSU crystals forming white aggregates on the surface of the articular cartilage. Histological analysis of the MSU-crystal group showed focal synovial hyperplasia, mild reactive changes, vessel congestion, and patchy acute inflammatory cellular infiltrates at day 1. In addition scarce synovial membrane

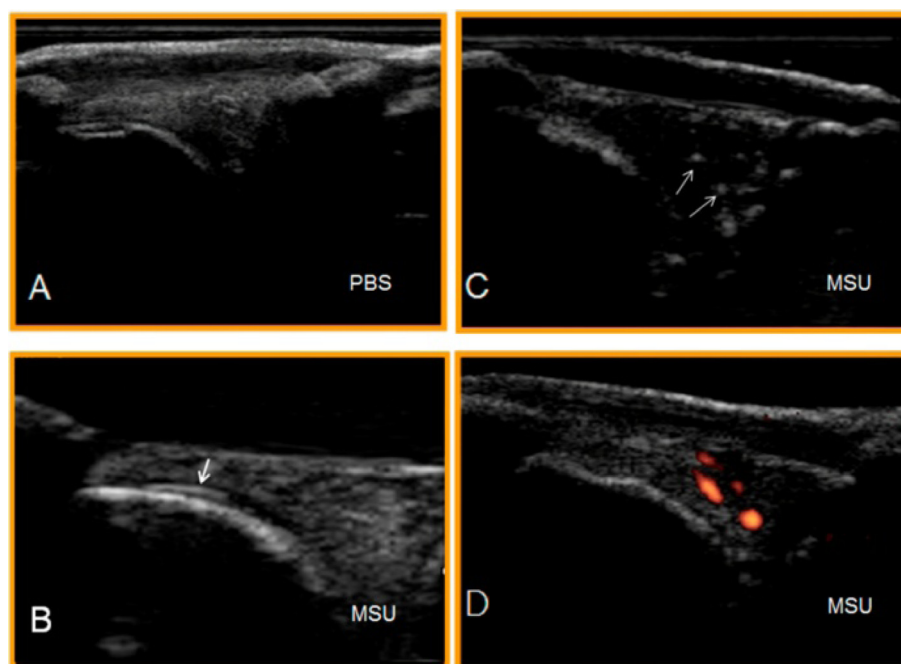

Figure 2 Longitudinal ultrasound images of the rabbit knee joints at day 1. (A) Control group showing no abnormalities. (B, C, D) Representative images of the monosodium urate (MSU)-crystal group: (B) double contour sign (DCS) (arrow); (C) bright stippled aggregates (BSA) (arrows); (D) intra-articular power-Doppler signal.

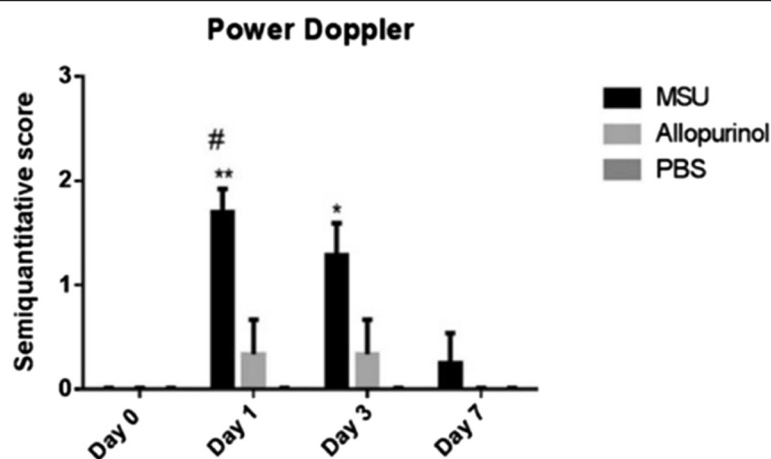

Figure 3 Semiquantitative power-Doppler (PD) score for rabbit knees injected with monosodium urate (MSU), allopurinol and control groups. At days 1 and 3 an increase in PD signal intensity in the MSU crystal group was found when compared to the control group (^{**} $P < 0.01$ and ^{*} $P < 0.05$, respectively). Additionally, a significant increase of PD signal was present when comparing the MSU to the allopurinol crystal groups ([#] $P < 0.05$).

microcrystalline aggregates were observed (Figure 6). By day 3 a thickened and hyperplastic synovium, large synovial MSU-crystal clusters, and intense polymorphonuclear cell infiltration, in addition to some plasma cells and macrophages, were identified. At day 7 the MSU-crystals group showed scattered, small-sized microcrystalline aggregates and focal neutrophilic infiltrates consistent with mild and focal acute synovitis. Evaluation of cartilage proteoglycans showed no abnormalities in the content and distribution of sulfated proteoglycans in any of the study groups. No histological abnormalities were observed in the allopurinol crystal or control groups. However, histological sections of the articular cartilage failed to

demonstrate deposition of MSU-crystals as seen in the gross anatomical specimens.

Discussion

This study sequentially evaluated the temporal and spatial ultrasonographic, inflammatory, and structural joint changes observed in an animal model of acute gouty attack, by applying a multimodality approach.

In the past, a variety of animal models have been used to study the acute inflammatory response in crystal-induced arthritis [10-13]. Faires and McCarty reproduced an acute gouty episode by injecting 20 mg of MSU crystals into their own knees and into a canine animal model [14]. Subsequently, murine models of peritoneal [7,11] and subcutaneous air-pouch cavity of MSU-crystals have been utilized to study the inflammatory response [7,18]. Torres *et al.* [37] evaluated behavioral changes in mice after an intra-articular injection of MSU crystals and quantified systemic inflammatory biomarkers. An adult Japanese female rabbit model was used by Nishimura *et al.* [38] to evaluate the role of locally produced IL-8 in knee joints injected with MSU crystals.

On the other hand, contrast-enhanced US has been employed to assess synovial vascularity in a rabbit knee model of carrageenan-induced inflammatory arthritis [39]. To the best of our knowledge there are no animal models that reported the use of US guidance to ensure proper needle placement in their very small joint cavities, allowing successful joint aspirations and injections, thus avoiding damage to adjacent anatomic structures.

Using a multimodality approach to monitor the temporal and spatial sonographic, inflammatory, and morphostructural changes observed in a rabbit knee model of acute gouty arthritis, we were able to reproduce two

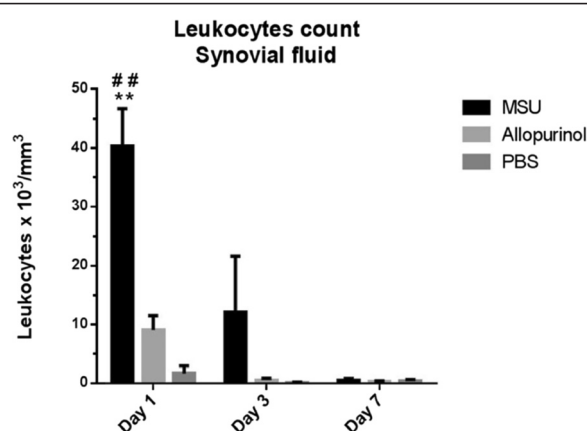

Figure 4 Synovial fluid leukocyte cell count from rabbit knees in the monosodium urate (MSU), allopurinol and control groups. A significant increased cell count was present at days 1 and 3 in the MSU-crystal group when compared to PBS (^{**} $P < 0.01$) and allopurinol crystal groups ([#] $P < 0.01$).

Figure 5 Standard light and compensated polarized light microscopic analysis of synovial fluid (SF) from the monosodium urate (MSU) and allopurinol groups. Observe the presence of intra- (arrows) and extra-cellular negatively birefringent needle-shaped crystals in the MSU-crystal group at day 1. MSU crystals phagocytized by polymorphonuclear cells were seen at days 1 and 3. Absence of MSU and allopurinol crystals was observed at day 7.

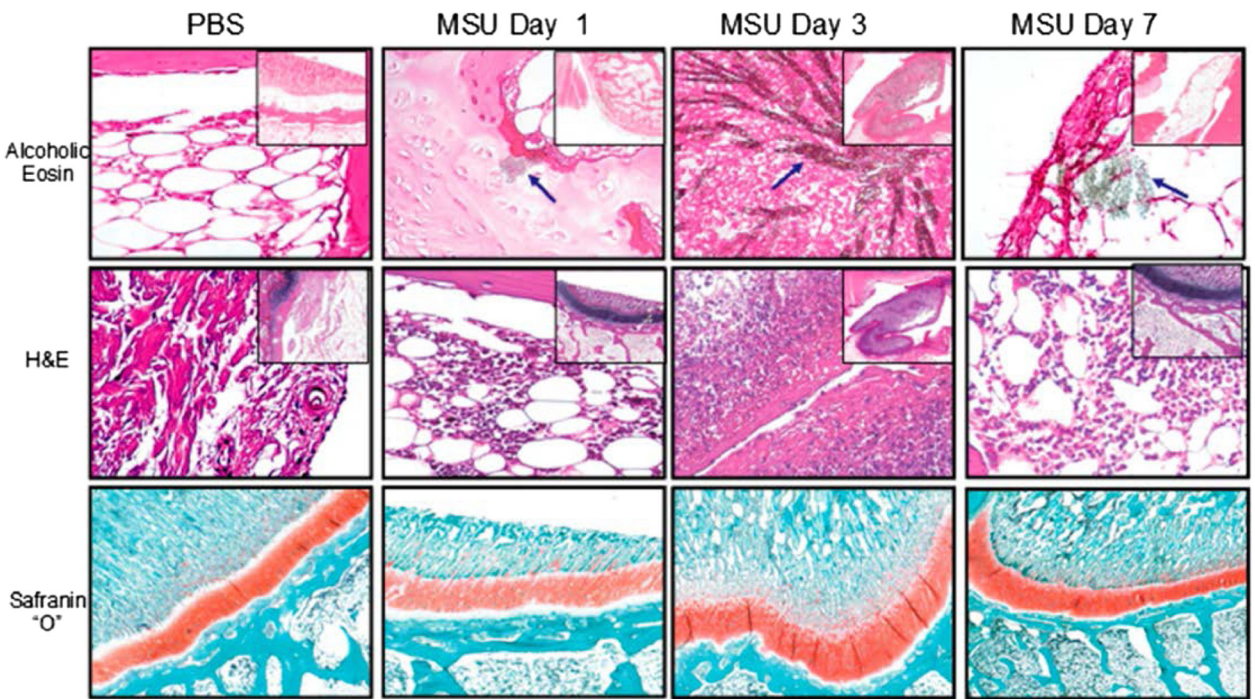

Figure 6 Histopathological analysis of rabbit knee joint injected with monosodium urate (MSU), allopurinol and control groups. Hypertrophy, inflammatory cell infiltration and MSU crystal aggregates (arrows) were present in the synovium starting from day 1. No cartilage abnormalities were observed at any time points.

highly specific US signs of human gout: DCS and BSA [17,23,27,40]. Our results provide gross pathological evidence that the development of the characteristic sonographic features of gout, DCS and BSA after synthetic MSU-crystal injection, resulted from the precipitation of MSU crystals on the superficial layer of the articular cartilage and intra-articular soft tissues, respectively.

On the other hand, allopurinol crystals were used as a negative, microcrystalline, control group, because previous reports have shown the failure of these crystals to activate the NALP3 inflammasome [5,41]. US failed to demonstrate the presence of DCS and BSA in the allopurinol crystal-injected animal. However, our results at the joint level, showed a low-grade, limited, and transient inflammatory response demonstrated by mild intra-articular PD signal plus an inflammatory range of SF leukocyte cell counts.

By means of a multimodal approach, several temporal and spatial, early, MSU-deposition, gouty changes were observed in the rabbit knee model. DCS appeared in one half of MSU-injected joints at day 1, and increased up to 75% at days 3 and 7, indicating that these crystals tend to deposit very early in the initial acute, inflammatory stages of disease, and not only in its late, chronic stages, as previously proposed [1]. As expected, from the synovial vascularization perspective, PD signals appeared as early as day 1, revealing hyperemia of synovial tissues in acutely inflamed rabbit joints, followed by a gradual reduction in signal intensity at days 3 and 7, respectively. These findings are consistent with the human counterpart; as atypical acute gouty attack is self-limiting, it peaks at 24 to 48 h after symptoms appear, and lasts 5 to 10 days [4]. US evaluations in the rabbit model failed to show additional, previously reported, sonographic findings in gouty patients, such as tophus, hyperechoic cloudy areas, and/or erosions [27]. The absence of these findings in our acute inflammatory animal model suggests that an extended time period with MSU crystals may be required to produce and display these elementary lesions as seen in gout on US.

A temporal correlation between SF cell counts and US findings was found at all experimental study time points. In contrast, histological findings were delayed in time relative to the SF inflammatory changes. Total SF cell counts from the MSU crystal group reached an inflammatory range that peaked at day 1. Despite the lack of standard normal values reported for rabbit SF, the control group displayed cell counts $<2,000$ cells/mm³ that in its human counterpart are considered non-inflammatory [42]. At day 1 pleomorphic cells, consistent with macrophages, were observed. These resident macrophages and infiltrating monocytes are responsible for initiating and driving the early inflammatory phase of the acute gout attack [7,43,44]. Histological assessment revealed marked

synovial lining hyperplasia following injection of MSU crystals at days 3 and 7. Remarkably, only scattered inflammatory cells were observed infiltrating the synovium of the MSU crystal group at day 1; notwithstanding this, the number of inflammatory cells in the SF reached its peak. However, intense infiltration of the synovial membrane by polymorphonuclear leukocytes occurred only until day 3.

Interestingly, the observation of an intense inflammatory reaction spatially coincides with the detection of giant macrophages in the SF. At day 7 histologic evaluation revealed only focal neutrophilic infiltrates of the synovial membrane that are consistent with mild and focal synovitis, which correlates with the non-inflammatory SF white-cell count observed at this time point. These findings suggest that deposition of MSU crystal in the joint space and synovial membrane elicits a strong inflammatory reaction that promotes recruitment of a large number of polymorphonuclear leukocytes to the SF within 24 h. As the inflammatory response temporarily progresses, the synovial membrane becomes hyperplastic and thickened by widespread inflammatory cell infiltrates, resident macrophages in the SF become active and start to phagocytize MSU crystals, and polymorphonuclear leukocytes segregate within the synovial membrane. This reaction is self-limited and by day 7 the majority of MSU crystal deposits have been phagocytized, the SF becomes non-inflammatory, and few leukocytes can be found within the synovial membrane, with only mild synovitis. Visualization of MSU crystals over the cartilage surface was accomplished by gross examination of the articular cartilage but was not shown histologically. This discrepancy can be explained by mechanical loss of the crystals by surgical removal of the extremity, vibration of the band saw and mechanical washing process resulting in MSU-crystal loss [35].

Animal models of human illness provide invaluable tools to understand the basic biological mechanisms for identifying and validating novel molecular targets and pathways involved in the pathogenesis of the disease, and to identify potential therapeutic and preventive agents [45]. The fact that the rabbit knees injected with MSU crystals were the only ones to produce a severe inflammatory synovial response and reproduced the typical US findings of human gout, supports both the internal and external validity of our animal model. The concurrent validity of the animal model was established by demonstrating US-detected abnormalities and the presence of MSU crystals by both polarized light microscopy and histological analysis as the gold standard.

Our study has several limitations. First, in contrast to the systemic and local inflammatory process triggered by the *in-situ* re-crystallization of endogenous MSU crystals in the synovial membrane, our model responded with a

local inflammatory reaction after inoculation of exogenous synthetic MSU crystals. Second, clinical parameters such as pain, temperature, swelling, behavioral testing, and disability were not evaluated. Third, we only evaluated intra-articular changes due to MSU-crystal injections within a limited time period (7 days); it would be appropriate to monitor the intra-articular changes for a longer period of time and/or recurrent MSU-crystal injections.

Conclusions

In conclusion, our rabbit knee model of MSU crystal induced effectively an acute joint inflammatory process, and accurately depicted the early morphostructural changes observed by US during an acute gouty attack. US, SF, and histological analyses provide a working hypothesis: the early presence of deposits and aggregates of MSU crystals is critical in the acute disease phase, challenging the traditional paradigm that this process was limited to the chronic disease stages. The rabbit knee model of MSU crystal-induced arthritis serves as an ideal temporal, spatial, and multimodal platform for further study of the inflammatory process and for detecting structural changes at the joint level during an acute episode of gouty arthritis. Additionally, it affords the opportunity for testing of different pharmacological strategies in the management of gout.

Additional file

Additional file 1: Morphological and birefringence properties of monosodium urate (MSU) crystals were assessed by polarized light (400 x) and scanning electron microscopy (50,000 x).

Abbreviations

BSA: bright stippled aggregates; DCS: double contour sign; H&E: hematoxylin-eosin; IL: interleukin; MSU: monosodium urate; NALP3: NACHT, LRR and PYD domain-containing protein 3; OMERACT: Outcome Measures in Rheumatology; PBS: phosphate-buffered saline; PD: power Doppler; SF: synovial fluid; US: ultrasound.

Competing interests

The authors declare that they have no competing interests.

Authors' contributions

CP participated in the conception of study, interpretation of data, drafted the manuscript, and gave final approval of the version of the paper to be published. AJFG participated in the conception of study, performed the statistical analysis, and was involved in drafting the manuscript. YZC carried out the chemical synthesis and characterization of uric acid and allopurinol crystals, sterility test of crystals, histological cuts, and helped to draft the manuscript. JFT performed the synovial fluid analysis, participated in the interpretation of data, and drafted the manuscript. CHD performed ultrasound studies of rabbit knees, ultrasound data interpretation, and helped to draft the manuscript. ALM participated in the acquisition and interpretation of histological images, electron microscopy, and helped to draft the manuscript. IAS participated in the surgical removal of rabbit knees, identification of macroscopic findings of joints, performed arthrocentesis, and helped to revise the manuscript. JCG participated in the identification of macroscopic findings of joints, surgical removal of rabbit knees, and helped to revise the manuscript. LV performed ultrasound studies of rabbit knees,

ultrasound data interpretation, and helped to draft the manuscript. FGV carried out histological staining process, gave interpretation of results, and helped to revise the manuscript. LEGQ made substantial contributions to the conception and design of the study, participated in the interpretation of data, and helped to draft the manuscript. MCGR made substantial contributions to the conception and design of the study, participated in the acquisition of data, and helped to draft the manuscript. MG participated in the acquisition of data, ultrasound data interpretation, drafted the manuscript, and gave final approval of the version to be published. AMR made substantial contributions to the conception and design of the study, participated in the acquisition of data, helped to draft the manuscript, and gave final approval of the version to be published. ALR participated in the conception of study and interpretation of data, was involved in drafting the manuscript, and gave final approval of the final version manuscript, had full access to of the all data in the study, and takes full responsibility for the integrity of the data and the accuracy of the data analysis. All authors read and approved the final version of the manuscript.

Authors' information

AMR work was supported in part by grant P20GM104937 from the NIH.

Acknowledgements

The authors thank the members of the Molecular Synovioanalysis Laboratory (National Institute of Rehabilitation) for their valuable support, especially Karina Martínez, Mónica Santamaría, and Carlos Aguilar. We also thank the members of the animal facility and Experimental Surgery Service of the National Institute of Rehabilitation for the management, care and anesthesia of the animals, particularly to Hiram García.

Author details

¹Molecular Synovioanalysis Laboratory, Musculoskeletal Ultrasound Laboratory, Hip-Knee Joint Reconstruction Department, Instituto Nacional de Rehabilitación, Calzada Mexico-Xochimilco 289, Tlalpan, 14389 Mexico City, Mexico. ²Departamento de Ciencias de la Salud, Universidad Autónoma Metropolitana, Avenida San Rafael Atlixco 186, Iztapalapa, 09340 Mexico City, Mexico. ³Pathology Department, National Institute of Pediatrics, Av. Insurgentes Sur 3700-C, Coyoacán 04530 Mexico City, Mexico. ⁴Rheumatology Division, Rhode Island Hospital, The Warren Alpert Medical School of Brown University, 593 Eddy Street, Providence 02903 RI, USA. ⁵Clinica Reumatologica, Università Politecnica delle Marche, Via dei Colli 52-60035, Jesi, Ancona, Italy. ⁶Biological and health sciences PhD program, Universidad Autónoma Metropolitana, Avenida San Rafael Atlixco 186, Iztapalapa 09340 Mexico City, Mexico. ⁷Molecular Microbiology Laboratory, Department of Microbiology, Escuela Nacional de Ciencias Biológicas (ENCB), Instituto Politécnico Nacional (IPN), Prolongación de Carpio y Plan de Ayala S/N, Col. Casco de Santo Tomás, Miguel Hidalgo, 11340 Mexico City, Mexico.

Received: 11 September 2014 Accepted: 5 February 2015

Published online: 26 February 2015

References

- Pérez-Ruiz F, Dalbeth N, Urresola A, de Miguel E, Schlesinger N. Imaging of gout: findings and utility. *Arthritis Res Ther*. 2009;11:232–9.
- Shi Y, Mucsi AD, Ng G. Monosodium urate crystals in inflammation and immunity. *Immunol Rev*. 2010;233:203–17.
- Scanu A, Oliviero F, Gruaz L, Sfriso P, Pozzuoli A, Frezzato F. High-density lipoproteins downregulate CCL2 production in human fibroblast-like synoviocytes stimulated by urate crystals. *Arthritis Res Ther*. 2010;12:R23.
- Cronstein BN, Terkeltaub R. The inflammatory process of gout and its treatment. *Arthritis Res Ther*. 2006;8:S3.
- Martinson F, Pétrilli V, Mayor A, Tardivel A, Tschopp J. Gout-associated uric acid crystals activate the NALP3 inflammasome. *Nature*. 2006;440:237–41.
- Ortiz-Bravo E, Sieck MS, Schumacher Jr HR. Changes in the proteins coating monosodium urate crystals during active and subsiding inflammation. Immunogold studies of synovial fluid from patients with gout and of fluid obtained using the rat subcutaneous air pouch model. *Arthritis Rheum*. 1993;36:1274–85.
- Martin WJ, Shaw O, Liu X, Steiger S, Harper JL. Monosodium urate monohydrate crystal-recruited noninflammatory monocytes differentiate into M1-like proinflammatory macrophages in a peritoneal murine model of gout. *Arthritis Rheum*. 2011;63:1322–32.

8. Buchanan WW, Klimentberg JR, Seegmiller JE. The inflammatory response to injected microcrystalline monosodium urate in normal, hyperuricemic, gouty, and uremic subjects. *Arthritis Rheum.* 1965;8:361–7.
9. Hutton CW, Collins AJ, Chambers RE, Whicher J, Dieppe PA. Systemic response to local urate crystal induced inflammation in man: a possible model to study the acute phase response. *Ann Rheum Dis.* 1985;44:533–6.
10. Inokuchi T, Ka T, Yamamoto A, Moriwaki Y, Takahashi S, Tsutsumi Z, et al. Effects of ethanol on monosodium urate crystal-induced inflammation. *Cytokine.* 2008;42:198–204.
11. Mohammad MK, Taeem R, Hamed S, Almasri IM, Alkhatib H, Bustanji Y. Development of a new animal model-bioassay procedure for the evaluation of xanthine oxidase inhibitors. *Sci Res Essays.* 2010;5:3750–5.
12. Edwards JCW, Sedgwick AD, Willoughby DA. The formation of a structure with the features of synovial lining by subcutaneous injection of air: an *in vivo* tissue culture system. *J Pathol.* 1981;134:147–56.
13. dos Santos RM, Oliveira SM, Silva CR, Hoffmeister C, Ferreira J, Assreuy J. Anti-nociceptive and anti-edematogenic effects of glibenclamide in a model of acute gouty attack in rats. *Inflamm Res.* 2013;62:617–25.
14. Faires JS, McCarty DJ. Acute arthritis in man and dog after intrasynovial injection of sodium urate crystals. *Lancet.* 1962;2:682–5.
15. Seegmiller JE, Howell RR, Malawista SE. Inflammatory reaction to sodium urate. *JAMA.* 1962;180:469–77.
16. Chapman PT, Jamar F, Harrison AA, Binns RM, Peters AM, Haskard DO. Noninvasive imaging of E-selectin expression by activated endothelium in urate crystal-induced arthritis. *Arthritis Rheum.* 1994;37:1752–6.
17. Thiele RG, Schlesinger N. Diagnosis of gout by ultrasound. *Rheumatology (Oxford).* 2007;46:1116–21.
18. Chowalloor PV, Keen HI. A systematic review of ultrasonography in gout and asymptomatic hyperuricaemia. *Ann Rheum Dis.* 2013;72:638–45.
19. Filippucci E, Riveros MG, Georgescu D, Salaffi F, Grassi W. Hyaline cartilage involvement in patients with gout and calcium pyrophosphate deposition disease. An ultrasound study. *Osteoarthritis Cartilage.* 2009;17:178–81.
20. Dalbeth N, Schauer C, MacDonald P, Perez-Ruiz F, Schumacher HR, Hamburger S, et al. Methods of tophus assessment in clinical trials of chronic gout: a systematic literature review and pictorial reference guide. *Ann Rheum Dis.* 2011;70:597–604.
21. Wright SA, Filippucci E, McVeigh C, Grey A, McCarron M, Grassi W, et al. High-resolution ultrasonography of the first metatarsal phalangeal joint in gout: a controlled study. *Ann Rheum Dis.* 2007;66:859–64.
22. Pérez-Ruiz F, Martín I, Canteli B. Ultrasonographic measurement of tophi as an outcome measure for chronic gout. *J Rheumatol.* 2007;34:1888–93.
23. Naredo E, Uson J, Jiménez-Palop M, Martínez A, Vicente E, Brito E, et al. Ultrasound-detected musculoskeletal urate crystal deposition: which joints and what findings should be assessed for diagnosing gout? *Ann Rheum Dis.* 2014;73:1522–8.
24. Rettenbacher T, Ennemoser S, Weirich H, Ulmer H, Hartig F, Klotz W, et al. Diagnostic imaging of gout: comparison of high-resolution US versus conventional x-ray. *Eur Radiol.* 2008;18:621–30.
25. Fodor D, Albu A, Gherman C. Crystal-associated synovitis- ultrasonographic feature and clinical correlation. *Orthop Traumatol Rehabil.* 2008;10:99–110.
26. Filippucci E, Di Geso L, Girolimetti R, Grassi W. Ultrasound in crystal-related arthritis. *Clin Exp Rheumatol.* 2014;32:42–7.
27. Peiteado D, De Miguel E, Villalba A, Ordóñez MC, Castillo C, Martín-Mola E. Value of a short four-joint ultrasound test for gout diagnosis: a pilot study. *Clin Exp Rheumatol.* 2012;30:830–7.
28. Pineda C, Amezcua-Guerra LM, Solano C, Rodríguez-Enríquez P, Hernández-Díaz C, Vargas A, et al. Joint and tendon subclinical involvement suggestive of gouty arthritis in asymptomatic hyperuricemia: an ultrasound controlled study. *Arthritis Res Ther.* 2011;13:R4.
29. Secretaría de Agricultura, Ganadería, Desarrollo Rural, Pesca y Alimentación. Norma Oficial Mexicana NOM-062-ZOO-1999, Especificaciones técnicas para la producción, cuidado y uso de los animales de laboratorio. Diario Oficial de la Federación. 2001;2:20–74. In Spanish.
30. Denko CW, Whitehouse MW. Experimental inflammation induced by natural occurring microcrystalline calcium salts. *J Rheumatol.* 1976;3:54–62.
31. Wakefield RJ, Balint PV, Szkudlarek M, Filippucci E, Backhaus M, D'Agostino MA, et al. Musculoskeletal ultrasound including definitions for ultrasonographic pathology. *J Rheumatol.* 2005;32:2485–7.
32. Szkudlarek M, Court-Payen M, Jacobsen S, Klarlund M, Thomsen HS, Østergaard M. Interobserver agreement in ultrasonography of the finger and toe joints in rheumatoid arthritis. *Arthritis Rheum.* 2003;48:955–62.
33. Sibbitt Jr WL, Kettwich LG, Band PA, Chavez-Chiang NR, DeLea SL, Haseler LJ, et al. Does ultrasound guidance improve the outcomes of arthrocentesis and corticosteroid injection of the knee? *Scand J Rheumatol.* 2012;41:66–72.
34. Shidham V, Shidham G. Staining method to demonstrate urate crystals in formalin-fixed, paraffin-embedded tissue sections. *Arch Pathol Lab Med.* 2000;124:774–6.
35. Shidham V, Chivukula M, Basir Z, Shidham G. Evaluation of crystals in formalin-fixed, paraffin-embedded tissue sections for the differential diagnosis of pseudogout, gout, and tumoral calcinosis. *Mod Pathol.* 2001;14:806–10.
36. Riddle JM, Bluhm JB, Barnhart MI. Ultrastructural study of leukocytes and urates in gouty arthritis. *Ann Rheum Dis.* 1967;26:389–401.
37. Torres R, Macdonald L, Croll SD, Reinhardt J, Dore A, Stevens S, et al. Hyperalgesia, synovitis and multiple biomarkers of inflammation are suppressed by interleukin 1 inhibition in a novel animal model of gouty arthritis. *Ann Rheum Dis.* 2009;68:1602–8.
38. Nishimura A, Akahoshi T, Takahashi M, Takagishi K, Itoman M, Kondo H, et al. Attenuation of monosodium urate crystal-induced arthritis in rabbits by a neutralizing antibody against interleukin-8. *J Leukoc Biol.* 1997;62:444–9.
39. Lee SH, Suh JS, Shin MJ, Kim SM, Kim N, Suh SH. Quantitative assessment of synovial vascularity using contrast-enhanced power Doppler ultrasonography: correlation with histologic findings and MR imaging findings in arthritic rabbit knee model. *Korean J Radiol.* 2008;9:45–53.
40. Grassi W, Meenagh G, Pascual E, Filippucci E. “Crystal clear” -sonographic assessment of gout and calcium pyrophosphate deposition disease. *Semin Arthritis Rheum.* 2006;36:197–202.
41. Martinon F. Mechanisms of uric acid crystal-mediated autoinflammation. *Immunol Rev.* 2010;233:218–32.
42. Martínez-Castillo A, Núñez C, Cabiedes J. Análisis de líquido sinovial. *Reumatol Clin.* 2010;6:316–21.
43. Rajan KT. Observations on phagocytosis of urate crystals by polymorphonuclear leukocytes. *Ann Rheum Dis.* 1975;34:54–61.
44. Busso N, So A. Mechanisms of inflammation in gout. *Arthritis Res Ther.* 2010;12:206.
45. Kollias G, Papadaki P, Apparailly F, Vervordeldonk MJ, Holmdahl R, Baumans V, et al. Animal models for arthritis: innovative tools for prevention and treatment. *Ann Rheum Dis.* 2011;70:1357–62.

Submit your next manuscript to BioMed Central and take full advantage of:

- Convenient online submission
- Thorough peer review
- No space constraints or color figure charges
- Immediate publication on acceptance
- Inclusion in PubMed, CAS, Scopus and Google Scholar
- Research which is freely available for redistribution

Submit your manuscript at
www.biomedcentral.com/submit

