

Case report

Management of child with acute airway obstruction: a case reportAntigona Hasani^{1*}, Hajdin Thaqi² and Shefki Azizi¹

Address: ¹University Clinical Centre of Kosova, Department of Anesthesiology and Intensive Care, Mother Theresa n.n., 10000 Prishtina, Republic of Kosova and ²University Clinical Centre of Kosova, Department of Otolaryngology, Mother Theresa n.n., 10000 Prishtina, Republic of Kosova

Email: AH* - antigona.hasani@gmail.com; HT - dr_hajdini@hotmail.com; SA - shefkiazizi@hotmail.com

* Corresponding author

Published: 18 May 2009

Received: 30 March 2008

Cases Journal 2009, **2**:7517 doi: [10.1186/1757-1626-2-7517](https://doi.org/10.1186/1757-1626-2-7517)

Accepted: 1 May 2009

This article is available from: <http://casesjournal.com/casesjournal/article/view/7517>

© 2009 Hasani et al; licensee Cases Network Ltd.

This is an Open Access article distributed under the terms of the Creative Commons Attribution License (<http://creativecommons.org/licenses/by/3.0>), which permits unrestricted use, distribution, and reproduction in any medium, provided the original work is properly cited.

Abstract

Introduction: Laryngotracheobronchitis is a rare, but in severe cases may lead to laryngeal edema progressing to complete closure of the subglottis within a few hours, without prompt treatment.

Case presentation: We present the case of acute airway obstruction caused by laryngotracheobronchitis in a 6-year-old boy, initially misdiagnosed and treated as foreign body aspiration. The treatment of airway obstruction in the child was managed with algorithm used in our institution.

Conclusion: The aims of management of acute airway obstructions are firstly, to maintain and secure the airway and then, to establish a diagnosis. Institutions should have algorithms to manage children with acute airway obstruction.

Introduction

Management of acute airway obstruction is a challenge for anesthesiologist, otolaryngologist and pediatrician. Acute airway obstructions in children have multiple etiologies [1,2]. Laryngotracheobronchitis (LTB) is an acute inflammatory condition of the subglottic portion of the trachea and tracheobronchial tree. Inflammatory edema and viscid secretions may rapidly obstruct the upper airway tract, resulting in asphyxia, hypoxic brain damage or death without prompt treatment [3]. Viscous crusts were removed by bronchoscopy. Tracheotomy is not usually required [4,5].

LTB occurs in children from ages 1 to 6 years, and most frequently in male gender [6]. The initial infection is attributed to a virus, with the infected mucosa secondarily invaded by bacteria [7].

Foreign bodies that involve in the larynx associated with a high degree of obstruction and a high mortality [8]. We present the case of acute laryngotracheobronchitis in a 6-year-old boy initially misdiagnosed and treated as foreign body aspiration.

Case presentation

A 6-year-old Albanian boy presented in emergency unit of our hospital with signs of acute airway obstruction and stridor. These signs and symptoms had begun the day before, with a grippal infection and had rapidly progressed. In history occurred that child ate peanuts the same day. On arrival, the boy was in the severe condition. He was restless and agitated, in the "chest-knee" position, with dyspnea, tachypnea and audible inspiratory stridor in the head up position. Cyanosis was present on the fingernails and lips. The chest examination revealed

bilaterally decreasing breath sounds, with transmitted sounds from the upper airway, wheezing and whispery sounds.

His vital signs upon admission were as follows: temperature, 37.8°C; blood pressure, 90/60 mmHg; heart rate, 150-160 beats/min; respiratory rate, 30-35 breaths/min and peripheral oxygen saturation, 85-87%.

The treatment of airway obstruction in the child was managed with algorithm used in our institution (Figure 1).

Systemic corticosteroids (dexamethasone) and 100% oxygen via facial mask were performed immediately. After pediatrician, anesthesiologist and otolaryngologist consultations and chest-X ray (Figure 2a) the initially diagnosis at this stage was foreign body aspiration. The same day, the emergent direct bronchoscopy was performed.

The induction at anesthesia was made by combination of intravenous propofol ($1 \text{ mg} \cdot \text{kg}^{-1}$) and inhalation of halothane (2-4%) in 100% O_2 . Anesthesia was maintained with continuous infusion of propofol, mean dose 8 mg kg h^{-1} and 100% O_2 .

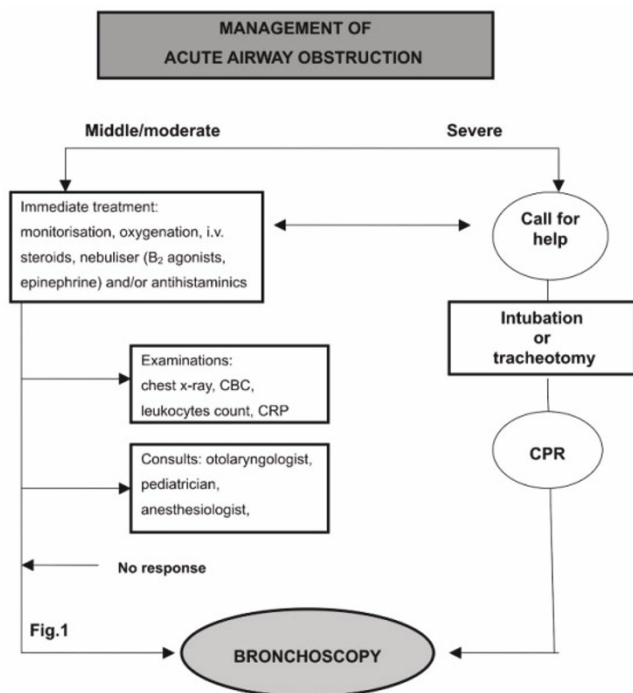

Figure 1. Algorithm for management of acute airway obstruction in University Clinical Centre of Kosova. CBC, complete blood count; CRP, C-reactive protein; CPR, cardiopulmonary resuscitation.

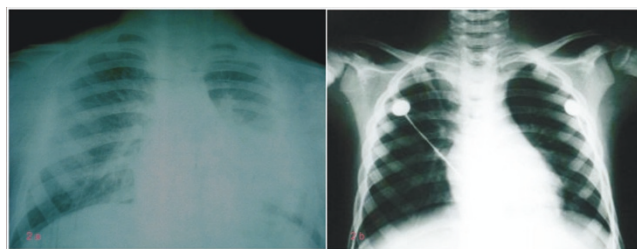

Figure 2. (a) Chest-X ray before bronchoscopy; (b) Chest-X ray after bronchoscopy.

The otolaryngologist performed direct bronchoscopy with rigid bronchoscope. Oxygen was delivered through a side arm of the bronchoscope. Initial direct bronchoscopy showed bizarre anatomy, a tiny laryngeal inlet almost totally occluded by densely purulent secret, viscous crusts and edema in both bronchi. Crusts were removed by bronchoscopy and the secret was aspirate from airways. The surrounding tissue was sprayed with 3 ml of 4% lidocaine.

At the end of procedure, the child was intubated with uncuffed size 5.0 tracheal tube and transferred in the intensive care unit (Figure 2b presents chest radiography immediately after bronchoscopy).

In intensive care unit, the mechanical ventilation was sated in BIPAP mode and sedation with propofol 1 mg kg h^{-1} was continued. O_2 saturation was 95%.

Antiedematous therapy was performed with dexamethasone 0.6 mg kg^{-1} . Bacterial and viral cultures were obtained at bronchoscopy and *Staphylococcus aureus* and nontypeable influenza virus was isolated. Antimicrobial therapy due to antibiogram was performed.

On day three, control examination with fiberoptic bronchoscope revealed significant regression of the edema and granulation tissue; endotracheal tube was removed and the patient woke up uneventfully with no further airway problems. The child was discharged from ICU in day 4.

Discussion

Severe LTB is a rare but fatal infection and within a few hours, laryngeal edema can progress to complete closure of the subglottis. Misdiagnosis is common, with up to 30% of children treated as asthma, croup or foreign body aspiration [7]. Smaller objects can wedge in the larynx and cause inflammatory reactions, mimicking infective disease processes [9]. Our patient did have a history of eating peanuts the same day, despite this, his stridor and dyspnea were treated as a foreign body aspiration. However, the

rapid onset of airway obstruction favored the diagnoses of foreign body aspiration. Only during bronchoscopy the exact diagnosis was lead.

In our case, we perform bronchoscopy under deep inhalational and intravenous anesthesia without the use of muscle relaxants. Paralysis by neuromuscular blockade may precipitate complete airway obstruction. The use of continuous positive airway pressure may help to maintain functional residual capacity that is reduced under anesthesia [10].

Placement of a tracheostomy tube in young patients is associated with a higher complication rate than in adults. Tracheostomies have a higher incidence of complications, such as bleeding, trauma to local structures, pneumothorax or pneumomediastinum [11]. The postoperative bleeds in this patient highlights the need for meticulous care in placement in small children. This reasons lead as to perform the second bronchoscopy in which the significant regression of the edema and granulation tissue occurred and endotracheal tube was removed without a need to tracheostomy.

In our institution, we performed algorithm for the evaluation and treatment of children with airway obstruction. The algorithm in use is very simple and easy to perform (Figure. 1).

Conclusion

Laryngotracheobronchitis has emerged as the most common potentially life-threatening upper airway infections in children. It should be in the differential diagnosis of all children presenting with upper respiratory complaints especially if a history suggestive of witnessed aspiration and stridor can be obtained.

The primary aims of management of acute airway obstructions in children are to maintain and secure the child's airway. The second aim is establishing a diagnosis. Institutions should have algorithms to manage children with acute airway obstruction.

List of abbreviations

LTB, Laryngotracheobronchitis; BIPAP, Bi-level Positive Airway Pressure.

Consent

Written informed consent was obtained from the parents for publication of this case report and accompanying images. A copy of the written consent is available for review by the Editor-in-Chief of this journal.

Competing interests

The authors declare that they have no competing interests.

Authors' contributions

AH and HT contributed to conception and design, carried out the literature research, manuscript preparation and manuscript review. SA revised the manuscript and suggested the following kind of format.

Acknowledgements

No funding has been received for the study.

References

1. Davison FW: **Acute laryngeal obstruction in children. A fifty-year review.** *Ann Otol Rhinol Laryngol* 1978, **87**:606-613.
2. Lindberg T: **Pseudocroup-A 30-Year Series from Lund.** *Acta Paediatr* 1963, **52**:101-109.
3. Singer OP, Wilson WJ: **Laryngotracheobronchitis: 2 years experience with racemic epinephrine.** *Can Med Assoc J* 1976, **115**:132-134.
4. Shann FA, Phelan PD, Stocks JG, Bennet NM: **Prolonged nasotracheal intubation or tracheostomy in acute laryngotracheobronchitis and epiglottitis?** *J Paediatr Child Health* 1975, **11**:212-217.
5. McEnery J, Gillis J, Kilham H, Benjamin B: **Review of intubation in severe laryngotracheobronchitis.** *Pediatrics* 1991, **87**:847-853.
6. Cunningham MJ: **The old and new of acute laryngotracheal infections.** *Clin Ped* 1992, **31**:56-64.
7. Conn AW: **Acute laryngotracheobronchitis.** *Canad Anaes Soc J* 1955, **2**:247-250.
8. Karakoc F, Karadag B, Akbenlioglu C et al.: **Foreign body aspiration: what is the outcome?** *Pediatr Pulmonol* 2002, **34**:30-36.
9. Lau KF, Jayaram R, Fitzgerald DA: **Diagnosing inhaled foreign bodies in children.** *Med J Aust* 2001, **714**:194-196.
10. Rehder K: **Anesthesia and the mechanics of respiration.** In *Effects of Anesthesia volume 1*. 1st edition. Edited by Covino BG, Fozzard HA, Rehder K, Strichartz G. Bethesda, MD, American Physiological Society; 1985:91-106.
11. Bobin S, Rheims D, Geoffroy B, Manac'h Y, Narcy P: **Intubation or tracheotomy in severe subglottic laryngitis.** *Ann Otolaryngol Chir Cervicofa* 1983, **100**:39-43.

Do you have a case to share?

Submit your case report today

- Rapid peer review
- Fast publication
- PubMed indexing
- Inclusion in Cases Database

Any patient, any case, can teach us something



**CASES
NETWORK**

www.casesnetwork.com