

# Cerebrospinal Fluid Research

**Open Access**

Research

## Delamination technique together with longitudinal incisions for treatment of Chiari I/syringomyelia complex: a prospective clinical study

Kadir Kotil<sup>\*1</sup>, Tuğrul Ton<sup>1</sup>, Rabia Tari<sup>1</sup> and Yildiray Savas<sup>2</sup>

Address: <sup>1</sup>Department of Neurosurgery, Haseki Educational and Research Hospital, Hasan Ali yücel sok.Senil apt. 36/14 Çiftehavuzlar Kadikoy, Istanbul, 34728 Turkey and <sup>2</sup>Department of Radiology, Haseki Educational and Research Hospital, Hasan Ali Yücel sok.Senil apt. 36/14 Çiftehavuzlar Kadikoy, Istanbul, 34728 Turkey

Email: Kadir Kotil\* - [kadirkotil@gmail.com](mailto:kadirkotil@gmail.com); Tuğrul Ton - [tugrulton@gmail.com](mailto:tugrulton@gmail.com); Rabia Tari - [rabiatar@hotmail.com](mailto:rabiatar@hotmail.com); Yildiray Savas - [yildiraycinar@yahoo.com](mailto:yildiraycinar@yahoo.com)

\* Corresponding author

Published: 22 June 2009

Received: 22 February 2009

*Cerebrospinal Fluid Research* 2009, **6**:7 doi:10.1186/1743-8454-6-7

Accepted: 22 June 2009

This article is available from: <http://www.cerebrospinalfluidresearch.com/content/6/1/7>

© 2009 Kotil et al; licensee BioMed Central Ltd.

This is an Open Access article distributed under the terms of the Creative Commons Attribution License (<http://creativecommons.org/licenses/by/2.0>), which permits unrestricted use, distribution, and reproduction in any medium, provided the original work is properly cited.

### Abstract

**Background:** Treatment modalities in Chiari malformation type I(CMI) accompanied by syringomyelia have not yet been standardized. Pathologies such as a small posterior fossa and thickened dura mater have been discussed previously. Various techniques have been explored to enlarge the foramen magnum and to expand the dura. The aim of this clinical study was to explore a new technique of excision of the external dura accompanied by widening the cisterna magna and making longitudinal incisions in the internal dura, without disturbing the arachnoid.

**Methods:** Ten patients with CMI and syringomyelia, operated between 2004 and 2006, formed this prospective series. All cases underwent foramen magnum decompression of 3 × 3 cm area with C1–C2 (partial) laminectomy, resection of foramen magnum fibrous band, excision of external dura, delamination and widening of internal dura with longitudinal incisions.

**Results:** Patients were aged between 25 and 58 years and occipital headache was the most common complaint. The mean duration of preoperative symptoms was 4 years and the follow-up time was 25 months. Clinical progression was halted for all patients; eight patients completely recovered and two reported no change. In one patient, there was a transient cerebrospinal fluid (CSF) fistula that was treated with tissue adhesive. While syringomyelia persisted radiologically with radiological stability in five patients; for three patients the syringomyelic cavity decreased in size, and for the remaining two it regressed completely.

**Conclusion:** Removal of the fibrous band and the outer dural layer, at level of foramen magnum, together with the incision of inner dural layer appears to be good technique in adult CMI patients. The advantages are short operation time, no need for duraplasty, sufficient posterior fossa decompression, absence of CSF fistulas as a result of extra arachnoidal surgery, and short duration of hospitalization. Hence this surgical technique has advantages compared to other techniques.

## Background

Sixty six years after Olivier d'Angers first used the term syringomyelia in 1824, a word that means 'cavity in the spinal cord', H. Chiari described the Chiari malformation, and since Chiari more than a half-century has passed. The etiology and treatment modalities of Chiari malformation continue to be discussed. There are four subtypes of this syndrome of which Chiari malformation Type I (CMI) is the most common. Chiari malformation results in a pressure gradient between the cerebrospinal fluid (CSF) compartments when the cerebellar tonsils descend 3–5 mm or more below the foramen magnum [1-3]. This difference in pressure results in hydrocephaly above the level and syringomyelia below the level. The tonsillary herniation may be symptomatic or not and not every case of CMI is accompanied by syringomyelia. Where syringomyelia exists as in 30%–70% of cases, treatment is required [4,5]. While surgical therapies in CMI focus on posterior fossa decompression, surgical treatment alternatives for syringomyelia vary widely [3,5-11]. Suboccipital craniectomy [3,7], tonsil resection [9], ventriculo-subarachnoid shunt [11], syringo-subarachnoid shunt [8,11], plugging obex [12], syringo-peritoneal shunt [3,13] and syringostomy [14] are the most common ones. In the last decade, widening or decompression of the foramen magnum by microincisions alone [15], and extra-arachnoidal studies have accelerated and started to focus on splitting the outer leaf of dura without duraplasty [16,17]. Because complications due to CSF leakage are avoided and operation time is decreased, dural splitting (delamination) is widely preferable and easy to perform [17].

In our study, using the extra-arachnoidal approach, opening the foramen magnum and the C1 and C2 laminae, the outer layer of the dura mater was reflected from 3 cm above to 3 cm below the foramen magnum. The second step provided the decompression of the cisterna magna by making longitudinal incisions in the internal dura. This is the first prospective study about this subject using this specific surgical technique.

## Methods

### Patients

Between 2004 and 2006, surgery was performed on ten cases with CMI and syringomyelia and the patients were studied prospectively. Following the approval of the local ethics committee, written informed consent was obtained from all of the participants. All clinical symptoms and findings were recorded preoperatively and postoperatively. Neurological examinations of each patient were recorded in detail according to scoring system defined by Asgari *et al* [18]. All cases underwent surgery as described below and were followed up clinically and radiologically for 25 months.

### Surgical technique

All patients underwent an identical surgical procedure in the prone position. A skin incision was performed using the classical line from theinion to C5 and the muscles were bilaterally opened. When the occiput and cervical region were clearly visible, a craniectomy was made to decompress the foramen magnum over an area 3 × 3 cm using a high speed drill. A total laminectomy to C1 and a partial laminectomy to C2 was performed. The posterior fibrous band in the foramen magnum was removed (Figure 1). Starting from the craniectomy area in foramen magnum to C2, the outer layer of dura mater was reflected using the dural splitting technique (Figure 2). Subsequently we made longitudinal incisions 3 mm apart in the internal dura from the craniectomy area to C2, using a hook or surgical lancet (Figure 3). The dura mater has two layers at the level of the cranio-cervical junction. The dura mater gets thinner while passing through foramen magnum to the spinal canal and it is harder to distinguish the two layers. In our series, dura splitting and incisions down to the 2<sup>nd</sup> cervical vertebra were sufficient because this was the extent of the tonsillar descent in these patients. In addition, a thick constricting dural fibrous band is usually found between the C1 arch and foramen magnum. The outer dural layer is thicker than the internal layer. The dis-



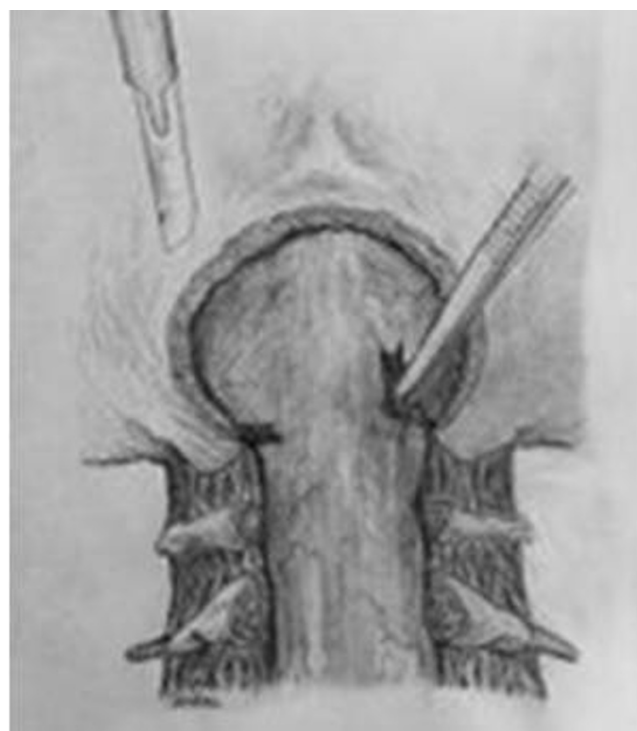

**Figure 1**  
**Illustration of the surgery for the treatment of Chiari I with syringomyelia.** The posterior fibrous band in the foramen magnum is removed by surgical lancet.



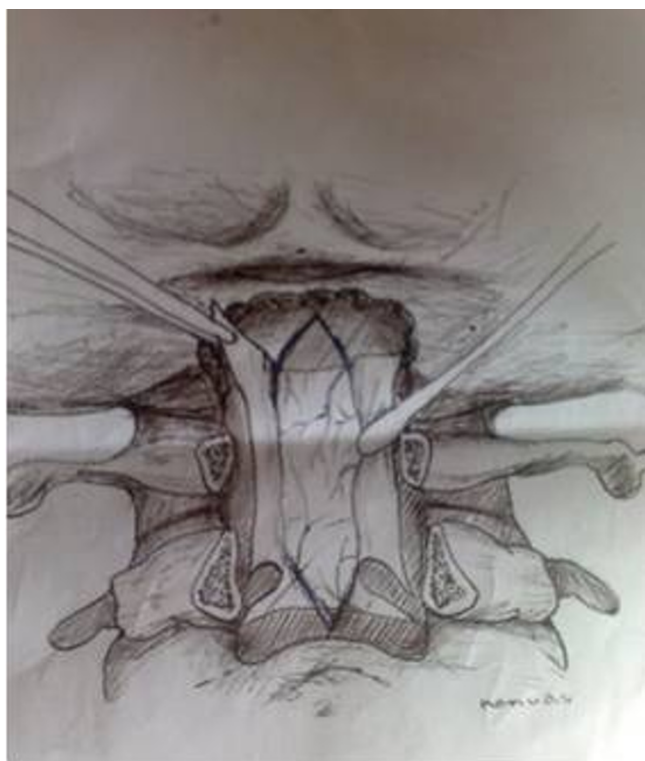

**Figure 2**  
**Illustration showing resection of external dura posterior fossa decompression leaving the internal dura intact.**

section and removal of the outer layer is very easy. However incision of the inner layer for the expansion must be done with a hook to avoid damaging the arachnoid membrane and we took great care not to disturb the arachnoid. The mean operation time was 95 min.

#### **Neurological assessment**

The patients were evaluated both before and after the surgery. Reflex change, atrophy, pain and temperature dissociation, paresthesia were all recorded on the 1st day, 1st week, 2nd month, 6th month and 2nd year after surgery. The neurological status was graded according to scoring system defined by Asgari *et al* [18]:

Grade 1: mild (neck pain and headache).

Grade 2: moderate (spinal cord signs exist but function is sufficient). Patients have no myelopathy such as Hoffman's or Babinski signs.

Grade 3: severe (assistance required because unable to use extremities). Patients have myelopathy with Hoffman's and Babinski signs and are unable to use the fingers.



**Figure 3**  
**Illustration of the longitudinal incisions made in the internal dura after the delamination and separation from the external dura with a hook.**

#### **Radiological assessment**

All cases were followed up post-operatively with MRI on day 1, at 2 months, and 2 years. Posterior fossa volumetric values were evaluated from preoperative and postoperative MR images obtained in all cases using the Cavalieri method [19]. Syrx cavity volumes and regressions, tonsillar ectopy measurements and cisterna magna preoperative and postoperative measurements were all noted.

#### **Results**

##### **Patients**

The mean age was 44.4 years (25 to 58 years), 4 were male and 6 female. The mean duration of preoperative symptoms was 4 years (10 months to 9 years). The most common symptoms were pain, sensory disturbances and loss of sensation (Table 1). In all cases, the presenting symptoms were occipital pain which radiated to the neck and both the upper extremities. The most common neurologic sign was a sensory disturbance of the upper extremities. We have not noticed any significant relation between the amount of tonsil descent into the spinal canal and the syringomyelia. Blood loss was less than 100 ml and the

**Table 1: Symptoms and signs of ten patients with Chiari malformation Type I and syringomyelia.**

Symptoms and signs	Number	Percentage %
Sensory disturbances(upper extremity)	9	90
Pain radiating from head and neck to arms	8	80
Motor weakness(upper extremity)	6	60
Loss of temperature and pain sensation	8	80
Pyramidal tract signs	5	50
Vertigo	6	60
Cerebellar signs	3	30

mean operation time was 2 h. In one patient there was a transient CSF fistula that was treated with tissue adhesive.

### Neurological status

Clinical progression was halted for all patients; 8 patients completely recovered and 2 reported no change (Table 2). This effect was present when neurological testing was performed at 6 months after surgery and was unchanged when tested again at 24 months.

### Radiological results

All cases were followed up radiologically for 25 months and the results were recorded. All cases underwent MRI (Figures 4 and 5). Radiological evaluation of the syrinx cavity with MRI and follow-up time is presented in table 3. The syrinx persisted unchanged in five patients; for three patients the syringomyelic cavity was reduced, and for the remaining two patients it regressed completely. No volumetric enlargement of the posterior fossa was detected in our subjects. However, strong and thickened fibro-dural bands at the level of foramen magnum were detected in all cases.

### Complications

No major complications were observed. As a minor complication, in only one case (10%), a CSF fistula and wound infection occurred. This resulted from using a surgical lancet (blade) to make the incision after splitting the external dura; for the remaining of cases, the internal dura was opened with a round edged dural hook.

**Table 2: Neurological status of ten patients with Chiari malformation Type I and syringomyelia scored with the Asgari scale before and after the surgery.**

Grade	Number of cases		
	Preoperative	Postoperative (6 months)	Postoperative (24 months)
Grade I	8	0	0
Grade 2	2	2	2
Grade 3	0	0	0

### Discussion

There are several theories regarding the origin of CMI [2,19-26]. Recently Marin-Padilla has suggested a new theory of partial insufficiency at the time of the mesodermal closure by proposing that the cerebellar tonsils, which pass from a narrow corridor into the spinal canal, impede CSF circulation [27] and many different surgical techniques have been used in the past. This study has shown that surgery consisting of removal of the fibrous band and the outer dural layer, at level of foramen magnum, together with the incision of inner dural layer had a good outcome in a group of ten patients with CMI and syringomyelia.



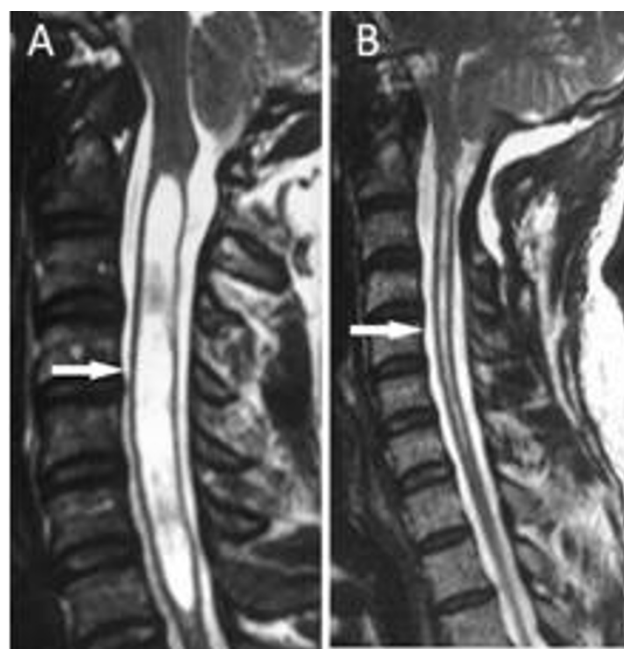

**Figure 4**  
**T<sub>2</sub>-weighted MR images of a patient with Chiari Type I and syringomyelia in the cervical region.** A: The pre-operative sagittal image. The syringomyelic cavity is the pale area in the center of the spinal cord (arrow) B: postoperative sagittal image at 12 months after surgery showing the syrinx cavity has decreased in size (arrow). The new iatrogenic cisterna magna is demonstrated.



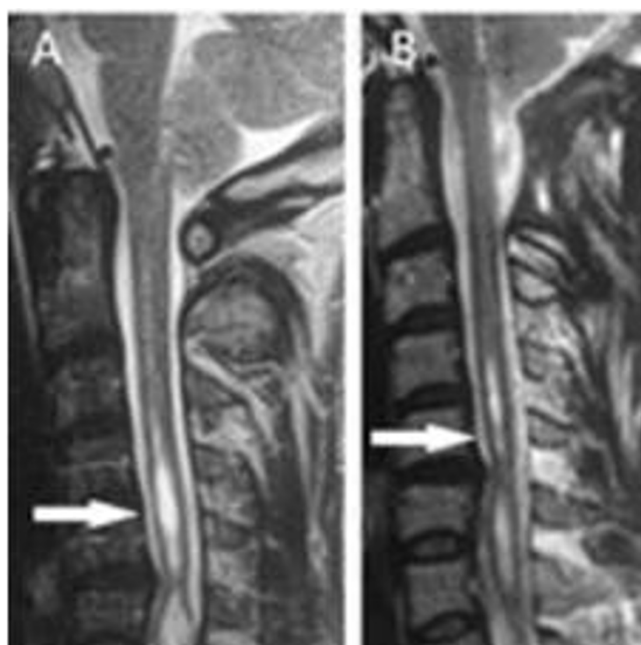

**Figure 5**  
**T<sub>2</sub>-weighted MR images of a patient with Chiari Type I and syringomyelia (arrow).** A: Preoperative sagittal MRI scan. B: Postoperative image at 15 months after surgery showing a decrease in the size of the syrinx (arrow).

Techniques such as opening the dura and treating arachnoid scarring have been used before [5].

It is known that compared to the normal population, patients with syringomyelia and CMI have a smaller posterior fossa and cisterna magna [28-31]. However, the importance of dural occlusions and dural bands at the level of the foramen magnum in syringomyelia has not previously been described [19-22]. Therefore, for this pathology it has been suggested that the surgical focus should be on the dura without touching the arachnoid [12,24,32,33].

In a study by Matsumoto and Symon, surgery using duraplasty gave better results than surgery without duraplasty [9]. Isu *et al.*, in their article published in 1993, focused on widening the cisterna magna after foramen magnum decompression using the extradural approach of splitting the outer layer (delamination), and the overall outcome

of patients was very satisfactory [16]. Furthermore, Gambardella *et al.* have studied indirect duraplasty by using transverse microincisions, with an extradural approach without delamination and have published positive results [15]. These previous studies suggest that foramen magnum decompression alone is not sufficiently effective without dural delamination. However, duraplasty has disadvantages in that the long processing time can result in a mixture of blood components in the CSF and in CSF fistulas. Some disadvantages such as systemic complications, high rate of CSF fistulas and long hospitalization periods have been reported in patients who underwent duraplasty and arachnoid dissection [34-36].

In our study, the dura was expanded by reflecting its thicker outer layer and making longitudinal incisions in the inner layer. With time, CSF pulsations enable a remodeling to occur and the cisterna magna enlarges. In all the cases studied here, after approximately 10 months, the cisterna magna had nearly doubled in size. Radiological investigations revealed regression of the syringomyelia within 20 months. Imae *et al.* in their comparative study, have described four groups who underwent tonsillectomy with duraplasty, intra-arachnoid lysis with duraplasty, duraplasty alone and delamination alone; the patients were followed up over a long period [36]. They found no significant difference among groups on the degree of reduction of syrinx whereas duraplasty was clearly less invasive compared to tonsillectomy or lysis. They suggested that duraplasty should be the primary surgical procedure for syringomyelia in CMI.

Alzate *et al.* in their series of 66 cases, stated that if no syringomyelic cavity existed, the dura splitting technique would have rendered better results, however, if the syringomyelic cavity was wide, drainage methods should be added [37]. Moreover, Munshi *et al.* suggested that if the cavity was not clear enough, results would be more satisfactory with bone decompression alone [32]. Limonadi *et al.* compared the duraplasty with dural splitting in pediatric patients with CMI and syringomyelia, and showed that dural splitting was more advantageous [35]. However, the dural splitting was performed without making internal dural incisions, as used in our study. They also showed that extra-arachnoid osseodural decompression had fewer complications, a lower hospitalization period and lower costs than other techniques [35].

**Table 3: Radiological and clinical evaluation of the syrinx cavity with MRI of the patients and follow-up time.**

Number of cases (10)	Stabilised (unchanged)	Limited regression	Significant regression	Follow-up time (mean & range)
Radiological change	5 (50%)	3 (30%)	2 (20%)	25 mo(13-30)
Clinically improved	2 (20%)	-	8(80%)	25 mo (13-30)

Williams showed that if the dura was left open, CSF circulation would improve [2]. However, Milhorat *et al*, advocated the opposite [14]. We believe that the dura mater can relax by dividing the outer layer from the inner layer and the result is even better if the inner layer is incised. The dura mater gets thinner while passing through foramen magnum to the spinal canal and its separation gets more difficult [28,29,31-33]. In our series, the dura splitting and incisions that we have made up to the cervical 2 were sufficient for a good result.

Concerning the reduction in size of the syringomyelic cavity, the percentage of success is evidently lower in our study than when prior dural and trans-arachnoidal approaches to therapy are performed. However, we believed that, even a moderate or no change on postoperative MR images may be regarded as a worthwhile result when accompanied by clinical recovery. Improved CSF circulation resulted in mild-moderate reduction in the syrinx cavity in 5 of 10 cases, whereas in the remaining patients the syrinx size remained stable on MR images. In these cases there was a significant improvement in the symptoms despite a persistent syrinx. Hence no further surgical procedure was advised to avoid even the minimal rate of risk of shunt complications or major intra-arachnoidal surgical complications.

Nakamura *et al*, have described before that in CMI, when dura mater histology is examined, there occurs a high production of collagen fibers [33]. Volumetric enlargement of the posterior fossa was not detected in our case. However, strong and thickened fibro-dural bands at the level of foramen magnum were always present and removing this tissue seemed to be the most important factor. This concurs with Nakamura *et al*. who suggested that the thickening of the dura mater may be causative factor of syringomyelia with CMI [33]. Our data help to verify the hypothesis that performing the simple posterior fossa bone decompression in patients with CMI can achieve comparable results to those obtained with more invasive surgical approaches. Indeed, in our study the percentage of good results is similar to that reported in the literature when more aggressive surgical approaches were used [38].

## Conclusion

Removal of the fibrous band and the outer dural layer, at level of foramen magnum, together with the incision of inner dural layer seems to be good technique for the treatment of syringomyelia in adult CMI patients. The advantages are short operation time, no need for duraplasty, sufficient posterior fossa decompression, absence of CSF fistulas as a result of extra arachnoidal surgery, and short duration of hospitalization. Hence this surgical technique may be superior compared to other techniques.

## Competing interests

The authors declare that they have no competing interests.

## Authors' contributions

KK(senior author) designed this study, performed the operations, drafted the manuscript, and conceived of the review. RT reviewed the clinical profile of the patients and was involved with the interpretation. TT carried out the literature search and drew the illustrations. YC performed the interpretation and collection of radiological data and evaluated preoperative and postoperative MRI findings. All authors read and approved the final version of the manuscript.

## References

1. Aboulezz AO, Sartor K, Geyer CA, Gado MH: **Position of cerebellar tonsils in the normal population and in patients with Chiari malformation: a quantitative approach with MR imaging.** *J Comput Assist Tomogr* 1985, **9**:1033-1036.
2. Williams B: **Simultaneous cerebral and spinal fluid pressure recording. 2. Cerebrospinal dissociation with lesions at the foramen magnum.** *Acta Neurochir (Wien)* 1981, **59**:123-142.
3. Barbaro NM, Wilson CB, Gutin PH, Edwards MS: **Surgical treatment of syringomyelia. Favorable results with syringoperitoneal shunting.** *J Neurosurg* 1984, **61**:531-534.
4. Batzdorf U: **Chiari I malformation with syringomyelia. Evaluation of surgical therapy by magnetic resonance imaging.** *J Neurosurg* 1988, **68**:726-730.
5. Cahan LD, Benston JR: **Considerations in the diagnosis and treatment of syringomyelia and the Chiari malformation.** *J Neurosurg* 1982, **57**:24-31.
6. Garcia-Uria J, Leunda G, Carrillo R, Bravo G: **Syringomyelia: long-term results after posterior fossa decompression.** *J Neurosurg* 1981, **54**:380-383.
7. Gardner WJ: **Hydrodynamic mechanism of syringomyelia: its relationship to myelocoele.** *J Neurol Neurosurg Psychiatr* 1965, **28**:247-259.
8. Isu T, Iwasaki Y, Akino M, Abe H: **Syringo-subarachnoid shunt for syringomyelia associated with Chiari malformation (type I).** *Acta Neurochir (Wien)* 1990, **107**:152-160.
9. Matsumoto T, Symon L: **Surgical management of syringomyelia-Current results.** *Surg Neurol* 1989, **32**:258-265.
10. Rhoton AL: **Microsurgery of Arnold-Chiari malformation in adults with and without hydromyelia.** *J Neurosurg* 1976, **45**:473-483.
11. Tator CH, Meguro K, Rowed DW: **Favorable results with syringosubarachnoid shunts for treatment of syringomyelia.** *J Neurosurg* 1982, **56**:517-523.
12. Levy WJ, Mason L, Hahn JF: **Chiari malformation presenting in adults: A surgical experience in 127 cases.** *Neurosurgery* 1983, **12**:377-390.
13. Philippon J, Sangla S, Lara-Morales J, Gazangel J, Rivierez M, Horn YE: **Treatment of syringomyelia by syringo-peritoneal shunt.** *Acta Neurochir Suppl (Wien)* 1988, **43**:32-34.
14. Milhorat TH, Johnson WD, Miller JI: **Syrinx shunt to posterior fossa cisterns (syringocisternostomy) for bypassing obstructions of upper cervical theca.** *J Neurosurg* 1992, **77**:871-874.
15. Gambardella G, Caruso G, Caffo M, La Rosa G, Tomasello F: **Transverse microincisions of the outer layer of the dura mater combined with foramen magnum decompression as treatment for syringomyelia with Chiari I malformation.** *Acta Neurochir (Wien)* 1998, **140**:134-139.
16. Isu T, Sasaki H, Takamura H, Kobayashi N: **Foramen magnum decompression with removal of the outer layer of the dura as treatment for syringomyelia occurring with Chiari I malformation.** *Neurosurgery* 1993, **33**:844-849.
17. Guyotat J, Bret P, Jouanneau E, Ricci AC, Lapras C: **Syringomyelia associated with type I Chiari malformation. A 21-year retrospective study on 75 cases treated by foramen magnum**



- decompression with a special emphasis on the value of tonsils resection. *Acta Neurochir (Wien)* 1998, **140**:745-754.
18. Asgari S, Engelhorn T, Bschor M, Sandalcioğlu IE, Stolke D: **Surgical prognosis in hindbrain related syringomyelia.** *Acta Neurol Scand* 2003, **107**:12-21.
  19. Tubbs RS, Webb D, Abdullatif H, Conklin M, Doyle S, Oakes WJ: **Posterior cranial fossa volume in patients with rickets: insights into the increased the occurrence of Chiari malformation in metabolic bone disease.** *Neurosurgery* 2004, **55**:380-383.
  20. Blagodatsky MD, Larionov SN, Alexandrov YA, Velm AI: **Surgical treatment of Chiari I malformation with or without syringomyelia.** *Acta Neurochir (Wien)* 1999, **141**:963-968.
  21. Dure LS, Percy AK, Cheek WR, Laurent JP: **Chiari type I malformation in children.** *J Pediatr* 1989, **115**:573-576.
  22. Morgan D, Williams B: **Syringobulbia: a surgical appraisal.** *J Neurol Neurosurg Psychiatr* 1992, **55**:1132-1141.
  23. Nohria V, Oakes WJ: **Chiari I malformation: a review of 43 patients.** *Pediatr Neurosurg* 1991, **16**:222-227.
  24. Oldfield EH, Muraszko K, Shawker TH, Patronas NJ: **Pathophysiology of syringomyelia associated with Chiari I malformation of the cerebellar tonsils. Implications for diagnosis and treatment.** *J Neurosurg* 1994, **80**:3-15.
  25. Logue V, Edwards MR: **Syringomyelia and its surgical treatment-an analysis of 75 patients.** *J Neurol Neurosurg Psychiatr* 1981, **44**:273-284.
  26. Gardner WJ, Angel J: **The mechanism of syringomyelia and its surgical corrections.** *Clin Neurosurg* 1958, **6**:131-140.
  27. Marin-Padilla M: **Morphogenesis of experimentally induced Arnold-Chiari malformation.** *J Neurol Sci* 1981, **50**:29-55.
  28. Wisoff JH: **Hydromyelia. A critical review.** *Childs Nerv Syst* 1988, **4**:1-8.
  29. Nyland H, Krogness KG: **Size of posterior fossa in Chiari type I malformation in adults.** *Acta Neurochir (Wien)* 1978, **40**:233-242.
  30. Schady W, Metcalfe RA, Butler P: **The incidence of craniocervical bony anomalies in the adult Chiari malformation.** *J Neurol Sci* 1987, **82**:193-203.
  31. Stovner LJ, Bergan U, Nilsen G, Sjaastad O: **Posterior cranial fossa dimensions in the Chiari I malformation: relation to pathogenesis and clinical presentation.** *Neuroradiology* 1993, **35**:113-118.
  32. Munshi I, Frim D, Reyes SR, Weir BK, Hekmatpanah J, Brown F: **Effects of posterior fossa decompression with and without duraplasty on Chiari malformation-associated hydromyelia.** *Neurosurgery* 2000, **46**:1384-1389.
  33. Nakamura N, Iwasaki Y, Hida K, Abe H, Fujioka Y, Nagashima K: **Dural band pathology in syringomyelia with Chiari type I malformation.** *Neuropathology* 2000, **20**:38-43.
  34. Arora P, Behari S, Banerji D, Chhabra DK, Jain VK: **Factors influencing the outcome in symptomatic Chiari I malformation.** *Neurol India* 2004, **52**:470-474.
  35. Limonadi FM, Selden NR: **Dura-splitting decompression of the craniocervical junction: reduced operative time, hospital stay, and cost with equivalent early outcome.** *J Neurosurg* 2004, **101**:184-188.
  36. Imae S: **Clinical evaluation on etiology and surgical outcome in syringomyelia associated with Chiari type I malformation.** *No To Shinkei* 1997, **49**:1131-1138.
  37. Alzate JC, Kothhbauer KF, Jallo GI, Epstein FJ: **Treatment of Chiari I malformation in patients with and without syringomyelia: a consecutive series of 66 cases.** *Neurosurg Focus* 2001, **11**:E3.
  38. Hida K, Iwasaki Y, Koyanagi I, Sawamura Y, Abe H: **Surgical indication and results of foramen magnum decompression versus syringosubarachnoid shunting for syringomyelia associated with Chiari I malformation.** *Neurosurgery* 1995, **37**:673-678.

Publish with **BioMed Central** and every scientist can read your work free of charge

"BioMed Central will be the most significant development for disseminating the results of biomedical research in our lifetime."

Sir Paul Nurse, Cancer Research UK

Your research papers will be:

- available free of charge to the entire biomedical community
- peer reviewed and published immediately upon acceptance
- cited in PubMed and archived on PubMed Central
- yours — you keep the copyright

Submit your manuscript here:  
[http://www.biomedcentral.com/info/publishing\\_adv.asp](http://www.biomedcentral.com/info/publishing_adv.asp)

