

**ORAL PRESENTATION****Open Access**

Non-invasive cardiac magnetic resonance and electrical myocardial imaging assessment of CRT in patients with heart failure and left bundle branch block

Fady Dawoud^{1*}, Karl Schuleri¹, Rozann Hansford¹, Kristine Evers¹, B Milan Horacek², Henry Halperin¹, Albert Lardo¹*From* 2011 SCMR/Euro CMR Joint Scientific Sessions
Nice, France. 3-6 February 2011**Introduction**

CRT is an effective treatment for patients with heart failure and intraventricular conduction delay. However, clinical non-response rates remain unacceptably high; emphasizing the need for improved selection criteria. Central to the underlying mechanism of resynchronization is the relationship between mechanical and electrical activation. The purpose of this study was to demonstrate that mechanical and electrical activation can be quantified in patients with CRT devices combining cardiovascular magnetic resonance (CMR) and electrical myocardial imaging (EMI).

Purpose

Non-invasively characterize mechanical and electrical activation patterns in patients undergoing cardiac resynchronization therapy (CRT)

Methods

Patients implanted with biventricular CRT for greater than 9 months (N=10) were mapped with 120 body surface electrodes during both intrinsic activation (device off) and CRT pacing. CMR tagging was also acquired with pacing on/off to perform strain analysis. The circumferential uniformity ratio (CURE) was computed to

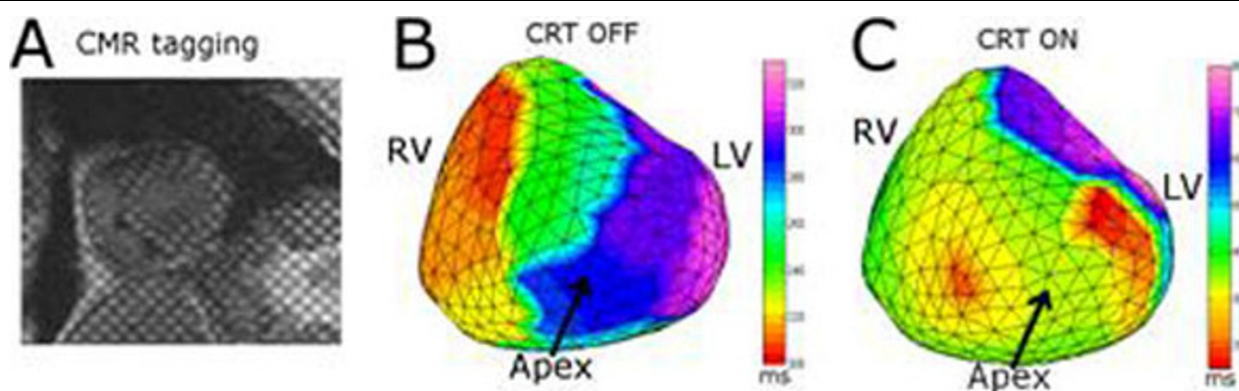

Figure 1 (A)Mid-myocardial, mid-systole short axis MRI tagging image in a patient with CRT device showing sufficient tag quality for strain analysis. (B)Reconstructed electrical activation times during intrinsic activation showing RV preceding LV activation. (C)Synchronized electrical activation of the same patient during biventricular pacing.

¹Johns Hopkins University, Baltimore, MD, USA

Full list of author information is available at the end of the article

characterize temporal-spatial mechanical dyssynchrony (value ranging from 0 to 1 where 1 represents perfect synchronous contraction). CMR images of the torso and heart were then used to reconstruct electrical epicardial activation maps using a novel EMI technique. Electrical synchrony was indexed by the mean total activation difference time (Δ MTA, negative values indicate RV activating before LV, on average). Only 2 patients underwent full analysis.

Results

CURE decreased from 0.73 to 0.51 when the device was turned off, indicating an increase in mechanical dyssynchrony. The corresponding LVEF decreased as well in on/off modes from 42% to 29%. Figure 1b and 1c show the electrical activation map of the same patient during both modes. Early RV freewall breakthrough consistent with LBBB is seen during pacing off while in the case of biventricular pacing, two areas of early activation (apical RV and basolateral LV) are seen near the tip of the device leads. Δ MTA indicated electrical dyssynchrony without biventricular pacing (-26 ms) as compared to a slight LV earlier activation (9 ms) with pacing.

Conclusions

CMR and non-invasive EMI are feasible in patients with CRT devices. This ability to quantify mechanical and electrical synchrony before and after CRT may provide insights into mechanisms of resynchronization and lead to robust dyssynchrony metrics that will identify appropriate candidates for CRT.

Author details

¹Johns Hopkins University, Baltimore, MD, USA. ²Dalhousie University, Halifax, NS, Canada.

Published: 2 February 2011

doi:10.1186/1532-429X-13-S1-O92

Cite this article as: Dawoud et al.: Non-invasive cardiac magnetic resonance and electrical myocardial imaging assessment of CRT in patients with heart failure and left bundle branch block. *Journal of Cardiovascular Magnetic Resonance* 2011 **13**(Suppl 1):O92.

Submit your next manuscript to BioMed Central and take full advantage of:

- Convenient online submission
- Thorough peer review
- No space constraints or color figure charges
- Immediate publication on acceptance
- Inclusion in PubMed, CAS, Scopus and Google Scholar
- Research which is freely available for redistribution

Submit your manuscript at
www.biomedcentral.com/submit

