



RESEARCH

Open Access

Expression and prognostic relevance of Cyclophilin A and matrix metalloproteinase 9 in esophageal squamous cell carcinoma

Yi Li^{*†}, Hui Guo[†], Danfeng Dong, Huili Wu and Enxiao Li

Abstract

Aims: To guide clinicians in selecting treatment options for esophageal squamous cell carcinoma (ESCC) patients, reliable markers predictive of clinical outcome are desirable. This study analyzed the correlation of cyclophilin A (CypA) and matrix metalloproteinase 9 (MMP9) in ESCC and their relationships to clinicopathological features and survival.

Methods: We immunohistochemically investigated 70 specimens of ESCC tissues using CypA and MMP9 antibodies. Then, the correlations between CypA and MMP9 expression and clinicopathological features and its prognostic relevance were determined.

Results: Significant correlations were only found in high level of CypA and MMP9 expression with tumor differentiation and lymph node status. Significant positive correlations were found between the expression status of CypA and that of MMP9. Overexpression of CypA and metastasis were significantly associated with shorter progression free survival times in univariate analysis. Multivariate analysis confirmed that CypA expression was an independent prognostic factor.

Conclusions: CypA might be correlated with the differentiation, and its elevated expression may be an adverse prognostic indicator for the patients of ESCC. CypA/MMP9 signal pathway may be attributed to the malignant transformation of ESCC, and attention should be paid to a possible target for therapy.

Virtual slides: The virtual slide(s) for this article can be found here: <http://www.diagnosticpathology.diagnomx.eu/vs/1166551968105508>.

Keywords: Esophageal squamous cell carcinoma, Cyclophilin A, Matrix metalloproteinase 9

Introduction

Esophageal squamous cell carcinoma (ESCC) is a highly aggressive neoplasm with geographic characters and poor prognosis. About one-half of all ESCC cases in the world occur in China [1]. Despite a myriad of improvements in both diagnostic and therapeutic techniques over the past three decades, ESCC continues to have a poor prognosis, with 5-year survival rates between 10-13% [2]. Research over the last 30 years has identified a number of genetic alterations relating to induction of ESCC. Besides, some of

them were shown to be of prognostic significance. However, further comprehensive investigations and new clues were expected. To guide clinicians in selecting treatment options for ESCC patients, reliable markers predictive of poor clinical outcome are desirable.

Cyclophilin A (CypA) was originally identified as the intracellular receptor for cyclosporin A (CsA) [3]. It is implicated in several diseases, including viral infection, cardiovascular disease, inflammatory diseases, and cancer [4-7]. The role of CypA in cancer has recently drawn attention. Various cancers, including ESCC over-expressed CypA [8-13]. Although much effort has been devoted to the function of CypA in cancer, but few research has been undertaken to evaluate the clinical value of CypA in ESCC. Matrix metalloproteinases (MMPs) are a highly regulated

* Correspondence: liyi_0712@163.com

[†]Equal contributors

Department of Oncology, First Affiliated Hospital, Medical School, Xi'an Jiaotong University, Yanta West Road No. 277, Xi'an 710061, Shaanxi Province, China

super family of zincdependent endopeptidases causally associated with the development and progression of tumors [14]. MMP9, a target gene of CypA, was revealed over-expression in ESCC [15].

In this study, we investigated whether expression levels of CypA and MMP9 have prognostic significance in ESCC. Immunohistochemical expression of CypA and MMP9 were examined in a total of 70 ESCC patients who underwent a surgical resection without any neoadjuvant treatment. We also investigated whether the expression levels of CypA correlate with that of MMP9 in this patient population and their prognostic value.

Materials and methods

Patients

ESCC patients who were confirmed by pathology were collected in the First Affiliated Hospital of Xi'an Jiaotong University from 2004 to 2009, and also received surgical treatment. After following-up visits, 70 patients who had complete clinical data were selected. None of these 70 patients received neoadjuvant therapy before operation. Patients were followed closely until December 31, 2012, and the range of the follow-up period was 1 to 25 months (median, 9.33 months). Computed tomography (CT) was performed at least every 6 months to detect recurrence. Differentiation grade, TNM stage and lymph node status were conducted according to UICC/AJCC TNM classification (seventh edition). The clinicopathological features of patients are shown in Table 1. The Institutional Ethics Committee approval for this project was obtained from Institutional Review Board of First Affiliated Hospital of Xi'an Jiaotong University.

Immunohistochemical staining

Tissue specimens were fixed in neutral buffered formalin (10% v/v formalin in water; pH 7.4) and embedded in paraffin wax. Serial sections of 4- μ m thickness were cut and mounted on charged glass slides. The monoclonal antibody against CypA (1:400; Abcam, Cambridge, UK) and MMP9 (1:800; Santa Cruz Biotechnology, CA, USA) were used respectively. The Streptavidin-Peroxidase technique (Golden Bridge International: SP-9000) was used. An irrelevant rabbit antiserum served as a negative control. Sections were counterstained with Mayer's hematoxylin.

Immunohistochemical analysis

Two pathologists who were blinded to clinical evaluated staining results independently and co-observed for a consensus when they were divergent with the method as described. Both of the percentage of positive cells and the strength of the staining were considered in the following method. 5 degree magnification visions were chose randomly under the optical microscope, the

Table 1 Clinicopathologic variables and the expression status of CypA

Variables	N	CypA		P
		Low	High	
Age				0.242
<65	48	13	35	
\geq 65	22	3	19	
Gender				0.555
Male	45	9	36	
Female	25	7	18	
Smoking				0.343
Yes (>40 pack-years)	51	10	41	
No	19	6	13	
Drink				0.580
Yes (>50 ml/day)	39	10	29	
No	31	6	25	
Differentiation				<0.01
Well + Moderate	39	16	23	
Poor	31	0	31	
TNM stage				0.123
I-II	22	8	14	
III-IV	48	8	40	
Lymph node status				0.010
Metastasis	38	4	34	
No metastasis	32	12	20	

calculation of results as followed: the percentage of positive cells in 0%-5% was counted 0; the percentage of positive cells in 5%-25% was counted 1; 26%-50% was counted 2; 51%-75% was counted 3; \geq 76% was counted 4. On the respect of staining strength, the score for tumor cells without stain is 0; straw yellow for 1; brown for 2; tan for 3. The staining index score was the sum of the items above. For the purpose of statistical analysis, the median of this series (25% of malignant cells showing a stronger intensity than adjacent non-tumor epithelium) was used as a cutoff value to distinguish tumors with a low (<25) or high (\geq 25%) level of CypA and MMP9 expression.

Statistical analysis

Statistical analysis was done using the SPSS software package (version 13.0, SPSS Institute). The association between staining index and other categorical factors potentially predictive of prognosis was analyzed using the Fisher's exact test. The Spearman's rank correlation coefficient was used for analyzing the association of MMP9 expression levels with CypA expression status. Progression-free survival (PFS) was defined as the time

from the first day of treatment to the time of disease progression. Survival curve and median survival were estimated by the Kaplan-Meier method. Their differences were verified by log-rank test. Multivariate analysis was done using the Cox proportional hazard regression analysis. Results were considered statistically significant if $P < 0.05$.

Results

Expression of CypA and MMP9 in ESCC and their relationships to clinicopathological variables

Levels of CypA and MMP9 were evaluated by immunohistochemical analysis. CypA immunoreactivity showed nuclear and cytoplasmic localization, while MMP9 was found primarily in the cytosol. Figure 1 shows representative expression patterns of CypA and MMP9 in ESCC. Both high level of CypA and MMP9 expression significantly correlated with the tumor differentiation and metastasis. However, the high level rates were not significantly correlated with gender, age, drink, smoking, and TNM stage (Tables 1 and 2).

Association of CypA expression levels with MMP9 expression status

Since CypA is one of the important transcription factors for MMP9 gene expression, we next investigated the

association of CypA expression levels with MMP9 expression status (Table 3). Of the 54 tumors containing a high level of CypA immunoreactivity, a total of 50 cases displayed a high level of MMP9 expression. We calculated the Spearman's rank correlation coefficient to evaluate the linear relationship. There was statistically significant association of CypA expression status with MMP9 expression levels ($r = 0.861, P < 0.01$).

Survival analysis

Kaplan-Meier analysis was used to calculate the impact of classic clinicopathologic features and protein expression on PFS (Table 4, Figure 2). CypA, MMP9, differentiation, and metastasis were associated with decreased survival ($P < 0.05$), whereas other clinicopathological variables were not significant. Cox regression analysis revealed a statistically significant correlation between metastasis and CypA expression and PFS ($P < 0.01$, Table 5).

Discussion

CypA, an 18-kDa cytosolic protein that is ubiquitously expressed in prokaryotes and eukaryotes, is an important component in protein folding. CypA has an activity of peptidylprolyl cis-trans isomerase, which may play important roles in protein folding, trafficking, assembly, immune-modulator and cell signaling. It displays an

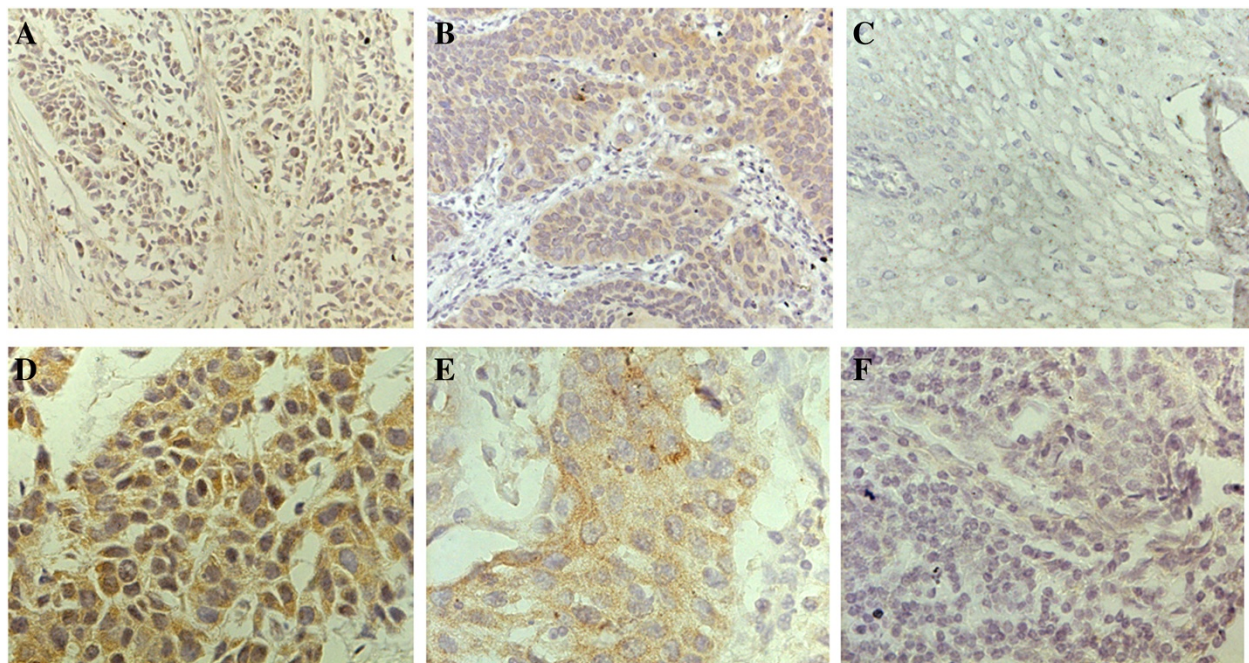

Figure 1 Immunohistochemical expression of CypA and MMP9 in esophageal squamous cell carcinoma. **A, D** Typical immunohistological features with high levels of CypA expression in esophageal squamous cell carcinoma (ESCC). The CypA staining shown nuclear and cytoplasmic localization; **B, E** Typical immunohistological features with high levels of MMP9 in ESCC. The MMP9 staining was present in the cytoplasm of tumor cells; **C, F** Negative staining in ESCC. Magnifications: **A-C** $\times 200$, **D-F** $\times 400$.

Table 2 Clinicopathologic variables and the expression status of MMP9

Variables	N	MMP9		P
		Low	High	
Age				1.000
<65	48	14	34	
≥65	22	6	16	
Gender				0.783
Male	45	12	33	
Female	25	8	17	
Smoking			0.146	0.301
Yes (>40 pack-years)	51	12	39	
No	19	8	11	
Drink				0.427
Yes (>50 ml/day)	39	13	26	
No	31	7	24	
Differentiation				0.003
Well + Moderate	39	17	22	
Poor	31	3	28	
TNM stage				0.397
I-II	22	8	12	
III-IV	48	14	36	
Lymph node status				0.016
Metastasis	38	6	32	
No metastasis	32	14	18	

unusually high expression in several cancer types and correlates with poor outcome of the patients. Overexpression of CypA was first demonstrated in hepatocellular carcinoma in 1998 [16], then a growing number of reports focus on the role of CypA in cancer. Different types of cancers, including lung cancer, colorectal cancer, pancreatic cancer, breast cancer, squamous cell carcinoma, and melanoma exhibit upregulated CypA [8-13]. Some researchers have investigated the function of CypA during tumor progression, including the stimulation of proliferation, blockade of apoptosis, regulation of metastasis, malignant transformation and drug resistant [17]. In the study of Qi et al. [12], CypA was differentially expressed between esophageal cancer cell lines and immortal cell line, which

Table 3 Association of MMP9 expression levels with CypA expression status

Variables	Total	MMP9		P	r
		Low	High		
CypA				<0.01	0.861
Low	16	16	0		
High	54	4	50		

Table 4 Univariate analysis for progression free survival

Variables	N	Progression free survival (months)		P
		Median ± SE	95% CI	
CypA				<0.01
Low	16	16.42 ± 1.16	17.08-21.76	
High	54	7.42 ± 0.60	6.24-8.59	
MMP9				<0.01
Low	20	16.332 ± 1.75	10.91-14.93	
High	50	7.70 ± 0.62	6.49-8.91	
Age				0.220
<65	48	11.47 ± 1.22	9.08-13.87	
≥65	22	9.44 ± 1.23	7.03-11.84	
Gender				0.950
Male	45	10.82 ± 1.24	8.38-13.25	
Female	25	11.30 ± 1.45	8.46-14.15	
Smoking				0.269
Yes (>40 pack-years)	51	10.06 ± 1.02	8.01-12.05	
No	19	12.35 ± 1.82	8.79-15.92	
Drink				0.406
Yes (>50 ml/day)	39	11.28 ± 1.25	8.83-13.72	
No	31	10.07 ± 11.32	7.48-12.66	
Differentiation				<0.01
Well + Moderate	39	13.33 ± 1.28	10.82-15.84	
Poor	31	7.07 ± 0.78	5.54-8.60	
TNM stage				0.295
I-II	22	12.02 ± 1.87	8.36-15.67	
III-IV	48	10.20 ± 1.02	8.20-12.19	
Lymph node				0.041
Metastasis	38	8.79 ± 1.20	6.44-11.14	
No metastasis	32	12.75 ± 1.20	10.40-15.10	

suggested that CypA may implicated in the esophageal malignant transformation processes. Even so, the expression and significance of CypA in ESCC remains incompletely understood.

Metastasis is the primary cause of morbidity and mortality in cancer patients. Stable CypA RNA-interfered breast cancer and osteosarcoma cells showed reduced migratory capacity [18]. MMPs were also associated with tumor invasion and migration [19]. MMP9 plays a pivotal role in the degradation of ECM [20]. In a micro-array results, MMP9 were found regulated by CypA. RNA interference assay also demonstrates that MMP9 were regulated by CypA in SKHep1 cells [21]. The same result was found by Qian et al. in non-small cell lung cancer [22]. Further more, increased expression of MMP9 was found in ESCC [15].



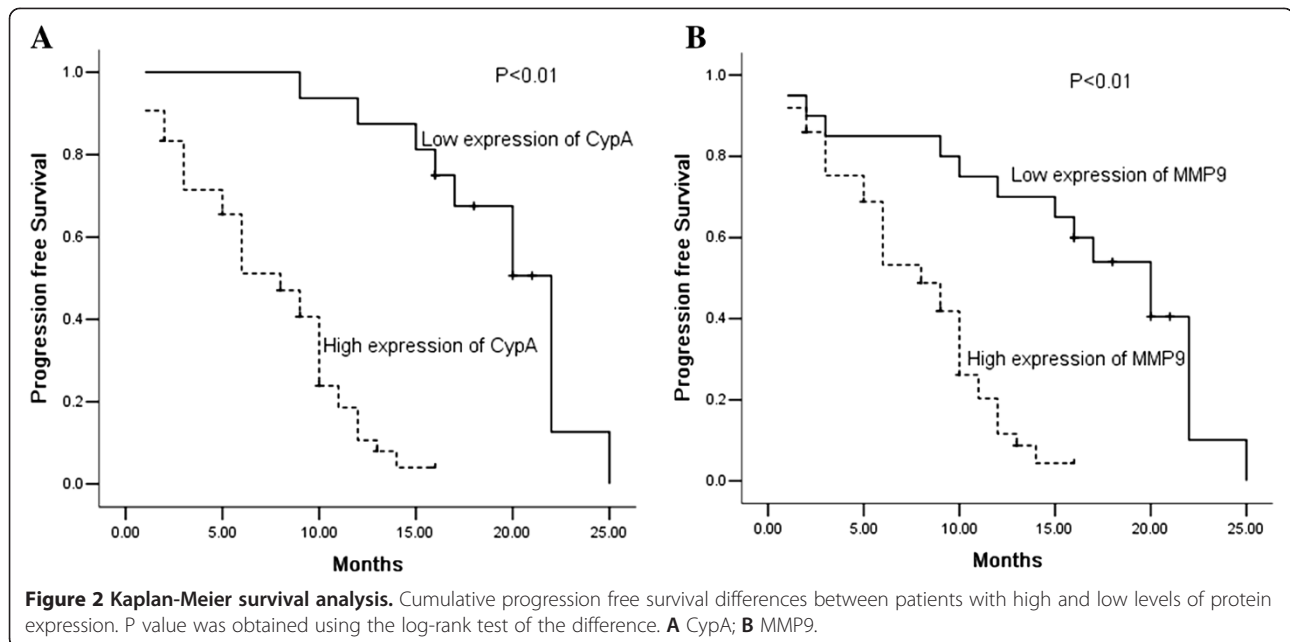

In this study, we showed that CypA and MMP9 were highly expressed in ESCC. Both high level of CypA and MMP9 expression significantly correlated with the tumor differentiation and metastasis. So, we may conclude that both CypA and MMP9 have an important role in the progression of ESCC. Next, significant positive correlations (Spearman rank correlation) were found between the expression status of CypA and that of MMP9. This means MMP9 may be one of CypA related interacting partners, suggesting that CypA may regulate the expression of MMP9. However, the exact molecular mechanisms remain to be clarified. Overall, the available data so far suggest that CypA pathway

may well be related to the genetic changes implicated in ESCC progression.

There are lots of reports about different risk factors in ESCC, including NDRG2, HSPA2, HAX-1, USP9X, and so on [23-27]. The prognostic value of MMP-9 in cancer was also investigated, but there were few reports about that of CypA [28-31]. Although it was found no prognostic significance of CypA in non-small cell lung cancer, but overexpression of CypA was associated with decreased survival in various cancers, including endometrial carcinoma, tongue squamous cell carcinoma, and renal cell carcinoma. However, the prognosis value of CypA in ESCC remains unknown. According to our results, MMP-9 failed to predict patients' prognosis, whereas CypA was shown to be an independent prognostic indicator in patients with ESCC. Take all these results into consideration, CypA might be available not only as clinical predictors, but also as targets for ESCC treatment. We will focus on both the prognostic and treatment value of CypA in future.

The current study suggested that the high expression of CypA proteins was associated with important clinicopathological parameters in ESCC. There was a significant positive correlation between the expression status of CypA and that of MMP9. Further, CypA was an important prognostic indicator in cases of ESCC. Therefore, CypA/MMP9 signal pathway may be attributed to the malignant transformation of ESCC, and attention should be paid to a possible target for therapy.

Table 5 Multivariate Cox proportional hazards analysis for progression free survival

Variables	Progression free survival		P
	HR	95% CI	
CypA			
Low vs High	26.22	4.46-154.02	<0.01
MMP9			
Low vs High	2.945	0.94-9.24	0.064
Lymph node			
No metastasis vs Metastasis	0.587	0.271-1.274	0.178
TNM stage			
I-II vs III-IV	0.657	0.319-1.353	0.255
Differentiation			
Poor vs Well + Moderate	1.939	0.819-4.59	0.132

Competing interests

The authors declare that they have no competing interests.

Authors' contributions

YL and HG constructed the manuscript. YL, HG and DD carried out immunohistochemical study. DD, HW and EL were responsible for clinical data; evaluated clinical data; formed analysis of relation between clinical data and survival data. All authors read and approval the final manuscript.

Authors' information

Yi Li, Hui Guo are co-first authors.

Received: 12 August 2013 Accepted: 6 December 2013

Published: 18 December 2013

References

1. Parkin DM, Bray FI, Devesa SS: Cancer burden in the year 2000. The global picture. *Eur J Cancer* 2001, **2001**(37 Suppl 8):S4-S66.
2. Umar S, Fleischer DE: Esophageal cancer: epidemiology, pathogenesis and prevention. *Nat Clin Pract Gastroenterol Hepatol* 2008, **5**:517-526.
3. Sherry B, Yarlett N, Strupp A, Cerami A: Identification of cyclophilin as a proinflammatory secretory product of lipopolysaccharide-activated macrophages. *Proc Natl Acad Sci U S A* 1992, **89**:3511-3515.
4. Franke EK, Yuan HE, Luban J: Specific incorporation of cyclophilin A into HIV-1 virions. *Nature* 1994, **372**:359-362.
5. Jin ZG, Melaragno MG, Liao DF, Yan C, Haendeler J, Suh YA, Lambeth JD, Berk BC: Cyclophilin A is a secreted growth factor induced by oxidative stress. *Circ Res* 2000, **87**:789-796.
6. Gwinn WM, Damsker JM, Falahati R, Okwumabua I, Kelly-Welch A, Keegan AD, Vanpouille C, Lee JJ, Dent LA, Leitenberg D, Bukrinsky MI, Constant SL: Novel approach to inhibit asthma-mediated lung inflammation using anti-CD147 intervention. *J Immunol* 2006, **177**:4870-4879.
7. Lee J, Kim SS: An overview of cyclophilins in human cancers. *J Int Med Res* 2010, **38**:1561-1574.
8. Howard BA, Zheng Z, Campa MJ, Wang MZ, Sharma A, Haura E, Herndon JE 2nd, Fitzgerald MC, Bepler G, Patz EF Jr: Translating biomarkers into clinical practice: prognostic implications of cyclophilin A and macrophage migratory inhibitory factor identified from protein expression profiles in non-small cell lung cancer. *Lung Cancer* 2004, **46**:313-323.
9. Lou J, Fatima N, Xiao Z, Stauffer S, Smythers G, Greenwald P, Ali IU: Proteomic profiling identifies cyclooxygenase-2-independent global proteomic changes by celecoxib in colorectal cancer cells. *Cancer Epidemiol Biomarkers Prev* 2006, **15**:1598-1606.
10. Li M, Zhai Q, Bharadwaj U, Wang H, Li F, Fisher WE, Chen C, Yao Q: Cyclophilin A is overexpressed in human pancreatic cancer cells and stimulates cell proliferation through CD147. *Cancer* 2006, **106**:2284-2294.
11. Hathout Y, Riordan K, Gehrman M, Fenselau C: Differential protein expression in the cytosol fraction of an MCF-7 breast cancer cell line selected for resistance toward melphalan. *J Proteome Res* 2002, **1**:435-442.
12. Qi YJ, He QY, Ma YF, Du YW, Liu GC, Li YJ, Tsao GS, Ngai SM, Chiu JF: Proteomic identification of malignant transformation-related proteins in esophageal squamous cell carcinoma. *J Cell Biochem* 2008, **104**:1625-1635.
13. Al-Ghoul M, Brück TB, Lauer-Fields JL, Asirvatham VS, Zapata C, Kerr RG, Fields GB: Comparative proteomic analysis of matched primary and metastatic melanoma cell lines. *J Proteome Res* 2008, **7**:4107-4118.
14. Shuman Moss LA, Jensen-Taubman S, Stetler-Stevenson WG: Matrix metalloproteinases: changing roles in tumor progression and metastasis. *Am J Pathol* 2012, **181**:1895-1899.
15. Samantaray S, Sharma R, Chattopadhyaya TK, Gupta SD, Ralhan R: Increased expression of MMP-2 and MMP-9 in esophageal squamous cell carcinoma. *J Cancer Res Clin Oncol* 2004, **130**:37-44.
16. Corton JC, Moreno ES, Merritt A, Bocos C, Cattley RC: Cloning genes responsive to a hepatocarcinogenic peroxisome proliferator chemical reveals novel targets of regulation. *Cancer Lett* 1998, **134**(1):61-71.
17. Obchoei S, Wongkhan S, Wongkham C, Li M, Yao Q, Chen C: Cyclophilin A: potential functions and therapeutic target for human cancer. *Med Sci Monit* 2009, **15**:RA221-RA232.
18. Calhoun CC, Lu YC, Song J, Chiu R: Knockdown endogenous CypA with siRNA in U2OS cells results in disruption of F-actin structure and alters tumor phenotype. *Mol Cell Biochem* 2009, **320**:35-43.
19. Kessenbrock K, Plaks V, Werb Z: Matrix metalloproteinases: regulators of the tumor microenvironment. *Cell* 2010, **141**:52-67.
20. Lockwood CJ, Oner C, Uz YH, Kayisli UA, Huang SJ, Buchwalder LF, Murk W, Funai EF, Schatz F: Matrix metalloproteinase 9 (MMP9) expression in preeclamptic decidua and MMP9 induction by tumor necrosis factor alpha and interleukin 1 beta in human first trimester decidual cells. *Biol Reprod* 2008, **78**(6):1064-1072.
21. Zhang M, Dai C, Zhu H, Chen S, Wu Y, Li Q, Zeng X, Wang W, Zuo J, Zhou M, Xia Z, Ji G, Saiyin H, Qin L, Yu L: Cyclophilin A promotes human hepatocellular carcinoma cell metastasis via regulation of MMP3 and MMP9. *Mol Cell Biochem* 2011, **357**:387-395.
22. Qian Z, Zhao X, Jiang M, Jia W, Zhang C, Wang Y, Li B, Yue W: Downregulation of cyclophilin A by siRNA diminishes non-small cell lung cancer cell growth and metastasis via the regulation of matrix metalloproteinase 9. *BMC Cancer* 2012, **12**:442.
23. Cao W, Yu G, Lu Q, Zhang J: Low expression of N-myc downstream-regulated gene 2 in oesophageal squamous cell carcinoma correlates with a poor prognosis. *BMC Cancer* 2013, **13**:305.
24. Zhang H, Chen W, Duan CJ, Zhang CF: Overexpression of HSPA2 is correlated with poor prognosis in esophageal squamous cell carcinoma. *World J Surg Oncol* 2013, **11**:141.
25. Li M, Tang Y, Zang W, Xuan X, Wang N, Ma Y, Wang Y, Dong Z, Zhao G: Analysis of HAX-1 gene expression in esophageal squamous cell carcinoma. *Diagn Pathol* 2013, **8**:47.
26. Peng J, Hu Q, Liu W, He X, Cui L, Chen X, Yang M, Liu H, Wei W, Liu S, Wang H: USP9X expression correlates with tumor progression and poor prognosis in esophageal squamous cell carcinoma. *Diagn Pathol* 2013, **8**:177.
27. Li Z, Zhao X, Bai S, Wang Z, Chen L, Wei Y, Huang C: Proteomics identification of cyclophilin A as a potential prognostic factor and therapeutic target in endometrial carcinoma. *Mol Cell Proteomics* 2008, **7**:1810-1823.
28. Yang J, Li A, Yang Y, Li X: Identification of cyclophilin A as a potential prognostic factor for clear-cell renal cell carcinoma by comparative proteomic analysis. *Cancer Biol Ther* 2011, **11**:535-546.
29. Huang CF, Sun ZJ, Zhao YF, Chen XM, Jia J, Zhang WF: Increased expression of peroxiredoxin 6 and cyclophilin A in squamous cell carcinoma of the tongue. *Oral Dis* 2011, **17**:328-334.
30. Peng Y, Li X, Wu M, Yang J, Liu M, Zhang W, Xiang B, Wang X, Li X, Li G, Shen S: New prognosis biomarkers identified by dynamic proteomic analysis of colorectal cancer. *Mol Biosyst* 2012, **8**:3077-3088.
31. Huang C, Sun Z, Sun Y, Chen X, Zhu X, Fan C, Liu B, Zhao Y, Zhang W: Association of increased ligand cyclophilin A and receptor CD147 with hypoxia, angiogenesis, metastasis and prognosis of tongue squamous cell carcinoma. *Histopathology* 2012, **60**:793-803.

doi:10.1186/1746-1596-8-207

Cite this article as: Li et al.: Expression and prognostic relevance of Cyclophilin A and matrix metalloproteinase 9 in esophageal squamous cell carcinoma. *Diagnostic Pathology* 2013 **8**:207.

Submit your next manuscript to BioMed Central and take full advantage of:

- Convenient online submission
- Thorough peer review
- No space constraints or color figure charges
- Immediate publication on acceptance
- Inclusion in PubMed, CAS, Scopus and Google Scholar
- Research which is freely available for redistribution

Submit your manuscript at
www.biomedcentral.com/submit

