

SHORT REPORT

Open Access



Calciophylaxis following acute renal injury: a case and literature review

Tomoko Oda, Yu Sawada*, Takashi Yamaguchi, Shun Ohmori, Daisuke Omoto, Sanehito Haruyama, Manabu Yoshioka, Etsuko Okada and Motonobu Nakamura

Abstract

Background: Calciophylaxis following acute renal failure is rare.

Findings: We report A 57-year-old male with an acute renal failure associated with necrotizing fasciitis. We also review the cases of calciophylaxis due to acute renal disorder further.

Conclusions: It should be kept in mind that calciophylaxis is observed in patient with not only chronic renal disease but also acute renal failure.

Keywords: Calciophylaxis, Acute renal injury, Literature review

Background

Calciophylaxis is a disease of cutaneous vessel calcification-induced skin ulceration (Hayashi 2013). Although the detail mechanism remains unclear, various diseases, such as a secondary hyperparathyroidism associated with chronic renal failure, are known to trigger calciophylaxis (Hayashi 2013). However, some calciophylaxis cases have also been reported during hemodialysis for acute renal failure (Honda et al. 2015; Chavel et al. 2004). Herein, we report a case of calciophylaxis caused following acute renal failure. We also review the cases of calciophylaxis for hemodialysis due to acute renal disorder further.

Case report

A 57-year-old male with an acute renal failure associated with necrotizing fasciitis underwent hemodialysis. He had no history of diabetes mellitus or heavy smoking. Six weeks after the hemodialysis, he noticed painful skin ulcers on both of his legs, which gradually enlarged without any rubbing or other outer physical stimuli. Physical examination revealed a skin ulcer covered with

black-yellowish necrotic tissue (Fig. 1a). Dorsalis pedis pulse was palpable. Radiography demonstrated calcified vessels in both legs (Fig. 1b). A skin biopsy taken from his leg demonstrated a thrombosis of vessels (Fig. 1c) with calcium depositions (Fig. 1d). Biochemical profiles showed that hyperphosphatemia (13.4 mg/dl, normal <4.6 mg/dl) with hyperparathyroidism (intact PTH level 85 pg/ml, normal <65 pg/ml). Serum level of corrected calcium was 9.0 mg/dl (normal >8.8 mg/dl). Based on these examinations, we suspected that his skin ulcer was caused by calciophylaxis due to hyperparathyroidism associated with acute renal failure or hemodialysis. After a sodium thiosulfate administration, his skin eruption and pain gradually improved.

Discussion

Although almost all cases with calciophylaxis have been described in patients with end-stage renal disease on hemodialysis, this patient exhibited calciophylaxis following hemodialysis due to acute renal failure. To clarify the detail characteristics, we review the cases of calciophylaxis associated with acute renal failure. There have been three reported cases including our case (Table 1) (Honda et al. 2015; Chavel et al. 2004). All cases underwent hemodialysis. The average duration of hemodialysis before the initial appearance of a skin ulcer was approximately

*Correspondence: long-ago@med.uoeh-u.ac.jp
Department of Dermatology, University of Occupational and Environmental Health, 1-1 Iseigaoka, Yahatanishi-ku, Kitakyushu 807-8555, Japan



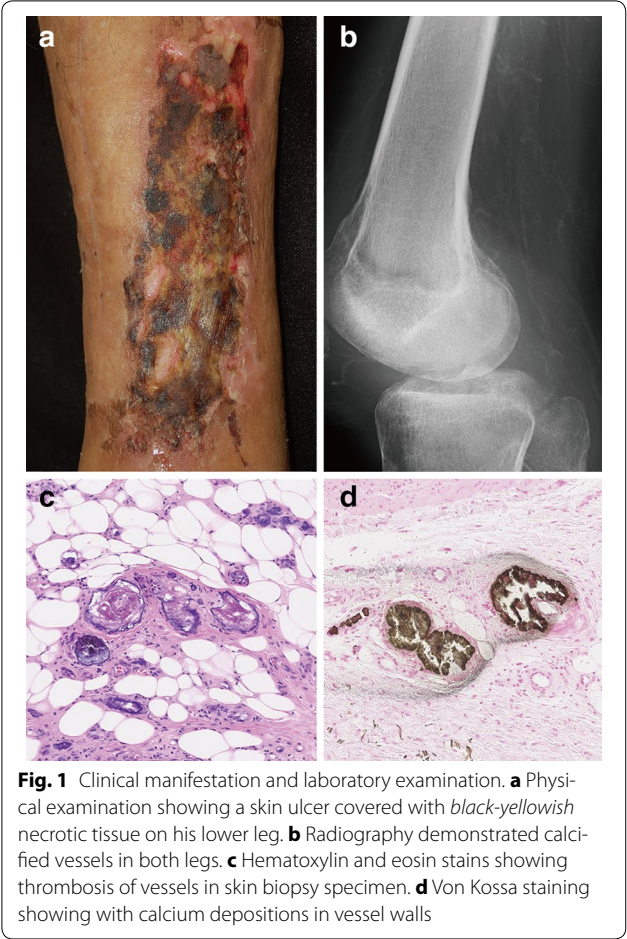

Table 1 Case reports of calciphylaxis due to acute renal failure

Author	Sex	Age	Hemodialysis	Hemodialysis duration	Treatment for calciphylaxis	Therapeutic response
Honda et al.	Female	47	+	1 month	Sodium thiosulfate Skin transplantation	Good
Chavel et al.	Male	47	+	4 weeks	Topical skin care	Poor
Our case	Male	57	+	6 weeks	Topical skin care Sodium thiosulfate	Moderate

5 weeks, which is relatively short time compared to the cases of hemodialysis for chronic renal failure. It has been known that several cases also developed hyperparathyroidism after acute renal failure without hemodialysis (Bitran 1976) because of skeletal resistance to parathyroid hormone (Massry et al. 1974). Therefore, it was speculated that the acute disturbance of homeostasis due to acute renal failure or hemodialysis might also contribute to the development of calciphylaxis due to secondary hyperparathyroidism.

Conclusions

It should be kept in mind that calciphylaxis is observed in patient with not only chronic renal disease but also acute renal failure. Because of limited number of cases, further investigation is necessary to clarify the detail mechanism of calciphylaxis due to acute renal failure.

Authors' contributions

TO, YS, SO, DO, SH, MY, EO, and TY performed her skin eruption. TO and YS described this manuscript. MN organized and described this manuscript. All authors read and approved the final manuscript.

Competing interests

The authors declare that they have no competing interests.

Ethics approval and consent to participate

Consent to publish has been obtained from the participant to report individual patient data.

Received: 6 June 2016 Accepted: 1 July 2016

Published online: 11 July 2016

References

Bitran JD (1976) Secondary hyperparathyroidism in acute renal failure from rhabdomyolysis. *Ann Intern Med* 85(5):679

Chavel SM, Taraszka KS, Schaffer JV, Lazova R, Schechner JS (2004) Calciphylaxis associated with acute, reversible renal failure in the setting of alcoholic cirrhosis. *J Am Acad Dermatol* 50(5 Suppl):S125–S128

Hayashi M (2013) Calciphylaxis: diagnosis and clinical features. *Clin Exp Nephrol* 17(4):498–503

Honda Y, Endo Y, Tanizaki H, Fujisawa A, Kitoh A, Miyachi Y et al (2015) Calciphylaxis associated with acute renal failure in multicentric Castleman's disease. *Eur J Dermatol* 25(5):497–499

Massry SG, Arief AI, Coburn JW, Palmieri G, Kleeman CR (1974) Divalent ion metabolism in patients with acute renal failure: studies on the mechanism of hypocalcemia. *Kidney Int* 5(6):437–445