RESEARCH ARTICLE

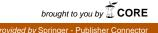



Open Access

Functional aspects of silent ureteral stones investigated with MAG-3 renal scintigraphy

Florian Wimpissinger^{1*}, Christopher Springer¹, Amir Kurtaran², Walter Stackl¹ and Christian Türk¹

Abstract

Background: To investigate functional aspects of silent ureteral stones with special focus on obstruction and its relationship to renal anatomy. The present study is the first investigation of renal excretory function in patients with silent ureteral stones.

Methods: Patients with primarily asymptomatic ureteral stones underwent a mercapto-acetyltriglycine (MAG-3) renal scintigraphy prior to treatment, in addition to anatomic evaluation of renal units and serum creatinine levels. The primary outcome measure was the presence or absence of obstruction. Secondary outcome measures were kidney anatomy, grade of hydronephrosis, location of stones, stone size, and serum creatinine levels.

Results: During a ten-year period, 14 patients (median age 52.6 years; range 37.3 to 80.7 years) were included in the study. The relative frequency of primarily asymptomatic ureteral stones among all patients treated for ureteral stones in the study period was 0.7%. Eleven renal units showed some degree of hydronephrosis while 3 kidneys were not dilated. On the MAG-3 scan, 7 patients had an obstruction of the ureter, 5 had no obstruction, and 2 had dysfunction of the kidney. A statistically significant correlation was established between the grade of obstruction and stone size (p = 0.02).

Conclusions: At the time of presentation, only 64.3% of the patients revealed an obstruction in the stone-bearing renal unit. The degree of hydronephrosis and renal function were very diverse in this subgroup of patients with ureteral stones. The onset of ureterolithiasis and the chronological sequence of obstruction remain unclear in patients who have never experienced symptoms due to their stones.

Keywords: Mercaptoacetyltriglycine, Scintigraphy, Stone disease, Urolithiasis, Ureter, Asymptomatic, Obstruction

Background

Nephrolithiasis is a common disease with a lifetime incidence of approximately 15%; prevalence and incidence rates are on the increase throughout the world [1-3].

At initial presentation, urinary stones may be associated with symptoms (pain, infection, hematuria), or remain asymptomatic as well as undetectable on radiologic studies of the urinary tract [4-6]. Asymptomatic stones are typically found in the collecting system of the kidney. Primarily asymptomatic (or silent) stones in the ureter have been investigated recently and constitute a very rare sub-category of nephrolithiasis [7,8]. The reasons why ureteral stones remain silent are not clear.

* Correspondence: Florian.Wimpissinger@gmx.at

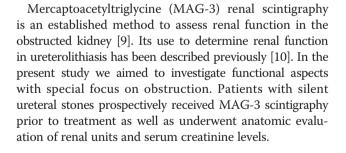

Methods

Patients

During a nine-year period, patients with asymptomatic (silent) ureteral stones were selected prospectively from all nephrolithiasis patients reporting at a urologic stone center. Inclusion criteria were ureteral stones diagnosed randomly, that had caused no symptoms. Exclusion criteria were



© 2014 Wimpissinger et al.; licensee BioMed Central Ltd. This is an Open Access article distributed under the terms of the Creative Commons Attribution License (http://creativecommons.org/licenses/by/2.0), which permits unrestricted use, distribution, and reproduction in any medium, provided the original work is properly cited. The Creative Commons Public Domain Dedication waiver (http://creativecommons.org/publicdomain/zero/1.0/) applies to the data made available in this article, unless otherwise stated.

¹Department of Urology, Rudolfstiftung Hospital Vienna, Juchgasse 25, 1030 Vienna, Austria

Full list of author information is available at the end of the article

symptoms related to ureteral stones, including chronic pain, colic, gross hematuria, or urinary tract infection. The study protocol was approved by the ethics committee of The City of Vienna (Wiener Krankenanstaltenverbund). All patients signed informed consent according to the study protocol.

Outcome measures

The primary outcome measure was the presence or absence of obstruction on MAG-3 renal scintigraphy in patients with silent ureteral stones. Secondary outcome measures were the morphology of the kidney and the collecting system, location of stones (proximal, mid, distal ureter), stone size, and serum creatinine levels.

Statistical analysis

Spearman's rank correlation coefficient was used to assess relationships between the grade of obstruction and the grade of hydronephrosis, serum creatinine levels, stone size, and stone location [11].

Results

Between 2004 and 2013, 14 patients with silent ureteral stones were included in the study. Among 2012 patients treated for ureterolithiasis during the study period, the frequency of silent ureteral stones was 0.7%. The median age of the 14 patients was 52.6 years (range, 37.3 to 80.7 years). Characteristics of patients and stones are summarized in Table 1. The morphology of the renal collecting system, MAG-3 renal scintigraphy, and laboratory parameters are shown in Table 2.

Relationships between outcome parameters assessed with Spearman's rank correlation coefficient are given in Table 3.

| Table | 1 | Patients | and | stones |
|-------|---|----------|-----|--------|
|-------|---|----------|-----|--------|

| Patients | n = 14 |
|-------------------|------------|
| Females:males | 2:12 |
| Age (years) | |
| Median | 52.6 ±13.6 |
| Range | 37.3-80.7 |
| Stone location | |
| Proximal ureter | 9 |
| Mid ureter | 0 |
| Distal ureter | 5 |
| Left:right | 9:5 |
| Stone size (mm) | |
| Median | 10.0 ±6.3 |
| Range | 5-25 |
| Hydronephrosis | 11 (78.6%) |
| Renal parenchymal | |
| Reduction | 2 (14.3%) |
| | |

A significant correlation was established between stone size and the degree of obstruction (rho = 0.61, p = 0.02). No statistically significant correlations were observed between the degree of obstruction on the MAG-3 scan and the degree of hydronephrosis (p = 0.84), serum creatinine levels (p = 0.18), and stone location (p = 0.79).

Discussion

Silent ureteral stones are an interesting phenomenon and have been reported only in two publications thus far [7,8]. Before the first description of silent ureteral stones established as a primary diagnosis, asymptomatic ureteral calculi had been studied as residual fragments following the treatment of (primarily symptomatic) ureteral stones [12,13].

The aim of the present study was to identify patients with the primary diagnosis of silent ureteral stones, and investigate excretory function and the morphology of the affected renal units in order to determine why the stones caused no symptoms. MAG-3 scans were used to study excretory function and the grade of obstruction prior to stone treatment [9]. Interestingly, the population of 14 patients with silent ureteral stones exhibited different types of obstruction, grades of hydronephrosis, stone sizes, and kidney function. According to these findings, the absence of symptoms related to a ureteral stone does not mean that the respective renal units are not obstructed. Furthermore, the absence of symptoms is not correlated with the grade of hydronephrosis or kidney function.

The high variability of renal obstruction and impairment of function in this subgroup of patients with silent ureteral stones is well correlated with studies concerning primarily symptomatic ureteral stones [14].

In contrast to silent ureteral stones, Kelleher et al. found a clear correlation between stone size (>5 mm), the presence of obstruction, and impairment of renal function in acute calculus obstruction [15]. In another study of acute obstructive urinary calculi, Gandolpho et al. established a significant association between renal impairment and stone size (1.1 to 2.0 cm) in nearly 70% of patients [16].

Sfakianakis et al. found an acute obstruction in 56.5% of patients presenting with renal colic on MAG-3 scans in the emergency setting [10]. Thus, pain is obviously not directly related with obstruction.

Irving et al. studied renal function on the basis of MAG-3 scans in 54 patients with symptomatic ureteral calculi measuring > 4 mm in size; the stones had been treated conservatively [17]. Irving et al. found that 28% of their patients had "silent loss of function" during follow-up, as established on follow-up scans. In this respect, primarily asymptomatic ureteral stones may be regarded as a form of "chronic obstruction."

Biancani et al. were the first to study physiologic changes caused by chronic obstruction in an animal model in 1976 [18]. Acute obstruction of the ureter led to a rapid increase

| | | | | Renal morphology | | | MAG-3 scan | | |
|-------------|-----|------|------------|------------------|------------|---------|--------------|-------------|-----------------------|
| | | | Stone size | Hydronephrosis | Parenchyma | sCr | Function | | |
| Patient No. | Sex | Age | (mm) | (grade 1–4) | | (mg/dL) | (stone side) | Obstruction | Comments |
| 1 | М | 57,2 | 17 | 3 | Normal | 1,13 | 45% | Minimal | |
| 2 | М | 40,9 | 15 | 3 | Normal | 1,00 | 38% | No | |
| 3 | М | 43,5 | 10 | 2 | Normal | 1,15 | 41% | Moderate | |
| 4 | М | 58,9 | 8 | 3 | Normal | 0,70 | 45% | Minimal | |
| 5 | М | 40,2 | 7 | 3 | Normal | 1,10 | 47% | No | |
| 6 | М | 80,7 | 10 | no | Normal | 1,14 | 48% | No | |
| 7 | М | 47,8 | 25 | 3 | Reduced | 1,00 | 27% | Moderate | |
| 8 | М | 42,1 | 20 | 2 | Normal | 1,30 | 21% | n.a. | No excretory function |
| 9 | М | 68,4 | 10 | no | Normal | 1,00 | 61% | Severe | |
| 10 | М | 54,4 | 5 | no | Normal | 1,11 | 49% | No | |
| 11 | М | 80,3 | 10 | 2 | Normal | 3,20 | 64% | Moderate | |
| 12 | М | 37,3 | 15 | 3 | Reduced | 1,20 | 0% | n.a. | No excretory function |
| 13 | F | 58,5 | 7 | 2 | Normal | 0,7 | 48% | Minimal | |
| 14 | F | 50,7 | 25 | 2 | Normal | 0,64 | 33% | Moderate | |

Table 2 Renal morphology and function/obstruction

in intraluminal pressure and dilation of the diameter of the ureter. Subsequently intraluminal pressure declined, whereas deformation of the urinary tract persisted. Primarily silent ureteral stones are found in a very diverse patient population. At the time of presentation, renal units may be obstructed or not; hydronephrosis may be present or not; and renal function may be impaired or not. In patients with just two dysfunctional renal units at the time of presentation, obstruction appears to diminish to some degree in most cases.

Most recently, Marchini et al. were the second group of scientists who studied primarily silent ureteral stones [8]. In a highly selected cohort of 506 patients with ureteral

Table 3 Correlation of grade of obstruction with grade of hydronephrosis, stone size, serum creatinine level, and stone location (Spearman rank correlation coefficient)

| | Grade of obstruction (MAG-3) |
|-------------------------|------------------------------|
| Grade of hydronephrosis | |
| Correlation coefficient | 0.06 |
| P value | 0.84 |
| Stone size | |
| Correlation coefficient | 0.61 |
| P value | 0.02 |
| Serum creatinine level | |
| Correlation coefficient | 0.38 |
| P value | 0.18 |
| Stone location | |
| Correlation coefficient | 0.08 |
| P value | 0.79 |

calculi, silent stones were found in 5.3% (27 patients). The study was focused on preservation of kidney function. Patients were investigated with DMSA scans after treatment of the stones. In nine of the 27 patients, DMSA scans were performed before and after treatment. The authors found impaired kidney function in patients with silent ureteral stones; mean postoperative function on the DMSA scan was 31%. DMSA scans and serum creatinine levels revealed no difference in kidney function before and after treatment.

With regard to secondary signs of obstruction on ultrasound, IVU, or CT and actual obstruction on renal scintigraphy, German et al. showed that morphological changes are not directly correlated with the degree of obstruction – even in patients with renal colic [19]. Only 34% of patients with anatomical signs of obstruction had complete obstruction on renal scintigraphy, whereas 24% of patients with renal colic had partial obstruction and no anatomical signs of obstruction on CT. These findings concur with those obtained in the present study: presumably chronic silent ureteral stones are associated with different degrees of hydronephrosis, renal function, and degree of obstruction on MAG-3 scans.

Eisner et al. found that stones located in the proximal ureter were associated with a greater degree of ureteral dilation compared to those located in the distal ureter [20]. In the present study focused of silent ureteral stones, the degree of hydronephrosis was also higher in proximal ureteral stones (88% hydronephrosis in proximal stones versus 60% in distal stones); however, this finding was not statistically significant. The only parameter that correlated with the grade of obstruction was stone size (p = 0.02). This relationship was first reported by Kelleher et al. in

symptomatic obstruction [15]. Furthermore, stone size has been established as an important factor in the planning and outcome of treatment [21,22].

In conclusion, silent ureteral stones are clinically relevant. Silent obstruction may lead to irreversible renal function impairment [12].

Limitations

The major limitation of the present study is the relatively small number of investigated patients. Ureteral stones with no symptoms constitute a rare subgroup of the nephrolithiasis population – even in high-volume stone centers [7]. Larger samples of patients will be needed to obtain statistically significant results. On the other hand, patients with silent ureteral stones might just be an entirely heterogeneous group with different outcomes, depending on the degree and duration of obstruction.

Examination of kidney function and obstruction in patients with silent ureteral stones represents a snapshot of renal units at the time of presentation. As these patients have never experienced subjective symptoms, the chronological history of stone passage or formation – and its impact on excretory function of the kidney over time – cannot be studied at the time of presentation.

Conclusion

The present study is the first investigation of functional aspects of silent ureteral stones emphasizing on the presence and grade of obstruction seen on MAG-3 renal scintigraphy. In conjunction with two previous studies on this topic – one focusing on patient characteristics and the other examining kidney function after stone treatment – the natural history of silent ureteral stones may be summed up in two distinct characteristics:

- 1) Asymptomatic onset of obstruction,
- 2) Chronic persistence of the stone in the ureter with different degrees of obstruction, morphological changes in the ureter and kidney, and deterioration of renal function.

Silent onset of obstruction appears to be the only event that distinguishes these patients from those with acute symptomatic ureteral calculi. Treatment of silent ureteral stones and evaluation of kidney function are mandatory in all of these cases.

Abbreviations

MAG-3: Mercapto-acetyltriglycine; DMSA: Dimercaptosuccinic adic; IVU: Intravenous urography; CT: Computed tomography.

Competing interests

All authors of this manuscript declare that they have no competing interest with regard to the data and discussion of the data published in this manuscript.

Authors' contributions

F.W. Study design, inclusion of patients, data collection analysis and interpretation of data, manuscript drafting. C.S. inclusion of patients, manuscript revision. A.K. inclusion of patients, diagnostics (MAG-3 scans), manuscript revision. C.T. inclusion of patients, data acqisition, manuscript revision. W.S. inclusion of patients, manuscript revision. All authors read and approved the final manuscript.

Author details

¹Department of Urology, Rudolfstiftung Hospital Vienna, Juchgasse 25, 1030 Vienna, Austria. ²Department of Nuclear Medicine, Rudolfstiftung Hospital Vienna, Juchgasse 25, 1030 Vienna, Austria.

Received: 16 October 2013 Accepted: 3 January 2014 Published: 7 January 2014

References

- Romero V, Akpinar H, Assimos DG: Kidney stones: a global picture of prevalence, incidence, and associated risk factors. *Rev Urol* 2010, 12(2–3):e86–e96.
- Hesse A, Brandle E, Wilbert D, Kohrmann KU, Alken P: Study on the prevalence and incidence of urolithiasis in Germany comparing the years 1979 vs. 2000. Eur Urol 2003, 44(6):709–713.
- 3. Trinchieri A, Coppi F, Montanari E, Del Nero A, Zanetti G, Pisani E: Increase in the prevalence of symptomatic upper urinary tract stones during the last ten years. *Eur Urol* 2000, **37**(1):23–25.
- 4. Glowacki LS, Beecroft ML, Cook RJ, Pahl D, Churchill DN: The natural history of asymptomatic urolithiasis. J Urol 1992, 147(2):319–321.
- Inci K, Sahin A, Islamoglu E, Eren MT, Bakkaloglu M, Ozen H: Prospective long-term followup of patients with asymptomatic lower pole caliceal stones. J Urol 2007, 177(6):2189–2192.
- Teichman JM: Clinical practice. Acute renal colic from ureteral calculus. New Engl J Med 2004, 350(7):684–693.
- Wimpissinger F, Turk C, Kheyfets O, Stackl W: The silence of the stones: asymptomatic ureteral calculi. J Urol 2007, 178(4 Pt 1):1341–1344. discussion 1344.
- Marchini GS, Vicentini FC, Mazzucchi E, Brito A, Ebaid G, Srougi M: Silent ureteral stones: impact on kidney function-can treatment of silent ureteral stones preserve kidney function? Urology 2012, 79(2):304–308.
- Itoh K: 99mTc-MAG3: review of pharmacokinetics, clinical application to renal diseases and quantification of renal function. *Ann Nucl Med* 2001, 15(3):179–190.
- Sfakianakis GN, Cohen DJ, Braunstein RH, Leveillee RJ, Lerner I, Bird VG, Sfakianakis E, Georgiou MF, Block NL, Lynne CM: MAG3-F0 scintigraphy in decision making for emergency intervention in renal colic after helical CT positive for a urolith. J Nucl Med : Official Publication, Society of Nuclear Medicine 2000, 41(11):1813–1822.
- Spearman Rank Correlation (v1.0.1), Office for Research Development and Education. http://www.wessa.net/rwasp_spearman.wasp/ [http://www.wessa.net/rwasp_spearman.wasp/].
- Mahmoud AH, Elgazzar AH, Nilsson TE, Abdel-Dayem HM: Silent obstruction after extracorporeal piezoelectric lithotripsy. *Clin Nucl Med* 1991, 16(3):162–164.
- Sells H, Kabala J, Persad RA, Sibley GN: Investigation of upper tracts after resolution of symptoms due to ureteric calculi. Eur Urol 2001, 39(3):250–252.
- Andren-Sandberg A: Permanent impairment of renal function demonstrated by renographic follow-up in ureterolithiasis. Scand J Urol Nephrol 1983, 17(1):81–84.
- Kelleher JP, Plail RO, Dave SM, Cunningham DA, Snell ME, Witherow RO: Sequential renography in acute urinary tract obstruction due to stone disease. Br J Urol 1991, 67(2):125–128.
- Gandolpho L, Sevillano M, Barbieri A, Ajzen S, Schor N, Ortiz V, Heilberg IP: Scintigraphy and Doppler ultrasonography for the evaluation of obstructive urinary calculi. Braz J Med Biol Res = Revista brasileira de pesquisas medicas e biologicas / Sociedade Brasileira de Biofisica [et al.] 2001, 34(6):745–751.
- Irving SO, Calleja R, Lee F, Bullock KN, Wraight P, Doble A: Is the conservative management of ureteric calculi of > 4 mm safe? *BJU International* 2000, 85(6):637–640.
- Biancani P, Zabinski MP, Weiss RM: Time course of ureteral changes with obstruction. Am J Physiol 1976, 231(2):393–398.

- German I, Lantsberg S, Crystal P, Assali M, Rachinsky I, Kaneti J, Neulander E: Non contrast computerized tomography and dynamic renal scintigraphy in the evaluation of patients with renal colic: are both necessary? *Eur Urol* 2002, 42(2):188–191.
- Eisner BH, Pedro R, Namasivayam S, Kambadakone A, Sahani DV, Dretler SP, Monga M: Differences in stone size and ureteral dilation between obstructing proximal and distal ureteral calculi. Urology 2008, 72(3):517–520.
- Preminger GM, Vieweg J, Leder RA, Nelson RC: Urolithiasis: detection and management with unenhanced spiral CT–a urologic perspective. *Radiology* 1998, 207(2):308–309.
- Takahashi N, Kawashima A, Ernst RD, Boridy IC, Goldman SM, Benson GS, Sandler CM: Ureterolithiasis: can clinical outcome be predicted with unenhanced helical CT? *Radiology* 1998, 208(1):97–102.

doi:10.1186/1471-2490-14-3

Cite this article as: Wimpissinger *et al.*: **Functional aspects of silent ureteral stones investigated with MAG-3 renal scintigraphy**. *BMC Urology* 2014 **14**:3.

Submit your next manuscript to BioMed Central and take full advantage of:

- Convenient online submission
- Thorough peer review
- No space constraints or color figure charges
- Immediate publication on acceptance
- Inclusion in PubMed, CAS, Scopus and Google Scholar

BioMed Central

(

• Research which is freely available for redistribution

Submit your manuscript at www.biomedcentral.com/submit