



## CASE REPORT

## Open Access

# Primary solitary fibrous tumors of liver: a case report and literature review

Qiang Liu<sup>1</sup>, Jing Liu<sup>1\*</sup>, Wenyong Chen<sup>1</sup>, Shunbao Mao<sup>1</sup> and Yihe Guo<sup>2</sup>

**Abstract:** A 42-year-old male presented right upper abdomen pain for more than 6 days, which misdiagnose calculus of intrahepatic duct and acute cholecystitis. An approximately 1.5 cm x 1.0 cm x 1.0 cm nodule was found and resected in left lateral lobe of hepatic. Pathological examination showed spindle cell and fibroblast-like cells within the collagenous stroma. Immunohistochemically, these spindle tumor cells showed diffuse Vim and Bcl-2 positive reactivity, but S-100 protein and HMB45 were negative. The post-operative course was uneventful. Solitary fibrous tumors of the liver, although rare, should be differentiated from mesenchymal lesions of the liver.

**Virtual slide:** The virtual slide(s) for this article can be found here: <http://www.diagnosticpathology.diagnomx.eu/vs/4214341041091088>.

**Keywords:** Solitary fibrous tumors, Liver, Pathology

## Introduction

Solitary fibrous tumors (SFTs) was first differentiated from mesothelioma by Klemperer and Rabin in 1931 [1], which is an uncommon neoplasm of mesenchymal origin that primarily affects the pleura and mediastinum. SFTs may occur elsewhere in the body including respiratory tract, peritoneum or mesentery, eyes, breasts and central nervous system and other soft tissues. While liver parenchyma is a rare location of SFT, with only 42 cases reported in the literature. Preoperative diagnosis for primary SFTs of liver is difficult because of atypical symptom, and it mainly depends on postoperative pathological examination. Because four malignant transformation or metastasis cases has been reported, the best surgical treatment is a complete resection including the edge of the tumor, and Long-term follow-up is recommended. We herein report a case of primary solitary fibrous tumor of liver and review the previous reported cases, then discuss the possible differential diagnosis.

## Case report

A 42-year-old male was admitted to the Department of General Surgery with right upper abdomen pain for more than 6 days. There was no history of vomiting,

fever, chill, jaundice and gastrointestinal bleeding. He denied any history of surgery, blood transfusion, alcohol abuse or medication. His vital signs (heart rate, blood pressure, respiratory rate and body temperature) were stable. Physical examination was unremarkable except Murphy(+). Laboratory data were normal, except the white blood cell (WBC) count was  $13.79 \times 10^9$ . Ultrasonography (US) revealed calculus of intrahepatic duct (Figure 1). Magnetic resonance cholangiopancreatography (MRCP) revealed Gallbladder calculi, cholecystitis and calculus of intrahepatic duct (Figure 2). Based on the above examinations, the preoperative diagnosis of calculus of intrahepatic duct and acute cholecystitis was given.

At laparotomy, the gallbladder was slightly swollen and high tension, which is 10 cm x 6 cm x 3 cm, especially gall bladder wall. An approximately 1.5 cm x 1.0 cm x 1.0 cm nodule was found in left lateral lobe of hepatic (Figure 3), so resection of the gallbladder and left lateral lobe of hepatic was performed. Pathological examination of the resected specimen showed spindle cell and fibroblast-like cells within the collagenous stroma (Figures 4 and 5). Moreover, A clear demarcation was found between the tumor edge area and normal liver tissue (Figure 6), and the distribution of typical blood vessel in the normal liver tissue (Figure 7). Immunohistochemically, these spindle tumor cells showed diffuse CD34 and Bcl-2 positive reactivity (Figures 8 and 9), S-100 protein and HMB45 were negative, Masson colouration

\* Correspondence: [jingliu175@hotmail.com](mailto:jingliu175@hotmail.com)

<sup>1</sup>Department of General Surgery, The 175th Hospital PLA (Affiliated Dongnan Hospital of Xiamen University), NO. 269, Zhanghua Middle Road, Zhangzhou 363000, Fujian Province, China

Full list of author information is available at the end of the article



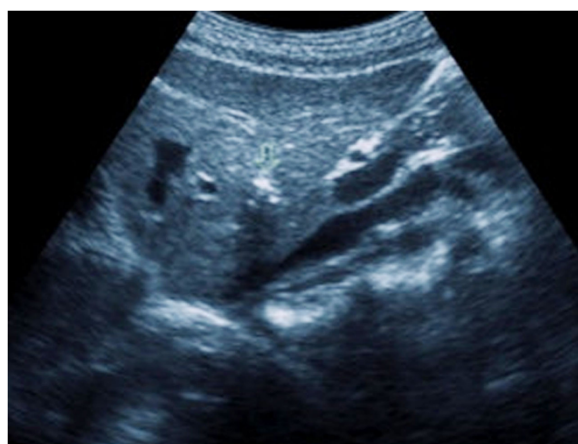

**Figure 1** Ultrasonography (US) revealed calculus of intrahepatic duct.



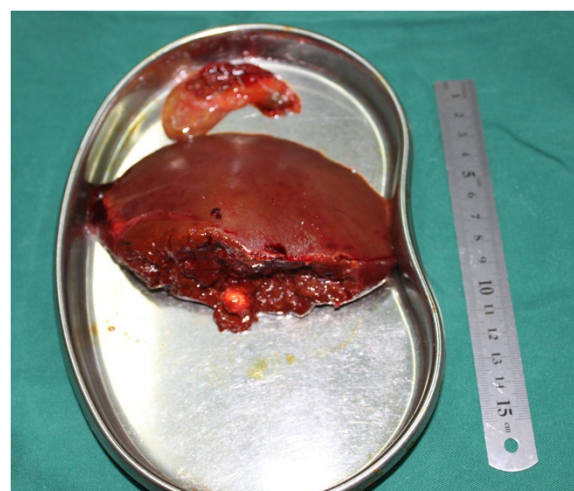

**Figure 3** Gross appearance of the resected specimen, which measured 1.5 cm × 1.0 cm × 1.0 cm in left lateral lobe of hepatic.

disclosed lots of collagenous fiber. Postoperative course was uneventful, with hospital discharge at the eleventh day. Although recurrence and metastasis was not seen, we will pay attention to long-term follow-up.

## Discussion

Solitary fibrous tumors (SFTs) is an uncommon neoplasm of mesenchymal origin that primarily affects the pleura and mediastinum. SFTs may occur elsewhere in the body including respiratory tract, peritoneum or mesentery, eyes, breasts and central nervous system and other soft tissues. There are only 42 reported cases of SFTs originating from the liver [2-35], and four of them were malignant (Tables 1 and 2) [32-35].

SFTs is a form of borderline tumors, without potential predisposing factors. SFT of the liver is more common in women (26 cases were female in 42 patients), and typically affects middle-aged adults (mean age 52, range 16–84) and it slowly grows with the performance of local asymptomatic or abdominal pain, but occasional cases have presented with hypoglycaemia. The corresponding clinical symptoms appearance only when the tumor grows to a certain size, or when vital structures are involved. Although there are no definitive criteria of malignancy for SFT, About 10% SFTs are malignant or potentially malignant. The current World Health Organization (WHO) classification criteria of soft tissue tumors is used to identify malignant SFT, these criteria include a large tumor size (more than 5 or 10 cm), a

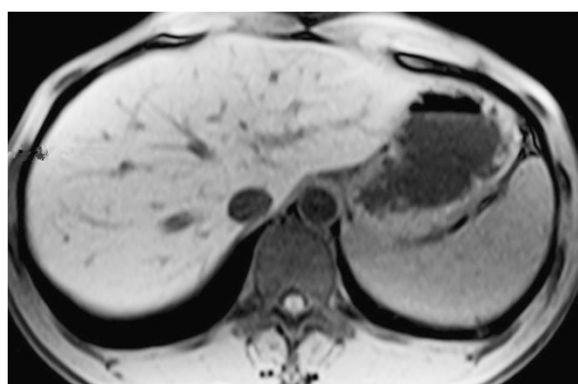

**Figure 2** Magnetic resonance cholangiopancreatography (MRCP) revealed Gallbladder calculi and cholecystitis and calculus of intrahepatic duct.

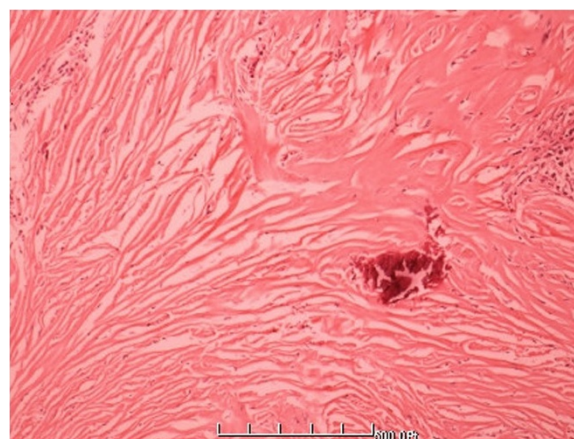

**Figure 4** Histologic features of the lesion showed the tumor was composed of small spindle cells, variably admixed with fiber texture (HE × 100).





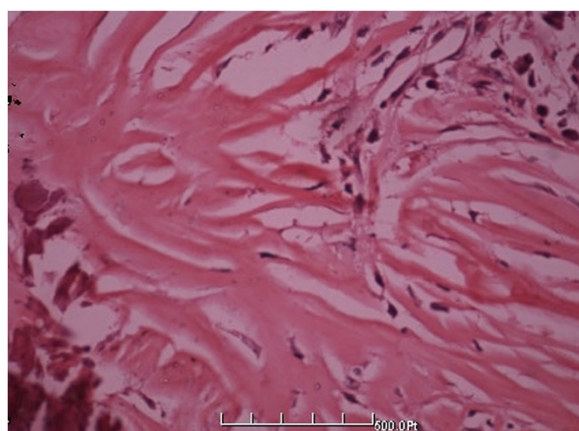

**Figure 5** Higher magnification showing fiber texture and spindle cells list storiform (HE × 400).



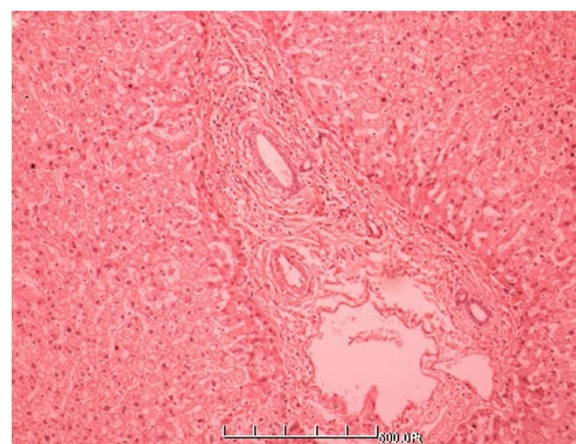

**Figure 7** The distribution of typical blood vessel in the normal liver tissue (HE × 200).

sessile lesion, infiltrative margins, hypercellularity, nuclear pleomorphism, an area of tissue necrosis or hemorrhage and an increased mitotic index (more than 4 mitoses in 10 HPFs) [35]. The patient suffered right upper abdominal pain because of calculus of intrahepatic duct, Gallbladder calculi, cholecystitis, and a nodule was found in left lateral lobe of hepatic at laparotomy, which led to the misdiagnose of calculus of intrahepatic duct causing it. We resected the gallbladder and placeholder nodules, postoperative pathology diagnosed resected specimen as the occupying nodules solitary fibrous tumor.

Iconography examinations neither specifically diagnose SFTs nor identify the character of it, benign or malignant. Generally speaking, if CT images show limit isolated hyper vascular abnormal parceled tissue, we will suspected the possibility of SFTs. The SFTs present low signal in MRI scans because of mature fibrous

tissue T2WI in tumor [36]. In order to confirm the diagnosis and assessment before operative, some scholars have suggested percutaneous liver biopsy guided by radiation. However, because this invasive procedures are only conducted on tumor biopsy or part of the edge specimens, if the tumor proliferates, it may be missed or misdiagnosed. In addition, due to its unclear nature, this procedure may cause the risk of tumors growing along the puncture path [37]. Therefore, for the diagnosis and assessment of SFTs, percutaneous liver biopsy is not recommended.

Although imaging examination will certainly help for SFTs, but diagnosis of SFTs mostly depend on postoperative pathological histological features and immunohistochemical evaluation. General histological observation can find that bland spindle cells arranged in a “patternless” pattern, with alternating hypocellular and hypercellular areas, interspersed with thick, “keloidal”



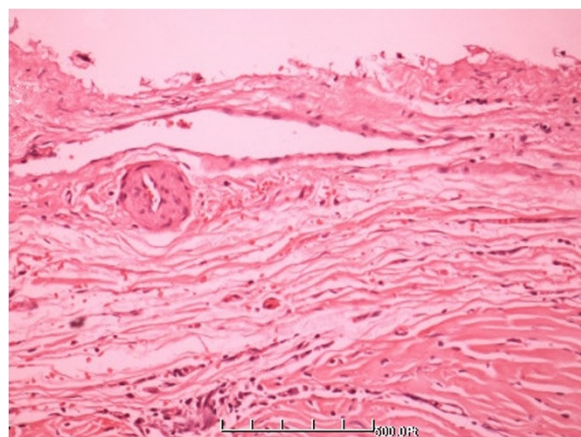

**Figure 6** A clear demarcation between the tumor edge area and normal liver tissue (HE × 200).



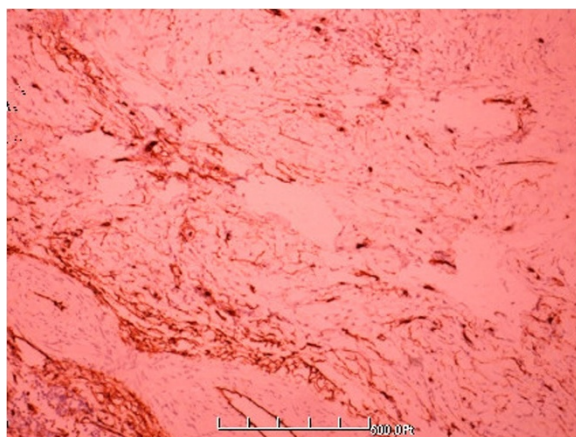

**Figure 8** Tumor cells showing diffuse immunohistochemical positivity for CD-34.



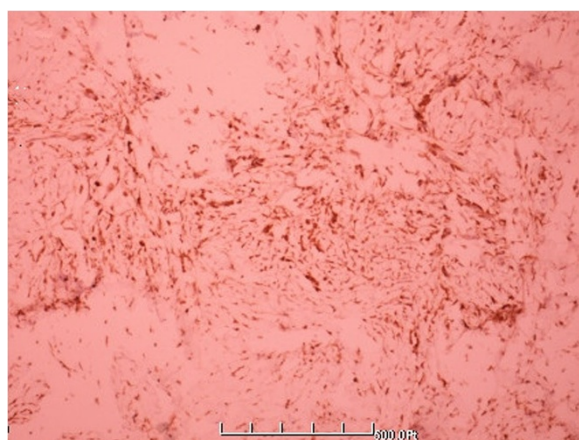

**Figure 9** Tumor cells showing diffuse immunohistochemical positivity for Bcl-2.

collagen bundles. A haemangiopericytoma-like vascular pattern is a common feature. Typical indicators of immunohistochemical revealed that CD34 and vimentin are strongly positive, So is Bcl-2, which differentiate from other tumors [14].

SFT should be differentiated from some other haemangiopericytoma-like tumors: Haemangiopericytoma (HPC), synovial sarcoma, peripheral nerve sheath tumor (PNST). HPC is most likely to be confused with SFT in some other haemangiopericytoma-like tumors. HPC is composed of spindle or oval shaped cells with scanty cytoplasm and plump nucleus, which arrange closely. The most important feature in HPC is extensive irregular staghorn vascular pattern, Immunohistochemistry tumor cells showed vimentin and actin focal positivity and were negative for CD34 [38]. Other haemangiopericytoma-like soft tissue tumors what should be distinguished from SFT is synovial sarcoma. It is a high-grade biphasic that characterized by epithelioid and spindle cells with a solid growth pattern, Areas of myxoid, neural, necrosis and a vasculature with numerous dilated vessels resembling hemangiopericytoma were observed. what is more, Immunohistochemical studies for EMA and CK showed strong positivity, The fusion gene SYT-SSX and translocation t(X; 18) are the special marker for synovial sarcoma, which is not seen in any other spindle cell tumors [39]. PNST is another rare haemangiopericytoma-like soft tissue tumours that may be confused with SFT. We can see the alternating hypercellular area and hypocellular area, the spindle cells form Wagner-Meissner structure, which makes the spindle cell with wavy or pleomorphic nuclei and elongated cytoplasmic. Intercellular substance has many blood vessels, just as haemangiopericytoma-like formation. PNST is easy to become malignant tumour, which high cellularity, nuclear atypia, and increased mitotic

rate, necrosis, and endothelial proliferation can be found [40]. Immunohistochemically, the tumor cells were focally positive for S-100 protein, but negative for desmin, CD34 and EMA.

There are only 42 reported cases of SFTs originating from the liver, but it should be differentiated from some other tumours originating from the liver. Among the primary neoplasms of the liver that can be confuse with SFTs are Leiomyoma, Hepatic metastatic gastrointestinal stromal tumors (GISTs), Hepatic angiomyolipoma (AML), Sarcoma hepatocellular carcinoma (HCC) and Inflammatory myofibroblastic tumour of the liver. Leiomyoma of liver is a very rare tumor in liver. It consists of intersecting bundles of smooth muscle cells with cigarshaped nuclei that express MSA and SMA but not CD34 [14]. Gastrointestinal stromal tumors (GISTs) have a plentiful histomorphometric, and liver is the most common metastatic part. Most hepatic metastatic GISTs is composed of spindle and/or predominantly epithelioid cells with round to oval-shaped nuclei and eosinophilic cytoplasm. We even can see that the tumor cells proliferated in a diffuse or sheetlike pattern with focal myxoid stroma and microcystic change. About 95% are positive for KIT (CD117), 60–70% for CD34, 30–40% for smooth muscle actin, while cytokeratins and EMA are negative [41]. Angiomyolipoma is commonly seen in the kidneys, but infrequently in liver. These tumours are characterized by co-expression of smooth muscle and melanocytic markers. Microscopically, the tumours are composed of admixture of adipose tissue, smooth muscle and blood vessels, The histological patterns described include lipomatous, myomatous, angiomatous, trabecular, pelioid, inflammatory and mixed pattern, and the cells were positive for HMB-45. Sarcoma hepatocellular carcinoma can be easily distinguished from SFT by trabecular hepatocellular and sarcoma composition, Immunohistochemistry demonstrates positivity for CK. Inflammatory myofibroblastic tumour of the liver consists of compact spindle cells (myofibroblasts, fibroblasts) intermingled with inflammatory cells, predominantly plasma cells, lymphocytes, as well as eosinophils. Immunohistochemically, the tumor cells demonstrate positivity for vimentin, MSA, SMA and cytokeratin [42].

Give that SFTs is a rare soft tissue tumor and occurs most commonly in the pleura, there is need to make differential diagnosis of SFTs in relationship to the pleura, such as chronic organized pneumonia, pneumoconiosis, pleural mesothelioma and some other uncommon pulmonary tumor. Chronic organized pneumonia is the most common disease of the lung and can be easily differentiated from SFTs by its clinical presentation and typical inflammatory exudation in pulmonary alveolus cavity. Pneumoconiosis, including silicosis and asbestosis of the lung, associated with occupational exposure to silica and asbestos occur across a broad range of

**Table 1 Clinical data of liver SFT in 42 patients previous reported in the literature**

| No    | Author                | Year | Age/gender | Treatment | Lobe | IH        | Follow-up |
|-------|-----------------------|------|------------|-----------|------|-----------|-----------|
| 1     | Edmondson             | 1958 | 16/F       | Excision  | R    | na        | 24 m      |
| 2     | Edmondson             | 1958 | na         | Excision  | R    | na        | na        |
| 3     | Nevius                | 1959 | 56/M       | Radiation | R    | na        | 2d        |
| 4     | Ishak                 | 1976 | 62/M       | Excision  | L    | na        | na        |
| 5     | Ishak                 | 1976 | 62/F       | Excision  | L    | na        | na        |
| 6     | Kim                   | 1983 | 27/F       | Excision  | L    | na        | 6 m       |
| 7     | Kottke-Marchant       | 1989 | 84/F       | Excision  | L    | na        | 53 m      |
| 8     | Barnoud               | 1996 | 50/M       | Excision  | R    | CD34+     | 38 m      |
| 9     | Levine                | 1997 | 57/M       | Excision  | L    | CD34+     | na        |
| 10    | Guglielmi             | 1998 | 61/F       | Excision  | R    | CD34+     | 72 m      |
| 11    | Moran                 | 1998 | 62/F       | Excision  | na   | CD34+     | na        |
| 12    | Moran                 | 1998 | 34/F       | no        | na   | na        | Autopsy   |
| 13    | Moran                 | 1998 | 57/F       | Excision  | na   | CD34+     | na        |
| 14    | Moran                 | 1998 | 32/M       | Excision  | na   | CD34+     | na        |
| 15    | Moran                 | 1998 | 68/F       | Excision  | na   | CD34+     | 2d        |
| 16    | Moran                 | 1998 | 83/F       | Excision  | R    | CD34+     | 6d        |
| 17    | Moran                 | 1998 | 72/F       | Excision  | L    | CD34+     | 12 m      |
| 18    | Moran                 | 1998 | 62/F       | Excision  | L    | CD34+     | na        |
| 19    | Moran                 | 1998 | 50/F       | Excision  | L    | CD34+     | na        |
| 20    | Fuksbrumer            | 2000 | 40/F       | Excision  | R    | CD34+     | na        |
| 21    | Fuksbrumer            | 2000 | 71/F       | Excision  | R    | CD34+     | na        |
| 22    | Fuksbrumer            | 2000 | 80/M       | Excision  | R    | CD34+     | na        |
| 23    | Yilmaz <sup>#</sup>   | 2000 | 25/F       | Excision  | R    | Vimentin+ | 6 m       |
| 24    | Lin                   | 2001 | 75/M       | Excision  | R    | CD34+     | 11 m      |
| 25    | Saint-Marc            | 2002 | 69/F       | Excision  | R    | CD34+     | 15 m      |
| 26    | Neeff                 | 2004 | 63/F       | Excision  | L    | CD34+     | 11 m      |
| 27    | Chithraki             | 2004 | 75/F       | Excision  | R    | CD34+     | 6 m       |
| 28    | Venarecci             | 2005 | 65/F       | Excision  | R    | CD34+     | 30 m      |
| 29    | Ji                    | 2006 | 46/F       | Excision  | R    | CD34+     | na        |
| 30    | Lehmann               | 2006 | 63/F       | Excision  | R    | CD34+     | 96 m      |
| 31    | Nath                  | 2006 | 65/F       | Excision  | R    | CD34+     | 10 m      |
| 32    | Terkivatan            | 2006 | 74/M       | Excision  | L    | CD34+     | 12 m      |
| 33-35 | Weitz                 | 2007 | na         | Excision  | na   | na        | na        |
| 36    | Obuz                  | 2007 | 52/M       | Excision  | L    | CD34+     | 22 m      |
| 37    | Perini                | 2007 | 40/F       | Excision  | L    | CD34+     | 49 m      |
| 38    | Chan <sup>#</sup>     | 2007 | 70/M       | Excision  | R    | CD34+     | 12 m      |
| 39    | F. Famà               | 2007 | 68/M       | Excision  | R    | CD34+     | 25 m      |
| 40    | Ka-Jeong Kim          | 2009 | 71/F       | Excision  | L    | CD34+     | na        |
| 41    | Brochard <sup>#</sup> | 2010 | 54/M       | Excision  | R    | CD34+     | 72 m      |
| 42    | Peng L <sup>#</sup>   | 2011 | 24/F       | Excision  | R    | CD34+     | 16 m      |

<sup>#</sup>malignant liver SFT; F, female; M, male; No, not operated; R, right; L, left; Na, not available; d, days; m, months; IH, Immunohistochemistry.



**Table 2 Summary of the 42 cases of liver SFT**

| Items     | Summarized date               |
|-----------|-------------------------------|
| Sex       | 26 female, 12 male, 4 na      |
| Age(y)    | Range 16-84, average 52       |
| Lobe      | 21R,13 L, 8 na                |
| Treatment | 40 excision, 1 radiation,1 no |
| Survial   | Range2d-96 m, average 48 m    |
| Malignant | 4 in 42 cases                 |

F, female; M, male; No, not operated; R, right; L, left; Na, not available; Ms, months; IH, Immunohistochemistry.

industries. Silicosis is characterized by typical silicotic nodule and diffuse pulmonary fibrosis [43], and asbestosis is typical asbestos corpuscle, pleural plaques, diffuse pleural thickening and pulmonary fibrosis [44], which helps distinguish pneumoconiosis from SFTs of lung. Pleural mesothelioma, mostly malignant, is associated with the development of pneumoconiosis. Malignant pleural mesothelioma (MPM) is divided into three major histological sub-types: sarcomatoid biphasic and epithelioid. Diffuse pleural thickening with multiple nodular can be found and several immunohistochemical panels are proposed to distinguish between MPM and SFTs, such as strong positive for calretinin and other useful antibodies include thrombomodulin, mesothelin and cytokeratin 5 [45]. In addition, the differential diagnosis should also include some uncommon pulmonary tumor, such as Inflammatory myofibroblastic tumor (IMT) of lung, pulmonary sclerosing hemangioma (PSH) and clear cell "sugar" tumor (CCST) of lung. IMT of lung is a rare benign mesenchyma lesion which is closely related to recurrent respiratory infections, Histologically, it shows the admixture of spindle-shaped and ovoid cells with a prominent inflammatory infiltrate [46]. PSH is usually easily diagnosed based on the typical architectural patterns including papillary, sclerotic, solid, hemorrhagic pattern and the cuboidal cells or polygonal cells types [47]. CCST of the lung is typically diagnosed by computed tomography-guided transthoracic fine-needle aspiration biopsy and core-needle biopsy, And cytologic features is large irregular clusters of bland-appearing polygonal and spindle-shaped cells with vacuolated granular cytoplasm [48]. Besides, differential diagnosis of SFTs in abdominal cavity is gastrointestinal stromal tumors (GISTs) which we have elaborated in preceding paragraph. And the differential diagnosis of SFTs in soft tissue of shoulder and back neck is spindle cell lipoma which is composed of spindle cells, mature adipose tissue and varying amounts of collagen fibers [49]. In additional, the SFTs of the hub,

orbit and paranasal sinuses should be differentiated from fibroblast cell meningioma, from which we can observe island meningeal skin cells and grit in the spindle-shaped beam of tumor cells, and it can also be ruled out by positive immunohistochemical staining for EMA, CK and S-100 and negative staining for CD34 [50].

It was reported that a few non-islet cell tumor hypoglycemia syndrome (NICTH) is associated with the liver fibroma [51]. It has been found that NICTH syndrome is related with the excess IGF-II (insulin-like growth factor-II) tumor produces. Clinically that overproduction of IGF-II by solitary fibrous tumor of liver led NICTH to be rarely reported, and the concrete mechanism needs further study. But it remind us that for those patients with persistent low blood sugar but with normal islet cells for unknown reasons, if liver occupies, solitary fibrous tumor should be considered.

## Conclusion

There is no clear diagnostic criteria for SFT of liver, it should be made by their microscopical and immunohistochemical features. SFT of liver should be considered in the differential diagnosis of lesions with Haemangiopericytoma, synovial sarcoma, peripheral nerve sheath tumor and some other tumours originating from the liver.

## Consent

Written informed consent was obtained from patient for publication of this case report and any accompanying images.

## Abbreviations

SFTs: Solitary fibrous tumours; HPC: Haemangiopericytoma; PNST: Peripheral nerve sheath tumor; GISTs: Gastrointestinal stromal tumors; AML: Angiomyolipoma; HCC: Hepatocellular carcinoma; IMT: Inflammatory myofibroblastic tumor; PSH: Pulmonary sclerosing hemangioma; CCST: Clear cell "sugar" tumor; NICTH: Non-islet cell tumor hypoglycemia syndrome.

## Competing interests

The author's declared no potential competing interest with respect to the research, authorship, and/or publication of this article.

## Authors' contributions

QL, WYC and YHG performed the histological examination of the tumor and were major contributors to the writing of the manuscript. JL and SBM are the surgeons who operated on the patient and interpreted the patient data. All authors read and approved the final manuscript.

## Author details

<sup>1</sup>Department of General Surgery, The 175th Hospital PLA (Affiliated Dongnan Hospital of Xiamen University), NO. 269, Zhanghua Middle Road, Zhangzhou 363000, Fujian Province, China. <sup>2</sup>Department of Pathology, the 175th Hospital of PLA (Southeast Hospital Affiliated to Xiamen University), NO. 269, Zhanghua Middle Road, Zhangzhou 363000, Fujian Province, China.

Received: 25 September 2013 Accepted: 18 November 2013

Published: 2 December 2013

## References

1. Klemperer P, Rabin CB: Primary neoplasia of the pleura: a report of five cases. *Arch Pathol* 1931, **11**:385-412.

2. Nevius DB, Friedman NB: **Mesotheliomas and extraovarian thecomas with hypoglycemic and nephrotic syndromes.** *Cancer* 1959, **12**:1263–1269.
3. Vallat-Decouvelaere AV, Dry SM, Fletcher CD: **Atypical and malignant solitary fibrous tumors in extrathoracic locations: evidence of their comparability to intra-thoracic tumors.** *Am J Surg Pathol* 1998, **22**(12):1501–1511.
4. Kottke-Marchant K, Hart WR, Broughan T: **Localized fibrous tumor (localized fibrous mesothelioma) of the liver.** *Cancer* 1989, **64**(5):1096–1102.
5. Ishak KG: **Mesenchymal tumors of the liver.** In *Hepatocellular Carcinoma*. Edited by Okuda K, Peters R. New York: John Wiley & Sons; 1976:247–307.
6. Kim H, Damjanov I: **Localized fibrous mesothelioma of the liver. Report of a giant tumor studied by light and electron microscopy.** *Cancer* 1983, **52**(9):1662–1665.
7. Craig JR, Peters RL, Edmondson HA: **Tumors of the liver and intrahepatic bile ducts.** In *Atlas of tumor pathology*. Washington D.C.: Armed Forces Institute of Pathology; 1989:92–94.
8. Bost F, Barnoud R, Peoc'h M, Le Marc'hadour F, Pasquier D, Pasquier B: **CD34 positivity in solitary fibrous tumor of the liver.** *Am J Surg Pathol* 1995, **19**(11):1334–1335.
9. Barnoud R, Arvieux C, Pasquier D, Pasquier B, Letoublon C: **Solitary fibrous tumour of the liver with CD34 expression.** *Histopathology* 1996, **28**(6):551–554.
10. Levine TS, Rose DS: **Solitary fibrous tumour of the liver.** *Histopathology* 1997, **30**(4):396–397.
11. Guglielmi A, Framaglia M, Iuzzolino P, Martignoni G, De Manzoni G, Laterza E, Veraldi GF, Girlanda R: **Solitary fibrous tumor of the liver with CD 34 positivity and hypoglycemia.** *J Hepatobiliary Pancreat Surg* 1998, **5**(2):212–216.
12. Levesne R, Drouillard J, Le Bail B, Saric J, Balabaud C, Laurent F: **Localized fibrous tumor of the liver: imaging findings.** *Eur Radiol* 1998, **8**(1):36–38.
13. Moran CA, Ishak KG, Goodman ZD: **Solitary fibrous tumor of the liver: a clinicopathologic and immunohistochemical study of nine cases.** *Ann Diagn Pathol* 1998, **2**(1):19–24.
14. Fuksbrumer MS, Klimstra D, Panicek DM: **Solitary fibrous tumor of the liver: imaging findings.** *AJR Am J Roentgenol* 2000, **175**(6):1683–1687.
15. Lin YT, Lo GH, Lai KH, Tsai CC, Pan HB, Tseng HH, Lo YS: **Solitary fibrous tumor of the liver.** *Zhonghua Yi Xue Za Zhi (Taipei)* 2001, **64**(5):305–309.
16. Saint-Marc O, Pozzo A, Causse X, Heitzmann A, Debillon G: **Solitary fibrous liver tumor: clinical, radiological and pathological characteristics.** *Gastroenterol Clin Biol* 2002, **26**(2):171–173.
17. Azar GM, Kutin N, Kahn E: **Unusual hepatic tumor with features of mesenchymal hamartoma and congenital solitary nonparasitic cyst.** *Pediatr Dev Pathol* 2003, **6**(3):265–269.
18. Hirano H, Maeda H, Sawabata N, Okumura Y, Takeda S, Maekura R, Ito M, Maeda T, Nakane S, Uematsu K: **Desmoplastic malignant mesothelioma: two cases and a literature review.** *Med Electron Microsc* 2003, **36**(3):173–178.
19. Chithrithi M, Jaibaji M, Vandermolen R: **Solitary fibrous tumor of the liver with presenting symptoms of hypoglycemic coma.** *Am Surg* 2004, **70**(4):291–293.
20. Neef H, Obermaier R, Technau-Ihling K, Werner M, Kurtz C, Imdahl A, Hopt UT: **Solitary fibrous tumour of the liver: case report and review of the literature.** *Langenbecks Arch Surg* 2004, **389**(4):293–298.
21. Vennarecci G, Ettore GM, Giovannelli L, Del Nonno F, Perracchio L, Visca P, Corazza V, Vidiri A, Visco G, Santoro E: **Solitary fibrous tumor of the liver.** *J Hepatobiliary Pancreat Surg* 2005, **12**(4):341–344.
22. Changku J, Shaohua S, Zhicheng Z, Shusen Z: **Solitary fibrous tumor of the liver: retrospective study of reported cases.** *Cancer Invest* 2006, **24**(2):132–135.
23. Ji Y, Fan J, Xu Y, Zhou J, Zeng HY, Tan YS: **Solitary fibrous tumor of the liver.** *Hepatobiliary Pancreat Dis Int* 2006, **5**(1):151–153.
24. Lehmann C, Mourra N, Tubiana JM, Arrive L: **Solitary fibrous tumor of the liver.** *J Radiol* 2006, **87**(2 Pt 1):139–142.
25. Nath DS, Rutzick AD, Sielaff TD: **Solitary fibrous tumor of the liver.** *Am J Roentgenol* 2006, **187**(2):187–190.
26. Terkivatan T, Kliffen M, de Wilt JH, van Geel AN, Eggermont AM, Verhoef C: **Giant solitary fibrous tumour of the liver.** *World J Surg Oncol* 2006, **4**:81.
27. Tsuro K, Kojima H, Okamoto S, Yoshiji H, Fujimoto M, Uemura M, et al: **Glucocorticoid therapy ameliorated hypoglycemia in insulin-like growth factor-II-producing solitary fibrous tumor.** *Intern Med* 2006, **45**(8):525–529.
28. Obuz F, Secil M, Sagol O, Karademir S, Topalak O: **Ultrasonography and magnetic resonance imaging findings of solitary fibrous tumor of the liver.** *Tumori* 2007, **93**(1):100–102.
29. Weitz J, Klimstra DS, Cymes K, Jarnagin WR, D'Angelica M, LaQuaglia MP, et al: **Management of primary liver sarcomas.** *Cancer* 2007, **109**(7):1391–1396.
30. Perini MV, Herman P, D'Albuquerque LAC, Saad WA: **Solitary fibrous tumor of the liver: report of a rare case and review of the literature.** *Int J Surg* 2008, **6**(5):396–399.
31. Kim K-J, Moon H-G, Jeong S-H, Jeong C-Y, Ju Y-T, Jung E-J, Lee Y-J, Choi S-K, Ha W-S, Park S-T: **Solitary fibrous tumor of the liver.** *J Korean Surg Soc* 2009, **77**(1):22–24.
32. Yilmaz S, Kirmiolglu V, Ertas E, Hilmioglu F, Yildirim B, Katz D, Mizrak B: **Giant solitary fibrous tumor of the liver with metastasis to the skeletal system successfully treated with trisegmentectomy.** *Dig Dis Sci* 2000, **45**(1):168–174.
33. Chan G, Horton PJ, Thyssen S, Lamarche M, Nahal A, Hill DJ, Marliss EB, Metrakos P: **Malignant transformation of a solitary fibrous tumor of the liver and intractable hypoglycemia.** *J Hepatobiliary Pancreat Surg* 2007, **14**(6):595–599.
34. Brochard C, Michalak S, Aubé C, Singeozan C, Fournier H-D, Laccourreye L, Calès P, Boursier J: **A not so solitary fibrous tumor of the liver.** *Gastroenterol Clin Biol* 2010, **34**(12):716–720.
35. Lu P, Yang L, Yongbiao A, Zhisu L, Yueming H, Quanyan L: **Skull base metastases from a malignant solitary fibrous tumor of the liver. A case report and literature review.** *Diagn Pathol* 2011, **6**:127.
36. Taboada Rodríguez V, Zueco Zueco C, Sobrido Sanpedro C, Martínez Vicente C: **Tumor fibroso solitario hepático. Hallazgos radiológicos y revisión de la bibliografía.** *Radiol* 2010, **52**(1):67–70.
37. Jingyao Chen J, Ling Ong S, Richards C, Garcea G, Pollard C, Berry D, Dennison A: **Inaccuracy of fine-needle biopsy in the diagnosis of solitary fibrous tumour of the liver.** *Asian J Surg* 2008, **31**(4):195–198.
38. Sharma S, Talukdar P, Singhal BM, Prajapati JA, Goswami JV, Patel JJ, Patel DD: **Haemangiopericytoma—base of tongue.** *Oral Oncol Extra* 2006, **42**(1):1–4.
39. Padmini H, Hafez GR, Slukvin I, Kalayoglu M: **Synovial sarcoma, a primary liver tumor—a case report.** *Pathology-Research and Practice* 2006, **202**(5):385–387.
40. Endo M, Yamamoto H, Harimaya K, Kohashi K, Ishii T, Setsu N, Iwamoto Y, Oda Y: **Conventional spindle cell-type malignant peripheral nerve sheath tumor arising in a sporadic schwannoma.** *Hum Pathol* 2013. in press.
41. Y-j Y, Z-d G, Poston GJ, Wang S: **Diagnosis and multi-disciplinary management of hepatic metastases from gastrointestinal stromal tumour (GIST).** *European Journal of Surgical Oncology (EJSO)* 2009, **35**(8):787–792.
42. Fryer E, Chetty R: **Unusual and rare tumours of the liver.** *Diagn Histopathol* 2012, **18**(10):449–456.
43. Miranda AAM, Nascimento AC, Peixoto IL, Scignoli JA, Cardoso MSL, Ribeiro SLE: **Erasmus syndrome: silicosis and systemic sclerosis.** *Rev Bras Reumatol* 2013, **53**(3):310–313.
44. Prazakova S, Thomas P, Sandrini A, Yates D: **Asbestos and the lung in the 21st century: an update.** *Clin Respir J* 2013. in press.
45. Porpodis K, Zarogoulidis P, Boutsikou E, Papaioannou A, Machairiotis N, Tsakiridis K, Katsikogiannis N, Zaric B, Perin B, Huang H: **Malignant pleural mesothelioma: current and future perspectives.** *Journal of thoracic disease* 2013, **5**(Suppl 4):397–406.
46. Hammam N, Chbani L, Rami M, Bouabbou M, Benmiloud S, Bouabdellah Y, Tizniti S, Hida M, Amarti A: **A rare tumor of the lung: inflammatory myofibroblastic tumor.** *Diagn Pathol* 2012, **7**:83.
47. Lin X-Y, Wang Y, Fan C-F, Liu Y, Yu J-H, Dai S-D, Wang L, Wang E-H: **Pulmonary sclerosing hemangioma presenting with dense spindle stroma cells: a potential diagnostic pitfall.** *Diagn Pathol* 2012, **7**:174.
48. Edelweiss M, Gupta N, Resetskova E: **Preoperative diagnosis of clear cell "sugar" tumor of the lung by computed tomography-guided fine-needle biopsy and core-needle biopsy.** *Ann Diagn Pathol* 2007, **11**(6):421–426.
49. Pardhe N, Singh N, Bharadwaj G, Nayak PA: **Spindle cell lipoma.** *BMJ Case Rep* 2013. in press.

50. Nagashima G, Fujimoto T, Suzuki R, Asai J-i, Itokawa H, Noda M: **Dural invasion of meningioma: a histological and immunohistochemical study.** *Brain Tumor Pathol* 2006, **23**(1):13–17.
51. Famà F, Yves Le B, Barrande G, Villeneuve A, Berry MG, Pidoto RR, Saint Marc O: **Solitary fibrous tumour of the liver with IGF-II-related hypoglycaemia: a case report.** *Langenbecks Arch Surg* 2008, **393**(4):611–616.

doi:10.1186/1746-1596-8-195

**Cite this article as:** Liu et al.: Primary solitary fibrous tumors of liver: a case report and literature review. *Diagnostic Pathology* 2013 **8**:195.

**Submit your next manuscript to BioMed Central and take full advantage of:**

- Convenient online submission
- Thorough peer review
- No space constraints or color figure charges
- Immediate publication on acceptance
- Inclusion in PubMed, CAS, Scopus and Google Scholar
- Research which is freely available for redistribution

Submit your manuscript at  
www.biomedcentral.com/submit

