



ORAL PRESENTATION

Open Access

Reliable detection of subendocardial ischemia by high-resolution end-systolic first-pass perfusion imaging in the absence of obstructive coronary disease

Behzad Sharif^{1*}, Rohan Dharmakumar¹, Daniel S Berman^{1,2}, Debiao Li¹, C Noel Bairey Merz²

From 19th Annual SCMR Scientific Sessions
Los Angeles, CA, USA. 27-30 January 2016

Background

Among the patients without known disease undergoing invasive angiography, nearly 40% do not have coronary artery disease (CAD) [1]. A possible underlying etiology for such patients is ischemic heart disease associated with coronary microvascular dysfunction (CMD). Despite intense interest and recent advancements, reliable diagnosis of CMD on the basis of first-pass perfusion (FPP) cardiac MRI is an ongoing challenge. We hypothesized that high-resolution systolic FPP imaging can detect diffuse vasodilator-induced subendocardial defects and transmural perfusion gradients (TPGs) consistent with CMD in a swine model of diet-induced diabetes with no obstructive CAD. To this end, we optimized and tested a recently introduced high-resolution FPP method capable of imaging all myocardial slices at the end-systolic phase.

Methods

Yucatan mini-pigs ($n = 8$ males) were fed either a high-fat high-sugar diet ($n = 4$ "HFHS" group) or a normal chow diet ($n = 4$ "control" group) for 20 weeks. Compared to controls, the HFHS pigs were obese (68 ± 8 kg vs 45 ± 7), and had abnormally elevated fasting glucose (177 ± 19 mg/dL vs 94 ± 12) and insulin levels, indicating early-stage type-2 diabetes and expected to have CMD based on previous studies [2]. Obstructive CAD was ruled out in all pigs using invasive angiography on the day of the MRI study, consistent with their normal serum lipid levels. There was no difference between baseline arterial systolic blood pressure between the two groups, suggesting

absence of hypertension in the HFHS group. Adenosine stress/rest FPP data was acquired using a recently introduced T1-weighted steady-state ungated FLASH sequence [3] with optimized slice-interleaved radial sampling (acquired in-plane resolution: 1.2×1.2 mm²). Retrospective end-systolic self-gating was performed automatically (temporal resolution: 32 ms) and compressed sensing combined with apodization was used to generate dark-rim-minimized images. TPG analysis was performed according to the established approach [4].

Results

Representative myocardial perfusion images for a HFHS pig are shown in Fig 1 demonstrating presence of global adenosine-induced subendocardial perfusion defects (see caption). Visual assessment of stress FPP images (2 blinded readers in consensus) showed a delayed wash-in of contrast in the subendocardium vs. subepicardium for all HFHS pigs and normal perfusion in the control pigs. TPG analysis (Fig 2) demonstrated a significantly higher mean TPG across all myocardial segments in HFHS pigs compared to controls ($24\% \pm 5\%$ vs $5\% \pm 3\%$).

Conclusions

We demonstrated that subendocardial ischemia and stress-induced TPGs can be visually detected in the absence of obstructive CAD using an optimized FPP approach. The combination of high isotropic in-plane resolution, end-systolic imaging of all slices, and dark-rim-minimized reconstruction enables reliable detection of subendocardial defects. Our results suggest that this methodology may be a promising approach for accurate diagnosis of CMD in clinical settings.

¹Biomedical Imaging Research Institute, Cedars-Sinai Medical Center, Los Angeles, CA, USA

Full list of author information is available at the end of the article



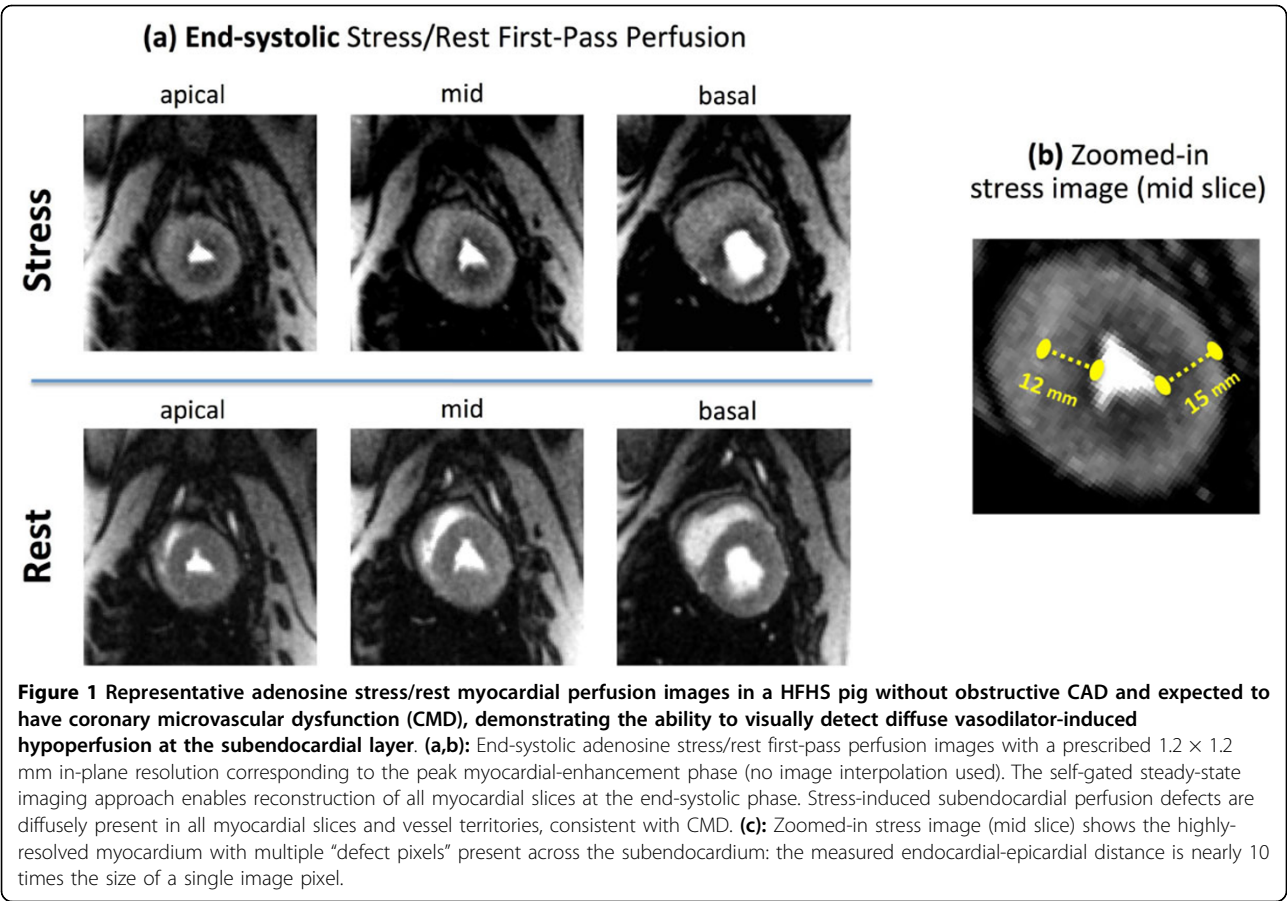

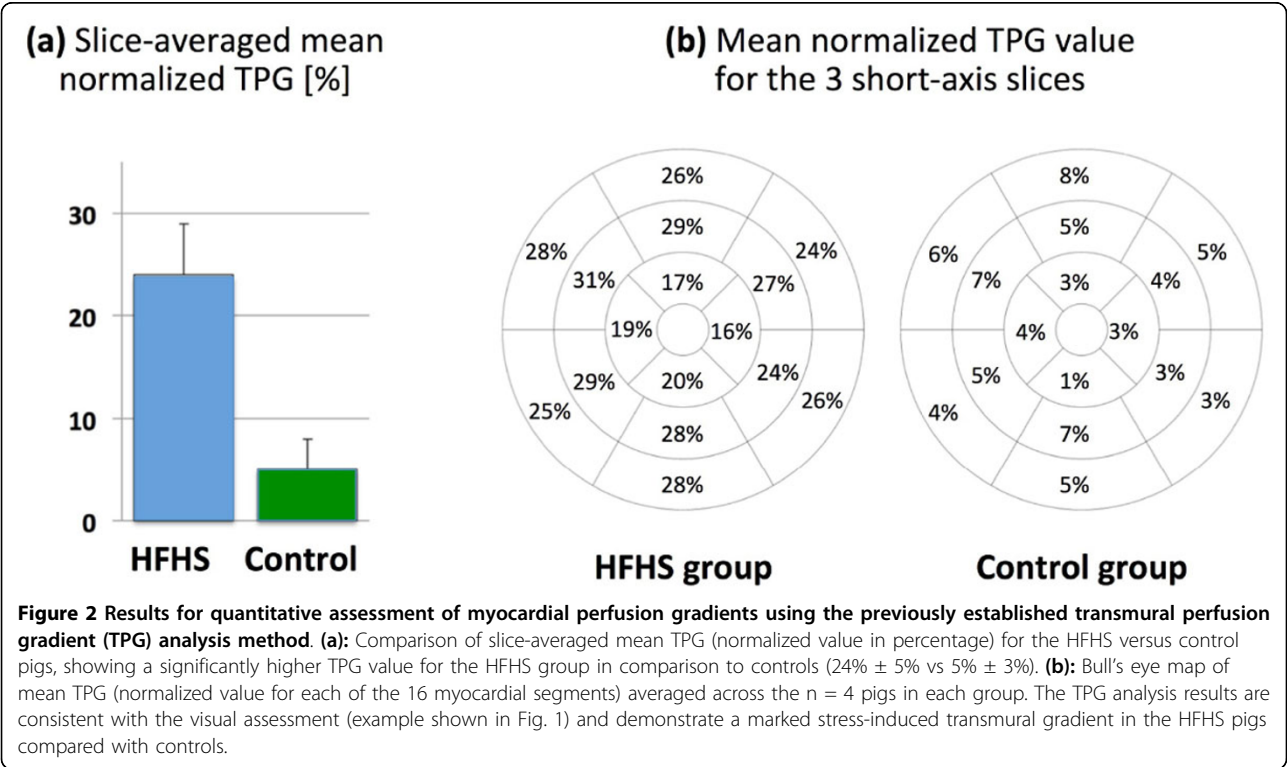

Authors' details

¹Biomedical Imaging Research Institute, Cedars-Sinai Medical Center, Los Angeles, CA, USA. ²Cedars-Sinai Heart Institute, Los Angeles, CA, USA.

Published: 27 January 2016

doi:10.1186/1532-429X-18-S1-O12

Cite this article as: Sharif *et al.*: Reliable detection of subendocardial ischemia by high-resolution end-systolic first-pass perfusion imaging in the absence of obstructive coronary disease. *Journal of Cardiovascular Magnetic Resonance* 2016 **18**(Suppl 1):O12.

Submit your next manuscript to BioMed Central and take full advantage of:

- Convenient online submission
- Thorough peer review
- No space constraints or color figure charges
- Immediate publication on acceptance
- Inclusion in PubMed, CAS, Scopus and Google Scholar
- Research which is freely available for redistribution

Submit your manuscript at
www.biomedcentral.com/submit

