

J Headache Pain (2009) 10:65–67
DOI 10.1007/s10194-008-0081-3

BRIEF REPORT

Cluster headache associated with moyamoya

R. Andrew Sewell · Daren M. Johnson ·
Douglas W. Fellows

Received: 18 August 2008 / Accepted: 21 October 2008 / Published online: 14 November 2008
© Springer-Verlag 2008

Abstract A 34-year-old man with right-sided cluster headache presented with a stroke from right-sided moyamoya. Following surgery on the right, both moyamoya and cluster headache remitted, but eighteen months later a cluster attack and symptoms of cerebral ischemia from moyamoya recurred on the left. Again, following surgery on the left, both moyamoya symptoms and cluster attacks disappeared. Cluster headache secondary to moyamoya has not previously been described.

Keywords Cluster headache · Moyamoya

Introduction

Moyamoya disease is a chronic cerebrovascular occlusive disease characterized by stenosis or occlusion of the terminal portions of the bilateral internal carotid arteries and particular involvement of the circle of Willis and the arteries that feed it. The term moyamoya (Japanese for

“puff of smoke”) describes the appearance on angiography of abnormal collateral vascular networks that develop adjacent to the stenotic vessels. It may result in ischemic attacks, cerebral infarction, or cerebral hemorrhage. Headache is a common symptom, but these have until now uniformly been described as migrainous (Goadsby, Sakai, personal communications). Cluster headache secondary to moyamoya has not previously been described.

Case report

A 34-year-old-man with cluster headache since age 18 had had cluster periods occurring for 4 months each year, usually in spring but occasionally during the autumn instead, characterized by three to seven right-sided cluster attacks per day that were ten out of ten in pain intensity, and associated with rhinorrhea, lacrimation, and ptosis. During an attack he would roll around on the floor, compulsively pound his head, and scream short phrases such as “why me?” Mostly nocturnal, the attacks lasted 1.5–2 h if untreated, but responded well to oxygen in 20 min and sumatriptan within minutes. Prophylactic medications such as ergotamine, propranolol, methysergide, verapamil, and divalproex were all ineffective, however. During a cluster period, sleep deprivation led to reassignment of duties when he was in the Army and decreased job performance in civilian life, but did not otherwise impact his personal relationships or academic performance. He has never had a fundoscopic exam. He has smoked 1.5 packs a day since age 19 and drinks a 12-pack of beer a week, but has never used any illegal drugs except for occasional marijuana prior to 1988 when he joined the military.

At age 34, he presented with unilateral left-sided restless legs syndrome (RLS) and numbness in the fingers

Electronic supplementary material The online version of this article (doi:[10.1007/s10194-008-0081-3](https://doi.org/10.1007/s10194-008-0081-3)) contains supplementary material, which is available to authorized users.

R. A. Sewell (✉)
Department of Psychiatry, VA Connecticut
Healthcare/Yale University School of Medicine,
950 Campbell Ave., Building 36,
West Haven, CT 06516, USA
e-mail: asewell71@gmail.com

D. M. Johnson
Wichita, KS 67209, USA

D. W. Fellows
Diagnostic Imaging and Therapeutics, University of Connecticut
Health Science Center, Farmington, CT 06030, USA

Fig 1 **a** Lateral view from a selective right internal carotid angiogram shows occlusion of the supraclinoid ICA with “puff of smoke” from basal collateral vessels. **b, d** 3-D volume rendered SPECT images prior to surgical intervention demonstrate profound hypoperfusion in the right middle cerebral arterial distribution. **c, e** Images obtained following STA–MCA bypass show virtually normal and symmetric perfusion



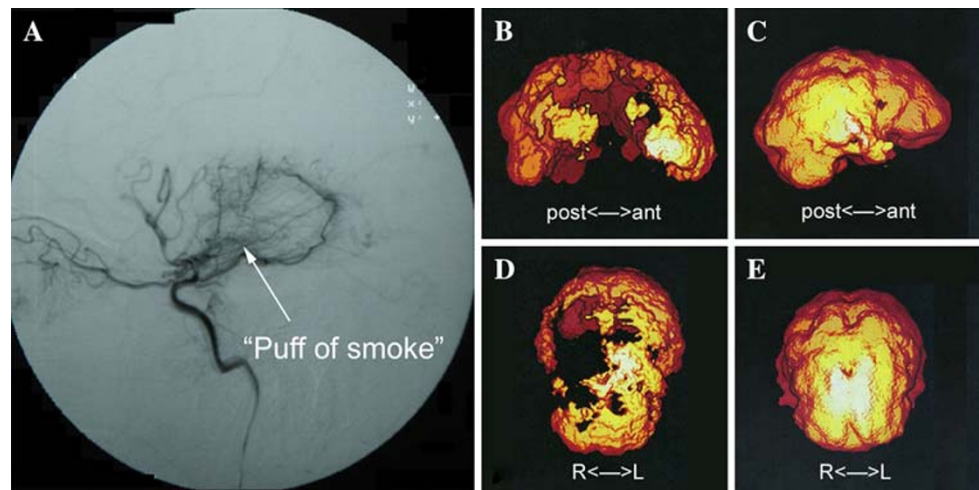

of his left hand that was permanent in one finger but fluctuated throughout the day in the others. He was diagnosed with a stroke from moyamoya (Fig. 1a). Following a right-sided superior temporal artery (STA) to middle cerebral artery (MCA) bypass three months later, his cerebral perfusion improved (Before: Fig. 1b, d; After: Fig. 1c, e) and his RLS and cluster attacks remitted. Eighteen months later, however, he experienced his first, solitary cluster attack on the *left*—all previous attacks having been on the right—followed shortly thereafter by return of his RLS and finger numbness, this time on the right. Imaging confirmed a worsening of his left-sided moyamoya, and he underwent a left STA–MCA bypass (video 1). Six years later, he has had no further cluster attacks.

Discussion

Although correlation does not imply causation, the temporal and lateral concordance of both cluster headache and moyamoya symptoms are consistent with such a relationship. Twice, cluster headache symptoms occurred contralateral to the moyamoya symptoms (in the ipsilateral hemisphere), and each time, cluster headache symptoms remitted with successful treatment of the moyamoya.

Secondary, or symptomatic cluster headache has been described from pituitary adenoma [1, 2], meningiomas of the sphenoid wing [3], upper cervical area [4], and undersurface of the tentorium cerebelli [5] (where inflammatory myofibroblastic tumor has also caused cluster headache) [6], aneurysms of the anterior cerebral [1], posterior cerebral [7], vertebral [8], and carotid arteries [1], dissections of the vertebral [9] and internal carotid arteries [10, 11], arteriovenous malformations in the middle cerebral artery [12] as well as occipital [13], frontal, temporal, and parietotemporal lobes [14–16], Wallenberg’s

syndrome [17], pituitary orbitosphenoidal aspergillosis [18], head and neck injury [19], ipsilateral enucleation [20], calcified lesions close to the third ventricle [21], cavernous sinus granulomatous tissue [22], and post carotid endarterectomy [23, 24].

Most symptomatic cases are from lesions located near the midline in the middle fossa of the skull base, although lesions involving structures that are innervated by branches of C2 can trigger cranial autonomic activation in humans [25] and animals [26], and C2 activation can sensitize trigeminal neurons that receive input from intracranial vessels [27]. Disturbance of sympathetic nerve function, either in the plexus of parasympathetic, sympathetic, and sensory fibers in the connective tissue of the cavernous sinus/hypophyseal region or in the walls of the internal carotid artery is known to generate cluster headache, and it is possible that the progressive intimal thickening in the carotid walls of this patient and consequent sympathetic disruption exacerbated his attacks.

Acknowledgments The authors would like to thank Bob Wold of the Clusterbusters for referring to us the case. Funding was provided by a grant from the Mental Illness Research, Education & Clinical Center (MIRECC) at the United States Department of Veterans Affairs.

Conflict of interest None.

References

- Greve E, Mai J (1988) Cluster headache-like headaches: a symptomatic feature? A report of three patients with intracranial pathologic findings. *Cephalalgia* 8(2):79–82
- Tfelt-Hansen P, Paulson OB, Krabbe AA (1982) Invasive adenoma of the pituitary gland and chronic migrainous neuralgia. A rare coincidence or a causal relationship? *Cephalalgia* 2(1):25–28
- Hannerz J (1989) A case of parasellar meningioma mimicking cluster headache. *Cephalalgia* 9(4):265–269

4. Kuritzky A (1984) Cluster headache-like pain caused by an upper cervical meningioma. *Cephalalgia* 4(3):185–186
5. Bigal ME, Rapoport AM, Camel M (2003) Cluster headache as a manifestation of intracranial inflammatory myofibroblastic tumour: a case report with pathophysiological considerations. *Cephalalgia* 23(2):124–128
6. Taub E, Argoff CE, Winterkorn JM, Milhorat TH (1995) Resolution of chronic cluster headache after resection of a tentorial meningioma: case report. *Neurosurgery* 37(2):319–321 (discussion 21–2)
7. McBeath JG, Nanda A (2000) Case reports: sudden worsening of cluster headache: a signal of aneurysmal thrombosis and enlargement. *Headache* 40(8):686–688
8. West P, Todman D (1991) Chronic cluster headache associated with a vertebral artery aneurysm. *Headache* 31(4):210–212
9. Cremer PD, Halmagyi GM, Goadsby PJ (1995) Secondary cluster headache responsive to sumatriptan. *J Neurol Neurosurg Psychiatry* 59(6):633–634
10. Frigerio S, Buhler R, Hess CW, Sturzenegger M (2003) Symptomatic cluster headache in internal carotid artery dissection—consider anhidrosis. *Headache* 43(8):896–900
11. Rosebraugh CJ, Griebel DJ, DiPette DJ (1997) A case report of carotid artery dissection presenting as cluster headache. *Am J Med* 102(4):418–419
12. Muoz C, Diez-Tejedor E, Frank A, Barreiro P (1996) Cluster headache syndrome associated with middle cerebral artery arteriovenous malformation. *Cephalalgia* 16:202–205
13. Mani S, Deeter J (1982) Arteriovenous malformation of the brain presenting as a cluster headache—a case report. *Headache* 22(4):184–185
14. Gawel MJ, Willinsky RA, Krajewski A (1989) Reversal of cluster headache side following treatment of arteriovenous malformation. *Headache* 29(7):453–454
15. Hindfelt B, Olivecrona H (1991) Cerebral arteriovenous malformation and cluster-like headache. *Headache* 31(8):514–517
16. Molins A, Lopez M, Codina A, Titus F (1989) Symptomatic cluster headache? Apropos of four case reports. *Medi Clin* 92(5):181–183
17. Cid CG, Berciano J, Pascual J (2000) Retro-ocular headache with autonomic features resembling “continuous” cluster headache in lateral medullary infarction. *J Neurol Neurosurg Psychiatry* 69(1):134
18. Heidegger S, Mattfeldt T, Rieber A, Wikstroem M, Kern P, Kern W et al (1997) Orbito-sphenoidal *Aspergillus* infection mimicking cluster headache: a case report. *Cephalalgia* 17(6):676–679
19. Hunter CR, Mayfield FH (1949) Role of the upper cervical roots in the production of pain in the head. *Am J Surg* 78(5):743–751
20. Levyman C, Dagua Filho Ados S, Volpato MM, Settanni FA, de Lima WC (1991) Epidermoid tumour of the posterior fossa causing multiple facial pain—a case report. *Cephalalgia* 11(1):33–36
21. Narbone MC, D’Amico D, Di Maria F, Arena MG, Longo M (1991) Cluster-like headache and a median intracranial calcified lesion: case report. *Headache* 31(10):684–685
22. Gobel I, Trendelenburg AU, Cox SL, Meyer A, Starke K (2000) Electrically evoked release of [(3)H]noradrenaline from mouse cultured sympathetic neurons: release-modulating heteroreceptors. *J Neurochem* 75(5):2087–2094
23. De Marinis M, Zaccaria A, Faraglia V, Fiorani P, Maira G, Agnoli A (1991) Post-endarterectomy headache and the role of the oculosympathetic system. *J Neurol Neurosurg Psychiatry* 54(4):314–317
24. Bjorne A, Hindfelt B, Havelius U (1994) Recurrence of cluster headache after carotid thrombendarterectomy. *Headache* 34(4):230–233
25. Warner JS, Wamil AW, McLean MJ (1994) Acetazolamide for the treatment of chronic paroxysmal hemicrania. *Headache* 34(10):597–599
26. Goadsby PJ, Edvinsson L (1996) Neuropeptide changes in a case of chronic paroxysmal hemicrania—evidence for trigemino-parasympathetic activation. *Cephalalgia* 16(6):448–450
27. MacMillan JC, Nukada H (1989) Chronic paroxysmal hemicrania. *The New Zealand Med J* 102(868):251–252