

Angiogenesis (2010) 13:101–111
DOI 10.1007/s10456-010-9174-0

REVIEW PAPER

Magnetic resonance imaging of brain angiogenesis after stroke

Peter R. Seevinck · Lisette H. Deddens ·
Rick M. Dijkhuizen

Received: 27 April 2010 / Accepted: 1 June 2010 / Published online: 16 June 2010
© The Author(s) 2010. This article is published with open access at Springerlink.com

Abstract Stroke is a major cause of mortality and long-term disability worldwide. The initial changes in local perfusion and tissue status underlying loss of brain function are increasingly investigated with noninvasive imaging methods. In addition, there is a growing interest in imaging of processes that contribute to post-stroke recovery. In this review, we discuss the application of magnetic resonance imaging (MRI) to assess the formation of new vessels by angiogenesis, which is hypothesized to participate in brain plasticity and functional recovery after stroke. The excellent soft tissue contrast, high spatial and temporal resolution, and versatility render MRI particularly suitable to monitor the dynamic processes involved in vascular remodeling after stroke. Here we review recent advances in the field of MR imaging that are aimed at assessment of tissue perfusion and microvascular characteristics, including cerebral blood flow and volume, vascular density, size and integrity. The potential of MRI to noninvasively monitor the evolution of post-ischemic angiogenic processes is demonstrated from a variety of in vivo studies in experimental stroke models. Finally, we discuss some pitfalls and limitations that may critically affect the accuracy and interpretation of MRI-based measures of (neo)vascularization after stroke.

Keywords Angiogenesis · Magnetic resonance imaging · Stroke · Brain ischemia · Microvessel density ·

Microvessel size · Cerebral blood volume ·
Cerebral blood flow · Blood–brain barrier leakage ·
MRI

Introduction

Stroke is the result of occlusion or rupture of a brain artery, leading to loss of focal blood flow and brain function. Despite significant neurological deficits, most patients experience at least some degree of spontaneous recovery [1], which may be augmented by therapeutic intervention [2]. Currently, neuroprotective therapy after acute clinical stroke is restricted to the use of a single therapeutic agent, recombinant tissue plasminogen activator (rtPA), which should be given within 4.5 h after stroke to limit risk of hemorrhagic transformation [3]. However, experimental studies suggest that restorative pharmacological and cell-based therapies have potential to improve functional outcome when initiated 24 h up to weeks after stroke [2]. Such therapies amplify certain endogenous processes, some of which are also activated in the developing brain [4], that may contribute to spontaneous recovery after stroke. These events not only involve neuronal reorganization, but also include vascular remodeling through angiogenesis. Interestingly, there is an increasing amount of studies that has provided evidence for formation of new blood vessels after cerebral ischemia, and a possible significant role of angiogenesis in post-stroke recovery [5–10]. However, the exact pattern of neovascularization and its relation to restoration of function after stroke are still largely unresolved. Therefore, thorough characterization of the spatial and temporal profile of angiogenesis after ischemic stroke is of significant importance to elucidate its role in recovery and remodeling of neuronal tissue and ensuing functional

P. R. Seevinck (✉) · L. H. Deddens · R. M. Dijkhuizen (✉)
Biomedical MR Imaging and Spectroscopy Group, Image
Sciences Institute, University Medical Center Utrecht,
Yalelaan 2, 3584 CM Utrecht, The Netherlands
e-mail: P.Seevinck@umcutrecht.nl

R. M. Dijkhuizen
e-mail: rick@invivonmr.uu.nl

outcome, which may lead to new insights for further development of neurorestorative therapies.

Magnetic resonance imaging (MRI) provides a powerful tool to noninvasively assess the evolution of various indices that can characterize cerebral tissue status after stroke [11–14]. Over the last decade, different MRI methods have also been applied to measure angiogenesis-related processes. This review describes results from such studies in experimental stroke models and discusses the principles, potentials and pitfalls of MRI methods to assess brain angiogenesis after stroke. First, the physiological process of angiogenesis after stroke will be briefly introduced. The main emphasis will be on the methodology and application of different MR imaging techniques, with and without contrast enhancement, that enable noninvasive monitoring of developing and mature microvasculature for stroke research.

Angiogenesis after stroke

Angiogenesis is the formation of new blood vessels from existing vessels, which is a normal and vital process in tissue growth and development that may also occur under pathophysiological conditions, such as after stroke. The physiological cascade of angiogenesis after stroke is highly complex and has already been extensively described in recent reviews [5, 6, 8–10]. Here we restrict the description of post-stroke angiogenesis to a brief introduction of the stages of onset, formation and maturation of new blood vessels (schematically illustrated in Fig. 1). We refer to the

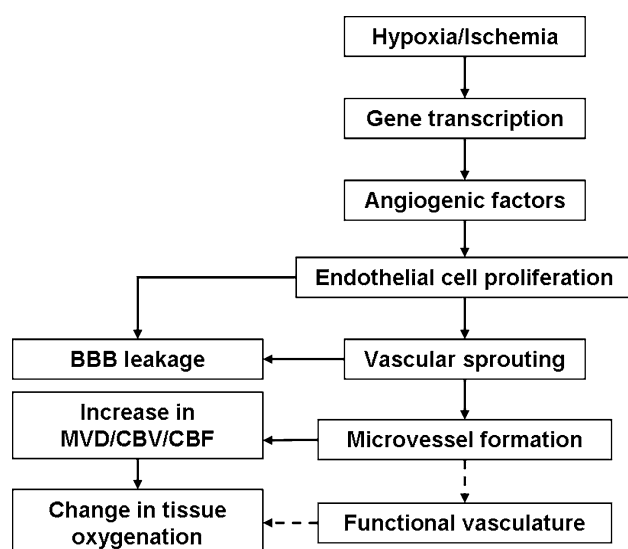

Fig. 1 Schematic representation of the cascade of events associated with angiogenesis after ischemic stroke. The physiological phenomena on the *left* side may be assessed with MRI (*BBB* blood–brain barrier, *MVD* microvessel density, *CBV* cerebral blood volume, *CBF* cerebral blood flow)

above reviews and references therein for more detailed explanation of the molecular and cellular aspects of angiogenesis after stroke.

Upon cessation of blood flow, the hypoxic/ischemic condition around a stroke lesion rapidly triggers transcription of a variety of genes that may be involved in the process of angiogenesis [6]. For example, the production of polypeptide growth factors, such as vascular endothelial growth factor (VEGF), and proinflammatory cytokines by residing brain cells and/or infiltrating inflammatory cells, creates a permissive environment for sprouting of proliferating endothelial cells [6, 8, 10]. It has been shown in rodent stroke models that proliferating endothelial cells form vascular buds that connect with small microvessels a few days after stroke (Fig. 2a–c). This stage of early angiogenesis is associated with a highly leaky blood–brain barrier (BBB) [15, 16]. From 1 week after stroke, significant increases in microvessel density have been reported [8]. With time of survival, the conglomerates of microvessels increase in size (Fig. 2d), potentially giving rise to an increased cerebral blood volume (CBV) and flow (CBF) [17, 18]. Furthermore, a decrease in vessel permeability can be seen over time [8], which is suggestive for remodeling of pericytes, astrocytes and other cells that are involved in BBB integrity.

Importantly, formation of new vessels after stroke may (1) contribute to recovery of tissue-at-risk by restoring metabolism in surviving neurons, (2) facilitate removal of necrotic debris, and/or (3) enhance supply of neurotrophic compounds for neuronal remodeling (e.g. synaptogenesis and neurite sprouting) [5, 6, 8–10, 19]. However, whether angiogenesis indeed gives rise to full-fledged functional vascular networks around a stroke lesion is still unclear and remains an important topic for further research.

MRI-based assessment of brain angiogenesis after stroke

In the last two decades, MRI has proven to be a valuable tool to investigate the spatiotemporal profile of ischemia-induced changes after stroke, mainly attributable to its capability to longitudinally evaluate a wide spectrum of structural and functional tissue characteristics. This versatility originates from the fact that contrast in MR images is dependent on intrinsic, biophysical tissue properties such as proton density, inter- and intramolecular magnetic interactions, oxygenation state, magnetic susceptibility, diffusion, perfusion and flow. These endogenous tissue characteristics influence the MRI signal by their effect on MR relaxation times (T_1 , T_2 and T_2^*) and water proton mobility, which can be exploited to generate image contrast. Additionally, exogenous contrast agents (e.g. gadolinium chelates and

Fig. 2 Scanning electron micrographs of vascular casts of rat brains after unilateral occlusion of the middle cerebral artery (MCA). Three days after MCA occlusion, vascular budding was visible at many sites in the ipsilateral cortex, involving both small and large vessels (**a** white arrows). Microvessels formed connections with surrounding proliferating vessels (**b, c** white arrows). With time of survival, the conglomerates of microvessels increase in size, forming a dense and chaotic microvasculature surrounding larger microvessels (**d**). Inserted bars denote the magnification in each figure. Reproduced from Ref. [77] with permission from Lippincott, Williams and Wilkins



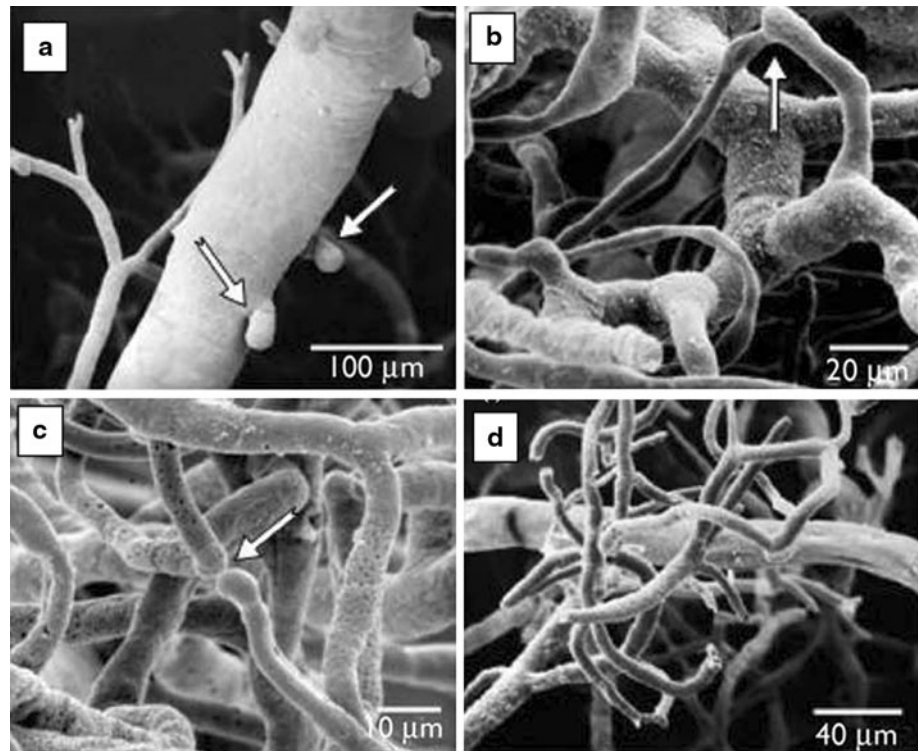

iron oxide particles) can be applied to enhance endogenous contrast-generating mechanisms. This can improve anatomical and/or physiological distinction, and may allow detection of otherwise indiscernible factors. In stroke research, both endogenous and exogenous MR contrast mechanisms have been exploited to assess cerebrovascular changes associated with angiogenesis. In the following sections the various MR imaging techniques that have been utilized to assess angiogenesis in the brain will be reviewed.

MRI of vessels, blood volume and perfusion

Probably the most intuitive way to evaluate the presence of angiogenic vessels is direct visualization of the newly formed vasculature by MR angiography [20]. However, the spatial resolution of MRI is currently limited to approximately 50 μm for small animal MR imaging, and to approximately 250 μm on clinical MRI scanners. Since angiogenic processes in brain tissue, such as endothelial sprouting and microvessel formation, take place at length scales that are at least one order of magnitude lower, direct depiction of remodeling of cerebrovascular structures is currently not feasible with MRI. Alternatively, hemodynamic parameters that are directly affected by angiogenesis, such as cerebral blood volume (CBV) and cerebral blood flow (CBF), can be measured with perfusion MR imaging techniques such as dynamic susceptibility contrast-enhanced (DSC-)MRI, steady state susceptibility contrast-

enhanced (ssCE-)MRI and arterial spin labeling (ASL). DSC- and ssCE-MRI are based on detection of signal changes induced by intravascularly injected exogenous contrast agents, while ASL exploits endogeneous contrast mechanisms involving magnetically labeled arterial water. The following paragraphs provide a brief introduction to these MRI methods. For more detailed information on the principles of the different perfusion MRI techniques, we refer the reader to specific reviews [21–23].

Dynamic susceptibility contrast-enhanced MRI

DSC-MRI allows calculation of cerebral hemodynamic parameters from the time-course of signal changes induced by the first passage of a paramagnetic contrast agent after intravenous injection [24]. The most commonly applied exogenous contrast agents are gadolinium chelates [25]. Their high magnetic susceptibility induces local magnetic field inhomogeneities. The consequent local shortening of T_2 and T_2^* leads to enhanced MR signal decay. By dynamically monitoring these signal changes in perfused tissue during the first passage of a bolus of injected contrast agent, hemodynamic parameters such as CBF, CBV and mean transit time (MTT) can be estimated from the linear relationship between contrast agent concentration and change in effective transverse relaxation rate ($\Delta R_2^* = \Delta(1/T_2^*)$), and the central volume theory [24, 25].

DSC-MRI has been successfully applied for spatiotemporal monitoring of changes in CBV in relation to

Fig. 3 Longitudinal changes in vascular density and CBF after 60 min of transient MCA occlusion in rats. Excised rat brains clearly show enhanced vascular density on the cortical surface of the ipsilateral hemisphere after MCA occlusion (a). Relative CBF maps (b) calculated from ASL experiments demonstrate a significantly increased CBF in the ipsilateral cortex from day 1 up to day 14 after MCA occlusion (c). Reproduced from Ref. [18] with permission from Lippincott Williams and Wilkins



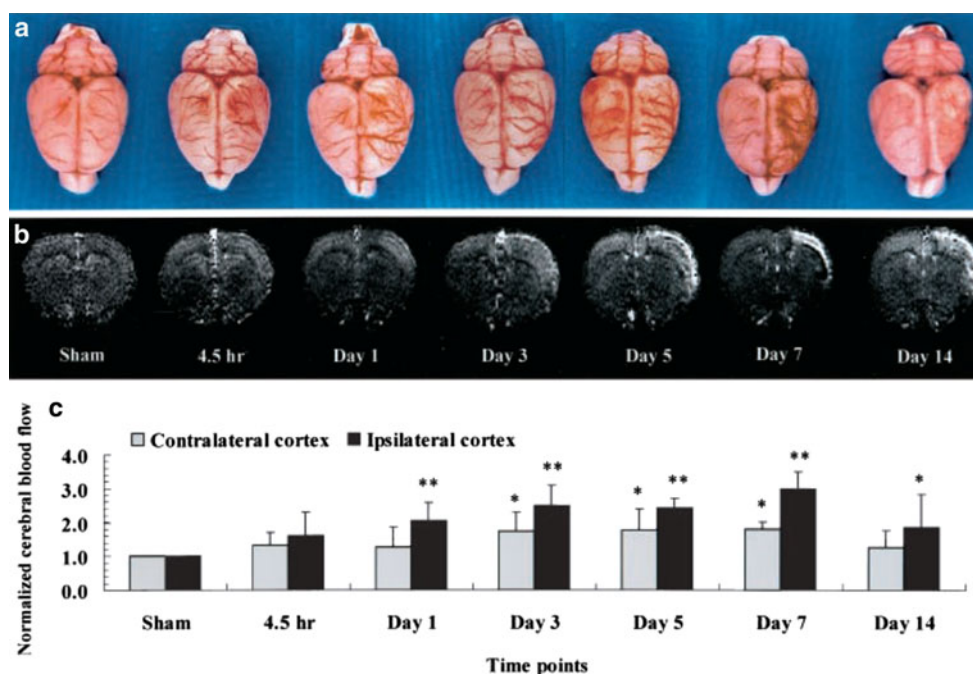

formation of new blood vessels in brain tumors, where a significant correlation was found between increase of relative CBV and histologically determined microvessel density and fractional blood volume [26]. In a rat stroke model, Lin et al. demonstrated with DSC-MRI that CBV was significantly enhanced in the ipsilateral cerebral cortex at 7 days after transient unilateral occlusion of the middle cerebral artery (MCA), which correlated with increased vessel density in the outer cortical layer [18]. Similarly, DSC-MRI has been applied to measure changes in CBV in a rat embolic stroke model after angiogenesis-promoting treatment with neuronal progenitor cells [27]. A coincident increase of CBV and vascular density was reported, suggesting a relationship between the elevated CBV and angiogenesis [27].

Arterial spin labeling

As mentioned above, CBF can also be determined with MRI without the use of exogenous contrast agents. In ASL, radiofrequency (RF) pulses are used to magnetically alter the status of water protons in arterial blood with respect to those in stationary tissue water, thereby generating an endogenous intravascular tracer [28, 29]. Assuming that the magnetically labeled arterial blood exchanges with tissue water at the level of the capillaries, CBF can in principle be quantified from a labeling experiment and a control experiment without magnetically labeled water protons, based on the theory of diffusible tracer kinetics [28, 30, 31].

ASL has been applied in a number of experimental stroke studies to estimate CBF in relation to angiogenesis.

In conjunction with an increased vascular density, which is clearly visible on the surface of the ipsilateral brain surface in Fig. 3a, Lin et al. demonstrated a significantly enhanced CBF in the perilesional cortex from day 1 to 14 after transient MCA occlusion in rats (Fig. 3b, c) [18]. Chopp and co-workers have reported that treatment with the vasodilator sildenafil enhanced angiogenesis and selectively increased the CBF level in the ischemic boundary in rats after embolic stroke [17, 32]. Furthermore, co-localization of the area with CBF improvement with regions with increased fractional anisotropy of white matter tissue was reported, pointing towards a link between angiogenesis and neuronal reorganization [32, 33].

Despite the significant information on tissue perfusion, MRI-based measurement of hemodynamics provides relatively low specificity for angiogenesis. For example, CBV and CBF increases may also arise in response to autoregulatory vasodilation or vessel recruitment due to arteriogenesis. Therefore, alternative MR methodologies that allow assessment of structural features of the microvasculature that may be more specifically related to angiogenesis have been recently proposed, which will be the subject of the following paragraph.

Steady state susceptibility contrast-enhanced MRI

As opposed to measurement of tissue perfusion from the dynamics of MR signal decay due to first passage of a contrast agent in DSC-MRI, ssCE-MRI allows estimation of blood volume, microvessel density and vessel size from steady state contrast-induced signal changes. In ssCE-MRI,

transverse relaxation rates R_2 and R_2^* are measured before and after administration of an intravascular contrast agent that establishes a high susceptibility difference, for quantitative purposes [34], and has a long blood half-life, for a prolonged acquisition time-window [35–37]. To that aim, ultrasmall superparamagnetic iron oxide (USPIO) particles have been most frequently applied [23]. The long circulating USPIOs generate a static magnetic field inhomogeneity around the vessels. Such field inhomogeneities affect spin echo and gradient echo transverse relaxation rates (R_2 and R_2^* , respectively) in a different way, dependent on many factors including concentration and susceptibility of the contrast agent, vessel diameter, fractional blood volume, tissue diffusion coefficient, magnetic field strength and MR imaging protocol (see references [38–41] for detailed MR physical background information on intravascular susceptibility contrast mechanisms). With mathematical modeling and Monte Carlo simulations it has been shown that changes in the transverse relaxation rate R_2 (i.e. ΔR_2), as a result of the application of an intravascular susceptibility contrast agent, are predominantly sensitive to small vessels ($< 10 \mu\text{m}$), while changes in the transverse relaxation rate R_2^* (i.e. ΔR_2^*) are sensitive to vessels of all sizes [34, 38–42]. This sensitivity of ΔR_2 for small vessels was exploited by Dunn et al. to enable quantification of the CBV increase associated with hypoxia-induced angiogenesis in rat brain, based on measurements of ΔR_2 in brain parenchyma and serum, and a verified linear dependence between ΔR_2 and contrast agent concentration [43]. When the local ΔR_2^* and susceptibility difference ($\Delta\chi$) are known, it has been shown from theory and simulations that the total blood volume fraction (BVf) can be estimated from the following equation [40, 41, 44].

$$\text{BVf} = 3/4(\pi)\Delta R_2^*/(\gamma\Delta\chi B_0) \quad (1)$$

In rat brain tumors, blood volume fractions determined using Eq. 1 were shown to correlate reasonably well with histological measurements [45, 46].

Beside estimation of blood volume, ssCE-MRI can provide specific details on vascular morphology. Dennie et al. have demonstrated that the ratio of the change in R_2^* and R_2 before and after contrast agent injection, i.e. $\Delta R_2^*/\Delta R_2$, directly relates to microvessel morphology [47], as had originally been predicted based on mathematical modeling [38]. A significant correlation between an increase of the $\Delta R_2^*/\Delta R_2$ ratio and an increase of the average histological vessel diameter was observed inside tumor tissue [47], which was attributed to enlarged diameters of angiogenic vessels [44–47]. Tropres et al. further developed this concept of vessel size imaging based on steady state contrast-enhanced relaxation rate shifts [44, 48], and defined the vessel size index (VSI), a measure of the average vessel radius [48].

$$\text{VSI}(\mu\text{m}) = 0.425(D/\gamma\Delta\chi B_0)^{1/2}(\Delta R_2^*/\Delta R_2)^{3/2} \quad (2)$$

Although good correlations between VSI and the histological vessel size have been reported [44], calculations of VSI have been based on estimations of the intravascular susceptibility difference ($\Delta\chi$) before and after injection of contrast agent, and the local diffusion coefficient (D) [34, 48, 49]. Since $\Delta\chi$ is difficult to determine under most in vivo conditions, Jensen and Chandra introduced the ratio $Q \equiv \Delta R_2/(\Delta R_2^*)^{2/3}$, which for a sufficiently high $\Delta\chi$, only depends on intrinsic tissue properties, and which should correlate with microvessel density (MVD) [49].

$$\text{MVD}(\text{mm}^{-2}) \approx Q^3/(4.725D) \quad (3)$$

Wu et al. have assessed the MVD in normal mouse brain based on the ratio Q , using a literature value for $D = 0.664 \mu\text{m}^2/\text{ms}$ [50]. This provided an average brain MVD of $282 \pm 43/\text{mm}^2$, which is in reasonable agreement with histologically determined values.

Recently, two studies have employed ssCE-MRI to assess vascular remodeling after experimental stroke [51, 52]. In a serial study in rats recovering from transient cerebral ischemia performed by Lin et al., an initial decrease in vascular density (based on the Q value) and an increase in vessel size (based on VSI) was observed in the reperfused cortex at day 1 and 3 [52]. Immunohistological analysis confirmed a similar decrease in microvessel density and increase in size of vessels with a diameter larger than $30 \mu\text{m}$. These observations were explained by a more pronounced effect of edema on compression of small capillaries as compared to large-sized vessels, leading to a shift in the calculated average vessel size. A significant increase of total CBV from day 3 to 14 in the affected hemisphere, based on ΔR_2^* , was speculated to be caused by improvement of collateral circulation in the relatively large microvessels. At days 14 and 21, increases in ΔR_2 (microvascular CBV) and Q (microvascular density) were noticed in the reperfused cortex, which was attributed to the surge of angiogenesis. In contrast, Bosomtwi et al. observed a lowered Q -based and histology-based MVD in recovered ischemic tissue at 2 weeks after embolic stroke in rats [51]. A possible explanation is that only a small part of the recovered region was highly angiogenic, which may have been obscured by the analysis of a relatively large region-of-interest [51].

The potential of ssCE-MRI to monitor changes in CBV, microvessel density and vessel size in a single experiment, is demonstrated in Fig. 4. We performed ssCE-MRI in rats at 7 days after 60 min transient unilateral MCA occlusion. R_2 and R_2^* maps were acquired pre- and post-administration of 16.5 mg/kg USPIO (Guerbet, Aulnay-sous-Bois, France). Figure 4 shows exemplary data from a rat with a

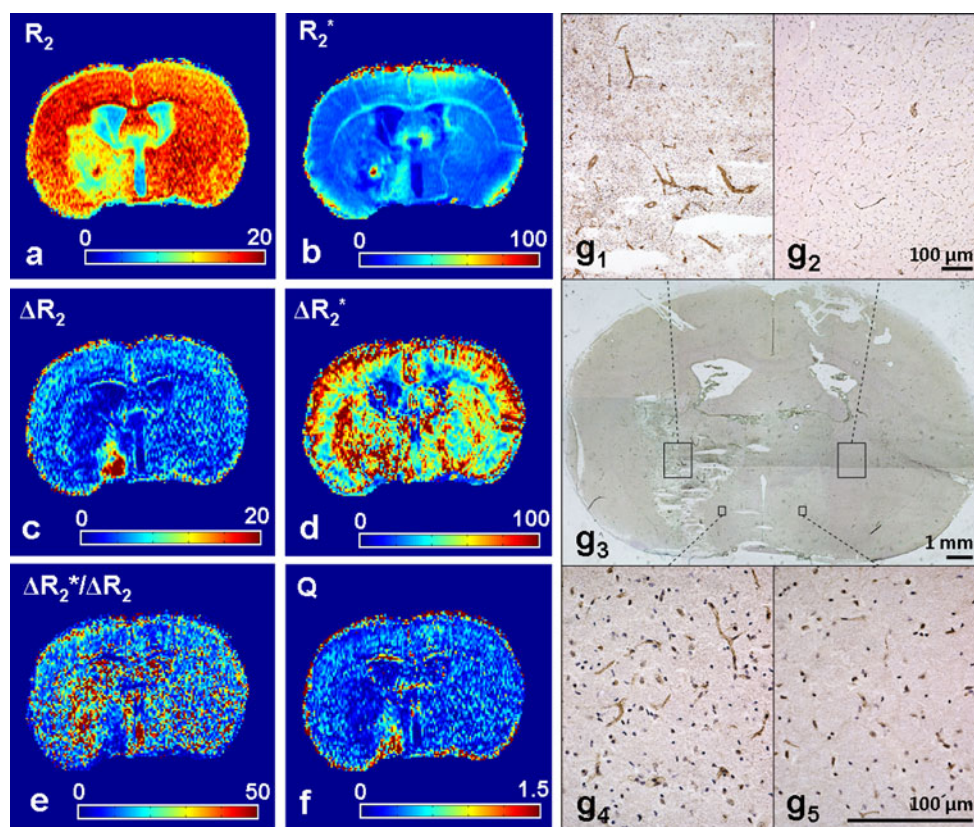

Fig. 4 MRI and histology of a coronal rat brain slice at 7 days after 60-min unilateral MCA occlusion, resulting in a subcortical infarct. Pre-contrast R_2 map displays the subcortical lesion with decreased R_2 (a). The hyperintense spot inside the lesion on the pre-contrast R_2 and R_2^* maps reflects a bleeding (a and b). The enhanced R_2 in the ipsilateral hypothalamus may be a sign of increased venous blood volume (b). This area exhibited an increased ΔR_2 value after administration of a superparamagnetic blood pool agent (USPIO), pointing toward an increase in the density of microvessels with a relatively small diameter (c). The high contrast-induced ΔR_2^* in the entire lesion is reflective of

increased total blood volume (d). The high $\Delta R_2^*/\Delta R_2$ ratio in the lesion is indicative of a relatively large vessel diameter (e), as was confirmed by histology with vessel staining with von Willebrand Factor (DAB-enhanced; brown) (nuclei were stained with hematoxylin (blue)) (g₁). The ipsilateral hypothalamic region exhibited a low value on the $\Delta R_2^*/\Delta R_2$ map, indicating a low vessel diameter. A high Q value was observed in this area (f), indicative of an enhanced MVD, which was confirmed by histology (g₄). Contralaterally, normal vessel size (g₂) and density (g₅) were observed (R_2 , R_2^* , ΔR_2 and ΔR_2^* are in units sec^{-1} , Q is in units $\text{sec}^{-1/3}$)

subcortical infarct. The pre-contrast R_2 map clearly depicts a unilateral lesion in the caudate putamen, characterized by a decreased R_2 value, i.e. prolonged T_2 , associated with vasogenic edema [13] (Fig. 4a). A hyperintense spot in the center of the lesion, which also revealed a high R_2^* value on the pre-contrast R_2^* map (Fig. 4b), corresponded with a bleeding identified with histology (Fig. 4g). The increased R_2^* can be explained by accumulation of paramagnetic deoxygenated blood [53]. The ΔR_2^* value (Fig. 4d), directly related to total BVf (Eq. 1), was increased in the lesion as compared to the contralateral hemisphere, suggestive of hyperperfusion. The ipsilateral hypothalamic region displayed an elevated ΔR_2 (Fig. 4c), which also revealed a high Q value (Fig. 4f), suggestive of an enhanced microvascular CBV and microvessel density, respectively. These findings are in agreement with results presented by Lin

et al. [52] as discussed in the previous paragraph. The relatively high pre-contrast R_2^* value in this region may have been caused by an enhanced venous blood volume, as was suggested by Ding et al. [33], which will be further elaborated on in the next section. The $\Delta R_2^*/\Delta R_2$ map shows a low value in this area, pointing toward a low average vessel size (Fig. 4e). In contrast, a high $\Delta R_2^*/\Delta R_2$ value was observed in the remaining part of the lesion, which suggests that the average vessel size was relatively high. Histology confirmed substantial presence of larger vessels in the lesion (Fig. 4g₁), as well as an increased microvessel density (Fig. 4g₄) in the area with a high Q value. Contralaterally, normal vessel size (Fig. 4g₂) and densities (Fig. 4g₅) were observed. Perls' Prussian Blue staining confirmed that USPIO had not extravasated (data not shown).

MRI of blood–brain barrier permeability and tissue oxygenation

Next to assessment of hemodynamic and morphologic changes related to vascular remodeling, MRI can provide information on BBB permeability and oxygenation state of brain tissue, which both are involved in the process of angiogenesis. BBB permeability can be investigated by dynamic contrast-enhanced MRI (DCE-MRI), in which changes in MR signal, as a result of leakage of an intravascularly injected contrast agent into the interstitial space, are dynamically monitored [54]. The oxygenation state of brain tissue can be investigated by exploiting the high magnetic susceptibility of deoxygenated hemoglobin [55]. Since venous blood is rich of deoxygenated hemoglobin, blood oxygenation level-dependent (BOLD) MRI may detect newly developed vasculature that is rich of venous blood [33]. Both methods will be briefly introduced in relation to their potential to evaluate angiogenesis after stroke.

Dynamic contrast-enhanced MRI

DCE-MRI measures the time-course of contrast-induced changes of the T_1 relaxation time constant due to contrast agent extravasation into tissue. Since the tissue T_1 is directly related to the intravascular and parenchymal concentration of the contrast agent, one can estimate the blood-to-brain transfer constant, K_i , by locally assessing the

dynamics of the signal intensity of a time-series of T_1 -weighted MR images, or T_1 maps, with tracer kinetic models [54, 56, 57]. In experimental stroke research, DCE-MRI with gadolinium chelates has been employed to quantify BBB integrity [16, 17, 27, 33, 52, 58–61]. BBB breakdown develops within hours after the onset of brain ischemia [16, 58, 62], which has been associated with a variety of pathophysiological processes, including the initial inflammatory response and upregulation of the vascular permeability factor VEGF [10, 63]. Interestingly, a significant increase of K_i has been observed with DCE-MRI at later time points after stroke as well, which has been hypothesized to be associated with angiogenesis [17, 27, 33, 52, 59]. Chopp and co-workers have reported that K_i peaks around 2 weeks after experimental stroke, coincident with increases in CBF, CBV and vessel density in the same regions, and they have proposed K_i as an additional marker for angiogenesis [27, 59]. Experimental angiogenesis-promoting treatment with sildenafil was reported to accelerate the dynamics of the BBB leakage [33] (Fig. 5).

Blood oxygenation level-dependent MRI

With BOLD MRI, the local magnetic field disturbances induced by the relatively high magnetic susceptibility of deoxygenated hemoglobin are exploited, which provides T_2 contrast on spin echo images [64] and T_2^* contrast on gradient echo images [55]. The effect observed on gradient echo images is much larger, since apart from dephasing

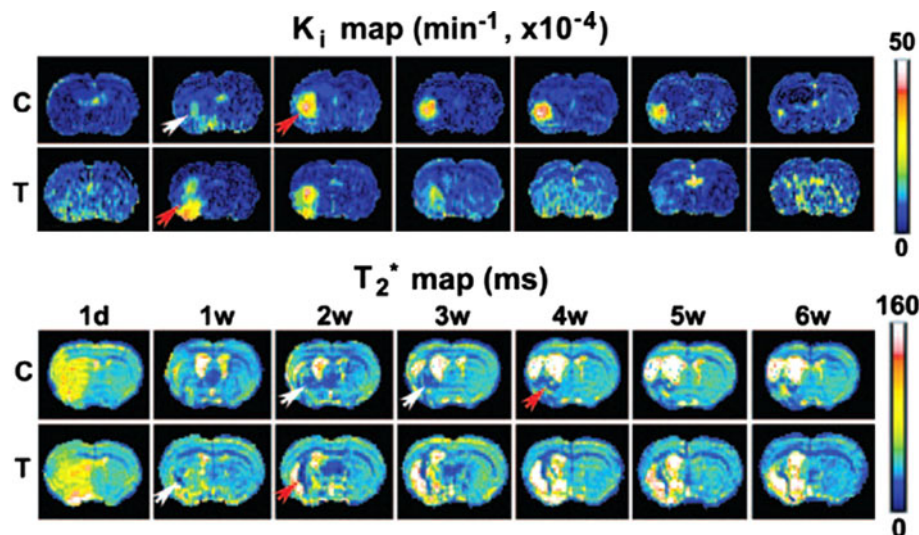

Fig. 5 Maps of K_i and T_2^* at different time points (1 day–6 weeks) after unilateral embolic stroke in a saline-treated control rat (C) and in a sildenafil-treated rat (T). In the control rat (first row), K_i inside the lesion was elevated from 1 week on, indicative of BBB disruption, which peaked between 2 and 5 weeks after stroke. In a rat treated with angiogenesis-promoting sildenafil (second row), increase of K_i was observed earlier and lasted shorter. Red arrows indicate

significantly increased K_i values. In these presumably angiogenic regions, T_2^* values were significantly decreased, at 4 or 2 weeks after stroke in saline- (third row) and sildenafil-treated rats (fourth row), respectively. Red arrows indicate significantly decreased T_2^* values. Reproduced from Ref. [33] with permission from Lippincott Williams and Wilkins

due to diffusion through local magnetic field gradients, all static dephasing is refocused in spin echo images [40, 64]. Ding et al. have recently evaluated the potential of T_2^* -weighted imaging to identify angiogenesis in post-stroke rat brain [33]. They observed a shorter T_2^* , indicative of more deoxygenated blood, in perilesional areas of placebo- and sildenafil-treated rats starting at 1 and 2 weeks after stroke, respectively, which was hypothesized to arise from maturing angiogenic venous structures. This was verified with susceptibility weighted imaging, a variant of T_2^* -weighted MRI that includes phase information [65, 66], which clearly enhanced the contrast of the areas with increased magnetic susceptibility [33]. Furthermore, regions exhibiting a decreased T_2^* value spatially matched with regions with high vascular permeability, based on K_i measurements (Fig. 5). In another study from the same group, T_2^* shortening in the ischemic hemisphere corresponded spatiotemporally with increasing CBF and tissue fractional anisotropy, which would reflect a close relationship between angiogenesis and neuronal remodeling [32] (Table 1).

Discussion and future perspectives

In the search for neuroprotective and neurorestorative therapies aiming to improve functional outcome after stroke, a better understanding of the endogenous processes involved in spontaneous recovery after stroke is of major importance. A healthy tissue perfusion status, responsible for providing nutrients and oxygen and allowing clean-up of waste products, is critical for mediating functional recovery after brain injury. This process could be significantly augmented by vascular remodeling through angiogenesis. Therefore, the prospect to noninvasively assess

physiological and structural characteristics of such events would improve our knowledge on brain plasticity, and may eventually help us to direct functional outcome of stroke to our benefit. This review illustrates how MRI can be applied to noninvasively monitor the evolution of various post-ischemic processes related to angiogenesis in the brain. The presented studies demonstrate that MR imaging enables assessment of a variety of (micro)vascular characteristics, such as cerebral blood flow and volume, vascular density and vessel size, BBB integrity and blood oxygenation.

Despite its potential, we need to also be aware of several pitfalls and limitations related to the application of MRI as a tool for evaluating angiogenesis after stroke. For example, an increase in K_i , i.e. contrast agent leakage, and shortening of T_2^* , i.e. more deoxygenated blood, which has been found in relation to angiogenesis [33], may also arise as a result of BBB disruption and hemorrhage in response to vascular pathology [67]. Furthermore, MRI measurements of tissue perfusion and microvascular characteristics (CBF, CBV, K_i , MVD and VSI) rely on algorithms that are based on relatively basic biophysical and mathematical models that may be inaccurate under complex or altered conditions, as is the case in stroke pathophysiology. The methodological difficulties related to the models used in DSC-MRI and ASL to quantify perfusion, especially under abnormal flow conditions, have been extensively reviewed [21, 22, 68–70]. Furthermore, from a physiological point of view, an increase in CBF and CBV, which has been associated with post-stroke angiogenesis, may not be exclusively specific to neovascularization, as vasodilatation of existing vessels and collateral flow may also contribute. Hence, the combination of perfusion imaging with additional MR methods that provide information on microvessel density and vessel size may help elucidating the complex interdependence between CBF, CBV, MVD and

Table 1 MRI techniques, parameters, and contrast types and mechanisms to assess tissue characteristics related to vascular remodeling through angiogenesis

MRI technique	Parameter		Contrast		References
	Physiological	MRI	Mechanism	Type	
Angiography	Vascular anatomy	–	Tracer inflow	Endogenous/exogenous	[20]
DSC-MRI	CBF CBV	ΔR_2^*	$\Delta\chi$, contrast passage	Exogenous	[17, 18, 32, 52, 78]
ASL	CBF	Magnetically labeled arterial water	Tracer inflow	Endogenous	[18, 32, 33, 78]
ssCE-MRI	BVf_{total}	ΔR_2^*	$\Delta\chi$, pre- and post-contrast	Exogenous	[45, 46]
	$BVf_{\text{microvascular}}$	ΔR_2			[43]
	Vessel size	$\Delta R_2^*/\Delta R_2$			[34, 44–48]
	Vessel density	$\Delta R_2/(\Delta R_2^*)^{2/3}$			[49–52]
DCE-MRI	BBB permeability	K_i	T_1 , pre- and post-contrast	Exogenous	[16, 17, 27, 33, 52, 54, 57–61]
BOLD	Oxygenation	ΔR_2 , ΔR_2^*	$\Delta\chi$, deoxyHb	Endogenous	[33, 55, 64, 79]

VSI. This can be accomplished with ssCE-MRI, as discussed in this review. Theoretical modeling as well as Monte Carlo simulations have demonstrated the ability to quantify MVD and VSI with ssCE-MRI [34, 42, 44, 48, 49], however, in practice MVD and VSI are typically qualitatively expressed [47, 52]. Quantification of microvessel density and size based on in vivo MRI measurements have been reported based on assumptions of the diffusion coefficient D and susceptibility difference $\Delta\chi$ [50, 51]. Since D may considerably change under specific pathological conditions, and post-contrast $\Delta\chi$ will vary between subjects, it can be expected that defining D and $\Delta\chi$ based on literature values will affect the accuracy of quantitative MVD and VSI measurements. In addition, large variations of Q values, as well as $\Delta R_2^*/\Delta R_2$ ratios, have been reported for rat brain [44, 48–52], which may be explained by additional biophysical assumptions and generalizations. First, the vascular network is assumed to consist of randomly oriented straight cylinders, ignoring the influence of curvature. Second, the vessel diameter within tissue-of-interest is often approximated at a single diameter. Third, isotropic diffusion is assumed. Fourth, computations rely on an intact BBB. Obviously, variations and alterations in these factors can lead to under- or overestimation of MVD and VSI calculations. Elucidation of the influence of these aspects in ssCE-MRI is critical for adequate use of this promising approach in assessing vascular characteristics in healthy and pathological brain.

A promising new MRI approach that may enable direct detection of angiogenesis is molecular imaging with contrast agents that are targeted to specific molecular markers of vascular remodeling. In oncology, MR-based molecular imaging with $\alpha_v\beta_3$ -integrin-targeted paramagnetic nanoparticles has already demonstrated its potential to monitor tumor angiogenesis [71–73]. A clear example of the potential of in vivo molecular imaging of angiogenesis after stroke has recently been presented by Cai et al., who used positron emission tomography (PET) to measure upregulation of VEGF receptors with radioactively-labeled VEGF in the ischemic rat brain. For noninvasive monitoring of kinetics of expression of molecular markers, nuclear imaging techniques are valuable, however, their relatively low resolution, requirement of a radioactive tracer and lack of anatomical reference, are significant drawbacks that may be overcome by development of MR-based molecular imaging. A potential innovative way to monitor the onset of vascular remodeling in a very early stage with MRI, may be accomplished with MR reporter genes, which allow noninvasive assessment of expression of a gene of interest together with synthesis of an MR detectable by-product, such as endogenous paramagnetic ferritin [74–76].

In conclusion, in this review we have presented recent developments in the field of MR imaging that enable in

vivo assessment of different physiological parameters, e.g. tissue perfusion and microvascular morphology, that can shed light on various aspects related to angiogenesis after stroke. These developments may provide important new insights into the role of vascular remodeling in brain plasticity and functional recovery after stroke, and may be valuable for monitoring of possible future therapies designed to promote (neo)vascularization in stroke patients.

Acknowledgments The research leading to these results has received funding from the Netherlands Organization for Scientific Research (NWO) (VIDI 917.76.347), the Netherlands Ministries of Economic Affairs and Education, Culture and Science through the NL Agency project TARGET MR-IT, and the European Union's Seventh Framework Programme (FP7/2007-2013) under grant agreements no 201024 and no 202213 (European Stroke Network). Annette van der Toorn, Ivo Tiebosch, Bas Oude Munnink and Elga de Vries are gratefully acknowledged for technical support and advice, as well as Laboratoire Guerbet (Aulnay-sous-Bois, France) for kindly providing the USPIO contrast agent P904.

Open Access This article is distributed under the terms of the Creative Commons Attribution Noncommercial License which permits any noncommercial use, distribution, and reproduction in any medium, provided the original author(s) and source are credited.

References

1. Cramer SC (2008) Repairing the human brain after stroke: I. Mechanisms of spontaneous recovery. *Ann Neurol* 63:272–287
2. Cramer SC (2008) Repairing the human brain after stroke. II. Restorative therapies. *Ann Neurol* 63:549–560
3. Hacke W, Kaste M, Bluhmki E et al (2008) Thrombolysis with alteplase 3 to 4.5 hours after acute ischemic stroke. *N Engl J Med* 359:1317–1329
4. Cramer SC, Chopp M (2000) Recovery recapitulates ontogeny. *Trends Neurosci* 23:265–271
5. Arai K, Jin G, Navaratna D et al (2009) Brain angiogenesis in developmental and pathological processes: neurovascular injury and angiogenic recovery after stroke. *FEBS J* 276:4644–4652
6. Beck H, Plate KH (2009) Angiogenesis after cerebral ischemia. *Acta Neuropathol* 117:481–496
7. Krupinski J, Kaluza J, Kumar P et al (1994) Role of angiogenesis in patients with cerebral ischemic stroke. *Stroke* 25:1794–1798
8. Slevin M, Kumar P, Gaffney J et al (2006) Can angiogenesis be exploited to improve stroke outcome? Mechanisms and therapeutic potential. *Clin Sci (Lond)* 111:171–183
9. Hayashi T, Deguchi K, Nagotani S et al (2006) Cerebral ischemia and angiogenesis. *Curr Neurovasc Res* 3:119–129
10. Zhang Z, Chopp M (2002) Vascular endothelial growth factor and angiopoietins in focal cerebral ischemia. *Trends Cardiovasc Med* 12:62–66
11. Bardutzky J, Shen Q, Henninger N et al (2007) Characterizing tissue fate after transient cerebral ischemia of varying duration using quantitative diffusion and perfusion imaging. *Stroke* 38:1336–1344
12. Farr TD, Wegener S (2010) Use of magnetic resonance imaging to predict outcome after stroke: a review of experimental and clinical evidence. *J Cereb Blood Flow Metab* 30(4):703–717

13. Dijkhuizen RM, Nicolay K (2003) Magnetic resonance imaging in experimental models of brain disorders. *J Cereb Blood Flow Metab* 23:1383–1402
14. Baird AE, Warach S (1998) Magnetic resonance imaging of acute stroke. *J Cereb Blood Flow Metab* 18:583–609
15. Sandoval KE, Witt KA (2008) Blood-brain barrier tight junction permeability and ischemic stroke. *Neurobiol Dis* 32:200–219
16. Durukan A, Marinkovic I, Strbian D et al (2009) Post-ischemic blood-brain barrier leakage in rats: one-week follow-up by MRI. *Brain Res* 1280:158–165
17. Li L, Jiang Q, Zhang L et al (2007) Angiogenesis and improved cerebral blood flow in the ischemic boundary area detected by MRI after administration of sildenafil to rats with embolic stroke. *Brain Res* 1132:185–192
18. Lin TN, Sun SW, Cheung WM et al (2002) Dynamic changes in cerebral blood flow and angiogenesis after transient focal cerebral ischemia in rats. Evaluation with serial magnetic resonance imaging. *Stroke* 33:2985–2991
19. Manoonkitiwongsa PS, Jackson-Friedman C, McMillan PJ et al (2001) Angiogenesis after stroke is correlated with increased numbers of macrophages: the clean-up hypothesis. *J Cereb Blood Flow Metab* 21:1223–1231
20. Oostendorp M, Post MJ, Backes WH (2009) Vessel growth and function: depiction with contrast-enhanced MR imaging. *Radiology* 251:317–335
21. Barbier EL, Lamalle L, Decors M (2001) Methodology of brain perfusion imaging. *J Magn Reson Imaging* 13:496–520
22. Calamante F, Thomas DL, Pell GS et al (1999) Measuring cerebral blood flow using magnetic resonance imaging techniques. *J Cereb Blood Flow Metab* 19:701–735
23. Wu EX, Tang H, Jensen JH (2004) Applications of ultrasmall superparamagnetic iron oxide contrast agents in the MR study of animal models. *NMR Biomed* 17:478–483
24. Rosen BR, Belliveau JW, Vevea JM et al (1990) Perfusion imaging with NMR contrast agents. *Magn Reson Med* 14:249–265
25. Villringer A, Rosen BR, Belliveau JW et al (1988) Dynamic imaging with lanthanide chelates in normal brain: contrast due to magnetic susceptibility effects. *Magn Reson Med* 6:164–174
26. Pathak AP, Schmainda KM, Ward BD et al (2001) MR-derived cerebral blood volume maps: issues regarding histological validation and assessment of tumor angiogenesis. *Magn Reson Med* 46:735–747
27. Jiang Q, Zhang ZG, Ding GL et al (2005) Investigation of neural progenitor cell induced angiogenesis after embolic stroke in rat using MRI. *Neuroimage* 28:698–707
28. Detre JA, Leigh JS, Williams DS et al (1992) Perfusion imaging. *Magn Reson Med* 23:37–45
29. Williams DS, Detre JA, Leigh JS et al (1992) Magnetic resonance imaging of perfusion using spin inversion of arterial water. *Proc Natl Acad Sci USA* 89:212–216
30. Calamante F, Williams SR, van Bruggen N et al (1996) A model for quantification of perfusion in pulsed labelling techniques. *NMR Biomed* 9:79–83
31. Buxton RB, Frank LR, Wong EC et al (1998) A general kinetic model for quantitative perfusion imaging with arterial spin labeling. *Magn Reson Med* 40:383–396
32. Ding G, Jiang Q, Li L et al (2008) Magnetic resonance imaging investigation of axonal remodeling and angiogenesis after embolic stroke in sildenafil-treated rats. *J Cereb Blood Flow Metab* 28:1440–1448
33. Ding G, Jiang Q, Li L et al (2008) Angiogenesis detected after embolic stroke in rat brain using magnetic resonance T2*WI. *Stroke* 39:1563–1568
34. Kiselev VG, Strecker R, Ziyeh S et al (2005) Vessel size imaging in humans. *Magn Reson Med* 53:553–563
35. Enochs WS, Harsh G, Hochberg F et al (1999) Improved delineation of human brain tumors on MR images using a long-circulating, superparamagnetic iron oxide agent. *J Magn Reson Imaging* 9:228–232
36. Corot C, Violas X, Robert P et al (2003) Comparison of different types of blood pool agents (P792, MS325, USPIO) in a rabbit MR angiography-like protocol. *Invest Radiol* 38:311–319
37. Hamberg LM, Boccacini P, Stranjalis G et al (1996) Continuous assessment of relative cerebral blood volume in transient ischemia using steady state susceptibility-contrast MRI. *Magn Reson Med* 35:168–173
38. Boxerman JL, Hamberg LM, Rosen BR et al (1995) MR contrast due to intravascular magnetic susceptibility perturbations. *Magn Reson Med* 34:555–566
39. Kennan RP, Zhong J, Gore JC (1994) Intravascular susceptibility contrast mechanisms in tissues. *Magn Reson Med* 31:9–21
40. Kiselev VG, Posse S (1999) Analytical model of susceptibility-induced MR signal dephasing: effect of diffusion in a microvascular network. *Magn Reson Med* 41:499–509
41. Yablonskiy DA, Haacke EM (1994) Theory of NMR signal behavior in magnetically inhomogeneous tissues: the static dephasing regime. *Magn Reson Med* 32:749–763
42. Pathak AP, Ward BD, Schmainda KM (2008) A novel technique for modeling susceptibility-based contrast mechanisms for arbitrary microvascular geometries: the finite perturber method. *Neuroimage* 40:1130–1143
43. Dunn JF, Roche MA, Springett R et al (2004) Monitoring angiogenesis in brain using steady-state quantification of DeltaR2 with MION infusion. *Magn Reson Med* 51:55–61
44. Tropes I, Grimault S, Vaeth A et al (2001) Vessel size imaging. *Magn Reson Med* 45:397–408
45. Valable S, Lemasson B, Farion R et al (2008) Assessment of blood volume, vessel size, and the expression of angiogenic factors in two rat glioma models: a longitudinal in vivo and ex vivo study. *NMR Biomed* 21:1043–1056
46. Beaumont M, Lemasson B, Farion R et al (2009) Characterization of tumor angiogenesis in rat brain using iron-based vessel size index MRI in combination with gadolinium-based dynamic contrast-enhanced MRI. *J Cereb Blood Flow Metab* 29:1714–1726
47. Dennie J, Mandeville JB, Boxerman JL et al (1998) NMR imaging of changes in vascular morphology due to tumor angiogenesis. *Magn Reson Med* 40:793–799
48. Tropes I, Lamalle L, Peoc'h M et al (2004) In vivo assessment of tumoral angiogenesis. *Magn Reson Med* 51:533–541
49. Jensen JH, Chandra R (2000) MR imaging of microvasculature. *Magn Reson Med* 44:224–230
50. Wu EX, Tang H, Jensen JH (2004) High-resolution MR imaging of mouse brain microvasculature using the relaxation rate shift index Q. *NMR Biomed* 17:507–512
51. Bosomtvi A, Jiang Q, Ding GL et al (2008) Quantitative evaluation of microvascular density after stroke in rats using MRI. *J Cereb Blood Flow Metab* 28:1978–1987
52. Lin CY, Chang C, Cheung WM et al (2008) Dynamic changes in vascular permeability, cerebral blood volume, vascular density, and size after transient focal cerebral ischemia in rats: evaluation with contrast-enhanced magnetic resonance imaging. *J Cereb Blood Flow Metab* 28:1491–1501
53. Atlas SW, Thulborn KR (1998) MR detection of hyperacute parenchymal hemorrhage of the brain. *AJNR Am J Neuroradiol* 19:1471–1477
54. Tofts PS, Kermode AG (1991) Measurement of the blood-brain barrier permeability and leakage space using dynamic MR imaging. 1. Fundamental concepts. *Magn Reson Med* 17:357–367
55. Ogawa S, Lee TM, Kay AR et al (1990) Brain magnetic resonance imaging with contrast dependent on blood oxygenation. *Proc Natl Acad Sci USA* 87:9868–9872

56. Patlak CS, Blasberg RG, Fenstermacher JD (1983) Graphical evaluation of blood-to-brain transfer constants from multiple-time uptake data. *J Cereb Blood Flow Metab* 3:1–7
57. Tofts PS, Brix G, Buckley DL et al (1999) Estimating kinetic parameters from dynamic contrast-enhanced T(1)-weighted MRI of a diffusable tracer: standardized quantities and symbols. *J Magn Reson Imaging* 10:223–232
58. Kastrup A, Engelhorn T, Beaulieu C et al (1999) Dynamics of cerebral injury, perfusion, and blood-brain barrier changes after temporary and permanent middle cerebral artery occlusion in the rat. *J Neurol Sci* 166:91–99
59. Li L, Jiang Q, Zhang L et al (2006) Ischemic cerebral tissue response to subventricular zone cell transplantation measured by iterative self-organizing data analysis technique algorithm. *J Cereb Blood Flow Metab* 26:1366–1377
60. Ewing JR, Knight RA, Nagaraja TN et al (2003) Patlak plots of Gd-DTPA MRI data yield blood-brain transfer constants concordant with those of ¹⁴C-sucrose in areas of blood-brain opening. *Magn Reson Med* 50:283–292
61. Jiang Q, Ewing JR, Ding GL et al (2005) Quantitative evaluation of BBB permeability after embolic stroke in rat using MRI. *J Cereb Blood Flow Metab* 25:583–592
62. Belayev L, Busto R, Zhao W et al (1996) Quantitative evaluation of blood-brain barrier permeability following middle cerebral artery occlusion in rats. *Brain Res* 739:88–96
63. Dvorak HF, Brown LF, Detmar M et al (1995) Vascular permeability factor/vascular endothelial growth factor, microvascular hyperpermeability, and angiogenesis. *Am J Pathol* 146:1029–1039
64. Bandettini PA, Wong EC, Jesmanowicz A et al (1994) Spin-echo and gradient-echo epi of human brain activation using bold contrast – a comparative-study at 1.5 T. *NMR Biomed* 7: 12–20
65. Haacke EM, Xu Y, Cheng YC et al (2004) Susceptibility weighted imaging (SWI). *Magn Reson Med* 52:612–618
66. Reichenbach JR, Venkatesan R, Schillinger DJ et al (1997) Small vessels in the human brain: MR venography with deoxyhemoglobin as an intrinsic contrast agent. *Radiology* 204:272–277
67. Lee JM, Zhai G, Liu Q et al (2007) Vascular permeability precedes spontaneous intracerebral hemorrhage in stroke-prone spontaneously hypertensive rats. *Stroke* 38:3289–3291
68. Ostergaard L, Weisskoff RM, Chesler DA et al (1996) High resolution measurement of cerebral blood flow using intravascular tracer bolus passages. Part I: Mathematical approach and statistical analysis. *Magn Reson Med* 36:715–725
69. Ostergaard L, Sorensen AG, Kwong KK et al (1996) High resolution measurement of cerebral blood flow using intravascular tracer bolus passages. Part II: Experimental comparison and preliminary results. *Magn Reson Med* 36:726–736
70. Wu O, Ostergaard L, Koroshetz WJ et al (2003) Effects of tracer arrival time on flow estimates in MR perfusion-weighted imaging. *Magn Reson Med* 50:856–864
71. Mulder WJ, Strijkers GJ, Habets JW et al (2005) MR molecular imaging and fluorescence microscopy for identification of activated tumor endothelium using a bimodal lipidic nanoparticle. *FASEB J* 19:2008–2010
72. Sipkins DA, Chersesh DA, Kazemi MR et al (1998) Detection of tumor angiogenesis in vivo by alphaVbeta3-targeted magnetic resonance imaging. *Nat Med* 4:623–626
73. Winter PM, Schmieder AH, Caruthers SD et al (2008) Minute dosages of alpha(nu)beta3-targeted fumagillin nanoparticles impair Vx-2 tumor angiogenesis and development in rabbits. *FASEB J* 22:2758–2767
74. Gilad AA, Winnard PT Jr, van Zijl PC et al (2007) Developing MR reporter genes: promises and pitfalls. *NMR Biomed* 20:275–290
75. Cohen B, Dafni H, Meir G et al (2005) Ferritin as an endogenous MRI reporter for noninvasive imaging of gene expression in C6 glioma tumors. *Neoplasia* 7:109–117
76. Genove G, DeMarco U, Xu H et al (2005) A new transgene reporter for in vivo magnetic resonance imaging. *Nat Med* 11:450–454
77. Krupinski J, Stroemer P, Slevin M et al (2003) Three-dimensional structure and survival of newly formed blood vessels after focal cerebral ischemia. *Neuroreport* 14:1171–1176
78. Bratane BT, Walvick RP, Corot C et al (2010) Characterization of gadolinium-based dynamic susceptibility contrast perfusion measurements in permanent and transient MCAO models with volumetric based validation by CASL. *J Cereb Blood Flow Metab* 30:336–342
79. Prinster A, Pierpaoli C, Turner R et al (1997) Simultaneous measurement of DeltaR2 and DeltaR2* in cat brain during hypoxia and hypercapnia. *Neuroimage* 6:191–200