



POSTER PRESENTATION

Open Access

Rapid imaging of peripheral vascular calcifications using in-phase, two-dimensional radial flash at 3 Tesla

Robert R Edelman^{1,2*}, Marcos P Ferreira Botelho¹, Amit Pursnani^{1,3}, Shivraman Giri⁴, Ioannis Koktzoglou^{1,3}

From 19th Annual SCMR Scientific Sessions
Los Angeles, CA, USA. 27-30 January 2016

Background

The presence of dense peripheral vascular calcifications has negative prognostic implications in patients with peripheral arterial disease. In addition, the presence of dense calcifications may alter the choice of peripheral access site for patients undergoing percutaneous revascularization or TAVR procedures. Peripheral MR angiography is commonly used as an alternative to CT angiography for the evaluation of patients with PAD. While peripheral vascular calcifications are readily depicted with CT angiography, they are inapparent with MR angiography. We have previously demonstrated the ability of tailored 3D acquisitions to detect peripheral vascular calcifications [1]. However, these acquisitions are time-consuming and sensitive to patient motion. In order to overcome these limitations, we developed an alternative 2D approach using an in-phase radial FLASH pulse sequence. The technique was evaluated in patients with peripheral vascular calcifications, using CT as the reference standard.

Methods

The study was approved by the institutional IRB. Patients were recruited based on the presence of dense ilio-femoral vascular calcifications on peripheral CT angiography. Imaging was performed on a 3 Tesla MAGNETOM Verio (Siemens, Erlangen, Germany) MRI system using a prototype 2D spoiled gradient-echo (FLASH) pulse sequence, in-phase echo time of 2.46 ms, radial k-space trajectory with equidistant azimuthal view angle increments. Slice thickness was 2.1 mm, in-plane resolution 0.7 mm, inter-view spacing 5 ms, 2 signal

averages, scan time per slice of 10 sec. A quiescent-interval slice-selective (QISS) non-contrast MR angiogram was used as the vessel localizer. Radial FLASH images were acquired in oblique coronal and axial planes through the ilio-femoral vessels and abdominal aorta during quiet breathing.

Results

Aortic and ilio-femoral vascular calcifications appeared uniformly dark and contrasted with higher signal from the vessel lumen, fat, and muscle. The location and size of the calcifications showed excellent correlation with CT angiography. Free-breathing radial FLASH images of the abdominal aorta showed no ghosting artifact and sharply delineated the aortic wall calcifications.

Conclusions

Peripheral vascular calcifications can be rapidly imaged using an in-phase, 2D radial FLASH technique. The use of a 2D sequential slice acquisition and radial k-space trajectory minimized sensitivity to respiratory and bowel motion, allowing evaluation of the aorta and pelvic arteries which is otherwise problematic using a 3D acquisition. Dark bands from chemical shift artifacts that can mimic low signal from vascular calcifications were absent due to the use of an in-phase radial acquisition.

Authors' details

¹Radiology, NorthShore University HealthSystem, Evanston, IL, USA.

²Radiology, Feinberg School of Medicine, Northwestern University, Chicago, IL, USA. ³Radiology, Pritzker School of Medicine, University of Chicago, Chicago, IL, USA. ⁴Siemens Healthcare, Chicago, IL, USA.

¹Radiology, NorthShore University HealthSystem, Evanston, IL, USA
Full list of author information is available at the end of the article

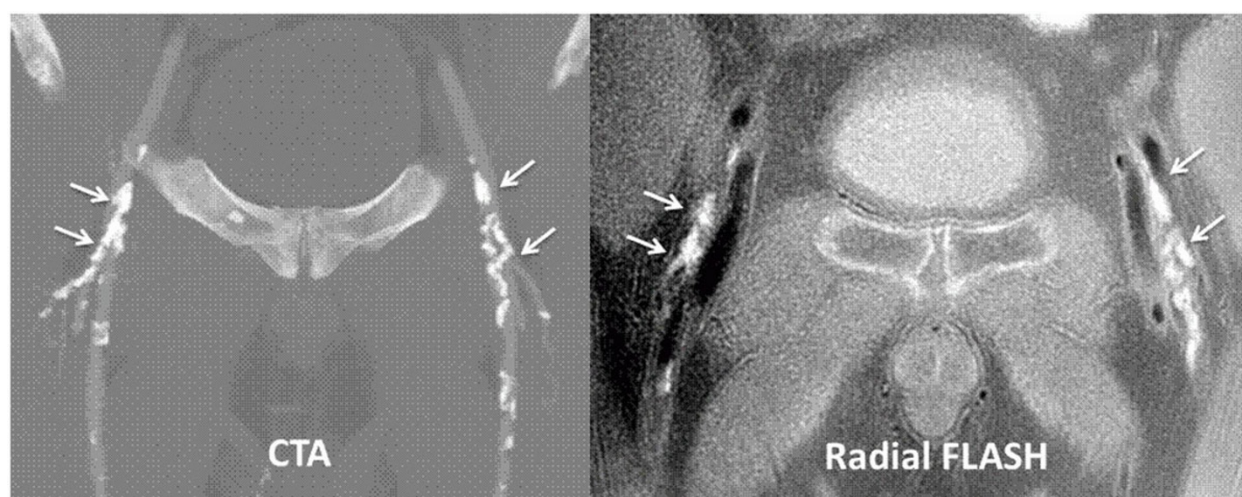

Figure 1 Comparison of maximum intensity projection images from CT angiography (left) with minimum intensity projection images (right, displayed with inverted gray scale) from radial FLASH. There is excellent correspondence in the appearance of the ilio-femoral vascular calcifications between the two imaging modalities.

Published: 27 January 2016

Reference

1. Edelman RR, *et al*: Projection MR Imaging of Peripheral Arterial Calcifications. *Mag Reson Med* 2015, **73**(5):1939-45.

doi:10.1186/1532-429X-18-S1-P366

Cite this article as: Edelman *et al*: Rapid imaging of peripheral vascular calcifications using in-phase, two-dimensional radial flash at 3 Tesla. *Journal of Cardiovascular Magnetic Resonance* 2016 **18**(Suppl 1):P366.

Submit your next manuscript to BioMed Central and take full advantage of:

- Convenient online submission
- Thorough peer review
- No space constraints or color figure charges
- Immediate publication on acceptance
- Inclusion in PubMed, CAS, Scopus and Google Scholar
- Research which is freely available for redistribution

Submit your manuscript at
www.biomedcentral.com/submit

