

## Case Report

## Pentalogy of Fallot and cardiac paraganglioma: a case report

Sushma Kashinath Gabhane\*, Nitin M Gangane and Riti T Sinha

Address: Department of Pathology, Mahatma Gandhi Institute of Medical Sciences, Sevagram, Wardha - 442102, Maharashtra, India

Email: Sushma Kashinath Gabhane\* - [sushma.gabhane@rediffmail.com](mailto:sushma.gabhane@rediffmail.com); Nitin M Gangane - [nitingangane@rediffmail.com](mailto:nitingangane@rediffmail.com);Riti T Sinha - [rsinha75@gmail.com](mailto:rsinha75@gmail.com)

\* Corresponding author

Published: 23 December 2009

Received: 1 December 2008

*Cases Journal* 2009, **2**:9392 doi:10.1186/1757-1626-2-9392

Accepted: 23 December 2009

This article is available from: <http://www.casesjournal.com/content/2/1/9392>

© 2009 Gabhane et al; licensee BioMed Central Ltd.

This is an Open Access article distributed under the terms of the Creative Commons Attribution License (<http://creativecommons.org/licenses/by/2.0>), which permits unrestricted use, distribution, and reproduction in any medium, provided the original work is properly cited.

### Abstract

Primary cardiac tumors are rare. Of these the majorities are benign and about 75% are atrial myxomas. One of the rarest tumors affecting the heart is a cardiac paraganglioma. We report an unusual case of a left ventricular paraganglioma discovered during autopsy in a 22-year female patient, a case of sudden death. This patient also had coexistent Pentalogy of Fallots along with transposition of pulmonary trunk to the left ventricle, a very rare congenital cyanotic heart disease. Chronic hypoxia due to congenital cyanotic heart disease is supposed to be the cause of development of paraganglioma in heart in these patients.

### Case presentation

A 22-year caucasian female patient, Indian by nationality was brought in emergency to casualty with the history of cyanotic spells and breathlessness. She succumbed to sudden death within two hours of admission to the hospital. The relatives gave history of some congenital heart disease, but no previous medical records were available. Being the case of sudden death an autopsy examination was performed.

On external examination the patient was thin built, cachectic with presence of cyanosis on lips, mucous membranes, nail bed, palms and soles. Internal examination revealed congestion of all viscera. The heart appeared enlarged weighing 400 gm. On cutting open it revealed an atrial septal defect of 1 cm diameter (Figure 1), a ventricular septal defect of 1.8 cm diameter in membranous part of septum (Figure 2), over-riding of aorta on VSD, dilatation and hypertrophy of right ventricle, left ventricular hypertrophy and origin of pulmonary trunk from left ventricle. Pulmonary trunk was dilated. Apart from these con-

genital defects the heart also showed a tumor mass on posterior aspect of left ventricle just below the atrioventricular groove (Figure 3). Cut surface of this mass was well defined, encapsulated, intramural, gray-white, firm, of 2 cm diameter (Figure 4). Sections from the tumor mass and other routine sections of heart were taken for microscopic examination. Lungs were grossly heavy, wet, and congested. Cut surface showed oozing of frothy fluid from smaller bronchi and alveoli. Liver and kidney showed congestion.

Microscopic examination of sections from heart showed unremarkable myocardium and coronary blood vessels. Tumor mass in left ventricle was highly cellular and comprised of nests of polygonal to oval cells with eosinophilic cytoplasm. The nuclei were round regular with fine chromatin. The nests of cells were surrounded by sustentacular cells and separated delicate fibrovascular stroma giving the appearance of 'Zellenballen pattern'. All these features suggested the diagnosis of a cardiac paraganglioma. (Figure 5 and figure 6)



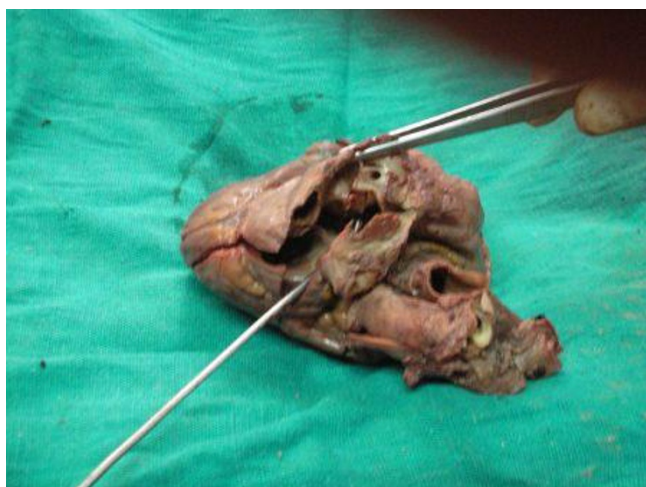

**Figure 1**  
**Gross photograph of heart showing atrial septal defect.**

Sections from lung showed pulmonary edema, interstitial inflammation and congestion. Sections from kidney and liver showed congestion.

### Discussion

There are no more than 50 previously reported cases of primary cardiac paraganglioma in the world literature and only a small proportion of these involve the right side of the heart. The antemortem diagnosis of such a case is a difficult one [1].

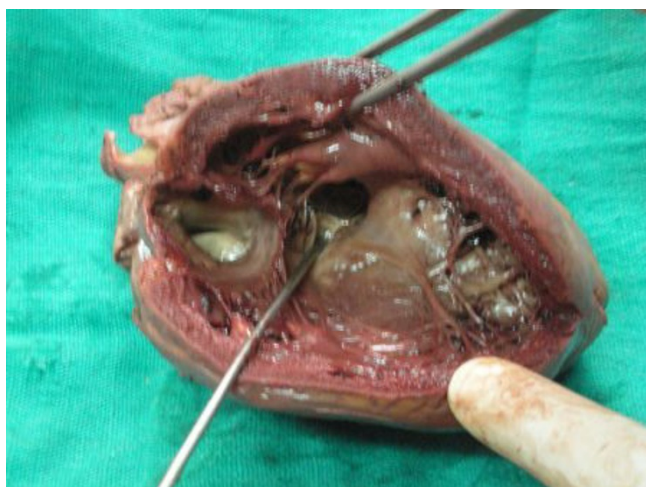

**Figure 2**  
**Gross photograph of heart showing ventricular septal defect.**



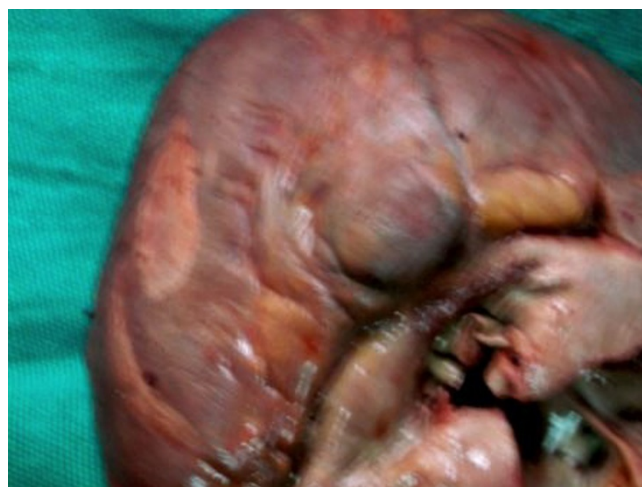

**Figure 3**  
**Photograph showing tumor mass on posterior aspect of left Ventricle just below the atrioventricular groove.**

The incidence of congenital heart disease (CHD) among all live births in India has been reported to be 0.5-0.8%. Tetralogy of Fallot is the second commonest congenital heart disease seen in almost 17.86% of cases after Ventricular septal disease (36.73%). Pentalogy of Fallots, although rare but contributes for 3.7% of all CHD [2]. On the other hand, paraganglioma occurs in approximately 0.1% of the population, and an even lower rate, approximately 2 cases/1,000,000 people/year [3]. Both diseases are well known but relatively rare, and thus the probability of their occurring co-existently is extremely low.



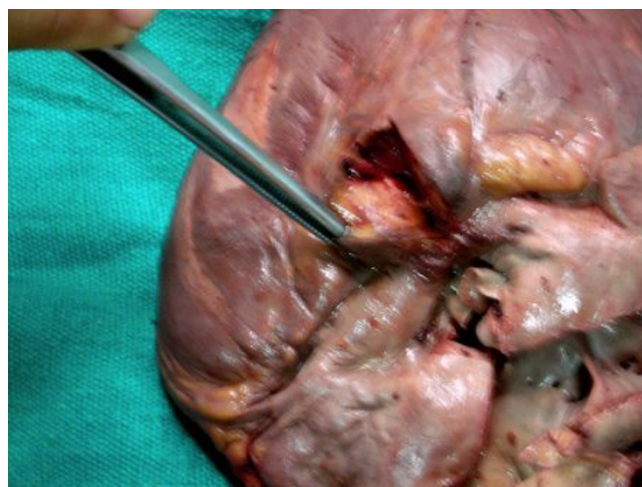

**Figure 4**  
**Photograph showing a well defined, intramural, gray white, tumor mass on cut surface.**





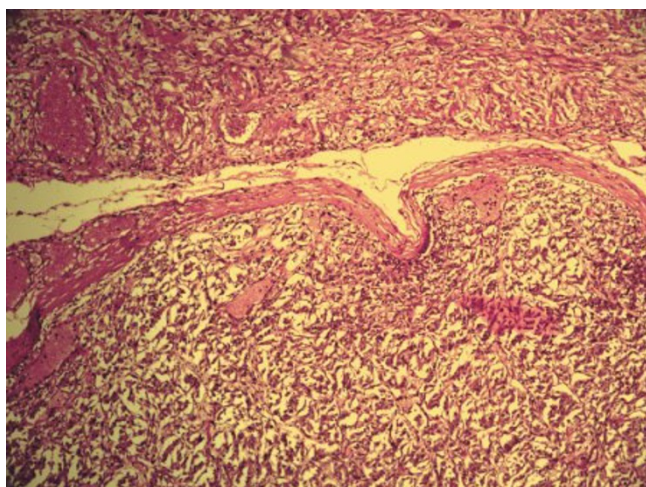

**Figure 5**  
Photomicrograph showing encapsulated tumor with 'Zellenballen pattern' (H&E, 40×).

Paraganglioma may arise in numerous locations like nasopharynx, larynx, orbit, gallbladder, duodenum, kidney, urinary bladder and heart [3]. Cardiac paraganglioma is one of the rarest forms of paraganglioma, with only 50 cases reported in the literature. Most cases have occurred in women with average age of 45 years. The tumor occurs primarily in the left atrium or in the interventricular groove at the aortic root and commonly gives rise to hypertensive symptoms. The lesions are histologically and immunohistochemically quite similar to other forms of paraganglioma. Two of the 50 cases reported in literature had developed metastasis [1,3].



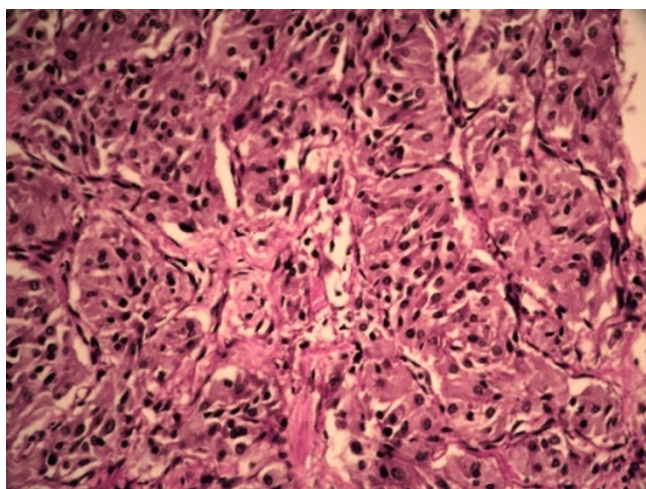

**Figure 6**  
Photomicrograph showing nests of polygonal cells with eosinophilic cytoplasm and round regular nuclei with fine chromatin (H&E, 400×).

Intrathoracic paragangliomas are mostly located in the posterior mediastinum. However, these tumors can also occur in close association with the left atrial or left ventricular epicardium, where they are thought to arise from sympathetic fibers to the heart or from ectopic chromaffin cells. Tumors in any of these locations may secrete catecholamines and therefore can be associated with signs and symptoms characteristic of pheochromocytoma [4,5].

Maxey et al [6] have reported a biatrial primary cardiac paraganglioma discovered during workup for palpitations and fatigue. Turley et al [7] and Jimenez et al [8] have also reported primary cardiac paraganglioma in left atrium in 56-year and 59-year old man respectively. Geiser et al [9] have described a presence of paraganglioma located in the atrio-ventricular sulcus also involving the trunk and bifurcation branches of the left coronary artery which they detected on post-mortem examination of a 26-year old man.

Tetralogy of Fallot is one of the most common congenital cardiac defects causing cyanosis. It is characterized by biventricular origin of the aorta above a large VSD, obstruction to pulmonary blood flow, and right ventricular hypertrophy. Tetralogy when associated with ASD is called Pentalogy of Fallot, and is not distinguishable clinically [10]. Pentalogy of Fallot and transposition of pulmonary trunk to the left ventricle is a very rare combination which was seen in the present case.

Nissenblatt [11] described the development of a carotid body tumor in a young woman with hypoplastic right heart syndrome and chronic cyanosis. He attributed the development of the chemodectoma to the physiologic stimulus of chronic hypoxia. Review of the literature disclosed 59 previously reported cases of hypoxia associated with endocrine tumors. The hypoxic state stimulates catecholamine secretion from the adrenal medulla, and chronic endocrine hyper-reactivity may lead to hyperplasia and neoplasia [12].

Lack [13] and Chadid and Jao [14] also confirmed the similar findings. They found on ultrastructural and tissue culture studies that all the structures present in the normal carotid body are present as exaggerated counterparts in the tumors. This association clarified the increased incidence of both hyperplasia and neoplastic transformation in response to the common stimulus of chronic hypoxia. Recent literature has also proposed the development of carotid body tumors as a response to the chronic hypoxia in patients with cyanotic congenital heart disease [11,13,14].

The combination of paraganglioma with Tetralogy of Fallot or cyanotic congenital heart disease is rare; however,

these might be related through chronic hypoxia and/or gene abnormalities. The presence of paraganglioma worsens the hemodynamic state in patients with congenital heart disease regardless of whether radical surgery for congenital heart disease had been performed [15].

In conclusion, we report a very rare and unusual case of cardiac paraganglioma associated with Pentalogy of Fallot and transposition of pulmonary trunk to the left ventricle. The development of paraganglioma in heart may be due of chronic hypoxia because of cyanotic congenital heart disease. The presence of both the pathologies together worsen the patients condition and turned out to be fatal in some cases as in this case. Hence, patients of cyanotic congenital heart diseases must be monitored regularly for early detection of development of such tumors.

### Abbreviations

ASD: atrial septal defect; CHD: congenital heart disease; VSD: ventricular septal defect.

### Consent

A written consent has been obtained from the first degree relatives of this patient (as the findings were seen on autopsy). No personal identifiers are used in this case report.

### Competing interests

The authors declare that they have no competing interests.

### Authors' contributions

SG done the autopsy in this case, confirmed the diagnosis of the case, and wrote the first draft of the manuscript. NG confirmed the diagnosis of the case, and critically reviewed the manuscript. RS contributed in searching the literature and photography for the case.

### References

- Kennelly R, Aziz R, Toner M, Young V: **Right atrial paraganglioma: an unusual primary cardiac tumor.** *Eur J Cardiothorac Surg* 2008, **33**(6):1150-1152.
- Behrman RE, Kliegman RM, Jenson HB: **From Congenital heart disease.** In *Nelson textbook of Pediatrics* 16th edition. Edited by: Behrman RE, Kliegman RM, Jenson HB. Philadelphia: Harcourt Asia Pvt Ltd; 2000:1362-63.
- Enzinger FM, Weiss SW: **From Paraganglioma.** In *Enzinger and Weiss Soft Tissue Tumors* 3rd edition. Edited by: Enzinger FM, Weiss SW. London: Mosby; 1995:965-990.
- David TE, Lenkei SC, Marquez-Julio A, Goldberg JA, Meldrum DA: **Pheochromocytoma of the heart.** *Ann Thorac Surg* 1986, **41**:98-100.
- Sabatine MS, Carlucci WS, Schoen FJ: **Primary tumors of the heart.** In *Braunwald's heart disease. A Textbook Of Cardiovascular Medicine* 7th edition. Edited by: Zipes DP, Libby P, Bonow RO, Braunwald E. Philadelphia: Elsevier Saunders; 2005:1741-1756.
- Maxey TS, Grow P, Morris CD, Patton KT, Guyton RA: **Biatrial primary cardiac paraganglioma: a rare finding.** *Cardiovasc Pathol* 2007, **16**(3):179-182.
- Turley AJ, Hunter S, Stewart MJ: **A cardiac paraganglioma presenting with atypical chest pain.** *Eur J Cardiothorac Surg* 2005, **28**(2):352-354.
- Jimenez JF, Warren ET, Shroff RK, Stolz GA: **Primary cardiac paraganglioma.** *J Ark Med Soc* 2005, **101**(12):362-364.
- Geisler F, Barth G, Jaeck D, Pflumio F, Tongio J, Bellocq JP, Steib A, Aproso N, Batzenschlager A: **A case of pheochromocytoma with cardiac localization. Review of the literature.** *Presse Med* 1985, **14**(18):1024-1026.
- Fread MD, William H, Plauth B: **From The pathology, pathophysiology, recognition and treatment of congenital heart disease.** In *Hurst's the heart, arteries and veins Volume 2.* 9th edition. Edited by: Alexander RW, Schilant RC, Fuster V, O'Rourke RA, Roberts R, Sonnenblick EH. New York: McGraw Hill; 1998:1925-2030.
- Nissenblatt MJ: **Cyanotic heart disease: "low altitude" risk for carotid body tumor?** *Johns Hopkins Med J* 1978, **142**:18-21.
- Deanfield JE, Gersh BJ, Warnes CA, Douglas MD: **Congenital heart disease in adults.** In *Hurst's the heart, arteries and veins Volume 2.* 9th edition. Edited by: Alexander RW, Schilant RC, Fuster V, O'Rourke RA, Roberts R, Sonnenblick EH. New York: McGraw Hill; 1998:1925-2030.
- Lack EE: **Carotid body hypertrophy in patients with cystic fibrosis and cyanotic congenital heart disease.** *Hum Pathol* 1976, **8**:39-47.
- Chadid A, Jao W: **Hereditary tumors of the carotid bodies and chronic obstructive pulmonary disease.** *Cancer* 1974, **33**:1635-1641.
- Kita Toshihiro, Imamura Takuroh, Date Haruhiko, Kitamura Kazuo, Moriguchi Sayaka, Sato Yuichiro, Asada Yujiro, Eto Tanenao: **Two cases of pheochromocytoma associated with tetralogy of Fallot.** *Hypertens Res* 2003, **26**:433-437.

Publish with **BioMed Central** and every scientist can read your work free of charge

"BioMed Central will be the most significant development for disseminating the results of biomedical research in our lifetime."

Sir Paul Nurse, Cancer Research UK

Your research papers will be:

- available free of charge to the entire biomedical community
- peer reviewed and published immediately upon acceptance
- cited in PubMed and archived on PubMed Central
- yours — you keep the copyright

Submit your manuscript here:  
http://www.biomedcentral.com/info/publishing\_adv.asp

