

Case report

Open Access

Long-term survival from gastrocolic fistula secondary to adenocarcinoma of the transverse colon

Matthew J Forshaw, Jamasp K Dastur, Kothandaraman Murali and Michael C Parker*

Address: Department of Surgery, Darent Valley Hospital, Dartford, Kent, DA2 8DA, UK

Email: Matthew J Forshaw - mjforshaw@doctors.org.uk; Jamasp K Dastur - jamaspk27@yahoo.com;

Kothandaraman Murali - sumuk@msn.com; Michael C Parker* - Mike.Parker@DAG-TR.STHAMES.NHS.UK

* Corresponding author

Published: 10 February 2005

Received: 29 November 2004

World Journal of Surgical Oncology 2005, 3:9 doi:10.1186/1477-7819-3-9

Accepted: 10 February 2005

This article is available from: <http://www.wjso.com/content/3/1/9>

© 2005 Forshaw et al; licensee BioMed Central Ltd.

This is an Open Access article distributed under the terms of the Creative Commons Attribution License (<http://creativecommons.org/licenses/by/2.0>), which permits unrestricted use, distribution, and reproduction in any medium, provided the original work is properly cited.

Abstract

Background: Gastrocolic fistula is a rare presentation of both benign and malignant diseases of the gastrointestinal tract. Malignant gastrocolic fistula is most commonly associated with adenocarcinoma of the transverse colon in the Western World. Despite radical approaches to treatment, long-term survival is rarely documented.

Case presentation: We report a case of a 24-year-old woman who presented with the classic triad of symptoms associated with gastrocolic fistula. Radical *en-bloc* surgery and adjuvant chemotherapy were performed. She is still alive ten years after treatment.

Conclusions: Gastrocolic fistula is an uncommon presentation of adenocarcinoma of the transverse colon. Radical *en-bloc* surgery with adjuvant chemotherapy may occasionally produce long-term survival.

Background

Gastrocolic fistula is a rare complication of both benign and malignant diseases of the gastrointestinal tract [1-6]. In the Western World, adenocarcinoma of the transverse colon is the commonest cause of a fistulous connection between the stomach and the colon with a reported incidence of 0.3–0.4% in operated cases [3,4]. Despite radical *en-bloc* surgery, these patients usually have a poor prognosis [5,6]. Long-term survival for these patients is rarely reported [5].

The authors report a 24-year-old woman who presented with a gastrocolic fistula secondary to an adenocarcinoma of the transverse colon and describe her treatment and long-term follow up.

Case presentation

A 24-year-old woman presented to the surgical clinic with epigastric pain, feculent vomiting and post-prandial diarrhoea of three months duration; she had lost over one stone in weight. She was previously healthy and was not taking any regular medications. There was no history of peptic ulcer disease, inflammatory bowel disease, trauma or previous abdominal surgery. She had been investigated two years previously by a gastroenterologist for intermittent left-sided abdominal pain at which time the clinical examination and blood tests were normal. Irritable bowel syndrome had been diagnosed, although no colonic imaging was performed. Both her maternal grandfather and great-grandfather had suffered from colonic cancer.

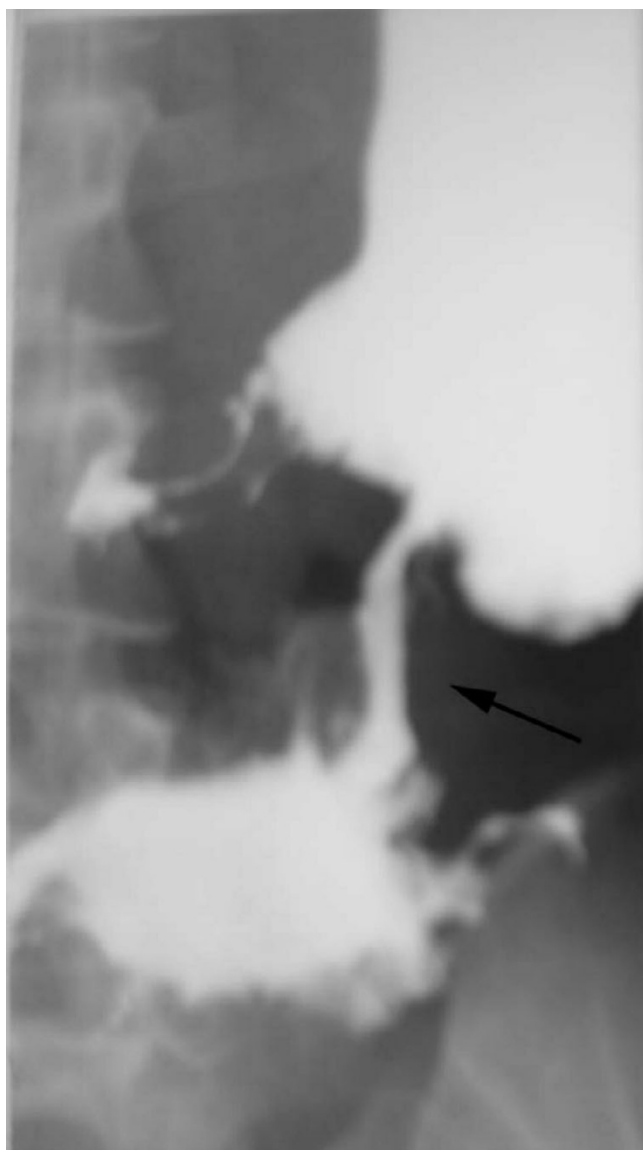

Figure 1
Barium meal demonstrating fistulous connection between greater curvature of the stomach and the distal half of the transverse colon (arrowed).

An initial ultrasound scan of the abdomen revealed thickened bowel in the right upper quadrant with a dilated duodenum. A barium meal and follow through was then performed: this demonstrated a mucosal abnormality on the greater curvature of the stomach with a fistulous tract into the transverse colon (Figure 1). Barium enema and colonoscopy were not performed. The presence of a mucosal abnormality on the greater curvature of the stomach was confirmed on upper gastrointestinal endoscopy although initial biopsies revealed no evidence of a malig-

nant neoplasm. Her blood tests revealed: haemoglobin 9.5 g/dl, mean cell volume 71.6 fl and a white cell count $20.2 \times 10^9/l$; urea, electrolytes and liver function tests were all normal.

In view of her symptoms, an exploratory laparotomy was undertaken. At surgery, a large mobile tumour of the distal transverse colon was identified; this was adherent to the greater curvature of the stomach, the mesentery and to several loops of jejunum. A radical *en-bloc* resection was performed involving a subtotal gastrectomy, transverse colectomy and small bowel resection (Figure 2). The patient made an uneventful recovery from surgery. Histology revealed a poorly differentiated mucinous adenocarcinoma of colon without lymphatic involvement (Dukes' Stage B): this was adherent to and had penetrated the stomach wall. She received adjuvant 5-fluorouracil (420 mg/m^2) and folinic acid (20 mg/m^2) chemotherapy every four weeks for the following six months.

She has been followed-up with two-yearly colonoscopy and five-yearly upper gastrointestinal endoscopy. She remains well with no signs of either local or distant recurrence more than ten years after initial diagnosis.

Discussion

Advanced neoplasms of the stomach and transverse colon are the commonest causes of a gastrocolic fistula: adenocarcinoma of the transverse colon is commoner in the Western World [1,3,4], whereas adenocarcinoma of the stomach is a more frequent cause in Japan [5]. Gastrocolic fistula has also been reported with other tumour types such as gastric lymphoma [7], carcinoid tumours of the colon [8] and rarely, metastatic tumours [9] and infiltrating tumours of the pancreas, duodenum and biliary tract [3]. With advances in medical treatment, gastrocolic fistula secondary to peptic ulcer disease is now less common [6]. A variety of other causes of gastrocolic fistula have been reported: these include syphilis, tuberculosis, abdominal trauma, Crohn's disease, Cytomegalovirus gastric infection in AIDS patients and percutaneous endoscopic gastrostomy (PEG) tubes [10-13].

The fistulous connection in a gastrocolic fistula usually arises between the greater curvature of the stomach and the distal half of the transverse colon because of their close anatomical proximity separated only by the gastrocolic omentum [13]. Two theories have been advanced for the development of a fistula [1,3,4]: the tumour may invade directly across the gastrocolic omentum from the originating organ; alternatively, a tumour ulcer may provoke a surrounding inflammatory peritoneal reaction leading to the adherence and fistulation between the two organs. Cases of malignant gastrocolic fistula have usually been characterised by the presence of large infiltrative

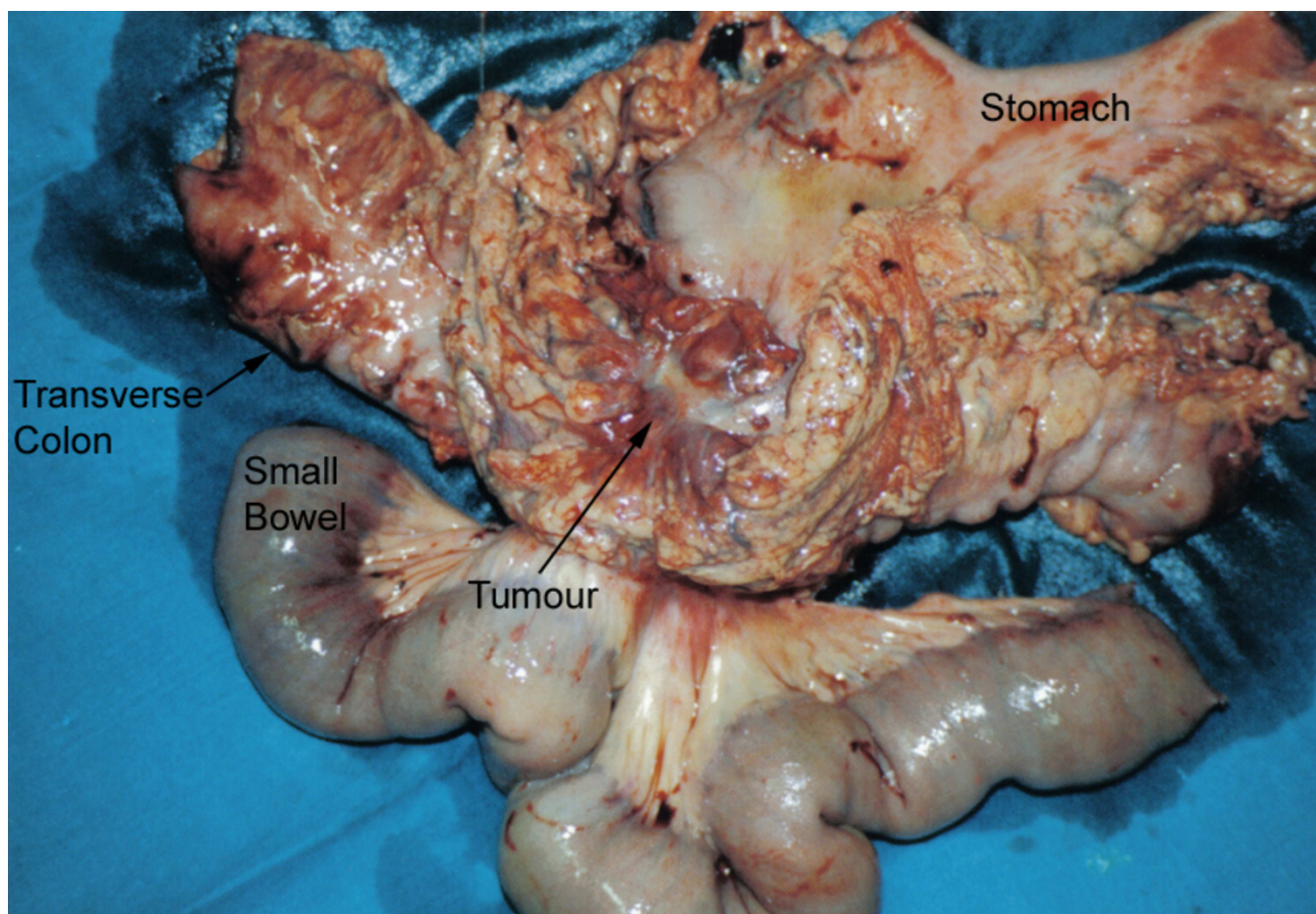

Figure 2
Macroscopic en-bloc surgical specimen showing fistula between stomach and transverse colon (arrowed).

tumours with a surrounding inflammatory reaction, as seen in our patient; lymph node involvement is unusual [13].

Our patient presented with the characteristic triad of symptoms associated with a gastrocolic fistula [5,14]: diarrhoea, weight loss and faeculent vomiting. Other symptoms include: abdominal pain, fatigue, faeculent eructations and nutritional deficiencies. The gastrocolic fistula was identified in our patient by means of an upper gastrointestinal contrast series. Because the flow in the fistula is predominantly from transverse colon to stomach [15], several authors have suggested that barium enema is the more sensitive investigation in detecting and delineating such a fistula, although the detection rate may be lower in neoplastic cases [2,16-18]. Computerised tomography may also be useful in both delineating the fistula and identifying the underlying aetiology [5,19]. Endoscopy is an excellent tool for visualising the fistulous open-

ing (especially in the stomach) and also allows preoperative histological confirmation [20,21].

Although two stage approaches have been advocated historically for malignant gastrocolic fistula, in order to first correct nutritional deficiencies [22], most authors now prefer radical en-bloc resections [14]. Despite such approaches, most patients have a poor prognosis and no patient has survived for more than nine years after resection [5]. This case report describes the longest disease free survival of a patient with a malignant gastrocolic fistula. To the authors' knowledge, she is also the youngest patient to be reported. It is worth noting that colorectal cancer in patients aged less than 35 years is normally associated with a poorer prognosis compared with older age groups [23-25]. This is related to the biological characteristics of such tumours with a higher proportion of mucinous poorly differentiated tumours. As a result, younger patients present with more advanced disease. Such

patients require early diagnosis and a radical approach to treatment.

Conclusions

Gastrocolic fistula is an uncommon presentation of adenocarcinoma of the transverse colon. Radical en-bloc surgery with adjuvant chemotherapy may occasionally produce long-term survival.

Competing interests

The author(s) declare that they have no competing interests.

Authors' contributions

MJF collated the information, searched literature and wrote the manuscript.

JKD assisted in literature search and writing of the manuscript.

KM was responsible for long-term follow up of the patient and assisted in literature search.

MCP managed the patient, helped in preparing the manuscript and edited the final version.

All authors have read and approved the final version of the manuscript.

Acknowledgements

Written consent was obtained from the patient for publication of the case report.

References

- Schweitzer RJ, Osborne MP: **Gastrocolic fistula complicating carcinoma; report of case due to carcinoma of colon, with successful resection.** *Am J Surg* 1953, **85**:775-779.
- Lahey FH, Swinton NV: **Gastrojejunal ulcer and gastrojejunocolic fistula.** *Surg Gynecol Obstet* 1935, **61**:599-612.
- Marshall SF, Knud-Hansen J: **Gastrojejunocolic and gastrocolic fistulas.** *Ann Surg* 1957, **145**:770-782.
- Amlicke JA, Ponka JL: **Gastrocolic and gastrojejunocolic fistulas. A report of sixteen cases.** *Am J Surg* 1964, **107**:744-750.
- Matsuo S, Eto T, Ohara O, Miyazaki J, Tsunoda T, Kanematsu T: **Gastrocolic fistula originating from transverse colon cancer: report of a case and review of the Japanese literature.** *Surg Today* 1994, **24**:1085-1089.
- Christiansen S, Sachatello C, Griffin WO Jr: **Management of gastrocolic fistula.** *Am Surg* 1981, **47**:63-66.
- Oh PI, Zalev AH, Colapinto ND, Deodhare SS, Brandwein J, Warren RE: **Gastrocolic fistula secondary to primary gastric lymphoma.** *J Clin Gastroenterol* 1995, **20**:45-48.
- Lynch RC, Boese HL: **Carcinoid tumor of transverse colon complicated by gastrocolic fistula: survival following resection.** *Surgery* 1955, **38**:600-604.
- Chiang JM, Wang JY: **Gastrocolic fistula due to a metastatic marginal ulcer from carcinoma of the cervix.** *Int J Gynaecol Obstet* 1994, **47**:173-174.
- Aqel NM, Tanner P, Drury A, Francis ND, Henry K: **Cytomegalovirus gastritis with perforation and gastrocolic fistula formation.** *Histopathology* 1991, **18**:165-168.
- Greenstein AJ: **Surgery for Crohn's disease.** *Surg Clin North Am* 1987, **67**:573-596.
- Murphy S, Pulliam TJ, Lindsay J: **Delayed gastrocolic fistula following endoscopic gastrotomy.** *J Am Geriatr Soc* 1991, **39**:532-537.
- Mallaiah L, Brozinsky S, Fruchter G, Siraj Uddin M: **Malignant gastrocolic fistula case report and review of the literature.** *Am J Proctol Gastroenterol Colon Rectal Surg* 1980, **31**:12-17.
- Singh V, Wadleigh R: **Gastrocolic fistula as a complication of colonic carcinoma.** *Acta Oncologica* 1997, **36**:817-818.
- Mathewson C Jr: **Preliminary colostomy in the management of gastrocolic and gastrojejunocolic fistula.** *Ann Surg* 1941, **114**:1004-1010.
- Skoog-Smith AWW, Jaspin G, Sullivan JV: **Gastrojejunocolic fistulas: postoperative complications in 19 cases.** *Surg Gynecol Obstet* 1950, **91**:447-454.
- Localio SA, Stone P, Hinton JW: **Gastrojejunocolic fistula.** *Surg Gynecol Obstet* 1953, **96**:455-462.
- Lowdon AGR: **Gastrojejunocolic fistula.** *Br J Surg* 1953, **41**:113-128.
- Lee WJ, Horton KM, Fishman EK: **Gastrocolic fistula due to adenocarcinoma of the colon: simulation of primary gastric leiomyosarcoma on CT.** *Clin Imaging* 1999, **23**:295-297.
- Choi SW, Yang JM, Kim SS, Kang SH, Ro HJ, Song KS, Ha HK, Lim KW, Kim JS: **A case of combined gastrojejunal and gastrocolic fistula secondary to gastric cancer.** *J Korean Med Sci* 1996, **11**:437-439.
- Mimidis K, Papadopoulos V, Katsinelos P, Deftereos S, Filippou D, Kartalis G: **Gastrocolic fistula secondary to nonsteroidal anti-inflammatory drugs abuse in a cirrhotic patient.** *Rom J Gastroenterol* 2004, **13**:39-41.
- Lorenzo GA, Beal JM: **Gastrocolic fistula.** *Am J Surg* 1968, **115**:724-726.
- Taylor MC, Pounder D, Ali-Ridha NH, Bodurtha A, MacMullin EC: **Prognostic factors in colorectal carcinoma of young adults.** *Can J Surg* 1988, **31**:150-153.
- Cusack JC, Giacco GG, Cleary K, Davidson BS, Izzo F, Skibber J, Yen J, Curley SA: **Survival factors in 186 patients younger than 40 years old with colorectal adenocarcinoma.** *J Am Coll Surg* 1996, **183**:105-112.
- Adkins RB Jr, DeLozier JB, McKnight WG, Waterhouse G: **Carcinoma of the colon in patients 35 years of age and younger.** *Am Surg* 1987, **53**:141-145.

Publish with **BioMed Central** and every scientist can read your work free of charge

"BioMed Central will be the most significant development for disseminating the results of biomedical research in our lifetime."

Sir Paul Nurse, Cancer Research UK

Your research papers will be:

- available free of charge to the entire biomedical community
- peer reviewed and published immediately upon acceptance
- cited in PubMed and archived on PubMed Central
- yours — you keep the copyright

Submit your manuscript here:
http://www.biomedcentral.com/info/publishing_adv.asp

