

CASE REPORT

Open Access



A high complex karyotype involving eleven chromosomes including three novel chromosomal aberrations and monoallelic loss of *TP53* in case of follicular lymphoma transformed into B-cell lymphoblastic leukemia

Abdulsamad Wafa¹, Faten Moassass¹, Thomas Liehr², Samarth Bhatt², Abdulmunim Aljapawe³ and Walid Al Achkar^{1*}

Abstract

Background: Follicular lymphoma (FL) is one of the most common B-cell non-Hodgkin's lymphoma (NHL). A subset of FL cases transform into more aggressive malignancies, most often to diffuse large B-cell lymphoma (DLBCL); in addition, lymphoblastic lymphoma and acute lymphoblastic leukemia (ALL) have also been rarely reported. The most common cytogenetic abnormalities associated with FL are translocation t(14;18)(q32;q21) with *BCL2* rearrangements, present in 80–90% of all FL. However, that translocation alone is insufficient to cause FL and additional genomic events specifically leading to this kind of disease are still to be determined. The most frequently reported secondary changes are gains of chromosomes 7p or 7q, Xp, 12q and 18q, as well as losses on 6q and mutations within *BCL2* and/or *BCL6* genes. The presence of additional genomic aberrations, in particular 17p and 6q deletions is more frequent in grade 2 and 3 FL patients and correlated with shorter survival and a higher rate of transformation into DLBCL.

Case presentation: We describe here, an adult FL grade 2 patient that had transformed to B-ALL at diagnosis. Banding cytogenetics, refined by multi-color fluorescence in situ hybridization including array-proven multicolor banding revealed a unique complex karyotype involving eleven chromosomes, translocation t(X;20)(p21.3;q11.2), translocation t(3;20)(q26.2;q12), and a dicentric dic(17;18). Interestingly, the dicentric chromosome led to monosomy of the tumor suppressor gene *TP53*. The case had an immunophenotype consistent with follicular center cell lymphoma according to the World Health Organization (WHO) recommendations.

Conclusions: To the best of our knowledge, a comparable adult FL grade 2 case that transformed to B-ALL associated with such a complex karyotype and loss of *TP53* was not previously reported. Most of complex aberrations were found simultaneously in approximately 85% of studied malignant cells and the remained cells studied were non-clonal; mechanisms explaining this may be either multiple-step mechanisms or single step in sense of chromothripsis.

Trial registration: Identifying number: 3842. Registered 09 July 2012.

Keywords: Follicular lymphoma (FL), t(14;18)(q32;q21), Chromosomal aberration, Clonal evolution, FISH, Prognostic factors

* Correspondence: ascientific@aec.org.sy

¹Human Genetics Division, Department of Molecular Biology and Biotechnology, Atomic Energy Commission of Syria, P.O. Box 6091, Damascus, Syria

Full list of author information is available at the end of the article



© The Author(s). 2016 **Open Access** This article is distributed under the terms of the Creative Commons Attribution 4.0 International License (<http://creativecommons.org/licenses/by/4.0/>), which permits unrestricted use, distribution, and reproduction in any medium, provided you give appropriate credit to the original author(s) and the source, provide a link to the Creative Commons license, and indicate if changes were made. The Creative Commons Public Domain Dedication waiver (<http://creativecommons.org/publicdomain/zero/1.0/>) applies to the data made available in this article, unless otherwise stated.

Background

Follicular lymphoma (FL) is one of the most common B-cell non-Hodgkin's lymphoma (NHL) with a relatively indolent clinical course, accounting for 20–30% of all NHL cases. The overall survival rate in FL patients is 72–77% for 5 years, with a mean survival of 10 years [1]. A subset of FL cases may transform into more aggressive malignancies; most frequently observed is diffuse large B-cell lymphoma (DLBCL) [2]. Furthermore, lymphoblastic lymphoma and acute lymphoblastic leukemia (ALL) can result rarely from an FL [2–4]. During such processes a more virulent subclonal population of cells emerge, typically associated with the loss of the follicular growth pattern, a rapidly progressive clinical course refractory to treatment, and short survival (commonly of less than 2 years) [5, 6]. Also, this transformation is often associated with the occurrence of secondary chromosomal aberrations [7, 8].

The process of malignant transformation provides an important model for the study of oncogenesis and a number of recurring secondary events are recognized which may be of mechanistic significance [9]. These include acquisition of recurrent chromosomal aberrations like loss of 17p and gain of copy numbers at 12q, inactivation of *CDKN2A* and *CDKN2B*, dysregulation of *c-MYC* and translocations, gains and mutations involving *BCL-6* [9].

The most common cytogenetic abnormalities associated with FL are translocation t(14;18)(q32;q21) with *BCL2* rearrangements, being present in 80–90% of all FL. Other common cytogenetic aberrations are +7, +18, and abnormalities and gene rearrangements in 3q27–28 (*BCL6*), 6q23–26, and 17p [1]. However, the translocation t(14;18)(q32;q21) alone is insufficient to cause FL and those additional genomic events specifically leading to disease are still to be elucidated. Known common cytogenetic aberrations during transformation of FL to DLBCL are translocations and rearrangements of the *BCL2* and *MYC* genes [1].

Here we report a patient with an initial diagnosis of FL grade 2 that transformed to B-ALL. Cytogenetic and molecular cytogenetic analysis revealed a high complex karyotype including three yet unreported chromosomal aberrations, a stable dicentric derivative chromosome and monoallelic loss of the tumor suppressor genes (TSG) *TP53*. The patient was treated with hyper-CVAD but she relapsed many times.

Case presentation

A 38-year-old female patient without any known personal or familial medical background presented with a 1 month history of fatigue, weakness, loss of weight and fever. Physical examination and CT scan showed mild splenomegaly (data not shown). Initial laboratory evaluation of peripheral blood revealed a white blood cell (WBC) of $3.1 \times 10^9/l$ (15% were of blasts), red blood cells (RBC) $4.27 \times 10^6/mm^3$, hemoglobin level of 11.7 g/dl and a platelet

count of $156 \times 10^9/l$. Biochemistry analyses revealed serum lactate dehydrogenase (LDH) value was 893.2 U/l (normal value up to 480 U/l); serum aspartate aminotransferase (AST) level was 42 U/l (normal up to 45 U/l); and alanine aminotransferase (ALT) level was 122 U/l (normal up to 45 U/l). Total serum protein was within normal range at 7.1 gm/dl (normal value 6.4–8.3 gm/dl) but serum albumin was 4.2 gm/dl (normal value 3.2–5 gm/dl). Ferritin value was 1349 (13–150 ng/ml). Bone marrow aspiration revealed 95% of blasts. At this point the first cytogenetic and immunophenotypic data were determined; simultaneously she had been diagnosed as having B-ALL based on clinical and pathological data. Treatment with hyper-CVAD for overall 10 months was initiated. The patient did not respond to that treatment and suffered from hematuria, right eye vision deterioration, gastrointestinal bleeding, and fever; she received blood transfusion many times, and her peripheral blood (PB) showed pancytopenia. One month after initiation of hyper-CVAD treatment her PB reached a short amelioration of different cell counts (WBC, plt, RBC) together with severe diarrhea, fatigue and weakness. One week later the patient showed pancytopenia again with diarrhea, severe stomach heart burn and fever. After one month the BM smear showed less than 40% blasts cells with hypocellularity and BM suppression. She received cortisone, and two months later BM revealed again / still pancytopenia, suppression and myelofibrosis. After another two months BM regenerated and WBC count was $66 \times 10^9/l$ (90% were blasts). Nonetheless, the patient succumbed due to unknown causes whilst under treatment. Her cousin agreed with scientific evaluation of her case and the study was approved by the ethical committee of the Atomic Energy Commission, Damascus, Syria.

Results

Banding cytogenetics defined a complex karyotype of 46,X,t(X;20)(?;?),t(2;9)(?;?),del(3)(q?),t(6;14)(?;?),t(X;9)(?;?),t(6;14)(?;?),del(14)(q?),+der(14)t(3;14)(?;?),+dic(17;18),-17,-18,t(3;20)(?;?)[13]/47,X,t(X;20)(?;?),t(2;9)(?;?),del(3)(q?),t(6;14)(?;?),t(X;9)(?;?),t(6;14)(?;?),del(14)(q?),+der(14)t(3;14)(?;?),t(3;20)(?;?)[4]/46,XX[3] (Fig. 1). Further studies were performed based on molecular cytogenetics (Fig. 1). Dual-color-FISH (D-FISH) using specific WCP probes for chromosomes 2, 3, 6, 9, 14, 17, 18, 20 and X (data not shown), m-FISH confirmed a highly complex karyotype (Fig. 1), CEP 17 and 18 probes showed a dicentric chromosome leading to deletions of parts of the short arms of the involved chromosomes (data not shown). The locus-specific probe 17p13 (*TP53*) confirmed the absence of the 17p on the dic(17;18) (Fig. 2). Finally, aMCB using probes for the corresponding chromosomes were performed; Fig. 3). Thus, the following final karyotype was determined:

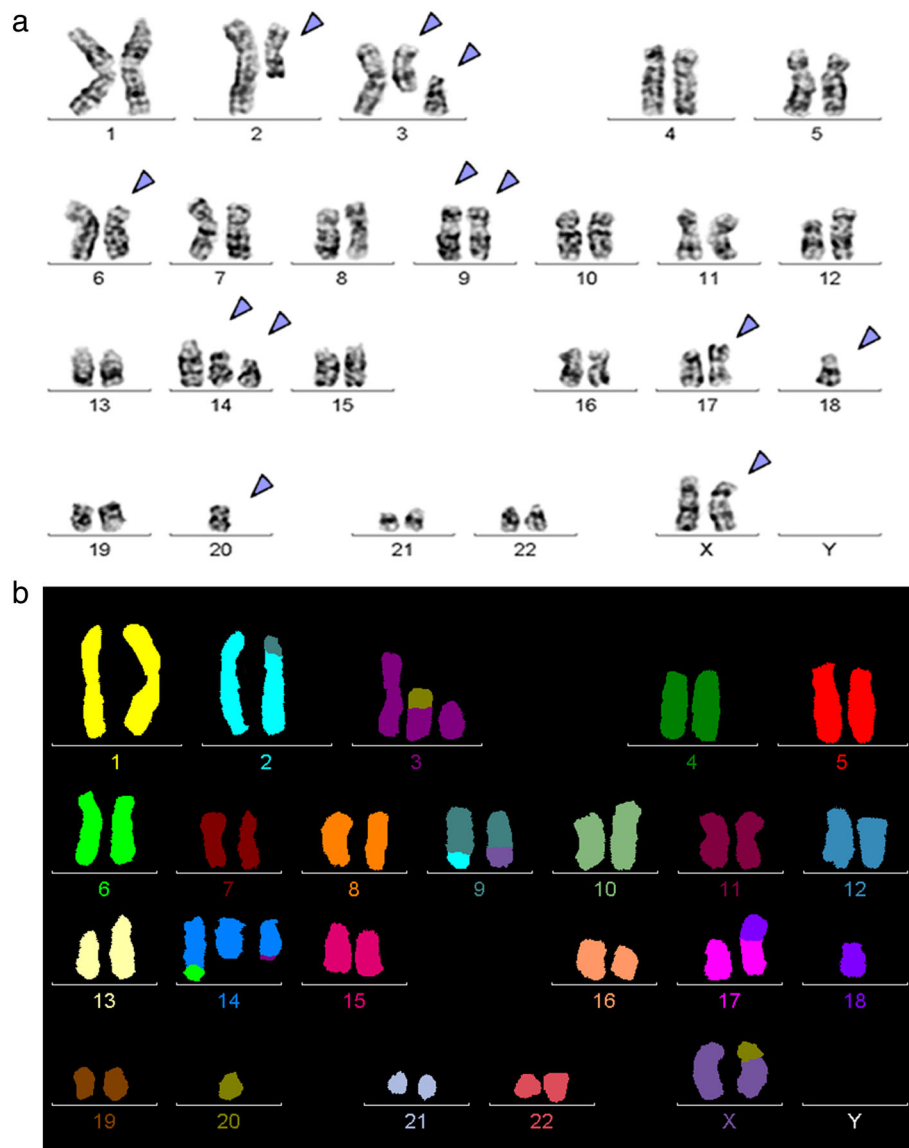

Fig. 1 Karyotype and chromosomal aberrations were confirmed using molecular cytogenetic approaches. **a** GTG-banding revealed the following karyotype in 13/20 metaphases: 46,X,der(X)t(X;20)(p21.3;q11.2),t(2;9)(p21;q22.3),del(3)(q26.2),t(6;14)(p22.3;q32),t(X;9)(p21.3;q22.3),t(6;14)(p22.3;q32),del(14)(q23),+der(14)(14pter->14q23::3q26.1~2:),+dic(17;18)(18qter->18p11.21::17p11.2->17qter),-17,-18,t(3;20)(q26.2;q12)[13]/47,X,t(X;20)(p21.3;q11.2),t(2;9)(p21;q22.3),del(3)(q26.2),t(6;14)(p22.3;q32),t(X;9)(p21.3;q22.3),t(6;14)(p22.3;q32),del(14)(q23),+der(14)(14pter->14q23::3q26.1~2:),t(3;20)(q26.2;q12)[4]/46,XX[3]. All derivative chromosomes are marked and highlighted by arrow heads. **b** M-FISH confirmed that complexity of the karyotype

46,X,t(X;20)(p21.3;q11.2),t(2;9)(p21;q22.3),del(3)(q26.2),t(6;14)(p22.3;q32),t(X;9)(p21.3;q22.3),t(6;14)(p22.3;q32),del(14)(q23),+der(14)(14pter->14q23::3q26.1~2:),+dic(17;18)(18qter->18p11.21::17p11.2->17qter),-17,-18,t(3;20)(q26.2;q12)[13]/47,X,t(X;20)(p21.3;q11.2),t(2;9)(p21;q22.3),del(3)(q26.2),t(6;14)(p22.3;q32),t(X;9)(p21.3;q22.3),t(6;14)(p22.3;q32),del(14)(q23),+der(14)(14pter->14q23::3q26.1~2:),t(3;20)(q26.2;q12)[4]/46,XX[3].

Flow cytometric analysis of peripheral blood specimen characterized this case as B-lineage lymphoproliferative disorder most likely follicular center cell lymphoma according to WHO recommendations. The abnormal cell population

(15%) was positive for CD45^{dim}, HLA-DR, CD19, CD20, CD10, CD79b, CD123, CD32, CD235a, Lambda and expressed CD7, CD117, CD22, CD23, and CD38 heterogeneously. This cell population was negative for CD34, CD103, CD5, CD11c, sIgD and sIgM.

Conclusions

We report a cytogenetically highly complex adult FL grade 2 case that transformed to B-ALL with a karyotype involving eleven chromosomes, a dicentric derivative derived from parts of chromosomes 17 and 18 leading to partial monosomy 17p including TSG *TP53* and three yet

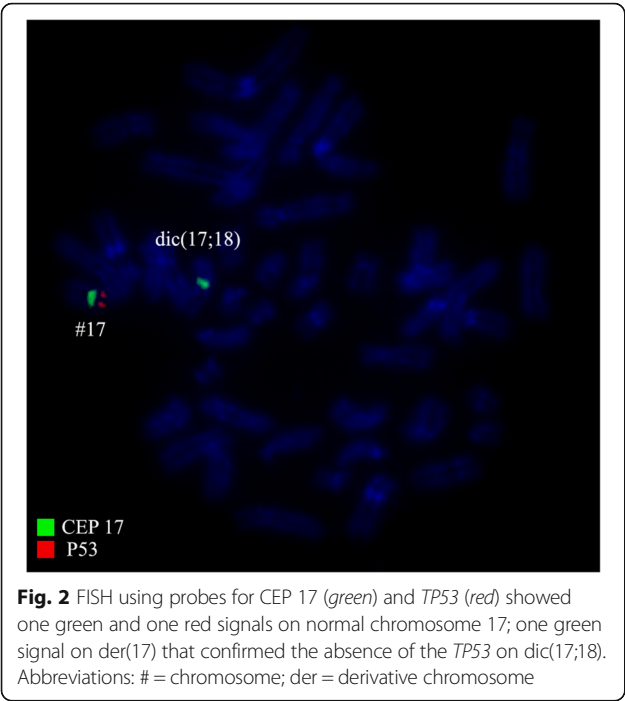

unreported chromosomal aberrations: t(X;20)(p21.3;q11.2), t(3;20)(q26.2;q12) and dic(17;18)(p11.2;p11.2).

Dicentric chromosomes are normally considered to be unstable during mitosis; an idea that was not supported by this and previous own studies [10]. The role of dicentric chromosomes in cancer [11, 12] is still a field to be studied in more detail in future.

FL is regarded as a distinct entity by virtue of its characteristic cellular composition of follicle center cells (centroblasts and centrocytes), uniform immunophenotype (CD10⁺), and common cytogenetic background displaying the translocation t(14;18)(q32;q21) in most of the cases [13]. Since this primary immortalizing event does not render the cells malignant, it is thought that additional secondary aberrations are necessary for tumorigenesis. In FL, the most frequently reported secondary changes are gains of chromosomes 7p or 7q, Xp, 12q and 18q, as well as losses on 6q and possibly mutations of *BCL2* and/or *BCL6* genes. The presence of additional genomic aberrations, in particular 17p and 6q deletions, is more frequent in grade 2 and 3 FL patients and correlated with shorter survival and a higher rate of transformation into DLBCL [14, 15].

The p53 protein, encoded by *TP53* tumor suppressor gene (17p13), lies at the point of convergence of a number of cellular stress pathways [16]. Activation induces cell cycle arrest, DNA repair and, in irreparably damaged cells, apoptosis [9]. Mutations of *TP53* are the most commonly



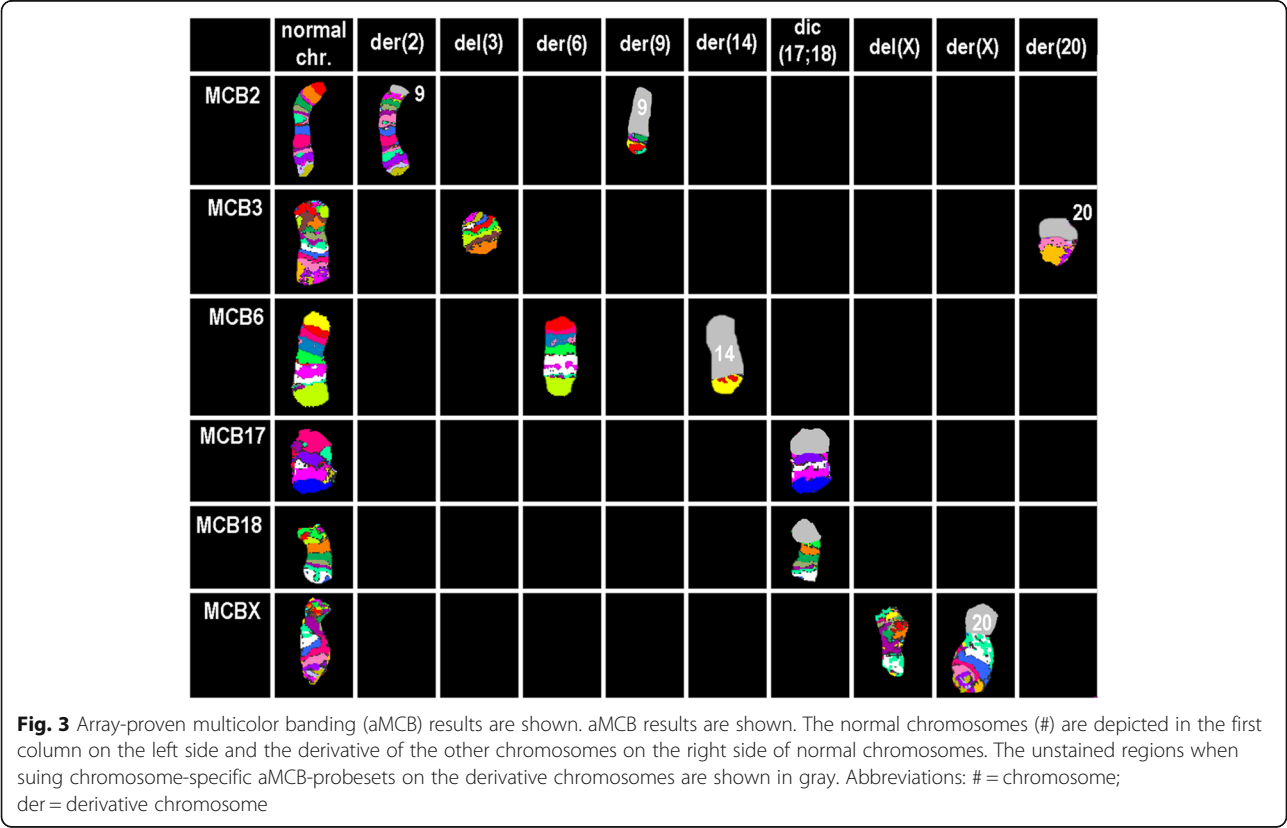

observed in cancer [17]. In FL, mutations are infrequent, while in de novo DLBCL they are more common and may correlate with an adverse prognosis [18]. A recent study suggests that the detection of *TP53* mutations in primary diagnostic specimens of FL without signs of transformation also characterizes a patient subgroup with worse prognosis [19].

Approximately 10–60% of FL cases transform into DLBCL as well as Burkitt's lymphoma, precursor B lymphoblastic lymphoma and classical type of Hodgkin's lymphoma [2–4]. However, FL transforming into ALL has been documented in a limited number of cases [3, 4, 20–23]. Some chromosomal aberrations such as gains in chromosomes 2, 3q and 5 have been linked to higher grade transformations and inferior survival [24].

According to the literature, translocation t(2;9) involving short and/or long arms of these chromosomes has been reported in four FL cases to date [25]. Also, translocation t(X;9), deletion del(3)(q26), translocation t(6;14), deletion del(14)(q23), translocation t(3;14) and translocation t(17;18) were previously reported in 3, 3, 3, 1, 54 and 3 FL cases, respectively [25]. Interestingly, translocation t(X;20)(p21.3;q11.2), translocation t(3;20)(q26.2;q12) and dicentric chromosome dic(17;18) has never been described in FL cases. In addition, chromosomal bands such as 2p21, 3q26.2, 6p22.3, 9p22.3, 14q32, 17p11, 18p11, 20q12 and Xp21.3 are involved in chromosomal rearrangements in 14, 16, 5, 19, 1170, 36, 16, 1 and 8 cases, respectively [25]. To the best of our knowledge, a combination of all these rearrangements in one FL case was not previously reported [25]; the present case report is the first one to observe an adult FL transformed to B-ALL with high complex karyotype.

Al-Tourah et al. [26] established a clinical diagnosis of transformation based on the presence of at least one of the following: sudden rise in LDH, rapid discordant localized nodal growth, new involvement of unusual extranodal sites, new B symptoms can be observed in 30–56% of FL patients and de novo hypercalcemia. However, clinical criteria may not correctly identify all the patients, since some of these symptoms may be associated with FL progression without histological evidence of transformation, while in other cases transformation may not be associated with any of these symptoms [27]. Moreover, FL transformation can also be diagnosed in the absence of all these clinical features at the time of a clinically asymptomatic FL relapse manifested by reappearance of enlarged lymph nodes [27].

The median time from diagnosis to transformation in the reported series ranges from 40 to 66 months, with the earliest transformation reported at 2 months and the latest at 25 years [26, 28, 29]. Transformation may occur at the time of the first or any of the subsequent progressions or recurrences in patients undergoing either expectant follow-up or during and after therapy [27]. Most studies have reported a

poor prognosis after transformation with a median duration of survival ranging from 2.5 months to 2 years [27].

Chromothripsis represents one subtype of genomic chaos with highly rearranged chromosomes affecting one or a small number of chromosomes and it was detected in 1% of blood cancers [30]. Genome chaos likely plays a role in the evolution of most cancers [30]. Liu et al. [31] proposed that genome chaos is a common dynamic contributor to cancer progression. However, chromothripsis is not necessarily detectable in all tumors at all stages, it likely occurs during transitional phases (immortalization, transformation, tumor formation, metastasis, and drug resistance) of cancer evolution and is often eliminated or reduced during or after these transitions [32].

In conclusion, we described here a de novo adult FL grade 2 that transformed to B-ALL at diagnosis with a unique complex karyotype involving monosomy TSG *TP53* and three novel uncommon chromosomal aberrations t(X;20)(p21.3;q11.2), t(3;20)(q26.2;q12) and dic(17;18)(p11.2;p11.2). The patient was treated with hyper-CVAD but she relapsed many times. All findings including monosomy of 17p are considered to be an adverse prognostic factor in FL.

Methods

Chromosome analysis

Chromosome analysis using GTG-banding according to standard procedures [33] was performed before the treatment started. 20 metaphase cells derived from unstimulated bone marrow culture were analyzed. Karyotype was described according to the International System for Human Cytogenetic Nomenclature (ISCN 2013) [34].

Molecular cytogenetics

Fluorescence *in situ* hybridization (FISH) using whole chromosome painting (WCP) probes for chromosomes 2, 3, 6, 9, 14, 17, 18, 20 and X (MetaSystems, Altusheim, Germany), centromere-specific probes (CEP) for chromosomes 17 and 18 (Abbott Molecular/Vysis, USA), and a specific probe for 17p13 (*TP53*) (Q-Bio-gene, USA) were applied according to manufacturer's instructions [33]. Multicolor FISH (m-FISH) and FISH using the corresponding chromosome 2, 3, 6, 17, 18 and X specific array-proven multicolor banding (aMCB) probe sets was performed as previously reported [35]. A minimum of 10 metaphase spreads was analyzed, using a fluorescence microscope (AxioImager.Z1 mot, Carl Zeiss Ltd., Hertfordshire, UK) equipped with appropriate filter sets to discriminate between a maximum of five fluorochromes plus the counterstain DAPI (4',6-diamino-2-phenylindole). Image capture and processing were performed using an ISIS imaging system (MetaSystems).

Flow cytometric immunophenotype

Immunophenotyping was done using a general panel of fluorescent antibodies against the following antigens typical for different cell lineages and cell types: CD1a, CD2, CD3, CD4, CD5, CD8, CD10, CD11b, CD11c, CD13, CD14, CD15, CD16, CD19, CD20, CD22, CD23, CD32, CD33, CD34, CD38, CD41a, CD45, CD56, CD57, CD64, CD103, CD117, CD123, CD138, CD209, CD235a and CD243; in addition antibodies to Kappa and Lambda light Chains, IgD, sIgM, and HLADr were tested. All antibodies were purchased from BD Biosciences. Samples were analyzed on a BD FACSCalibur™ flow cytometer. Autofluorescence, viability, and isotype controls were included. Flow cytometric data acquisition and analysis were conducted by BD Cellquest™ Pro software.

Abbreviations

ALL: Acute lymphoblastic leukemia; ALT: Alanine aminotransferase; aMCB: Array-proven multicolor banding; AST: Aspartate aminotransferase; B-ALL: B-acute lymphoblastic leukemia; CEP: Centromeric probe; D-FISH: Dual-color-FISH; DLBCL: Diffuse large B-cell lymphoma; FISH: Fluorescence *in situ* hybridization; FL: Follicular lymphoma; ISCN: International System for Human Cytogenetic Nomenclature; LDH: Lactate dehydrogenase; NHL: Non-Hodgkin's lymphoma; PB: Peripheral blood; RBC: Red blood cells; TSG: Tumor suppressor genes; WBC: White blood cell; WCP: Probes whole chromosome painting probes; WHO: World Health Organization

Acknowledgements

We thank Prof. I. Othman, the Director General of Atomic Energy Commission of SYRIA (AECS) and Dr. N. Mirali, Head of Molecular Biology and Biotechnology Department for their support. This work was supported by the AECS.

Funding

This work was supported by the Atomic Energy Commission of SYRIA (AECS).

Availability of data and materials

All data generated or analyzed during this study are included in this published article.

Authors' contributions

AW, FM and WA provided the case and/or did primary cytogenetic and main part of the FISH-tests; AA did the flow cytometry analysis; AW, SB and TL did detailed FISH studies. WA supervised the cytogenetic analysis as Head of HGD. AW and TL drafted the paper and all authors read and approved the final manuscript.

Competing interests

The authors declare that they have no competing interests. Funding there was no funding for this stud.

Consent for publication

The document for consent for publication is available for inspection for the editors.

Ethics approval and consent to participate

As all tests were done during diagnostic testing so in principle no ethical approval or consent to participate was necessary. Still for publication of the case the authors requested an ethical approval, which is available for inspection for the editors.

Author details

¹Human Genetics Division, Department of Molecular Biology and Biotechnology, Atomic Energy Commission of Syria, P.O. Box 6091, Damascus, Syria. ²Jena University Hospital, Institute of Human Genetics, Kollegiengasse 10, D-07743 Jena, Germany. ³Molecular Biology and Biotechnology Department, Mammals Biology Division, Flow-cytometry Laboratory, Atomic Energy Commission of Syria, P.O. Box 6091 Damascus, Syria.

Received: 22 August 2016 Accepted: 23 November 2016

Published online: 20 December 2016

References

1. Swerdlow SH, Campo E, Harris NL, Jaffe ES, Pileri SA, Stein H, et al., editors. WHO classification of tumours of haematopoietic and lymphoid tissues. 4th ed. Lyon: WHO Press; 2008. p. 224–5.
2. de-Jong D, de-Boer JP. Predicting transformation in follicular lymphoma. *Leuk Lymphoma*. 2009;50:1406–11.
3. De-Jong D, Voetdijk BM, Beverstock GC, Van-Ommen GJ, Willemze R, Kluin PM. Activation of the c-myc oncogene in a precursor-B-cell blast crisis of follicular lymphoma, presenting as composite lymphoma. *N Engl J Med*. 1988;318:1373–8.
4. Gauwerky CE, Haluska FG, Tsujimoto Y, Nowell PC, Croce CM. Evolution of B-cell malignancy: pre-B-cell leukemia resulting from MYC activation in a B-cell neoplasm with a rearranged BCL2 gene. *Proc Natl Acad Sci U S A*. 1988;85:8548–52.
5. Hubbard SM, Chabner BA, DeVita VT, Simon R, Berard CW, Jones RB, et al. Histologic progression in non-Hodgkin's lymphoma. *Blood*. 1982;59:258–64.
6. Oviatt DL, Voutsar JB, Collins RD, Flexner JM, Stein RS. Malignant lymphomas of follicular center cell origin in humans. V. Incidence, clinical features, and prognostic implications of transformation of small cleaved cell nodular lymphoma. *Cancer*. 1984;53:1109–14.
7. Johansson B, Mertens F, Mitelman F. Cytogenetic evolution patterns in non-Hodgkin's lymphoma. *Blood*. 1995;86:3905–14.
8. Horsman DE, Connors JM, Pantzar T, Gascoyne RD. Analysis of secondary chromosomal alterations in 165 cases of follicular lymphoma with t(14;18). *Genes Chromosomes Cancer*. 2001;30:375–82.
9. Davies AJ, Lee AM, Taylor C, Clear AJ, Goff LK, Iqbal S, et al. A limited role for TP53 mutation in the transformation of follicular lymphoma to diffuse large B-cell lymphoma. *Leukemia*. 2005;19:1459–65.
10. Ewers E, Yoda K, Hamid AB, Weise A, Manvelyan M, Liehr T. Centromere activity in dicentric small supernumerary marker chromosomes. *Chromosome Res*. 2010;18:555–62.
11. Camps J, Mrasek K, Prat E, Weise A, Starke H, Egozcue J, et al. Molecular cytogenetic characterisation of the colorectal cancer cell line SW480. *Oncol Rep*. 2004;11:1215–8.
12. Heller A, Trifonov V, Rubtsov N, Sauerbrey A, Starke H, Loncarevic IF, et al. Complex chromosomal rearrangements in a secondary acute myeloblastic leukemia after chemotherapy in TRAPS. *Oncol Rep*. 2003;10:1789–92.
13. Harris NL, Jaffe ES, Stein H, Banks PM, Chan JK, Cleary ML, et al. A revised European-American classification of lymphoid neoplasms: a proposal from the International Lymphoma Study Group. *Blood*. 1994;84:1361–92.
14. Tilly H, Rossi A, Stamatoullas A. Prognostic value of chromosomal abnormalities in follicular lymphoma. *Blood*. 1994;84:1043–9.
15. Viardot A, Barth TF, Moller P, Dohner H, Bentz M. Cytogenetic evolution of follicular lymphoma. *Semin Cancer Biol*. 2003;13:183–90.
16. Junttila MR, Evan GI. p53—a Jack of all trades but master of none. *Nat Rev Cancer*. 2009;9:821–9.
17. Olivier M, Eeles R, Hollstein M, Khan MA, Harris CC, Hainaut P. The IARC TP53 database: new online mutation analysis and recommendations to users. *Hum Mutat*. 2002;19:607–14.
18. Ichikawa A, Kinoshita T, Watanabe T, Kato H, Nagai H, Tsuchita K, et al. Mutations of the p53 gene as a prognostic factor in aggressive B-cell lymphoma. *N Engl J Med*. 1997;337:529–34.
19. O'Shea D, O'Riain C, Taylor C, Waters R, Carloti E, Macdougall F, et al. The presence of TP53 mutation at diagnosis of follicular lymphoma identifies a high-risk group of patients with shortened time to disease progression and a poorer overall survival. *Blood*. 2008;112:3126–9.
20. Kroft SH, Domati-Saad R, Finn WG, Dawson DB, Schnitzer B, Singleton TP, et al. Precursor B-lymphoblastic transformation of grade I follicle center lymphoma. *Am J Clin Pathol*. 2000;113:411–8.
21. Kobrin C, Cha S-C, Qin H, Raffield M, Fend F, Quintanilla-Martinez L, et al. Molecular analysis of light-chain switch and acute lymphoblastic leukemia transformation in two follicular lymphomas: Implications for lymphomagenesis. *Leuk Lymphoma*. 2006;47:1523–34.
22. Ning Y, Foss A, Kimball AS, Neill N, Matz T, Schultz R. Characterization of a case of follicular lymphoma transformed into B-lymphoblastic leukemia. *Mol Cytogenet*. 2013;6:34.
23. Sun X, Gordon LI, Peterson LC. Transformation of follicular lymphoma to acute lymphoblastic leukemia. *Arch Pathol Lab Med*. 2002;126:997–8.

24. Eide MB, Liestøl K, Lingjaerde OC, Hystad ME, Kresse SH, Meza-Zepeda L, et al. Genomic alterations reveal potential for higher grade transformation in follicular lymphoma and confirm parallel evolution of tumor cell clones. *Blood*. 2010;116:1489–97.
25. Mitelman F, Johansson B, Mertens F, editors. Mitelman database of chromosome aberrations and gene fusions in cancer. 2015. <http://cgap.nci.nih.gov/Chromosomes/Mitelman> [accessed 11.12.2015].
26. Al-Tourah AJ, Gill KK, Chhanabhai M, Hoskins PJ, Klasa RJ, Savage KJ, Sehn LH, et al. Population-based analysis of incidence and outcome of transformed non-Hodgkin's lymphoma. *J Clin Oncol*. 2008;26:5165–9.
27. Lossos IS, Gascoyne RD. Transformation of follicular lymphoma. *Best Pract Res Clin Haematol*. 2011;24:147–63.
28. Bastion Y, Sebban C, Berger F, Felman P, Salles G, Dumontet C, Bryon PA, et al. Incidence, predictive factors, and outcome of lymphoma transformation in follicular lymphoma patients. *J Clin Oncol*. 1997;15:1587–94.
29. Montoto S, Davies AJ, Matthews J, Calaminici M, Norton AJ, Amess J, et al. Risk and clinical implications of transformation of follicular lymphoma to diffuse large B-cell lymphoma. *J Clin Oncol*. 2007;25:2426–33.
30. Stephens PJ, Greenman CD, Fu B, Yang F, Bignell GR, Mudie LJ, et al. Massive genomic rearrangement acquired in a single catastrophic event during cancer development. *Cell*. 2011;144:27–40.
31. Liu G, Stevens J, Horne S, Abdallah B, Ye K, Bremer S, et al. Genome chaos: Survival strategy during crisis. *Cell Cycle*. 2014;13:528–37.
32. Heng HH, Stevens JB, Liu G, Bremer SW, Ye KJ, Reddy PV, et al. Stochastic cancer progression driven by nonclonal chromosome aberrations. *J Cell Physiol*. 2006;208:461–72.
33. AL-achkar W, Wafa A, Nweder MS. A complex translocation t(5;9;22) in Philadelphia cells involving the short arm of chromosome 5 in a case of chronic myelogenous leukemia. *J Exp Clin Cancer Res*. 2007;26:411–5.
34. Shaffer LG, McGowan-Joran J, Schmid MS. ISCN 2013: an international system of human cytogenetic nomenclature. Unionville: S. Karger Publications, Inc; 2013.
35. Liehr T, Heller A, Starke H, Rubtsov N, Trifonov V, Mrasek K, et al. Microdissection based high resolution multicolor banding for all 24 human chromosomes. *Int J Mol Med*. 2002;9:335–9.

Submit your next manuscript to BioMed Central and we will help you at every step:

- We accept pre-submission inquiries
- Our selector tool helps you to find the most relevant journal
- We provide round the clock customer support
- Convenient online submission
- Thorough peer review
- Inclusion in PubMed and all major indexing services
- Maximum visibility for your research

Submit your manuscript at
www.biomedcentral.com/submit

