

RESEARCH ARTICLE

Open Access



Surgical repair of inferior sinus venosus defects: a novel approach with unsnared inferior vena cava

Fushun Lin¹, Hong Tang² and Xijun Xiao^{1*}

Abstract

Background: Inferior sinus venosus defects (SVD) are very rare and difficult to image from transthoracic echocardiography. Surgical errors were occasionally reported in the repair of inferior SVDs.

Results: The authors have operated on 12 inferior SVD patients using bicaval cannulation with unsnared inferior vena cava (IVC) and proved successful.

Conclusion: This technique guaranteed a better exposure of surgical field and facilitate identifying the anatomical relationship between lower part of the SVD and IVC orifice, thus avoiding postoperative IVC - left atrial shunt and other surgical mistakes.

Keywords: Cardiac surgery, Inferior sinus venosus defect, Cannulation, Tourniquets

Background

Inferior Sinus venosus defect is a rare type of interatrial communication involving lower part of the atrial septum derived from the sinus venosus [1, 2]. The lower edge of the defect has no residual atrial septal tissue thus the orifice of IVC strides over the atrial septum [3–5]. Giant residual Eustachian valve in some patients may be mistaken as the lower edge of the defect, leading to misdiagnosis [3]. Preoperative diagnosis of inferior SVD remains challenging. TEE has been reported to be better than TTE in diagnosing inferior SVD [3, 5, 6]. Even so, the accurate preoperative diagnosis of inferior SVD is difficult, especially in medical centers where TEE cannot be routinely performed.

As the defects locate inferioposterior to the fossa ovalis and are difficult to depict by TTE preoperatively, surgical errors were occasionally reported if the anatomical correlation was not fully identified [3, 7]. A rare but serious complication is residual IVC- left atrial shunt due

to missuture of atrial septal flap to the Eustachian valve which was mistaken as lower edge of the defect [7–9].

Methods

We operated on one inferior SVD patient complicated with partial anomalous pulmonary venous return. A residual IVC - left atrial shunt were discovered by intraoperative transesophageal echocardiography soon after the surgery as the patient became cyanotic and hypoxic (Fig. 1). In order to improve access to the most inferior part of the defect, we reestablished the cardiopulmonary bypass through superior vena cava and right femoral vein cannulation, removed the originally missutured patch and repatched the defect.

In the management of this patients, we recognized that the main point of its surgical repair is the clear display of the inferior border of SVD and its surrounding structures. It is the IVC cannulation and the tightened tourniquet that hindered surgeons from getting a clear recognition of the surrounding structures. A more suitable and feasible cannulation technique to ensure exposure of the defect might be bicaval cannulation without snaring the IVC. We put it into practice in subsequent 12 patients with inferior SVD and proved successful.

* Correspondence: XijunXiao@yeah.net

The work described has not been submitted elsewhere for publication, in whole or in part, and all the authors listed have approved the manuscript that is enclosed.

¹Department of Cardiovascular Surgery, West China Hospital, Sichuan University, Guoxuexiang 37th, 610041 Chengdu, Sichuan, P.R. China
Full list of author information is available at the end of the article

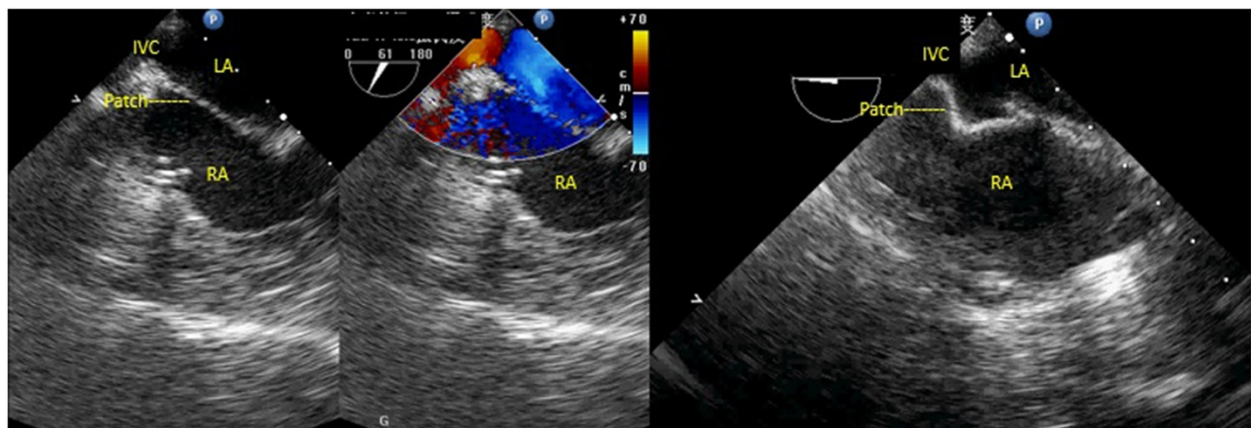

Fig. 1 TEE showed an IVC-left atrium diversion soon after the repair. LA left atrium; RA right atrium; IVC inferior vena cava

Results

The essential skills of this technique are : bicaval cannulation was performed and SVC was routinely blocked with tightened tape, but the IVC leaving unsnared without any inferior tourniquet; right atriotomy was performed and an intracardiac suction tube was placed into the IVC orifice to obtain a clean surgical field in case that some blood would flow back into the right atrium during the CPB; after a clear inspection of the lower edge of atrial septal defect, IVC orifice, Eustachian valve, pulmonary vein insertion and surrounding structures, 4–6 stitches of 4–0 prolene pledgetted mattress sutures were used along the back side of the IVC orifice, then pushed

the patch down and completed the repair with running sutures (Fig. 2).

Discussion

There were reports about unsnared IVC techniques in particular situations with complex congenital anomaly or severe pericardial adhesions. In their depiction, femoral vein cannulation and unsnared IVC was applied to facilitate the surgical operations [10]. However, considering femoral vein cannulation need more operative procedures like additional preparation of groin area and dissection of femoral artery which may prolong the operating time, our experience indicated that the IVC could also be left unsnared while using conventional bicaval cannulation technique.

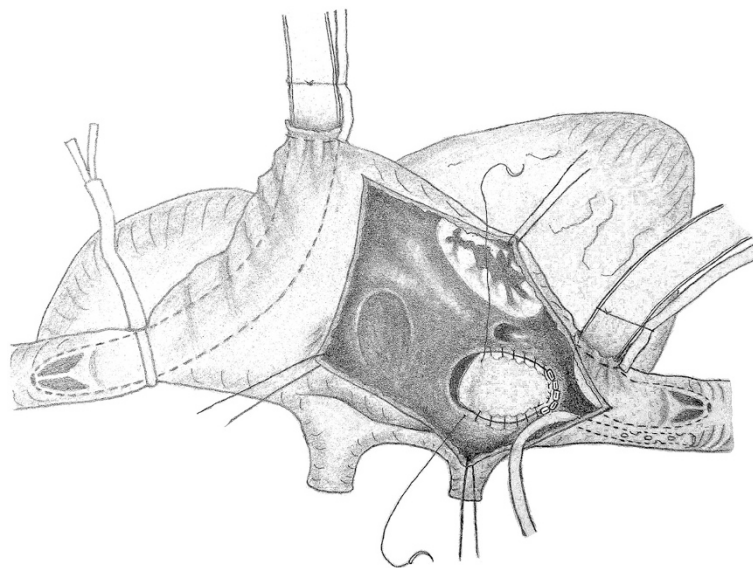

Fig. 2 When conventional bicaval cannulation were applied, leaving the IVC unsnared can also facilitate to get a better exposure of the lower part of the SVD and IVC orifice. An intracardiac suction tube was placed into the IVC orifice to help blood drainage of the IVC

Conclusions

In conclusion, for the surgical approach of inferior SVD patients, especially those not clearly diagnosed preoperatively, the conventional bicaval cannulation and the tightened IVC tourniquet may lead to shrinkage, folding and poor exposure of the lower part of SVD as well as the IVC opening. On the other hand, femoral vein cannulation need more operative procedures and is time consuming. In this situation, there is no need to remove the IVC cannulation and recannulate the femoral vein, just leaving the IVC unsnared can also facilitate to get a better exposure of the lower part of the SVD and IVC orifice, thus avoiding postoperative IVC - left atrial shunt and other surgical mistakes.

Abbreviations

CPB: cardiopulmonary bypass; IVC: inferior vena cava; SVD: sinus venosus defect; SVC: superior vena cava; TEE: transesophageal echocardiography; TTE: transthoracic echocardiography.

Competing interests

We declare that we do not have any commercial or financial interest that is in connection with the work submitted.

Authors' contributions

Lin collected clinical materials of these patients, participated in the design of the study and performed the statistical analysis, and drafted the manuscript. Tang participated in the acquisition of echocardiographic images, and participated in the design and coordination sequence alignment. Xiao carried out the surgery of these patients, conceived of the study and coordination and helped to draft the manuscript. All authors read and approved the final manuscript.

Authors' information

Xiao, professor of cardiovascular department in West China Hospital. As an experienced cardiac surgeon, he committed to the surgical repair of cardiac valvular diseases and congenital heart malformation.

Author details

¹Department of Cardiovascular Surgery, West China Hospital, Sichuan University, Guoxuexiang 37th, 610041 Chengdu, Sichuan, P.R. China.

²Cardiology Department, West China Hospital, Sichuan University, Chengdu, P.R. China.

Received: 17 April 2015 Accepted: 28 October 2015

Published online: 06 November 2015

References

1. Anderson RH, Ettegui JA, Devine WA. Sinus venous defect. *Am Heart J*. 1995;129:1229–30.
2. Zaghal AAM, Li J, Anderson RH, Lincoln C, Shore D, Rigby ML. Anatomical criteria for diagnosis of sinus venosus syndrome. *Heart*. 1997;78:298–304.
3. Plymale J, Kolinski K, Frommelt P, Bartz P, Tweddell J, Earing M. Inferior sinus venosus defects: anatomic features and echocardiographic correlates. *Pediatr Cardiol*. 2013;34(2):322–6.
4. Kessel-Schaefer A, Linka A, Pretre R. Inferior sinus venosus defect associated with incomplete cor triatriatum dexter and patent foramen ovale. *Eur J Echocardiogr*. 2006;7(3):239–42.
5. Tomar M, Radhakrishnan S, Kaushal SK, Dagar KS, Iyer KS, Shrivastava S. Inferior-type caval vein defect-echocardiographic and surgical description of a large series of patients. *Cardiol Young*. 2012;22(3):270–8.
6. Cho HJ, Chung WJ, Bong JM, Shin KC, Shin MS, Kang WC, et al. Inferior sinus venosus type atrial septal defect initially presenting pulmonary hypertension on transthoracic echocardiography. *J Cardiovasc Ultrasound*. 2009;17(1):25–7.
7. McCormack RJM, Pickering D, Smith II. A rare type of atrial septal defect. *Thorax*. 1968;23:350–2.

8. Jain SA, Pinto R, Dalvi B. Iatrogenic diversion of IVC to left atrium after surgical closure of ASD. *Ann Pediatr Cardiol*. 2012;5(1):72–4.
9. Alanbaei M, Jutras L, Therrien J, Marelli A. Iatrogenic cyanosis and clubbing: 25 years of chronic hypoxia after the repair of an atrial septal defect. *Can J Cardiol*. 2007;23:901–3.
10. Corno AF, Horisberger J, David J, Von Segesser LK. Right atrial surgery with unsnared inferior vena cava. *Eur J Cardiothorac Surg*. 2004;26(1):219–20.

Submit your next manuscript to BioMed Central and take full advantage of:

- Convenient online submission
- Thorough peer review
- No space constraints or color figure charges
- Immediate publication on acceptance
- Inclusion in PubMed, CAS, Scopus and Google Scholar
- Research which is freely available for redistribution

Submit your manuscript at
www.biomedcentral.com/submit

