

# Early dysfunctions of fronto-parietal praxis networks in Parkinson's disease

Eva Matt<sup>1,2</sup> · Thomas Foki<sup>1,2</sup> · Florian Fischmeister<sup>1,2</sup> · Walter Pirker<sup>1</sup> · Dietrich Haubenberger<sup>1,3</sup> · Jakob Rath<sup>1,2</sup> · Johann Lehrner<sup>1</sup> · Eduard Auff<sup>1</sup> · Roland Beisteiner<sup>1,2,4</sup>

© The Author(s) 2016. This article is published with open access at Springerlink.com

**Abstract** In Parkinson's disease (PD) the prevalence of apraxia increases with disease severity implying that patients in early stages may already have subclinical deficits. The aim of this exploratory fMRI study was to investigate if subclinical aberrations of the praxis network are already present in patients with early PD. In previous functional imaging literature only data on basal motor functions in PD exists. Thirteen patients with mild parkinsonian symptoms and without clinically diagnosed apraxia and 14 healthy controls entered this study. During fMRI participants performed a pantomime task in which they imitated the use of visually presented objects. Patients were measured ON and OFF dopaminergic therapy to evaluate a potential medication effect on praxis abilities and related brain functions. Although none of the patients was apraxic according to De Renzi ideomotor scores (range 62–72), patients OFF showed significantly lower praxis scores than controls. Patients exhibited significant hyperactivation in left fronto-parietal core areas of the praxis network. Frontal activations were clearly dominant in patients and

were correlated with lower individual praxis scores. We conclude that early PD patients already show characteristic signs of praxis network dysfunctions and rely on specific hyperactivations to avoid clinically evident apraxic symptoms. Subclinical apraxic deficits were shown to correlate with an activation shift from left parietal to left frontal areas implying a prospective individual imaging marker for incipient apraxia.

**Keywords** Parkinson's disease · fMRI · Apraxia · Praxis network · Dopaminergic therapy

## Background

Apraxia is a higher-order motor disorder resulting from brain disease affecting the performance of learned, skilled movements (Leiguarda and Marsden 2000). Apraxic patients frequently exhibit deficits in pantomiming and actual use of objects or tools and in imitating gestures (Geschwind and Damasio 1985). Praxis deficits have been shown to have adverse effects on activities of daily living, e.g. mealtime behavior or body hygiene (Foundas et al. 1995; Hanna-Pladdy et al. 2003; Vanbellingen et al. 2012) and to hinder the rehabilitation progress (Dovern et al. 2012; Bienkiewicz et al. 2014). Importantly, these apraxic symptoms cannot be explained by basal motor or sensory deficits and are thus considered as impairments of central motor planning (Rothi and Heilman 1997). Although basal motor functions in PD have already been investigated with functional imaging, no fMRI investigation of praxis functions in PD or other clinical populations exists so far.

Eva Matt and Thomas Foki contributed equally to this work.

✉ Roland Beisteiner  
roland.beisteiner@meduniwien.ac.at

<sup>1</sup> Department of Neurology, Medical University of Vienna, Währinger Gürtel 18-20, A-1090 Vienna, Austria

<sup>2</sup> MR Centre of Excellence, Medical University of Vienna, Währinger Gürtel 18-20, A-1090 Vienna, Austria

<sup>3</sup> NINDS Intramural Research Program, National Institutes of Health, 9000 Rockville Pike, Bethesda, MD 20892, USA

<sup>4</sup> Department of Neurology, MR Centre of Excellence, Medical University of Vienna, Währinger Gürtel 18-20, A-1090 Vienna, Austria

## Neuronal basis of praxis (dys)functions

Structural lesion studies in stroke or tumor patients and functional imaging studies in healthy subjects suggest that praxis functions are organized in a widespread left-hemispheric cortical network of parietal, frontal, and temporal areas (Niessen et al. 2014). Praxis abilities have been investigated using a broad spectrum of tasks addressing perception, imagination, imitation, and pantomiming of transitive (object related) and intransitive (expressive or communicative) gestures as well as the actual use of objects or tools (Bieńkiewicz et al. 2014).

A recent model (Buxbaum and Kalénine 2010; Binkofski and Buxbaum 2013) proposes that gesture production based on visual input recruits two distinct pathways within the dorsal visual processing stream (Ungerleider and Mishkin 1982; Milner and Goodale 1995). According to this model a bilateral dorso-dorsal stream incorporating superior occipital areas, the intraparietal sulcus, the superior parietal lobe, and the dorsal premotor cortex subserves online monitoring of actions directed at visible stimuli on the basis of their structural properties such as reaching towards an object or grasping (Binkofski and Buxbaum 2013). Indeed, lesions in the dorso-dorsal stream are associated with optic ataxia characterized by misreaching (Perenin and Vighetto 1988; Karnath and Perenin 2005), deficits in grasping (Tunik et al. 2005), but also with imitation deficits (Hoeren et al. 2014). The left-hemispheric ventro-dorsal stream running through medial superior temporal areas, the inferior parietal lobe, and the ventral premotor cortex is thought to contain long-term representations of skilled object-related actions (Heilman et al. 1982) including the ability to make inferences about the function of an object from its structure (Binkofski and Buxbaum 2013). Accordingly, lesions in the ventro-dorsal stream were found to produce deficits in pantomime or real use of objects, especially when the inferior parietal lobe is affected (Heilman et al. 1982; Buxbaum et al. 2007; Goldenberg and Spatt 2009; Randerath et al. 2010; Hoeren et al. 2014; Weiss et al. 2014; Buxbaum et al. 2014; Watson and Buxbaum 2015). In line with findings from lesion studies, functional imaging studies demonstrated the involvement of left parietal areas in different praxis task such as planning and execution of pantomiming or real use of objects (Choi et al. 2001; Ohgami et al. 2004; Fridman et al. 2006; Imazu et al. 2007; Króliczak and Frey 2009; Vingerhoets et al. 2011; Brandi et al. 2014; Mäki-Marttunen et al. 2014; Vry et al. 2015).

Frontal regions associated with apraxia comprise left inferior and middle frontal gyri (Buxbaum et al. 2003; Goldenberg et al. 2007; Hermsdörfer et al. 2013; Manuel et al. 2013; Buxbaum et al. 2014) as well as primary motor and pre-motor areas (Goldenberg et al. 2007; Huey et al. 2009; Weiss et al. 2014; Watson and Buxbaum 2015). Consistent with these findings, functional imaging studies reported frontal areas to be commonly co-activated with parietal

regions during praxis tasks (Choi et al. 2001; Ohgami et al. 2004; Fridman et al. 2006; Króliczak and Frey 2009; Mäki-Marttunen et al. 2014; Vry et al. 2015) that is likely to be mediated via fiber tracts connecting these regions (Vry et al. 2015). Indeed, lesions or degeneration of fronto-parietal connecting fiber tracts were found to impair praxis abilities (Kertesz and Ferro 1984; Zadikoff and Lang 2005; Borroni et al. 2008; Manuel et al. 2013). Moreover, left temporal regions were also found to be involved in praxis as reported from functional imaging studies (Choi et al. 2001; Johnson-Frey et al. 2005; Vingerhoets et al. 2011; Mäki-Marttunen et al. 2014; Lausberg et al. 2015; Vry et al. 2015) or lesion studies (Buxbaum et al. 2014; Watson and Buxbaum 2015). Additional, subcortical lesions can lead to apraxia as reported for the thalamus (Pramstaller and Marsden 1996; Buxbaum et al. 2014) and the basal ganglia (Pramstaller and Marsden 1996; Hanna-Pladdy et al. 2001; Huey et al. 2009).

## Apraxia in Parkinson's disease

Apraxia occurs in a large variety of neurological diseases and plays a major role in movement disorders including Parkinson's disease (PD), Huntington's disease (Hödl et al. 2008), primary cervical dystonia (Hoffland et al. 2011), and in corticobasal degeneration (Zadikoff and Lang 2005). In movement disorders a valid assessment is difficult since praxis deficits are superimposed on elementary motor dysfunctions like bradykinesia (Zadikoff and Lang 2005; Vanbellinghen et al. 2012). In PD, 17–64 % of the patients exhibit apraxic symptoms (Grossman et al. 1991; Leiguarda et al. 1997; Vanbellinghen et al. 2012). This variability in prevalence figures can most likely be attributed to variable apraxia assessments and patients investigated at different disease stages. Indeed, Vanbellinghen et al. (2012) reported that the frequency of apraxia increases with disease severity from 0 % in Hoehn and Yahr stage I up to nearly 40 % in stage 4. Apraxia in PD patients is mainly characterized by spatial errors and difficulties in imitating hand and finger posture, while gesture comprehension, recognition, and discrimination are preserved (Leiguarda et al. 1997). The latter study also report that apraxic deficits do not improve with dopaminergic treatment. Importantly, apraxia scores in PD are not correlated with motor disabilities (Goldenberg et al. 1986; Grossman et al. 1991; Leiguarda et al. 1997; Vanbellinghen et al. 2012).

## Functional imaging of basal motor and praxis functions

Up to now, no functional imaging study has addressed praxis (dys)functions in PD. In patients with apraxia due to corticobasal degeneration or stroke a few small studies reported metabolic and electrophysiological abnormalities. At rest, apraxic patients show a decreased regional blood flow

measured by SPECT (Stamenova et al. 2015) or hypometabolism measured by PET (Frasson et al. 1998; Peigneux et al. 2001) in fronto-parietal areas that could only partly be explained by structural abnormalities. An EEG study (Wheaton et al. 2008) found a lack of beta-band coherence between left parietal and left premotor areas but instead an increased coherence in right fronto-parietal regions in 5 apraxic patients with left hemispheric damage due to corticobasal degeneration or stroke during pantomime of tool use. Although limited by the high variability in patients regarding lesion type and location as well as the small sample size, these results suggest a disturbance of the left-hemispheric fronto-parietal praxis network in apraxic patients.

Functional imaging studies in PD have so far focused on basal motor abilities revealing aberrant activations in the motor network (Catalan et al. 1999; Sabatini et al. 2000; Haslinger et al. 2001; Buhmann et al. 2003; Wu and Hallett 2005; Ukmar et al. 2006; Yu et al. 2007; Foki et al. 2015; see Tessitore et al. 2014 for review). PD patients showed increased activation relative to controls in the primary motor cortex, lateral premotor areas, and in the cerebellum in studies comparing simple finger or hand movements with rest conditions (Sabatini et al. 2000; Haslinger et al. 2001; Ukmar et al. 2006; Yu et al. 2007). Studies contrasting complex vs. simple motor tasks reported additional hyperactivation in parietal areas (Catalan et al. 1999; Wu and Hallett 2005). Hypoactivation during simple motor tasks was found in PD patients OFF in the SMA (Haslinger et al. 2001; Buhmann et al. 2003; Yu et al. 2007) and in the primary motor cortex in drug-naïve patients (Buhmann et al. 2003).

While these studies shed light on the pathophysiology of motor dysfunctions in PD, they cannot explain why a substantial part of patients with PD show additional praxis difficulties. By definition, apraxia cannot be attributed to basal motor or sensory dysfunctions. As outlined above praxis functions depend on the integrity of a widespread cortical network subserving several integrative and cognitive functions such as object recognition, sensorimotor and visuospatial integration, temporal and spatial organization of movements, and conceptual understanding of gestures and objects (Bieńkiewicz et al. 2014). Lesion studies indicate that impairment of each of these functions and corresponding brain regions can lead or contribute to apraxic symptoms. While apraxia resulting from stroke or tumor can be clearly attributed to a circumscribed lesion, defining the neuropathological basis for praxis deficits in PD is more challenging. Since PD is not only associated with basal ganglia dysfunction but also with a progressive cortical neurodegeneration, a number of candidate regions for producing apraxic symptoms have to be taken into account. Behavioral studies demonstrated that PD patients with apraxia primarily show impairments of the spatial organization of gestural movements that is proposed to depend on the integration of occipital, parietal, and frontal activation

(Leiguarda et al. 1997; Binkofski and Buxbaum 2013). It's likely that patients with clinically overt apraxia show impaired functional activation in these areas. Since apraxic symptoms in PD rather evolve than occur (compared to stroke) there is a chance for detecting functional aberrations of praxis subserving regions even before the symptoms become clinically apparent and obstructive for individual functioning and wellbeing. Vanbellingen et al. (2012) already demonstrated that the prevalence of apraxia increases with disease severity in patients with PD implying that patients in subclinical apraxia stages may already show functional aberrations. Therefore, we selected patients in early stages of PD without a diagnosis of apraxia according to cut-off values of accepted clinical scales and subjected them to a praxis sensitive fMRI task. The De Renzi Ideomotor apraxia test (De Renzi et al. 1980) is a widely accepted clinical apraxia score which defines existence of apraxia with score values below 62. Accordingly, values above 62 may well indicate some "subclinical" apraxic deficits and the scale may be used to correlate imaging findings with score values. We also investigated patients ON and OFF dopaminergic therapy to test if antiparkinson medication affects praxis abilities and related brain activation. Our primary hypothesis was to find activation differences in PD patients compared to healthy controls in praxis related brain areas. Further, we assumed that praxis related activations correlate with praxis test scores on a single-subject level.

## Methods

### Participants

Fourteen patients with PD, recruited at the Department of Neurology of the Medical University of Vienna, entered this study. One patient was not able to perform the experiment in the OFF state and was thus excluded from final analysis. For the resulting 13 patients (six female, mean 58.7 years), age at disease onset was 54.2 years on average and mean disease duration was 6.3 years (Table 1). To be included, patients had to be right-handed as assessed with the Edinburgh Handedness Inventory (Salmaso and Longoni 1985), not older than 85 years of age, and show mild parkinsonian symptoms (Hoehn and Yahr stage 1–2) and no apraxia as determined by standard clinical evaluations ON dopaminergic therapy (see 2.2.). None of the patients showed a coexistence of other neurological diseases, significant head tremor, disabling rest or action tremor according to the UPDRS III (action tremor > 2), history of psychosis, cognitive impairment according to the Mini-Mental State Examination (MMSE, Folstein et al. 1975) using a cut-off value of < 26 (Kukull et al. 1994; Pezzotti et al. 2008), abnormal sensory functions as determined by clinical examination, or abnormal pentagon drawing in the MMSE. 14 healthy control subjects (HC) matched for age and gender

**Table 1** Subject characteristics and behavioral data

	Patients ( <i>N</i> =13)		HC ( <i>N</i> =14)
	ON	OFF	
Gender	6 female, 7 male		5 female, 9 male
Age	58.7 (13.0) years		57.4 (9.8) years
Age at disease onset (years)	54.2 (12.4)		
Disease duration (years)	6.3 (4.7)		
UPDRS III	22.5 (7.8) *	30.2 (12.2) *	
<sup>a</sup> Bradykinesia-Score	4.5 (1.3) *	5.8 (2.2) *	
No. Patients H&Y 2/2.5/3	8/5/0	5/7/1	
De Renzi Demonstration-of-Use score	20.0 (0.0)	20.0 (0.0)	20.0 (0.0)
De Renzi Ideomotor apraxia score (Cut-Off Value for Apraxia = 62)	70.9 (1.3)	70.2 (1.6)**	71.6 (0.6)**
Pantomime Rating	2.6 (0.4)	2.5 (0.5) **	2.7 (0.3) **
Finger taps per 20 s	21.1 (2.5)	22.1 (3.8)	20.5 (2.5)

Data as mean (standard deviation)

UPDRS Unified Parkinson's Disease Rating Scale, H&Y Hoehn and Yahr stage

<sup>a</sup> Individual cumulative bradykinesia indices of the right hand: sum of scores for items 23–25 of motor UPDRS

\*Significant difference between patients ON and OFF ( $P < .05$ )

\*\*Significant difference comparing healthy controls (HC) and patients ( $P < .05$ )

(five female, mean 57.4 years) were recruited from the general population. Control subjects had a normal neurological and psychiatric status without any history of CNS disease or a first grade relative with a primary movement disorder. The study was approved by the ethics committee of the Medical University of Vienna and all participants gave their written informed consents according to the Declaration of Helsinki.

### Clinical evaluations

All participants performed the De Renzi Ideomotor apraxia test (De Renzi et al. 1980) and the De Renzi Demonstration-of-Use test (De Renzi and Lucchelli 1988) before the fMRI experiments. In addition, patients underwent a neurological examination including Hoehn and Yahr scale, UPDRS III (including action tremor item 21 and bradykinesia index), and MMSE before each measurement (ON and OFF).

### Experimental design

During fMRI participants performed a pantomime task in which they imitated the use of visually presented objects with their right hand. This task has previously been shown to be highly sensitive for praxis functions (Heilman and Rothi 1993; Goldenberg and Spatt 2009). In accordance with previous studies (Choi et al. 2001; Ohgami et al. 2004; Foki et al. 2015) effects resulting from basic motor skills (e.g. bradykinesia) were minimized by applying standardized 1 Hz right index finger tapping (FT) as reference

task. The slow paced finger tapping could be reliably performed by mildly to moderately affected patients with PD (ON and OFF). The block-designed fMRI experiment consisted of 10 runs with four reference (FT) and three pantomime periods (each lasting 20 s). During one pantomime period two pictures of objects (e.g. a tap followed by a table tennis racket) were presented consecutively (10 s each), while the image indicating FT was visible throughout the whole FT period (Fig. 1). Within every run, six different pictures of objects were shown. Overall, 30 objects were used twice within the 10 runs, but never consecutively. Participants were not able to see their actual pantomime gestures or finger tapping. Intrascan pantomime performance was semiquantitatively rated by the experimenter according to a rating suggested by Leiguarda et al. (1997) for transitive movements: three points were given for a gesture appropriate for the actual object, two points for a gesture that resembled the correct one but included temporal or spatial errors, one point for a movement with a weak resemblance to the appropriate gesture. No points were noted when the gesture was too wrong or too incomplete to be recognizable. The number of finger taps per reference block was recorded as well, with feedback given right after each run in case of inappropriate FT frequency. Each patient was measured twice, once with individually optimized dopaminergic medication (ON) and once without dopaminergic medication (OFF). Patients in the OFF state were measured at least 12 h after their last dopaminergic medication, or in case of extended-release preparations after at least 48 h. Scans ON and OFF were conducted in a



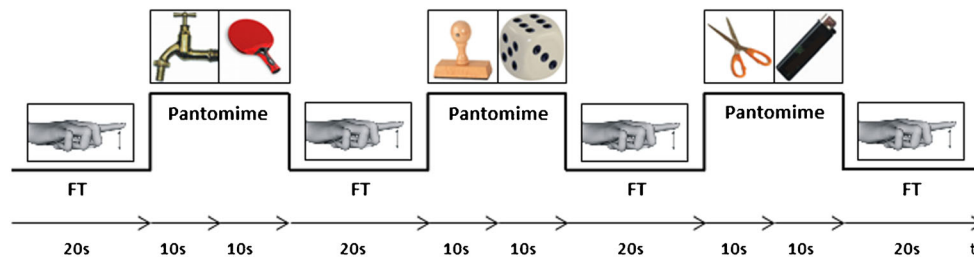

**Fig. 1** Time course of a single fMRI run with 4 reference (finger tapping, FT) and 3 pantomime periods (each lasting 20 s). During one pantomime period two pictures of objects were consecutively presented for 10 s each, while the image indicating finger tapping was visible for 20 s

randomized order (seven patients performed ON first, six OFF first) within 14 days.

### Data acquisition

Images were acquired with a 3 Tesla TIM-TRIO system (Siemens Healthcare, Erlangen, Germany) using a 32 channel Siemens head coil. 34 slices were aligned with the AC-PC plane, covering the whole brain (slice-thickness 3 mm, matrix 128\*128, FOV 230\*230 mm, voxel size 1.8\*1.8\*3.0 mm). To minimize head motion artefacts, individually constructed plaster cast helmets were used (Edward et al. 2000). A 2D single shot EPI-sequence was used with TE 35 ms, TR 2500 ms, parallel imaging with GRAPPA (IPAD=2). Each of the 10 fMRI runs consisted of 56 volumes and lasted 140 s (preceded by 10 s of dummy scans).

### MR data processing

Image preprocessing and statistical analysis at individual and group level were performed using SPM8 (Wellcome Department of Imaging Neuroscience, London, UK; <http://www.fil.ion.ucl.ac.uk/spm>). To reduce residual small-scale motion, all runs were realigned to the first scan using default settings (except for factor “Quality” set to 1). Realigned data were then normalized to MNI space and smoothed with a  $8 \times 8 \times 8$  mm full width at half maximum (FWHM) Gaussian kernel. First level statistical analysis was performed with a fixed effects analysis (SPM default settings). Blood-oxygen-level dependent (BOLD) responses were modeled by a fixed response boxcar function convolved with the canonical hemodynamic response. As four patients were not able to accomplish all 10 runs, group analysis was performed with individual SPM t-maps weighted according to run number. Group activations were thresholded at a familywise error rate (FWE) adjusted  $P < 0.05$  with an extend cluster size (k) of 50 voxels. Contrasts between patients ON or OFF and HC were calculated using unpaired t-tests, the comparison between ON and OFF state was done by a paired t-test. Group comparisons were thresholded at  $P < 0.001$  uncorrected with a 50-voxel extent threshold. The probabilistic Harvard-Oxford

cortical and subcortical Structural atlases (<http://www.cma.mgh.harvard.edu/>) were used to assign functional activation to anatomical structures.

### Region of interest analysis

Regions of the praxis network that showed functional aberrations in PD patients compared to HC on group level were subjected to a region of interest (ROI) analysis. As probabilistic atlases of macroscopic anatomy are more favourable for ROI analysis than deterministic atlases such as the AAL atlas or the Talairach atlas (Poldrack 2007), ROIs were generated by using the probabilistic Harvard-Oxford Cortical Structural Atlas implemented in FSL (FMRIB Software Library v5.0; <http://www.fmrib.ox.ac.uk/fsl/>) and were transferred to the individual SPM t-maps of each participant to determine the mean T-value at an uncorrected threshold of  $P < 0.001$ . The mean T-values within the ROIs were compared between groups by using appropriate t-tests (unpaired t-tests for ON vs. HC and OFF vs. HC, paired t-tests for the comparison between ON and OFF; two-tailed). To test the relation between activation within the ROIs and behavioral data, mean T-value of each ROI and clinical scores (Hoehn and Yahr scale, UPDRS-score, action tremor score, bradykinesia index, MMSE score, De Renzi Ideomotor apraxia score) entered Spearman’s rank correlation analysis (SPSS version 20). Spearman’s rank correlation was favored over Pearson’s correlation since it is more reliable in small data sets and can be applied to non-normal data (Elliott and Woodward 2007).

### Statistical analysis of behavioral data

For every measurement, pantomime performance ratings and finger tapping per period were averaged. Intrascan behavioral performance and clinical measures (Hoehn and Yahr scale, UPDRS-score, action tremor score, bradykinesia index, MMSE score, De Renzi Ideomotor apraxia score) were tested for normality with a K-S-test (SPSS version 20). For the comparison between patients ON and OFF paired t-tests (two-tailed, alpha level set at  $P < 0.05$ ) were applied for all behavioral and clinical scores. Differences between patients ON vs. HC and patients OFF vs. HC in these scores were

tested by using unpaired t-tests (two-tailed, alpha level set at  $P < 0.05$ ). The De Renzi Ideomotor apraxia scores entered Mann–Whitney-U-tests for the comparison between HC and patients as these data were not normally distributed.

## Results

### Clinical evaluation and behavioral performance

Subject characteristics and data of the clinical assessments and the behavioral performance are summarized in Table 1. PD patients and HC did not significantly differ according to their age ( $P = 0.765$ ). Patients OFF exhibited significantly worse motor signs (UPDRS III-score:  $P = .022$ ) including bradykinesia (sum of scores for items 23–25 of motor UPDRS,  $P = 0.016$ ) than patients ON. Hoehn and Yahr stage increased 0.5 points in four patients in the OFF state, while for the other nine patients Hoehn and Yahr stages remained stable across ON and OFF states. All participants achieved the maximum point score (20) in the De Renzi Demonstration-of-Use Test. In the De Renzi Ideomotor apraxia test 7 of the HC (median = 72), 5 of the patients ON (median = 71.5), but only 1 of the patients OFF (median = 70.5) reached the maximal score of 72. All controls scored  $\geq 70$  (range 70–72) while 2 of the patients ON (range 68–72) and 4 of the patients OFF (range 67–72) scored below 70. None of the patients showed apraxic symptoms according to the De Renzi Ideomotor apraxia score (cutoff value: 62) and there was no significant difference between ON and OFF state in this score ( $P = 0.162$ ). However, patients OFF ( $P = 0.008$ ) but not patients ON ( $P = 0.205$ ) had significantly lower De Renzi Ideomotor apraxia scores than controls. In addition, patients OFF exhibited a decreased intrascan pantomime performance compared to HC (patients ON vs. HC:  $P = 0.132$ ; patients OFF vs. HC:  $P = 0.043$ ; patients ON vs. OFF:  $P = 0.254$ ). Mean FT frequency was similar across all groups (patients ON vs. HC:  $P = 0.565$ ; patients OFF vs. HC:  $P = 0.219$ ; patients ON vs. OFF:  $P = 0.256$ ).

### Functional imaging

#### Group activation for HC, patients ON and OFF

In HC fMRI revealed significant pantomime related signal modulations in the bilateral superior parietal lobe, left supramarginal gyrus, left postcentral gyrus and bilateral motor cortex encompassing the supplementary motor area, cingulate gyrus, and superior frontal areas, as well as smaller clusters in left prefrontal regions ( $P < 0.05$ , FWE corrected,  $k = 50$ ; Fig. 2, upper row). Patients in the ON and OFF state exhibited clearly stronger and more widespread pantomime related functional activation in regions also observed in HC, in particular in bilateral parietal regions and left frontal areas (Fig. 2,

middle and lower row). Parietal activation in patients included bilateral activation of the supramarginal gyrus and superior parietal lobe as well as left lateralized activation in the angular gyrus and in the precuneus. As HC, patients displayed activation in left prefrontal areas (frontal pole, frontal orbital cortex, frontal operculum cortex), in bilateral superior frontal and cingulate gyri as well as in bilateral motor regions (precentral gyrus, supplementary motor area). However, activation in inferior and middle frontal gyri was found in patients only. Additionally, patients showed significant activation in the insular cortex, in the thalamus and in bilateral occipital areas that was absent in HC. Activation in the basal ganglia (bilateral putamen and pallidum, right caudate) was exclusively observed in patients ON. Peak activation with highest T-values, cluster size, and MNI coordinates are listed in Table 2.

#### Whole brain group comparisons

The results of the statistical contrasts of task-related activation for patients ON vs. HC and patients OFF vs. HC are depicted in Fig. 3 and Table 3 ( $P < 0.001$ , uncorrected,  $k = 50$ ). Generally, a hyperactivation of the praxis network was found in patients. Compared to HC, patients in both states showed significantly higher activation in left frontal areas (middle and superior frontal gyri, frontal pole). Further, patients ON displayed hyperactivation in left frontal orbital cortex and left precentral gyrus, whereas patients OFF exhibited hyperactivation in the left inferior frontal gyrus. In patients ON left parietal hyperactivation encompassed the supramarginal gyrus, the superior parietal lobe, and the precuneus while in patients OFF the parietal hyperactivation was limited to the left inferior parietal lobe (including angular gyrus). Both patients ON and OFF displayed a bilateral hyperactivation in occipital regions reaching from primary visual areas (intracalcarine cortex, occipital pole) to superior parts of the lateral occipital cortex. Additional local maxima were also found in the left striatum (caudate nucleus and putamen) and in the left thalamus in patients ON. At the given threshold ( $P < 0.001$ , uncorrected,  $k = 50$ ) no region was found with significantly lower praxis related activation in patients (both OFF and ON) compared to HC. A direct contrast between patients ON and OFF did not reveal any significant activation differences at this threshold too.

#### Region of interest analysis

The functional group analyses demonstrated hyperactivation in core areas of the described praxis network in PD patients. Patients displayed hyperactivation of left parietal areas (more pronounced in the ON state) and in left inferior and middle frontal regions. Therefore, we generated a left parietal ROI including inferior and superior parietal areas and left frontal ROI encompassing inferior and middle frontal gyri and



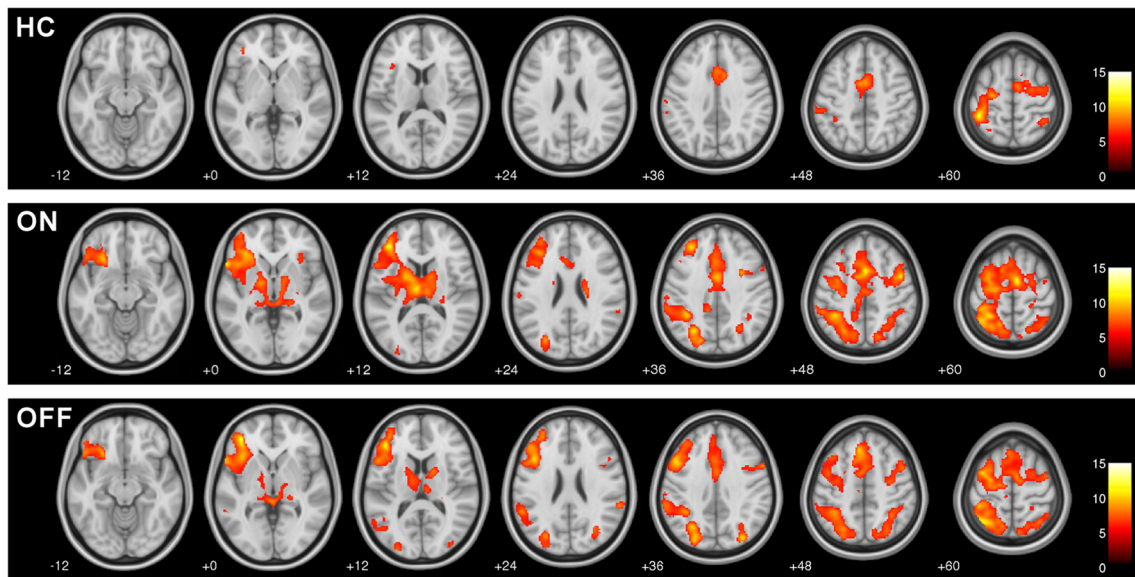

**Fig. 2** Group activation for praxis related fMRI signals for healthy controls (*HC*), patients ON and OFF dopaminergic medication (Pantomime vs. finger tapping; FWE corrected,  $P < 0.05$ ,  $k = 50$ ). All experimental groups showed bilateral, but predominantly left-

hemispheric praxis related activation in fronto-parietal areas. Patients in both states exhibited stronger and more widespread activation, in particular in bilateral parietal regions and left frontal areas

analyzed individual pantomime related activation within these two ROIs. Mean T-values within the parietal and frontal ROI were higher in patients, however, a significant difference was found in the frontal ROI only (Table 4) indicating that frontal hyperactivation was disproportionately high compared to parietal areas. When correlating brain activation with praxis test scores, the mean T-values of the frontal ROI showed a trend towards a negative correlation with the De Renzi Ideomotor apraxia scores ( $R = -.297$ ,  $P = .074$ ). In contrast, there was a slight non-significant positive relation between the mean T-values of the parietal ROI and this score ( $R = .111$ ,  $P = .514$ ). To further test this apparent inverse relationship between frontal and parietal activation regarding the correlation with the De Renzi Ideomotor apraxia score we generated a left fronto-parietal index (FPI) for every participant by using this formula: (mean T-value of the left frontal ROI - mean T-value of the left parietal ROI) divided by (mean T-value of the left frontal ROI + mean T-value of the left parietal ROI). Hence, a positive FPI value indicates frontal activation dominance while a negative value points to parietal dominance. Statistical comparisons between groups revealed significantly higher FPI values for patients ON and OFF compared to HC (Table 4). There were no significant differences between patients ON and OFF regarding mean T-Value within the frontal ( $P = .979$ ) or parietal ROI ( $P = .265$ ) nor regarding the FPI ( $P = .390$ ). A Spearman's rank correlation analysis between FPI values and De Renzi Ideomotor apraxia scores of all measurements (patients ON and OFF, HC) revealed a negative correlation ( $R = -.399$ ,  $P = .014$ ) meaning that a frontal activation dominance was related to lower praxis scores. No other clinical score, behavioral or demographic measure was

significantly correlated with the FPI. To adjust for possible confounding effects of parkinsonian symptoms, an additional Spearman's rank partial correlation analysis between FPI values and De Renzi Ideomotor apraxia scores with the UPDRS-score as control variables was performed. As HCs were not subjected to the UPDRS, this analysis was restricted to patient data (ON and OFF). Again, a negative correlation between the FPI and the De Renzi score was found ( $R = -.342$ ,  $P = .102$ ), that - probably due to the smaller sample size - did not reach statistical significance.

To test whether the FPI can be used for distinguishing PD patients as a risk group for apraxia and HC the sensitivity and specificity for this index was calculated. The sensitivity was defined as the probability of a positive test result ( $FPI \geq 0$ ) given the disease is present (patients with  $FPI \geq 0$  / all patients) and was 62 % (16 out of 26 patient measurements displayed an index value  $\geq 0$ ). The specificity was defined as the probability of a true negative result (HC with  $FPI < 0$  / all HC) and was 93 % as 13 of 14 controls showed a negative index value. Parietal dominance ( $FPI < 0$ ) was present in 5 patients in both states, but 16 of 17 cases with  $FPI \geq 0$  indicating frontal activation dominance were patients (8 patients ON and 8 patients OFF, Fig. 4).

## Discussion

### Major results and relation to previous literature

Patients with PD have an increased risk for developing apraxic symptoms in the course of the disease (Vanbellinggen et al.

**Table 2** Praxis related peak activation in HC, Patients ON and Patients OFF

Location	HC					Patients ON					Patients OFF				
	T	N	MNI Coordinates			T	N	MNI Coordinates			T	N	MNI Coordinates		
			X	Y	Z			X	Y	Z			X	Y	Z
Frontal Pole L	7.97	67	-36	40	-4	11.67	27,209	-38	38	14	12.74	14,669	-38	42	0
Frontal Orbital Cortex L	5.79	93	-36	24	-2	9.91	27,209	-30	28	-4	9.78	14,669	-26	24	-12
Frontal Orbital Cortex R						9.54	94	50	22	-8					
Frontal Operculum Cortex L	7.1	93	-34	20	6	8.85	27,209	-42	16	2					
IFG L						11.06	27,209	-58	18	0	10.5	14,669	-42	28	18
IFG R											6.20	14,669	50	18	22
MFG L						10.31	27,209	-36	36	32	14.32	14,669	-46	14	32
MFG R						10.04	27,209	30	6	38	8.63	105	48	34	30
SFG L	7.48	1933	-20	-4	72	10.76	27,209	-14	-12	70	14.76	14,669	-14	-12	66
SFG R	8.66	2503	22	-8	64	8.32	27,209	12	-2	70	8.11	14,669	20	0	54
Precentral Gyrus L	9.86	1933	-16	-14	66	9.52	27,209	-22	-16	62	9.35	14,669	-26	-8	60
Precentral Gyrus R	8.44	2503	16	-12	64	10.73	27,209	44	2	48	11.04	14,669	14	-14	64
SMA L						10.65	27,209	-8	0	54	8.24	14,669	-4	-8	70
SMA R	9.97	2503	4	0	54	11.27	27,209	6	-4	60	9.09	14,669	6	4	68
Cingulate Gyrus L	9.37	2503	0	2	44	9.96	27,209	0	2	38	8.36	14,669	-2	16	40
Cingulate Gyrus R	8.63	2503	10	10	38	11.20	27,209	2	8	46					
Insular Cortex L						6.98	27,209	-36	0	12	9.81	14,669	-36	20	2
Insular Cortex R						7.35	121	34	20	4					
Angular Gyrus L						6.62	27,209	-50	-52	40	7.35	6171	-54	-60	20
Supramarginal Gyrus L	7.46	1933	-54	-36	44	10.47	27,209	-36	-46	38	9.4	6171	-38	-46	38
Supramarginal Gyrus R						6.99	64	66	-34	28	8.43	106	62	-38	26
SPL L	6.79	1933	-28	-58	64	11.69	27,209	-38	-50	54	10.73	6171	-38	-56	58
SPL R	7.4	200	38	-46	58	8.28	1697	34	-52	54	8.05	2258	34	-52	50
Precuneus L						7.39	27,209	-8	-48	52	8.75	6171	-4	-58	72
Postcentral Gyrus L	12.09	1933	-42	-40	62	9.61	27,209	-38	-38	60					
Postcentral Gyrus R						7.5	82	26	-34	56	6.1	74	30	-38	56
Occipital Pole L						6.72	27,209	-28	-94	12	7.57	6171	-28	-94	12
LOC L						11.28	27,209	-28	-64	38	11.61	6171	-26	-76	30
LOC R						8.33	1697	16	-74	50	10.49	2258	32	-78	34
Putamen L						8.70	27,209	-26	18	2					
Putamen R						6.66	27,209	28	-16	4					
Pallidum L						9.41	27,209	-14	-6	2					
Pallidum R						7.90	27,209	14	-6	-2					
Caudate R						8.16	27,209	12	2	12					
Thalamus L						10.65	27,209	-6	-14	12	7.82	1637	-20	-30	-4
Thalamus R						8.81	27,209	8	-16	12	7.32	1637	8	-20	12

Local maxima of task specific activations (pantomime vs. finger tapping) for all groups with T-values, cluster size, and MNI coordinates ( $P < 0.05$ , FWE corrected,  $T > 5.73$ ,  $k = 50$ ). For location assignment the Harvard-Oxford cortical and subcortical structural atlases were used

IFG inferior frontal gyrus, MFG middle frontal gyrus, SFG superior frontal gyrus, SMA Supplementary motor area, SPL superior parietal lobe, LOC lateral occipital cortex, L left, R right

2012). As in other movement disorders, praxis deficits may be superimposed on elementary motor impairments contributing to defective manual skill and hamper activities of daily living (Zadikoff and Lang 2005). However, up to now functional

imaging studies in PD have only addressed basal motor abilities (Catalan et al. 1999; Sabatini et al. 2000; Haslinger et al. 2001; Buhmann et al. 2003; Wu and Hallett 2005; Ukmar et al. 2006; Yu et al. 2007; Schwingenschuh et al. 2013;





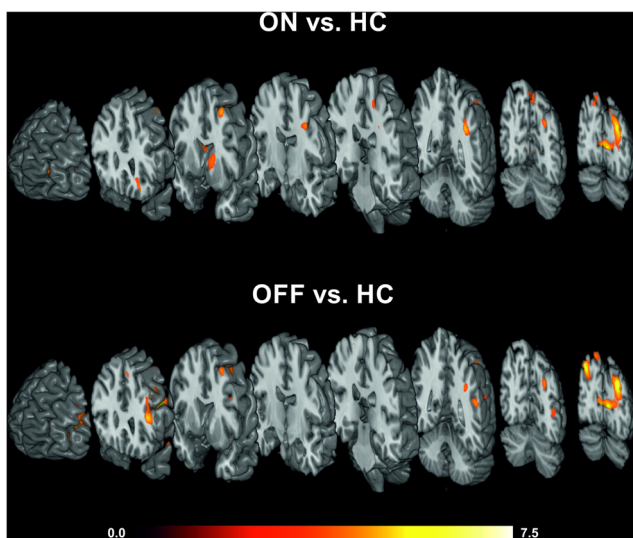

**Fig. 3** Significantly increased praxis related activation in patients ON and OFF compared to healthy controls (HC;  $P < 0.001$ , uncorrected,  $k = 50$ ). Patients ON and OFF showed hyperactivation in left fronto-parietal and bilateral occipital areas. Differential hyperactivation between the ON and OFF state were found in the frontal orbital cortex, the inferior frontal gyrus, basal ganglia, precentral gyrus, angular gyrus, and superior parietal lobe (compare contrasts ON vs. HC and OFF vs. HC)

Martinu et al. 2014; Foki et al. 2015; Wu et al. 2015; see Tessitore et al. 2014 for review). This exploratory fMRI study of praxis functions in a clinical population provides first data about an early compensatory behavior of the praxis network and a possible individual imaging marker for incipient apraxia.

#### *Hyperactivation in the praxis network in PD patients*

According to previous lesion studies (Buxbaum et al. 2003, 2007, 2014; Goldenberg et al. 2007; Goldenberg and Spatt 2009; Randerath et al. 2010; Hermsdörfer et al. 2013; Manuel et al. 2013) and functional imaging literature (Choi et al. 2001; Ohgami et al. 2004; Fridman et al. 2006; Imazu et al. 2007; Vingerhoets et al. 2011; Brandi et al. 2014; Mäki-Marttunen et al. 2014; Niessen et al. 2014; Vry et al. 2015) praxis functions are organized in a widespread left-hemispheric network with parietal and frontal core areas. Corresponding to the majority of the functional imaging studies in healthy subjects we found bilateral, but predominantly left-hemispheric pantomime related activation in fronto-parietal areas in all experimental groups (HC, patients ON and OFF dopaminergic medication). Compared to HC, patients in both states exhibited hyperactivation in key areas of the praxis network, namely the left inferior parietal and left middle frontal areas. The inferior parietal lobe is most consistently found to be associated with praxis (dys)functions and is thought to contain long-term representations of skilled object-related actions (Heilman et al. 1982; Binkofski and Buxbaum

2013). The middle frontal gyrus is commonly reported to be co-activated with parietal areas in functional imaging studies in normal subjects and lesions in this area or the underlying white matter were found to produce apraxia (Manuel et al. 2013; Buxbaum et al. 2014). The middle frontal gyrus - in particular its dorsolateral prefrontal part - is related to executive functions (Goldenberg and Spatt 2009) like selecting among competing responses (Ridderinkhof et al. 2004). Hyperactivation in fronto-parietal areas were clearly lateralized to the left hemisphere in group contrast (ON vs. HC and OFF vs. HC) supporting the relevance of the left hemisphere for praxis functions.

Hyperactivation in patients was also found in bilateral occipital areas involving primary visual cortex and superior parts of the lateral occipital cortex. The lateral occipital cortex plays an important role in object recognition (Grill-Spector et al. 2001) and its superior parts form the starting point of the dorso-dorsal pathway that is relevant for monitoring the online control of objects (Binkofski and Buxbaum 2013; Brandi et al. 2014). Thus, hyperactivation of visual areas might be a hint for a stronger dependence on the visually presented cue to perform the pantomime task in PD patients.

The capability of parkinsonian brains to counteract behavioral motor deficits via local neuronal hyperactivation has already been demonstrated in fMRI studies addressing basal motor abilities (Sabatini et al. 2000; Haslinger et al. 2001; Wu and Hallett 2005; Ukmar et al. 2006; Yu et al. 2007; Foki et al. 2015). Functional hyperactivation can be observed in various neurological diseases including stroke, epilepsy, tumor, and multiple sclerosis (Beisteiner and Matt 2015) as well as in prodromal phases of Alzheimer's disease (Dickerson and Sperling 2008; Sugarman et al. 2012). Such hyperactivation is commonly interpreted as a compensatory mechanism that allows a relatively normal behavioral performance (Dickerson and Sperling 2008; Sugarman et al. 2012). As none of the patients was classified as apraxic according to the De Renzi Ideomotor apraxia score, our findings most likely represent successful compensatory hyperactivation in regions typically related to praxis functions.

#### *Frontal compensation of parietal dysfunctions*

As evident from prevalence figures of apraxia in PD (40 % in Hoehn and Yahr stage 4, Vanbellinghen et al. 2012) probably not all of the patients investigated will develop apraxia. This might be due to the fact that a part of the patients are not prone to apraxia at all but there also might be compensatory mechanisms like hyperactivation that can be sustained throughout the course of the disease in some patients. The current finding of hyperactivations in praxis networks demonstrates that brain activation in this sample deviates from normal functioning and indicates that patients need more effort and/or more resources to accomplish a praxis task.

**Table 3** Location of local maxima for the contrasts between patients and HC

Location	ON vs. HC			OFF vs. HC						
	T-value	Cluster size	MNI-Coordinates			T-value	Cluster size	MNI-Coordinates		
			X	Y	Z			X	Y	Z
Frontal Pole L	4.99	278	-40	38	14	4.54	1412	-40	42	2
	4.76	50	-28	56	8					
Frontal Orbital Cortex L	4.67	818	-26	24	-10					
IFG L						5.47	1412	-44	34	12
MFG L	5.00	710	-32	10	58	7.22	1412	-48	16	32
	4.13	278	-30	34	40	4.71	254	-36	2	58
SFG L	3.72	278	-26	32	52	4.13	51	-6	26	52
Precentral Gyrus L	4.86	710	-36	-8	42					
Angular Gyrus L						3.86	195	-58	-54	30
Supramarginal Gyrus L	5.14	2723	-36	-46	36	4.60	195	-54	-48	26
						4.27	65	-36	-48	36
SPL L	3.92	2723	-16	-58	56					
Precuneus L	4.35	2723	-2	-72	54					
Intracalcerine Cortex L	5.79	2723	-8	-82	6	5.84	2323	-10	-80	6
Intracalcerine Cortex R	4.84	2723	6	-76	4	5.00	2323	4	-78	6
Occipital Pole L	6.82	2723	-22	-96	18	6.47	2323	-26	-94	16
LOC superior division L	6.38	2723	-28	-76	26	7.50	2323	-26	-76	30
LOC inferior division L						4.01	81	-44	-70	12
LOC superior division R	4.45	104	12	-82	48	6.14	650	32	-78	36
	3.91	77	24	-62	50	4.36	152	14	-80	50
						4.16	52	34	-66	58
Caudate Nucleus L	5.15	818	-16	22	-6					
Pallidum L	3.61	818	-14	-6	2					
Thalamus L	3.69	818	-4	-14	12					

Local peak activation with T-value, cluster size, and MNI coordinates for the contrast patients ON vs. HC and patients OFF vs. HC ( $P < 0.001$ , uncorrected,  $T > 3.45$ ). For location assignment the Harvard-Oxford Structural Atlas was used

IFG inferior frontal gyrus, MFG middle frontal gyrus, SFG superior frontal gyrus, SPL superior parietal lobe, LOC lateral occipital cortex, L left, R right

The FPI indicating the individual relation between frontal and parietal activation was significantly higher in patients in both states compared to HC and confirmed frontal activation dominance in 62 % of the patients and parietal dominance in 93 % of the controls. Frontal activation dominance was only found in one control subject resulting in the high specificity

(93 %) of the FPI. However, the rather low sensitivity (62 %) of the FPI to distinguish between PD patients as a risk group and HC mirrors the fact that probably only a part of the patients investigated will develop apraxia. Future studies that test the sensitivity and specificity of the FPI for clinically apparent apraxia will possibly result in higher values for sensitivity.

**Table 4** Mean T-Values within ROIs and fronto-parietal index for all groups

	HC (N=14)	ON (N=13)		OFF (N=13)	
	Mean (SD)	Mean (SD)	P value	Mean (SD)	P value
Frontal ROI	5.28(1.51)	8.14(2.14)	.000	8.11(3.06)	.008
Parietal ROI	7.09(2.06)	8.17(1.45)	.128	7.45(2.18)	.661
Fronto-parietal Index	-0.14(0.15)	-0.01(0.15)	.027	0.03(0.09)	.001

Mean and standard deviation (SD) of mean T-Values within the left-hemispheric regions of interest (ROI) and corresponding fronto-parietal Index for all groups with P-values derived from unpaired t-tests between patients and HC



typical parkinsonian motor signs including bradykinesia but might also facilitate the performance of complex motor task such as pantomime. The parietal hyperactivation in patients OFF was restricted to inferior parietal areas, but here included not only the supramarginal gyrus (that was also overactivated in the ON state) but the angular gyrus as well. This extended inferior parietal hyperactivation might be associated with the hyperactivation found in the inferior frontal gyrus via the arcuate fascicle (Vry et al. 2015) subserving praxis functions related to the ventro-dorsal stream (Binkofski and Buxbaum 2013; Brandi et al. 2014). As patients OFF displayed significantly lower apraxia and pantomime performance scores than HC, this might indicate that hyperactivation of the ventro-dorsal stream found in patients OFF is not as successful as striato-fronto-parietal hyperactivation possibly induced by dopaminergic therapy. However, these hints for a dopaminergic effect on praxis functions require further investigation with a larger sample of patients with and without medication and with a broader spectrum of praxis abilities.

### Limitations and outlook

With pantomime of object use a paradigm was applied that has been shown to be sensitive for praxis functions (Heilman and Rothi 1993; Goldenberg and Spatt 2009). However, other tasks such as the actual use of objects or imitation of gestures might elicit other activation patterns and functional aberrations in PD patients than found in this study. Although we only included patients without cognitive impairment as measured by the MMSE with a quite stringent cut-off value we cannot rule out that lower praxis scores in patients may be caused by specific cognitive deficits not addressed by the MMSE. A more detailed neuropsychological testing of the patients would be required to test a possible relationship of praxis deficits with specific cognitive abilities (e.g. executive functions).

Certainly, the current findings are restricted to the patient population investigated in this study – patients in early stages of PD without clinically evident apraxia – and the validation of the functional imaging characteristics in particular the FPI as a potential marker for apraxia has yet to be done. Besides of the comparison of patients with and without clinically apparent apraxia, future studies should monitor patients longitudinally to identify which activation patterns are characteristic for patients that actually develop apraxia and whether the FPI can really detect them. Methods that probe functional (functional connectivity, dynamic causal modelling) and structural (diffusion tensor imaging) networks could thereby complement task-based brain activation data. A reliable identification of subjects at risk for apraxia – potentially by using the FPI as an early and objective marker – would allow early therapeutic intervention to delay negative effects of apraxia on activities of daily life.

In conclusion, our findings show that early PD patients already show characteristic signs of praxis network dysfunctions and rely on specific hyperactivation to avoid clinically evident apraxic symptoms. However, subclinical deficits correlated with an activation shift from left parietal to left frontal areas implying a potential use of the FPI as an individual imaging marker for incipient apraxia.

**Acknowledgments** Open access funding provided by Medical University of Vienna. This study was supported by a research cluster grant of the Medical University of Vienna and the University of Vienna (FA103FC003, FG761002) and by the Department of Neurology, Medical University of Vienna. We thank Alexander Geißler and Ilse Höllinger for assistance in data acquisition. We would like to put special emphasis on the contribution of Katharina Merksa (†) with regard to data acquisition.

### Compliance with ethical standards

**Conflict of interest** E. Matt, T. Foki, F. Fischmeister, W. Pirker, D. Haubenberger, J. Rath, J. Lehmer, E. Auff, and R. Beisteiner declare that they have no conflict of interest.

**Informed consent** All procedures followed were in accordance with the ethical standards of the responsible committee on human experimentation (institutional and national) and with the Helsinki Declaration of 1975, and the applicable revisions at the time of the investigation. Informed consent was obtained from all patients for being included in the study.

**Open Access** This article is distributed under the terms of the Creative Commons Attribution 4.0 International License (<http://creativecommons.org/licenses/by/4.0/>), which permits unrestricted use, distribution, and reproduction in any medium, provided you give appropriate credit to the original author(s) and the source, provide a link to the Creative Commons license, and indicate if changes were made.

### References

- Beisteiner, R., & Matt, E. (2015). Brain plasticity in fMRI and DTI. In C. Stippich (Ed.), *Clinical functional MRI. Presurgical functional neuroimaging* (pp. 289–311). Berlin: Springer.
- Bieńkiewicz, M. M., Brandi, M. L., Goldenberg, G., Hughes, C. M., & Hermsdörfer, J. (2014). The tool in the brain: apraxia in ADL. Behavioral and neurological correlates of apraxia in daily living. *Frontiers in Psychology*, 5, 353.
- Binkofski, F., & Buxbaum, L. J. (2013). Two action systems in the human brain. *Brain and Language*, 127(2), 222–229.
- Borroni, B., Garibotto, V., Agosti, C., Brambati, S. M., Bellelli, G., Gasparotti, R., et al. (2008). White matter changes in corticobasal degeneration syndrome and correlation with limb apraxia. *Archives of Neurology*, 65(6), 796–801.
- Brandi, M. L., Wohlschläger, A., Sorg, C., & Hermsdörfer, J. (2014). The neural correlates of planning and executing actual tool use. *The Journal of Neuroscience*, 34(39), 13183–13194.
- Bryden, D. W., & Roesch, M. R. (2015). Executive control signals in orbitofrontal cortex during response inhibition. *Journal of Neuroscience*, 35(9), 3903–3914.

- Buhmann, C., Glauche, V., Stürenburg, H. J., Oechsner, M., Weiller, C., & Büchel, C. (2003). Pharmacologically modulated fMRI–cortical responsiveness to levodopa in drug-naive hemiparkinsonian patients. *Brain*, *126*(2), 451–461.
- Buxbaum, L. J., & Kalénine, S. (2010). Action knowledge, visuomotor activation, and embodiment in the two action systems. *Annals of the New York Academy of Sciences*, *1191*, 201–218.
- Buxbaum, L. J., Sirigu, A., Schwartz, M. F., & Klatzky, R. (2003). Cognitive representations of hand posture in ideomotor apraxia. *Neuropsychologia*, *41*(8), 1091–1113.
- Buxbaum, L. J., Kyle, K., Grossman, M., & Coslett, H. B. (2007). Left inferior parietal representations for skilled hand-object interactions: evidence from stroke and corticobasal degeneration. *Cortex*, *43*(3), 411–423.
- Buxbaum, L. J., Shapiro, A. D., & Coslett, H. B. (2014). Critical brain regions for tool-related and imitative actions: a componential analysis. *Brain*, *137*(7), 1971–1985.
- Catalan, M. J., Ishii, K., Honda, M., Samii, A., & Hallett, M. (1999). A PET study of sequential finger movements of varying length in patients with Parkinson's disease. *Brain*, *122*(3), 483–495.
- Choi, S. H., Na, D. L., Kang, E., Lee, K. M., Lee, S. W., & Na, D. G. (2001). Functional magnetic resonance imaging during pantomiming tool-use gestures. *Experimental Brain Research*, *139*(3), 311–317.
- De Renzi, E., & Lucchelli, F. (1988). Ideational apraxia. *Brain*, *111*(5), 1173–1185.
- De Renzi, E., Motti, F., & Nichelli, P. (1980). Imitating gestures. A quantitative approach to ideomotor apraxia. *Archives of Neurology*, *37*(1), 6–10.
- Dickerson, B. C., & Sperling, R. A. (2008). Functional abnormalities of the medial temporal lobe memory system in mild cognitive impairment and Alzheimer's disease: insights from functional MRI studies. *Neuropsychologia*, *46*(6), 1624–1635.
- Dovern, A., Fink, G. R., & Weiss, P. H. (2012). Diagnosis and treatment of upper limb apraxia. *Journal of Neurology*, *259*(7), 1269–1283.
- Edward, V., Windischberger, C., Cunningham, R., Erdler, M., Lanzenberger, R., Mayer, D., et al. (2000). Quantification of fMRI artifact reduction by a novel plaster cast head holder. *Human Brain Mapping*, *11*(3), 207–213.
- Elliott, A. C., & Woodward, W. A. (2007). *Statistical analysis quick reference guidebook: with SPSS examples*. Thousand Oaks: Sage Publications.
- Foki, T., Pirker, W., Geißler, A., Haubenberger, D., Hilbert, M., Hoellinger, I., et al. (2015). Finger dexterity deficits in Parkinson's disease and somatosensory cortical dysfunction. *Parkinsonism & Related Disorders*, *21*(3), 259–265.
- Folstein, M. F., Folstein, S. E., & McHugh, P. R. (1975). "Mini-mental state". A practical method for grading the cognitive state of patients for the clinician. *Journal of Psychiatric Research*, *12*(3), 189–198.
- Foundas, A. L., Macauley, B. L., Raymer, A. M., Maher, L. M., Heilman, K. M., & Gonzalez Rothi, L. J. (1995). Ecological implications of limb apraxia: evidence from mealtime behavior. *Journal of the International Neuropsychological Society*, *1*(1), 62–66.
- Frasson, E., Moretto, G., Beltramello, A., Smania, N., Pampanin, M., Stegagno, C., et al. (1998). Neuropsychological and neuroimaging correlates in corticobasal degeneration. *The Italian Journal of Neurological Sciences*, *19*(5), 321–328.
- Fridman, E. A., Immisch, I., Hanakawa, T., Bohlhalter, S., Waldvogel, D., Kansaku, K., et al. (2006). The role of the dorsal stream for gesture production. *NeuroImage*, *29*(2), 417–428.
- Geschwind, N., & Damasio, A. R. (1985). Apraxia. In P. J. Vinken, G. W. Bruyn, & H. L. Klawans (Eds.), *Handbook of clinical neurology* (pp. 423–432). Amsterdam: Elsevier.
- Goldenberg, G., & Spatt, J. (2009). The neural basis of tool use. *Brain*, *132*(6), 1645–1655.
- Goldenberg, G., Wimmer, A., Auff, E., & Schnaberth, G. (1986). Impairment of motor planning in patients with Parkinson's disease: evidence from ideomotor apraxia testing. *Journal of Neurology, Neurosurgery & Psychiatry*, *49*(11), 1266–1272.
- Goldenberg, G., Hermsdörfer, J., Glindemann, R., Rorden, C., & Karnath, H. O. (2007). Pantomime of tool use depends on integrity of left inferior frontal cortex. *Cerebral Cortex*, *17*(12), 2769–2776.
- Grill-Spector, K., Kourtzi, Z., & Kanwisher, N. (2001). The lateral occipital complex and its role in object recognition. *Vision Research*, *41*(10–11), 1409–1422.
- Grossman, M., Carvell, S., Gollomp, S., Stern, M. B., Vernon, G., & Hurtig, H. I. (1991). Sentence comprehension and praxis deficits in Parkinson's disease. *Neurology*, *41*(10), 1620–1626.
- Hanna-Pladdy, B., Heilman, K. M., & Foundas, A. L. (2001). Cortical and subcortical contributions to ideomotor apraxia: analysis of task demands and error types. *Brain*, *124*(12), 2513–2527.
- Hanna-Pladdy, B., Heilman, K. M., & Foundas, A. L. (2003). Ecological implications of ideomotor apraxia: evidence from physical activities of daily living. *Neurology*, *60*(3), 487–490.
- Haslinger, B., Erhard, P., Kämpfe, N., Boecker, H., Rummeny, E., Schwaiger, M., et al. (2001). Event-related functional magnetic resonance imaging in Parkinson's disease before and after levodopa. *Brain*, *124*(3), 558–570.
- Heilman, K. M., & Rothi, L. J. G. (1993). Apraxia. In K. M. Heilman & E. Valenstein (Eds.), *Clinical neuropsychology* (pp. 141–163). New York: Oxford University Press.
- Heilman, K. M., Rothi, L. J., & Valenstein, E. (1982). Two forms of ideomotor apraxia. *Neurology*, *32*(4), 342–346.
- Hermsdörfer, J., Li, Y., Randerath, J., Roby-Brami, A., & Goldenberg, G. (2013). Tool use kinematics across different modes of execution. Implications for action representation and apraxia. *Cortex*, *49*(1), 184–199.
- Hödl, A. K., Hödl, E., Otti, D. V., Herranhof, B., Ille, R., & Bonelli, R. M. (2008). Ideomotor limb apraxia in Huntington's disease: a case-control study. *Journal of Neurology*, *255*(3), 331–339.
- Hoeren, M., Kümmerer, D., Bormann, T., Beume, L., Ludwig, V. M., Vry, M. S., et al. (2014). Neural bases of imitation and pantomime in acute stroke patients: distinct streams for praxis. *Brain*, *137*(10), 2796–2810.
- Hoffland, B. S., Snik, D., Bhatia, K. P., Baratelli, E., Katschnig, P., Schwingenschuh, P., et al. (2011). Patients with primary cervical dystonia have evidence of discrete deficits in praxis. *Journal of Neurology, Neurosurgery & Psychiatry*, *82*(6), 615–619.
- Huey, E. D., Pardini, M., Cavanagh, A., Wassermann, E. M., Kapogiannis, D., Spina, S., et al. (2009). Association of ideomotor apraxia with frontal gray matter volume loss in corticobasal syndrome. *Archives of Neurology*, *66*(10), 1274–1280.
- Imazu, S., Sugio, T., Tanaka, S., & Inui, T. (2007). Differences between actual and imagined usage of chopsticks: an fMRI study. *Cortex*, *43*(3), 301–307.
- Jarbo, K., & Verstynen, T. D. (2015). Converging structural and functional connectivity of orbitofrontal, dorsolateral prefrontal, and posterior parietal cortex in the human striatum. *Journal of Neuroscience*, *35*(9), 3865–3878.
- Johnson-Frey, S. H., Newman-Norlund, R., & Grafton, S. T. (2005). A distributed left hemisphere network active during planning of everyday tool use skills. *Cerebral Cortex*, *15*(6), 681–695.
- Karnath, H. O., & Perenin, M. T. (2005). Cortical control of visually guided reaching: evidence from patients with optic ataxia. *Cerebral Cortex*, *15*(10), 1561–1569.
- Kertesz, A., & Ferro, J. M. (1984). Lesion size and location in ideomotor apraxia. *Brain*, *107*(3), 921–933.
- Króliczak, G., & Frey, S. H. (2009). A common network in the left cerebral hemisphere represents planning of tool use pantomimes and familiar intransitive gestures at the hand-independent level. *Cerebral Cortex*, *19*(10), 2396–2410.

- Kukull, W. A., Larson, E. B., Teri, L., Bowen, J., McCormick, W., & Pfanschmidt, M. L. (1994). The mini-mental state examination score and the clinical diagnosis of dementia. *Journal of Clinical Epidemiology*, *47*(9), 1061–1067.
- Lausberg, H., Kazzler, P., Heekeren, H. R., & Wartenburger, I. (2015). Pantomiming tool use with an imaginary tool in hand as compared to demonstration with tool in hand specifically modulates the left middle and superior temporal gyri. *Cortex*, *71*, 1–14.
- Leiguarda, R. C., & Marsden, C. D. (2000). Limb apraxias: higher-order disorders of sensorimotor integration. *Brain*, *123*(5), 860–879.
- Leiguarda, R. C., Pramstaller, P. P., Merello, M., Starkstein, S., Lees, A. J., & Marsden, C. D. (1997). Apraxia in Parkinson's disease, progressive supranuclear palsy, multiple system atrophy and neuroleptic-induced parkinsonism. *Brain*, *120*(1), 75–90.
- Mäki-Marttunen, V., Villarreal, M., & Leiguarda, R. C. (2014). Lateralization of brain activity during motor planning of proximal and distal gestures. *Behavioural Brain Research*, *272*, 226–237.
- Manuel, A. L., Radman, N., Mesot, D., Chouiter, L., Clarke, S., Annoni, J. M., et al. (2013). Inter- and intrahemispheric dissociations in ideomotor apraxia: a large-scale lesion-symptom mapping study in subacute brain-damaged patients. *Cerebral Cortex*, *23*(12), 2781–2789.
- Martini, K., Nagano-Saito, A., Fogel, S., & Monchi, O. (2014). Asymmetrical effect of levodopa on the neural activity of motor regions in PD. *PLoS One*, *9*(11), e111600.
- Milner, A. D., & Goodale, M. A. (1995). *The visual brain in action*. Oxford: Oxford University Press.
- Niessen, E., Fink, G. R., & Weiss, P. H. (2014). Apraxia, pantomime and the parietal cortex. *NeuroImage: Clinical*, *5*, 42–52.
- O'Brien, J. L., O'Keefe, K. M., LaViolette, P. S., DeLuca, A. N., Blacker, D., Dickerson, B. C., et al. (2010). Longitudinal fMRI in elderly reveals loss of hippocampal activation with clinical decline. *Neurology*, *74*(24), 1969–1975.
- Ohgami, Y., Matsuo, K., Uchida, N., & Nakai, T. (2004). An fMRI study of tool-use gestures: body part as object and pantomime. *NeuroReport*, *15*(12), 1903–1906.
- Peigneux, P., Salmon, E., Garraux, G., Laureys, S., Willems, S., Dujardin, K., et al. (2001). Neural and cognitive bases of upper limb apraxia in corticobasal degeneration. *Neurology*, *57*(7), 1259–1268.
- Perenin, M. T., & Vighetto, A. (1988). Optic ataxia: A specific disruption in visuomotor mechanisms – Different aspects of the deficit in reaching for objects. *Brain*, *111*(3), 643–674.
- Pezzotti, P., Scalmana, S., Mastromattei, A., Di Lallo, D., & Progetto Alzheimer Working Group. (2008). The accuracy of the MMSE in detecting cognitive impairment when administered by general practitioners: a prospective observational study. *BMC Family Practice*, *9*, 29.
- Poldrack, R. A. (2007). Region of interest analysis for fMRI. *Social Cognitive and Affective Neuroscience*, *2*(1), 67–70.
- Pramstaller, P. P., & Marsden, C. D. (1996). The basal ganglia and apraxia. *Brain*, *119*(1), 319–340.
- Randerath, J., Goldenberg, G., Spijkers, W., Li, Y., & Hermsdörfer, J. (2010). Different left brain regions are essential for grasping a tool compared with its subsequent use. *NeuroImage*, *53*(1), 171–180.
- Ridderinkhof, K. R., van den Wildenberg, W. P., Segalowitz, S. J., & Carter, C. S. (2004). Neurocognitive mechanisms of cognitive control: the role of prefrontal cortex in action selection, response inhibition, performance monitoring, and reward-based learning. *Brain and Cognition*, *56*(2), 129–140.
- Rothi, L. J., & Heilman, K. M. (1997). *Apraxia: the neuropsychology of action*. Hove: Psychology Press.
- Sabatini, U., Boulanouar, K., Fabre, N., Martin, F., Carel, C., Colonnese, C., et al. (2000). Cortical motor reorganization in akinetic patients with Parkinson's disease: a functional MRI study. *Brain*, *123*(2), 394–403.
- Salmaso, D., & Longoni, A. M. (1985). Problems in the assessment of hand preference. *Cortex*, *21*(4), 533–549.
- Schwingsenschuh, P., Katschnig, P., Jehna, M., Koegl-Wallner, M., Seiler, S., Wenzel, K., et al. (2013). Levodopa changes brain motor network function during ankle movements in Parkinson's disease. *Journal of Neural Transmission*, *120*(3), 423–433.
- Stamenova, V., Roy, E. A., Szilagyi, G., Honjo, K., Black, S. E., & Masellis, M. (2015). Progression of limb apraxia in corticobasal syndrome: neuropsychological and functional neuroimaging report of a case series. *Neurocase*, *21*(5), 642–659.
- Sugarman, M. A., Woodard, J. L., Nielson, K. A., Seidenberg, M., Smith, J. C., Durgerian, S., et al. (2012). Functional magnetic resonance imaging of semantic memory as a presymptomatic biomarker of Alzheimer's disease risk. *Biochimica et Biophysica Acta*, *1822*(3), 442–456.
- Tessitore, A., Giordano, A., De Micco, R., Russo, A., & Tedeschi, G. (2014). Sensorimotor connectivity in Parkinson's disease: the role of functional neuroimaging. *Frontiers in Neurology*, *5*, 180.
- Tunik, E., Frey, S. H., & Grafton, S. T. (2005). Virtual lesions of the anterior intraparietal area disrupt goal-dependent on-line adjustments of grasp. *Nature Neuroscience*, *8*(4), 505–511.
- Ukmar, M., Furlan, C., Moretti, R., Garbin, G., Torre, P., Longo, R., et al. (2006). Functional MRI in the assessment of cortical activation in subjects with Parkinson's disease. *La Radiologia Medica*, *111*(1), 104–115.
- Ungerleider, L. G., & Mishkin, M. (1982). Two cortical visual systems. In M. A. Goodale, D. J. Ingle, & R. J. W. Mansfield (Eds.), *Analysis of visual behaviour* (pp. 549–586). Cambridge: MIT Press.
- Vanbellingen, T., Lungu, C., Lopez, G., Baronti, F., Müri, R., Hallett, M., et al. (2012). Short and valid assessment of apraxia in Parkinson's disease. *Parkinsonism & Related Disorders*, *18*(4), 348–350.
- Vingerhoets, G., Vandekerckhove, E., Honoré, P., Vandemaële, P., & Achten, E. (2011). Neural correlates of pantomiming familiar and unfamiliar tools: action semantics versus mechanical problem solving? *Human Brain Mapping*, *32*(6), 905–918.
- Vry, M. S., Tritschler, L. C., Hamzei, F., Rijntjes, M., Kaller, C. P., Hoeren, M., et al. (2015). The ventral fiber pathway for pantomime of object use. *NeuroImage*, *106*, 252–263.
- Watson, C. E., & Buxbaum, L. J. (2015). A distributed network critical for selecting among tool-directed actions. *Cortex*, *65*, 65–82.
- Weiss, P.H., Ubben, S.D., Kaesberg, S., Kalbe, E., Kessler, J., Liebig, T., et al. (2014). Where language meets meaningful action: a combined behavior and lesion analysis of aphasia and apraxia. *Brain Structure and Function*.
- Wheaton, L. A., Bohlhalter, S., Nolte, G., Shibasaki, H., Hattori, N., Fridman, E., et al. (2008). Cortico-cortical networks in patients with ideomotor apraxia as revealed by EEG coherence analysis. *Neuroscience Letters*, *433*(2), 87–92.
- Wu, T., & Hallett, M. (2005). A functional MRI study of automatic movements in patients with Parkinson's disease. *Brain*, *128*(10), 2250–2259.
- Wu, T., Hou, Y., Hallett, M., Zhang, J., & Chan, P. (2015). Lateralization of brain activity pattern during unilateral movement in Parkinson's disease. *Human Brain Mapping*, *36*(5), 1878–1891.
- Yu, H., Sternad, D., Corcos, D. M., & Vaillancourt, D. E. (2007). Role of hyperactive cerebellum and motor cortex in Parkinson's disease. *NeuroImage*, *35*(1), 222–233.
- Zadikoff, C., & Lang, A. E. (2005). Apraxia in movement disorders. *Brain*, *128*(7), 1480–1497.