# **CASE REPORT**



**Open Access** 

# A large gastrointestinal stromal tumor of the duodenum treated by partial duodenectomy with Roux-en-Y duodenojejunostomy: a case report

Ouadii Mouaqit<sup>1\*</sup>, Leila Chbani<sup>2</sup>, Khalid Maazaz<sup>1</sup>, Afaf Amarti<sup>2</sup>, Khalid Ait Taleb<sup>1</sup> and Abdelmalek Oussaden<sup>1</sup>

# Abstract

**Introduction:** Duodenal gastrointestinal stromal tumors are uncommon and a relatively small subset of gastrointestinal stromal tumors whose optimal surgical procedure has not been well defined. Because submucosal spread and local lymph node involvement are infrequent in gastrointestinal stromal tumors, wide margins with routine lymph node dissection may not be required. Various surgical procedures for duodenal gastrointestinal stromal tumor, pancreatoduodenectomy, pancreas-sparing duodenectomy, segmental duodenectomy, or local resection, have been described depending on the size and exact site of the lesion.

**Case presentation:** We present the case of a 65-year-old African woman with a giant gastrointestinal stromal tumor involving the second and third portion of the duodenum successfully treated by partial duodenectomy with duodenojejunostomy. This surgical technique is ideal when a gastrointestinal stromal tumor does not involve the ampulla because it avoids a pancreatoduodenectomy, and has not been previously described for the management of this malignancy. Duodenal gastrointestinal stromal tumor should be suspected in any patient with a duodenal wall mass.

**Conclusions:** Gastrointestinal stromal tumors of the duodenum should be suspected in any patient with a duodenal wall mass. Extramural growth and central ulceration with or without bleeding should alert the endoscopist to the possibility of a duodenal gastrointestinal stromal tumor diagnosis.

Keywords: Duodenojejunostomy, Duodenum, Gastrointestinal stromal tumors, Surgery

# Introduction

Only 3% to 5% of gastrointestinal stromal tumors (GISTs) are located in the duodenum. They are associated with an increased risk of fatal gastrointestinal bleeding, which is a primary manifestation [1,2]. A small intestinal GIST can occur anywhere along the length of the bowel and can be multiple. The duodenum is involved in about 10% to 20% of small intestinal GISTs [3]. Although duodenal GISTs are similar pathologically to those involving other organs, they do have some peculiar features. GISTs in the duodenum pose particular challenges for diagnosis and management. We describe the case of a large duodenal GIST including its presentation,

\* Correspondence: mouaqit.ouadii@gmail.com

<sup>1</sup>Surgery Department, University Hospital Hassan II, Fez, Morocco Full list of author information is available at the end of the article

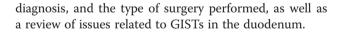

## **Case presentation**

A 65-year-old African woman presenting with abdominal pain was referred to our hospital. Her medical history and family history were unremarkable. She had no history of previous abdominal surgery. On examination she looked healthy with no clinical jaundice or pallor. An abdominal examination revealed a large upper abdominal mass with thinned overlying skin. It had minimal mobility and was not tender. The rest of the examination was normal. Her hemoglobin, on admission, was 7.0g/dL. She was transfused and underwent an esophagogastroduodenoscopy, which revealed a submucosal tumor at D2 and D3. A biopsy was obtained but was reported as nonspecific. A computed tomography (CT) scan of the abdomen revealed a 12×13cm



© 2013 Mouaqit et al.; licensee BioMed Central Ltd. This is an Open Access article distributed under the terms of the Creative Commons Attribution License (http://creativecommons.org/licenses/by/2.0), which permits unrestricted use, distribution, and reproduction in any medium, provided the original work is properly cited.

retroperitoneal mass in the region of the head of the pancreas (Figure 1). There was no evidence of metastases to her liver or lung. From these radiographic findings, we diagnosed a submucosal tumor of the duodenum. The patient underwent an elective exploratory laparotomy. No evidence of local invasion of the pancreas or of distant metastases was found. The tumor had greatly decreased in size, and it was thought that the liquid of the tumor had probably emptied into the duodenum through a fistula between the tumor and the duodenum. Considering that the pancreas and major papilla were not involved, a local resection was performed, with a 1cm disease-free margin. A retrocolic Roux-en-Y loop was then created and the edges of the defect in the duodenum joined to the jejunal limb of the Roux-loop by a hand-stitched side-to-side duodenojejunostomy anastomosis using a 3-0 Vicryl. In addition, a resection of the right hemicolon was performed due to tumor infiltration of the right curvature of the colon. An ileotransversostomy was performed to reconstruct the gastrointestinal passage. The operative time was 200 minutes and estimated blood loss was 100mL. Microscopic examination with hematoxylin and eosin staining of the tumor showed spindle shaped and epithelioid cells with mild nuclear pleomorphism (Figure 2). Immunohistochemistry revealed that the cells strongly expressed CD117 (Figure 3), with focal expression of CD34 (Figure 4). Therefore, the final histology was consistent with the diagnosis of a duodenal GIST. Based on the above findings, the tumor was finally diagnosed as a GIST with high-grade malignancy originating from the duodenum. A molecular genetic analysis for KIT protein mutation was not performed because of its unavailability at our institute. After the operation, the postoperative digestive opacification showed no digestive fistula (Figure 5).

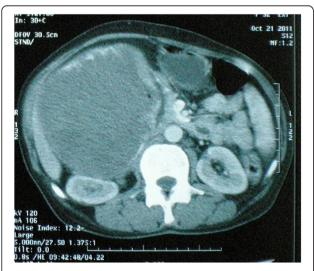

**Figure 1** Abdominal computed tomography showing the large retropancreatic tumor.

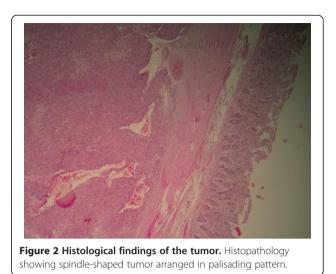

The patient was treated with imatinib. She was doing very well with no evidence of disease recurrence when she was last seen 24 months after her operation.

# Discussion

GISTs are defined as mesenchymal tumors arising from the gastrointestinal wall, mesentery, omentum or retroperitoneum. GISTs can be located anywhere in the gastrointestinal tract. The most common sites are stomach (40% to 60%) and small intestine (30% to 40%) [4]. The mean age of patients with GIST is 53 years. Only about 5% of GIST patients are younger than 30 years [4]. GISTs of the duodenum make up only 4.5% of all GISTs [5] and therefore represent a rare tumor entity. Duodenal GISTs are mainly located in the second portion of the duodenum (42 out of 156) and about half of them are malignant [4]. The woman described in this case report presented with a duodenal GIST as another rare GIST manifestation. On presentation, 41%

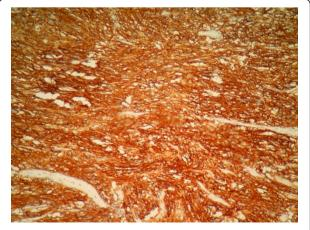

Figure 3 Immunohistochemistry showing positivity for CD117.

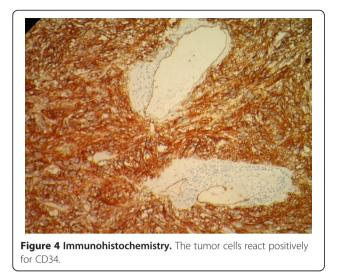

to 47% of malignant GISTs are metastatic [6]. These tumors grow expansively without being invasive and sometimes metastasize to the liver or recur locally. A duodenal GIST is usually asymptomatic when small in size and can reach a large size before causing any symptoms. As the tumor enlarges it causes variable symptomatology. The most common presentation is gastrointestinal bleeding which may be chronic and mild or sudden and massive [6]. Although our patient had a large tumor, she had mild

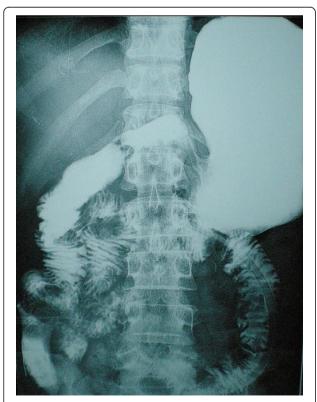

Figure 5 The postoperative digestive opacification.

anemia. The next most common presentations are abdominal discomfort, pain and swelling [7]. Compared to other tumor localizations duodenal GISTs manifest with tumorassociated bleeding in 75% compared to 54% stomach and 28% ileojejunal. In contrast to other localizations duodenal GISTs are thus associated with a dramatically increased risk of upper intestinal bleeding [8]. Diagnosis can be made with upper gastrointestinal endoscopy [6]. The tumor is usually exophytic, and appears as a submucosal swelling. Sometimes it presents only as an ulcer, as in our case. The biopsy should be deep, but may not always be diagnostic. Endoscopic ultrasound can help in delineating the submucosal tumor. Alternative diagnostic means include CT, magnetic resonance imaging (MRI), barium study or ultrasonography [9]. However, CT and MRI seem to be the best imaging modalities for assessment of the primary lesion and detection of metastases [10]. However, CT scans are not always helpful in specifying the origin of the mass. In several cases reported in the literature, the mass was misdiagnosed as arising from the head of the pancreas [11]. There is currently uniform agreement that the surgical treatment of choice for GISTs is resection of the tumor with clear surgical margins including adjacent organs as necessary [10]. As local and regional lymph node involvement is infrequent in GIST, routine lymph node dissection is not advocated [2,3,7,9] and limited resection is frequently performed. The surgical choice depends not only on the size of the tumor but also on the location in the duodenal wall and the relation to the ampulla of Vater [10,12,13]. Patients with duodenal GISTs close to papilla of Vater should be treated by pancreatoduodenectomy. Various techniques of limited resection for duodenal GISTs have been advocated depending on the site and the size of the tumors. Wedge resection with primary closure can be performed for small lesions if the resulting lumen is adequate and the ampulla can be preserved [14,15]. Segmental duodenectomy with side-to-end or end-to-end duodenojejunostomy can be performed for larger tumors located at the third and fourth portion of the duodenum [14]. Partial duodenectomy with Roux-en-Y duodenojejunostomy can be performed for larger tumors involving the antimesenteric border of the second and third portion of the duodenum [16]. Although a limited operation procedure, such as wedge or segmental resection, is relatively simple to perform, there is a risk of subsequent anastomotic leakage or stenosis development, as well as later tumor recurrence in patients treated by limited operation. By contrast, pancreatoduodenectomy as a treatment for duodenal GISTs can provide a wider surgical margin but may be associated with excessive morbidity, especially in patients with a tumor of low-grade malignancy [17]. It is not clear what the optimal surgical margin should be, but a negative one is essential to prevent local recurrence of the tumor. No lymph node dissection is required because they are very unlikely to

be involved [14,18]. The outcome depends on the pathological features of the tumor and the completeness of surgical resection. Large tumors with high mitotic counts behave much worse than small tumors with low mitotic counts, which are considered benign [11]. Local recurrence is higher in tumors not completely removed or with a positive microscopic margin. After a review of recent literature the duodenal tumor localization in our case is thus associated with a better prognosis, but with an increased bleeding probability [8]. These results are in line with the authors' opinion that primary surgery could be the safest therapeutic option for a GIST of this localization. Beside the increased risk of tumor bleeding, caused by the localization, neoadjuvant imatinib therapy would additionally lead to a higher percentage of patients with tumor bleeding. For our patient, there was no indication of adjuvant treatment because the patient presented with severe anemia due to tumor bleeding.

# Conclusions

Duodenal GIST should be suspected in any patient with a duodenal wall mass. Extramural growth and central ulceration with or without bleeding should alert the endoscopist to the possibility of this diagnosis. There is more than one surgical approach available, but the absolute requirement is complete surgical excision. Preoperative imatinib mesylate can be considered in unresectable or borderline resectable cases.

## Consent

Written informed consent was obtained from the patient for publication of this manuscript and accompanying images. A copy of the written consent is available for review by the Editor-in-Chief of this journal.

#### Abbreviations

CT: Computed tomography; GIST: Gastrointestinal stromal tumor; MRI: Magnetic resonance imaging.

#### **Competing interests**

The authors declare that they have no competing interests.

#### Authors' contributions

All of the authors were involved in the preparation of this manuscript. OM performed the operation and revised the manuscript. LC described histological finding and was involved in drafting the manuscript. All authors read and approved the final manuscript.

#### Acknowledgements

We acknowledge our patient for providing informed consent for this case report.

#### Author details

<sup>1</sup>Surgery Department, University Hospital Hassan II, Fez, Morocco. <sup>2</sup>Department of Pathology, University Hospital Hassan II, Fez, Morocco.

Received: 10 February 2013 Accepted: 31 May 2013 Published: 15 July 2013

#### References

- Lin C, Chang Y, Zhang Y, Zuo Y, Ren S: Small duodenal gastrointestinal stromal tumor presenting with acute bleeding misdiagnosed as hemobilia: Two case reports. Oncol Lett 2012, 4(5):1069–1071. Epub 2012 Jul 31.
- Kamath AS, Sarr MG, Nagorney DM, Que FG, Farnell MB, Kendrick ML, Reid Lombardo KM, Donohue JH: Gastrointestinal stromal tumour of the duodenum: single institution experience. *HPB (Oxford)* 2012, 14(11):772–776.
- Chung JC, Kim HC, Chu CW: Segmental duodenectomy with duodenojejunostomy of gastrointestinal stromal tumor involving the duodenum. J Korean Surg Soc 2011, 80(Suppl 1):12–16.
- Mehta C, Gumaste VV, Leytin A, Walfish A: An unusual cause of upper gastrointestinal bleeding: duodenal GIST. A case report and literature review. Acta Gastroenterol Belg 2011, 74(2):347–351.
- Machado NO, Chopra PJ, Al-Haddabi IH, Al-Qadhi H: Large duodenal gastrointestinal stromal tumor presenting with acute bleeding managed by a Whipple resection. A review of surgical options and the prognostic indicators of outcome. JOP 2011, 12(2):194–199.
- Poves I, Burdio F, Alonso S, Seoane A, Grande L: Laparoscopic pancreassparing subtotal duodenectomy. JOP 2011, 12(1):62–65.
- Buchs NC, Bucher P, Gervaz P, Ostermann S, Pugin F, Morel P: Segmental duodenectomy for gastrointestinal stromal tumor of the duodenum. World J Gastroenterol 2010, 16(22):2788–2792.
- Hecker A, Hecker B, Bassaly B, Hirschburger M, Schwandner T, Janssen H, Padberg W: Dramatic regression and bleeding of a duodenal GIST during preoperative imatinib therapy: case report and review. World J Surg Oncol 2010, 8:47.
- Sakata K, Nishimura T, Okada T, Nakamura M: Local resection and jejunal patch duodeno-plasty for the duodenal gastrointestinal stromal tumor–a case report. Gan To Kagaku Ryoho 2009, 36(12):2348–2350.
- Mennigen R, Wolters HH, Schulte B, Pelster FW: Segmental resection of the duodenum for gastrointestinal stromal tumor (GIST). World J Surg Oncol 2008, 6:105.
- Kwon SH, Cha HJ, Jung SW, Kim BC, Park JS, Jeong ID, Lee JH, Nah YW, Bang SJ, Shin JW, Park NH, Kim DH: A gastrointestinal stromal tumor of the duodenum masquerading as a pancreatic head tumor. *World J Gastroenterol* 2007, 13(24):3396–3399.
- Rabin I, Chikman B, Lavy R, Sandbank J, Maklakovsky M, Gold-Deutch R, Halpren Z, Wassermann I, Halevy A: Gastrointestinal stromal tumors: a 19 year experience. Isr Med Assoc J 2009, 11(2):98–102.
- Everett M, Gutman H: Surgical management of gastrointestinal stromal tumors: analysis of outcome with respect to surgical margins and technique. J Surg Oncol 2008, 98(8):588–593.
- Goh BK, Chow PK, Kesavan S, Yap WM, Wong WK: Outcome after surgical treatment of suspected gastrointestinal stromal tumors involving the duodenum: is limited resection appropriate? J Surg Oncol 2008, 97(5):388–391.
- Miettinen M, Kopczynski J, Makhlouf HR, Sarlomo-Rikala M, Gyorffy H, Burke A, Sobin LH, Lasota J: Gastrointestinal stromal tumors, intramural leiomyomas, and leiomyosarcomas in the duodenum: a clinicopathologic, immunohistochemical, and molecular genetic study of 167 cases. *Am J Surg Pathol* 2003, 27:625–641.
- Goh BK, Chow PK, Ong HS, Wong WK: Gastrointestinal stromal tumor involving the second and third portion of the duodenum: treatment by partial duodenectomy and Roux-en-Y duodenojejunostomy. J Surg Oncol 2005, 91:273–275.
- Yu-Wen Tien MD, Chih-Yuan Lee MD, Chun-Chieh Huang MD, Rey-Heng Hu MD, Po-Huang Lee MD: Surgery for gastrointestinal stromal tumors of the duodenum. Ann Surg Oncol 2010, 17:109–114.
- Liyanage CA, Abeygunawardhana S, Kumarage S, Deen KI: Duodenumpreserving local excision of a gastrointestinal stromal tumor. *Hepatobiliary Pancreat Dis Int* 2008, 7(2):214–216.

#### doi:10.1186/1752-1947-7-184

**Cite this article as:** Mouaqit *et al.*: A large gastrointestinal stromal tumor of the duodenum treated by partial duodenectomy with Roux-en-Y duodenojejunostomy: a case report. *Journal of Medical Case Reports* 2013 **7**:184.