

Int J Emerg Med (2010) 3:469–470
DOI 10.1007/s12245-009-0157-0

CLINICAL IMAGES

Baker's cyst imaging

Sean Paul Toussaint · Sam McCabe

Received: 25 September 2009 / Accepted: 28 December 2009 / Published online: 26 March 2010
© Springer-Verlag London Ltd 2010

A 44-year-old female with HIV, type II diabetes and diabetic neuropathy presented to the emergency department with 2 days of left lower extremity pain and swelling. She denied chest pain, shortness of breath, trauma to the lower extremities and any history of deep vein thrombosis (DVT). Physical exam revealed pain over the anteromedial thigh, popliteal fossa and posterior calf. The pain was exacerbated by flexion and extension of the knee and ankle. An ultrasound of the left lower extremity (Fig. 1) did not show a DVT, but anechoic fluid tracked along the anteromedial calf between the gastrocnemius and semi-membranous muscles. A subsequent computed tomography image (Fig. 2) demonstrated a loculated cyst at the distal point of insertion of the semimembranous muscle and fluid tracking distally around the gastrocnemius and lateral to the soleus muscle down to the ankle. A calcified body could be seen in the area of loculation, suggesting arthritic changes of the knee joint. Radiology determined this finding to be a probable ruptured Baker's cyst.



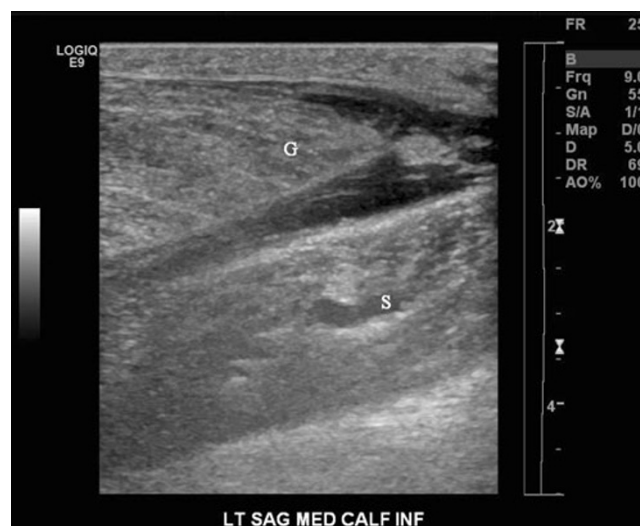

Fig. 1 Ultrasound calf: Anechoic fluid is seen distal to the gastrocnemius muscle and along the soleus muscle. The hypoechoic nature of the fluid makes this being blood unlikely

S. P. Toussaint (✉)
Department of Emergency Medicine, Strong Memorial Hospital,
Rochester, NY, USA
e-mail: Sean_Toussaint@urmc.rochester.edu

S. McCabe
Department of Radiology, Strong Memorial Hospital,
Rochester, NY, USA
e-mail: Sam_McCabe@urmc.rochester.edu

Baker's cysts are caused by fluid distention of the gastrocnemio-semimembranosus bursa and result in a painful synovial-lined fluid sac outside the knee joint. The most common underlying conditions are osteoarthritis (Fig. 3) and Charcot joint. The differential diagnosis includes DVT, tumor, hematoma and cellulitis [1]. Baker's cysts may be



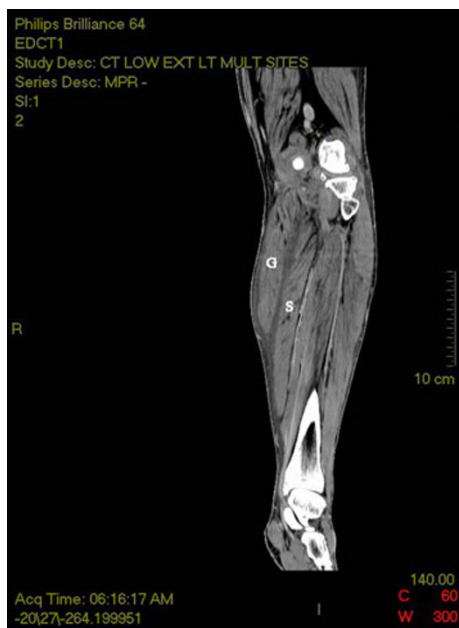

Fig. 2 CT scan of leg: A loculated cyst, identified as a Baker's cyst, can be seen medial to the knee and superior to the gastrocnemius and soleus muscles. Medial to the loculated cysts is a calcified body, which is a common finding of arthritic changes



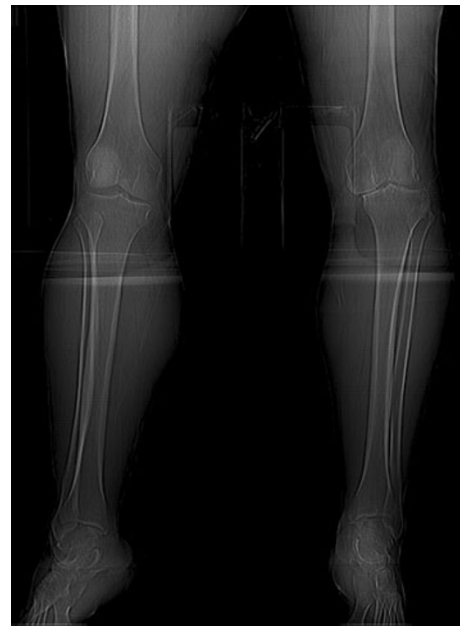

Fig. 3 X-ray of the knee: Narrowing of the joint space and degenerative changes consistent with advanced osteoarthritis

confirmed by ultrasound, CT and MRI. Incidental findings of an asymptomatic Baker's cyst do not require treatment and will resolve on their own. Painful cysts can be treated with intraarticular injections and needle aspiration.

References

1. Kane D, Balint PV, Gibney R, Bresnihan B, Sturrock RD (2004) Differential diagnosis of calf pain with musculoskeletal ultrasound imaging. *Ann Rheum Dis* 63:11–14