

# Diagnostic Pathology

## Open Access

### Case Report

## Dabska tumor (Endovascular papillary angioendothelioma) of testis: a case report with brief review of literature

Alka Bhatia MD\*<sup>1</sup>, Ritambra Nada MD<sup>1</sup>, Yashwant Kumar MD, DNB<sup>1</sup> and Prema Menon MS<sup>2</sup>

Address: <sup>1</sup>Department of Histopathology, Postgraduate Institute of Medical Education and Research, Chandigarh, India and <sup>2</sup>Department of Pediatric surgery, Postgraduate Institute of Medical Education and Research, Chandigarh, India

Email: Alka Bhatia\* - [yashwantk74@yahoo.com](mailto:yashwantk74@yahoo.com); Ritambra Nada - [ritamduseja@yahoo.com](mailto:ritamduseja@yahoo.com); Yashwant Kumar - [ykabh@hotmail.com](mailto:ykabh@hotmail.com); Prema Menon - [menonprema@hotmail.com](mailto:menonprema@hotmail.com)

\* Corresponding author

Published: 22 July 2006

Received: 13 July 2006

*Diagnostic Pathology* 2006, **1**:12 doi:10.1186/1746-1596-1-12

Accepted: 22 July 2006

This article is available from: <http://www.diagnosticpathology.org/content/1/1/12>

© 2006 ; licensee BioMed Central Ltd.

This is an Open Access article distributed under the terms of the Creative Commons Attribution License (<http://creativecommons.org/licenses/by/2.0>), which permits unrestricted use, distribution, and reproduction in any medium, provided the original work is properly cited.

### Abstract

The Dabska tumor also known as Endovascular papillary angioendothelioma is a rare type of hemangioendothelioma characterized by intraluminal papillary endothelial structures. Most of these are superficial in location but occurrence in deeper tissues is also known. We describe case report of testicular Dabska tumor in a child presenting as inguinal hernia. To the best of our knowledge this is the first case report describing the occurrence of this rare entity in testis.

### Background

The Dabska tumor is a rare, low-grade angiosarcoma that often affects the skin and subcutaneous tissues of children [1]. Microscopically, it is characterized by anastomosing vascular channels, some of which contain papillary projections or tuft-like structures sometimes resembling renal glomeruli. These vascular channels as well as papillations are lined by cuboidal endothelial cells and are often flanked by dense hyalinized zones containing lymphocytes. The hyalinized material is thought to represent the basement membrane material possibly synthesized by tumor cells [2]. Although rare cases of Dabska tumors have been reported in deeper locations, there is no case report describing the occurrence of this entity in testis. We therefore report first case of Dabska tumor arising in testis of a 1 year, 10 month old child who first presented as inguinal hernia.

### Case report

A 1 year 10 month old male child was referred to our pediatric surgery department for pain and tenderness in a scrotal swelling for past 2 days. The swelling was diagnosed as non-obstructive inguinal hernia at the referral centre at 2 months of age. As it was not progressing the parents were advised to wait till the age of one year. There was no history of any trauma to genitalia. On examination the scrotum was swollen on left side and left testis was not palpable separately. The right testis was normally palpable in scrotal sac. Ultrasonographic examination of the swelling showed a markedly enlarged testis with a heterogeneous echotexture. A possibility of testicular tumor was suggested and Fine Needle Aspiration Cytology (FNAC)/biopsy were advised. The FNAC showed few clusters of spindle cells and some cells with prominent nucleoli and vacuolated cytoplasm. However no definite opinion was given. A biopsy was also done which was reported as infarction of testis with extensive vascular proliferation. Subsequently a high left inguinal orchidectomy was carried

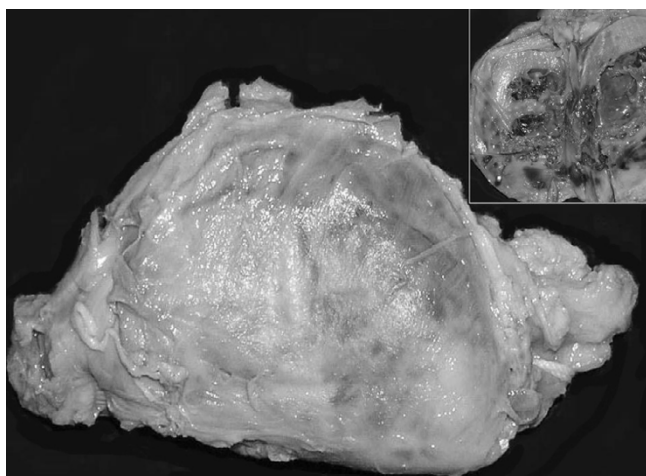

**Figure 1**

Gross photograph of left testis replaced by the tumor. The outer surface shows brownish discoloration. Note that the shape of testicle is maintained. Cut surface is solid-cystic with areas of hemorrhage (Inset).

out. Intraoperatively the hernial sac contained clear fluid and no bowel loops were seen. The specimen was sent for histopathology.

The gross examination revealed a tumor replacing the entire testis; however shape of the testicle was maintained (figure 1). The tumor measured 4 cm in diameter. Outer surface was smooth and brownish in colour. The cut surface was also reddish brown with areas of hemorrhage. Though the tumor was solid, prominent cystic change and necrosis were seen in the central portion. Microscopic examination showed a vascular tumor composed of anastomosing, irregular vascular channels forming papillae in some areas. These papillae had hyalinized cores and were lined by atypical endothelial cells (figure 2). The vascular channels were also lined by plump cuboidal endothelial cells with focal hobnailed appearance and lymphocytic sprinkling. Frequent intracytoplasmic vacuolations and many mitotic figures were identified. The background showed large areas of hemorrhage and infarction. Few residual seminiferous tubules were found entrapped within the tumor tissue (figure 3). Immunohistochemically, the tumor cells showed strong positivity for CD34. The spermatic cord was normal.

## Discussion

The Dabska tumor was first described in 1969 by Maria Dabska in skin and subcutaneous tissues in children and named as malignant endovascular papillary angioendothelioma. She described 6 cases in her series [3]. Since then approximately 30 cases have been described in the literature. Of these 18 were children and 12 were adults.

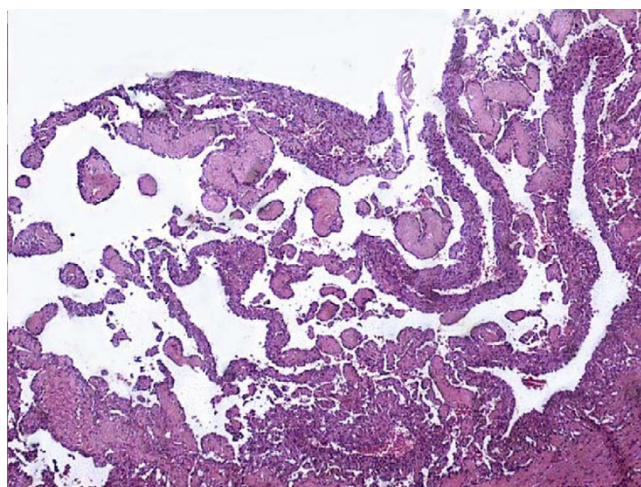

**Figure 2**

Low power photomicrograph of the tumor showing papillae with hyalinized cores.

The age of the patients ranged from birth to 83 years and there was no sex predilection [4,5]. Besides skin and subcutaneous tissue, the tumor has been described in other deeper locations like spleen [6], soft tissues [7], bone [8], and tongue [9]. Generally it presents as a slow-growing, painless, usually intradermal nodule that grows to 2–3 cm in diameter. In our case this tumor presented as inguinal hernia and after surgery was found to be a solid mass with cystic change. This kind of presentation has not been described in any of the previous studies. At low power, Dabska tumor appears similar to cavernous lymphangiomas. The cuboidal or hobnail endothelial cells lining the

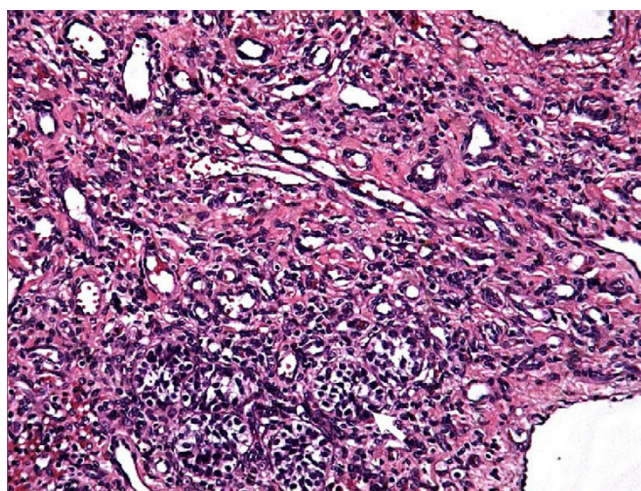

**Figure 3**

High power view showing a vascular tumor with cuboidal endothelium lining the vessels. Few entrapped seminiferous tubules are also noted (arrow).

vascular structures are characterized by a high nuclear cytoplasmic ratio and an apically placed nucleus that produces a surface bulge, accounting for the term "hobnail" or "matchstick" [1]. Individual endothelial cells range from cuboidal to tall and cylindrical with vacuolated cytoplasm and hyperchromatic eccentric nuclei on their luminal border. Mitotic figures may be seen, as in our case. Many intraluminal lymphocytes may also be evident, often attached to the endothelial cells. All these features were noted in our case. Immunohistochemically the tumor cells are positive for Von-Willebrand factor, CD31, CD34 and vascular endothelial growth factor receptor-3 (VEGFR-3). The staining for CD34 and VEGFR-3 is most intense out of these [1]. In the present case strong positivity for CD34 immunostaining was observed in tumor cells. Ultrastructural examination demonstrates tumor cells with irregular nuclei, abundant perinuclear cytoplasmic filaments, and many pinocytotic vesicles. Weibel-Palade bodies may be evident. The hyaline globules consist of electron-dense basement membrane material [6].

Along with a closely related tumor, the retiform hemangioendothelioma it comes under the category of Hobnail hemangioendothelioma, a subtype of hemangioendothelioma. Pathophysiologically it has been viewed as a distinct intralymphatic neoplasia and renamed as papillary intralymphatic angioendothelioma [10]. These tumors are known to occur in previously existing benign vascular lesions like cavernous hemangiomas [7]. In our case no cavernous hemangioma like areas could be found even after extensive sampling.

Orchidectomy is the treatment of choice. Prognostically these tumors are low grade lesions with a capacity to extend to regional lymph nodes [1]. Three of the original 6 cases were locally aggressive, with tumor invasion into deeper structures, including bone, musculature, fascia, and/or tendons. One of Dabska's original 6 Dabska tumor patients ultimately died of widespread pulmonary metastases [11]. Therefore, Dabska tumor though believed to have a favorable prognosis, can be locally invasive with a potential to metastasize. In the present case there was no evidence of any nodal involvement or distant metastasis and the child was doing well on last follow up after 1 year of surgery.

Our case describes the first occurrence of this entity in testis with an unusual presentation in the form of inguinal hernia. It also highlights the difficulty in diagnosing such tumors on FNAC or small biopsy specimens as it was mistaken for an infarct on biopsy.

## References

- Sharon Weiss W, John Goldblum R: **Hemangioendothelioma: Vascular tumors of intermediate malignancy.** In *Soft tissue tumors* 4th edition. Edited by: Enzinger FM, Weiss SW. St. Louis: Mosby; 2001:891-915.
- Patterson K, Chandra RS: **Malignant endovascular papillary angioendothelioma: a cutaneous borderline tumor.** *Arch Pathol Lab Med* 1985, **109**:671-3.
- Dabska M: **Malignant endovascular papillary angioendothelioma of skin in childhood.** *Cancer* 1969, **24**:503-10.
- Brazzelli V, Baldini F, Vassallo C, Borghini F, Chiesa MG, Rosso R, Borroni G: **Reactive angioendotheliomatosis in an infant.** *Am J Dermatopathol* 1999, **21**(1):42-5.
- Yamada A, Uematsu K, Yasoshima H, Sakurai K, Hori K, Ohya M, Ohkubo E, Ogasawara H: **Endovascular papillary angioendothelioma (Dabska tumor) in an elderly woman.** *Pathol Int* 1998, **48**(2):164-7.
- Katz JA, Mahoney DH, Shukla LW, Smith CW, Gresik MV, Hawkins HK: **Endovascular papillary angioendothelioma in spleen.** *Pediatr Pathol* 1988, **8**:185-93.
- Argani P, Athanasian E: **Malignant endovascular papillary angioendothelioma (Dabska tumor) arising within deep intramuscular hemangioma.** *Arch Pathol Lab Med* 1997, **121**:992-5.
- McCarthy EF, Lietman S, Argani P, Frassica FJ: **Endovascular papillary angioendothelioma (Dabska tumor) of bone.** *Skeletal Radiol* 1999, **28**(2):100-3.
- Takaoka K, Sakurai K, Noguchi K, Hashitani S, Urade M: **Endovascular papillary angioendothelioma (Dabska tumor) of the tongue: report of a case.** *J Oral Pathol Med* 2003, **32**(8):492-5.
- Fanburg-Smith JC, Michal M, Partanen TA, Alitalo K, Miettinen M: **Papillary Intralymphatic Angioendothelioma (PILA): A Report of Twelve Cases of a Distinctive Vascular Tumor with Phenotypic Features of Lymphatic Vessels.** *Am J Surg Pathol* 1999, **23**(9):1004-10.
- Enzinger FM, Weiss SV, eds: *Soft Tissue Tumors* 3rd edition. St. Louis Mo: Mosby; 1995:637-40.

Publish with **BioMed Central** and every scientist can read your work free of charge

"BioMed Central will be the most significant development for disseminating the results of biomedical research in our lifetime."

Sir Paul Nurse, Cancer Research UK

Your research papers will be:

- available free of charge to the entire biomedical community
- peer reviewed and published immediately upon acceptance
- cited in PubMed and archived on PubMed Central
- yours — you keep the copyright

Submit your manuscript here:  
[http://www.biomedcentral.com/info/publishing\\_adv.asp](http://www.biomedcentral.com/info/publishing_adv.asp)

