

RESEARCH

Open Access

Pretreatment with *Saccharomyces boulardii* does not prevent the experimental mucositis in Swiss mice

Tatiani Uceli Maioli¹, Brenda de Melo Silva¹, Michelle Nobre Dias¹, Nivea Carolina Paiva², Valbert Nascimento Cardoso³, Simone Odilia Fernandes³, Cláudia Martins Carneiro², Flaviano dos Santos Martins⁴ and Simone de Vasconcelos Generoso^{1*}

Abstract

Background: The antimetabolite chemotherapy 5-Fluorouracil is one of the most commonly prescribed drugs in clinical cancer treatment. Although this drug is not specific for cancer cells and also acts on healthy cells, it can cause mucositis, a common collateral effect. Dysbiosis has also been described in 5-fluorouracil-induced mucositis and is likely to contribute to the overall development of mucositis. In light of this theory, the use of probiotics could be a helpful strategy to alleviate mucositis. So the aim of this study was evaluate the impact of the probiotic *Saccharomyces boulardii* in a model of mucositis.

Results: After induced of mucositis, mice from the Mucositis groups showed a decrease in food consumption ($p < 0.05$) and therefore had a greater weight loss ($p < 0.05$). The treatment with *Saccharomyces boulardii* did not reverse this effect ($p > 0.05$). Mucositis induced an increase in intestinal permeability and intestinal inflammation ($p < 0.05$). There were no differences in mucosal lesions, intestinal permeability and sIgA secretion ($p > 0.05$) in mice pretreated with *S. boulardii*.

Conclusions: *S. boulardii* was not able to prevent the effects of experimental mucositis induced by 5-Fluorouracil.

Keywords: Probiotic, Mucositis, 5-fluorouracil, *Saccharomyces boulardii*, Intestinal permeability

Background

The antimetabolite chemotherapy 5-Fluorouracil (5-FU) is one of the most commonly prescribed drugs in clinical cancer treatment [1]. It is used in many types of cancer, including breast, pancreas, gastrointestinal, head and neck [2-4]. Although this drug is not specific for cancer cells and also acts on healthy cells, it can cause mucositis, a common collateral effect of cancer chemotherapy and radiotherapy. This problem can affect the entire gastrointestinal tract, causing odynophagia, vomiting, abdominal pain and diarrhea [5,6]. These symptoms are associated with decreased food consumption, weight loss and diminished nutritional status [7]. Approximately 40% of patients are affected by mucositis when they receive normal doses of chemotherapy, and almost all patients have this problem when they

receive higher doses, for example, in cases of treatment for leukemia and bone marrow transplantation [8]. Mucositis has a huge clinical and economic impact because it increases the prevalence of infection and hemorrhage and prolongs the time and cost of hospitalization [6].

Treatment with 5-FU causes significant villus shortening and decreases the villus/crypt ratio in both human and animal models [9,10]. This alteration in the intestinal morphology can disrupt physical barriers and favor the translocation of microorganisms, increasing the possibility of sepsis [11,12].

Dysbiosis has also been described in 5-FU-induced mucositis and is likely to contribute to the overall development of mucositis [13]. In light of this theory, the use of probiotics could be a helpful strategy to alleviate mucositis. Probiotics have been investigated as a therapeutic approach in a range of disorders, including inflammatory bowel disease and other intestinal problems [14,15]. Probiotics are defined as living microorganisms, which when

* Correspondence: simonenutufmg@gmail.com

¹Departamento de Nutrição, Escola de Enfermagem, Universidade Federal de Minas Gerais, Belo Horizonte 30130-100, Brazil

Full list of author information is available at the end of the article

administered in adequate amounts, confer a health benefit to the host [16]. *Saccharomyces boulardii* is probiotic yeast that has been proven to be effective in the treatment of a variety of diarrheal diseases. This yeast has been successfully used for the prevention and treatment of antibiotic-associated diarrhea [17-21].

Previous results of our research showed that *S. boulardii* was able to reduce intestinal permeability and bacterial translocation in a model of intestinal obstruction [14]. To study a novel way to alleviate mucositis, we decided to investigate the effects of probiotic *S. boulardii* in preventing the symptoms caused by 5-FU treatment in an experimental model of mucositis.

Results

Food consumption and weight during treatment

Food consumption and weight gain were measured during the experiments. There was no difference in the amount of food consumed among the groups treated with saline or *S. boulardii* (Sb). After injection of 5-FU, mice from the Mucositis groups showed a decrease in food consumption, and the treatment with Sb did not reverse this effect (Figure 1). As was expected, there were weight losses after mucositis induction (Figure 2A and B). Mice from the Mucositis groups lost approximately 3 g in 3 days (Figure 2B). Pre-treatment with *S. boulardii* did not prevent this effect.

Intestinal permeability and histological analyses

Intestinal permeability is one of the main problems caused by chemotherapy, including treatment with 5-FU. We investigated whether pre-treatment with Sb could alleviate this problem. Figure 3 shows that 5-FU increased intestinal permeability measured by ^{99m}DTPA in the blood. No

statistical difference was observed between the Mucositis and Mucositis + Sb groups for this response.

Histological analyses were performed to confirm the permeability data. The Control and Control + Sb mice had healthy small intestinal mucosa with no inflammatory infiltration in the mucosal, sub mucosal or muscular layers. The villus/crypt ratio was the same in mice treated with *S. boulardii* and those not treated. Thus, the daily probiotic treatment did not alter gut mucosal morphology (Figure 4A and C). The integrity of the mucosa was lost in mice that received 5-FU (Figure 4B and D). Both Mucositis groups showed lesions in the small intestine, particularly in the jejunum and ileum. They also had marked cell infiltration in the lamina propria, decreased villus size, and Paneth cell hypersecretion, as well as inflammation in the submucosa and muscular layers. These data confirm the effect of 5-FU in mucositis development. There were no significant differences between mice pre-treated or not with *S. boulardii*.

To confirm the data from the histological slides, morphometric analyses were performed and showed decreases in villus height in both mucositis groups, but there were no statistical differences between the Mucositis and Mucositis + Sb groups (Figure 5A). In none of the groups were differences in crypt height or in villus thickness (Figures 5B and C). There were also no differences in the villus/crypt ratio between control groups and mucositis groups (Figure 5D). These results suggest that 5-FU has more effect on the villus than the crypt.

IgA secretion

IgA secretion in the small intestine was also investigated. We did not observe any statistical differences among the groups (Figure 6).

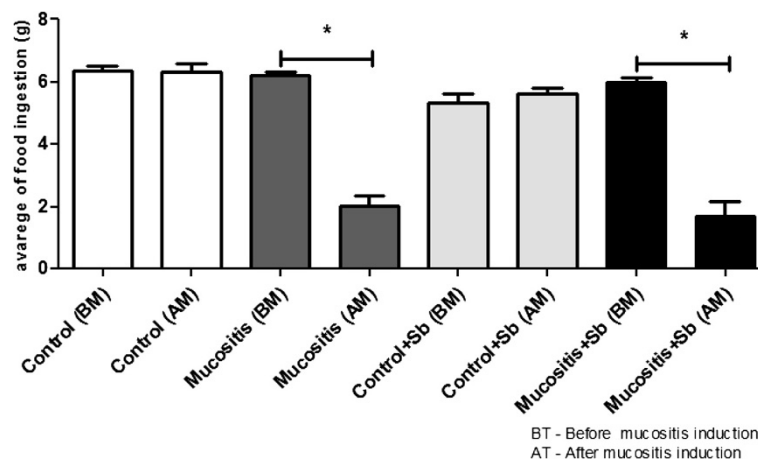

Figure 1 Variation in food consumption. Mice received commercial chow *ad libitum* during the entire experiment. The amounts of food consumed were measured every day. (*) Indicates statistically significant differences ($p < 0.05$), $n = 7$; data are representative of three different experiments. Sb - *S. boulardii*; BM - before mucositis induction; AM - after mucositis induction.



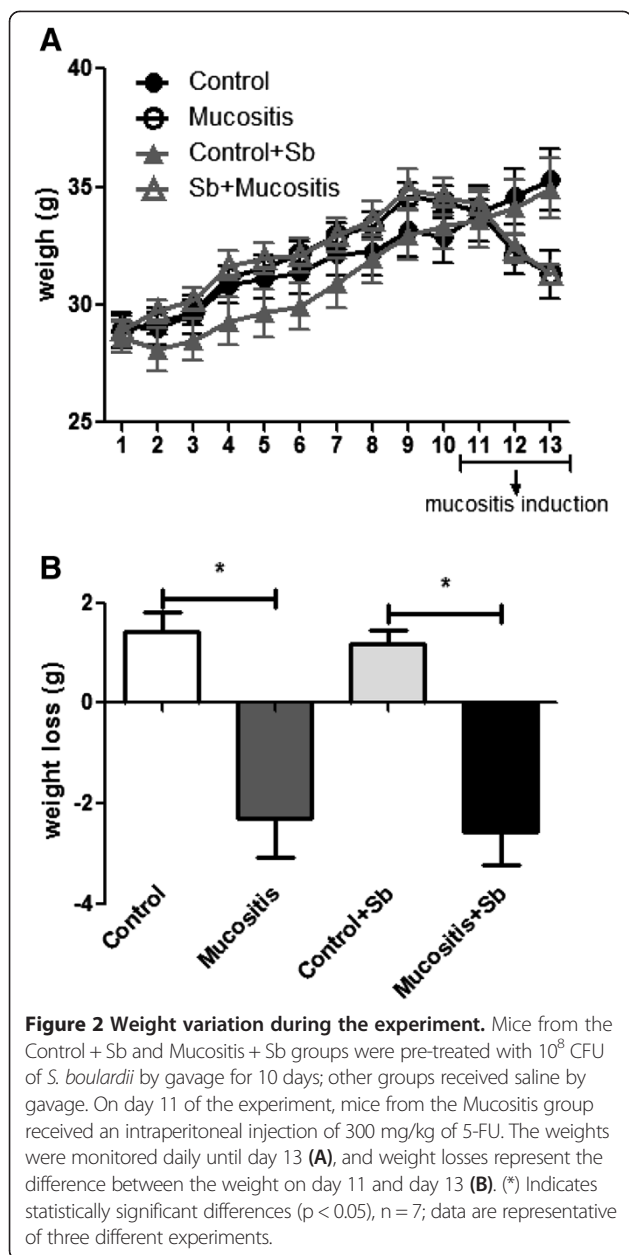

Discussion

The current study assessed the effects of treatment with *S. boulardii* on 5-FU induced intestinal damage *in vivo*, an experimental model for mucositis. It has been suggested that this probiotic yeast has beneficial properties, improving the gut immune response and the intestinal barrier [14,17,18,22]. However, our results did not show these beneficial effects in an experimental model of mucositis induced by 5-FU. There were no differences in small intestine lesions and intestinal permeability between mice treated with *S. boulardii* and those not treated.

Only few studies have evaluated the effect of probiotics on mucositis, and in some cases, the results are



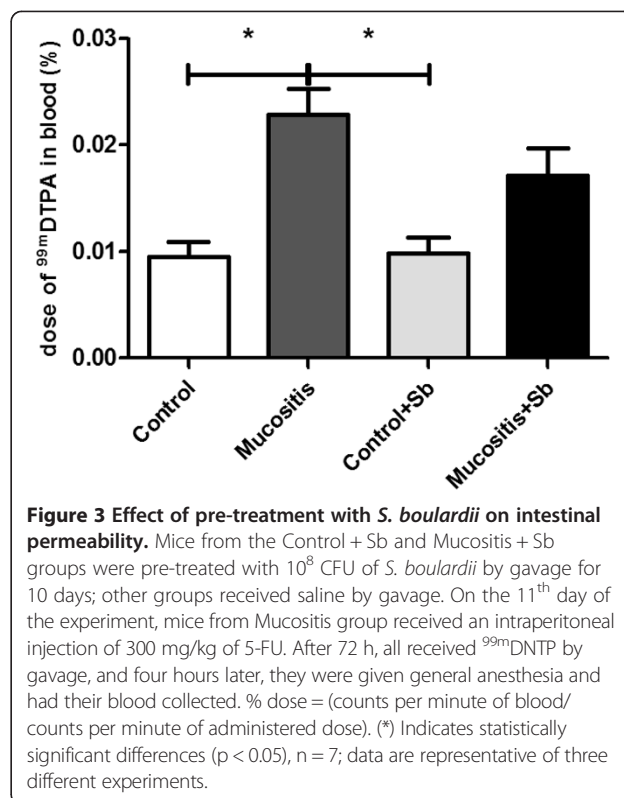

contradictory [1,23-25]. The differences could be explained by the use of several antineoplastic agents for inducing mucositis, including irinotecan, methotrexate, and 5-FU, each of which has a different mechanism of action.

This study used 5-FU at a dose of 300 mg/kg per animal. This dose was tested in our lab for Swiss mice. The 5-FU is an anti-metabolite, pyrimidine analog. Once absorbed into the cell, 5-FU is bioactivated and inhibits thymidylate synthetase by forming a stable, inactivating ternary complex with the enzyme, thereby inhibiting DNA synthesis. 5-FU also exerts its cytotoxic effects through incorporation into RNA and DNA, triggering apoptosis of cancer cells and cells of healthy tissues with high rates of cell division, including cells in the gut [26,27]. As a consequence, there is increased oxidative stress, activation of transcription factors and increased production of inflammatory cytokines leading to destruction of the intestinal mucosa [28,29].

Our results showed that animals in all 4 groups had similar levels of food intake during the treatment with *S. boulardii* or saline (Figure 1). However, after the induction of mucositis, the animals of the Mucositis and Mucositis + Sb groups had significantly less food intake than the Control groups (Figure 1) and consequently, greater weight loss (Figure 2A). The pretreatment with probiotic had no influence on the food intake and weight loss. Tooley et al [24] found similar results using

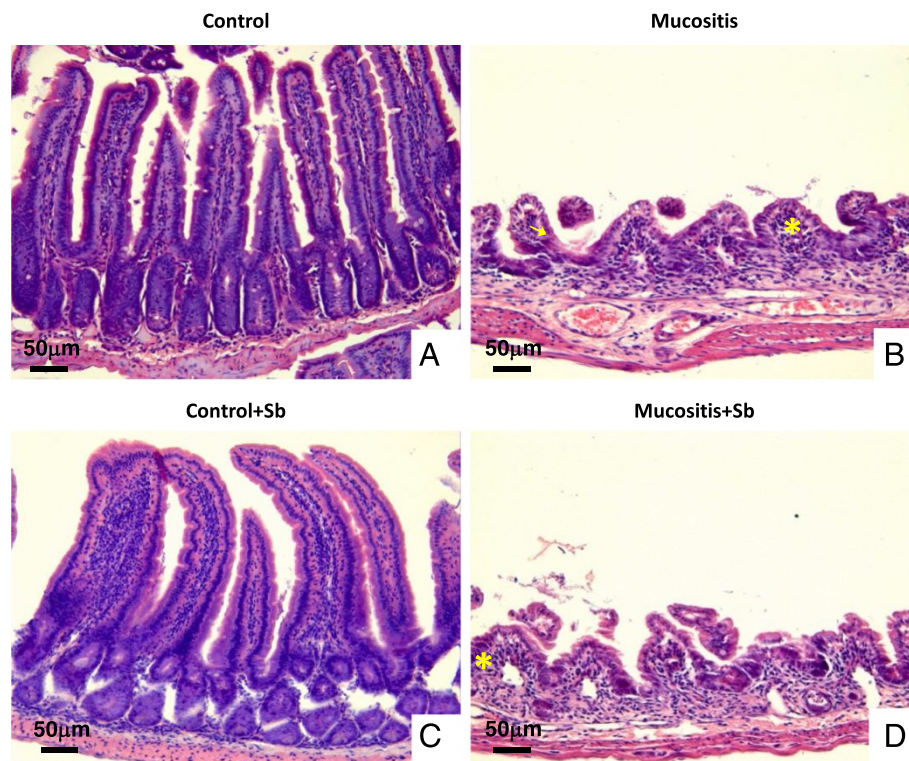

Figure 4 Histological analyses of slices from the small intestine of mice pre-treated or not with *S. boulardii* and subjected to mucositis induction. Normal histological aspects in mucosa were observed in mice from the Control and Control + Sb groups (A and C). Increased infiltration of cells in the lamina propria (*) and alterations in the Lieberkün crypt glands (arrow) were observed in mice that developed mucositis (B and D). Bar = 50 µm. The slices were stained with HE, 200x.

Streptococcus thermophilus as probiotic. In their work, animals that received probiotic treatment and were subjected to mucositis induction showed weight losses similar to those of animals that did not receive the probiotic treatment. These results might be explained by the severe inflammation, lesioning and ulceration that can occur in mucositis induced by 5-FU and can directly affect the food intake [8]. One other possible explanation for this observation is that 5-FU induces a delay in gastric emptying as demonstrated by Soares et al [10].

The integrity of the intestinal barrier is influenced by changes in intestinal permeability, the function of the mucosal immunologic system and cellular homeostasis between the production of new enterocytes and the rate of apoptosis of damaged enterocytes [30]. Mucositis is a complex process that causes intestinal injuries, including alterations in brush-border hydrolase activity, villus heights, crypt depths, and increased apoptosis of crypt cells and intestinal permeability [31].

Intestinal permeability is considered increased when permeation of molecules smaller than 150 Daltons (Da) is observed. In this study, intestinal permeability was evaluated by measuring blood radioactivity after the intake of ^{99m}Tc -diethylene-triaminopentaacetate (^{99m}Tc -DTPA). This

compound is a disodium complex with a molecular weight of 549 Da and a half-life of 6 hours, which satisfies the criteria for a marker that can measure intestinal permeability. In addition, ^{99m}Tc -DTPA in the blood is an accurate and simple marker of intestinal permeability and changes in gut function, especially in small animals in which urinary analysis is restricted by volume [32-34].

Results showed that mucositis induced an increase in intestinal permeability (Figure 3). As demonstrated in the same Figure, pretreatment with *S. boulardii* was not able to prevent the increase in intestinal permeability. Consistent with this result, histological analysis (Figure 4) showed that animals subjected to induced mucositis presented histological lesions with increases in the number of cells in the lamina propria, shortened villi, hypersecretion by the Paneth cells and inflammatory infiltrate ranging from mild to intense in the submucosa and muscle layers. In contrast, the control group showed histologically normal mucosa with intact structures and a crypt/villus ratio average of 3:1 as well as healthy submucosa and muscle layers. Pretreatment with probiotic yeast in animals with mucositis did not re-establish the tissue architecture but maintained the histological changes seen in the mucositis group. These data are consistent with Mauger et al. [35]

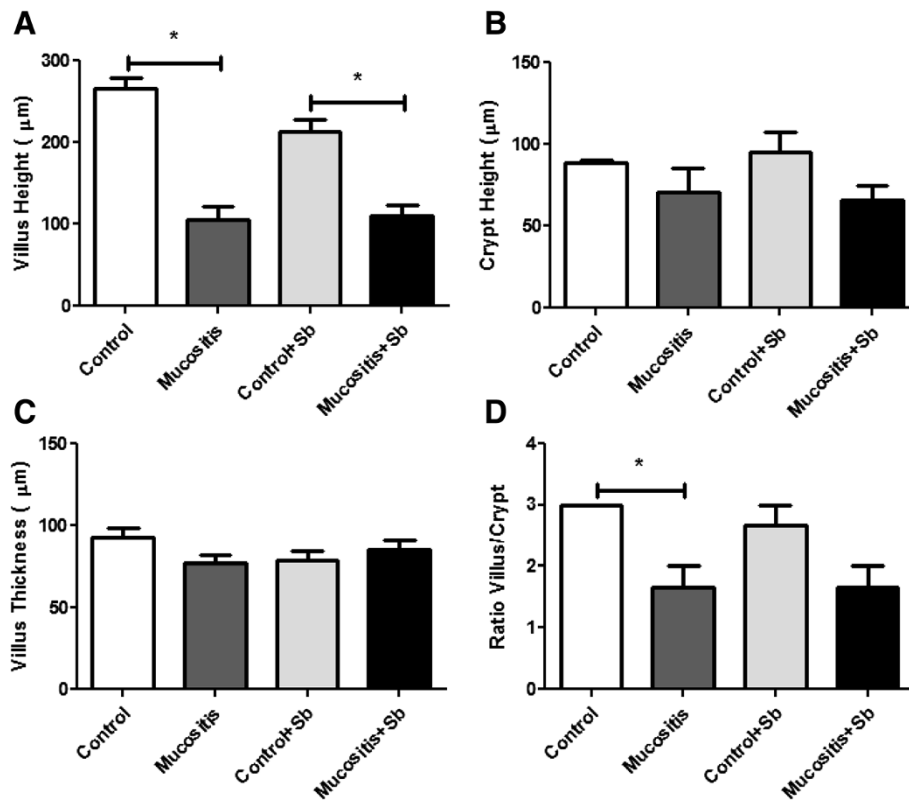

Figure 5 Morphometrical analyses of small intestine slices from mice pre-treated or not with *S. boulardii* and subjected to mucositis induction. Mice from the Control + Sb and Mucositis + Sb groups were pre-treated with 10^8 CFU of *S. boulardii* by gavage for 10 days; other groups received saline by gavage. On the 11th day of the experiment, mice from the Mucositis group received an intraperitoneal injection of 300 mg/kg of 5-FU. **A)** villus mean height (µm), **B)** Lieberkūn crypt mean height (µm), **C)** villus mean thickness (µm) and **D)** ratio between villus and crypt mean height. (*) Indicates statistically significant differences ($p < 0.05$), $n = 3$.

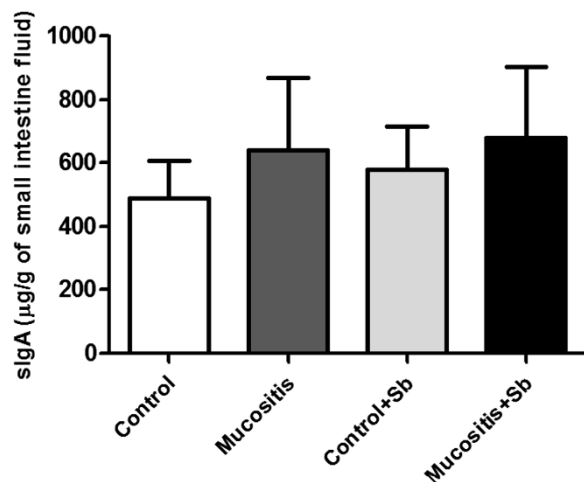

Figure 6 Secretory IgA in the small intestines of mice pre-treated or not with *S. boulardii* and subjected to mucositis induction. Mice from the Control + Sb and Mucositis + Sb groups were pre-treated with 10^8 CFU of *S. boulardii* by gavage for 10 days; other groups received saline by gavage. On the 11th day of the experiment, mice from the Mucositis group received an intraperitoneal injection of 300 mg/kg of 5-FU. Small intestine fluid was collected and sIgA was measured by ELISA.

who also found no beneficial effects in a model using probiotics in mucositis induced by 5-FU.

The levels of sIgA were measured, but there were no statistical differences among the groups (Figure 6). This result was not expected because several studies had showed improvement of sIgA production after stimulation with yeast cell wall components [15,36]. However, 5-FU leads to cellular apoptosis, decreasing the number of B lymphocytes and other cells responsible for the induction of IgA secretion in the intestine [31,37,38].

Studies with *S. boulardii* have shown beneficial effects on intestinal diseases due to its anti-inflammatory action [39] and activation of mitogen-activated protein kinases [40,41]. In addition, the recovery of intestinal mucosa from experimental mucositis induced by irinotecan has been demonstrated [42]. There is also evidence of the inhibitory effect of live *Streptococcus thermophilus* TH-4 on crypt fission, suggesting therapeutic utility in the prevention of disorders in mucositis induced by 5-FU [25].

For the current model, a possible explanation for the lack of efficacy of the treatment with *S. boulardii* may be the dosage, duration of treatment or inability of this

yeast to interfere in the pathogenesis caused by the drug. Mauger et al. [35] did not find beneficial effects using different species of probiotics (*Lactobacillus fermentum*, *Lactobacillus rhamnosus* GG, and *Bifidobacterium lactis* BB 12) in mucositis induced by 5-FU.

Conclusion

We conclude that the beneficial effects of probiotics differ depending on the strain. Therefore, each strain should be studied separately to demonstrate its effects. More studies with *S. boulardii* are necessary to elucidate the mechanisms involved in the interaction of this yeast with mammalian cells.

Methods

Yeast suspension

Viable *S. boulardii* cells from a lyophilized commercial preparation (Floratil, Merck S.A., Rio de Janeiro, RJ, Brazil) were used after isolation on Sabouraud dextrose agar (Difco, Sparks, MD, USA).

Animals and experimental design

Swiss male mice from self-breeding colony, weighing between 25 and 35 g, were used in this study. The animals were reared in an open animal cage, and water and standard laboratory chow were given *ad libitum*. This study was approved by the Ethics Committee for Animal Experimentation of the Universidade Federal de Minas Gerais (CETEA/UFMG) and complied with the guidelines recommended by the Institute of Laboratory Animal Resources for the care and use of laboratory animals.

The animals were divided into four groups (each group had 7 animals, data are representative of three different experiments with same n): Control, Control + Sb, Mucositis, and Mucositis + Sb. For 10 days, mice from the Control + Sb and Mucositis + Sb groups received 10^9 CFU/mL of *S. boulardii* suspension in saline by gavage, final volume 0.1 mL. The Control and Mucositis groups received the same volume of saline. Every day, the food consumption was obtained by the difference between the amount of offered chow and the residual chow. Individual amount of food ingested were calculated from media of each cage. The weight of the mice were measured every day with a semi analytical balance.

Mucositis induction with 5-FU

Ten days after treatment with *S. boulardii*, the animals of the Mucositis and Mucositis + Sb groups received an intraperitoneal injection of 300 mg/kg of 5-FU to induce mucositis. The Control and Control + Sb groups received an intraperitoneal injection of the same volume of sterile saline. For three days, the animals continued receiving saline or probiotic by gavage.

Determination of intestinal permeability

Intestinal permeability was determined by measuring radioactivity diffusion in the blood after oral administration of diethylenetriaminepenta acetic acid (DTPA) labeled with ^{99m}Tc . After 10 days of treatment, all mice received 0.1 mL of DTPA solution labeled with 18.5 MBq of ^{99m}Tc by gavage. Four hours after gavage, all animals were anesthetized, and their blood was collected and placed in appropriate tubes for radioactivity determinations [14]. Data were expressed as % dose, using the following equation: % Dose = [(CPM of blood/CPM of administered dose)] \times 100.

Histopathological analyses

Animals were euthanized, all the small intestines were collected, and rolls were made. The rolls were fixed with 4% buffered formaldehyde. The material was then embedded in paraffin, and a 4 μm section of each sample was placed on a glass slide and stained with hematoxylin and eosin (HE). The histological characteristics evaluated included the general description of the section. Morphometric analyses were used to check for inflammatory infiltration in the lamina propria, hypersecretion in the Paneth cells, hyperplasia of the goblet cells, submucosal and muscle layers, and general mucosal damage. In addition, the villi and crypts were measured. The villus height/width ratio and the villus height/crypt height ratio from intestinal epithelium were also obtained.

Intestinal secretory immunoglobulin A (sIgA)

After the mice had been euthanized, the small intestine of each mouse was removed, and the contents were withdrawn, weighed, and suspended in PBS supplemented with an anti-protease cocktail using 500 mg of intestinal contents per 2.0 mL. After centrifugation at 2,000 g for 30 min at 4°C, the supernatant was collected and kept frozen at -80°C until use. Immunoglobulin levels in the intestinal fluids were evaluated by ELISA using goat anti-mouse IgA (Sigma Chemicals Co., St. Louis, MO, USA) and horseradish peroxidase-conjugated goat anti-mouse IgA (Sigma Chemical Co.). Color was developed with o-phenylenediamine (OPD, Sigma Chemical Co.), and absorbance at 492 nm was determined with an ELISA plate reader. The concentrations of the immunoglobulin were determined using a purified mouse IgA standard (Southern Biotechnology Associates, Inc.).

Statistical analysis

All experiments were performed at least twice. Results from groups were compared using ANOVA with the Dunn test. The differences were considered statistically significant for $p < 0.05$. All analyses were performed using the program Graph Pad Prism.

Abbreviations

Da: Daltons; DTPA: Diethylenetriaminepenta acetic acid; 5-FU: 5-Fluorouracil; HE: Hematoxylin and eosin; slgA: Intestinal secretory immunoglobulin A; Sb: *Saccharomyces boulardii*; ^{99m}Tc-DTPA: ^{99m}Tc-diethylene-triaminopentaacetate.

Competing interests

All the authors declare that they have non-financial competing interests.

Authors' contributions

TU, BM, MN, NC, VN, SO, CM, FS and SV designed the study and accumulated the data. TU, BM, MN and SV analyzed and interpreted the data and drafted the manuscript. All authors read and approved the final manuscript.

Acknowledgements

The authors are grateful to the following sources for providing support: Pró-Reitoria de Pesquisa da Universidade Federal de Minas Gerais (PRPq); CNPq (Conselho Nacional para o Desenvolvimento Científico e Tecnológico); CAPES (Coordenação de Aperfeiçoamento de Pessoal de Nível Superior); FAPEMIG (Fundação de Amparo a Pesquisa de Minas Gerais).

Author details

¹Departamento de Nutrição, Escola de Enfermagem, Universidade Federal de Minas Gerais, Belo Horizonte 30130-100, Brazil. ²Núcleo de Pesquisa em Ciências Biológicas, Instituto de Ciências Exatas e Biológicas, Universidade Federal de Ouro Preto, Ouro Preto 35400-000, Brazil. ³Departamento de Análises Clínicas e Toxicológicas, Escola de Farmácia, Universidade Federal de Minas Gerais, Belo Horizonte 31270-901, Brazil. ⁴Departamento de Microbiologia, Instituto de Ciências Biológicas, Universidade Federal de Minas Gerais, Belo Horizonte 31270-901, Brazil.

Received: 16 January 2014 Accepted: 7 April 2014

Published: 11 April 2014

References

- Prisciandaro LD, Geier MS, Chua AE, Butler RN, Cummins AG, Sander GR, Howarth GS: Probiotic factors partially prevent changes to caspases 3 and 7 activation and transepithelial electrical resistance in a model of 5-fluorouracil-induced epithelial cell damage. *Support Care Cancer* 2012, **20**:3205–3210.
- Harris DJ: Cancer treatment-induced mucositis pain: strategies for assessment and management. *Ther Clin Risk Manag* 2006, **2**:251–258.
- Harris SM, Mistry P, Freathy C, Brown JL, Charlton PA: Antitumour activity of XR5944 in vitro and in vivo in combination with 5-fluorouracil and irinotecan in colon cancer cell lines. *Br J Cancer* 2005, **92**:722–728.
- Lopes NN, Plapler H, Lalla RV, Chavantes MC, Yoshimura EM, da Silva MA, Alves MT: Effects of low-level laser therapy on collagen expression and neutrophil infiltrate in 5-fluorouracil-induced oral mucositis in hamsters. *Lasers Surg Med* 2010, **42**:546–552.
- Gibson RJ, Keefe DM: Cancer chemotherapy-induced diarrhoea and constipation: mechanisms of damage and prevention strategies. *Support Care Cancer* 2006, **14**:890–900.
- Keefe DM, Gibson RJ: The combination of oral and small intestinal mucositis, pediatric and biomarkers: a particularly tricky problem! *Cancer Biol Ther* 2006, **5**:1282–1284.
- Barasch A, Peterson DE: Risk factors for ulcerative oral mucositis in cancer patients: unanswered questions. *Oral Oncol* 2003, **39**:91–100.
- Scully C, Epstein J, Sonis S: Oral mucositis: a challenging complication of radiotherapy, chemotherapy, and radiochemotherapy. Part 2: diagnosis and management of mucositis. *Head Neck* 2004, **26**:77–84.
- Fata F, Ron IG, Kemeny N, O'Reilly E, Klimstra D, Kelsen DP: 5-fluorouracil-induced small bowel toxicity in patients with colorectal carcinoma. *Cancer* 1999, **86**:1129–1134.
- Soares PM, Mota JM, Gomes AS, Oliveira RB, Assrey AM, Brito GA, Santos AA, Ribeiro RA, Souza MH: Gastrointestinal dysmotility in 5-fluorouracil-induced intestinal mucositis outlasts inflammatory process resolution. *Cancer Chemother Pharmacol* 2008, **63**:91–98.
- Gibson RJ: Gut microbiome and intestinal mucositis: a new challenge for researchers. *Cancer Biol Ther* 2009, **8**:512–513.
- Thom KA, Kleinberg M, Roghmann MC: Infection Prevention in the Cancer Center. *Clin Infect Dis* 2013, **4**:579–585.
- Stringer AM, Gibson RJ, Logan RM, Bowen JM, Yeoh AS, Hamilton J, Keefe DM: Gastrointestinal microflora and mucins may play a critical role in the development of 5-Fluorouracil-induced gastrointestinal mucositis. *Exp Biol Med (Maywood)* 2009, **234**:430–441.
- Generoso SV, Viana M, Santos R, Martins FS, Machado JA, Arantes RM, Nicolli JR, Correia MI, Cardoso VN: *Saccharomyces cerevisiae* strain UFMG 905 protects against bacterial translocation, preserves gut barrier integrity and stimulates the immune system in a murine intestinal obstruction model. *Arch Microbiol* 2010, **192**:477–484.
- Generoso SV, Viana ML, Santos RG, Arantes RM, Martins FS, Nicolli JR, Machado JA, Correia MI, Cardoso VN: Protection against increased intestinal permeability and bacterial translocation induced by intestinal obstruction in mice treated with viable and heat-killed *Saccharomyces boulardii*. *Eur J Nutr* 2011, **50**:261–269.
- FAO FAOotUNaW, World Health Organization: Guidelines For The Evaluation Of Probiotics In Food, Food And Agriculture Organization Of The United Nations & World Health Organization Working Group Report. In *Book Guidelines For The Evaluation Of Probiotics In Food, Food And Agriculture Organization Of The United Nations & World Health Organization Working Group Report (Editor Ed. ^Eds.)*. City: FAO/WHO; 2002.
- McFarland LV: Meta-analysis of probiotics for the prevention of antibiotic associated diarrhea and the treatment of *Clostridium difficile* disease. *Am J Gastroenterol* 2006, **101**:812–822.
- Liong MT: Safety of probiotics: translocation and infection. *Nutr Rev* 2008, **66**:192–202.
- Elmer GW, McFarland LV: Biotherapeutic agents in the treatment of infectious diarrhea. *Gastroenterol Clin North Am* 2001, **30**:837–854.
- D'Souza AL, Rajkumar C, Cooke J, Bulpitt CJ: Probiotics in prevention of antibiotic associated diarrhoea: meta-analysis. *BMJ* 2002, **324**:1361.
- Czerucka D, Rampal P: Experimental effects of *Saccharomyces boulardii* on diarrheal pathogens. *Microbes Infect* 2002, **4**:733–739.
- Buts JP, De Keyser N: Effects of *Saccharomyces boulardii* on intestinal mucosa. *Dig Dis Sci* 2006, **51**:1485–1492.
- Prisciandaro LD, Geier MS, Butler RN, Cummins AG, Howarth GS: Probiotic factors partially improve parameters of 5-fluorouracil-induced intestinal mucositis in rats. *Cancer Biol Ther* 2011, **11**:671–677.
- Tooley KL, Howarth GS, Lynn KA, Lawrence A, Butler RN: Oral ingestion of *Streptococcus thermophilus* does not affect mucositis severity or tumor progression in the tumor-bearing rat. *Cancer Biol Ther* 2011, **12**:131–138.
- Whitford EJ, Cummins AG, Butler RN, Prisciandaro LD, Fauser JK, Yazbeck R, Lawrence A, Cheah KY, Wright TH, Lynn KA, Howarth GS: Effects of *Streptococcus thermophilus* TH-4 on intestinal mucositis induced by the chemotherapeutic agent, 5-Fluorouracil (5-FU). *Cancer Biol Ther* 2009, **8**:505–511.
- Jolivet J, Dayan A, Beauchemin M, Chahla D, Mamo A, Bertrand R: Biochemical and Molecular Studies of Human Methenyltetrahydrofolate Synthetase. *Oncologist* 1996, **1**:248–254.
- Longley DB, Harkin DP, Johnston PG: 5-Fluorouracil: mechanisms of action and clinical strategies. *Nat Rev Cancer* 2003, **3**:330–338.
- Longley DB, Latif T, Boyer J, Allen WL, Maxwell PJ, Johnston PG: The interaction of thymidylate synthase expression with p53-regulated signaling pathways in tumor cells. *Semin Oncol* 2003, **30**:3–9.
- Sonis ST, Fey EG: Oral complications of cancer therapy. *Oncology (Williston Park)* 2002, **16**:680–686. discussion 686, 691–682, 695.
- Howarth GS, Wang H: Role of endogenous microbiota, probiotics and their biological products in human health. *Nutrients* 2013, **5**:58–81.
- Li X, Slayton WB: Molecular mechanisms of platelet and stem cell rebound after 5-fluorouracil treatment. *Exp Hematol* 2013, **7**:635–645.e3.
- dos Santos R, Viana ML, Generoso SV, Arantes RE, Davissou Correa MI, Cardoso VN: Glutamine supplementation decreases intestinal permeability and preserves gut mucosa integrity in an experimental mouse model. *JPEN J Parenter Enteral Nutr* 2010, **34**:408–413.
- Katouzian F, Sblattero D, Not T, Tommasini A, Giusto E, Meiacco D, Stebel M, Marzari R, Fasano A, Ventura A: Dual sugar gut-permeability testing on blood drop in animal models. *Clin Chim Acta* 2005, **352**:191–197.
- Sun Z, Wang X, Andersson R: Role of intestinal permeability in monitoring mucosal barrier function. History, methodology, and significance of pathophysiology. *Dig Surg* 1998, **15**:386–397.
- Mauger CA, Butler RN, Geier MS, Tooley KL, Howarth GS: Probiotic effects on 5-fluorouracil-induced mucositis assessed by the sucrose breath test in rats. *Dig Dis Sci* 2007, **52**:612–619.

36. Qamar A, Aboudola S, Warny M, Michetti P, Pothoulakis C, LaMont JT, Kelly CP: **Saccharomyces boulardii stimulates intestinal immunoglobulin A immune response to Clostridium difficile toxin A in mice.** *Infect Immun* 2001, **69**:2762–2765.
37. Tsuboi I, Hirabayashi Y, Harada T, Koshinaga M, Kawamata T, Kanno J, Inoue T, Aizawa S: **Role of hematopoietic microenvironment in prolonged impairment of B cell regeneration in age-related stromal-cell-impaired SAMP1 mouse: effects of a single dose of 5-fluorouracil.** *J Appl Toxicol* 2008, **28**:797–805.
38. Vetvicka V, Kincade PW, Witte PL: **Effects of 5-fluorouracil on B lymphocyte lineage cells.** *J Immunol* 1986, **137**:2405–2410.
39. Thomas S, Metzke D, Schmitz J, Dorffel Y, Baumgart DC: **Anti-inflammatory effects of Saccharomyces boulardii mediated by myeloid dendritic cells from patients with Crohn's disease and ulcerative colitis.** *Am J Physiol Gastrointest Liver Physiol* 2011, **301**:G1083–1092.
40. Martins FS, Vieira AT, Elian SD, Arantes RM, Tiago FC, Sousa LP, Araujo HR, Pimenta PF, Bonjardim CA, Nicoli JR, Teixeira MM: **Inhibition of tissue inflammation and bacterial translocation as one of the protective mechanisms of Saccharomyces boulardii against Salmonella infection in mice.** *Microbes Infect* 2013, **15**:270–279.
41. Thomas S, Przesdzing I, Metzke D, Schmitz J, Radbruch A, Baumgart DC: **Saccharomyces boulardii inhibits lipopolysaccharide-induced activation of human dendritic cells and T cell proliferation.** *Clin Exp Immunol* 2009, **156**:78–87.
42. Sezer A, Usta U, Cicin I: **The effect of Saccharomyces boulardii on reducing irinotecan-induced intestinal mucositis and diarrhea.** *Med Oncol* 2009, **26**:350–357.

doi:10.1186/1477-5751-13-6

Cite this article as: Maioli et al.: Pretreatment with *Saccharomyces boulardii* does not prevent the experimental mucositis in Swiss mice. *Journal of Negative Results in BioMedicine* 2014 **13**:6.

Submit your next manuscript to BioMed Central and take full advantage of:

- Convenient online submission
- Thorough peer review
- No space constraints or color figure charges
- Immediate publication on acceptance
- Inclusion in PubMed, CAS, Scopus and Google Scholar
- Research which is freely available for redistribution

Submit your manuscript at
www.biomedcentral.com/submit

