

Case Report

Open Access

Single ventricle, bicuspid aorta and interatrial wall aneurysm as a rare complex adult congenital heart disease: a case reportBlerim Berisha*¹, Xhevdet Krasniqi¹, Agim Thaqi¹, Masar Gashi² and Dardan Koçinaj¹

Address: ¹Cardiology Department, Internal Clinic, University Clinical Center of Kosova, 10000 Prishtina, Republic of Kosova and ²Coronary Care Unit, Internal Clinic, University Clinical Center of Kosova, 10000 Prishtina, Republic of Kosova

Email: Blerim Berisha* - drblerberisha@yahoo.com; Xhevdet Krasniqi - xhevdeti_16@hotmail.com; Agim Thaqi - agtha33@hotmail.com; Masar Gashi - masargk@yahoo.com; Dardan Koçinaj - dall_k@yahoo.com

* Corresponding author

Published: 31 January 2009

Received: 3 September 2008

Cases Journal 2009, 2:109 doi:10.1186/1757-1626-2-109

Accepted: 31 January 2009

This article is available from: <http://www.casesjournal.com/content/2/1/109>

© 2009 Berisha et al; licensee BioMed Central Ltd.

This is an Open Access article distributed under the terms of the Creative Commons Attribution License (<http://creativecommons.org/licenses/by/2.0>), which permits unrestricted use, distribution, and reproduction in any medium, provided the original work is properly cited.

Abstract

Background: Single ventricle, bicuspid aortic valve and interatrial wall aneurysm in adulthood are a rare and unique case in medical literature. This presented case with congenital heart disease has never been treated surgically and clinical consequences seriously presented in adulthood.

Case presentation: A 27 year old man with complex congenital heart disease presented. At the age of six, the single ventricle was ultrasonographically diagnosed, but at age 27 clinical consequences started to be seriously present. We explored his history, clinical course, physical examination, laboratory findings, medical treatments and actual patient condition.

Conclusion: The possibilities for surgical evaluation are presented.

Case presentation

The 27 year old man presented in our hospital with dyspnea, fatigue, dizziness, palpitations and central cyanosis with following personal history. He is the sixth child from six normal pregnancies. His family history was negative for congenital defects. After birth, a holosystolic murmur was heard along the left side of sternum and the diagnosis of Vitium cordis congenita was given based on physical examination, chest radiographs, and electrocardiogram in pediatric cardiology centre in Belgrade. Cardiac catheterization was proposed in that time. As a child, the patient had normal growth and mental development. During that time he had marked cyanosis right after a long physical activity. At the age of six he was revisited at the same Institute and they proposed to do the cardiac ultrasonography back in Kosovo. The cardiac ultrasonographic result at

that time was the single ventricle. Urgent catheterization and adequate surgical treatment was considered however, not performed.

The patient condition was stable with marked cyanosis just after a long physical activity until a few months ago. In our hospital he presented complaints of dyspnea, fatigue, dizziness, palpitations, and central cyanosis. In physical examination systolic murmur, tachycardia 120/min and pulmonary congestion were evident. An electrocardiogram indicated sinus tachycardia of 120/min, right axis deviation, high QRS voltage ST segment depression in inferior leads. Chest X ray signified cardiomegaly and pulmonary congestion. Transthoracic echocardiography was performed: a single ventricle, bicuspid aortic valve and aneurismatic wall of interatrial septum were seen. (Figure

1. and 2.). The transventricle diastolic diameter was 101 mm, low ejection fraction, mitral regurgitation gr. I, aortal regurgitation gr. I-II, and tricuspidal regurgitation gr. III with PSAP = 90 mmHg. Transcutaneous oxygen saturation was 80–89%. Abdominal echosonography signify considered liquid in Morrison recess. The important laboratory findings were hyperviscosity and erythrocytosis.

He was treated with cardiac glucozides, carvedilol, diuretics, and anticoagulants. He was discharged at stable condition with recommendation for cardiac surgery evaluation abroad since in our country it is not established yet. He couldn't get proper financial support to resolve this medical condition.

Discussion

Anatomically, single ventricle is as a heart that is missing the smooth inflow region of an either ventricle. The atrio-ventricular connection in single ventricle is a double inlet or common inlet. In USA single ventricle occurs in approximately 5 of every 100.000 live births. The embryology of single ventricle is still unknown [1]. Single ventricles may be classified based on the ventricular morphology as left ventricular type (Type A:75%), right ventricular type (Type B:20%) or indeterminate type (Type C:10–14%). In type A, transpositions of great vessels and outflow obstruction in most of cases are present. Type B is usually present with each great vessel arising from an infundibulum. In type C, aorta is usually anteriorly situated [2].

Clinical manifestations such as dyspnea, tachycardia, cyanosis and progressive heart failure are usually present after birth. Survival into late adulthood depend on presence or



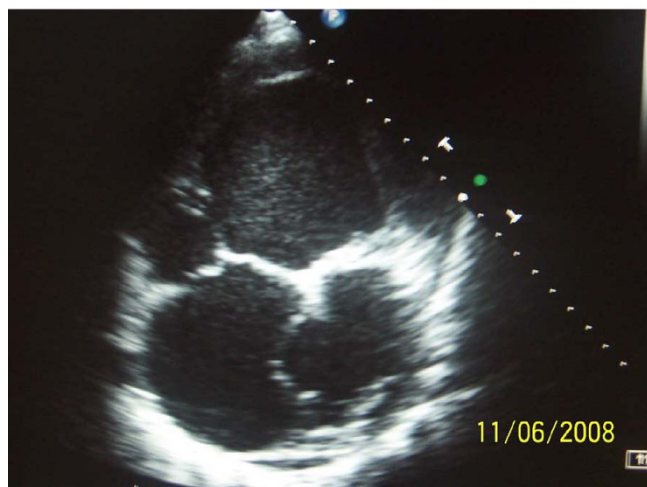

Figure 1
Apical four chamber view, single ventricle interatrial aneurysm.



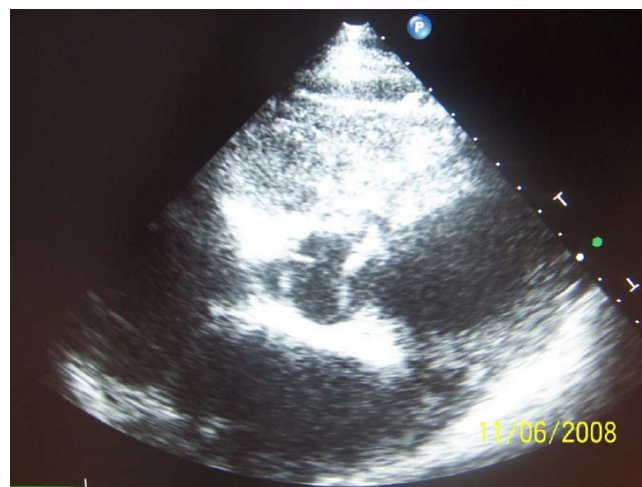

Figure 2
Short axis parasternal view, bicuspid aortic valve.

absence of an obstruction to the pulmonary blood flow and the pulmonary vascular resistance. In patients without pulmonary stenosis, pulmonary blood flow depends on pulmonary vascular resistance (R_p). If R_p is low, patients experience severe cardiac failure leading to death in infancy. If the patient had a Eisenmenger reaction and R_p is high, survival into adulthood is possible [3].

Optimal diastolic function is also necessary to deal with volume changes during exercise. Therefore, morphology and function of the ventricle and atrioventricular valves also are important.

Another important issue is obstruction to aortic flow. This occurs at the level of the aortic valve leading to low systemic output, hyperperfusion of the lungs and finally cardiac death.

The diagnosis may be defined by echocardiography, cardiac catheterization and cardiac magnetic resonance. Treatment in most of cases is surgical but carries a significant surgical mortality rate. These surgical treatments include shunt such as Blalock-Taussig (B-T) or Glen, placing a band on the pulmonary artery or the Fontan operation. About 65%–75% of patients without surgical corrections die during the first year of their life [4]. In this case aneurysmatic septal wall has been associated with interventricular defect. The aneurism of the interatrial septum may be in association with other congenital malformations as a foramen ovale, atrial septal defects and ventricular septal defects. Several autopsy series have reported a prevalence of 2–4% for atrial septal aneurysm (ASA). Studies performed with transesophageal echocardiography (TEE) revealed similar findings [5]. Next congenital abnormality in this case is a bicuspid aortic valve.

Anatomically valve leaflet orientation can vary. Antero-posterior orientation of the commissures occurs in approximately 50–60% of cases, and horizontal orientation of the commissures is observed in 30–45% of cases [6]. Bicuspid aortic valve is the most common congenital cardiovascular anomaly, may be present in up to 1–2% of population and it may have an autosomal dominant inheritance [6,7]. Most of cases of bicuspid aortic valve are sporadic, but sometimes it may be present together with any congenital syndromes (Williams syndrome, Turner syndrome and Erdheim cystic medial necrosis) [6]. Patient with mild to moderate valve dysfunction and normal left ventricular dimensions and functions should be monitored by echocardiography at regular intervals. Aortic valve replacement is indicated for severe valve dysfunction [8].

We presented a very rare case, with single ventricle type B, bicuspid aortic valve with antero-posterior orientation of the comisures and aneurismatic interatrial wall which has never been treated surgically and clinical consequences are seriously presented at age 27. This case is unique in medical literature. In this patient also pulmonary hypertension is present. Patients with true Eisenmenger syndrome are considered inoperable [9].

In some opinions these patients should be followed and treated conservatively [9,3].

Heart and lung transplantation is probably the only treatment option available however, with considerable morbidity and mortality in this age group therefore, it should be avoided [3].

Consent

Written informed consent was obtained from the patient for publication of this case report and accompanying images. A copy of the written consent is available for review by the Editor-in-Chief of this journal.

Competing interests

The authors declare that they have no competing interests.

Authors' contributions

BB analyzed and interpreted the patient data and was a major contributor in writing the manuscript. XK analyzed and interpreted the patient data and contributed in writing the manuscript. AT analyzed and interpreted the patient data. MG analyzed the data and contributed in writing the manuscript. DK performed the echocardiography examination. All authors read and approved the final manuscript.

References

1. Alvin C: **Single ventricle: Personal communication.** 2007.
2. Vijaya M: **Single ventricle with Mitral and Aortic atresia: Bahrain Medical Bulletin.** 2004, **26(2):**.
3. Hager A, Kaemmerer H, Eicken A, Fratz S, Hess J: **Long term survival of patients with univentricular heart not treated surgically.** *J Thorac Cardiovasc Surg* 2002, **123**:1214-7.
4. Sammanek M, Voriskova M: **Congenital heart disease among 815,569 children born between 1980 and 1990 and their 15 year survival: a prospective Bohemia survival study.** *Pediatr Cardiol* 1999, **20(6)**:411-7.
5. Cianciulli TF, Chejtman D, Lipshitz SB, Saccheri MC, Dethinne SL, Prezioso HA: **Atrial septal aneurysm and spontaneous echo contrast: An association with higher embolic risk?** *European Journal of Echocardiography* 2006, **7(3)**:243-6.
6. Edward B: **Aortic Valve, Bicuspid: Personal communication.** 2006.
7. Warnes CA: **Bicuspid aortic valve and coarctation two villains part of a diffuse problem.** *Heart* 2003, **89**:965-6.
8. Fedak PW, Verma S, David TE, Leask RL, Weisel RD, Butany J: **Clinical and Pathophysiological Implications of a Bicuspid Aortic Valve.** *Circulation* 2002, **106(8)**:900-4.
9. Jef Myers J: **Pulmonary Hypertension, Eisenmenger Syndrome: Personal communication.** 2007.

Publish with **BioMed Central** and every scientist can read your work free of charge

"BioMed Central will be the most significant development for disseminating the results of biomedical research in our lifetime."

Sir Paul Nurse, Cancer Research UK

Your research papers will be:

- available free of charge to the entire biomedical community
- peer reviewed and published immediately upon acceptance
- cited in PubMed and archived on PubMed Central
- yours — you keep the copyright

Submit your manuscript here:
http://www.biomedcentral.com/info/publishing_adv.asp

