

## REVIEW

## Open Access

# Distinct genetic alterations in small cell carcinoma from different anatomic sites

Xiaoyong Zheng<sup>1</sup>, Delong Liu<sup>2\*</sup>, John T Fallon<sup>1</sup> and Minghao Zhong<sup>1\*</sup>

## Abstract

Small cell carcinoma (SmCC) is a distinct clinicopathological entity first described in the lung. It represents approximately 15% of all bronchogenic carcinoma. Extrapulmonary small cell carcinoma (EPsmCC) morphologically indistinguishable from small cell lung cancer (SCLC) was first reported in 1930. Since its first description, EPsmCC has been reported in virtually all anatomical sites, including: gynecologic organs (ovary and cervix); genitourinary organs (urinary bladder and prostate); the gastrointestinal tract (esophagus); skin (Merkel cell carcinoma) and head and neck region. Regardless of the anatomic sites, all SmCCs have similar, if not identical, histo-pathology features and immunohistochemical profile. SmCC is one of the most aggressive malignancies. The molecular mechanisms underlying its development and progression remain poorly understood. Herein, we reviewed the literature in SmCC in respect to its site of occurrence, clinical features, immunohistochemical characteristics. SmCCs have heterogeneous molecular mutations. Distinct genetic alterations associated with SmCC from different body sites were reviewed. Some genetic alterations such as *RB1*, *TP53* are commonly seen in different origins of SmCC. Other genes with site specificity were also summarized, such as bladder SmCC with *TERT* promoter mutations; prostate SmCC with *ERG* translocations; ovarian SmCC with *SMARCA4* mutations; Merkel cell carcinoma (skin) and cervical SmCC with Merkel cell polyomavirus (MCV or MCPyV) and human papillomavirus (HPV). Further studies are needed to employ a genetically oriented approach for the diagnosis and therapy of SmCC.

## Introduction

Small-cell carcinoma ("oat-cell carcinoma") is a type of highly malignant cancer that commonly arises in the lung. Uncommonly, small-cell carcinoma arising from outside of the lungs and pleura is referred to as extrapulmonary small-cell carcinoma (EPsmCC). The diagnosis of SmCC is primarily based on path-histologic criteria: sheets, ribbons, clusters, rosettes or peripheral palisading of small to medium sized (2-4x neutrophils) round/oval cells with minimal cytoplasm, salt and pepper chromatin without prominent clumps, hyperchromatic, indistinct nucleoli, nuclear molding, smudging, frequent mitotic figures (Figure 1A). In addition, SmCC cells show neuroendocrine differentiation and are positive for neuroendocrine tissue markers: chromogranin and synaptophysin (Figure 1B and C). The clinical behavior of SmCC from different anatomic sites are quite similar. SmCC cells usually metastasize very early, respond dramatically to

chemotherapy (CT) and radiation therapy (RT) [1]. Patients usually have a very poor prognosis and short survival time despite treatment. Treatment of SmCC of lung and EPsmCC is similar. However, recent evidence at molecular and genetic levels suggests that SmCC from different anatomic sites may have distinct genetic biomarkers and is a heterogeneous group of diseases. This conceptual change is critical for better understanding of these aggressive malignancies and may lead to a genetically oriented approach for the diagnosis and targeted therapy of SmCC.

## I. Small-cell lung cancer

Small-cell lung cancer (SCLC), representing 15% of all bronchogenic carcinoma cases, is a distinct subtype associated with a typical clinical picture of early metastasis. Chemotherapy alone or combined with radiation, but not surgery, is the usual treatment of choice for small cell lung cancer. On this regimen, a large percentage of patients experiences remission. The 5-year survival for small cell lung cancer (6%) is however much lower than that for non-small cell lung cancer (NSCLC) (18%). One

\* Correspondence: [zhongm@wcmc.com](mailto:zhongm@wcmc.com); [delong\\_liu@nymc.edu](mailto:delong_liu@nymc.edu)<sup>1</sup>Department of Pathology, Westchester Medical Center/New York Medical College, Valhalla, NY, USA<sup>2</sup>Henan Tumor Hospital, Zhengzhou University, Zhengzhou, China



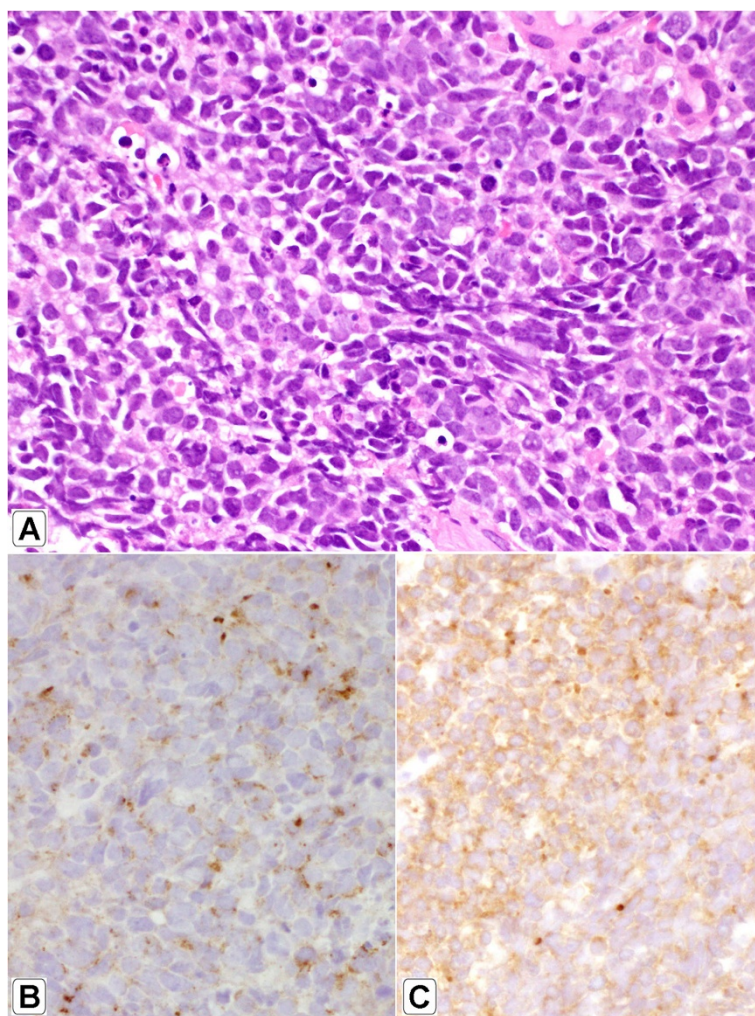

**Figure 1 Morphology of small cell carcinoma.** H&E staining x400 (A); Immunohistochemistry of chromogranin (B) and synaptophysin (C).

major reason is that targeted therapy has been widely used for NSCLC treatment, and mutation analysis is routinely done now for EGFR, KRAS, or ALK. More and more novel agents for targeted therapy of NSCLC are being developed [2-4].

As for SmCC, several tumor suppressor genes are inactivated, including *TP53* (80–90% of cases, [5]) *RBI* (60–90% of cases [6,7]) and *PTEN* (13% of cases [8]). In mice, SCLC is initiated by deletion of two tumor suppressor genes (*RBI* and *TP53*). Deletion of these two genes produces a model that recapitulates the clinical features of human SCLC. Infrequent activating mutations have also been found in *PIK3CA*, *EGFR* and *KRAS* (all 10% or lower). In addition, *MYC* is amplified in 20% of cases [9]. Mean levels of total PARP1 (a DNA repair protein and E2F1 co-activator) were higher in SCLC cell lines than in NSCLC cell lines, and SCLC growth was inhibited by PARP1 and EZH2 knockdown [10].

## II. Small cell carcinoma of genitourinary tract

The genitourinary tract is the most common extrapulmonary site for EP SmCC, with approximately 900 new cases diagnosed every year in the United States [11]. The most common sites for SmCC of the genitourinary tract are the urinary bladder and prostate; however, it is still very rare, accounting for only 0.7% and 0.5% of all bladder and prostate cancer, respectively. SmCC of the genitourinary tract is an aggressive cancer, with a poor prognosis overall. Although there is no standard of care, patients are treated using a multimodality approach analogous to those used in the treatment of small-cell lung cancer [12].

1. Renal SmCC is an extremely rare malignancy and accounts for less than 1% of all renal tumors. Although renal SmCC shares similar morphological and immunohistochemical features with SmCC of other organs, renal SmCC often (60-70%) coexists

with conventional urothelial carcinoma, suggesting a potential association between SmCC and urothelial carcinoma in the kidney [13,14]. Renal SmCC affects patients of various ages and appears to be more common in men (male–female ratio = 2:1) [14]. Its clinical presentations are similar to those of renal cell carcinoma or urothelial carcinoma, and it is histologically and immunohistochemically indistinguishable from its pulmonary or other EPsmCC counterparts. Most patients present at an advanced stage with widespread metastases and a dismal prognosis despite multimodal therapy. However, if the disease is found and treated early, long-term survival may be possible for patients with an organ-confined tumor [13].

## 2. Small cell carcinoma of the urinary bladder

SmCC of urinary bladder is a malignant neuroendocrine neoplasm derived from the urothelium which histologically mimics its pulmonary counterpart. A recent analysis from the Surveillance, Epidemiology, and End Results of the SmCC of the urinary bladder database indicated a significant rise in the incidence of the SmCC of the urinary bladder in the United States from 0.05 to 0.14 cases per 100,000 people between 1991 and 2005 [15]. This is likely due to increase in the U.S. population's age. Similar to other bladder cancers, risk factors for SmCC of urinary bladder include smoking, male sex (male–female ratio of 3:1), and advanced age. The average age of incidence was found to be  $71.7 \pm 11.2$  years, with a median age of 73 years [15]. Caucasians were most commonly affected, with a white–nonwhite ratio of 10:1. More than 60% of the SmCC of the lung has metastatic disease at the time of diagnosis. Similar rates have been shown in SmCC of the urinary bladder [11]. Chemotherapy is the mainstay of treatment, with proven survival benefit [16].

One study of immunohistochemical (IHC) stains in SmCC of urinary bladder has shown that nuclear GATA3 expression was encountered in 7 bladder (7/22, 32%), 2 lung (2/15, 13%), and 0 (0/33, 0%) prostate SmCC [17]. TTF-1 expression in SmCC of urinary bladder was found in 40% of the tumors in 2 studies, demonstrating that TTF1 can be expressed in EPsmCC [18,19]. SmCC of urinary bladder are also stained positive with the epithelial markers: CAM 5.2, CK7, and EMA in 59%, 41%, and 77.7% of the cases, respectively. This supports the urothelial origin of SmCC of urinary bladder [18,20]. Distinguishing SmCC of the prostate and from that of the bladder can be very challenging, if even possible, because of low positivity of GATA3 in SmCC of the bladder and low positivity of PSA and other prostatic markers, such as P501S, in SmCC of the prostate [21,22].

*TERT* promoter mutations, originally discovered in ~70% of melanomas, have also been found to be the most common form of genetic mutations in urothelial carcinomas. Interestingly, these mutations have very low incidence in other prevalent carcinomas: lung, prostate and colon cancers. Multiple studies [23–25], including our unpublished results, demonstrated that up to 70–80% of urothelial carcinoma carries the *TERT* promoter mutations irrespective of grade, stage or location. Our recent study [10] showed that 100% (10 cases) of SmCC of the urinary bladder carry *TERT* promoter mutation C228T, yet none of SmCC from all other origins including prostate, lung, cervix, esophagus, and skin (Merkel cell carcinoma) contain the *TERT* promoter mutations. This study indicated that the *TERT* promoter mutation may be a biomarker to distinguish SmCC of the urinary bladder from SmCC of other origins.

## 3. Small cell carcinoma of the prostate

SmCC of the prostate was first described by Wenk et al. [26] more than 30 years ago. Since then, it has been reported to occur in 0.5–2% of men with prostate cancer, although autopsy studies of men who have died of castration-resistant prostate cancer have reported the presence of SmCC in up to 10–20% of cases [27,28]. Neuroendocrine markers such as chromogranin A and synaptophysin are expressed in nearly all cases of conventional prostatic adenocarcinoma, with the proportion of cells that stain positive for these markers increasing during castration [29]. In 24% and 35% of cases, p63 and high-molecular-weight cytokeratin were noted to be positive, which are typically negative in prostatic adenocarcinoma [21]. Studies have demonstrated thyroid transcription factor 1 (TTF-1) expression in over 50% of SmCC of the prostate, limiting its utility in distinguishing primary SmCC of the prostate from metastatic SmCC of the lung [22]. PSA and other prostatic markers, such as P501S, are only positive in about 17–25% cases, often focally [21,22]. These results demonstrated that IHC stains have very limited value to discriminate SmCC of prostate from SCLC.

Interestingly, both conventional prostatic adenocarcinoma and SmCC of prostate share *ERG* gene rearrangement which is absent in SmCC from other body sites. This rearrangement occurs between an androgen-regulated gene, *TMPRSS2* (21q22.3) and an *ETS* transcription factor family member, most commonly *ERG* (21q22.2), resulting in a gene fusion product, *TMPRSS2–ERG* gene fusions. This result not only indicates a common clonal origin between conventional prostatic adenocarcinoma and SmCC of prostate, but also implies the clinical use of *ERG* gene rearrangement as a biomarker to confirm a prostatic origin for SmCC [30,31].



### III. Small cell carcinoma of gynecologic tract

The SmCC of gynecologic tract is one of the common EPSmCCs, representing up to 2% of all gynecologic malignancies [32,33]. Reported gynecologic sites include the cervix, endometrium, ovary, fallopian tube, vagina and vulva.

#### 1. Small cell carcinoma of the uterine cervix (SmCCC)

The uterine cervix is the most common gynecologic tract site involved with EPSmCCs. However, SmCCC is a very rare disease, representing only 1% to 3% of all uterine cervical cancers. SmCCC often coexists with conventional squamous cell carcinoma or adenocarcinoma. Depending on the series analyzed and the selection criteria employed, between 11% and 64% of SmCCC cases present admixed histology [34,35]. Immunohistochemical studies have further revealed that the majority of cases show diffuse nuclear and cytoplasmic p16 positivity [36,37].

The critical role of human papillomaviruses (HPV) in the carcinogenesis of conventional cervical cancer is well established. The prevalence of the different high-risk HPV types in SmCCC has been preliminarily established and reported to range from 50% to 100% [38,39]. It has been found that unlike in squamous cell carcinoma of the cervix, HPV 18 may be the most prevalent type of SmCCC [37,40]. Given this evidence, SmCCC, like other types of cervical cancer, seems to be associated with high-risk HPV infection. For the purpose of differential diagnosis, HPV is specific for SmCC of cervical origin other than ovary or lung, but p16 immunohistochemistry is not useful for this purpose [36].

#### 2. Small-cell carcinoma of the ovary

Small-cell ovarian carcinoma is divided into two categories: pulmonary type (SCCOPT) and hypercalcemic type (SCCOHT). The cellular features and neuroendocrine markers of the pulmonary type resemble small-cell carcinoma of the lung, whereas the immunohistochemical markers and microscopic and ultrastructural examination of SCCOHT do not [41]. Both of these tumors are uncommon, but SCCOPT is extremely rare with only approximately 20 cases reported in the English literatures.

#### SCCOPT

The mean age of diagnosis of patients with SCCOPT is 51 years (22-85 years) [42]. Bilateral disease is present in about half of the cases and all cases lack hypercalcemia [42]. TTF-1 was found to be diffusely positive in one case but absent in another case [36]. The diagnosis of CSCOPT is exclusion of metastasis of SmCC from other locations, in particular lung. One report showed that

malignant transformation of ovarian mature cystic teratoma with a predominant pulmonary type small cell carcinoma component, is CDX2 positive [43].

#### SCCOHT

SCCOHT represents less than 1% of all ovarian cancer diagnoses, with fewer than 300 cases reported in the literature thus far [44,45]. The mean age of diagnosis is 23 years, and the majority of affected women present with early-stage disease. Nonetheless, most patients relapse and die within 2 years of diagnosis, regardless of tumor stage, with a long-term survival rate of only 33%, even when disease is confined to the ovary at diagnosis. The tumor appears nearly almost unilaterally, mostly affecting the right ovary [44,46].

Recently 3 independent studies reported that SCCOHT is a monogenic disease caused by mutations in the *SMARCA4* gene. Whole-exome sequencing on DNA obtained from 24 familial or sporadic cases of SCCOHT revealed that 22 of the 24 cases analyzed were due to *SMARCA4* mutations; and Immunohistochemical analysis of these cases and additional familial and non-familial cases showed loss of *SMARCA4* (BRG1) protein in 38 of 40 tumors [47]. Furthermore, the researchers suggest that SCCOHT tumors are essentially malignant rhabdoid tumors of the ovary, "they are not always comprised of small cells, are not carcinomas, and only two thirds have hypercalcemia". It is, therefore, possible that chemotherapeutic regimens used to treat rhabdoid tumors might help improve the outcome of this disease. Ramos et al. [48] reported that germline and somatic inactivating mutations in the SWI/SNF chromatin-remodeling gene *SMARCA4* in 75% (9/12) of SCCOHT cases in addition to *SMARCA4* protein loss in 82% (14/17) of SCCOHT tumors but in only 0.4% (2/485) of other primary ovarian tumors. Witkowski et al also reported similar results. These new pieces of evidence demonstrated that alterations in *SMARCA4*, the major cause of SCCOHT, could lead to improvements in genetic counseling and new treatment approaches [46].

### IV. Merkel cell carcinoma (MCC)

MCC is a rare neuroendocrine tumor of the skin with rising incidence and an aggressive behavior. The annual incidence of MCC is 0.6 per 100,000 persons and is increasing (approximately 1,600 new cases per year in the US) [49]. Histologically, MCC shares numerous features with SmCC. Immunohistochemically, MCC stains positive for synaptophysin and chromogranin [50]. cytokeratin CK-20 is positive in 89–100% of Merkel cell tumors with a punctate pattern and may be used to distinguish MCC from other tumor types. However, 33% of small cell lung cancers (SCLCs) and 3–4% of EPSmCCs also stain positively for CK20 [51].

Merkel cell polyomavirus (MCV), a new human polyomavirus, is clonally integrated in 70–80% of Merkel cell carcinoma (MCC) tumors. MCV is part of the normal, healthy skin flora but causes cancer after viral genome mutations eliminate its replication capacity. While similar to known polyomaviruses, MCV oncogenes act in new ways, such as activation of the survivin oncoprotein and PP2A-independent targeting of cap-dependent translation [52,53]. Survivin inhibition improves survival of mice bearing human MCC xenografts [54].

## V. The origin of small cell carcinoma

The identification of the cell type(s) from which small cell carcinoma originates is critical in the development of methods for early diagnosis and treatment.

### 1. The cell of origin for small cell lung cancer

The usage of cell type-restricted Adeno-Cre vectors to distinct cell populations in the lung of adult mouse showed that loss of *TP53* and *RB1* can efficiently transform neuroendocrine and Surfactant Protein C (SPC)-expressing cells to SCLC, albeit SPC-expressing cells at a lesser efficiency. In contrast, Clara cells were largely resistant to transformation. These results indicate that although neuroendocrine cells serve as the predominant cell of origin for SCLC, a subset of SPC-expressing cells may also be endowed with this ability [55,56].

### 2. The cell of origin for EPSCCs

The origin of EPSCCs is controversial. It was assumed that these neoplasms arise from neuroendocrine cells in the Amine Precursor Uptake and Decarboxylation (APUD) system [57,58]. To date, however, it is thought that the origin of EPSCCs is either a totipotent stem cell capable of differentiating into a variety of cell types, or that elements of SmCC arise as a late-stage phenomenon in the genetic progression of carcinomas [57]. The presence of mixed carcinomas may have implications for the origin of EPSCC, which may arise from multipotent stem cells that retain the ability to differentiate into various tissue types. Evidence for this hypothesis comes from an identical pattern of allelic loss in SmCC of urinary bladder mixed with urothelial carcinoma (UC) [59]. For bladder localizations, a malignant transformation of the neuroendocrine cells physiologically located in the urothelium has been proposed [60]. Molecular genetic studies have also suggested a common clonal origin for the coexisting bladder SmCC and conventional UC [59,61]. X chromosomal inactivation analysis [59] in females illustrated the same nonrandom inactivation in both SmCC of the urinary bladder and UC. Identical point mutations of *TP53* were found in invasive bladder SmCC and coexisting UC in situ; additionally, no loss of heterozygosity of 9 microsatellite markers and *TP53* was found in either component. This study provided evidence for the

**Table 1 Gene mutations in small cell carcinoma**

Location	Genes	Small cell carcinoma	Non-small cell carcinoma	Notes
Lung	<i>TP53</i> mutation	80–90% [5]	40–60%	
	<i>RB1</i> mutation	60–90% [71]	15–30%	
	<i>PTEN</i> mutation	60–90% of cases [8]	40%	
	PARP1 high expression	2.6 fold higher than non-Small cell carcinoma [10]		PARP-1 inhibitors as anti-cancers
Urinary bladder	<i>TERT</i> promoter mutation	100%	60–70%	Not see in SmCC from prostate, lung, ovary, or esophagus [10]
	<i>TP53</i>	overexpression 54% p53 negative staining 46% [72]	<i>TP53</i> mutations 14% 30%	
Prostate	<i>ERG</i> gene rearrangements ( <i>TMPRSS2-ERG</i> gene fusions)	45% [30,31]	40–60% [63]	True prostate cancer specific biomarkers: PCA3 and <i>TMPRSS2:ERG</i> gene fusion [73]
	<i>RB1</i> loss	90% [68]	34% of primary 74% of met [14]	Loss of <i>RB1</i> function late in prostate cancer, early in other common cancers
	<i>RAS/RAF</i>	No report	43% of primary, 90% of met [14]	
	<i>PTEN</i>	63%[68]	4% of primary, 58% of met [14]	
SCCOHT	<i>SMARCA4</i> mutations	75–100% [46–48]	Very rare in other tumor [46–48]	Characteristic mutation in SCCOHT
Merkel cell carcinoma	MCV clonally integrated	80–97% [52–54]	8–16% of other tumor [52–54]	Characteristic integration in MCC

development of bladder SmCC out of bladder UC in situ [61].

Other theories of histogenesis include metaplasia from other high-grade malignancies. Neuroendocrine (NE) cells are detected by IHC in some in-situ cervical adenocarcinomas, and these may be the origin of cervical NE carcinomas [62]. Further support for this theory comes from a study where identical loci with loss of heterozygosity were demonstrated in mixed adenocarcinoma and EPsmCC of the appendix, and an additional locus was found in the EPsmCC component [63]. Similarly, additional loci with loss of heterozygosity were noted in breast EPsmCC compared with adjacent ductal carcinoma in situ.

There is a high concordance rate of *ERG* rearrangement between the SmCC of prostate and prostatic acinar components in a given patient; however, the absence of *ERG* rearrangement in bladder or lung small cell carcinomas supports a common origin for these two subtypes of prostate cancer.

In one report, malignant transformation of ovarian mature cystic teratoma consists of a predominant pulmonary type SmCC component (65%), as well as minor components including adenocarcinoma (25%), squamous cell carcinoma (5%), and transitional cell carcinoma (5%). CDX2 positivity was retained in all of the carcinomas. It may suggest that the adenocarcinoma had arisen from an intestinal epithelium in the mature cystic teratoma and then differentiated into the diverse histological types mentioned above [43].

Recent reports [46,48] also revealed that small cell carcinoma of the ovary, hypercalcemic type, display frequent inactivating germline and somatic mutations in *SMARCA4*, a mutation rare in other common tumors. It has been well established that Merkel cell virus is strongly associated with only Merkel cell carcinoma, but not SmCC of any other origins [52].

Loss of RB1 function is associated with the development of neuroendocrine tumors, including prostate, pituitary, thyroid and adrenal gland tumors [64-67]. This mutation may give this type of cancer mutual morphologic features. Loss of RB1 by deletion is a common event in prostatic small cell carcinoma (90, 26/29), but rarely occurs in high-grade acinar tumors (7%, 10/150) and primary acinar carcinomas with neuroendocrine differentiation (11%, 4/35) [68]. General inactivation of the RB1 pathway and deregulation of the cell cycle was a common early event in human cancers [69,70], however homozygous deletion of RB1 is a relatively late-stage genomic alteration in acinar prostate cancer progression [68].

These results suggested that at least some EPsmCC has the same cell origin of conventional carcinoma, such as urothelial carcinoma, prostatic adenocarcinoma, et al.

## Conclusion

Current evidences strongly suggest that despite significant overlap of morphology and immunophenotype among SmCCs from different anatomic sites, SmCCs have heterogeneous molecular mutations (Table 1). A genetically oriented approach for the diagnosis and therapy of SmCCs becomes necessary for significant clinical impact on the prognosis and therapy outcome of this heterogeneous group of aggressive malignancies.

## Competing interests

The authors declare that they have no competing interests.

## Authors' contributions

Dr. XZ and Dr. MZ drafted the manuscript. Dr. JTF and Dr. DL partly drafted and revised the manuscript. All authors read and approved the final manuscript.

Received: 19 November 2014 Accepted: 2 January 2015

Published: 14 January 2015

## References

- Mountain C. Clinical biology of small cell carcinoma: relationship to surgical therapy. *Semin Oncol.* 1978;5:272-9.
- Molife L, Yan L, Vitell-Rasmussen J, Zernhelt A, Sullivan D, Cassier P, et al. Phase 1 trial of the oral AKT inhibitor MK-2206 plus carboplatin/paclitaxel, docetaxel, or erlotinib in patients with advanced solid tumors. *J Hematol Oncol.* 2014;7:1.
- Zhang J, Cao J, Li J, Zhang Y, Chen Z, Peng W, et al. A phase I study of AST1306, a novel irreversible EGFR and HER2 kinase inhibitor, in patients with advanced solid tumors. *J Hematol Oncol.* 2014;7:22.
- Niu F-Y, Wu Y-L. Novel agents and strategies for overcoming EGFR TKIs resistance. *Experiment Hematol Oncol.* 2014;3:2.
- Wistuba II, Gazdar AF, Minna JD. Molecular genetics of small cell lung carcinoma. *Semin Oncol.* 2001;28:3-13.
- Horowitz JM, Park SH, Bogenmann E, Cheng JC, Yandell DW, Kaye FJ, et al. Frequent inactivation of the retinoblastoma anti-oncogene is restricted to a subset of human tumor cells. *Proc Natl Acad Sci U S A.* 1990;87:2775-9.
- Mori N, Yokota J, Akiyama T, Sameshima Y, Okamoto A, Mizoguchi H, et al. Variable mutations of the RB gene in small-cell lung carcinoma. *Oncogene.* 1990;5:1713-7.
- Yokomizo A, Tindall DJ, Drabkin H, Gemmill R, Franklin W, Yang P, et al. PTEN/MMAC1 mutations identified in small cell, but not in non-small cell lung cancers. *Oncogene.* 1998;17:475-9.
- Pleasant ED, Stephens PJ, O'Meara S, McBride DJ, Meynert A, Jones D, et al. A small-cell lung cancer genome with complex signatures of tobacco exposure. *Nature.* 2010;463:184-90.
- Zheng X, Zhuge J, Bezerra SM, Faraj SF, Munari E, Fallon JT, et al. High frequency of TERT promoter mutation in small cell carcinoma of bladder, but not in small cell carcinoma of other origins. *J Hematol Oncol.* 2014;7:47.
- Eble JN, Organization WH, Cancer IAR. Pathology and Genetics of Tumours of the Urinary System and Male Genital Organs. WHO: IARC Press; 2004.
- Pervez N, El-Ghani F, Joseph K, Dechaphunkul A, Kamal M, Pertschy D, et al. Genitourinary small-cell carcinoma: a single-institution experience. *Curr Oncol.* 2013;20:258-64.
- Si Q, Dancer J, Stanton ML, Tamboli P, Ro JY, Czerniak BA, et al. Small cell carcinoma of the kidney: a clinicopathologic study of 14 cases. *Hum Pathol.* 2011;42:1792-8.
- Ouzzane A, Ghoneim TP, Udo K, Verhasselt-Crinquette M, Puech P, Betrouni N, et al. Small cell carcinoma of the upper urinary tract (UUT-SCC): report of a rare entity and systematic review of the literature. *Cancer Treat Rev.* 2011;37:366-72.
- Koay EJ, Teh BS, Paulino AC, Butler EB. A surveillance, epidemiology, and end results analysis of small cell carcinoma of the bladder. *Cancer.* 2011;117:5325-33.
- Mackey JR, Au HJ, Hugh J, Venner P. Genitourinary small cell carcinoma: determination of clinical and therapeutic factors associated with survival. *J Urol.* 1998;159:1624-9.

17. Bezerra SM, Lotan TL, Faraj SF, Karam S, Sharma R, Schoenberg M, et al. GATA3 expression in small cell carcinoma of bladder and Prostate and its Potential Role in Determining Primary Tumor Origin. *Hum Pathol*. 2014. doi: <http://dx.doi.org/10.1016/j.humpath.2014.04.011>.
18. Jones TD, Kernek KM, Yang XJ, Lopez-Beltran A, MacLennan GT, Eble JN, et al. Thyroid transcription factor 1 expression in small cell carcinoma of the urinary bladder: an immunohistochemical profile of 44 cases. *Hum Pathol*. 2005;36:718–23.
19. Agoff SN, Lamps LW, Philip AT, Amin MB, Schmidt RA, True LD, et al. Thyroid transcription factor-1 is expressed in extrapulmonary small cell carcinomas but not in other extrapulmonary neuroendocrine tumors. *Modern Pathol*. 2000;13:238–42.
20. Ismaili N. A rare bladder cancer—small cell carcinoma: review and update. *Orphanet J Rare Dis*. 2011;6:75.
21. Yao JL, Madeb R, Bourne P, Lei J, Yang X, Tickoo S, et al. Small cell carcinoma of the prostate: an immunohistochemical study. *Am J Surg Pathol*. 2006;30:705–12.
22. Wang W, Epstein JI. Small cell carcinoma of the prostate. A morphologic and immunohistochemical study of 95 cases. *Am J Surg Pathol*. 2008;32:65–71.
23. Liu X, Wu G, Shan Y, Hartmann C, von Deimling A, Xing M. Highly prevalent TERT promoter mutations in bladder cancer and glioblastoma. *Cell Cycle*. 2013;12:1637–8.
24. Allory Y, Beukers W, Sagrera A, Flandez M, Marques M, Marquez M, et al. Telomerase reverse transcriptase promoter mutations in bladder cancer: high frequency across stages, detection in urine, and lack of association with outcome. *Eur Urol*. 2014;65:360–6.
25. Kinde I, Munari E, Faraj SF, Hruban RH, Schoenberg M, Bivalacqua T, et al. TERT promoter mutations occur early in urothelial neoplasia and are biomarkers of early disease and disease recurrence in urine. *Cancer Res*. 2013;73:7162–7.
26. Wenk RE, Bhagavan BS, Levy R, Miller D, Weisburger W. Ectopic ACTH, prostatic oat cell carcinoma, and marked hypernatremia. *Cancer*. 1977;40:773–8.
27. Shah RB, Mehra R, Chinnaiyan AM, Shen R, Ghosh D, Zhou M, et al. Androgen-independent prostate cancer is a heterogeneous group of diseases lessons from a rapid autopsy program. *Cancer Res*. 2004;64:9209–16.
28. Turbat-Herrera E, Herrera G, Gore I, Lott R, Grizzle W, Bonnin J. Neuroendocrine differentiation in prostatic carcinomas. A retrospective autopsy study. *Archiv Pathol Lab Med*. 1988;112:1100–5.
29. di Sant'Agnes PA. Neuroendocrine differentiation in prostatic carcinoma: an update on recent developments. *Ann Oncol*. 2001;12 Suppl 2:S135–40.
30. Guo CC, Dancer JY, Wang Y, Aparicio A, Navone NM, Troncoso P, et al. TMPRSS2-ERG gene fusion in small cell carcinoma of the prostate. *Hum Pathol*. 2011;42:11–7.
31. Lotan TL, Gupta NS, Wang W, Toubaji A, Haffner MC, Chau A, et al. ERG gene rearrangements are common in prostatic small cell carcinomas. *Mod Pathol*. 2011;24:820–8.
32. Walenkamp AM, Sonke GS, Sleijfer DT. Clinical and therapeutic aspects of extrapulmonary small cell carcinoma. *Cancer Treat Rev*. 2009;35:228–36.
33. Brennan SM, Gregory DL, Stillie A, Herschtal A, Mac Manus M, Ball DL. Should extrapulmonary small cell cancer be managed like small cell lung cancer? *Cancer*. 2010;116:888–95.
34. Mannion C, Park WS, Man YG, Zhuang Z, Albores-Saavedra J, Tavassoli FA. Endocrine tumors of the cervix: morphologic assessment, expression of human papillomavirus, and evaluation for loss of heterozygosity on 1p,3p, 11q, and 17p. *Cancer*. 1998;83:1391–400.
35. Hoskins P, Wong F, Swenerton K, Pike J, Manji M, McMurtrie E, et al. Small cell carcinoma of the cervix treated with concurrent radiotherapy, cisplatin, and etoposide. *Gynecol Oncol*. 1995;56:218–25.
36. Carlson JW, Nucci MR, Brodsky J, Crum CP, Hirsch MS. Biomarker-assisted diagnosis of ovarian, cervical and pulmonary small cell carcinomas: the role of TTF-1, WT-1 and HPV analysis. *Histopathology*. 2007;51:305–12.
37. Atienza-Amores M, Guerini-Rocco E, Soslow RA, Park KJ, Weigelt B. Small cell carcinoma of the gynecologic tract: a multifaceted spectrum of lesions. *Gynecol Oncol*. 2014;134(2):410–8.
38. Masumoto N, Fujii T, Ishikawa M, Saito M, Iwata T, Fukuchi T, et al. P16 overexpression and human papillomavirus infection in small cell carcinoma of the uterine cervix. *Hum Pathol*. 2003;34:778–83.
39. Wistuba II, Thomas B, Behrens C, Onuki N, Lindberg G, Albores-Saavedra J, et al. Molecular abnormalities associated with endocrine tumors of the uterine cervix. *Gynecol Oncol*. 1999;72:3–9.
40. Ishida GM, Kato N, Hayasaka T, Saito M, Kobayashi H, Katayama Y, et al. Small cell neuroendocrine carcinomas of the uterine cervix: a histological, immunohistochemical, and molecular genetic study. *Int J Gynecol Pathol*. 2004;23:366–72.
41. Clement PB. Selected miscellaneous ovarian lesions: small cell carcinomas, mesothelial lesions, mesenchymal and mixed neoplasms, and non-neoplastic lesions. *Mod Pathol*. 2005;18 Suppl 2:S113–29.
42. Eichhorn JH, Young RH, Scully RE. Primary ovarian small cell carcinoma of pulmonary type. A clinicopathologic, immunohistologic, and flow cytometric analysis of 11 cases. *Am J Surg Pathol*. 1992;16:926–38.
43. Ikota H, Kaneko K, Takahashi S, Kawarai M, Tanaka Y, Yokoo H, et al. Malignant transformation of ovarian mature cystic teratoma with a predominant pulmonary type small cell carcinoma component. *Pathol Int*. 2012;62:276–80.
44. Estel R, Hackethal A, Kalder M, Munstedt K. Small cell carcinoma of the ovary of the hypercalcaemic type: an analysis of clinical and prognostic aspects of a rare disease on the basis of cases published in the literature. *Arch Gynecol Obstet*. 2011;284:1277–82.
45. Young RH, Oliva E, Scully RE. Small cell carcinoma of the ovary, hypercalcaemic type. A clinicopathological analysis of 150 cases. *Am J Surg Pathol*. 1994;18:1102–16.
46. Jelinic P, Mueller JJ, Olvera N, Dao F, Scott SN, Shah R, et al. Recurrent SMARCA4 mutations in small cell carcinoma of the ovary. *Nat Genet*. 2014;46:424–6.
47. Witkowski L, Carrot-Zhang J, Albrecht S, Fahiminiya S, Hamel N, Tomiak E, et al. Germline and somatic SMARCA4 mutations characterize small cell carcinoma of the ovary, hypercalcaemic type. *Nat Genet*. 2014;46:438–43.
48. Ramos P, Karnezis AN, Craig DW, Sekulic A, Russell ML, Hendricks WP, et al. Small cell carcinoma of the ovary, hypercalcaemic type, displays frequent inactivating germline and somatic mutations in SMARCA4. *Nat Genet*. 2014;46:427–9.
49. Afanasiev OK, Yelistratova L, Miller N, Nagase K, Paulson K, Iyer JG, et al. Merkel polyomavirus-specific T cells fluctuate with merkel cell carcinoma burden and express therapeutically targetable PD-1 and Tim-3 exhaustion markers. *Clin Cancer Res*. 2013;19:5351–60.
50. Mott RT, Smoller BR, Morgan MB. Merkel cell carcinoma: a clinicopathologic study with prognostic implications. *J Cutan Pathol*. 2004;31:217–23.
51. Bobos M, Hytiroglou P, Kostopoulos I, Karkavelas G, Papadimitriou CS. Immunohistochemical distinction between Merkel cell carcinoma and small cell carcinoma of the lung. *Am J Dermatopathol*. 2006;28:99–104.
52. Feng H, Shuda M, Chang Y, Moore PS. Clonal integration of a polyomavirus in human Merkel cell carcinoma. *Science*. 2008;319:1096–100.
53. Arora R, Chang Y, Moore PS. MCV and Merkel cell carcinoma: a molecular success story. *Curr Opin Virol*. 2012;2:489–98.
54. Arora R, Shuda M, Guastafierro A, Feng H, Tootan T, Tolstov Y, et al. Survivin is a therapeutic target in Merkel cell carcinoma. *Sci Trans Med*. 2012;4:133ra156–6.
55. Sutherland KD, Proost N, Brouns I, Adriaensen D, Song JY, Berns A. Cell of origin of small cell lung cancer: inactivation of Trp53 and Rb1 in distinct cell types of adult mouse lung. *Cancer Cell*. 2011;19:754–64.
56. Park KS, Liang MC, Raiser DM, Zamponi R, Roach RR, Curtis SJ, et al. Characterization of the cell of origin for small cell lung cancer. *Cell Cycle*. 2011;10:2806–15.
57. Frazier SR, Kaplan PA, Loy TS. The pathology of extrapulmonary small cell carcinoma. *Semin Oncol*. 2007;34:30–8.
58. Pearce AG. The diffuse endocrine system and the implications of the APUD concept. *Int Surg*. 1979;64:5–7.
59. Cheng L, Jones TD, McCarthy RP, Eble JN, Wang M, MacLennan GT, et al. Molecular genetic evidence for a common clonal origin of urinary bladder small cell carcinoma and coexisting urothelial carcinoma. *Am J Pathol*. 2005;166:1533–9.
60. Ali SZ, Reuter VE, Zakowski MF. Small cell neuroendocrine carcinoma of the urinary bladder. A clinicopathologic study with emphasis on cytologic features. *Cancer*. 1997;79:356–61.
61. Gaisa NT, Tilki D, Losen I, Dahl E, Stoehr R, Stief CG, et al. Insights from a whole cystectomy specimen—association of primary small cell carcinoma of

- the bladder with transitional cell carcinoma in situ. *Hum Pathol.* 2008;39:1258–62.
62. McCluggage WG, Kennedy K, Busam KJ. An immunohistochemical study of cervical neuroendocrine carcinomas: Neoplasms that are commonly TTF1 positive and which may express CK20 and P63. *Am J Surg Pathol.* 2010;34:525–32.
  63. Rossi G, Bertolini F, Sartori G, Bigiani N, Cavazza A, Foroni M, et al. Primary mixed adenocarcinoma and small cell carcinoma of the appendix: a clinicopathologic, immunohistochemical, and molecular study of a hitherto unreported tumor. *Am J Surg Pathol.* 2004;28:1233–9.
  64. Bezerra SM, Lotan TL, Faraj SF, Karram S, Sharma R, Schoenberg M, et al. GATA3 expression in small cell carcinoma of bladder and prostate and its potential role in determining primary tumor origin. *Hum Pathol.* 2014;45(8):1682–7.
  65. Cecen K, Karadag MA, Demir A, Kocaaslan R. Small cell carcinoma of the prostate presenting with skin metastasis: a case report. *J Med Case Rep.* 2014;8:146.
  66. Scott AF, Mohr DW, Ling H, Scharpf RB, Zhang P, Liptak GS. Characterization of the genomic architecture and mutational spectrum of a small cell prostate carcinoma. *Genes (Basel).* 2014;5:366–84.
  67. Kimura H, Uegaki M, Aoyama T, Kawai J, Hamano T, Hashimura T. Carboplatin plus irinotecan induced partial response in a patient with small cell carcinoma of the prostate; a case report. *Hinyokika Kyo.* 2014;60:39–43.
  68. Tan H-L, Sood A, Rahimi HA, Wang W, Gupta N, Hicks J, et al. Rb loss is characteristic of prostatic small cell neuroendocrine carcinoma. *Clin Cancer Res.* 2013. doi:10.1158/1078-0432.CCR-13-1982.
  69. Burkhart DL, Sage J. Cellular mechanisms of tumour suppression by the retinoblastoma gene. *Nat Rev Cancer.* 2008;8:671–82.
  70. Williams BO, Schmitt EM, Remington L, Bronson RT, Albert DM, Weinberg RA, et al. Extensive contribution of Rb-deficient cells to adult chimeric mice with limited histopathological consequences. *EMBO J.* 1994;13:4251–9.
  71. Tan H-L, Sood A, Rahimi HA, Wang W, Gupta N, Hicks J, et al. Rb loss is characteristic of prostatic small cell neuroendocrine carcinoma. *Clin Cancer Res.* 2014;20:890–903.
  72. Wang X, Jones TD, MacLennan GT, Yang XJ, Lopez-Beltran A, Eble JN, et al. P53 expression in small cell carcinoma of the urinary bladder: biological and prognostic implications. *Anticancer Res.* 2005;25:2001–4.
  73. Salagierski M, Schalken JA. Molecular diagnosis of prostate cancer: PCA3 and TMPRSS2:ERG gene fusion. *J Urol.* 2012;187:795–801.

doi:10.1186/2162-3619-4-2

**Cite this article as:** Zheng *et al.*: Distinct genetic alterations in small cell carcinoma from different anatomic sites. *Experimental Hematology & Oncology* 2015 **4**:2.

**Submit your next manuscript to BioMed Central and take full advantage of:**

- Convenient online submission
- Thorough peer review
- No space constraints or color figure charges
- Immediate publication on acceptance
- Inclusion in PubMed, CAS, Scopus and Google Scholar
- Research which is freely available for redistribution

Submit your manuscript at  
www.biomedcentral.com/submit

