

## Case report

## Open Access

# Ventricular metastasis resulting in disseminated intravascular coagulation

Thomas John\* and Ian D Davis

Address: Ludwig Institute Oncology Unit, Austin Health, Heidelberg, Victoria 3084, Australia

Email: Thomas John\* - [tom.john@ludwig.edu.au](mailto:tom.john@ludwig.edu.au); Ian D Davis - [ian.davis@ludwig.edu.au](mailto:ian.davis@ludwig.edu.au)

\* Corresponding author

Published: 24 May 2005

Received: 01 March 2005

*World Journal of Surgical Oncology* 2005, **3**:29 doi:10.1186/1477-7819-3-29

Accepted: 24 May 2005

This article is available from: <http://www.wjso.com/content/3/1/29>

© 2005 John and Davis; licensee BioMed Central Ltd.

This is an Open Access article distributed under the terms of the Creative Commons Attribution License (<http://creativecommons.org/licenses/by/2.0>), which permits unrestricted use, distribution, and reproduction in any medium, provided the original work is properly cited.

## Abstract

**Background:** Disseminated Intravascular Coagulation (DIC) complicates up to 7% of malignancies, the commonest solid organ association being adenocarcinoma. Transitional Cell Carcinoma (TCC) has rarely been associated with DIC.

**Case presentation:** A 74-year-old woman with TCC bladder and DIC was found to have a cardiac lesion suspicious for metastatic disease. The DIC improved with infusion of plasma and administration of Vitamin K, however the cardiac lesion was deemed inoperable and chemotherapy inappropriate; given the patients functional status. We postulate that direct activation of the coagulation cascade by the intraventricular metastasis probably triggered the coagulopathy in this patient.

**Conclusion:** Cardiac metastases should be considered in cancer patients with otherwise unexplained DIC. This may influence treatment choices.

## Background

DIC is characterised by the widespread activation of coagulation. This in turn results in intravascular formation of fibrin and ultimately thrombotic occlusion of small to medium sized vessels [1]. The commonest causes are sepsis and trauma. Malignancy is a well recognised cause of a prothrombotic state, with DIC occurring in up to 7% of solid organ tumours [2]. It is most frequently associated with adenocarcinomas such as pancreatic, breast and prostate cancer. Transitional cell carcinoma is rarely associated with DIC, with very few reports in the literature.

## Case presentation

A 74 year old woman presented with a two day history of haematuria and increasing lethargy one month following palliative radiotherapy to the bladder for a T4 Grade III

urothelial carcinoma. Clinical examination revealed large ecchymoses over both upper and lower limbs as well as oral mucosal bleeding without any evidence of petechiae. The patient was afebrile and vital signs were all within normal limits. There were no other significant findings on cardiovascular, respiratory and abdominal examination.

Laboratory analysis revealed INR 2.7 (normal range: 0.9–1.3), APTT 73 sec (25–38) D-dimer 25 µg/mL (0–0.2), fibrinogen <0.05 g/L (1.5–4.0), platelets  $25 \times 10^9/L$  (150–400), consistent with disseminated intravascular coagulation (DIC). Computerised tomographic (CT) scan of the thorax and abdomen revealed a lesion within the right ventricle (Figure 1) without other evidence of metastatic disease within the pulmonary or hepatic parenchyma. The primary site appeared necrotic consistent with recent

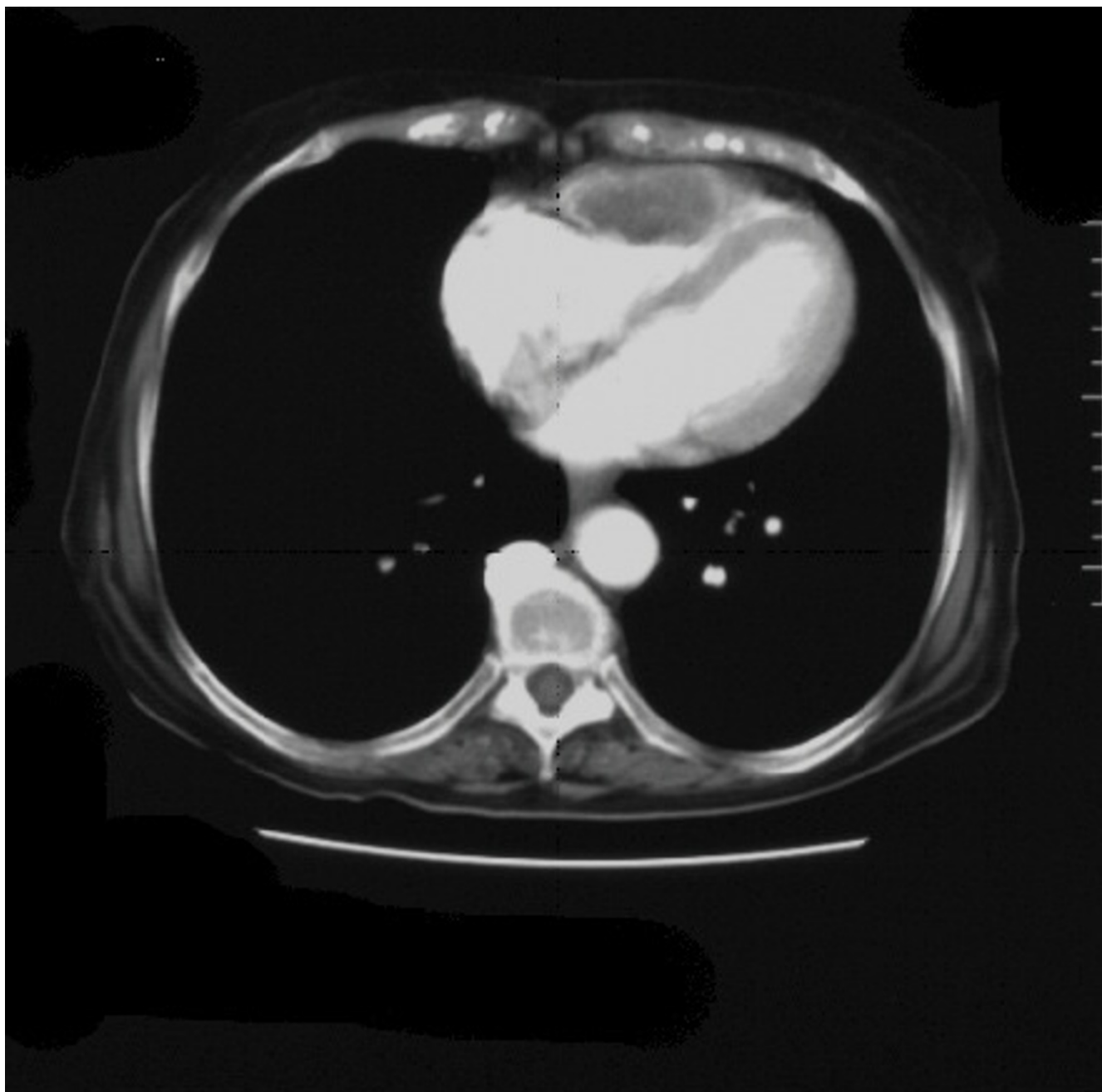

**Figure 1**

Contrast CT thorax demonstrating filling defect and lesion in right anterior ventricular wall.

radiotherapy. Trans-oesophageal echocardiography showed that the lesion extended into the body of the right ventricle and significantly reduced ventricular volume (Figure 2). The edges of the lesion were fimbriated and mobile, consistent with a metastatic deposit. Although the platelet count and clotting improved with Vitamin K and

plasma, the platelet count did not rise above 50. This was adequate in controlling her haematuria and further treatments were therefore not initiated. As the patient did not show any overt signs of thrombosis, we did not institute therapy with anticoagulants. As the patient's functional status was declining, we were unable to consider chemo-

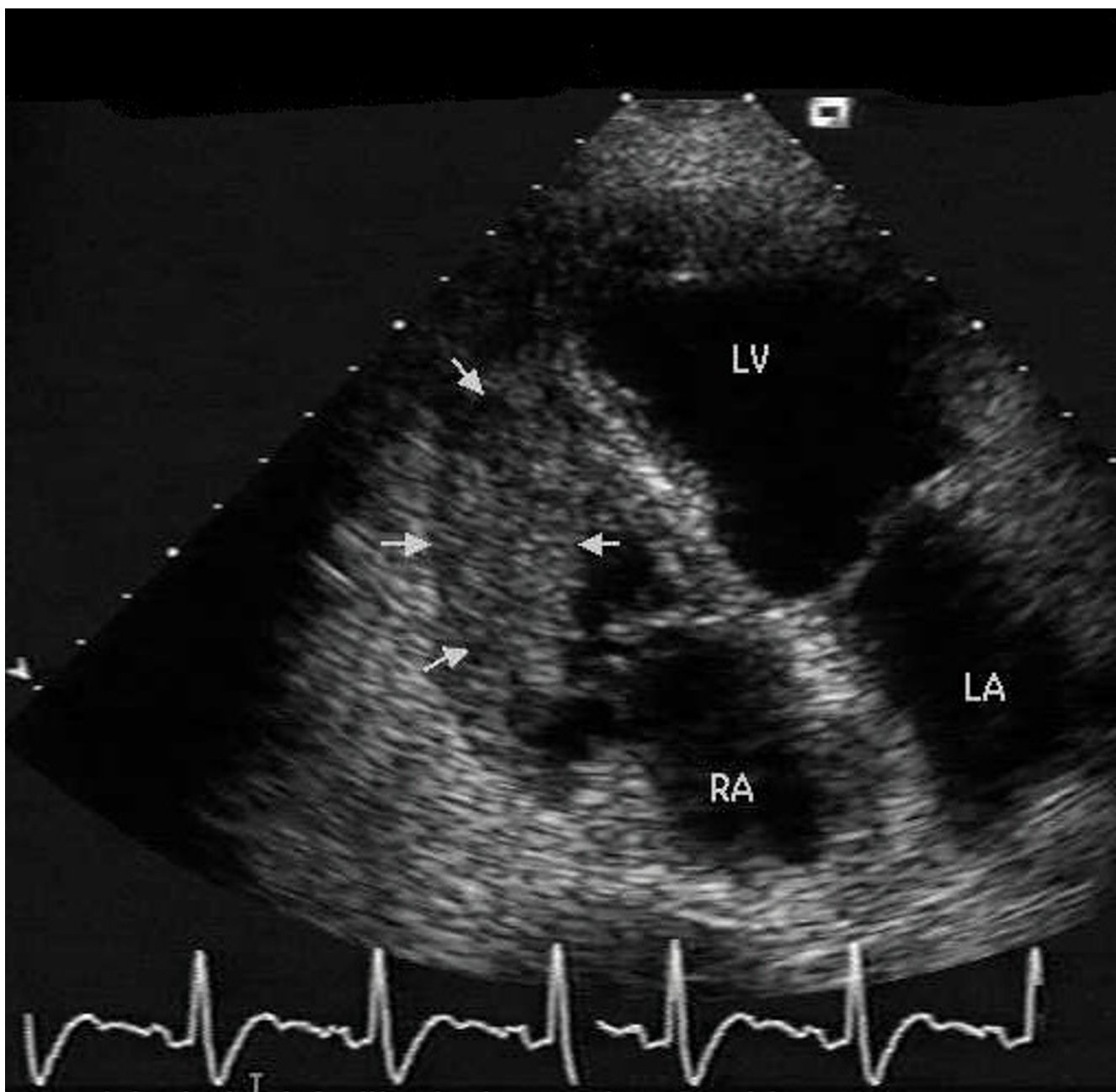

**Figure 2**

Trans oesophageal echo demonstrating right ventricular mass (arrows) RA: right atrium, LA: left atrium, LV: left ventricle.

therapeutic options. Palliative radiotherapy to the heart was considered but the patient deteriorated and died three months later. A request to perform an autopsy was refused by the patient's family.

### Discussion

Although a hypercoagulable state exists in virtually all patients with malignancy, the incidence of overt DIC is much lower [3]. The aetiology of the activation of coagulability in malignancy is multifactorial and poorly understood. Molecular changes which may influence hypercoagulability include the expression of tissue factor

(TF) as well as the proteases hepsin and cancer procoagulant by circulating tumour cells [4].

TF assembles with factor VIIa to activate factors IX and X thereby triggering thrombin formation. TF has been demonstrated to exist in normal vascular endothelial cells suggesting a role in initiating rapid activation of coagulation. It is rarely expressed in normal epithelial tissue but has been found to be expressed in malignant tissue such as breast cancer, whilst not being present in patients with benign fibrocystic disease [5]. The degree of tissue factor expression has been shown to correlate with metastatic potential and histological differentiation such that increased TF expression results in an increased potential to metastasise and a more undifferentiated histological appearance [6,7]. Cancer procoagulant has been found in malignant and foetal tissue, but not in normally differentiated tissue [8,9]. Its only known property is the calcium and vitamin K dependent conversion of factor X into Xa, independent of the TF / factor VIIa complex. Hepsin, a protease found on hepatocyte surface membranes but also in several tumour cell lines, has been shown to initiate coagulation by activating factor VIIa independent of TF [10].

The heart is an under-recognised site of metastatic disease in patients with cancer. In one series, the incidence at autopsy was 1.25%. The commonest types of malignancy to spread to the heart in this series were lung and oesophageal cancers as well as lymphomas [11]. This reflects the direct proximity of these tumours to the heart, with direct invasion being the likely pathogenesis. Lung, breast, soft tissue carcinomas, renal cell carcinomas, lymphomas and melanoma are most frequently associated with cardiac involvement. This usually results in pericardial or epicardial disease, with endocardial metastases being less common. There are reports of cardiac metastases from metastatic TCC in the literature, however we could find only one other report of a patient with a cardiac metastases presenting with DIC [12] and this was associated with cervical carcinoma.

The mechanism of DIC in the described case is speculative but may relate to the activation of coagulation pathways directly by the interaction of tumour antigens with plasma [13]. The postulated mechanism of DIC in this case is the direct exposure of tumour cells within the right ventricle to circulating plasma, thus triggering direct activation of the coagulation cascade through mechanisms mentioned above. Although we are unable to prove causality, given that TCC is rarely associated with DIC and that this phenomenon only developed when the tumour metastasised to the patient's heart; this explanation appears more plausible than the assumption that the patient's malignancy alone resulted in DIC.

## Conclusion

This case demonstrates that cardiac metastases should be considered in all cancer patients with otherwise unexplained DIC and that this may influence treatment choices.

## Conflict of interest

The author(s) declare that they have no competing interests.

## Authors' contributions

TJ – principal author: preparation of manuscript, literature review, acquisition of images.

ID – revision of manuscript and figures.

All authors read and approved the final manuscript.

## Acknowledgements

Permission was obtained through University of Melbourne Human Research and Ethics Committee for publication of this case report as due to death of the patient her consent could not be obtained.

## References

1. Levi M, Ten Cate H: **Disseminated intravascular coagulation.** *N Engl J Med* 1999, **341**:586-592.
2. Sallah S, Wan JY, Nguyen NP, Hanrahan LR, Sigounas G: **Disseminated intravascular coagulation in solid tumors: clinical and pathologic study.** *Thromb Haemost* 2001, **86**:828-833.
3. Colman RW, Rubin RN: **Disseminated intravascular coagulation due to malignancy.** *Semin Oncol* 1990, **17**:172-186.
4. Sampson MT, Kakkar AK: **Coagulation proteases and human cancer.** *Biochem Soc Trans* 2002, **30**:201-207.
5. Contrino J, Hair G, Kreutzer DL, Rickles FR: **In situ detection of tissue factor in vascular endothelial cells: correlation with the malignant phenotype of human breast disease.** *Nat Med* 1996, **2**:209-215.
6. Kakkar AK, Chinswangwatanakul V, Lemoine NR, Tebbutt S, Williamson RC: **Role of tissue factor expression on tumour cell invasion and growth of experimental pancreatic adenocarcinoma.** *Br J Surg* 1999, **86**:890-894.
7. Kakkar AK, Lemoine NR, Scully MF, Tebbutt S, Williamson RC: **Tissue factor expression correlates with histological grade in human pancreatic cancer.** *Br J Surg* 1995, **82**:1101-1104.
8. Gordon SG, Mielicki WP: **Cancer procoagulant: a factor X activator, tumor marker and growth factor from malignant tissue.** *Blood Coagul Fibrinolysis* 1997, **8**:73-86.
9. Gordon SG, Franks JJ, Lewis B: **Cancer procoagulant A: a factor X activating procoagulant from malignant tissue.** *Thromb Res* 1975, **6**:127-137.
10. Kazama Y, Hamamoto T, Foster DC, Kiesel W: **Hepsin, a putative membrane-associated serine protease, activates human factor VII and initiates a pathway of blood coagulation on the cell surface leading to thrombin formation.** *J Biol Chem* 1995, **270**:66-72.
11. Lam KY, Dickens P, Chan AC: **Tumors of the heart. A 20-year experience with a review of 12,485 consecutive autopsies.** *Arch Pathol Lab Med* 1993, **117**:1027-1031.
12. Harvey RL, Mychaskiw G, Sachdev V, Heath BJ: **Isolated cardiac metastasis of cervical carcinoma presenting as disseminated intravascular coagulopathy. A case report.** *J Reprod Med* 2000, **45**:603-606.
13. Sutherland DE, Weitz IC, Liebman HA: **Thromboembolic complications of cancer: epidemiology, pathogenesis, diagnosis, and treatment.** *Am J Hematol* 2003, **72**:43-52.