


Available online at
 ScienceDirect
www.sciencedirect.com

Elsevier Masson France
 EM|consulte
www.em-consulte.com/en



UPDATE

Infantile haemangioma and β -blockers in otolaryngology[☆]

N. Leboulanger*, A. Cox, E.-N. Garabedian, F. Denoyelle

Service d'ORL et de chirurgie cervicofaciales pédiatriques, centre de références des malformations ORL rares, hôpital d'enfants Armand-Trousseau, AP-HP, université Paris VI–Pierre-et-Marie-Curie, 26, avenue du Dr-Arnold-Netter, 75012 Paris, France

Available online 16 April 2011

KEYWORDS

Infantile
 haemangioma;
 Child;
 Upper airways;
 Propranolol;
 β -blockers

Summary Infantile haemangioma (IH) is the most common tumour during early childhood. Although these benign lesions resolve spontaneously, up until recently laryngotracheal sites of IH required invasive management. The dramatic efficacy of β -blockers on IH has radically changed the prognosis. Surgery is now no longer indicated as first-line therapy, but should only be performed for difficult, refractory cases, or in the presence of absolute contraindications to β -blockers. Long-term steroid therapy is also no longer indicated. Propranolol can be used as first-line, single-agent therapy.

© 2011 Elsevier Masson SAS. All rights reserved.

Infantile haemangioma (IH), in all sites, is the most common tumour in children. Despite its benign nature and its spontaneously favourable course, IH can sometimes be associated with a severe functional (labial or palpebral sites), cosmetic (thoracic site in young women), and vital prognosis (bleeding, respiratory tract involvement).

Paediatric ENT surgeons are mainly concerned by laryngotracheal haemangiomas. Up until recently, IH of the airways required complex and/or invasive treatments, sometimes associated with temporary tracheotomy.

The dramatic efficacy of propranolol (and β -blockers in general) on infantile haemangiomas, described for the first time in 2008 by a French team, has radically changed the

prognosis of these lesions, requiring revision of the previously accepted therapeutic indications [1].

Infantile haemangioma

IH is a benign vascular tumour, rather than a vascular malformation. It has a characteristic histological appearance (typical capillary proliferation) and a specific marker is associated with this tumour: GLUT-1 [2].

IH affects 4 to 10% of infants under the age of one year, and up to 30% of low birthweight preterm infants (less than 1,500 g) [3]. This tumour is more frequent in girls, especially in the context of certain syndromes (PHACES syndrome) [4]. Other risk factors have also been identified: white skin, and antenatal or perinatal hypoxia, especially in the presence of placental abnormalities [5].

The lesion is typically discovered at birth or soon after birth, then rapidly increases in volume during the first year of life, sometimes until the age of 18 months. It then slowly, but constantly decreases in size. The very great majority of lesions have resolved by the age of 7 years, possibly

[☆] Nicolas Leboulanger's work is supported by the Société française d'ORL (SFORL).

* Corresponding author. Tel.: +33 01 44 73 61 09;
 fax: +33 01 44 73 61 08.

E-mail address: nicolas.leboulanger@trs.aphp.fr
 (N. Leboulanger).

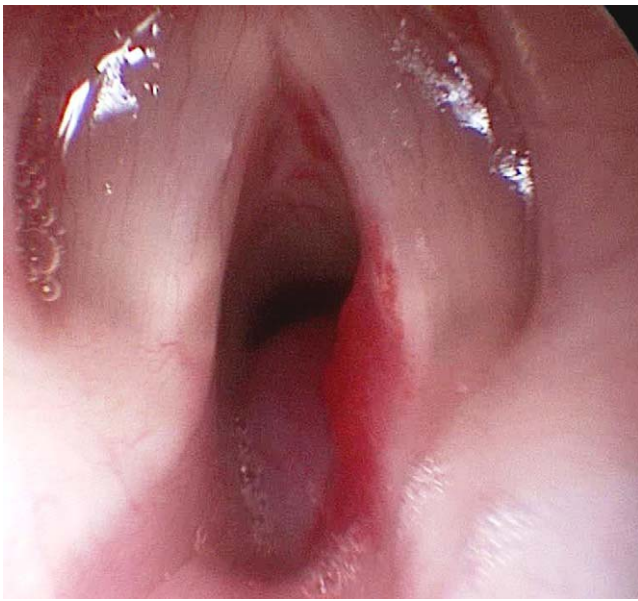

Figure 1 Endoscopic view of the larynx. Glottic (medial edge of the posterior half of the right cord) and posterior subglottic haemangioma.

leaving only minor cosmetic sequelae: distended skin zones or fibroadipose residues [6]. Prior to the introduction of propranolol, the severe complication rate was estimated to be 10% [7].

IH is the most common tumour of the airway in children. Subglottic lesions are generally responsible for rapid onset of clinical features, as, according to Poiseuille's law, resistance to flow of a liquid in a pipe is equal to the radius raised to the fourth power. This means that if the radius of the airways is decreased by one half, airflow resistance, and therefore the effort required to maintain satisfactory ventilation, increase 16-fold. The subglottic region, physiologically the narrowest segment of the upper airways, is therefore the most likely to be the site of clinical symptoms related to an angiomatous lesion of the airway. The diagnosis is established on complete endoscopy of the airway (Figs. 1 and 2). MRI can be useful to define the extent of very large lesions (Fig. 3).

Prior to the introduction of β -blockers, medical treatment was based on corticosteroids (systemic or topical), vincristine, and interferon, all of which have potentially serious adverse effects. Surgery was performed either via an open approach or by endoscopy (laser). Tracheotomy was required in the most severe cases, despite the higher morbidity and mortality of this procedure in children than in adults [7].

Beta-blockers

Beta-blockers are antagonists of the β -adrenergic effects of catecholamines, with multiple systemic effects (decreased cardiac output, bronchoconstriction, decreased insulin secretion). Most are fat-soluble and have a very good bioavailability. They have been used in therapeutics in children and adults, essentially in cardiology, for more than 50 years [8].

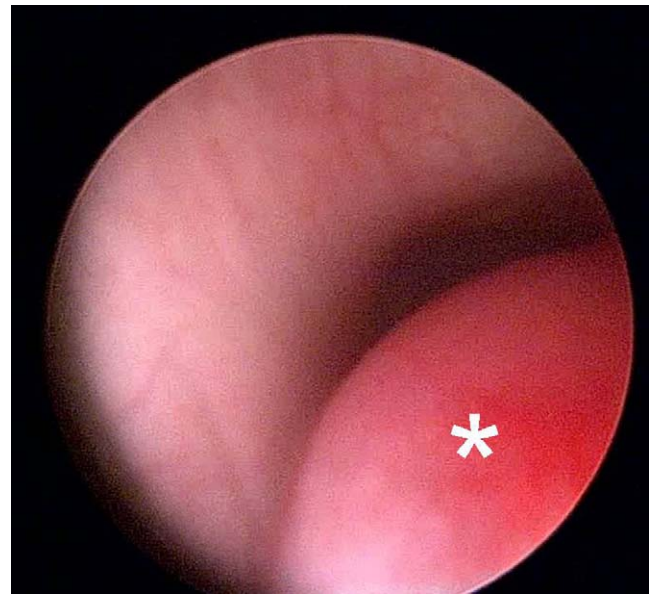

Figure 2 Same patient, rigid 0° 4mm tracheoscopy: very large right posterior IH (*) causing about 80% obstruction.

The efficacy of propranolol on cutaneous IH was discovered incidentally in 2008 [1,9] and the first case of successful treatment of laryngotracheal haemangioma was reported the following year [10].

The mechanisms of action of β -blockers on IH have not been fully elucidated. IH is currently thought to be the consequence of pathological neoangiogenesis in reaction to ischaemia of a skin territory during foetal life (systemic ischaemia would explain segmental IH, while localized ischaemia would be responsible for circumscribed IH, predominantly situated on the head [60% of cases] and prominences, representing possible pressure points during the antenatal and perinatal periods). This hypoxic stress

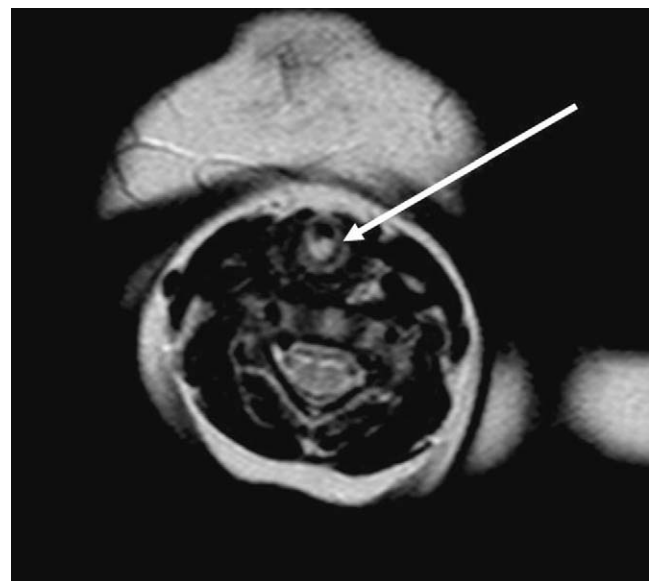

Figure 3 Same patient, cervical MRI, T2-weighted sequence: right posterior tracheal IH with high-intensity signal (arrow).

Table 1 Published reports of cases of IH of the airways treated by β -blockers.

Authors	Year	Number of patients	β -blocker	Dosage (mg/kg/day)
Denoyelle et al. [10]	2009	3	Propranolol	2–3
Buckmiller [23]	2009	1	Propranolol	2
Jephson et al. [18]	2009	1	Propranolol	2
Mistry and Tzifa [24]	2010	1	Propranolol	2
Rosbe et al. [25]	2010	3	Propranolol	1–2
Truong et al. [19]	2010	6	Propranolol	2
Truong et al. [26]	2010	1	Propranolol	2
Maturo and Hartnick [27]	2010	2	Propranolol	2
Blanchet et al. [17]	2010	3	Acebutolol	8
Canadas et al. [15]	2010	1	Propranolol	2
Leboulanger et al. [14]	2010	14	Propranolol + Acebutolol	2–3

would induce the release of pro-angiogenic factors (VEGF, bFGF, etc.) stimulating the proliferation of an endothelial cell clone and resulting in the formation of an IH. Beta-blockers appear to act by inhibiting the secretion of these factors, which stops pathological cell proliferation, and also induces forced apoptosis [5,11–13].

In practice, the efficacy of propranolol on IH is spectacular, as regression of the tumour may sometimes be observed within a few hours after the first dose [1].

Review of the literature and current indications

Efficacy of β -blockers

Many articles reporting the efficacy of β -blockers on laryngo-tracheal IH have been published since 2009: about 40 cases

have been reported (Table 1). The response to treatment, evaluated by clinical examination and especially endoscopic assessment, is rapid and significant (Figs. 4 and 5) [14]. Two treatment-refractory cases in these sites have been reported to date [14,15], including one case after premature discontinuation of treatment. These two patients were subsequently treated by conventional surgical resection. Although it is too early to determine precise figures, β -blockers are considered to be very effective on laryngo-tracheal IH, but adverse effects of treatment are not rare (at least five out of 40 cases) although benign.

Precautions for use

The protocol of introduction of β -blockers in children with IH was rapidly defined [9]. It consists of looking for any contraindications to treatment (cardiac conduction block,



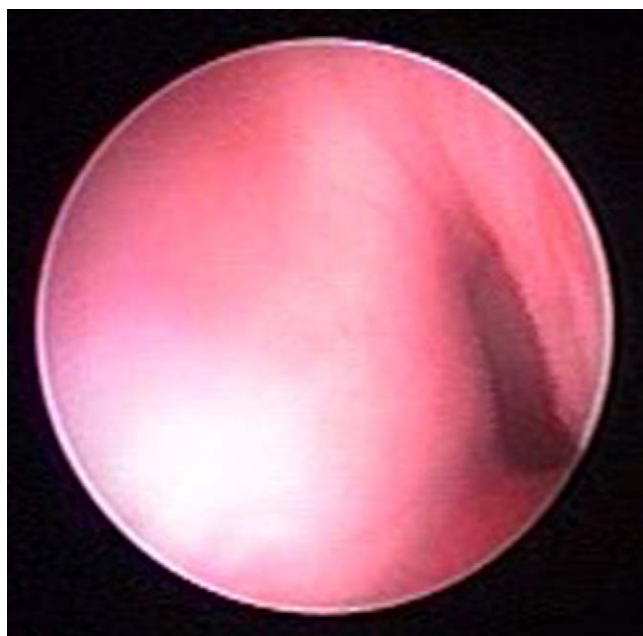

Figure 4 Endoscopic view of the subglottic region of a 4-month-old female infant with a very large left posterolateral subglottic IH, causing almost 90% obstruction.



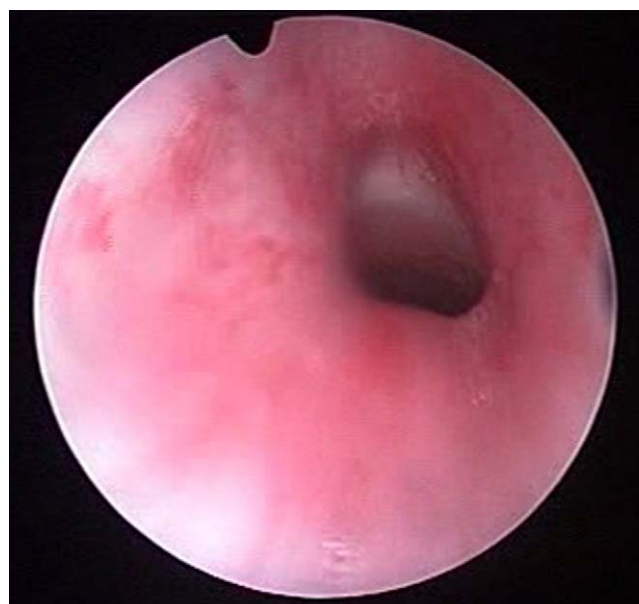

Figure 5 Endoscopic view of the subglottic region; same patient as in Fig. 4: appearance of the lesion after 2 weeks of treatment with propranolol. Residual obstruction estimated to be 20%.

ventricular failure, etc.) and detecting any early adverse effects. There is no minimum age for initiation of treatment, but hospitalisation for several days is justified in infants with sometimes severely obstructive lesions. A paediatric cardiology consultation, ECG and echocardiography are required before starting treatment.

Treatment is initiated at a low dose, in three divided doses per day. The starting dosage is usually 0.5 mg/kg per day in three divided doses, but can be increased to 1 mg/kg per day after 48 hours when treatment is well tolerated (surveillance of heart rate, blood pressure, and capillary blood glucose because of the risk of hypoglycaemia) [16]. The dosage is adjusted by steps of 0.5 to 1 mg/kg every 48 hours, as the effective dose is generally situated between 2 and 3 mg/kg per day in three divided doses. An oral suspension form of propranolol, adapted to children, is currently being developed for the French market and should be available soon.

Bronchospasm is generally only observed in children with pre-existing bronchial hyperreactivity [9]. However, a cardioselective β -blocker (acebutolol) can be used, while the concomitant use of inhaled bronchodilators should be limited to patients in whom they are absolutely necessary [17].

Dose and duration of treatment

The effective dose is generally situated between 2 and 3 mg/kg per day in three divided doses. In refractory cases, the dosage can be increased to 4 mg/kg per day in three divided doses. Most authors recommend maintenance of treatment until the end of the IH growth period, i.e. at least until the age of one year for some authors, and until the age of 18 months for most authors, as relapses after premature discontinuation of treatment and cases of secondary resistance have been described [14,15].

Current indications

Although the series published to date are only descriptive case reports, the superiority of β -blockers for the treatment of IH of the upper airways is now generally accepted. To date, about 30 patients treated by β -blockers alone have been reported in the literature, with excellent results [14,18–20].

Beta-blockers are now indicated as first-line treatment for IH in children, with the following exceptions:

- very rare formal contraindications to β -blockers, in which conventional treatment should be preferred;
- small, unilateral, isolated, minimally active subglottic angiomatous, in which the benefit–risk ratio of a single endoscopic procedure must be weighed up against that of drug treatment for several months.

A short course of high-dose corticosteroid therapy can be considered in patients with severe respiratory signs, until β -blocker therapy becomes effective. Finally, endoscopic or open surgery may be indicated in acute situations (emergency disobstruction) or to treat cases refractory to β -blockers [20–22].

Propranolol or acebutolol

Very few patients have been treated to date with acebutolol alone, but with good results [17]. As this molecule, with fewer peripheral effects, should theoretically induce fewer adverse effects than propranolol, it could possibly be preferred as first-line treatment. Nevertheless, rigorous clinical trials are necessary to compare the respective efficacy of these two molecules.

Conclusion

Propranolol has transformed the prognosis and management of laryngotracheal IH. Surgery no longer appears to be justified as first-line treatment, but should be reserved for difficult, refractory cases, or in the case of absolute contraindications to all β -blockers. Long-term corticosteroid therapy and prolonged treatment with interferon or vincristine are clearly a thing of the past. Although practice guidelines are still incomplete, the use of β -blockers has considerably simplified the therapeutic management of laryngotracheal IH.

Disclosure of interest

The authors declare that they have no conflicts of interest concerning this article.

References

- [1] Leaute-Labreze C, Dumas de la Roque E, Hubiche T, et al. Propranolol for severe hemangiomas of infancy. *N Engl J Med* 2008;358:2649–51.
- [2] Enjolras O, Soupre V, Picard A. Classification of superficial vascular anomalies. *Presse Med* 2010;39:457–64.
- [3] Garabedian E, Bobin S, Monteil J, et al. ORL de l'Enfant. Flammarion Médecine-Sciences; 2006.
- [4] Frieden IJ, Haggstrom AN, Drolet BA, et al. Infantile hemangiomas: current knowledge, future directions. Proceedings of a research workshop on infantile hemangiomas, April 7–9, 2005, Bethesda, Maryland, USA. *Pediatr Dermatol* 2005;22:383–406.
- [5] Lopez Gutierrez JC, Avila LF, Sosa G, et al. Placental anomalies in children with infantile hemangioma. *Pediatr Dermatol* 2007;24:353–5.
- [6] Leaute-Labreze C, Sans-Martin V. Infantile hemangioma. *Presse Med* 2010;39:499–510.
- [7] Rahbar R, Nicollas R, Roger G, et al. The biology and management of subglottic hemangioma: past, present, future. *Laryngoscope* 2004;114:1880–91.
- [8] Frishman WH. Fifty years of beta-adrenergic blockade: a golden era in clinical medicine and molecular pharmacology. *Am J Med* 2008;121:933–4.
- [9] Siegfried EC, Keenan WJ, Al-Jureidini S. More on propranolol for hemangiomas of infancy. *N Engl J Med* 2008;359:2846 [author reply -7].
- [10] Denoyelle F, Le Boulanger N, Enjolras O, et al. Role of Propranolol in the therapeutic strategy of infantile laryngotracheal hemangioma. *Int J Pediatr Otorhinolaryngol* 2009;73:1168–72.
- [11] Bigorre M, Van Kien AK, Valette H. Beta-blocking agent for treatment of infantile hemangioma. *Plast Reconstr Surg* 2009;123:195e–6e.

- [12] Jinnin M, Ishihara T, Boye E, et al. Recent progress in studies of infantile hemangioma. *J Dermatol* 2010;37:283–98.
- [13] Storch CH, Hoeger PH. Propranolol for infantile haemangiomas: insights into the molecular mechanisms of action. *Br J Dermatol* 2010;163:269–74.
- [14] Leboulanger N, Fayoux P, Teissier N, et al. Propranolol in the therapeutic strategy of infantile laryngotracheal hemangioma: a preliminary retrospective study of French experience. *Int J Pediatr Otorhinolaryngol* 2010;74:1254–7.
- [15] Canadas KT, Baum ED, Lee S, et al. Case report: treatment failure using propranolol for treatment of focal subglottic hemangioma. *Int J Pediatr Otorhinolaryngol* 2010;74:956–8.
- [16] Bonifazi E, Acquafredda A, Milano A, et al. Severe hypoglycemia during successful treatment of diffuse hemangiomas with propranolol. *Pediatr Dermatol* 2010;27:195–6.
- [17] Blanchet C, Nicollas R, Bigorre M, et al. Management of infantile subglottic hemangioma: acebutolol or propranolol? *Int J Pediatr Otorhinolaryngol* 2010;74:959–61.
- [18] Jephson CG, Manunza F, Syed S, et al. Successful treatment of isolated subglottic haemangioma with propranolol alone. *Int J Pediatr Otorhinolaryngol* 2009;73:1821–3.
- [19] Truong MT, Perkins JA, Messner AH, et al. Propranolol for the treatment of airway hemangiomas: a case series and treatment algorithm. *Int J Pediatr Otorhinolaryngol* 2010;74:1043–8.
- [20] Zimmermann AP, Wiegand S, Werner JA, et al. Propranolol therapy for infantile haemangiomas: review of the literature. *Int J Pediatr Otorhinolaryngol* 2010;74:338–42.
- [21] Denoyelle F, Garabedian EN. Propranolol may become first-line treatment in obstructive subglottic infantile hemangiomas. *Otolaryngol Head Neck Surg* 2010;142:463–4.
- [22] Tan ST, Itinteang T, Leadbitter P. Low-dose propranolol for infantile haemangioma. *J Plast Reconstr Aesthet Surg* 2010.
- [23] Buckmiller LM. Propranolol treatment for infantile hemangiomas. *Curr Opin Otolaryngol Head Neck Surg* 2009;17:458–9.
- [24] Mistry N, Tzifa K. Use of propranolol to treat multicentric airway haemangioma. *J Laryngol Otol* 2010;1–4.
- [25] Rosbe KW, Suh KY, Meyer AK, et al. Propranolol in the management of airway infantile hemangiomas. *Arch Otolaryngol Head Neck Surg* 2010;136:658–65.
- [26] Truong MT, Chang KW, Berk DR, et al. Propranolol for the treatment of a life-threatening subglottic and mediastinal infantile hemangioma. *J Pediatr* 2010;156:335–8.
- [27] Maturo S, Hartnick C. Initial experience using propranolol as the sole treatment for infantile airway hemangiomas. *Int J Pediatr Otorhinolaryngol* 2010;74:323–5.