INDIAN HEART JOURNAL 68 (2016) \$274-\$275



Available online at www.sciencedirect.com

ScienceDirect

journal homepage: www.elsevier.com/locate/ihj



Case Reports

Varicella myopericarditis mimicking acute myocardial infarction with ARDS – A rare association in an immunocompetent young adult



Mayuresh Chaudhari ^{a,*}, Sonu Sharma ^a, Rajesh Kumar Jha ^a, Ramandeep Singh Ahuja ^b, Sandeep Bansal ^c

ARTICLE INFO

Article history: Received 24 March 2015 Accepted 18 August 2015 Available online 20 December 2015

Keywords: Varicella Myopericarditis Myocardial infarction

ABSTRACT

Primary varicella infection in an immunocompetent young adult is very rare, but it has a high mortality rate due to serious complications. We report a rare association of varicella pneumonia presenting in acute respiratory distress with mild chest pain, however with electrocardiographic and biochemical markers suggestive of acute ST elevation myocardial infarction. Coronary angiography was done to exclude infarction, serum antibody titers confirmed varicella, acyclovir was started, and ARDS was successfully treated with steroid pulse therapy and mechanical ventilator support. Early administration of antivirals and aggressive management of ARDS were thought to be necessary to overcome the potential life-threatening complications of varicella infection in adults. This case illustrates that not every MI is really MI.

© 2015 Cardiological Society of India. Published by Elsevier B.V. This is an open access article under the CC BY-NC-ND license (http://creativecommons.org/licenses/by-nc-nd/4.0/).

A 27-year-old gentleman with fever, chest pain, and vesiculopustular eruptions on face and trunk presented to ER with tachypnea. He was hemodynamically stable and cardiovascular examination was normal. There were diffuse bilateral crackles. Chest radiogram revealed bilateral fluffy infiltrates. Arterial blood gases revealed O₂ saturation of 82%, PaO₂/FiO₂ ratio <200 suggestive of ARDS. The patient was electively started on mechanical ventilatory support. Electrocardiogram revealed ST elevation in precordial leads¹ (Fig. 1). Laboratory investigations revealed leucocytosis, Troponin I 1.71 ng/ml, and BNP 2450 pg/ml. Bedside 2D echocardiogram revealed

global hypokinesia with EF 40% and minimal pericardial effusion. In view of suspicion of acute coronary syndrome, he was started on dual antiplatelet therapy and unfractionated heparin along with broad-spectrum antibiotics. On the fifth day, as soon as he was weaned off ventilator support, coronary angiogram was done which revealed normal epicardial coronaries (Fig. 2). A strong suspicion of viral myopericarditis was considered which was confirmed by elevated varicella IgM titer of 1.82 IU. Later, the patient was started on parenteral acyclovir and steroids for 7 days. Gradually, his symptoms resolved and he was discharged on aspirin 850 mg TDS for 4

E-mail address: cmayuresh24@gmail.com (M. Chaudhari).

http://dx.doi.org/10.1016/j.ihj.2015.08.026

^a Senior Resident, Department of Cardiology, VMMC & Safdarjung Hospital, New Delhi 110029, India

^b Assistant Professor, Department of Cardiology, VMMC & Safdarjung Hospital, New Delhi 110029, India

^c Head of Department, Department of Cardiology, VMMC & Safdarjung Hospital, New Delhi 110029, India

^{*} Corresponding author.

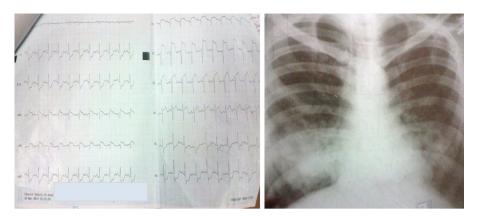

Fig. 1 - Electrocardiogram and X-ray chest on day 1 of hospitalization.

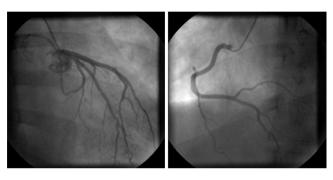

Fig. 2 – Coronary angiogram showing normal left and right coronary arteries.

weeks and oral acyclovir for 7 days with an uneventful follow-up period of 6 months. 1,2 The follow-up electrocardiogram at the time of discharge and after 3 months showed near complete resolution of ST-T changes, and also the 2D

echocardiogram at 3 months showed improvement in left ventricular function from 40% to 53%. Clopidogrel was discontinued at the time of discharge; however, the patient continued to take aspirin 75 mg once daily for 3 months after the initial high dose therapy for 4 weeks.

Conflicts of interest

The authors have none to declare.

REFERENCES

- De A, Myridakis D, Kerrigan M, Kiblawi F. Varicella myopericarditis mimicking myocardial infarction in a 17-year-old boy – a case report. Tex Heart Inst J. 2011;38: 288–290.
- Kelly E, Cullen G, McGurk C. When an MI is not an MI: a case of varicella zoster myocarditis. Cardiology. 2008;109:193–195.