

Studies of Cicatricial Pemphigoid Autoantibodies Using Direct Immunoelectron Microscopy and Immunoblot Analysis

Philippe Bernard, M.D., Catherine Prost, M.D., Véronique Lecerf, M.D., Liliane Intrator, B.A., Patrick Combemale, M.D., Christophe Bedane, M.D., Jean-Claude Roujeau, M.D., Jean Revuz, M.D., Jean-Marie Bonnetblanc, M.D., and Louis Dubertret, M.D.

Department of Dermatology (PB, CB, JMB), C.H.U. Dupuytren, Limoges; Departments of Dermatology (CP, VL, JCR, JR, LD) and Immunology (LI) and INSERM U 312 (CP, LD), Hôpital Henri Mondor, Créteil; and Department of Dermatology (PC), Hôpital d'instruction des Armées, Saint-Mandé, France.

We studied 11 consecutive patients with classical cicatricial pemphigoid (CP) using direct immunoelectron microscopy (IEM) and Western immunoblotting analysis. Direct IEM performed in the skin or gingival mucosa revealed in all 11 CP patients that immunoglobulins and complement deposits were usually thick and discontinuous along the dermoepidermal junction, mostly localized on the lamina densa and occasionally in the lamina lucida. By direct IEM, the ultrastructural aspect in CP differs from the pattern observed in bullous pemphigoid (BP) and from that of chronic epidermolysis bullosa acquisita (EBA). Nine CP patients were studied by Western immunoblotting and, of these nine, only two had detectable anti-basement membrane zone (BMZ) anti-

bodies by indirect immunofluorescence on salt-split skin. By immunoblotting performed on protein extracts of heat-separated epidermis, eight out of the nine CP sera specifically reacted with two protein bands of approximately 230–240 kD and 180 kD, similar to those recognized by BP sera in co-migration experiments. By immunoblotting on skin BMZ extracts, none of these nine CP sera recognized the 290-kD major polypeptide of EBA antigen. Taken together, these results suggest that, in CP, the target-antigen, as identified on immunoblots, is similar to BP antigen, but with an abnormal expression within the dermoepidermal junction of patients, which may in part explain the scarring course of the disease. *J Invest Dermatol* 94:630–635, 1990

Cicatricial pemphigoid (CP) is an uncommon variant of autoimmune subepidermal bullous disease characterized by scar formation, primarily involving oral and ocular mucous membranes and, less frequently, the skin [1,2]. As in bullous pemphigoid (BP) and epidermolysis bullosa acquisita (EBA), patients with CP have in vivo-bound immunoglobulins and/or complement along the basement membrane zone (BMZ) of affected tissues. Although the disease is probably the result of an autoimmune process, sera from CP patients show very inconstantly circulating anti-BMZ autoantibo-

dies by indirect immunofluorescence (IIF) on normal human skin [3]. In addition, only a little information is available concerning the target-antigen(s) of the dermo-epidermal junction (DEJ) which are involved in CP. On one hand, previous direct immunoelectron microscopy (IEM) studies of patients with CP reveal localization of the immunoreactants within lamina lucida of the DEJ [4,5], a pattern similar to that reported in cases of BP [6,7]. But, direct immunofluorescence studies on mechanically induced suction blisters performed by Fine et al suggested that, despite a common localization within the lamina lucida of the DEJ, the antigen involved in CP may be distinct from the BP antigen [5]. The same authors confirmed these findings using indirect immunofluorescence on salt-split skin, and even suggested the presence of at least two CP antigens [8]. On the other hand, preliminary western blot analysis on protein bands from normal human epidermis [9,10] suggested that both CP and BP autoantibodies could recognize a 240-kD band, which represents the major determinant of BP antigen [11]. In the present work, we analyzed both ultrastructural and biochemical features of involved target-antigens in 11 patients with CP. For this study, we performed direct IEM to determine the ultrastructural in vivo localization of immunoreactants. In addition, sera of these patients were studied by western immunoblotting on protein extracts from both heat-separated normal epidermis and skin BMZ to partially characterize the target antigen(s) recognized by CP autoantibodies.

MATERIALS AND METHODS

Patients Eleven consecutive patients (seven female, four male) with a mean age of 70.3 years (range, 26–88) who met the clinical and immunopathologic diagnosis criteria of CP were studied.

Manuscript received August 1, 1989; accepted for publication November 27, 1989.

A preliminary report of this work was presented at the Tricontinental ESDR-JSID-SID meeting, Washington, D.C., April 26–30, 1989.

This work was supported in part by grants from the Fondation des Laboratoires Roche Posay, La Roche Posay, France.

Reprint requests to: Dr. Philippe Bernard, Service de Dermatologie, C.H.U. Dupuytren, 2, avenue Alexis Carrel, 87042 Limoges Cedex, France.

Abbreviations:

- BMZ: basement membrane zone
- BP: bullous pemphigoid
- CP: cicatricial pemphigoid
- DAB: diaminobenzidine
- DEJ: dermo-epidermal junction
- EBA: epidermolysis bullosa acquisita
- IEM: immunoelectron microscopy
- IIF: indirect immunofluorescence
- PAGE: polyacrylamide gel electrophoresis
- SDS: sodium dodecyl sulfate

Among the patients with subepidermal bullous disease demonstrating *in vivo* immunoglobulins and/or complement deposits along the BMZ of epidermis, we selected those with classical CP on the basis of 1) the predilection for mucosal involvement (especially oral and ocular) contrasting with a less important skin involvement, and 2) the chronic and scarring course. Clinical and immunopathologic data are summarized in Table I. Ocular lesions included conjunctival blisters, symblepharon, or symblepharon. Oral involvement was characterized by erosions, blisters within the oral cavity, and/or desquamative gingivitis. Genital lesions included chronic erosions and/or blisters of the external genitalia. Skin involvement always predominated on the face, head, and trunk, and consisted of rare blisters, leading to persistent erosions which healed with atrophic scars. Immunofluorescence data are summarized in Table I. By direct immunofluorescence, six out of 11 CP patients also had linear IgA deposits along the BMZ in addition to IgG and C3 (Table I).

Sera Sera were obtained from nine out of the 11 CP patients, at time of diagnosis, and stored at -70°C until used for IIF or western immunoblotting studies. Sera from patients with typical clinical, immunologic, and immunoelectron microscopic features of BP ($n = 10$) and EBA ($n = 3$), and from healthy subjects ($n = 20$) served as controls. By standard IIF [12] on normal human skin, none of the patients had circulating anti-BMZ antibodies. Using IIF on 1.0 M NaCl separated skin [13], two CP patients had circulating anti-BMZ antibodies, of the IgG class, at a low titer (1:40), with a mixed (both epidermal and dermal side) staining pattern (patient number 4) or an epidermal side staining (patient number 11). EBA sera which contained anti-BMZ antibodies ($n = 3$) bound to the base of the split skin, at titers of 1:10 to 1:40, whereas BP sera bound to the roof.

Immunoelectron Microscopy Biopsies were obtained from peribullous skin, and/or from gingival mucosa (patients numbers 2 and 7) and processed according to a previously described direct IEM technique [14]. In brief, five 0.7-mm-thick slices of skin were obtained from each 6-mm punch biopsy with a specially designed hand microtome [15]. The slices were incubated with peroxidase-conjugated anti-human γ and α goat polyclonal antibodies (Institut Pasteur, Marnes la Coquette, France), and anti-human C3 rabbit polyclonal antibody (Dako Laboratories) at a dilution of 1:10. As controls, two slices from each patient's biopsy were respectively incubated with anti-human anti- μ goat polyclonal antibody (Institut Pasteur, Marnes la Coquette, France) and with Hank's medium. Direct IEM study of skin samples from healthy subjects, and from patients with typical bullous pemphigoid (BP) or epidermolysis bullosa acquisita (EBA) served as additional controls. All the ultrathin sections were examined without staining, with a Philips EM 301 electron microscope.

Western Immunoblotting

Preparation of Epidermal Extracts Surgical specimens from dermolipectomy of normal human skin were used as sources of skin. Dermo-epidermal separation was obtained by heating [16]. Epidermal proteins were extracted in 65 mM Tris-HCl (pH 6.8) buffer containing 2% SDS, 10 mM ethylenediamine tetraacetate, 2 mM phenylmethyl sulfonyl fluoride and 0.01 mg/ml of the following protease inhibitors: pepstatin, antipain, chymostatin, and leupeptin (Sigma Chemical Co.) The homogenate was ultrasonicated (4×15 sec), then centrifuged at 10,000 g for 20 min.

Preparation of Skin BMZ Extracts Skin BMZ extracts, which contain the EBA antigen as defined by Woodley et al [17], were prepared from surgical specimens of normal human skin, according to the method of Stanley et al [18]. In brief, skin was incubated in 1.0 M NaCl containing 1 mM phenylmethyl sulfonyl fluoride and 2 mM ethylenediamine tetraacetate, at 4° for 72 h, after which the epidermis was removed. Then, the skin BMZ was extracted for 1 h at room temperature with a 0.065 M Tris-HCl pH 6.8 buffer containing 2% SDS, 8 M urea, 0.1 M dithiothreitol, 1 mM phenylmethyl sulfonyl fluoride, and 2 mM ethylenediamine tetraacetate.

SDS-PAGE and Western Immunoblotting Epidermal and skin BMZ extracts were subjected to a SDS-PAGE as described by Laemmli [19] after reduction with 0.1 M dithiothreitol, using slab gels with 5% polyacrylamide. Then, epidermal and skin BMZ protein extracts were electrophoretically transferred onto nitrocellulose paper as described by Towbin [20], and stained by the peroxidase method using a peroxidase-conjugated anti-human IgG (H + L) goat antibody (Institut Pasteur, Marnes la Coquette, France), with CP and control sera as previously described [21]. Sera were tested at least twice at the dilutions of 1:50 and 1:100.

RESULTS

Direct Immunoelectron Microscopy Table II summarizes the results of direct IEM studies in CP patients. In each patient concordant results were obtained from skin or buccal mucosa (patient number 2), and from different biopsy samples incubated with anti- γ , α , or C₃. Diaminobenzidine (DAB) deposits were always localized on the lamina densa, which consequently disappeared under them (Fig 1). DAB deposits were seen both on the lamina densa and in lamina lucida in eight out of the 11 patients (Figs 1 and 2). They were only located on the lamina densa in one case (patient 10). Finally, in two patients (numbers 1 and 2), deposits overflowed under the lamina densa in the anchoring fibril zone (Fig 3). When a dermoepidermal separation occurred, it was in lamina lucida, and deposits were distributed on both the dermal and the epidermal side (Fig 4). A striking feature was that DAB deposits were usually very thick (Fig 1), but irregular in thickness and discontinuous along the

Table I. Cicatricial Pemphigoid: Clinical and Immunofluorescence Data

Patient Number/Sex/Age	Skin Bullae	Mucosal Involvement	Scar	Milia	Direct IF			Indirect IF
					IgG	IgA	C3	
1/M/62	rare	oral, ocular	+	+	+	+	+	—
2/M/76	rare	oral, ocular	+	—	+	+	+	—
3/M/76	numerous	oral, ocular	+	+	+	+	+	—
4/M/84	rare	oral, genital	+	—	+	+	+	—
5/F/72	rare	oral	+	+	+	—	+	1:40 ^a
6/F/75	rare	oral, ocular	+	—	+	+	+	nd ^b
7/F/26	absent	oral ^c	+	—	—	—	+	—
8/F/80	rare	oral	+	+	+	—	+	nd
9/F/88	rare	oral, genital	+	—	+	+	+	—
10/F/59	rare	oral, genital	+	—	+	—	+	—
11/F/78	rare	oral	+	+	—	—	+	1:40 ^a

^aPositive only when performed on 1.0 M salt-split skin as described by Gammon [12].

^bNot done.

^cDesquamative gingivitis.

Table II. Direct Immunoelectron Microscopy Data of Patients with Cicatricial Pemphigoid

Patient Number	Localization of the Immunoreactants		
	LL ^a	LD ^b	AFz ^c
1	—	+	+
2	+	+++	+
3	+	++	—
4	+	+	—
5	+	+	—
6	+	+	—
7	+	+	—
8	+	+	—
9	+	+	—
10	—	+	—
11	+	+	—

^aLamina lucida.^bLamina densa.^cAnchoring fibril zone.

DEJ (Figs 2 and 3). This ultrastructural aspect of *in vivo* bound immunoreactants in CP differs from the pattern observed in BP, in which deposits are less thick, generally more continuous, in the lamina lucida above a well-visible lamina densa (Fig 5). The direct IEM aspect of CP patients also differs from that of chronic EBA, in which DAB deposits are very thick and localized mostly below the lamina densa. No DAB deposit was found in biopsy samples from normal subjects.

Western Immunoblotting Table III summarizes the results of the western immunoblotting experiments. By immunoblotting on



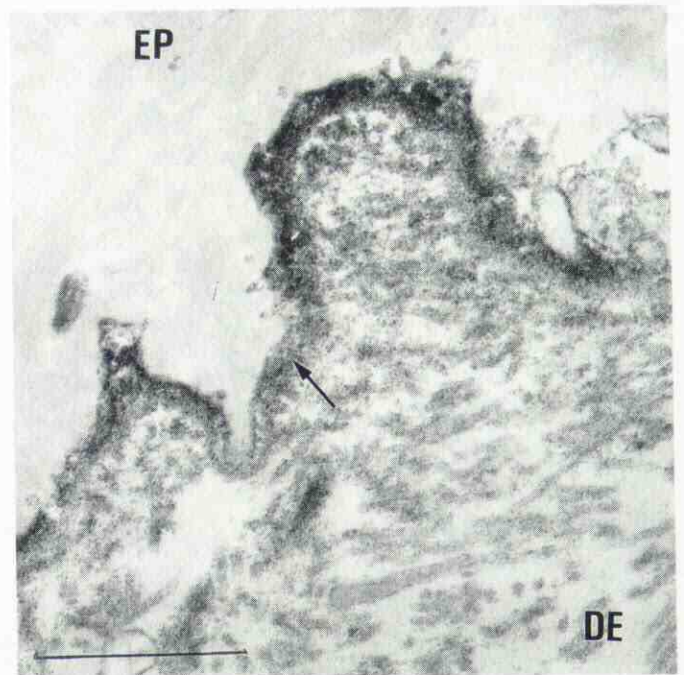

A

B

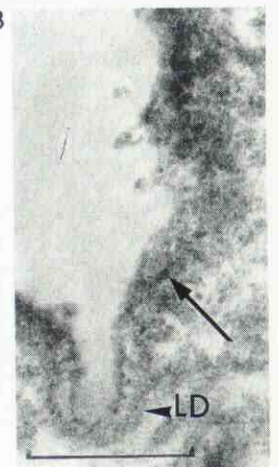

Figure 2. Direct immunoelectron microscopy (CP patient number 11): DAB deposits (arrow) are distributed both on the lamina densa (LD) and in the lamina lucida. Deposits are irregular in thickness and even discontinuous along the dermo-epidermal junction. A: magnification $\times 28,000$; bar, 1μ . B: magnification $\times 90,000$; bar, 0.25μ .



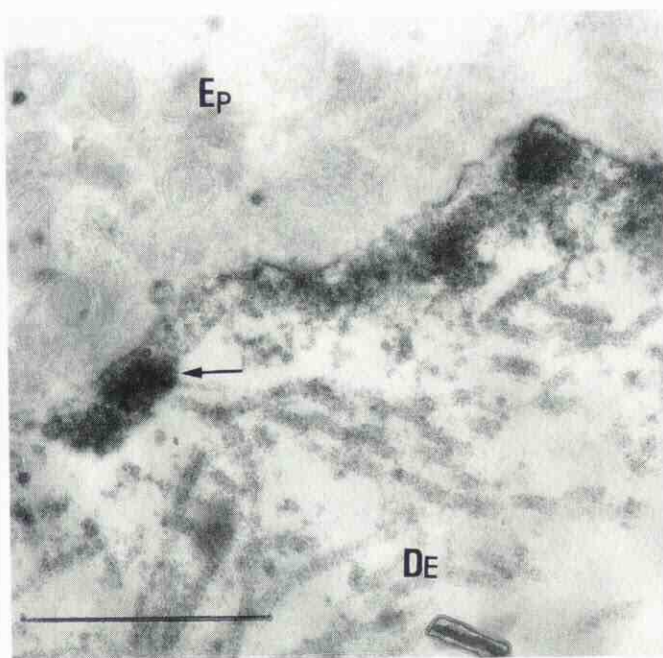

A

B

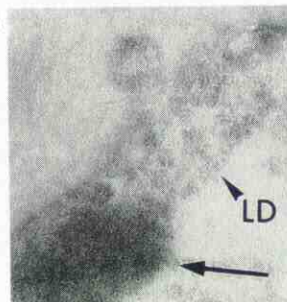

Figure 1. Direct immunoelectron microscopy (CP patient number 7): thick immunodense deposits (arrow) are mostly located on the lamina densa (LD), and partly obscure the lamina lucida. Note that lamina densa is markedly thickened in areas without deposits (B). A: magnification $\times 33,600$; bar, 1μ . B: magnification $\times 90,000$; bar, 0.25μ .

protein bands of heat-separated normal epidermis, circulating antibodies were demonstrated in sera of eight of the nine tested CP patients. Six CP sera specifically labeled a band of approximately 240 kD, which usually appeared similar to that recognized by most BP sera in co-migration experiments (Fig 6), and represents the major determinant of BP antigen [11]. Depending on experiments, the staining pattern of this 240-kD band by some CP sera (from patients 2 and 9) was not strictly identical to that obtained with BP sera (as shown in Fig 7). Three CP sera labeled an additional broad band of approximately 180 kD, similar to a minor determinant recognized by some BP sera in co-migration experiments (Fig 6). As previously discussed [21], our calculation of the Mr of this 180-kD band was generally slightly lower (in a 165–180 kD range) than reported by Labib et al [9]. But since the Mr are roughly estimated anyway, we have chosen to label the Mr the same as Labib et al to prevent confusion. In addition, two CP sera reacted only with this 180-kD band. By western immunoblotting, reactivity of CP sera was often faint, when compared to that of BP sera (Fig 6). However, three CP sera demonstrated a strong positivity on immunoblots (as indicated by ++ in Table III), which, in some experiments, were at least greater than the reactivity of the control BP sera (lane 2 in Fig 7A). Since none of normal sera recognized these bands, the 240- and 180-kD bands appeared specific for both BP and CP sera. Finally, by immunoblotting performed on BMZ extracts of normal human

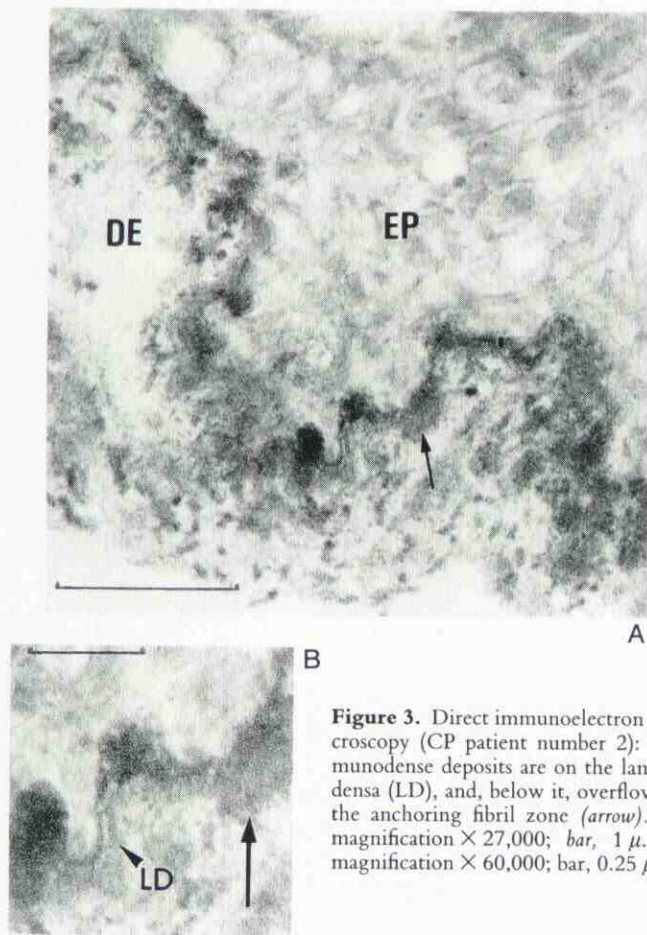

Figure 3. Direct immunoelectron microscopy (CP patient number 2): immunodense deposits are on the lamina densa (LD), and, below it, overflow in the anchoring fibril zone (arrow). A: magnification $\times 27,000$; bar, $1\ \mu$. B: magnification $\times 60,000$; bar, $0.25\ \mu$.

skin, no CP sera bound the 290-kD polypeptide of EBA antigen, whereas EBA sera did stain this band (Fig 7).

DISCUSSION

CP is a relatively rare form of autoimmune subepidermal bullous disease with *in vivo* bound immunoglobulins and complement along the BMZ of the epidermis and/or the mucosae. As opposed to

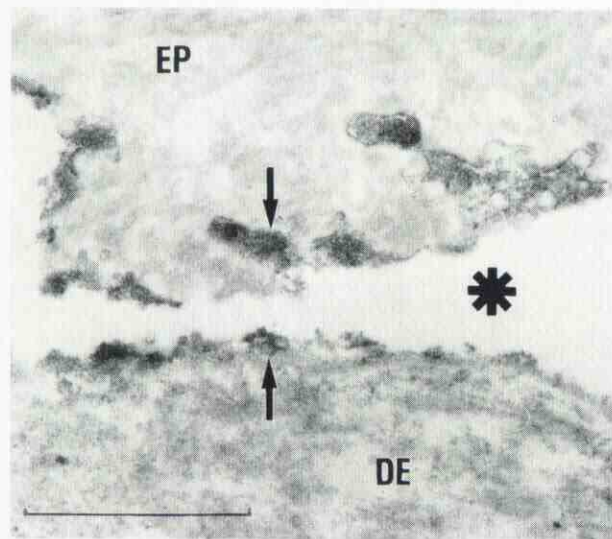

Figure 4. Direct immunoelectron microscopy (CP patient number 9): area of spontaneous dermo-epidermal cleavage in lamina lucida (asterisk). Immunodense deposits are on both epidermal and dermal sides (arrow). Magnification $\times 33,000$; bar, $1\ \mu$.

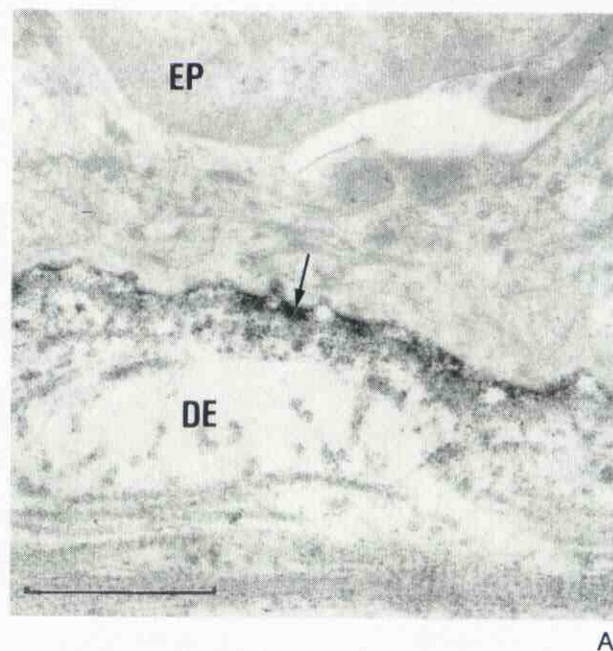

Figure 5. Direct immunoelectron microscopy of a BP patient: DAB deposits (arrow) are located in the lamina lucida. The lamina densa (LD) is well identified below immune deposits. A: magnification $\times 28,000$; bar, $1\ \mu$. B: magnification $\times 60,000$; bar, $0.25\ \mu$.

BP, patients with CP have a particular predilection for mucosal involvement and a scarring course, and a low prevalence of detectable anti-BMZ antibodies by IIF using both normal human skin and oral mucosa as substrates [1,5]. This last point represents a handicap for the characterization of the target antigen involved in CP. Consequently, a direct IEM procedure is most suitable to investigate, in a non-selected group of CP patients, the *in vivo* localization of the involved target antigen. In this study, we used a direct IEM technique, whose results in a large series of patients with subepidermal autoimmune bullous disease have been recently reported in detail [15]. This technique permits a satisfactory preservation of the ultrastructural morphology, without freezing. Our results show that, *in vivo*, CP autoantibodies are on a target antigen which appears localized not only in the lamina lucida, but mostly on the

Table III. Western Immunoblotting Data of Patients with Cicatricial Pemphigoid

Patient Number	Protein bands (kD) Identified by Immunoblotting ^a			
	Epidermal Extracts		Skin BMZ Extracts	
	240	180	290	145
1	+	—	—	—
2	+	+	—	—
3	+	+	—	—
4	—	++	—	—
6	++	—	—	—
8	—	—	—	—
9	++	—	—	—
10	+	+	—	—
11	—	+	—	—

^aScored by visual comparison, from at least two determinations.

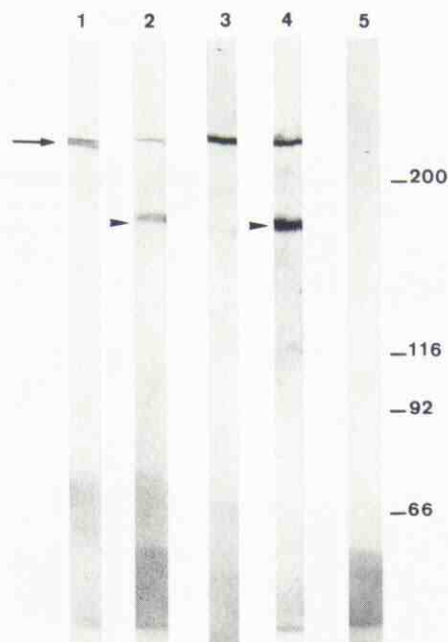

Figure 6. Immunoblot on identical lanes of heat-separated epidermal extract stained with CP sera (from patient number 1 on lane 1, and patient number 10 on lane 2), BP sera (lanes 3 and 4), and normal human serum (lane 5). Concurrently electrophoresed standards are indicated at right (kD). Two protein bands are specifically recognized by both CP and BP sera in this co-migration experiment: the 240-kD major polypeptide of BP antigen (arrow) and the 180-kD minor epitope of BP antigen (arrowhead). Here, the staining of these bands by CP sera is significantly fainter than obtained with BP sera.

lamina densa of the DEJ. This ultrastructural localization of the immunoreactants and their granular appearance have been previously noted by Albini et al in CP, who also observed, by place, the destruction of the lamina densa [22].

Similarly, in the Brunstig-Perry variant of CP, Murata et al have found that immunoreactants were localized in lamina lucida and occasionally extended on lamina densa and beyond, to the uppermost part of the dermis [23]. In addition, previous immunofluorescence studies of Fine et al had shown that CP autoantibodies could stain the base of a salt split skin, suggesting a deep localization of the CP antigen within the lamina lucida and/or on lamina densa [8]. In addition, the lamina densa is often abnormal, either duplicated, or partly or totally destroyed as previously reported [24,25]. This involvement of the lamina densa may explain the susceptibility to scar formation in CP. In our experience, the ultrastructural distribution of the immunoreactants in CP perceptibly differs from that observed by direct IEM in BP [6,7,15,22], in which they are exclusively localized within the lamina lucida. These differences by direct IEM had not been clearly reported by other investigators for whom DAB deposits were exclusively located within the lamina lucida, above the lamina densa, as in BP [4,5,26]. This discrepancy with our IEM data might be due to technical differences, in particular the freezing of skin biopsies before the incubation with the immunoreactants in previous studies [5,26]. On the contrary, our IEM data of CP patients are quite similar to those reported by Briggaman et al in the inflammatory stage of EBA [27]. But patients at this initial stage of EBA have generalized or acral distribution of blisters, without scarring, a clinical presentation quite distinct from that of our CP patients at the time of IEM study. In addition, unlike CP, sera of patients at this inflammatory stage of EBA contained circulating anti-BMZ antibodies demonstrable by IIF in most cases and recognized the 290-kD and 145-kD protein bands of EBA antigen by western immunoblotting [27].

So, the direct IEM pattern described in our study is not entirely specific for CP, that is, making essential the western blot analysis of

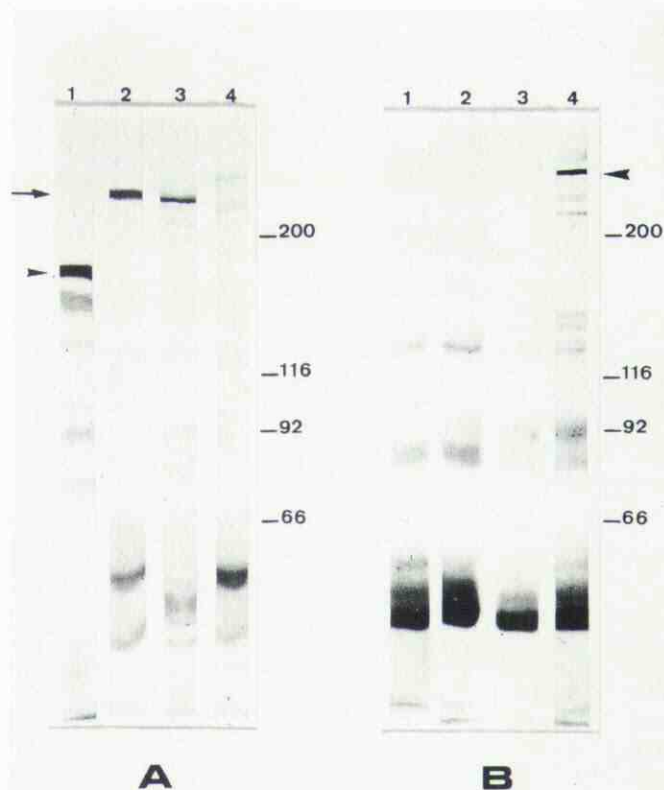

Figure 7. Comparison of heat-separated epidermal extract (A) and skin-BMZ extract (B) stained with identical sera. Concurrently run standards are indicated at right (kD). The following sera were tested: CP sera on lanes 1 and 2 (from patients numbers 4 and 9, respectively), BP serum on lane 3, and EBA serum on lane 4. In A, the arrow indicates the 240-kD major polypeptide of BP antigen and the small arrowhead indicates the 180-kD minor epitope of BP antigen. In that experiment, the staining pattern of the 230–240 kD band obtained with the tested CP (lane 2) and BP (lane 3) sera is not fully identical. In B, the 290-kD major polypeptide of the EBA antigen (large arrowhead) is only stained by the EBA serum (lane 4), but not by CP or BP sera.

sera against both epidermal and skin BMZ extracts. Prior to this study, there have been two studies in which western immunoblotting data of CP patients have been reported [9,10]. In both of these studies, sera were only tested against epidermal extracts of heat-separated normal human epidermis. Four of the 11 tested CP sera reacted with a 240-kD band, which represents the major determinant of BP antigen. An additional 120-kD band was recognized by two CP sera [10], but six out of the 11 tested CP sera did not react with any bands. In our study, six out of nine CP sera recognized a band in the 230–240-kD range, as did most sera from patients with classical BP. But, some CP sera (from patients 2 and 9) showed by immunoblotting differences of the staining pattern of this 240-kD band when compared with BP sera (as shown in Fig 7). This could be due to minor biochemical differences of the target-antigen involved in CP and BP. But it could also signify binding of autoantibodies to an epitope unrelated to BP antigen, in some cases of CP. Further investigations (using immunoprecipitation procedures) are in progress to clarify this point. We also found that CP sera could react with a broad band of approximately 180 kD, which represents a minor epitope of BP antigen, as detected by immunoblotting [9,10]. None of our nine CP sera recognized the previously reported 120 kD [10]. In our CP patients, there was no obvious relation between the detection of the 180- or 240-kD bands on immunoblots and the deepness of the ultrastructural localization of immunoreactants by direct IEM. We also tested the CP sera by western immunoblotting on skin BMZ extracts of normal human skin to

determine whether these sera did recognize the EBA antigen or not. In these experiments, none of the CP sera reacted with the 290-kD or the 145-kD bands which defined the EBA antigen. Taking together these results, we conclude that antigen(s) involved in CP are at least partially identical to BP antigen and are distinct from EBA antigen. Finally, since CP sera generally did not reveal circulating anti-BMZ antibodies by IIF, their immunoblot analysis does confirm that the westernblot technique is more sensitive than IIF for the detection of autoantibodies against epidermal determinants [10,21,28].

Our westernblot data show that target antigens in CP are only present in protein extracts of normal human epidermis. Since proteins are extracted from epidermis after separation by heating, in which cleavage occurs in lamina lucida [16], one might conclude that target antigen(s) of CP is localized in the uppermost part of the lamina lucida of the DEJ in normal human skin and is identical to BP antigen, which is expressed in the hemidesmosomes of basal keratinocytes as well as within lamina lucida of normal human skin [6,7,15,29]. Unfortunately, our direct IEM data show that, in CP patients, immunoreactants are localized on lamina densa as well as in lamina lucida. Such a discrepancy between the *in vivo* localization (i.e., in the patients) of the target antigen as defined by direct IEM and its localization in normal skin has been recently reported by Horiguchi et al using both direct and indirect IEM analysis of BP patients [30]. As a conclusion, our study suggests that the target antigen involved in CP might be the BP antigen, but with an abnormal expression within the DEJ of patients with CP. Although further investigations are necessary to verify that hypothesis, it may explain, at least in part, the special scarring course of this disease.

The authors wish to thank Ms. Nadine Martin, Ms. Nathalie Durepaire, Mr. Jean-Marc Massé, and Mr. Sami Rafovitch for their technical assistance. We also wish to gratefully acknowledge Dr. Marc Larregue (Service de Dermatologie, CHU La Mileterie, Poitiers) for referring patient 8, and Dr. John Stanley (Dermatology branch, Bethesda) for providing one EBA serum.

REFERENCES

- Lever WF: Pemphigus and pemphigoid: a review of the advances made since 1964. *J Am Acad Dermatol* 1:2-30, 1979
- Ahmed AR, Hombal SM: Cicatricial pemphigoid. *Int J Dermatol* 25: 90-96, 1986
- Person JR, Rogers RS: Bullous and cicatricial pemphigoid: clinical, histopathologic and immunopathologic correlations. *Mayo Clin Proc* 52:54-64, 1977
- Nieboer C, Boersma DM, Woederman MJ: Immunoelectron microscopic findings in cicatricial pemphigoid: their significance in relation to epidermolysis bullosa acquisita. *Br J Dermatol* 106:419-422, 1982
- Fine JD, Neises GR, Katz SI: Immunofluorescence and immunoelectron microscopic studies in cicatricial pemphigoid. *J Invest Dermatol* 82:39-43, 1984
- Schaumburg-Lever G, Rule A, Schmidt-Ulrich B, Lever WF: Ultrastructural localization of *in vivo* bound immunoglobulins in bullous pemphigoid: a preliminary report. *J Invest Dermatol* 64:47-49, 1975
- Holubar K, Wolff K, Konrad K, Beutner EH: Ultrastructural localization of immunoglobulins in bullous pemphigoid skin. *J Invest Dermatol* 64:220-227, 1975
- Fine JD: Cicatricial pemphigoid, bullous pemphigoid and epidermolysis bullosa acquisita antigens: differences in organ and species specificities and localization in chemically-separated human skin of three basement membrane antigens. *Collagen Rel Res* 5:369-377, 1985
- Labib RS, Anhalt GJ, Patel HP, Mutasim DF, Diaz LA: Molecular heterogeneity of the bullous pemphigoid antigens as detected by immunoblotting. *J Immunol* 136:1231-1235, 1986
- Sarret Y, Reano A, Nicolas JF, Su H, Thivolet J: Bullous pemphigoid and cicatricial pemphigoid: immunoblotting detection of involved autoantigens. *Autoimmunity* 2:145-153, 1989
- Mueller S, Klaus-Kovtun V, Stanley JR: A 230-kD basic protein is the major bullous pemphigoid antigen. *J Invest Dermatol* 92:33-38, 1989
- Gammon WR: The immunopathology of bullous pemphigoid antibodies. In: Beutner EH, Chorzelski TP, Kumar V (eds.). *Immunopathology of the Skin*, 3rd ed. Wiley, New York, 1987, pp 323-336
- Gammon WR, Briggaman RA, Inman AO, Queen LL, Wheeler LE: Differentiating anti-lamina lucida and anti-sub lamina densa anti-BMZ antibodies by indirect immunofluorescence on 1.0 M sodium chloride-separated skin. *J Invest Dermatol* 82:139-144, 1984
- Prost C, Dubertret L, Fosse M, Wechsler J, Touraine R: A routine immunoelectron microscopic technique for localizing an autoantibody on epidermal basement membrane. *Br J Dermatol* 110:1-7, 1984
- Prost C, Labeille B, Chaussade V, Guillaume JC, Dubertret L: Immunoelectron microscopy in subepidermal auto-immune bullous diseases. *J Invest Dermatol* 89:567-573, 1987
- Peterson LL, Wuepper KD: Isolation and purification of a pemphigus vulgaris antigen from human epidermis. *J Clin Invest* 73:1113-1120, 1984
- Woodley DT, Briggaman RA, O'Keefe EJ, Inman AO, Queen LL, Gammon WR: Identification of the skin basement-membrane autoantigen in epidermolysis bullosa acquisita. *N Engl J Med* 310:1007-1013, 1984
- Stanley JR, Rubinstein N, Klaus-Kovtun V: Epidermolysis bullosa acquisita antigen is synthesized by both human keratinocytes and human dermal fibroblasts. *J Invest Dermatol* 85:542-545, 1985
- Laemmli UK: Cleavage of structural proteins during assembly of the head of bacteriophage T4. *Nature* 227:680-685, 1970
- Towbin H, Staacklin T, Gordon J: Electrophoretic transfer of proteins from polyacrylamide gels to nitrocellulose sheets: procedure and some applications. *Proc Natl Acad Sci USA* 76:4350-4354, 1977
- Bernard P, Didierjean L, Denis F, Saurat JH, Bonnetblanc JM: Heterogeneous bullous pemphigoid antibody: detection and characterization by immunoblotting when absent by indirect immunofluorescence. *J Invest Dermatol* 92:171-174, 1989
- Albini B, Holubar K, Shu S, Wolff K: Enzyme antibody method in immunodermatology. In: Beutner EH, Chorzelski TP, Bean SF (eds.). *Immunopathology of the Skin*. Wiley & Sons, New York, 1979, pp 93-134
- Murata Y, Mashiro T, Kumano K: Localized chronic pemphigoid of Brunsting-Perry. *Arch Dermatol* 119:921-924, 1983
- Hausser I, Fartasch M, Schleiermacher E, Anton-Lamprecht I: Disseminated cicatricial pemphigoid in a child and in an adult. Ultrastructural diagnostic criteria and differential diagnosis with special reference to acquired epidermolysis bullosa. *Arch Dermatol Res* 279:357-365, 1987
- Gallagher G, Shklar G: Oral involvement in mucous membrane pemphigoid. *Clin Dermatol* 5:18-27, 1987
- Hönigsman H, Stingl G, Holubar K, Wolff-Schreiner E, Konrad K, Wolff K: Autoantibodies and immune complexes in immunodermatoses. Mapping of fine structural binding sites (abstr). *J Invest Dermatol* 66:263, 1976
- Briggaman RA, Gammon WR, Woodley DT: Epidermolysis bullosa acquisita of the immunopathological type (dermolytic pemphigoid). *J Invest Dermatol* 85:79S-84S, 1985
- Reano A, Thivolet J, Staquet MJ, Fargier MC: Utilisation de la technique d'immunotransfert pour l'étude des anticorps présents dans le serum des malades atteints de pemphigoïde bulleuse. *Ann Dermatol Venerol* 115:11-18, 1988
- Mutasim DF, Takahashi Y, Labib RS, Anhalt GJ, Patel HP, Diaz LA: A pool of bullous pemphigoid antigen is intracellular and associated with the basal cell cytoskeleton-hemidesmosome complex. *J Invest Dermatol* 84:47-53, 1985
- Horiguchi Y, Inamura S: Discrepancy between the localization of *in-vivo* bound immunoglobulins in the skin and *in-vitro* binding sites of circulating anti-BMZ antibodies in bullous pemphigoid: immunoelectron microscopic studies. *J Invest Dermatol* 87:715-719, 1986