



## Merkel cell carcinoma in pelvic lymph nodes after surgical staging for endometrial cancer: A case report and review of the literature

Nikolaos Thomakos<sup>a</sup>, Dimitrios Zacharakis<sup>a,\*</sup>, Nikolaos Akrivos<sup>a</sup>, Flora Zagouri<sup>b</sup>, Maria Simou<sup>a</sup>, Aristotle Bamias<sup>b</sup>, Meletios-Athanassios Dimopoulos<sup>b</sup>, Alexandros Rodolakis<sup>a</sup>, Aris Antsaklis<sup>a</sup>

<sup>a</sup> First Department of Obstetrics and Gynecology, National and Kapodistrian University of Athens, "Alexandra" Hospital, Athens, Greece

<sup>b</sup> Department of Clinical Therapeutics, National and Kapodistrian University of Athens, "Alexandra" Hospital, Athens, Greece

### ARTICLE INFO

#### Article history:

Received 11 February 2012

Accepted 7 March 2012

Available online 5 April 2012

#### Keywords:

Merkel cell carcinoma

Neuroendocrine tumor

Pelvic lymph nodes

Endometrioid adenocarcinoma

### ABSTRACT

**INTRODUCTION:** Merkel cell carcinoma (MCC) is a rare malignant neuroendocrine tumor of the skin.

**PRESENTATION OF CASE:** We present a case of MCC in pelvic lymph nodes, revealed after surgical staging for endometrial cancer. A 54-year-old Caucasian woman presented to our department with a three-month history of postmenopausal bleeding. After proper preoperative evaluation, the patient underwent total abdominal hysterectomy, bilateral salpingo-oophorectomy and pelvic lymph node dissection. The pathology report confirmed the presence of a small, grade I, endometrioid adenocarcinoma and MCC in the pelvic lymph nodes. Primary site of the disease could not be retrieved. The tumor board decided adjuvant chemotherapy (carboplatin and etoposide) and close follow-up every 2 months. Our patient is alive with no evidence of disease 12 months after surgery.

**DISCUSSION:** It is noteworthy that 19% of the patients with MCC had lymph node metastasis with no apparent primary lesion. The mechanism of this regression remains unclear, although a higher apoptotic activity has been observed in MCC than other skin tumors. In addition, other co-malignancies have also been linked to MCC patients. The explanation for the frequent occurrence of other primary neoplasms in patients with MCC is still unclear. However, a reasonable cause could be an altered genetic profile or an immuno-compromised situation in these patients.

**CONCLUSION:** Further analytic investigations are needed to clarify the role of various factors in the spontaneous regression or not of this neuroendocrine tumor as well as in the simultaneous genesis of other primary carcinomas.

© 2012 Surgical Associates Ltd. Published by Elsevier Ltd. Open access under [CC BY-NC-ND license](http://creativecommons.org/licenses/by-nc-nd/3.0/).

### 1. Introduction

Merkel cell carcinoma (MCC) is a rare malignant neuroendocrine tumor of the skin, first described by Toker in 1972 as "trabecular carcinoma".<sup>1</sup> It mainly affects elderly Caucasians, presenting at an average age of 69 years with immunosuppressed patients being the most susceptible to the disease.<sup>2</sup> Sun-exposed areas of the skin as well as lower extremities appear to be most frequently involved. Local recurrences and dissemination to regional lymph nodes and distant organs (liver, lung, bones) are characteristics of this aggressive tumor.<sup>2</sup>

However, rare cases of MCC confined to a lymph node without an apparent primary site have been reported.<sup>3–7</sup> It has been proposed that MCC originates from immature totipotent stem cells that acquire neuroendocrine characteristics upon malignant

transformation.<sup>6</sup> The occasional presence of squamous or eccrine differentiation in these tumors also suggests stem cell origin.<sup>8</sup>

Herein, we present a case of MCC in pelvic lymph nodes, revealed after surgical staging for endometrial cancer. To our knowledge, pelvic nodal involvement has never been reported in literature as a clinical presentation of the disease.

### 2. Case presentation

A 54-year-old Caucasian woman presented to our department with a three-month history of postmenopausal bleeding. Her medical history was unremarkable while her obstetrical included 2 uncomplicated full-term vaginal deliveries and one first trimester miscarriage.

Pelvic examination revealed normal size uterus and adnexae, without significant bleeding through the external cervical os. Transvaginal ultrasound showed an endometrial thickness of 12 mm. Dilatation and curettage followed and histology disclosed a well-differentiated endometrioid adenocarcinoma of the uterus. After proper preoperative evaluation, our patient underwent thorough surgical staging including total abdominal hysterectomy, bilateral salpingo-oophorectomy and pelvic lymph node dissection.

\* Corresponding author at: First Department of Obstetrics and Gynecology, Alexandra General Hospital, University of Athens, 78 Vas.Sofias Ave, 11528 Athens, Greece. Tel.: +30 210 9402603; fax: +30 210 2022618.

E-mail address: [dimzac@hotmail.com](mailto:dimzac@hotmail.com) (D. Zacharakis).

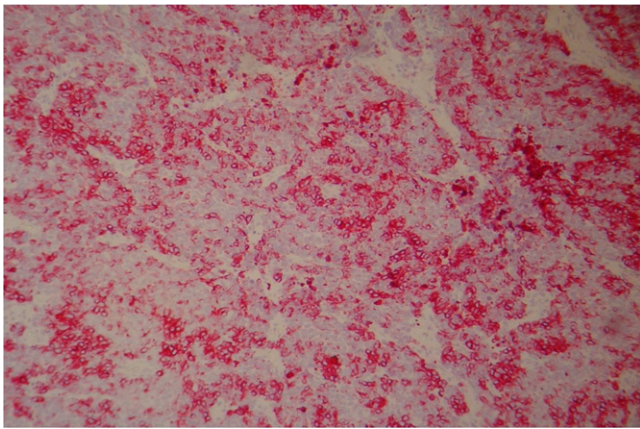

Fig. 1. Positive immunohistochemical staining for cytokeratin 20.

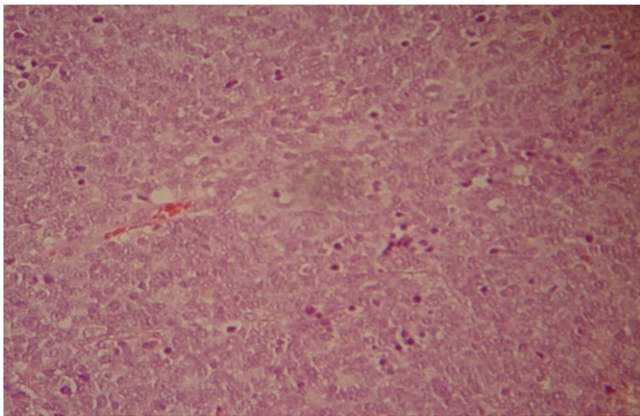

Fig. 2. Scant eosinophilic cytoplasm, round nuclei and multiple nucleoli on HE.

The pathology report confirmed the presence of a small, grade I, endometrioid adenocarcinoma with superficial invasion of the myometrium and no extension to the cervix. A block of lymph nodes from the right parametrium were filled with multiple solid, small monomorphic tumor cells with large, oval, pale nuclei. Dispersed chromatin, scanty cytoplasm and multiple nucleoli were present. Lymph nodes from the left parametrium were negative for pathological findings. Immunohistochemical stains were positive for CK20 (Figs. 1 and 2) in a dot-like perinuclear pattern, synaptophysin (Fig. 3) and pankeratin and negative for LCA, Bcl-2, CD3, CD20, CK7, Vimentin, CD99 and CK5/6. In addition, S-100, HMB-45 and TTF-1 were also not expressed, excluding the possibility of certain metastasis (melanoma, thyroid, lung, brain). With such

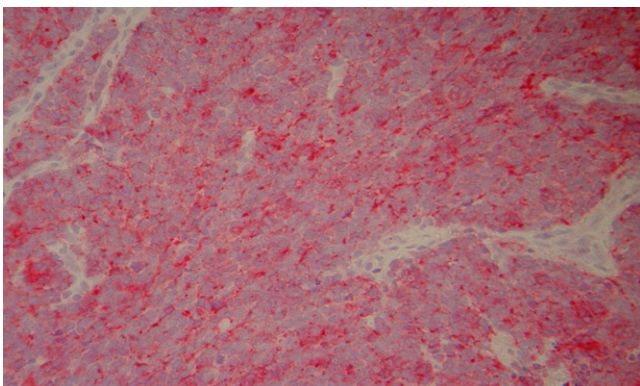

Fig. 3. Tumor cells are positive for synaptophysin.

a staining profile, a diagnosis of MCC in pelvic lymph nodes was assumed.

Abdominal computed tomography of the chest and abdomen performed in our patient after surgery, as well as evaluation by a consultant dermatologist could not reveal primary site of the disease. The tumor board decided that adjuvant chemotherapy (carboplatin and etoposide) and close follow-up every 2 months was the correct course of action. Our patient is alive with no evidence of disease 12 months after surgery.

### 3. Discussion

MCC is an uncommon tumor with an annual incidence of approximately 0.2–0.45 cases per 100,000 inhabitants.<sup>9</sup> In a review of 661 cases conducted in 2000, 2% presented with an unknown primary site.<sup>10</sup> However, in a later series from Australia, 19% of the patients with MCC had lymph node metastasis with no apparent primary lesion.<sup>11</sup>

Hypotheses that have been proposed to explain the existence of an epithelial tumor confined to a lymph node are: (a) malignant transformation of a pre-existing intranodal epithelial nest, (b) spread from a primary tumor that regressed after metastasis to the node and (c) origin from a subset of lymphoreticular cells which share cytokeratin pattern and endocrine features with epithelial cells.<sup>12</sup> It is still unclear to us whether our case represents a primary or metastatic MCC. Primary tumors, most often of the skin (squamous and basal cell carcinoma) as well as hematological malignancies (non-Hodgkin lymphoma) have been associated with MCC patients.<sup>13–15</sup> Adenocarcinomas of the breast and ovaries have also been linked to the disease. Endometrial cancer has not been related to MCC and pelvic nodal involvement as part of this rare neoplasm has never been reported in literature. It is noteworthy that all co-malignancies, whether they appear before, after or simultaneously with MCC, behave more aggressively.<sup>16,17</sup> The explanation for the frequent occurrence of other primary neoplasms in patients with MCC is still unclear. However, a reasonable cause could be an altered genetic profile or an immuno-compromised situation in these patients.<sup>18</sup> Our patient has been free of disease for 12 months; close follow-up (evaluation by a dermatologist every 2 months and CT scans every 6 months) has not revealed primary site or recurrence.

Considering the reported incidence of MCC, the estimated rate of spontaneous regression is higher than expected (1.7–3%).<sup>19</sup> The mechanism of this regression remains unclear, although a higher apoptotic activity has been observed in MCC than other skin tumors. It has been suggested that T-cell related cytokines such as interferons have a leading role in the spontaneous regression of neuroendocrine tumors.<sup>20</sup> We truly hope that this will be the scenario for our patient.

### 4. Conclusion

In conclusion it can be said that MCC represents a diagnostic dilemma with difficult therapeutic criteria. Further analytic investigations are needed to clarify the role of various factors in the spontaneous regression or not of this neuroendocrine tumor as well as in the simultaneous genesis of other primary carcinomas. Because of its rare incidence and variable clinical presentations, a multidisciplinary approach is usually of crucial importance in establishing management guidelines.

### Conflict of interest statement

The authors declare that potential conflicts of interest do not exist.

## Funding

None.

## Ethical approval

Written informed consent was obtained from the patient for publication of this case report and accompanying images. A copy of the written consent is available for review by the Editor-in-Chief of this journal on request.

## Author contributions

Nikolaos Thomakos: Writing the manuscript, study design.  
Dimitrios Zacharakis: Writing the manuscript, study design.  
Nikolaos Akrivos: Writing the manuscript.  
Flora Zagouri: Pathology report responsible.  
Maria Simou: Data collection, pub-med search.  
Aristotle Bamias: Tumor board member, pub-med search.  
Meletios-Athanassios Dimopoulos: Responsible of chemotherapy treatment, Reviewing the manuscript.  
Alexandros Rodolakis: Reviewing the manuscript, Surgeon of the patient.  
Aris Antsaklis: Reviewing the manuscript, Surgeon of the patient.

## References

1. Toker C. Trabecular carcinoma of the skin. *Archives of Dermatology* 1972;**105**:107–10.
2. Swann MH, Yoon J. Merkel cell carcinoma. *Seminars in Oncology* 2007;**34**: 51–6.
3. Eusebi V, Capellar C, Cossu A, Rosai J. Neuroendocrine carcinoma within lymph nodes in the absence of a primary tumor, with special reference to Merkel cell carcinoma. *American Journal of Surgical Pathology* 1992;**16**:658–66.
4. Ferrara G, Ianniello GP, Di Vizio D, Nappi O. Lymph node Merkel cell carcinoma with no evidence of cutaneous tumor-report of two cases. *Tumori* 1997;**83**:868–72.
5. Fotia G, Barni R, Bellan C, Neri A. Lymph nodal Merkel cell carcinoma: primary or metastatic disease? A clinical case. *Tumori* 2002;**88**:424–6.
6. Silberstein E, Koretz M, Cagnano E, Katchko L, Rosenberg L. Neuroendocrine (Merkel cell) carcinoma in regional lymph nodes without primary site. *Israel Medical Association Journal* 2003;**5**:450–1.
7. Kuwabara H, Mori H, Uda H, Takei K, Ishibashi Y, Takatani N. Nodal neuroendocrine (Merkel cell) carcinoma without an identifiable primary tumor. *Acta Cytologica* 2003;**47**:515–7.
8. Smith PD, Patterson JW. Merkel cell carcinoma (neuroendocrine carcinoma of the skin). *American Journal of Clinical Pathology* 2001;**115**:S68–78.
9. Koljonen V. Merkel cell carcinoma. *World Journal of Surgical Oncology* 2006;**4**:7.
10. Tai PT, Yu E, Tonita J, Gilchrist J. Merkel cell carcinoma of the skin. *Journal of Cutaneous Medicine and Surgery* 2000;**4**:186–95.
11. Veness MJ, Perera L, McCourt J, Hughes TM, Morgan GJ, Gebbski V. Merkel cell carcinoma: improved outcome with adjuvant radiotherapy. *ANZ Journal of Surgery* 2005;**75**:275–81.
12. Eusebi V, Capella C, Cossu A, Rosai J. Neuroendocrine carcinoma within lymph nodes in the absence of a primary tumor, with special reference to Merkel cell carcinoma. *American Journal of Surgical Pathology* 1993;**17**:747–8.
13. Ziprin P, Smith S, Salerno G, Rosin RD. Two cases of merkel cell tumour arising in patients with chronic lymphocytic leukaemia. *British Journal of Dermatology* 2000;**142**:525–8.
14. Sinclair N, Mireskandari K, Forbes J, Crow J. Merkel cell carcinoma of the eyelid in association with chronic lymphocytic leukaemia. *British Journal of Ophthalmology* 2003;**87**:240.
15. Papageorgiou KI, Kaniorou-Larai MM. A case report of Merkel cell carcinoma on chronic lymphocytic leukemia: differential diagnosis of coexisting lymphadenopathy and indications for early aggressive treatment. *BMC Cancer* 2005;**5**:106.
16. Brenner B, Sulkes A, Rakowsky E, Feinmesser M, Yukelson A, Bar-Heim E, et al. Second neoplasms in patients with Merkel cell carcinoma. *Cancer* 2001;**91**:1358–62.
17. Kurul S, Mudun A, Aksakal N, Aygen M. Lymphatic mapping for Merkel cell carcinoma. *Plastic and Reconstructive Surgery* 2000;**105**:680–3.
18. Vortmeyer AO, Merino MJ, Böni R, Liotta LA, Cavazzana A, Zhuang Z. Genetic changes associated with primary Merkel cell carcinoma. *American Journal of Clinical Pathology* 1998;**109**:565–70.
19. Herrmann G, Groth W, Krieg T, Mauch C. Complete remission of Merkel cell carcinoma of the scalp with local and regional metastases after topical treatment with dinitrochlorobenzol. *Journal of the American Academy of Dermatology* 2004;**50**:965–9.
20. Bajetta E, Zilembo N, Di Bartolomeo M, Di Leo A, Pilotti S, Bochicchio AM, et al. Treatment of metastatic carcinoids and other neuroendocrine tumors with recombinant interferon-alpha-2a. A study by the Italian Trials in Medical Oncology Group. *Cancer* 1993;**72**:3099–105.

## Open Access

This article is published Open Access at [sciedirect.com](http://sciedirect.com). It is distributed under the [IJSCR Supplemental terms and conditions](#), which permits unrestricted non commercial use, distribution, and reproduction in any medium, provided the original authors and source are credited.