

2. Non-Q wave after PTCA is almost always the result of procedural complications and occurs only rarely after an uncomplicated angioplasty.

4:45

860-4 Prevention of Distal Embolization and "no Reflow" During Saphenous Vein Graft and Acute Infarction Coronary Interventions: Use of a Novel Occluder Balloon-Wash Out Procedure

A. Shakhovich, S. Forman, M. Parikh, T.A. Sanborn, T.A. McGaffrey, G. Bergman, C.D. Altmann, J. McCrossan, C. Undemir, N. Tarazona, E. Deutsch. *The New York Hospital - Cornell University Medical College, New York, NY, USA*

Background: Distal embolization with "no reflow" and resultant myocardial infarction (MI) is a frequent complication of percutaneous interventions on degenerated saphenous vein grafts (SVG) and in direct PTCA for acute MI. We report initial clinical results of a novel approach to stenting of degenerated SVGs utilizing a double balloon occluder-wash out technique to prevent distal embolization of plaque and thrombotic material.

Methods: A PTCA balloon placed distal to the diseased portion of the SVG is inflated to a minimal occlusive pressure in order to prevent distal embolization. The target portion of the SVG is then aggressively predilated with a second balloon. After predilation, the first balloon is inflated. Prior to deflation of the occluder balloon, saline is infused through the wire lumen of the dilating balloon simultaneously with aspiration from the guide catheter. The target portion of the SVG is then stented.

Results: 13 pts (11 M; 67.4 ± 8.9 yrs) were included in the study. 77% of pts presented with unstable angina pectoris or acute MI. SVG age was 7.8 ± 4.1 yrs (range = 2-15). Ostial total occlusions were treated in 3 pts. Thrombus was evident angiographically in 8 other pts. Mean lesion length was 49 mm. Peak ACT was 246.1 ± 66.1 sec. Only 5 pts received abciximab during the procedure. No pt received thrombolytic agents. Mean occluder balloon ischemic time was 6.4 min. TIMI III flow was maintained or restored in 10 of 13 pts. QCA: Ref D 4.0 ± 1.0 mm, MLD pre 0.6 ± 0.5 mm, MLD post 3.7 ± 1.2 mm. Only 3 of 13 pts had a peak CPK > twice normal. This technique also prevented no reflow in native coronary PTCA for acute MI in 2 pts with large thrombus burden. Histologic analysis of aspirate revealed plaque debris and extracellular matrix.

Conclusions: This distal occluder-wash out technique facilitates percutaneous management of long lesions in diffusely degenerated SVGs with acceptable acute clinical outcomes, and may be effective in direct PTCA for acute MI as well. Prothrombotic and vasoconstrictor effectors in the aspirate may offer further insight into the pathogenesis of "no reflow".

5:00

860-5 Wallstent Implantation as First Choice for Venous Graft Angioplasty: The Wellstent-CABG-Study

M.J. Pieper, G. Hoyndrickx, B. Moier, F. Kiemeneij, P. Ruygrok, F. Amann, H. Suryapranata, P.W. Serruys, Y. Teunissen. *HerZ-Zentrum Bodensee, Kreuzlingen, Switzerland*

Background: The Wellstent-CABG-Study is a multicenter European clinical investigation of the safety and efficacy (acute results, in-hospital events, six months clinical and quantitative angiographic (QCA) outcome and one year clinical status) of the new more radiopaque and less shortening self-expanding Wallstent, combined with aspirin and ticlopidine (250 mg twice daily for 30 days) as a primary device for venous graft angioplasty.

Methods: Between October 1995 and July 1996 109 patients (85% male, mean age 66.2 years) with stable (63%), unstable (36%) angina or silent ischemia (one patient) were included. 97% of patients had multivessel disease, 61.5% had prior myocardial infarction (MI), 62.4% had hypercholesterolemia and 15.6% were diabetic. 95% of lesions were scored as ACC/AHA type C and 3.4% as type B2. PTCA or more than one lesion was allowed, so 125 lesions were treated. The mean age of the bypasses was 8.6 years (0.3-19.7 years). Stents were available in 15 sizes 4-6 mm diameter and 20-60 mm "constrained" length. Mean off-line QCA reference vessel size was 3.23 mm, minimal luminal diameter (MLD) pre PTCA was 1.12 mm (diameter stenosis 64.9%).

Results: Procedural success was achieved in all patients. Mean stent length was 28 mm (9-86 mm). Use of extra stents was reported in 30%.

Mean MLD post stent was 2.92 mm (% DS 16%). No acute or in-hospital death, emergency bypass graft surgery, re-PTCA or major bleeding has been reported. There were two non-Q-wave MI post procedure due to peripheral embolisation. Mean hospital stay was 2.9 days. Clinical and angiographic follow up was completed for all patients. After a follow up period of 12 months only 64% were event free. 9 patients died (5 patients of non cardiac deaths, one patient had a sudden death, one patient died one hour after repeated CABG, one patient died due to heart failure, one patient died after repeat MI). 11 had repeat MI (3 Q-wave MI, 8 non-Q-wave MI), 5 had repeat CABG (one clinically driven, 4 subsequent to 6 months angiography) and re-PTCA was done in 20 patients (9 clinically driven, 11 post 6 months angiography).

Conclusion: Wallstent combined with aspirin/ticlopidine is safe and acutely effective as a primary device for venous graft angioplasty. The procedure has a low risk, reflected by the very low number of peripheral embolisation followed by non-Q-wave MI (only 2%). However 12 months follow up data show only 64% event free rate, merely due to the severity of the coronary artery disease, high rate of revascularisation and due to the age of the bypasses (mean 8.6 years).

5:15

860-6 Increasing Use of Coronary Stents is Associated With a Reduced Requirement for Repeat Intervention in a Large Unselected Population of Patients Referred for PTCA

J.M. Rankin, R.A. Milnor, R.G. Carere, D.J. Hilton, M.A. Henderson, R.I. Hayden, C.E. Buller. *Vancouver Hospital and The Province of B.C. Angioplasty & Cardiac Surgery Registries, Canada*

Background: The efficacy of coronary stenting has been demonstrated in randomized trials of highly selected patients. The effectiveness of stenting in clinical & anatomic subsets excluded from these trials remains unknown. To assess the global impact of rapidly increasing stent rates on the requirement for repeat intervention after PTCA, we examined prospectively collected data on all coronary interventions performed in the province of B.C. between April 94 and December 96 (8081 procedures on 11696 segments).

Methods: The date & type of index PTCA & first subsequent repeat PTCA or CABG were obtained for each treated segment. Stent rates and Kaplan-Meier curves for freedom from repeat intervention were generated for six sequential periods with similar baseline characteristics.



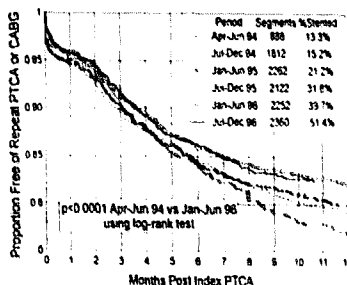

Results: A large increase in target segment stent rate from 13.3% to 51.4% was associated with a statistically significant and clinically modest 25% relative reduction in the need for repeat intervention at 12 months (23.1% to 17.1%).

Conclusion: These clinical data on all coronary interventions in a captive population support stent effectiveness.

861 Aortic Aneurysms and Dissection: Endovascular Repair

Tuesday, March 31, 1998, 4:00 p.m.-5:30 p.m.
Georgia World Congress Center, Room 256W

4:00

861-1 Self-expanding Fabric-covered Endoprostheses for Treatment of Large Arterial Dissections and Traumatic Lesions

D. Schoenert, A. Vogt, T. Diebold, H. Böttcher, G. Biamino. *Clinical and Interventional Angiology, Virchow Klinikum, Berlin, Germany*

Background: Percutaneous peripheral interventional procedures as well as coronary interventions can be complicated by dissections and traumatic lesions of peripheral arteries. The objective of this study was to evaluate the

immediate and follow-up results of implanting self-expanding fabric covered endoprostheses for exclusion of traumatic peripheral arterial lesions.

Methods: In this study we used the EndoPro 1/Passager device (Boston Scientific, USA), which is a self-expanding nitinol stent covered by an ultrathin layer of dacron fabric. In 27 patients a total number of 31 endoprostheses (mean length 7.3 cm) were implanted in iliac (n = 20), femoral (n = 6) and popliteal arteries (n = 1). Indications for stenting were large dissections (n = 24) or traumatic arterial lesions (arterio-venous fistula n = 1, arterial perforation n = 2).

Results: An immediate exclusion of the lesion could be achieved in all cases. Major complications related to the implantation of the endoprostheses did not occur. However, within 24 hours after implantation a relevant increase in body temperature occurred in 14 patients (51.9%). WBC and CRP were elevated in 13 (48.1%) and 17 (63.0%) patients, respectively. Repeated blood cultures could not show any bacterial growth.

The primary patency after a mean follow-up of 19 (5 to 31) months was 85.2%. In two cases with markedly impaired peripheral run-off subacute occlusions occurred. In 2 other cases the angiography revealed relevant restenoses (>75%). The patency could be restored in 2 of these 4 cases leading to a secondary patency rate of 92.6%.

Conclusion: The EndoPro 1/Passager endoprosthesis seems to be safe and effective to seal large dissections and traumatic lesions of peripheral arteries, showing a high long-term patency rate.

4:15

861-2 Acute Aortic Dissection: Presentation, Management and Outcomes in 1996 - Results From the International Registry for Aortic Dissection (IRAD)

P. Hagan, C.A. Nienaber, S. Das, A. Evangelista, R. Fattori, T. Suzuki, J.K. Oh, U. Sechtem, J.M.Y. Robles, H.-J. Deutsch, D. Gilon, D. Bhakta, J. Kornhuber, P. Kussmann, W. Karmali, G. De Leo, E. Isselbacher, K.A. Eagle. University of Michigan Medical Center, Coordinating Center for IRAD Investigators, USA

Recent advances in management, especially imaging modalities and surgical techniques, have altered the care of acute aortic dissection (AoD). To assess presentation, management and outcomes of AoD in the modern era, 175 patients (pts) with AoD, (mean age 62 years, 67% male, 61% type A), were enrolled at 10 centers in 1996. By history, 83% pts had abrupt onset of pain, more often sharp than tearing in nature; 41% of type A and 32% of type B AoD were associated with normal blood pressure at presentation. Aortic regurgitation was noted in just 36.4% of type A AoD. Widened mediastinum was absent on CXR in 50.3% of all pts. Due to advanced age, co-morbidity, and surgery refusal, 31.8% of type A AoD pts were managed medically as shown in table:

All patients	Type A		Type B	
	Surgical	Medical	Medical	Surgical
N (%)	175	73 (68%)	34 (31.8%)	58 (85.3%)
Deaths	48 (27.4%)	20 (27.4%)	18 (52.9%)	6 (10.3%)

Conclusion: Despite advances in diagnosis and treatment of AoD, in hospital mortality remains high, especially for pts with type A AoD who do not receive surgical therapy. A high clinical index of suspicion is necessary since classical symptoms, signs, and CXR abnormalities are often absent.

4:30

861-3 Aortic Intramural Hemorrhage and Penetrating Aortic Ulcer

H. Shimizu, H. Yoshino, H. Udagawa, E. Kachi, M. Ohguchi, A. Watanuki, K. Yano, M. Taniuchi, K. Ishikawa. Kyorin University, Tokyo, Japan

Background: The aortic intramural hemorrhage (IMH) visualized by plain and contrast CT scan has seemed to represent a subgroup of acute aortic dissection without typical intimal flap or false lumen. The clinical presentation of penetrating aortic ulcer (PAU) is similar to that of classic aortic dissection, but the role of PAU on the development of aortic dissection and the relationship between IMH and PAU is still unknown. The aim of this study is to clarify the relationship between IMH and PAU.

Methods: The subjects were 51 consecutive patients (pts) with IMH (a mean age of 68 ± 11 years) during 6 years who were diagnosed by typical symptoms and CT scan images. To evaluate the prognostic implications of IMH, these pts were followed by CT scan and contrast or MR aortograms.

Results: Of 51 pts, 11 pts developed to have PAU during hospital staying. In these 11 pts, the progression to typical aortic dissection or new intimal tear flap was seen in 7 pts (64%) during hospital staying. While, only 4 of 40 pts (10%) without PAU developed new dissection with intimal tear (p < 0.001). In 11 pts with PAU, 4 pts (36%) died, 3 from rupture and 1 after minor surgery, and all of these pts had a newly developed dissection. In 40 pts without PAU, only 3 pts (8%) died, 1 from rupture and 2 from cardiac tamponade (p = 0.03).

Conclusion: PAU was found during the course of following-up in pts with IMH and might become the main cause of newly developed dissection with intimal tear and rupture of aorta.

4:45

861-4 Endovascular Abdominal Aortic Aneurysm Repair: Correlation Between Infrarenal Aortic Diameter and Post Repair Endoleak

G. Dorros, K. Ramireddy, V. Thota, J.D. Crouch, R.E. Carballo, L.M. Mathiak. Dorros-Feuer Foundation and St. Luke's Medical Center, Milwaukee, WI, USA

Aim: To assess whether the diameter of the infrarenal aorta influenced the occurrence of a proximal anastomotic endoleak following endovascular abdominal aortic aneurysm (Endo-AAA) repair.

Methods: Endo-AAA repair was performed in 61 pts (age: 72 ± 8 yrs) who had a large ≥ 5.0 cm AAA, were high risk/inoperable surgical candidates, and, 34 pts (61%) were unacceptable candidates for other devices because of the aortic neck diameter (≥ 26 mm). Contrast-enhanced spiral computerized tomography assessed the incidence of endoleak. A proximal (infrarenal) endoleak occurred 6 times (10%), with 5/6 cases occurring in aorta ≥ 26 mm (5/37 cases, 14%) and only 1 with a neck ≤ 25 mm (1/24 cases, 4%).

Conclusion: Endoleaks occur more frequently with larger infrarenal aortas, as a result of loss of cylindrical shape, or acquisition of an acute angulation with AAA enlargement and rotation. Intravascular ultrasound and uncovered stent placement, prior to stent-graft placement, restored the aorta's cylindrical shape, and relieved the angulation which enabled better stent-graft placement, and resolution of these problems.

5:00

861-5 Ultrasound Evaluation After Endovascular Repair of Abdominal Aortic Aneurysm

I. Kronzon, P.A. Tunick, T.S. Riles, R. Rosen. NYU Medical Center, NYC, NY, USA

Background: Endovascular repair (ER) of abdominal aortic aneurysms (AAA) offers a minimally invasive alternative to an open surgical procedure in selected pts. ER may lower mortality and complication rates, shorten hospital stays, and reduce costs.

Purpose: The purpose of this study was to examine the utility of ultrasonography (US) for evaluating the result of ER.

Methods: We studied 16 pts (3 females), mean age 74 ± 8, who underwent ER using an Endovascular Grafting System™ which provides a catheter-based delivery and implantation of a sutureless prosthesis for the repair of an unruptured AAA. In 9 pts, a bifurcated prosthesis was positioned below the renal arteries with the bifurcated branches in the iliac arteries. The other 7 pts had a non-bifurcated infrarenal prosthesis. US studies were done 2 - 30 days after ER.

Results: In each pt, the AAA, as well as the entire prosthesis and its bifurcated branches were visualized. The mean AAA diameter was 5.0 ± 0.6 cm. The mean prosthesis body diameter was 2.2 ± 0.3 cm, and the diameters of the bifurcated limbs were 1.0-1.2 cm. Color Doppler studies revealed blood flow limited to the prosthetic lumen and its bifurcation in 15 pts. The space between the prosthesis and the AAA wall was clotted in these 15 pts. In 1 pt, a communication was seen between the prosthesis and the AAA lumen, and the blood within the AAA was not completely clotted. Flow was seen on color Doppler between the prosthesis and the AAA in this pt. This finding was confirmed by angiography.

Conclusion: US is a simple noninvasive tool for the evaluation of the results of ER of AAA, and can detect complications of this procedure.

5:15

861-6 Kissing Stents in the Aortic Bifurcation

F.O. Mendelsohn, R.M. Santos, J.J. Crowley, R.J. Lederman, F.R. Cobb, H.R. Phillips, N.J. Weissman, R.S. Stack. Duke University Medical Center, Durham, NC and Georgetown University Medical Center, Washington, DC, USA

Aortobifemoral bypass grafting has been the standard treatment for patients with debilitating lower limb ischemia from aortoiliac atherosclerosis, but it confers up to a 3% mortality. We report the first series of simultaneously delivered kissing stents used to treat stenosis of the aortic bifurcation. Twenty patients with symptoms of lower limb ischemia and significant atherosclerotic lesions in both ostial common iliac arteries (n = 15) or with extremely complex single ostial iliac stenoses and contralateral ≥ 50% stenoses (n = 5) were included. Palmaz stents were delivered simultaneously to both limbs of the aortic bifurcation.