



Aalborg Universitet

AALBORG UNIVERSITY
DENMARK

Changes in human fetal oxygenation during maternal hyperoxia as estimated by BOLD MRI

Sørensen, Anne Nødgaard; Peters, David Alberg; Simonsen, Carsten; Pedersen, Michael; Stausbøl-Grøn, Brian; Christiansen, Ole Bjarne; Lingman, Göran; Uldbjerg, Niels

Published in:
Prenatal Diagnosis

DOI (link to publication from Publisher):
[10.1002/pd.4025](https://doi.org/10.1002/pd.4025)

Publication date:
2013

Document Version
Publisher's PDF, also known as Version of record

[Link to publication from Aalborg University](#)

Citation for published version (APA):
Sørensen, A. N., Peters, D. A., Simonsen, C., Pedersen, M., Stausbøl-Grøn, B., Christiansen, O. B., Lingman, G., & Uldbjerg, N. (2013). Changes in human fetal oxygenation during maternal hyperoxia as estimated by BOLD MRI. *Prenatal Diagnosis*, 33(2), 141-145. <https://doi.org/10.1002/pd.4025>

General rights

Copyright and moral rights for the publications made accessible in the public portal are retained by the authors and/or other copyright owners and it is a condition of accessing publications that users recognise and abide by the legal requirements associated with these rights.

- ? Users may download and print one copy of any publication from the public portal for the purpose of private study or research.
- ? You may not further distribute the material or use it for any profit-making activity or commercial gain
- ? You may freely distribute the URL identifying the publication in the public portal ?

Take down policy

If you believe that this document breaches copyright please contact us at vbn@aub.aau.dk providing details, and we will remove access to the work immediately and investigate your claim.

ORIGINAL ARTICLE

Changes in human fetal oxygenation during maternal hyperoxia as estimated by BOLD MRI

Anne Sørensen^{1*}, David Peters², Carsten Simonsen³, Michael Pedersen⁴, Brian Stausbøl-Grøn⁵, Ole Bjarne Christiansen¹, Göran Lingman⁶ and Niels Ulbjerg⁷

¹Department of Obstetrics and Gynecology, Aalborg Hospital, Aalborg, Denmark

²Department of Clinical Engineering, Aarhus University Hospital, Aarhus, Denmark

³Department of Radiology, Aalborg Hospital, Aalborg, Denmark

⁴Institute of Clinical Medicine, Aarhus University Hospital, Aarhus, Denmark

⁵MRI Research Center, Aarhus University Hospital, Aarhus, Denmark

⁶Department of Obstetrics and Gynecology, Lund University Hospital, Lund, Sweden

⁷Department of Obstetrics and Gynecology, Aarhus University Hospital, Aarhus, Denmark

*Correspondence to: Anne Sørensen. E-mail: annenoedgaard@hotmail.com

ABSTRACT

Objective Changes in blood oxygen level dependent (BOLD) magnetic resonance imaging (MRI) signal are closely related to changes in fetal oxygenation. In this study, we aimed to investigate the changes in human fetal oxygenation during maternal hyperoxia by using the non-invasive BOLD MRI technique.

Method Eight healthy pregnant women in gestational week 28 to 34 were included. With the use of a facial oxygen mask, we induced maternal hyperoxia and measured changes in the BOLD MRI signal of selected fetal organs.

Results In a number of fetal organs, the BOLD MRI signal increased significantly ($P < 0.01$) during maternal hyperoxia (mean change in $\% \pm \text{SEM}$): liver ($14.3 \pm 3.7\%$), spleen ($15.2 \pm 3.5\%$) and kidney ($6.2 \pm 1.8\%$) as well as the placenta ($6.5 \pm 1.6\%$). In the fetal brain, however, the BOLD MRI signal remained constant ($0.3 \pm 0.2\%$).

Conclusion During maternal hyperoxia, we demonstrated an increased oxygenation in a number of human fetal organs by using the non-invasive BOLD technique. The oxygenation of the fetal brain remained constant, thus a 'reversed' brain sparing mechanism could be considered in healthy fetuses subjected to hyperoxia. © 2012 John Wiley & Sons, Ltd.

Funding sources: None

Conflicts of interest: None declared

INTRODUCTION

The fetal effects of antepartum maternal hyperoxia in uncomplicated third trimester pregnancies have been investigated in several studies.^{1–4} Cordocentesis performed during maternal hyperoxia showed the pO_2 in the umbilical vein to increase above the normal range.¹ Unfortunately, cordocentesis is associated with an increased risk of fetal mortality of 1%; therefore, it is not justified to perform it unless clinically indicated.⁵ Furthermore, the oxygen content of the umbilical vein reflects the total oxygen supply to the fetus, but it does not provide information about the tissue oxygenation in individual fetal organs. By using the non-invasive blood oxygen level dependent (BOLD) technique, it is now possible to investigate oxygenation changes in different fetal organs.

BOLD magnetic resonance imaging (MRI) is widely used in clinical neuroimaging as it links brain anatomy and cognitive function.^{6,7} This technique is based on the magnetic properties of hemoglobin. Deoxyhemoglobin is paramagnetic in contrast

to oxyhemoglobin, which is diamagnetic. During hyperoxia, the concentration of deoxyhemoglobin decreases. Consequently, the local magnetic field changes thereby increasing the $T2^*$ relaxation time of the neighboring protons. This produces a measurable increase in the local BOLD MRI signal.⁸ Studies in sheep fetuses have shown that changes in fetal BOLD MRI signal are closely related to changes in fetal oxygenation estimated by fetal arterial hemoglobin saturation^{9,10} and by fluorescent oxygen sensors inserted into the fetal liver.¹¹

The purpose of this present study was to investigate oxygenation changes in a number of fetal organs during maternal hyperoxia by using the non-invasive BOLD technique.

METHODS

The study was approved by the regional Committee on Biomedical Research Ethics (Journal number M-20090006). Oral and written informed consent was obtained from all

participating women. Eight healthy pregnant women carrying uncomplicated singleton pregnancies were included in the study. On the day of the examination, the fetal weight was estimated by ultrasound, and Doppler flow measurements of the umbilical artery, the middle cerebral artery and maternal uterine arteries were performed. All measurements were within the normal range. During the BOLD MRI scan, the maternal oxygen supply was controlled by a non-rebreather facial mask (Hudson Respiratory Care, Durham, NC, USA). Three consecutive maternal oxygenation episodes were induced: (1) a normoxic level (room air: 21% O₂) lasting 5 min, followed by (2) a hyperoxic level (12L O₂/min corresponding to approximately 60% O₂) lasting 10 min, and finally (3) a normoxic level (air: 21% O₂) lasting 10 min. The facial mask was applied without interfering with the BOLD MRI scan while the pregnant woman remained in the bore magnet in the left lateral position.

The BOLD MRI scan was performed with a 1.5 Tesla MRI System (Philips Medical Systems, Best, The Netherlands). A multi-receiver cardiac surface coil was placed over the abdomen covering the entire fetus. Data were acquired with a gradient echo-planar-imaging sequence with the following parameters: repetition time=1800 ms, echo-time (effective)=39.4 ms, number of averages=3, flip angle=30 and 15 slices of 6 mm with varying slice gap depending on the size of the fetus. The acquisition matrix was adjusted accordingly resulting in an in-plane spatial resolution of 2.8 × 2.8 mm, and spectral fat saturation was applied.

The BOLD MRI raw data were streamed to an external workstation and filtered by using dedicated custom software. Regions of interest (ROIs) were plotted in each dynamic BOLD image corresponding to the selected fetal organs and the placenta as presented in Figure 1. The ROI size depended on the size and shape of the investigated organ. In each organ, the ROI was drawn as big as possible, which meant that the placenta ROI was the biggest (approximately 670 pixels), and the kidney ROI was the smallest (approximately 45 pixels). The ROI was moved manually in each dynamic image to adjust for fetal movements, and less than 5% of the images were

discarded because of severe movement artifacts. The change in BOLD signal during the entire 25-min BOLD MRI scan was obtained for each organ. For each ROI, the average BOLD signal of the initial normoxic episode (5 min) was used as a reference. The increase in BOLD signal was calculated as the average BOLD signal during the last 5 min of the hyperoxic episode. The values obtained for calculation are marked with blue bars in Figure 2.

The increase in the BOLD MRI signal during hyperoxia (Δ BOLD) was tested against the initial normoxic BOLD signal level for each organ by using a paired *t* test. A *P*-value <0.05 was considered statistically significant. The statistical analysis was performed with STATA[®]11 (StataCorp LP, College Station, TX, USA) statistical package.

RESULTS

Changes in the BOLD MRI signal during hyperoxia in one case (fetus number five) are shown in Figure 2. In Figure 3, data from the eight cases are pooled together, and each graph represents changes in BOLD signal (mean ± SEM) values of one fetal organ. During maternal hyperoxia, we observed an abrupt increase in the BOLD MRI signal of the fetal liver, spleen and kidney as well as the placenta; and within a few minutes, the MRI signal reached a steady-state plateau. During normoxia, the BOLD MRI signal returned to the initial reference level at a markedly slower pace. In contrast to the organs just mentioned, the BOLD MRI signal of the fetal brain remained constant during all three oxygenation periods.

Table 1 presents the eight cases and the Δ BOLD in all selected organs. The Δ BOLD was calculated for each organ. During hyperoxia, we found a significant increase in the BOLD MRI signal (Δ BOLD) of the three fetal organs (mean ± SEM): liver (14.3 ± 3.7%), spleen (15.2 ± 3.5%), kidney (6.2 ± 1.1%) and the placenta (6.5 ± 1.6%). Interestingly, the BOLD MRI signal of the fetal brain did not change during hyperoxia (0.3 ± 0.2%). We found, that the observed Δ BOLD in response to maternal hyperoxia varied among organs. For example, the

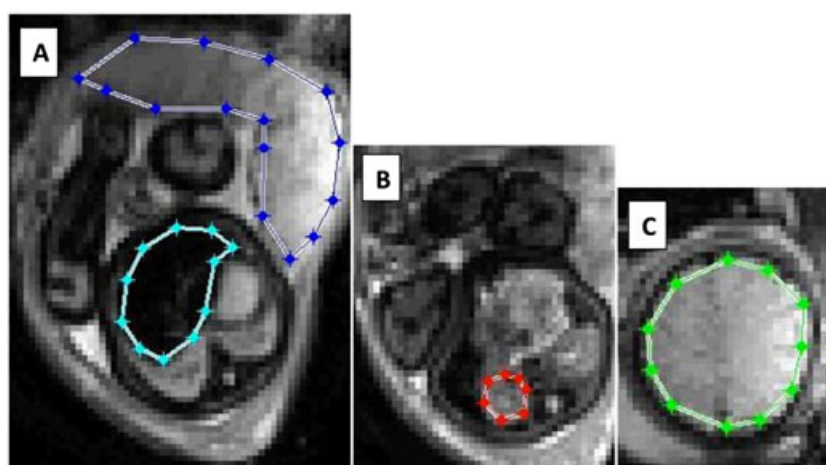

Figure 1 BOLD images of the fetus and the placenta (axial plane). Regions of interest (ROIs) are drawn in different locations. (A) the placenta (blue) and in the fetal liver (turquoise). (B) the fetal kidney, (C) the fetal brain

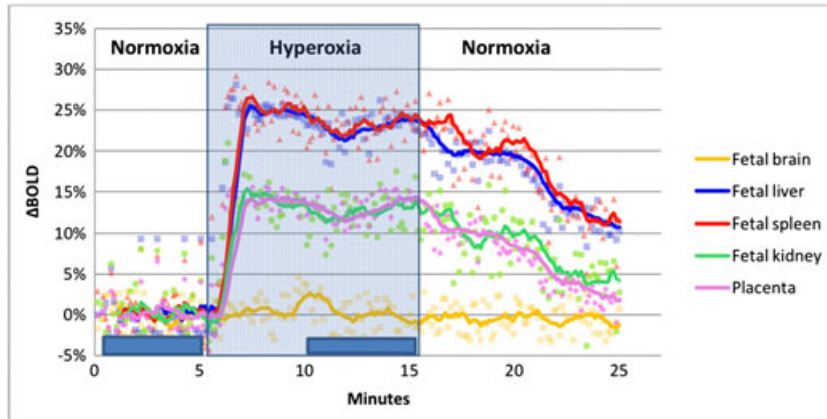

Figure 2 Changes in BOLD signal during maternal hyperoxia. Each fetal organ is represented by a different color. (Fetus number 5). The blue bars indicate the values obtained for calculation of Δ BOLD

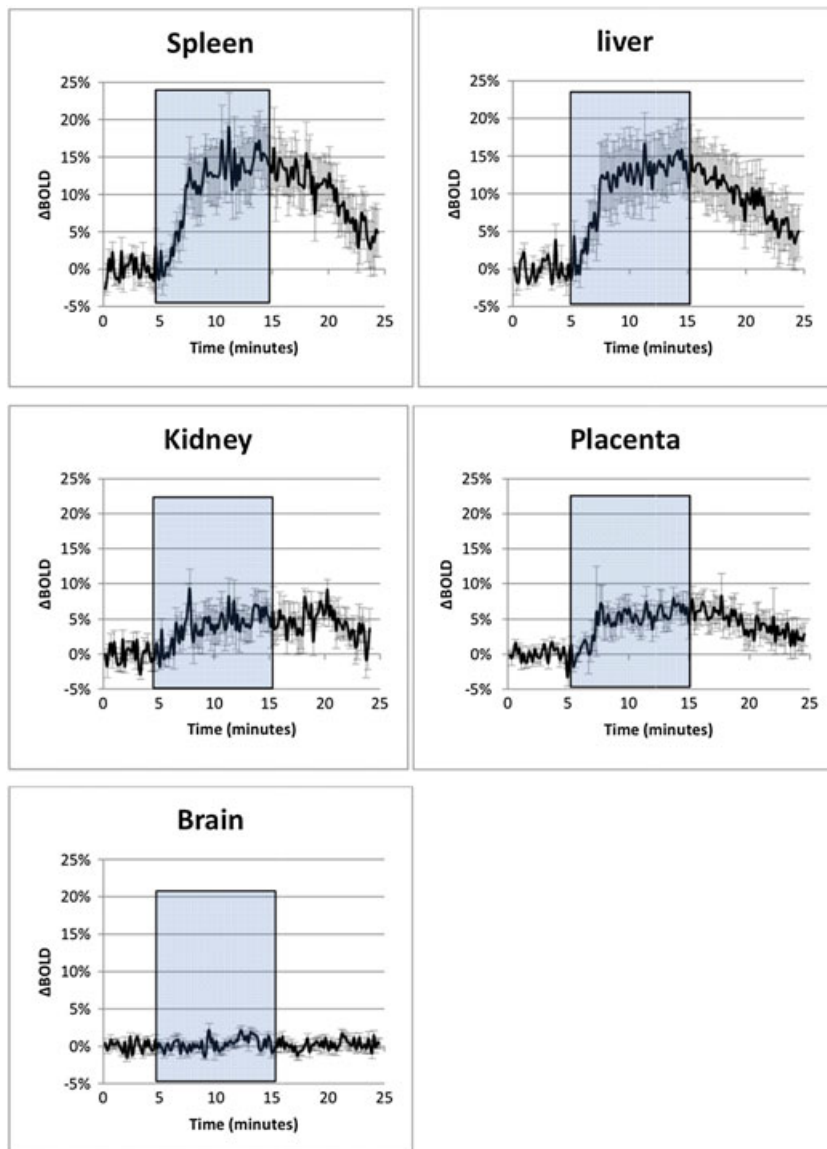

Figure 3 Data are pooled for the eight participants and each graph represents the BOLD signal changes (mean \pm SEM) for one fetal organ. The gray box marks the hyperoxic episode

Table 1 The eight participants are presented and the average BOLD for each organ (mean \pm SEM) are calculated. The *P*-values are based on a paired *t* test, and *P* < 0.05 is considered significant

Fetus number	Gestational age (weeks + days)	Fetal weight UL estimated (gram)	Δ BOLD fetal liver (%)	Δ BOLD fetal spleen (%)	Δ BOLD fetal kidney (%)	Δ BOLD placenta (%)	Δ BOLD fetal brain (%)
1	28 + 2	1381	14.6	15.3	5.2	5.5	-0.3
2	28 + 0	1350	-0.6	2.2	0.5	0.5	-0.01
3	28 + 6	1555	33.3	33.2	14.4	13.1	0.8
4	27 + 4	1038	13.9	16.0	5.3	4.7	0.7
5	34 + 1	2227	22.9	23.2	12.7	12.9	-0.3
6	33 + 6	2392	4.8	5.6	0.3	2.2	0.1
7	33 + 2	2190	9.1	9.0	3.8	4.6	1.5
8	33 + 6	2273	16.0	17.4	7.3	8.5	0.3
Mean (\pm SEM)			14.3 (\pm 3.7)	15.2 (\pm 3.5)	6.2 (\pm 1.8)	6.5 (\pm 1.6)	0.3 (\pm 0.2)
<i>P</i> -value			0.006	0.003	0.006	0.005	n.s.

Δ BOLD of the liver and spleen were approximately twice the Δ BOLD of the kidney and the placenta.

DISCUSSION

This present study demonstrated that during maternal hyperoxia, oxygenation changes in a number of human fetal organs could be estimated by using the non-invasive BOLD technique.

The BOLD MRI technique provides information about changes in the fetal oxygenation status, as previously demonstrated in a study using oxygen sensitive optodes as a reference.¹¹ Furthermore, this technique allows real-time assessment of oxygenation changes in a number of fetal organs simultaneously. It is considered safe when performed in the second and third trimester at a magnetic field strength of 1.5 Tesla.¹²

One limitation of BOLD MRI is that oxygenation is measured in relative hence not in absolute values. The acquired BOLD MRI signal depends not only on the proportion of paramagnetic deoxyhemoglobin but also on physical parameters such as the distance to the radiofrequency coil, the magnetic shimming, sequence parameters (especially the echo-time) and physiological conditions including the blood flow, the volume fraction of blood in the fetal tissue, the hematocrit, and the hemoglobin concentration within fetal erythrocytes and so forth.¹³ Therefore, the absolute BOLD MRI signal is expected to vary not only between individuals but also from day to day in the same individual.

Reducing the movement artifacts and keeping the ROI in the exact same position in the fetal organs during the BOLD MRI acquisition are important for acquiring accurate assessment. In this study, the pregnant woman remained inside the magnet bore during the entire BOLD MRI scan. No interruption was made for application of the facial mask. In case of fetal movements, the ROI position was adjusted by hand in each BOLD image.

In this present study, we did not include assessment of maternal arterial pO₂. Previously, however, in unpublished data, we have demonstrated an increased maternal arterial pO₂ to (mean \pm SD) 45.0 \pm 7.6 kPa (data not shown) when using the exact same facial mask for maternal hyperoxia. The differences in pO₂ were mainly due to inaccurate maternal

oxygen supply. The facial mask administered oxygen at a flow rate of 12 L per minute. However, the mask was not completely tight; and therefore, some inhalation of room air was allowed. This variation in maternal pO₂ might to some extent explain the observed differences in Δ BOLD MRI signals among the fetuses.

The graphs in Figures 2 and 3 all showed a rapid increase in BOLD signal during hyperoxia and a decrease at a much slower pace when the oxygen was reduced to normoxia. The oxygen binding capacities of fetal hemoglobin might explain the shape of the graphs. Fetal hemoglobin has high oxygen affinity when compared with maternal hemoglobin, which facilitates fetal tissue oxygenation and hampers fetal hemoglobin unloading of oxygen.

Another interesting observation was that the oxygenation of the fetal brain remained unaffected by maternal hyperoxia. It is well known from Doppler flow measurements that cerebral blood flow is subjected to autoregulation.¹⁴ During hypoxia, a compensatory increase in the cerebral blood flow is seen, known as the brain sparing mechanism.¹⁵ The fetal hemodynamic response during hyperoxia is sparsely described, but a few studies have shown a decrease in the cerebral blood flow¹⁶⁻¹⁸ during maternal hyperoxia, which could be considered as a 'reversed' brain sparing mechanism. The lack of oxygenation changes in the fetal brain observed in our study may therefore support the view that the cerebral blood flow is reduced during hyperoxia.

In addition, we found a fixed relationship between the Δ BOLD signals of the different organs in each individual. In each fetus, the Δ BOLD signal of the fetal spleen and liver were similar, and it was nearly doubled when compared with the Δ BOLD signal of the fetal kidney and placenta. These observations are likely explained by biological variations among organs, for example, different fractions of blood volume. As mentioned earlier, the imaging parameters, especially the echo-time, are important for the magnitude of the BOLD MRI signal, and the echo-time chosen in this study might favor an increased Δ BOLD in the fetal liver and spleen.

Two previous studies using BOLD MRI, a pilot study of nine fetuses¹⁹ and a larger study including 41 growth restricted

fetuses and 39 normal fetuses,²⁰ have investigated the human fetal liver oxygenation during maternal hyperoxia. The later study demonstrated no changes in BOLD signal in fetal liver during hyperoxia. The discrepancy between these findings and our present results could be due to differences in experimental design, MRI protocol and in handling of the pregnant woman during the BOLD MRI procedure.

A clinical perspective of this method could be BOLD MRI scans of growth restricted fetuses with impaired placental function. Two previous studies have investigated the potential of maternal hyperoxia as a test of placental function and fetal outcome.^{1,21} Cordocentesis in growth restricted fetuses during maternal hyperoxia showed that no increase in fetal oxygenation was associated with severe placental dysfunction and adverse fetal outcome.¹ Another study investigated the changes in fetal cerebral resistance by Doppler ultrasound during maternal hypoxia. In a group of growth restricted fetuses with brain sparing normalization of cerebral flow was associated with better fetal outcome, and no change of cerebral blood flow was associated with adverse fetal outcome.²¹ These findings suggest that fetuses with seriously impaired placental function do not respond to maternal hyperoxia; and therefore, fetal non-responsiveness could be a predictor of poor fetal outcome. However, this needs to be tested further. To our knowledge, this is the first study to successfully demonstrate oxygenation changes in a number of human fetal organs during maternal hyperoxia. The BOLD MRI technique provides new possibilities in observing normal

fetal physiology, and it introduces a new tool to the field of fetal monitoring and fetal testing. Further research should be conducted in healthy as well as growth retarded fetuses suffering from impaired placental function.

ACKNOWLEDGEMENT

We wish to thank statistician Steffen Falgreen Larsen M.Sc. at the Cardiovascular Research Center, Aalborg Hospital for very helpful advice in statistical matters.

WHAT'S ALREADY KNOWN ABOUT THIS TOPIC?

- The BOLD MRI signal depends upon the magnetic properties of hemoglobin.
- In the sheep fetus, changes in the BOLD MRI signal reflect changes in fetal tissue oxygenation.
- Maternal hyperoxia increases the fetal oxygen supply when estimated by cordocentesis.

WHAT DOES THIS STUDY ADD?

- In the human fetus, the BOLD technique is capable of measuring changes in tissue oxygenation in various fetal organs.
- Maternal hyperoxia increases fetal tissue oxygenation in a number of fetal organs.
- The oxygenation of the fetal brain is unaffected by maternal hyperoxia, this could be caused by autoregulation of fetal cerebral bloodflow – reversed brain sparing.

REFERENCES

1. Nicolaides KH, Campbell S, Bradley RJ, *et al.* Maternal oxygen therapy for intrauterine growth retardation. *Lancet* 1987;1(8539):942-5.
2. Haydon ML, Gorenberg DM, Nageotte MP, *et al.* The effect of maternal oxygen administration on fetal pulse oximetry during labor in fetuses with nonreassuring fetal heart rate patterns. *Am J Obstet Gynecol* 2006;195(3):735-8.
3. Bartnicki J, Saling E. The influence of maternal oxygen administration on the fetus. *Int J Gynaecol Obstet* 1994;45(2):87-95.
4. Battaglia FC, Meschia G, Makowski EL, *et al.* The effect of maternal oxygen inhalation upon fetal oxygenation. *J Clin Invest* 1968;47(3):548-55.
5. Srisupundit K, Wanapirak C, Piyamongkol W, *et al.* Comparisons of outcomes after cordocentesis at mid-pregnancy between singleton and twin pregnancies. *Prenat Diagn* 2011;31(11):1066-9.
6. Logothetis NK. What we can do and what we cannot do with fMRI. *Nature* 2008;453(7197):869-78.
7. Blatow M, Nennig E, Durst A, *et al.* fMRI reflects functional connectivity of human somatosensory cortex. *Neuroimage* 2007;37(3):927-36.
8. Thulborn KR, Waterton JC, Matthews PM, *et al.* Oxygenation dependence of the transverse relaxation time of water protons in whole blood at high field. *Biochim Biophys Acta* 1982;714(2):265-70.
9. Wedegartner U, Tchirikov M, Schafer S, *et al.* Functional MR imaging: comparison of BOLD signal intensity changes in fetal organs with fetal and maternal oxyhemoglobin saturation during hypoxia in sheep. *Radiology* 2006;238(3):872-80.
10. Wedegartner U, Kooijman H, Andreas T, *et al.* T2 and T2* measurements of fetal brain oxygenation during hypoxia with MRI at 3T: correlation with fetal arterial blood oxygen saturation. *Eur Radiol* 2010;20(1):121-7.
11. Sorensen A, Pedersen M, Tietze A, *et al.* BOLD MRI in sheep fetuses: a non-invasive method for measuring changes in tissue oxygenation. *Ultrasound Obstet Gynecol* 2009;34(6):687-92.
12. Kanal E, Barkovich AJ, Bell C, *et al.* ACR guidance document for safe MR practices: 2007. *AJR Am J Roentgenol* 2007;188(6):1447-74.
13. Lu H, Zhao C, Ge Y, *et al.* Baseline blood oxygenation modulates response amplitude: physiologic basis for intersubject variations in functional MRI signals. *Magn Reson Med* 2008;60(2):364-72.
14. Kiserud T, Acharya G. The fetal circulation. *Prenat Diagn* 2004;24(13):1049-59.
15. Baschat AA. Fetal responses to placental insufficiency: an update. *BJOG* 2004;111(10):1031-41.
16. Almstrom H, Sonesson SE. Doppler echocardiographic assessment of fetal blood flow redistribution during maternal hyperoxygenation. *Ultrasound Obstet Gynecol* 1996;8(4):256-61.
17. Hsu YY, Kuan WC, Lim KE, *et al.* Breathhold-regulated blood oxygenation level-dependent (BOLD) MRI of human brain at 3 Tesla. *J Magn Reson Imaging* 2010;31(1):78-84.
18. Simchen MJ, Tesler J, Azami T, *et al.* Effects of maternal hyperoxia with and without normocapnia in uteroplacental and fetal Doppler studies. *Ultrasound Obstet Gynecol* 2005;26(5):495-9.
19. Semple SI, Wallis F, Haggarty P, *et al.* The measurement of fetal liver T*(*)2 *in utero* before and after maternal oxygen breathing: progress towards a non-invasive measurement of fetal oxygenation and placental function. *Magn Reson Imaging* 2001;19(7):921-8.
20. Morris DM, Ross JA, McVicar A, *et al.* Changes in foetal liver T2* measurements by MRI in response to maternal oxygen breathing: application to diagnosing foetal growth restriction. *Physiol Meas* 2010;31(9):1137-46.
21. Arduini D, Rizzo G, Romanini C, *et al.* Hemodynamic changes in growth retarded fetuses during maternal oxygen administration as predictors of fetal outcome. *J Ultrasound Med* 1989;8(4):193-6.