

# Further delineation of the 15q13 microdeletion and duplication syndromes: a clinical spectrum varying from non-pathogenic to a severe outcome

B W M van Bon, H C Mefford, B Menten, et al.

*J Med Genet* 2009 46: 511-523 originally published online April 15, 2009 doi: 10.1136/jmg.2008.063412

Updated information and services can be found at: http://jmg.bmj.com/content/46/8/511.full.html

	These include:
Supplemental Material	http://jmg.bmj.com/content/suppl/2009/07/27/jmg.2008.063412.DC1.html
References	This article cites 64 articles, 16 of which can be accessed free at: http://jmg.bmj.com/content/46/8/511.full.html#ref-list-1
	Article cited in: http://jmg.bmj.com/content/46/8/511.full.html#related-urls
Email alerting service	Receive free email alerts when new articles cite this article. Sign up in the box at the top right corner of the online article.
Topic collections	Articles on similar topics can be found in the following collections Epilepsy and seizures (4234 articles)

Notes

To order reprints of this article go to: http://jmg.bmj.com/cgi/reprintform

To subscribe to *Journal of Medical Genetics* go to: http://jmg.bmj.com/subscriptions

# Further delineation of the 15q13 microdeletion and duplication syndromes: a clinical spectrum varying from non-pathogenic to a severe outcome

B W M van Bon,<sup>1</sup> H C Mefford,<sup>2</sup> B Menten,<sup>3</sup> D A Koolen,<sup>1</sup> A J Sharp,<sup>4</sup> W M Nillesen,<sup>1</sup> J W Innis,<sup>5</sup> T J L de Ravel,<sup>6</sup> C L Mercer,<sup>7</sup> M Fichera,<sup>8</sup> H Stewart,<sup>9</sup> L E Connell,<sup>10</sup> K Õunap,<sup>11</sup> K Lachlan,<sup>7</sup> B Castle,<sup>7</sup> N Van der Aa,<sup>12</sup> C van Ravenswaaij,<sup>1,13</sup> M A Nobrega,<sup>14</sup> C Serra-Juhé,<sup>15</sup> I Simonic,<sup>16</sup> N de Leeuw,<sup>1</sup> R Pfundt,<sup>1</sup> E M Bongers,<sup>1</sup> C Baker,<sup>2</sup> P Finnemore,<sup>7</sup> S Huang,<sup>17,18,19</sup> V K Maloney,<sup>18</sup> J A Crolla,<sup>17,18,19</sup> M van Kalmthout,<sup>1</sup> M Elia,<sup>18</sup> G Vandeweyer,<sup>12</sup> J P Fryns,<sup>6</sup> S Janssens,<sup>3</sup> N Foulds,<sup>7</sup> S Reitano,<sup>8</sup> K Smith,<sup>10</sup> S Parkel,<sup>11</sup> B Loeys,<sup>3</sup> C G Woods,<sup>16</sup> A Oostra,<sup>3</sup> F Speleman,<sup>3</sup> A C Pereira,<sup>20</sup> A Kurg,<sup>11</sup> L Willatt,<sup>16</sup> S J L Knight,<sup>21</sup> J R Vermeesch,<sup>6</sup> C Romano,<sup>8</sup> J C Barber,<sup>17,18,19</sup> G Mortier,<sup>3</sup> L A Pérez-Jurado,<sup>15,22</sup> F Kooy,<sup>12</sup> H G Brunner,<sup>1</sup> E E Eichler,<sup>2,23</sup> T Kleefstra,<sup>1</sup> B B A de Vries<sup>1</sup>

ABSTRACT

**Background:** Recurrent 15q13.3 microdeletions were recently identified with identical proximal (BP4) and distal (BP5) breakpoints and associated with mild to moderate mental retardation and epilepsy.

**Methods:** To assess further the clinical implications of this novel 15q13.3 microdeletion syndrome, 18 new probands with a deletion were molecularly and clinically characterised. In addition, we evaluated the characteristics of a family with a more proximal deletion between BP3 and BP4. Finally, four patients with a duplication in the BP3–BP4–BP5 region were included in this study to ascertain the clinical significance of duplications in this region.

**Results:** The 15g13.3 microdeletion in our series was associated with a highly variable intra- and inter-familial phenotype. At least 11 of the 18 deletions identified were inherited. Moreover, 7 of 10 siblings from four different families also had this deletion: one had a mild developmental delay, four had only learning problems during childhood, but functioned well in daily life as adults, whereas the other two had no learning problems at all. In contrast to previous findings, seizures were not a common feature in our series (only 2 of 17 living probands). Three patients with deletions had cardiac defects and deletion of the KLF13 gene, located in the critical region, may contribute to these abnormalities. The limited data from the single family with the more proximal BP3-BP4 deletion suggest this deletion may have little clinical significance. Patients with duplications of the BP3–BP4–BP5 region did not share a recognisable phenotype, but psychiatric disease was noted in 2 of 4 patients.

**Conclusions:** Overall, our findings broaden the phenotypic spectrum associated with 15q13.3 deletions and suggest that, in some individuals, deletion of 15q13.3 is not sufficient to cause disease. The existence of microdeletion syndromes, associated with an unpredictable and variable phenotypic outcome, will pose the clinician with diagnostic difficulties and challenge the commonly used paradigm in the diagnostic setting that aberrations inherited from a phenotypically normal parent are usually without clinical consequences. The increased resolution of molecular karyotyping has led to the delineation of several new submicroscopic deletion and duplication syndromes.<sup>1-4</sup> The occurrence of these genomic disorders<sup>5</sup> is often mediated by low copy repeats (LCRs) which can give rise to various genomic changes by non-allelic homologous recombination (NAHR).<sup>6</sup> Recently, Sharp *et al* reported a novel microdeletion syndrome caused by recurrent deletions of 15q13.3 mediated by NAHR.<sup>7</sup> The estimated frequency of this syndrome among mentally retarded patients is 0.29%, which is comparable with the frequencies of Prader–Willi syndrome (PWS), Angelman syndrome (AS), and Williams–Beuren syndrome.<sup>7</sup>

The proximal 15q region is characterised by a high density of segmentally duplicated blocks<sup>8-10</sup> and therefore prone to several genomic rearrangements leading to partial aneuploidy. The breakpoints (BPs) of such rearrangements cluster in the segmentally duplicated blocks, suggesting NAHR as the mechanism of rearrangement.<sup>11</sup> So far, six BPs have been characterised in the chromosome 15q11q14 region.<sup>12</sup> Deletions between BP1–BP3 and BP2-BP3 give rise to the clinically well known syndromes of PWS and AS caused by lack of expression of imprinted genes between BP2 and BP3.13 Duplications of the PW/AS region (BP1-BP3), either as a result of an interstitial duplication or due to a supernumerary derivative chromosome, are associated with learning disabilities, autistic behaviour and seizures.<sup>14 15</sup> In addition, larger deletions and duplications, including the PWS/AS region, extending to BP4 and BP5, have been described and result in a more extensive phenotype than the original described syndromes.<sup>16-18</sup> A more distal microdeletion comprising BP5 and BP6 was described in a mentally retarded patient with cleft palate and an atrial ventricular septal defect.<sup>19</sup>

Sharp *et al* were the first to describe interstitial deletions and a duplication, comprising the BP4–BP5 region only, leading to a novel microdeletion syndrome on 15q13.3.<sup>7</sup> Rearrangements in this

► An additional figure is published online only at http:// jmg.bmj.com/content/vol46/ issue8

For numbered affiliations see end of article

Correspondence to: Dr B B A de Vries, Department of Human Genetics 849, RUNMC, PO Box 9101 6500 HB Nijmegen, The Netherlands; B.devries@antrg.umcn.nl

Received 23 September 2008 Revised 26 November 2008 Accepted 12 December 2008 Published Online First 21 April 2009

region arise when the flanking duplicons are positioned in a direct orientation, most probably through an inversion polymorphism of the BP4–BP5 region, which generates a configuration predisposing to NAHR.<sup>10 20</sup> In total, six patients with a BP4-BP5 deletion and three patients with a BP3-BP5 deletion were reported. These patients showed mild to moderate mental retardation and seven of the nine deletion cases had epilepsy and/or electroencephalogram (EEG) abnormalities. Although various dysmorphisms were noted among the patients, there was no consistent or recognisable phenotype. More recently, two studies concerning microdeletions associated with schizophrenia reported the BP4-BP5 deletion in a total of 16 out of 4123 patients.<sup>21 22</sup> In total, a mildly impaired cognitive function was noted in five of these patients, although other phenotypic details were not provided. In order to determine whether there are specific clinical features commonly associated with the 15q13.3 microdeletion, further phenotypic studies in larger patient groups are necessary. To address this, we carried out molecular and clinical characterisation of 18 new probands with a deletion comprising the BP4-BP5 region and one patient with a BP3–BP4 deletion. In addition, four patients with a duplication comprising the BP4-BP5 region were included to ascertain the clinical significance of duplications in this region.

#### METHODS

#### **Patients and DNA samples**

In this study, 19 probands with a submicroscopic deletion and four patients with submicroscopic duplications in the BP3-BP4-BP5 region at 15q13.1q13.3 were included. DNA was isolated according to standard procedures. All patients showed a normal karyotype at G banded chromosome studies and clinical information was obtained from the referring physicians. Except for patients 10 and 15 who were referred for a congenital cardiac defect solely, all patients were referred because of development delay, and the 15q13 aberrations were found during their diagnostic work-up. Apart for patient 1, who was tested for a CHRNA7 deletion by targeted multiplex ligation probe amplification (MLPA) analysis in an ongoing study in epilepsy patients, all the submicroscopic deletions and duplications of 15q13.1q13.3 were identified with different diagnostic microarray platforms. The following array platforms were used: patients 3 and 4-32 k bacterial artificial chromosome (BAC) array<sup>23</sup>; patients 5 and 6—1 Mb custom array; patients 2, 7, 8, 9 and 23-44 k Agilent array; patient 10-custom Agilent 105 k array that included high density oligonucleotide coverage of the 15q13.3 region; patient 11—Signature commercial BAC array; patients 14 and 15-244 k Agilent array; patients 12 and 17-HumanCNV370Duo from Illumina; patients 16, 18, 19 and 22—customised 4×44 K Agilent oligonucleotide array<sup>24</sup>; patients 13, 20 and 21-Affymetrix 250 Nsp single nucleotide polymorphism (SNP) array. When parents and other family members were available, de novo or inherited occurrence was investigated using either fluorescence in situ hybridisation (FISH), MLPA or microarray analysis.

#### Molecular testing

The majority of 15q13.1q13.3 rearrangements were fine mapped using a custom high resolution oligonucleotide array (NimbleGen Systems Inc, Madison, Wisconsin, USA) consisting of 135 000 isothermal probes (length 45–75) including 1333 probes within the chromosome 15q13 BP3–BP4–BP5 region (chr15:25 500 000–31 500 000, hg 18, http://genome.ucsc.edu/). DNA from patient 1 was analysed using a custom array with 166 000 probes including 42 698 within the same 15q13 interval (NimbleGen Systems Inc); patient 14 was analysed using a custom array with 72 000 probes, including 1142 probes within the same region (NimbleGen Systems Inc). Hybridisations were performed as described previously<sup>25</sup> and a single normal male control was used as a reference (GM15724, Coriell).

Synthetic MLPA probes were developed in the 15q13.1q15.1 region (27 300 000-38 500 000, hg 18, http://genome.ucsc.edu/) to test for the BP4–BP5 deletion in the family members of patient 3, 4 and 12 (except for the father of patient 4 who was not available for testing). The 10 MLPA probes were designed to nine different genes (NDNL2, TJP1, TRPM1, KLF13, CHRNA7, GREM1 (2x), CHRM5, MEIS2, IVD) in accordance with a protocol provided by MRC-Holland (www.MRC-holland.com). Probe hybridisation and analysis was done as previously described by Schouten et al.<sup>26</sup> All reagents for MLPA reaction and subsequent polymerase chain reaction (PCR) amplification were purchased MRC-Holland (MRC-Holland, from Amsterdam. The Netherlands).

# RESULTS

# Molecular findings

The results of the high resolution targeted 15q13.1q13.3 array are summarised in fig 1. Sixteen patients (cases 1–16) showed a BP4–BP5 deletion of which two were proven to be de novo, 11 were inherited (three paternally and eight maternally), and in three cases the parents were unavailable for testing. These 16 cases were found in a cohort of 6624 persons referred for idiopathic mental retardation and/or congenital abnormalities (0.24%). Two patients (cases 17 and 18) had a BP3–BP5 deletion of which one was proved to be de novo and in the second case the inheritance was unknown. One patient (case 19) had a paternally inherited BP3–BP4 deletion. Three patients (cases 20– 22) had a BP4–BP5 duplication of which one was de novo, and in two patients the parents were unavailable for testing. One patient (case 23) had a paternally inherited BP3–BP5 duplication.

In several families with a proband with a BP4–BP5 deletion siblings were tested for this deletion. The deletion was excluded in the brother of patient 2 (fig 2A). In the family of patient 3 the deletion was detected in two of the three siblings, and in the relatives of patient 4 the deletion was found in four out of five siblings (fig 2B,C and supplemental fig 1). In addition, the BP4– BP5 deletion was identified in the brother of patient 12 (fig 2D). In the family of patient 17 the BP3–BP4 deletion was excluded in a brother of the proband but appeared to be present in her oldest brother and a paternal uncle (fig 2E).

In addition to the de novo 15q13.3 deletion in patient 13, a 700 kb maternally inherited duplication on 22q11.21q11.22 was detected. Besides the BP3–BP5 duplication in patient 23, a 200 kb deletion at 14q31.1 was identified. Both the BP3–BP5 duplication and the 14q31.1 deletion were also present in her father.

#### **Clinical data**

All 23 patients are described in more clinical detail in the section below. The clinical features of all deletion (n = 19) and duplication (n = 4) patients are summarised in tables 1 and 2, respectively. Photographs of patients are shown in those cases where parents consented for publication.

# **Deletion cases**

#### Patient 1

This female (fig 3A) was the first child of non-consanguineous parents and born after an uncomplicated pregnancy with a

**Figure 1** High resolution oligonucleotide array mapping of 15q13–q13.3 rearrangements (chr 15:25.7–31.4 Mb, Hg 18). Patients 1–16 had a deletion of BP4–BP5, patients 17–18 a deletion of BP3–BP5, patient 19 a deletion of BP3– BP4, patients 20–22 a duplication of BP4–BP5, and patient 23 a duplication of BP3–BP5.

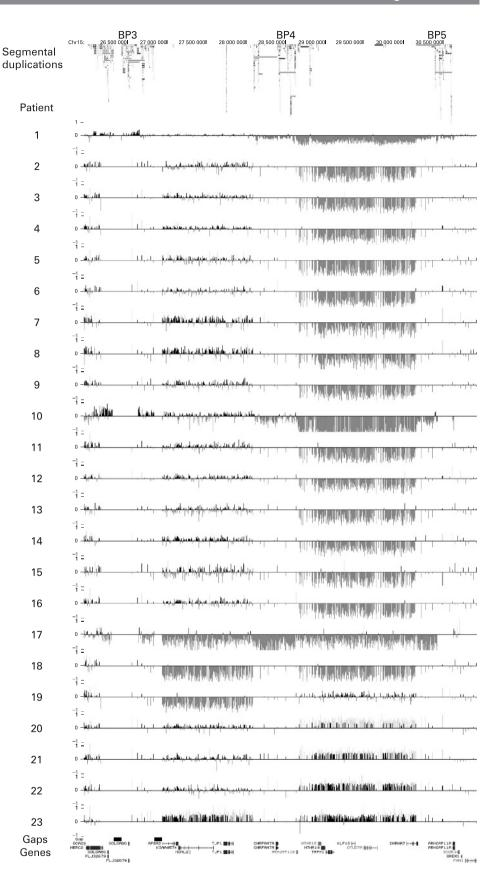

weight of 2960 g (25th centile). At the age of 1 month seizures started. She could walk at the age of 22 months and she pronounced her first words at 4 years. She showed aggressive behaviour in infancy. At adult age she was severely mentally

retarded and speech was restricted to few repetitive sentences. She showed apathetic behaviour, epilepsy and had sleeping problems. She had a short stature of 147.5 cm (<3rd centile) and microcephaly with an occipitofrontal circumference (OFC)



Figure 2 Pedigrees of families in which siblings of the proband were tested. Shaded = mental retardation. Black dot = aberration carrier. (A) Pedigree patient 2. The mother carried the same BP4-BP5 15g13.3 deletion as identified in the proband, who attends a regular primary school, with learning problems. The brother also had learning problems at primary school, but normal chromosomes. (B) Pedigree patient 3. Both sisters (II-I and II-IV) carried the same BP4-BP5 15q13.3 deletion as identified in the mild mentally retarded proband and her healthy father. The deletion was not found in the healthy mother and brother (II-III). Both sisters had had learning problems for which they attended a period of special schooling; however, both had continued regular schooling. (C) Pedigree patient 4. Except for female II-III, all sibs carried the same BP4-BP5 15q13.3 deletion as identified in the mentally retarded proband and his healthy mother. Female II-I and male II-V both had had learning problems in childhood but both showed normal adaptive skills in adulthood. The remaining siblings (II-II, II-III and II-VI) had never had learning problems and finished normal primary and secondary school. (D) Pedigree patient 12. Both brothers had a mild developmental delay and both carried the BP4-BP5 15q13.3 deletion. The mother was not formally assessed but she appeared to have a borderline level of intelligence. (E) Pedigree patient 19. Father and daughter both have a BP3-BP4 deletion. The same deletion was also identified in her oldest brother and paternal uncle who had both had normal development. Her mentally retarded brother was also tested, but did not have the deletion.

of 51 cm (<3rd centile). At clinical examination she presented with an asymmetric skull with bitemporal narrowing, bristly hair, synophrys, blepharophimosis, squint, a bulbous nasal tip and folded helices. Furthermore, she had tapering fingers, deep palmar creases, hypoplastic fourth and fifth toes, an external

rotation of the feet, and multiple pigmented naevi. Magnetic resonance imaging (MRI) of the brain, at 26 years of age, showed several abnormalities consisting of an arachnoidal cyst, parenchymal hypoplasia, subcerebellar picking with dislocation of parenchymal structures, lateral ventricle dilatation and a mild corpus callosum hypogenesis. Microarray analysis showed a BP4–BP5 deletion, which was also present in the normal mother. Family history revealed a sister in good health and a second grade cousin of maternal lineage reported with autism.

#### Patient 2

This boy (fig 3B) was born after a normal pregnancy with a weight of 4170 g (>99th centile) at 37 weeks of gestation. Early development was normal apart from a speech delay. At 5.5 years of age he attended a normal school, but with extra help because of a poor attention span (without hyperactivity) and difficulties in reading and writing. At that time he was healthy apart from asthma and he had a normal growth with a height of 120 cm (91st centile), an OFC of 55 cm (>95th centile), and a weight of 24.3 kg (50th centile). At physical examination full eyebrows, S shaped upper eyelids, a fleshy nose and pigmented naevi were noted. Microarray analysis showed a BP4–BP5 deletion which was also present in his mother (fig 2A). She had attended special school during childhood because of similar reading and writing difficulties as her son. At 35 years of age she had raised two children and showed normal adaptive behaviour. She had an OFC of 57 cm (90th centile), coarse hair, a low frontal hairline, coarse hands and pigmented naevi. Her other son had similar learning problems to the proband, but did not have the BP4–BP5 deletion. Evaluation of the family history revealed a maternal uncle with learning problems.

#### Patient 3

This girl (fig 3C) was born of non-consanguineous healthy parents after 42 weeks of pregnancy with a weight of 3500 g (50th centile). She was treated for a congenital hip dysplasia. After 4 years of age she developed serious behaviour difficulties with temper tantrums and sleeping problems with a disrupted day–night rhythm. At the age of 10 years she had a mild mental retardation (performance IQ 48, verbal IQ 62, total IQ 53) and attended special schooling. At 14 years she had a height of 161 cm (20th centile), an OFC of 54 cm (30th centile) and obvious obesity. She had a hypotonic face, short palpebral fissures, epicantic folds, a full nasal tip, a small mouth, and clinodactyly of the fifth fingers.

Microarray analysis showed a BP4–BP5 deletion which was also present in the healthy father and in two sisters out of three siblings (fig 2B). The father had finished normal level education. Remarkably both sisters attended special school for a couple of years during the initial primary school period. However, they both continued regular schooling afterwards. They both had a flat mid-face and short palpebral fissures (like their mother) and a prominent nasal tip. In addition, the youngest sister had epicantic folds, clinodactyly of the fifth fingers, and a past history of impulsive behaviour, anxiety problems and sleeping difficulties.

# Patient 4

This male (fig 3D) was born after 39+3 weeks of gestation with a weight of 3500 g (20th centile). He showed a severe psychomotor delay: he could walk at 30 months of age but never achieved the ability to speak. In his childhood he had recurrent severe ear infections. An EEG at 14 years of age

																									0 r	iginal	artio
Patient 19	BP3BP4	Female	2 yrs 4 mo	Inherited pat	Moderate	I		+	2	₩ 5 2							Impaired hearing	Up slant palp fissures, hypertelorism		Prominent nasal root		Brachydactyly				ИА	
Patient 18	BP3-BP5	Male	8 yrs	NA	Moderate	I		+ 4	MA	P10 P60	Poor	concentra- tion span					Large ears	Down slant palp fissures, arched eyebrows, long eye lashes		Large nose	Large mouth	Broad fingertips				NA	
Laught 17	BP3-BP5	Male	17 yrs	De novo	Mild	I		+ 6	13-1-20	P3P10 P3	Hyperac-	behaviour						Up slant palp fissures, hypotelorism, synophrys		Short upturned nose	Smooth philtrum	Clinodactyly 5th fingers, brachydactyly	Scoliosis	Mitral valvae prolapse, slightly enlarged	left ventricle Pigmented	Normal	
Faueric 10	BP4-BP5	Female	3 yrs 6 mo	Inherited mat	Moderate	I		1	AN	P95 P60	Poor	tion span			Large	forehead					Thin upper lip, broad mouth, smooth philtrum	Fainted distal finger creases broad first toes sandal gap				NA	
Lauelle 13	BP4-BP5	Female	Fetus 18 wks gestation	Inherited mat	NA	NA		NA	M	NA NA	5													Cardiac hypoplasia, tricuspid	stenosis	Fetal necropsy normal	
Fauent 14	BP4-BP5	Male	5 yrs	NA	Mild	I		+ 0	nc.	P3 P10	Poor	span			Long face and	forehead	Low set, prominent ears, overfolded	nences Down slant palp fissures, lack of eyelashes medial third.	arched eyebrows		Thin upper lip, large mouth					Enlarged subarachnoideal space	
	BP4-BP5	Female	11 yrs	De novo	Mild	+		1 8	2	<p3 P50</p3 	-						Pre-auricular tags	Blepharophi- mosis, hypertelorism		Full nasal tip	Thin upper lip	Clinodactyly 5th fingers, broad hands and feet, brachydactyly				Normal	
	BP4-BP5	Male	13 yrs	Inherited mat	Moderate	1		- 14	MM	P10 P3-P25	-						Large low set ears	Full eyebrows, synophyrys		Bulbous nose		Simian crease bilaterally	Scoliosis, spina bifida occulta S1	5		Nomal	
	BP4-BP5	Female	4 yrs 9 mo	Inherited pat	Mild	I		+ 4	GRL	P45 P50	Obsessive	benaviour, easy upset, hypersensi-	tive to sounds and crowds													Normal	
	BP4-BP5	Female	9 yrs	NA	Normal intelligence	I		1	AN	NA	<u>í</u>													Tetralogy of Fallot		NA	
	BP4-BP5	Female	2 yrs, 8 mo	NA	Mild-moderate	I			2	P84 P75	Autistic	Dellaviour										Clinodactyly fifth fingers			Dry skin	Normal	
Laught 0	BP4-BP5	Female	1 year 6 mo	Inherited mat	Moderate	I		+ 4	L'30	P10 P10	2						Large ears	Down slant palp fissures		Upwards position of nares						NA	
	BP4-BP5	Male	4 yrs	Inherited mat	Severe	I		+ 0	104	P50 P90	Aggressive	benaviour, impulsive behaviour					Large ears					Genu valgum				Neonatal ultrasound normal, MRI/CT NA	
	BP4-BP5	Female	28 yrs	Inherited pat	Learning problems	I		100	GR	P98 P75	2							Strabismus				Patella luxation Genu valgum				NA	
	BP4-BP5	Male	6 yrs, 10 mo	De novo	Severe	I		+ 9	064	P3-P98 >P97								Retinal dystrophy, myopia							Café au lait snots	White matter anomalies, periventricular changes	
	BP4-BP5	Male	44 yrs	Inherited mat	Moderate	I		000	L20	<p3< td=""><td>:</td><td></td><td></td><td></td><td></td><td></td><td></td><td>Strabismus</td><td></td><td>Narrow nasal bridge, pointed tip</td><td>Smooth philtrum, grooved chin</td><td></td><td></td><td></td><td></td><td>NA</td><td></td></p3<>	:							Strabismus		Narrow nasal bridge, pointed tip	Smooth philtrum, grooved chin					NA	
	BP4-BP5	Female	14 yrs	Inherited pat	Mild	I		+	061	P20 P30	Temper	uarurums, impulsive behaviour, poor	attention span							Full nasal tip		Clinodactyly 5th fingers				NA	
Laught 2	BP4-BP5	Male	5 yrs 6 mo	Inherited mat	Learning problems	I			/RJA	P91 >P95	Poor attention	span						S shaped upper eyelids, full eyebrows		Fleshy nose					Pigmented na.evi	NA	_
	BP4-BP5	Female	26 yrs	Inherited mat	Severe	+		1	C7.1	< <83 < P3	Aggressive	in childhood, apathetic	behaviour at adult age	5	Plagioce-	phaly, bitemporal narrowing	Folded helices	Strabismus, blepharophi- mosis, synophrys		Bulbous nasal tip		Tapered fingers, deep palmar creases, 4 th and 5 th roes	u y pupitas ia		Pigmented naevi	Arachnoidal cyst, parenchymal hypoplasia,	allatea ventricles, corpus callosum hypogenesis
	Deletion	Gender	Age	Inheri- tance	Mental retarda- tion	Epilepsy/	abnormal EEG	Hypotonia Pi++	weight	Height OFC	Behaviour	SUIAIDOUD		Other features	Cranial		Ears	Ocular region		Nose	Mouth area	Extremities	Spine	Heart	Skin	Brain MRI/CT	

515

	Patient 20	Patient 21	Patient 22	Patient 23
Duplication	BP4–BP5	BP4–BP5	BP4–BP5	BP3–BP5
Gender	Male	Female	Female	Female
Age	17 yrs	4 yrs, 6 mo	20 yrs	4 yrs, 10 mo
Inheritance	NA	De novo	NA	Inherited pat
Mental retardation	Mild	Mild	Mild-moderate	Severe
Epilepsy/abnormal EEG	_	-	_	-
Hypotonia	+	-	+	+
Birth weight	P50	>p98	NA	P3-P98
Height	P30	P50	P3	P25
OFC	P60	P45	P60	P50
Current weight	NA	>P98	NA	>P98
Behaviour problems	Autistic features, bipolar disorder	-	Preoccupation with food, extremely talkative	Autistic features, self mutilation
Other features				
Ocular region	Synophrys	Hypertelorism	Slightly deep set eyes	
Nose	High nasal bridge			
Ears	Low set ears, recurrent ear infections	Low set ears, recurrent ear infections		
Extremities	Cut. syndactlyly fingers, brachydactyly, cut syndactyly 2–3 toes	Single palmar crease		
Abdomen/urogenital	Cryptorchid testes	Inverted nipples		
Brain MRI/CT	Normal	Normal	NA	normal

CT, computed tomography; EEG, electroencephalogram; mo, months; MRI, magnetic resonance imaging; NA, information not available; OFC, occipitofrontal circumference; pat, paternal; yrs, years.

showed no abnormalities. At physical examination at the age of 44 years he was severely mentally retarded, he had a height of 168 cm (<3rd centile), and an OFC of 55 cm (7th centile). He presented with a high forehead with receding hair, strabismus convergens, a thin nasal bridge, a pointed nasal tip with the columella below the alae nasi, a grooved chin, and a mild pectus excavatum.

Microarray analysis showed a BP4–BP5 deletion. The same deletion was present in his healthy mother and four of his five siblings (fig 2C and supplemental fig 1). The mother had attended normal schooling. Two of the four siblings had had learning problems in childhood and attended special schooling, and the other two siblings had visited regular schooling. All

siblings showed normal adaptive skills and two of them had in total four children of which one had visited special schooling.

#### Patient 5

This male was born after 40 weeks of gestation with a normal birth weight of 3425 g (50th centile). Although he was born with a normal head circumference of 36 cm (50th centile) he was noted to have developed a macrocephaly with a head circumference of 54.5 cm (>97th centile) at 5 years 4 months of age. He could sit at 8 months and walk at 17 months of age. At the age of 6 years 10 months he showed an apparent speech delay, had a normal weight and height, macrocephaly, a mild hypotonia, retinal dystrophy, myopia and several café au lait

Figure 3 Probands with a deletion comprising BP4-BP5. Photographs of probands with a deletion of BP4-BP5 from left to right: (A) Patient 1 at 26 years. (B) Patient 2 at 5 years 6 months. (C) Patient 3 at 14 years. (D) Patient 4 at 40 years. (E) Patient 8 at 1 year 6 months. (F) Patient 9 at 2 years 8 months. (G) Patient 11 at 4 years 9 months. (H) Patient 13 at 11 years. (I) Patient 16 at 3.5 years of age. In addition, one patient (J) with a deletion of BP3-BP5 at 15q13.1q13.3: patient 17 at 17 years. No recognisable facial phenotype could be established based upon the facial and further clinical appearance.

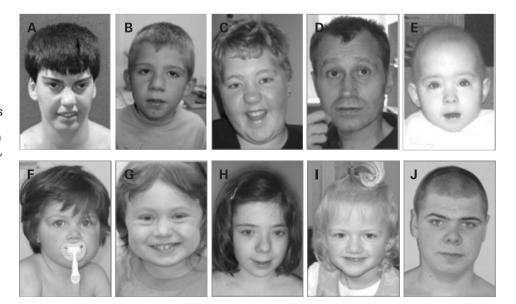

spots, and no obvious dysmorphisms. MRI of the brain at 1 year 11 months of age showed diffuse changes, and periventricular and subcortical white matter in the left parietal and temporal regions. He was not having seizures, behavioural or sleeping problems. Microarray analysis showed a BP4–BP5 de novo deletion.

#### Patient 6

This female proband was born at term with a birth weight of 4050 g (>97th centile). She is a member of a complex socially disadvantaged family and has two brothers and two sisters. Another two sisters died in early life, one from sudden death at 5 weeks of age and the other after complications related to seizures at 2 years of age. The proband attended special primary school and a career orientated high school during childhood. At the age of 28 years she functioned at a low normal mental level. Her stature was 182 cm (98th centile) and she had a weight of 105 kg (>97th centile). Medical history revealed two surgeries for strabismus and patella luxation, respectively. She never had seizures or behaviour problems. Microarray analysis showed a BP4–BP5 deletion which she inherited from her father.

#### Patient 7

This male was born after 40 weeks of gestation with a normal weight (80th centile), length (50th centile) and OFC (80th centile). He could sit at 18 months and walk unsupported at 3 years of age. At the age of 4 years he had an average height (50th centile) and weight (60th centile) and a large OFC (90th centile). He showed a severe mental retardation without speech development, hypotonia and aggressive and impulsive behaviour. He did not show apparent dysmorphisms and did not have seizures. Family history revealed several mild mentally retarded relatives and two sibs with a severe mental retardation. Microarray analysis showed a BP4–BP5 deletion which was inherited from his mother.

#### Patient 8

This female (fig 3E) was prematurely born after 28 weeks of gestation with a weight of 1100 g (50th centile), a length of 36 cm (45th centile), and an OFC of 23 cm (3rd centile). Neonatal cerebral ultrasound was normal. She started to sit unsupported at 12 months post-term date and showed a delay in speech development. At 1 year and 6 months she showed a moderate developmental delay and had a length of 75.5 cm, an OFC of 44.5 cm (both 10th centile corrected for prematurity) and a weight of 9290 g (40th centile). She had downslanting palpebral fissures, ptosis, epicanthic folds, an upward position of the nares and large low set ears. Family history revealed a mild mental retardation of the father and two miscarriages. Microarray analysis showed a BP4–BP5 deletion which was maternally inherited.

#### Patient 9

This female (fig 3F) was born after an uncomplicated pregnancy at 39 weeks 6 days with a weight of 2750 g ( $\leq$ 3rd centile) and a length of 47 cm ( $\leq$ 3rd centile). She could walk independently at 2 years of age and had a delayed speech development. At the age of 2 years 8 months she had a height of 98.5 cm (84th centile), a weight of 15.6 kg (50th centile) and an OFC of 50 cm (75th centile). She presented with a mild to moderate mental retardation and showed autistic behaviour, avoiding eye contact. An MRI of the brain was normal. She showed no obvious dysmorphisms except for a clinodactyly of both fifth fingers and a dry skin. Microarray analysis showed a BP4–BP5 deletion, the inheritance of which remained unknown.

# Patient 10

This 9-year-old female presented at birth with a congenital cardiac defect consisting of a tetralogy of Fallot and a triphalangeal thumb; the latter was also present in the father. Birth and current parameters were unavailable. She showed a normal cognitive development without a history of mental delay, autism or seizures. She had no apparent dysmorphisms except for a mild hypertelorism. Microarray analysis showed a BP4–BP5 deletion, the inheritance of which remains unknown.

# Patient 11

This girl (fig 3G) was born after 40 weeks of pregnancy complicated by polyhydramnios with a weight of 4400 g (95th centile). She could sit independently at 9 months and walk at 19 months of age. Until the age of 3 years she expressed fewer than five words. At 4 years 9 months of age she showed developmental delay with fairly poor expressive language and around 60 words of vocabulary. She did not have seizures and brain MRI was normal. She has had behaviour problems consisting of obsessive cleanliness of mouth, face and hands; she is easily emotionally upset and hypersensitive with crowds and sounds. Microarray analysis showed a BP4-BP5 deletion which she inherited from her father. He also had been delayed in walking and in speech development and attended special school during childhood. However, at adult age he spoke very well, could spell and read, and showed normal adaptive behaviour and raised one child.

# Patient 12

This male was born after an uncomplicated pregnancy at 42 weeks of gestation. Speech development was significantly delayed. At the age of 13 years he was moderately mentally retarded with an IQ of 49. He had no epilepsy and an MRI of the brain was normal. Cardiac and ophthalmological examination were also normal. On a skeletal survey he had a marked scoliosis and a spina bifida occulta of S1. On clinical examination he had a nasal speech, a height on the 10th centile, a weight below the 3rd centile, and a head circumference between the 3rd and 25th centile. He had a long face, thick eyebrows with a synophrys, a bulbous nose and large low set ears. The hands showed bilateral simian creases. Microarray analysis showed a BP4-BP5 deletion that was also identified in his mother and his brother (fig 2D). Although his mother was not formally assessed she appeared to have a borderline level of intelligence. His brother was mentally retarded with an IQ of 50–56 at the age of 13 years.

#### Patient 13

This 11-year-old daughter (fig 3H) of non-consanguineous parents was born at 40 weeks gestation with a weight of 2850 g (3rd centile). At birth bilateral pre-auricular tags were noted and later surgically removed. She started to walk unsupported at the age of 2.5 years. An MRI of the brain at 3.5 years of age was normal. At age 5 years she was known to have a developmental delay of approximately half a year, short stature (<3rd centile) and absences. At age 7 years her IQ was estimated to be 50. At that time she visited a regular primary school, however, with difficulties for which she received extra help. An EEG at 9 years showed frontal ictal epileptic activity.

At 11 years she still had a short stature (135.5 cm, <3rd centile) and a relative high weight (54 kg, 80th centile), and a normal OFC. Several dysmorphic features were noted, such as hypertelorism, blepharophimosis, a full nasal tip, a thin upper lip, clinodactyly of the fifth fingers, broad hands and feet, and distal brachydactyly of fingers and toes. Furthermore, she had a nasal speech and showed normal behaviour. Microarray analysis revealed a de novo BP4–BP5 deletion.

# Patient 14

This 5-year-old male was born at term with a weight of 3150 g (50th centile) and a length of 49 cm (50th centile). Pregnancy was complicated with gestational diabetes. Prenatal amniocentesis showed a normal 46,XY karyotype. At the age of 18 months, the boy was first evaluated due to developmental delay, hypotonia and dysmorphic features. On MRI, an unspecific increased size of the subarachnoideal space was reported. He never had seizures. Family history was unremarkable and both parents had normal intelligence as well as his only sister of 11 years. On examination, he had a height of 102 cm (3rd centile), a weight of 15 kg (3rd centile), and an OFC of 48 cm (10th centile). He had a long face and long forehead, downslanting palpebral fissures with lack of eyelashes in the medial third, arched eyebrows, low set and protruding ears with overfolded helices, thin upper lip and a large mouth. Sloping shoulders with protruding scapulae as well as hyperlaxity were also noticed. He showed friendly behaviour and poor concentration skills. Formal IQ testing had not been performed but at 5 years of age he was functioning at about a 3.5 years level on a developmental scale for language and motor skills. Microarray analysis showed a BP4-BP5 deletion, the inheritance of which remained unknown.

#### Patient 15

A prenatal diagnosis of cardiac malformation was detected by fetal ultrasounds at 16 weeks gestation in an otherwise normal pregnancy and verified 2 weeks later as right cardiac hypoplasia with severe tricuspid stenosis. Prenatal amniocentesis showed a normal 46,XX karyotype. Pregnancy was subsequently interrupted due to the bad prognosis of the heart malformation. The fetal necropsy confirmed the cardiac findings and detected no other malformations. Both parents were apparently healthy and with normal intelligence as well as their two living children, a boy and a girl. The brother of the mother was reported to have an unspecified cardiac congenital cardiac defect but he was not available for examination. Microarray analysis showed a BP4–BP5 deletion that was inherited from the asymptomatic mother.

#### Patient 16

This 3.5-year-old girl (fig 3I) was born at 34 weeks of gestation due to maternal health problems (severe asthma and bronchiectasis). After birth she was found to have a pneumothorax. Family history revealed a mother without educational qualifications and a father who had learning problems. Furthermore, she had a brother, who was diagnosed with epilepsy, but had a normal development. A maternal sister attended special school during childhood and two of her three children were visiting special school. At 3.5 years she had a moderate to severe developmental delay, a poor concentration and behavioural problems. She had a height of 113.5 cm (91–98th centile), a weight of 17 kg (75th–90th centile), and an OFC of 51.1 cm (50th–75th centile), curly blond hair and a large forehead. She had a broad mouth with a thin upper lip and a protuberant tongue. She had small widely spaced teeth and a smooth philtrum. Furthermore, she had faint terminal creases on her fingers and broad big toes with a wide sandal gap. Microarray analysis showed a BP4–BP5 deletion that was inherited from the mother.

# Patient 17

This boy (fig 3J) was born with a normal birth weight, length and OFC. He started to walk at the age of 14 months. His speech development was delayed and he was diagnosed with a mild mental retardation for which he received special schooling. The family history revealed two maternal half brothers, children of the grandmother, who had had learning difficulties. At the age of 13 years he presented with signs of pubertas praecox with a DHEAS (dehydroepiandrosterone sulfate) concentration of 7.55 µmol/l and gynaecomastia. MRI of the brain at 14.5 years of age showed no abnormalities. An ultrasound of the heart showed mitral valve prolapse and the size of the left ventricle was on the upper border of normal. At the age of almost 17 years he demonstrated profound hyperactive behaviour, enuresis nocturna, and apparent speech problems including dyspraxia and agrammatism. He had a weight of 83 kg (body mass index 30 kg/ m<sup>2</sup>), a height of 166 cm (between 3rd and 10th centile), and microcephaly with an OFC of 54 cm (3rd centile). At physical examination he showed mild hypotonia, obesity, upslanting palpebral fissures, a synophrys, a short nose with an upturned nasal tip, a smooth philtrum and several naevi in the neck. Furthermore, he had a shawl scrotum, scoliosis, clinodactyly of the fifth fingers and brachydactyly. Microarray analysis showed a BP3-BP5 deletion which was proven to have occurred de novo.

# Patient 18

The pregnancy of this patient was complicated by premature rupture of membranes at 30 weeks of gestation. This boy was born at 35 weeks by emergency caesarean section after failure of induction of labour which had been initiated due to poor fetal growth. After birth he was treated for minor respiratory difficulties and mild jaundice. He also had polycythaemia which resolved spontaneously. His birth weight was 2520 g (50th centile). At 20 months, he was noted to have developmental delay, hypotonia and dysmorphic features. Family history revealed a mother with mild to moderate learning difficulties. He had three siblings with the same parents, one brother with learning difficulties, and two unaffected siblings. He also had one half sister with developmental delay and a half twin sibpair, less than 1 year old, with a possible developmental delay. The proband was fostered from an early age because his mother was unable to cope looking after her children. For this reason information on early development was scarce. At 5.5 years of age his developmental age for gross motor and speech development was 3.5 years. On examination, at the age of 8 years, his height was 124.7 cm (25th centile), his weight was 22.1 kg (9th centile), and he had an OFC of 53 cm (25th centile). He had long, downslanting palpebral fissures and long eyelashes, arched eyebrows, large ears and a large mouth. He had hirsutism on his back, prominent finger pads and broad finger tips, with short fifth fingers. He was generally hypotonic in his limbs. He showed friendly behaviour and sometimes had difficulties in maintaining his concentration. He had not had any seizures and a cerebral MRI or CT scan had not been performed. Microarray analysis showed a BP3-BP5 deletion, the inheritance of which remained unknown.

#### Patient 19

This girl was born with a weight of 2250 g (<3rd centile) at 39 weeks of gestation. The pregnancy had been complicated by intrauterine growth retardation and an elevated  $\alpha$ -fetoprotein (AFP), prompting concern for spina bifida. However, fetal ultrasound showed a normal anatomy and she presented with a closed spine at birth. At 9 months she appeared to have a degree of central hypotonia and failure to thrive. At 2 years of age her weight had caught up to the 9th centile at 10.7 kg but her height remained below the 3rd centile. She was microcephalic with an OFC of 45 cm (<3rd centile). She was functioning at approximately 16 months for her gross motor skills and other areas of development. During physical examination hypertelorism, upward slanting palpebral fissures, a prominent nasal root and brachydactyly were noted. Microarray analysis showed a BP3–BP4 deletion, which she had inherited from her father who showed a normal cognitive function. The same deletion was also confirmed in her 5-year-old brother and paternal uncle, who had both had a normal development. Her other brother, aged 4 years, was also mentally retarded but did not have the BP3-BP4 deletion (fig 2E).

# Duplication cases

# Patient 20

This male patient was born after 36.5 weeks of gestation with a weight of 2900 g (50th centile). The family history revealed psychiatric problems in both parents-the mother had a personality disorder and recurrent depressions, and the father was known to have schizophrenia. During childhood he was fostered for several periods when his mother was hospitalised for recurrent depression and a borderline personality, therefore information on early childhood is minimal. CT of the brain and an EEG at 6 years of age were normal. He had recurrent ear infections and received a transplant tympanic membrane because of cholesteatomatosa. At the age of 13 years he was operated on for a right sided undescended testis. He had a mild mental retardation and received special education both in primary and secondary school. He was known to have aggressive behaviour from childhood onwards. At 17 years he was diagnosed with a bipolar disorder type II, PDD-NOS (pervasive development disorder not otherwise specified) and showed autistic features. At physical examination he presented with a slender build with small shoulders and narrow thorax, height of 179.5 cm (30th centile) and an OFC of 58.2 cm (60th centile). He had a hypotonic narrow face, coarse hair with a white forelock, synophrys, apparent low set ears with folded helices and a prominent lobule, a high nasal bridge and wide spaced teeth. Furthermore, he had short fingers bilaterally with a mild cutaneous syndactyly of the second, third and fourth fingers. In addition, he had a partial cutaneous syndactyly of the second and third toes bilaterally. Microarray analysis revealed a BP4-BP5 duplication, the occurrence of which could not be assessed in both parents.

# Patient 21

This girl was born with a weight of 4850 g (>98th centile) and a length of 51 cm (50th centile). At the age of 4 years 6 months she had a mild developmental delay. At that time she presented with a stiff way of moving, mild behaviour problems, obesity and recurrent ear infections. She had a height of 109 cm (50th centile), an OFC of 50.2 cm (45th centile) and a weight of 26.2 kg (>98th centile). Physical examination revealed mild dysmorphic facial features consisting of brachycephaly, a broad

and short forehead, low set simple formed ears with flat upper helices and hypertelorism (the latter also present in mother). Furthermore she had inverted nipples, a right sided transverse palmar crease, flat arches of both feet, hypermobility of joints and dry skin. An MRI of the brain showed no abnormalities. Microarray analysis revealed a BP4–BP5 duplication which had occurred de novo.

# Patient 22

This female patient had been in foster care since infancy. Early information was therefore not available and family history was unknown.

During childhood she attended a special school and had severe learning difficulties. She did not have major behavioural problems but was said to have a preoccupation with food and a tendency to overeat. She was extremely talkative. At 20 years her height (25th centile) and OFC (60th centile) were normal. She progressed through puberty normally and had normal sexual development. On examination she had no apparent dysmorphisms.

# Patient 23

This girl was born after an uneventful pregnancy with a normal weight, length and OFC. She showed a delayed motor development and started to walk at 19 months of age. At the age of 4 years 10 months she had a severe mental retardation with no obvious motor problems any more. She was overweight with a weight of 24 kg (>98th centile), and had a normal height of 105 cm (25th centile) and an OFC of 50 cm (50th centile). MRI of the brain at the age of 2 years showed no abnormalities. She had no obvious dysmorphic features although she did not resemble her parents. She presented with distant behaviour reminiscent of autism with repetitive rocking and head banging. In addition to a BP3–BP4 duplication, a 200 kb deletion at 14q31.1 was identified in this girl. Both rearrangements were also present in her healthy father, who was of normal intelligence and appearance.

#### DISCUSSION

To determine the clinical and molecular characteristics of segmental aneuploidies in the 15q13.3 region, we studied 18 newly identified probands with a deletion comprising the BP4-BP5 region (including two cases with a deletion of BP3-BP5 region), one patient with a BP3-BP4 deletion only, and four new probands with a duplication comprising the BP4-BP5 region (including one case with a duplication of BP3-BP5). The 16 cases with a BP4-BP5 deletion were found in a cohort of 6624 persons with idiopathic mental retardation and congenital abnormalities (0.24%).

The deletion cases showed a broad phenotypic variability. Of the 17 living probands with a BP3–BP5 (n = 2) or BP4–BP5 (n = 15) deletion, 16 had a degree of cognitive impairment varying from mild learning problems to all levels of mental retardation. Thirteen relatives carrying the deletion and one proband (case 10) functioned at a normal cognitive level: the latter was ascertained for array analysis because of tetralogy of Fallot and limb abnormalities. In the majority of patients, no significant dysmorphisms were noted. Behavioural problems were frequent in our patient cohort (10/17 probands, 59%) and mainly comprised poor attention span, hyperactivity, and aggressive and impulsive behaviour (table 1). Another common feature was hypotonia (8/17 probands, 47%) and a prominent or bulbous nasal tip (6/17 probands, 35%). Less frequently

observed features were short stature (4/17 probands, 24%), strabismus (3/17 probands, 18%), large ears (4/17 probands, 24%), cardiac defects (3/18 probands, 17%), clinodactyly of the fifth fingers (4/17 probands, 24%), and pigmented naevi (3/17 probands, 18%). However, all these frequencies would be significantly lower if healthy relatives with the same deletion were included. In addition, only two patients had a history of seizures which is less frequent in our cases than those reported previously,<sup>7</sup> and does not support the idea that seizures are a common manifestation in patients with a 15q13.3 microdeletion. Based on the phenotypic features in the individual patients in this series with a deletion including BP4–BP5, no straightforward clinically recognisable phenotype could be established (fig 3, table 1).

We identified one patient (case 18, fig 2E) with a deletion of BP3-BP4, which was also present in her oldest brother, father and uncle, who all had normal cognitive development, but was not present in her mentally retarded brother. A further inherited BP3-BP4 deletion was previously described in a developmentally delayed girl and her normal father,7 but not in over 2000 controls in different studies describing copy number variation in control individuals.<sup>27–36</sup> Based upon these numbers, the BP3–BP4 deletion appears to be a rare event which is likely to reflect the genomic architecture of this region in which there is greater homology between the inverted repeats at BP4-BP5 than BP3-BP4. The limited data so far indicate that the BP3–BP4 deletion is a novel copy number variation of doubtful clinical significance, especially as the phenotype of both the BP3-BP5 cases (case 16 and 17) was not more severely affected than that of patients with a deletion comprising BP4-BP5 only.

Remarkably, at least 11 of the 16 BP4–BP5 deletions were inherited. One of these parents had a mild mental retardation (mother of patient 7), one appeared to have a borderline mental functioning (mother of patient 12), and four had some learning difficulties as a child only (parents of patients 2, 3, 11 and 16). In four different families all siblings were tested, and seven of 10 siblings carried the same deletion (fig 2A–D). One sibling had mild developmental delay, four had learning problems in childhood, but functioned normally at a later age, and two never had learning problems at all. All, but one, parents and adult siblings showed normal adaptive function and 13 of them raised children.

In addition, in two recent studies reporting recurrent microdeletions associated with schizophrenia, a 15q13.3 deletion was identified in seven out of 4123 schizophrenia patients and eight out of 39 800 controls in the first study,<sup>21</sup> and in nine out of 3391 patients and none of the 3181 controls in the second.<sup>22</sup> The fact that we found the deletion in several normal family members of mentally retarded probands and in several controls suggests that the BP4–BP5 deletion alone does not lead to mental retardation per se.

Therefore, we assume that the BP4–BP5 deletion plays a significant contributing role in the pathogenesis of different conditions affecting the brain, such as mental retardation and schizophrenia, in the affected individuals, but the variable phenotypic outcome of the deletion is likely to be determined in conjunction with other factors. This is similar to the 22q11.2 microdeletion syndrome which was initially found in patients with DiGeorge syndrome and velocardiofacial syndrome predominantly.<sup>37</sup> However, several later studies showed that individuals, often parents of affected children, with "subclinical deletions" were more common than previously considered.<sup>38–41</sup> The familial occurrence (parent–child) of the 22q11.2 deletion varied in different studies from 5–28%.<sup>37 42–45</sup>

Another deletion with a comparable complex inheritance pattern is the 1q21 microdeletion associated with the thrombocytopenia absent radius (TAR) syndrome.<sup>46 47</sup> Although this deletion was not observed in a normal control population, approximately 75% of the TAR patients inherited the 1q21 deletion from an unaffected parent. This suggests that haploinsufficiency of the deleted region alone is not sufficient to cause TAR syndrome in the carrier parent, but is a prerequisite for the phenotype in the affected offspring. Located slightly more distal on chromosome 1q21.1, other recurrent reciprocal rearrangements have also been described. These (most commonly 1.35 Mb deletions and duplications) result in a considerable variability in expressivity among the probands and in several cases have also been inherited from apparently unaffected parents.<sup>48</sup>

A further, recently described, disease susceptibility locus is 16p13.1.<sup>49</sup> Deletions of a 1.5 Mb segment on chromosome 16p13.1 are associated with mental retardation, microcephaly, seizures and behavioural problems. Duplications seem to predispose to autism in males. However, both aberrations show incomplete penetrance which is demonstrated by their presence in apparently unaffected relatives.<sup>50</sup>

The 15q13.3 microdeletion is associated with a highly variable intra- and inter-familial clinical phenotype despite the uniformity of the chromosome deletion. For the 22q11.2 syndrome and other microdeletion syndromes various hypotheses have been proposed to explain the broad phenotypic spectrum also applicable to the 15q13.3 deletion. Besides the contributing contiguous genes, one other molecular mechanism might be the presence of a masked recessive mutation or functional polymorphism in one of the genes on the remaining allele, such as *COMT* polymorphism described in the 22q11.2 microdeletion syndrome.<sup>51</sup> In the 22q11.2 microdeletion syndrome, the presence of the low activity variant, in addition to a deletion of the other allele, is a risk factor for prefrontal cortical volume decline, a lower cognition and developing psychotic symptoms.<sup>51</sup>

Epigenetic or environmental factors are another possible explanation as suggested by discordance in clinical outcome of monozygotic twins with a 22q11.2 deletion.<sup>52 58</sup> The possibility of expression differences between phenotypically diverse family members with a 15q13.3 deletion caused by an imprinting defect, such as in PWS or AS, seems unlikely since several of the BP4–BP5 deletion cases were inherited from both males and females as parents of origin (two paternal, five maternal). Moreover, none of the genes in this region have been described to possess imprinting characteristics (Genomic Imprinting Website: www.geneimprint.com/site/genes-by-species, September 2008).

A further explanation might be that some individuals are able to overcome one or more impairments, caused by haploinsufficiency of specific genes, during pre- or postnatal development. This is consistent with the observation that some individuals showed a normal development from birth onwards, whereas others did have some learning problems during childhood, but functioned at a normal level in adulthood. A similar mechanism had been proposed for the occurrence of the specific heart defects in 22q11.2 microdeletion syndrome, where reduction in penetrance during development was demonstrated in a 22q11.2 deletion mouse model.<sup>54</sup> As in humans, not all carrier mice show a cardiac defect at birth. However, all embryos show abnormal small fourth pharyngeal arch arteries during early embryogenesis in contrast to their wild type counterparts. Many embryos (68%) later overcome this early defect and develop normally. This ability to overcome the primary embryological defect appears to be a key factor in determining the final penetrance. We hypothesise a similar mechanism could play a role for cognitive functioning in 15q13.3 cases.

In addition, we described four patients with a duplication on 15q13.1q13.3: three cases with a duplication of the BP4–BP5 region and one patient with a BP3–BP5 duplication. Features noted in at least two out of four affected individuals in addition to the mental retardation were behavioural problems, autism, hypotonia, obesity, recurrent ear infections and low set ears. None of these patients had structural brain abnormalities or epileptic seizures. Although some dysmorphic features were noted in individual patients, these patients did not share a common recognisable phenotype (table 2).

To conclude whether this duplication is pathogenic is rather difficult with the limited number of patients (n = 4) in our cohort and the unknown inheritance of the duplication in two of them. Remarkably, the duplication was proven de novo in one of the patients, which could be interpreted as evidence of pathogenicity, but it was inherited from a normal parent in one of the other patients and two duplications in the BP3–BP4–BP5 region have been identified in a control set consisting of 960 non-retarded individuals.<sup>7</sup> The duplication might be a genetic modifier contributing to mental retardation and future studies of persons with 15q13 duplications are needed to determine whether there is a correlation with psychiatric disease and cognitive functioning in these patients.

There are six known genes (fig 1) within the BP4–BP5 region (29.0-30.5 Mb, hg 18), any or all of which may contribute to the phenotypes observed in patients with deletions. The CHRNA7 gene encodes a synaptic ion channel protein mediating neuronal signal transmission. It has been suggested that the CHRNA7 gene is an interesting candidate gene in the pathogenesis of epilepsy,55 56 but the frequency of epilepsy in our cohort probands was relatively low (12%). If all BP4-BP5 carriers (probands and relatives) are considered, the frequency becomes even lower (6%). Interestingly, several patients with a deletion showed apparent behavioural problems such as aggressive and impulsive behaviour, autism, short attention span and hyperactivity. Moreover, in two patients with a duplication, clear psychiatric disease was reported: one patient presented with autistic features and bipolar disorder and another patient showed autistic behaviour and self mutilation. Interestingly, patients with supernumerary marker(15) chromosomes frequently show autistic behaviour. Although these duplications are often confined to the PWS/AS region (BP1-BP3), patients with larger markers including BP4 and BP5 have been described.57-59 Different studies have shown linkage of markers in the proximity of the CHRNA7 gene with schizophrenia, with an endophenotype of schizophrenia (the P50 sensory gating disorder) and with bipolar disorder.<sup>60-62</sup> However, these findings were not consistently replicated.<sup>63 64</sup> Recently BP4-BP5 deletions have been described in 16 individuals with schizophrenia, one of whom also had autism.<sup>21-22</sup> This association with psychiatric disease suggests an even broader developmental impact of the BP4-BP5 deletion than previously recognised. Remarkably, none of our deletion carriers, probands and relatives had schizophrenia, although one patient had autism and several cases showed apparent behaviour problems. Neither of the two schizophrenia studies discusses whether duplications of the same region have been found in these individuals. In our series, one duplication case with bipolar disorder, a disease closely related to schizophrenia, had a father with schizophrenia who was unfortunately unavailable for

testing. In order to establish a possible relationship of duplications in this region with psychiatric disorders further studies will be necessary.

Cardiac defects were noted in three deletion patients (18%): one patient with mitral valve prolapse and a slightly enlarged left ventricle, one patient with tetralogy of Fallot, and a fetal case with right cardiac hypoplasia with severe tricuspid stenosis. Interestingly, one of the genes within the BP4-BP5 region is *KLF13* (Kruppel-like transcription factor 13) encoding a member of the Kruppel-like family of zinc finger proteins that was recently identified as a regulator of cardiac gene expression and heart morphogenesis.<sup>65</sup> KLF13 is a well conserved gene and a functional knockdown of KLF13 in Xenopus embryos results in a cardiac phenotype. In these embryos initial heart development was normal but, 5 days post-fertilisation, the heart was visibly smaller and histological examination of the KLF13 depleted hearts showed several defects including a lack of ventricular trabeculation, atrial septal defects, delayed atrioventricular cushion formation and maturation of valves.<sup>66</sup> We suggest that the finding of a 15q13.3 deletion, comprising the KLF13 gene, in a patient should warrant further cardiac evaluation.

In conclusion, the clinical significance of the 15q13.3 microduplication remains uncertain, although it may be associated with cognitive impairment and psychiatric disease. The 15q13.3 microdeletion does not lead to an as yet clinically recognisable syndrome but comprises an extensive clinical spectrum ranging from normal development to learning problems, to mild and even severe mental retardation, and may also predispose to psychiatric disease. The existence of microdeletions, associated with an unpredictable and variable phenotypic outcome, will present the clinician with diagnostic difficulties and will challenge us to re-evaluate the commonly used paradigm in the diagnostic setting—that aberrations inherited from a phenotypically normal parent are usually non-pathogenic.

Author affiliations: <sup>1</sup> Department of Human Genetics, Radboud University Nijmegen Medical Centre, Nijmegen, The Netherlands; <sup>2</sup> Department of Genome Sciences, University of Washington School of Medicine, USA; <sup>3</sup> Centre for Medical Genetics and Centre for Developmental Disorders, Ghent University Hospital, Ghent, Belgium; <sup>4</sup> Department of Genetic Medicine and Development, University of Geneva Medical School, Geneva, Switzerland; <sup>5</sup> Department of Human Genetics and Pediatrics, University of Michigan, Ann Arbor, Michigan, USA; <sup>6</sup> Centre for Human Genetics, University Hospital, Catholic University of Leuven, Leuven, Belgium; <sup>7</sup> Wessex Clinical Genetics Service, Southampton University Hospitals NHS Trust, Princess Anne Hospital, Southampton, UK; <sup>8</sup>Laboratory of Genetic Diagnosis, Unit of Pediatrics and Medical Genetics and Unit of Neurology and Clinical Neurophysiology, I.R.C.C.S. Associazione Oasi Maria Santissima, Troina, Italy; <sup>9</sup> Department of Clinical Genetics, Oxford Radcliffe Hospitals NHS Trust, Churchill Hospital, Oxford, UK; <sup>10</sup> Oxford Regional Cytogenetics Laboratory, Oxford Radcliffe Hospitals NHS Trust, Churchill Hospital, Oxford, UK; <sup>11</sup> Institute of Molecular and Cell Biology, University of Tartu/Estonian Uxford, UK, Institute of Molecular and Cell Diology, Chronology of Marca Exercise Biocentre, Tartu, Estonia; <sup>12</sup> Department of Medical Genetics, University and University Hospital of Antwerp, Antwerp, Belgium; <sup>13</sup> Department of Genetics, University Medical Centre Groningen, Groningen, The Netherlands; <sup>14</sup> Department of Human Genetics, UNIVERSITY of Construction University Provided States and Centre Construction (Construction) (Constru University of Chicago, Chicago, USA; <sup>15</sup> Genetics Unit, Universitat Pompeu Fabra, and U735 CIBERER, Barcelona, Spain; <sup>16</sup> Department of Medical Genetics, Addenbrookes Hospital, Hills Road, Cambridge, UK; <sup>17</sup> National Genetics Reference Laboratory (Wessex), Salisbury, UK; <sup>18</sup> Wessex Regional Genetics Laboratory, Salisbury NHS Foundation Trust, Salisbury District Hospital, Salisbury, UK; <sup>19</sup> Human Genetics Division, School of Medicine, Southampton University Hospitals NHS Trust, Southampton, UK; <sup>20</sup> Heart Institute, University of São Paulo Medical School, São Paulo, Brazil; <sup>21</sup> Oxford Partnership Comprehensive Biomedical Research Centre, The Wellcome Trust Centre for Human Genetics, Churchill Hospital, Oxford, UK; <sup>22</sup> Program in Molecular Medicine and Genetics, Hospital Universitari Vall d'Hebron, Barcelona, Spain; <sup>23</sup> Howard Hughes Medical Institute, Seattle, Washington, USA

**Acknowledgements:** We thank all the parents and children who have participated in this study. We would also like to acknowledge Gaby van de Ven-Schobers for her assistance, Dr Elham Sadighi Akha, Ms Julie Evans and Dr Anneke Seller for sample processing.

**Funding:** This work was supported by grants from the European commission: AnEUploidy project (LSHG-CT-2006-037627) under FP6, and grant agreement 21950 to AJS under FP7 and supplemental grants from the Netherlands Organisation for Health Research and Development (ZonMW 907-00-058, ZonMW 917-86-319 to BBAdV, ZonMW 920-03-338 to DAK), Hersenstichting Nederland (BBAdV). AK was supported by research grant 7617 from the Estonian Science Foundation. SJLK is supported by the Oxford Partnership Comprehensive Biomedical Research Centre with funding from the Department of Health's NIHR Biomedical Research Centres funding scheme; the views expressed in this publication are those of the authors and not necessarily those of the Department of Health. EEE is an investigator of the Howard Hughes Medical Institute.

#### Competing interests: None declared.

Patient consent: Obtained

#### REFERENCES

- Koolen DA, Vissers LE, Pfundt R, de LN, Knight SJ, Regan R, Kooy RF, Reyniers E, Romano C, Fichera M, Schinzel A, Baumer A, Anderlid BM, Schoumans J, Knoers NV, van Kessel AG, Sistermans EA, Veltman JA, Brunner HG, de Vries BB. A new chromosome 17q21.31 microdeletion syndrome associated with a common inversion polymorphism. *Nat Genet* 2006;**38**:999–1001.
- Sharp AJ, Selzer RR, Veltman JA, Gimelli S, Gimelli G, Striano P, Coppola A, Regan R, Price SM, Knoers NV, Eis PS, Brunner HG, Hennekam RC, Knight SJ, de Vries BB, Zuffardi O, Eichler EE. Characterization of a recurrent 15q24 microdeletion syndrome. *Hum Mol Genet* 2007;16:567–72.
- Willatt L, Cox J, Barber J, Cabanas ED, Collins A, Donnai D, FitzPatrick DR, Maher E, Martin H, Parnau J, Pindar L, Ramsay J, Shaw-Smith C, Sistermans EA, Tettenborn M, Trump D, de Vries BB, Walker K, Raymond FL. 3q29 microdeletion syndrome: clinical and molecular characterization of a new syndrome. *Am J Hum Genet* 2005;77:154–60.
- Ensenauer RE, Adeyinka A, Flynn HC, Michels VV, Lindor NM, Dawson DB, Thorland EC, Lorentz CP, Goldstein JL, McDonald MT, Smith WE, Simon-Fayard E, Alexander AA, Kulharya AS, Ketterling RP, Clark RD, Jalal SM. Microduplication 22q11.2, an emerging syndrome: clinical, cytogenetic, and molecular analysis of thirteen patients. *Am J Hum Genet* 2003;**73**:1027–40.
- Lupski JR. Genomic disorders: structural features of the genome can lead to DNA rearrangements and human disease traits. *Trends Genet* 1998;14:417–22.
- Lupski JR, Stankiewicz P. Genomic disorders: molecular mechanisms for rearrangements and conveyed phenotypes. *PLoS Genet* 2005;1:e49.
- Sharp AJ, Mefford HC, Li K, Baker C, Skinner C, Stevenson RE, Schroer RJ, Novara F, De GM, Ciccone R, Broomer A, Casuga I, Wang Y, Xiao C, Barbacioru C, Gimelli G, Bernardina BD, Torniero C, Giorda R, Regan R, Murday V, Mansour S, Fichera M, Castiglia L, Failla P, Ventura M, Jiang Z, Cooper GM, Knight SJ, Romano C, Zuffardi O, Chen C, Schwartz CE, Eichler EE. A recurrent 15q13.3 microdeletion syndrome associated with mental retardation and seizures. *Nat Genet* 2008;40:322–8.
- Bailey JA, Gu Z, Clark RA, Reinert K, Samonte RV, Schwartz S, Adams MD, Myers EW, Li PW, Eichler EE. Recent segmental duplications in the human genome. *Science* 2002;297:1003–7.
- Zody MC, Garber M, Sharpe T, Young SK, Rowen L, O'Neill K, Whittaker CA, Kamal M, Chang JL, Cuomo CA, Dewar K, FitzGerald MG, Kodira CD, Madan A, Qin S, Yang X, Abbasi N, Abouelleil A, Arachchi HM, Baradarani L, Birditt B, Bloom S, Bloom T, Borowsky ML, Burke J, Butler J, Cook A, DeArellano K, DeCaprio D, Dorris L, III, Dors M, Eichler EE, Engels R, Fahey J, Fleetwood P, Friedman C, Gearin G, Hall JL, Hensley G, Johnson E, Jones C, Kamat A, Kaur A, Locke DP, Madan A, Munson G, Jaffe DB, Lui A, Macdonald P, Mauceli E, Naylor JW, Nesbitt R, Nicol R, O'Leary SB, Ratcliffe A, Rounsley S, She X, Sneddon KM, Stewart S, Sougnez C, Stone SM, Topham K, Vincent D, Wang S, Zimmer AR, Birren BW, Hood L, Lander ES, Nusbaum C. Analysis of the DNA sequence and duplication history of human chromosome 15. Nature 2006;440:671–5.
- Makoff AJ, Flomen RH. Detailed analysis of 15q11-q14 sequence corrects errors and gaps in the public access sequence to fully reveal large segmental duplications at breakpoints for Prader-Willi, Angelman, and inv dup(15) syndromes. *Genome Biol* 2007;8:R114.
- Pujana MA, Nadal M, Guitart M, Armengol L, Gratacos M, Estivill X. Human chromosome 15q11-q14 regions of rearrangements contain clusters of LCR15 duplicons. *Eur J Hum Genet* 2002;10:26–35.
- Mignon-Ravix C, Depetris D, Luciani JJ, Cuoco C, Krajewska-Walasek M, Missirian C, Collignon P, Delobel B, Croquette MF, Moncla A, Kroisel PM, Mattei MG. Recurrent rearrangements in the proximal 15q11-q14 region: a new breakpoint cluster specific to unbalanced translocations. *Eur J Hum Genet* 2007;15:432–40.
- Cassidy SB, Dykens E, Williams CA. Prader-Willi and Angelman syndromes: sister imprinted disorders. Am J Med Genet 2000;9:136–46.
- Cook EH Jr, Lindgren V, Leventhal BL, Courchesne R, Lincoln A, Shulman C, Lord C, Courchesne E. Autism or atypical autism in maternally but not paternally derived proximal 15q duplication. Am J Hum Genet 1997;60:928–34.
- Dennis NR, Veltman MW, Thompson R, Craig E, Bolton PF, Thomas NS. Clinical findings in 33 subjects with large supernumerary marker(15) chromosomes and 3 subjects with triplication of 15q11-q13. *Am J Med Genet A* 2006;140:434–41.
- Sahoo T, Bacino CA, German JR, Shaw CA, Bird LM, Kimonis V, Anselm I, Waisbren S, Beaudet AL, Peters SU. Identification of novel deletions of 15q11q13 in Angelman

syndrome by array-CGH: molecular characterization and genotype-phenotype correlations. Eur J Hum Genet 2007; 15:943–9.

- Wang NJ, Liu D, Parokonny AS, Schanen NC. High-resolution molecular characterization of 15q11-q13 rearrangements by array comparative genomic hybridization (array CGH) with detection of gene dosage. *Am J Hum Genet* 2004;75:267–81.
- Calounova G, Hedvicakova P, Silhanova E, Kreckova G, Sedlacek Z. Molecular and clinical characterization of two patients with Prader-Willi syndrome and atypical deletions of proximal chromosome 15g. Am J Med Genet A 2008;146A:1955–62.
- Erdogan F, Ullmann R, Chen W, Schubert M, Adolph S, Hultschig C, Kalscheuer V, Ropers HH, Spaich C, Tzschach A. Characterization of a 5.3 Mb deletion in 15q14 by comparative genomic hybridization using a whole genome "tiling path" BAC array in a girl with heart defect, cleft palate, and developmental delay. *Am J Med Genet A* 2007;143:172–8.
- Sharp AJ, Mefford HC, Li K, Baker C, Skinner C, Stevenson RE, Schroer RJ, Novara F, De GM, Ciccone R, Broomer A, Casuga I, Wang Y, Xiao C, Barbacioru C, Gimelli G, Bernardina BD, Torniero C, Giorda R, Regan R, Murday V, Mansour S, Fichera M, Castiglia L, Failla P, Ventura M, Jiang Z, Cooper GM, Knight SJ, Romano C, Zuffardi O, Chen C, Schwartz CE, Eichler EE. A recurrent 15q13.3 microdeletion syndrome associated with mental retardation and seizures. *Nat Genet* 2008;40:322–8.
- Stefansson H, Rujescu D, Cichon S, Pietilainen OP, Ingason A, Steinberg S, Fossdal R, Sigurdsson E, Sigmundsson T, Buizer-Voskamp JE, Hansen T, Jakobsen KD, Muglia P, Francks C, Matthews PM, Gylfason A, Halldorsson BV, Gudbjartsson D, Thorgeirsson TE, Sigurdsson A, Jonasdottir A, Jonasdottir A, Bjornsson A, Mattiasdottir S, Blondal T, Haraldsson M, Magnusdottir BB, Giegling I, Moller HJ, Hartmann A, Shianna KV, Ge D, Need AC, Crombie C, Fraser G, Walker N, Lonnqvist J, Suvisaari J, Tuulio-Henriksson A, Paunio T, Toulopoulou T, Bramon E, Di FM, Murray R, Ruggeri M, Vassos E, Tosato S, Walshe M, Li T, Vasilescu C, Muhleisen TW, Wang AG, Ullum H, Djurovic S, Melle I, Olesen J, Kiemeney LA, Franke B, Kahn RS, Linszen D, van OJ, Wiersma D, Bruggeman R, Cahn W, Germeys I, de HL, Krabbendam L, Sabatti C, Freimer NB, Gulcher JR, Thorsteinsdottir U, Kong A, Andreassen OA, Ophoff RA, Georgi A, Rietschel M, Werge T, Petursson H, Goldstein DB, Nothen MM, Peltonen L, Collier DA, St CD, Stefansson K. Large recurrent microdeletions associated with schizophrenia. *Nature* 2008;**455**:178–9.
- Stone JL, O'Donovan MC, Gurling H, Kirov GK, Blackwood DH, Corvin A, Craddock 22 NJ, Gill M, Hultman CM, Lichtenstein P, McQuillin A, Pato CN, Ruderfer DM, Owen MJ, St CD, Sullivan PF, Sklar P, Purcell Leader SM, Stone JL, Ruderfer DM, Korn J, Kirov GK, Macgregor S, McQuillin A, Morris DW, O'Dushlaine CT, Daly MJ, Visscher PM, Holmans PA, O'Donovan MC, Sullivan PF, Sklar P, Purcell Leader SM, Gurling H, Corvin A, Blackwood DH, Craddock NJ, Gill M, Hultman CM, Kirov GK, Lichtenstein P, McQuillin A, O'Donovan MC, Owen MJ, Pato CN, Purcell SM, Scolnick EM, St CD, Stone JL, Sullivan PF, Sklar LP, O'Donovan MC, Kirov GK, Craddock NJ, Holmans PA, Williams NM, Georgieva L, Nikolov I, Norton N, Williams H, Toncheva D, Milanova V, Owen MJ, Hultman CM, Lichtenstein P, Thelander EF, Sullivan P, Morris DW, O'Dushlaine CT, Kenny E, Waddington JL, Gill M, Corvin A, McQuillin A, Choudhury K, Datta S, Pimm J, Thirumalai S, Puri V, Krasucki R, Lawrence J, Quested D, Bass N, Curtis D, Gurling H, Crombie C, Fraser G, Leh KS, Walker N, St CD, Blackwood DH, Muir WJ, McGhee KA, Pickard B, Malloy P, Maclean AW, Van BM, Visscher PM, Macgregor S, Pato MT, Medeiros H, Middleton F, Carvalho C, Morley C, Fanous A, Conti D, Knowles JA, Paz FC, Macedo A, Helena AM, Pato CN, Stone JL, Ruderfer DM, Korn J, McCarroll SA, Daly M, Purcell SM, Sklar P, Purcell SM, Stone JL, Chambert K, Ruderfer DM, Korn J, McCarroll SA, Gates C, Gabriel SB, Mahon S, Ardlie K, Daly MJ, Scolnick EM, Sklar P. Rare chromosomal deletions and duplications increase risk of schizophrenia. Nature 2008;455:237-41.
- de Vries BB, Pfundt R, Leisink M, Koolen DA, Vissers LE, Janssen IM, Reijmersdal S, Nillesen WM, Huys EH, Leeuw N, Smeets D, Sistermans EA, Feuth T, van Ravenswaaij-Arts CM, van Kessel AG, Schoenmakers EF, Brunner HG, Veltman JA. Diagnostic genome profiling in mental retardation. *Am J Hum Genet* 2005;**71**:606–16.
- Barber JC, Maloney VK, Huang S, Bunyan DJ, Cresswell L, Kinning E, Benson A, Cheetham T, Wyllie J, Lynch SA, Zwolinski S, Prescott L, Crow Y, Morgan R, Hobson E. 8p23.1 duplication syndrome; a novel genomic condition with unexpected complexity revealed by array CGH. *Eur J Hum Genet* 2008;16:18–27.
- Sharp AJ, Hansen S, Selzer RR, Cheng Z, Regan R, Hurst JA, Stewart H, Price SM, Blair E, Hennekam RC, Fitzpatrick CA, Segraves R, Richmond TA, Guiver C, Albertson DG, Pinkel D, Eis PS, Schwartz S, Knight SJ, Eichler EE. Discovery of previously unidentified genomic disorders from the duplication architecture of the human genome. *Nat Genet* 2006;**38**:1038–42.
- Schouten JP, McElgunn CJ, Waaijer R, Zwijnenburg D, Diepvens F, Pals G. Relative quantification of 40 nucleic acid sequences by multiplex ligation-dependent probe amplification. *Nucleic Acids Res* 2002;30:e57.
- Iafrate AJ, Feuk L, Rivera MN, Listewnik ML, Donahoe PK, Qi Y, Scherer SW, Lee C. Detection of large-scale variation in the human genome. *Nat Genet* 2004;36:949–51.
- Locke DP, Sharp AJ, McCarroll SA, McGrath SD, Newman TL, Cheng Z, Schwartz S, Albertson DG, Pinkel D, Altshuler DM, Eichler EE. Linkage disequilibrium and heritability of copy-number polymorphisms within duplicated regions of the human genome. *Am J Hum Genet* 2006;**79**:275–90.
- Sebat J, Lakshmi B, Troge J, Alexander J, Young J, Lundin P, Maner S, Massa H, Walker M, Chi M, Navin N, Lucito R, Healy J, Hicks J, Ye K, Reiner A, Gilliam TC, Trask B, Patterson N, Zetterberg A, Wigler M. Large-scale copy number polymorphism in the human genome. *Science* 2004;305:525–8.
- Sharp AJ, Locke DP, McGrath SD, Cheng Z, Bailey JA, Vallente RU, Pertz LM, Clark RA, Schwartz S, Segraves R, Oseroff VV, Albertson DG, Pinkel D, Eichler EE.

Segmental duplications and copy-number variation in the human genome. Am J Hum Genet 2005; 77:78–88.

- Simon-Sanchez J, Scholz S, Fung HC, Matarin M, Hernandez D, Gibbs JR, Britton A, De Vrieze FW, Peckham E, Gwinn-Hardy K, Crawley A, Keen JC, Nash J, Borgaonkar D, Hardy J, Singleton A. Genome-wide SNP assay reveals structural genomic variation, extended homozygosity and cell-line induced alterations in normal individuals. *Hum Mol Genet* 2007;**16**:1–14.
- Wong KK, deLeeuw RJ, Dosanjh NS, Kimm LR, Cheng Z, Horsman DE, MacAulay C, Ng RT, Brown CJ, Eichler EE, Lam WL. A comprehensive analysis of common copynumber variations in the human genome. *Am J Hum Genet* 2007;80:91–104.
- Takahashi N, Tsuyama N, Sasaki K, Kodaira M, Satoh Y, Kodama Y, Sugita K, Katayama H. Segmental copy-number variation observed in Japanese by array-CGH. *Ann Hum Genet* 2008;72:193–204.
- Zogopoulos G, Ha KC, Naqib F, Moore S, Kim H, Montpetit A, Robidoux F, Laflamme P, Cotterchio M, Greenwood C, Scherer SW, Zanke B, Hudson TJ, Bader GD, Gallinger S. Germ-line DNA copy number variation frequencies in a large North American population. *Hum Genet* 2007;122:345–53.
- de Smith AJ, Tsalenko A, Sampas N, Scheffer A, Yamada NA, Tsang P, Ben-Dor A, Yakhini Z, Ellis RJ, Bruhn L, Laderman S, Froguel P, Blakemore AI. Array CGH analysis of copy number variation identifies 1284 new genes variant in healthy white males: implications for association studies of complex diseases. *Hum Mol Genet* 2007;16:2783–94.
- de Stahl TD, Sandgren J, Piotrowski A, Nord H, Andersson R, Menzel U, Bogdan A, Thuresson AC, Poplawski A, von TD, Hansson CM, Elshafie AI, Elghazali G, Imreh S, Nordenskjold M, Upadhyaya M, Komorowski J, Bruder CE, Dumanski JP. Profiling of copy number variations (CNVs) in healthy individuals from three ethnic groups using a human genome 32 K BAC-clone-based array. *Hum Mutat* 2008;29:398–408.
- Donald-McGinn DM, Tonnesen MK, Laufer-Cahana A, Finucane B, Driscoll DA, Emanuel BS, Zackai EH. Phenotype of the 22q11.2 deletion in individuals identified through an affected relative: cast a wide FISHing net! *Genet Med* 2001;3:23–9.
- Liling J, Cross I, Burn J, Daniel CP, Tawn EJ, Parker L. Frequency and predictive value of 22q11 deletion. J Med Genet 1999;36:794–5.
- Digilio MC, Angioni A, De SM, Lombardo A, Giannotti A, Dallapiccola B, Marino B. Spectrum of clinical variability in familial deletion 22q11.2: from full manifestation to extremely mild clinical anomalies. *Clin Genet* 2003;63:308–13.
- Ryan AK, Goodship JA, Wilson DI, Philip N, Levy A, Seidel H, Schuffenhauer S, Oechsler H, Belohradsky B, Prieur M, Aurias A, Raymond FL, Clayton-Smith J, Hatchwell E, McKeown C, Beemer FA, Dallapiccola B, Novelli G, Hurst JA, Ignatius J, Green AJ, Winter RM, Brueton L, Brondum-Nielsen K, Scambler PJ. Spectrum of clinical features associated with interstitial chromosome 22q11 deletions: a European collaborative study. J Med Genet 1997;34:798–804.
- Lindsay EA. Chromosomal microdeletions: dissecting del22q11 syndrome. Nat Rev Genet 2001;2:858–68.
- 42. Ryan AK, Goodship JA, Wilson DI, Philip N, Levy A, Seidel H, Schuffenhauer S, Oechsler H, Belohradsky B, Prieur M, Aurias A, Raymond FL, Clayton-Smith J, Hatchwell E, McKeown C, Beemer FA, Dallapiccola B, Novelli G, Hurst JA, Ignatius J, Green AJ, Winter RM, Brueton L, Brondum-Nielsen K, Scambler PJ. Spectrum of clinical features associated with interstitial chromosome 22q11 deletions: a European collaborative study. J Med Genet 1997;34:798–804.
- 43. Thompson PW, Davies SJ. Frequency of inherited deletions of 22q11. *J Med Genet* 1998;35:789.
- 44. Smith A, Robson L. Low frequency of inherited deletions of 22q11. Am J Med Genet 1999;85:513–4.
- Digilio MC, Marino B, Giannotti A, Dallapiccola B. Familial deletions of chromosome 22q11. Am J Med Genet 1997;73:95–6.
- 46. Klopocki E, Schulze H, Strauss G, Ott CE, Hall J, Trotier F, Fleischhauer S, Greenhalgh L, Newbury-Ecob RA, Neumann LM, Habenicht R, Konig R, Seemanova E, Megarbane A, Ropers HH, Ullmann R, Horn D, Mundlos S. Complex inheritance pattern resembling autosomal recessive inheritance involving a microdeletion in thrombocytopenia-absent radius syndrome. *Am J Hum Genet* 2007;80:232–40.
- Uhrig S, Schlembach D, Waldispuehl-Geigl J, Schaffer W, Geigl J, Klopocki E, Mundlos S, Speicher MR. Impact of array comparative genomic hybridization-derived information on genetic counseling demonstrated by prenatal diagnosis of the TAR (thrombocytopenia-absent-radius) syndrome-associated microdeletion 1q21.1. *Am J Hum Genet* 2007;81:666–8.
- Mefford HC, Sharp AJ, Baker C, Itsara A, Jiang Z, Buysse K, Huang S, Maloney VK, Crolla JA, Baralle D, Collins A, Mercer C, Norga K, de RT, Devriendt K, Bongers EM, de LN, Reardon W, Gimelli S, Bena F, Hennekam RC, Male A, Gaunt L, Clayton-Smith J, Simonic I, Park SM, Mehta SG, Nik-Zainal S, Woods CG, Firth HV, Parkin G, Fichera M, Reitano S, Giudice ML, Li KE, Casuga I, Broomer A, Conrad B, Schwerzmann M,

Raber L, Gallati S, Striano P, Coppola A, Tolmie JL, Tobias ES, Lilley C, Armengol L, Spysschaert Y, Verloo P, De CA, Goossens L, Mortier G, Speleman F, van BE, Nelen MR, Hochstenbach R, Poot M, Gallagher L, Gill M, McClellan J, King MC, Regan R, Skinner C, Stevenson RE, Antonarakis SE, Chen C, Estivill X, Menten B, Gimelli G, Gribble S, Schwartz S, Sutcliffe JS, Walsh T, Knight SJ, Sebat J, Romano C, Schwartz CE, Veltman JA, de Vries BB, Vermeesch JR, Barber JC, Willatt L, Tassabehji M, Eichler EE. Recurrent rearrangements of chromosome 1q21.1 and variable pediatric phenotypes. *N Engl J Med* 2008;**359**:1728–30.

- Ullmann R, Turner G, Kirchhoff M, Čhen W, Tonge B, Rosenberg C, Field M, Vianna-Morgante AM, Christie L, Krepischi-Santos AC, Banna L, Brereton AV, Hill A, Bisgaard AM, Muller I, Hultschig C, Erdogan F, Wieczorek G, Ropers HH. Array CGH identifies reciprocal 16p13.1 duplications and deletions that predispose to autism and/or mental retardation. *Hum Mutat* 2007;28:674–82.
- Hannes FD, Sharp AJ, Mefford HC, de RT, Ruivenkamp CA, Breuning MH, Fryns JP, Devriendt K, Van BG, Vogels A, Stewart HH, Hennekam RC, Cooper GM, Regan R, Knight SJ, Eichler EE, Vermeesch JR. Recurrent reciprocal deletions and duplications of 16p13.11: The deletion is a risk factor for MR/MCA while the duplication may be a rare benign variant. *J Med Genet* 2009;46:223–32.
- Gothelf D, Eliez S, Thompson T, Hinard C, Penniman L, Feinstein C, Kwon H, Jin S, Jo B, Antonarakis SE, Morris MA, Reiss AL. COMT genotype predicts longitudinal cognitive decline and psychosis in 22q11.2 deletion syndrome. *Nat Neurosci* 2005 Nov;8(11):1500–2.
- Goodship J, Cross I, Scambler P, Burn J. Monozygotic twins with chromosome 22q11 deletion and discordant phenotype. J Med Genet 1995;32:746–8.
- Singh SM, Murphy B, O'Reilly R. Monozygotic twins with chromosome 22q11 deletion and discordant phenotypes: updates with an epigenetic hypothesis. *J Med Genet* 2002;39:e71.
- Lindsay EA, Baldini A. Recovery from arterial growth delay reduces penetrance of cardiovascular defects in mice deleted for the DiGeorge syndrome region. *Hum Mol Genet* 2001;10:997–1002.
- 55. Taske NL, Williamson MP, Makoff A, Bate L, Curtis D, Kerr M, Kjeldsen MJ, Pang KA, Sundqvist A, Friis ML, Chadwick D, Richens A, Covanis A, Santos M, Arzimanoglou A, Panayiotopoulos CP, Whitehouse WP, Rees M, Gardiner RM. Evaluation of the positional candidate gene CHRNA7 at the juvenile myoclonic epilepsy locus (EJM2) on chromosome 15q13-14. *Epilepsy Res* 2002;49:157–72.
- Neubauer BA, Fiedler B, Himmelein B, Kampfer F, Lassker U, Schwabe G, Spanier I, Tams D, Bretscher C, Moldenhauer K, Kurlemann G, Weise S, Tedroff K, Eeg-Olofsson O, Wadelius C, Stephani U. Centrotemporal spikes in families with rolandic epilepsy: linkage to chromosome 15q14. *Neurology* 1998;51:1608–12.
- Borgatti R, Piccinelli P, Passoni D, Dalpra L, Miozzo M, Micheli R, Gagliardi C, Balottin U. Relationship between clinical and genetic features in "inverted duplicated chromosome 15" patients. *Pediatr Neurol* 2001;24:111–6.
- Battaglia A. The inv dup(15) or idic(15) syndrome: a clinically recognisable neurogenetic disorder. *Brain Dev* 2005;27:365–9.
- Wang NJ, Parokonny AS, Thatcher KN, Driscoll J, Malone BM, Dorrani N, Sigman M, LaSalle JM, Schanen NC. Multiple forms of atypical rearrangements generating supernumerary derivative chromosome 15. *BMC Genet* 2008;9:2.
- Turecki G, Grof P, Grof E, D'Souza V, Lebuis L, Marineau C, Cavazzoni P, Duffy A, Betard C, Zvolsky P, Robertson C, Brewer C, Hudson TJ, Rouleau GA, Alda M. Mapping susceptibility genes for bipolar disorder: a pharmacogenetic approach based on excellent response to lithium. *Mol Psychiatry* 2001;6:570–8.
- Hong CJ, Lai IC, Liou LL, Tsai SJ. Association study of the human partially duplicated alpha7 nicotinic acetylcholine receptor genetic variant with bipolar disorder. *Neurosci Lett* 2004;355:69–72.
- Leonard S, Freedman R. Genetics of chromosome 15q13-q14 in schizophrenia. *Biol Psychiatry* 2006;60:115–22.
- 63. Iwata Y, Nakajima M, Yamada K, Nakamura K, Sekine Y, Tsuchiya KJ, Sugihara G, Matsuzaki H, Suda S, Suzuki K, Takei N, Mori N, Iwayama Y, Takao H, Yoshikawa T, Riley B, Makoff A, Sham P, Chen R, Collier D. Linkage disequilibrium analysis of the CHRNA7 gene and its partially duplicated region in schizophrenia. *Neurosci Res* 2007;57:194–202.
- Curtis L, Blouin JL, Radhakrishna U, Gehrig C, Lasseter VK, Wolyniec P, Nestadt G, Dombroski B, Kazazian HH, Pulver AE, Housman D, Bertrand D, Antonarakis SE. No evidence for linkage between schizophrenia and markers at chromosome 15q13-14. *Am J Med Genet* 1999;88:109–12.
- Lavallee G, Andelfinger G, Nadeau M, Lefebvre C, Nemer G, Horb ME, Nemer M. The Kruppel-like transcription factor KLF13 is a novel regulator of heart development. *EMBO J* 2006;25:5201–13.
- Nemer M, Horb ME. The KLF family of transcriptional regulators in cardiomyocyte proliferation and differentiation. *Cell Cycle* 2007;6:117–21.